VITAMIN D3 ADMINISTRATION BEFORE AND AFTER DETORSION COULD SALVAGE THE TESTICULAR ENDOCRINE FUNCTION IN AN EXPERIMENTAL MODEL OF TESTICULAR TORSION/DETORTION

Doaa A. Abou-Bakr

ABSTRACT:

Medical Physiology Department, Faculty of Medicine, Ain Shams University, Cairo, Egypt

Corresponding :

Doaa Ahmed Abou-Bakr Mobile: 201067007551

E mail:

doaaabou-bakr@med.asu.edu.eg

Received: 27/11/2019 Accepted: 25/12/2019

Online ISSN: 2735-3540

Background: Testicular torsion is one of the emergencies affecting mostly adolescent males, resulting in sub-fertility if not rapidly and efficiently managed. Oxidative stress, inflammatory response as well as immunological reactions were implicated in its pathogenesis. Recently interest in studying the non-skeletal effects of vitamin D is growing, many researches indicates its antioxidant, antiinflammatory and immuno-modulatory effects.

Aim of the Work: Investigating the possible conservative effect of vitamin D_3 treatment on testicular endocrinal function in testicular torsion/detorsion rat model, and elucidating its possible underlying mechanism.

Materials and Methods: 24 young adult male albino rats, weighing 120-160 g., were randomly allocated into 3 groups, 8 in each group, Sham operated (SHAM), Testicular torsion/detorsion (T/D) and Testicular torsion/detorsion; vitamin D_3 treated (T/D; D_3) groups. All rats were subjected to measurement of absolute and relative testicular weight (ATW and RTW, respectively), assessment of testicular endocrinal function by serum total testosterone and inhibin B levels. In addition to determination of serum antisperm antibody (AsAb). Testicular tissue was examined for oxidative stress markers; malondialdeyde (T. MDA) and glutathione peroxidase (T, GPx), as well as inflammatory marker; myeloperoxidase (T. MPO).

Results: Testicular T/D resulted in significant reduction in ATW, RTW, serum testosterone and inhibin B levels with significant elevation in serum AsAb, T. MDA and T. MPO when compared with SHAM group. On treatment with vitamin D₃, RTW was significantly increased as compared with T/D group but still significantly less than SHAM group. Serum testosterone level was significantly increased when compared with both SHAM and T/D groups. Inhibin B was significantly increased as compared with T/D group but still not normalized as being significantly less than SHAM group. Serum AsAb, T. MDA and T. MPO were significantly decreased when compared with T/D group, being normalized for T. MDA but still significantly higher for serum AsAb and T. MPO when compared with SHAM group, however, T. GPx was significantly increased as compared with both SHAM and T/D groups.

Conclusion: Vitamin D_3 could retrieve the testicular endocrinal dysfunction induced by Torsion/Detorsion by its antioxidant, antiinflammatory and immuno-modulatory effects.

*Key words: Testicular T/D, Vitamin D*₃, *Testosterone, Inhibin B, AsAb, oxidative stress and inflammation.*

INTRODUCTION:

Testicular torsion is a serious urologic emergency observed in adolescent males, with annual incidence of 1/4000 of the male population younger than 25 years old⁽¹⁾. Delayed or misdiagnosis frequently result in loss of the ipsilateral testis, which may cause decreased spermatogenesis in 50% to 95% of patients, reducing fertility rates⁽²⁾. Further, testicular atrophy following torsion of the spermatic cord has been reported to increase the risk of testicular cancer⁽³⁾.

The ischemia/reperfusion injury due to testicular Torsion/Detorsion (T/D) has been implicated in the pathogenesis of testicular damage⁽⁴⁾. Testicular torsion results in ischemia and necrosis of the testicular tissue⁽⁵⁾. Prompt surgical exploration and detorsion can contribute to salvaging the testis but permanent damage can occur, depending on the degree and duration of the torsion⁽⁶⁾.

Reperfusion of the ipsilateral testis after ischemia results in overproduction of reactive oxygen species⁽⁷⁾, cytokines including interleukin-1 β and tumor necrosis factor- α , which cause recruitment of macrophages and neutrophils that infiltrate the testicular parenchyma⁽⁸⁾, these could lead to apoptosis of germinal cells⁽⁹⁾, and impair the function of Sertoli cells⁽¹⁰⁾, leading to deterioration of spermatogenesis and testicular atrophy^(8,11).

Some agents have been applied to reduce testicular T/D injury in experimental animal models, however, the effect of vitamin D₃ has not been evaluated yet. Vitamin D₃ (1, 25-Dihydroxy Cholicalciferol; DHC) is most commonly associated with the regulation of calcium homeostasis, the broad distribution of vitamin D receptor (VDR) suggest that vitamin D may have a much broader spectrum of activity, becoming an emerging therapeutic strategy for diseases beyond bone metabolism. Recent studies have demonstrated that vitamin D is an important factor playing a crucial role in inflammation, immunomodulation, detoxification, auto-phagy and apoptosis^(12,13,14).

The presence of VDR in testicular tissues ensures that vitamin D has a role in the male reproductive functions⁽¹⁵⁾. Many human studies have also demonstrated an association between serum vitamin D concentrations and gonadal hormone production^(16,17). But some other studies have failed to document this correlation^(18,19).

Therefore, this study aimed to investigate the potential effect of vitamin D_3 in alleviating the testicular endocrine derangement in an experimental model of Torsion/Detorsion injury in rats and to elucidate its possible underlying mechanism.

MATERIALS AND METHODS:

This study was carried on (24) male albino rats initially weighing 120-160 g. Animals were housed in clean animal cages, 5 animals per cage, with suitable ventilation, temperature of 22-25°C, free access to food and water ad libitum, at Medical Ain Shams Research Institute (MASRI), Faculty of Medicine, Ain Shams University. The animals were allowed to the new environment for 7 days prior to experimental procedures to decrease the possible discomfort of animals. Animal manipulation was performed with maximal care and hygiene without exposure to unnecessary pain or stress. Surgical procedure was done under anesthesia to avoid induction of pain.

Experimental Groups:

Rats were randomly allocated into 3 groups, 8 rats in each: Sham operated group (SHAM); Rats subjected to all surgical steps as the other 2 groups except for torsion/detorsion, Testicular Torsion/ Detorsion group (T/D); Rats subjected to 720° torsion for 2 hours then detorsion for 30 days with sesame oil injection subcutaneously as a vehicle to vitamin D_3 , Testicular torsion/detorsion; vitamin D_3 treated group (T/D; D_3); Rats subjected to 720° torsion for 2 hours then detorsion for 30 days with subcutaneous injection of vitamin D_3 in a dose of 500 IU/ Kg/day⁽²⁰⁾, starting half an hour before detorsion, then given daily, 5 days/week, for 30 days.

Drugs:

Vitamin D_3 was obtained as Devarol ampoule, 5mg/2ml (200.000 IU/2ml), supplied by CHEMIPHARM pharmaceuticals industries, Egypt. Sesame oil was supplied by El Hawag for Natural Oils Company, Egypt. 0.5ml of devarol ampoule (50.000 IU) was dissolved in 99.5ml sesame oil to reach final concentration of 500 IU/1ml, injected subcutaneously as 0.1ml/100g, rat B.W.

Experimental Procedures:

Testicular Torsion/Detorsion animal model: After being anaesthetized with ether inhalation, rats were fixed on the table on their back, then the skin of the scrotum was disinfected with betadine solution, and all procedures were performed under sterile conditions. A left vertical paramedian incision was made on the scrotum and the left testis was exposed, then was manually rotated 720° clockwise (two cycles of full rotation) to perform torsion, fixed by clipping as shown in figure (1), then covered by a piece of cotton soaked with normal saline. After 2 hours the left testis was rexposed, detorted and placed back in its anatomical position. The scrotal incision was closed with 2/0 silk suture⁽²¹⁾.

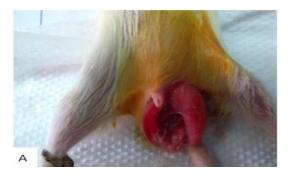

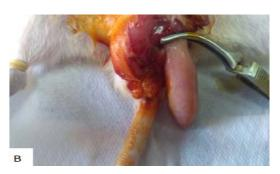

Figure (1): Left testicle exposure (A) then 720° clockwise rotation followed by clipping (B).

After 30 days, overnight fasted rats were anaesthetized with pentobarbital in a dose of 40 mg/ Kg B.W., retroorbital samples were collected in a plain tube and centrifuged at 3000 rpm for 15 minutes. Then, serum was separated and stored at -80°C for later determination of total testosterone, inhibin B and antisperm antibody (AsAb). The scrotum was reopened to extract the left (ipsilateral) testis, that was weighed then stored at -80°C for later biochemical analysis of testicular malondialdehyde (T. MDA), glutathione

peroxidase (T. GPx) and myeloperoxidase (T. MPO).

Assessment of testicular endocrinal function by measuring serum level of total testosterone using Steroid EIA (enzyme immunoassay)-Testosterone, ALKPR-BIO, France. Inhibin B was measured by rat specific inhibin B ELISA (enzyme linked immunosorbant assay) kit, My Bio Source, USA.

Estimation of immunological reaction by assessment of serum AsAb using rat specific ELISA kit, Cube Biosystems, College Park, USA. Determination of testicular oxidative stress markers colormetrically using MDA OxiSelect "TBARS; thiobarbituric acid reactive substances" assay kit, CELL BIOLABS, USA, and, GPx assay kit, Cayman Chemical, Ann-Arbor, USA.

Assessment of testicular inflammatory response by measuring MPO using rat specific CLIA (chemiluminescent immuneassay) kit, Life Span Bio Sciences, Seattle, USA.

Statistical Analysis:

All statistical data and statistical significance were performed using SPSS (statistical program for social science) statistical package (SPSS Inc.) version 20. Differences between groups were compared by one way ANOVA with least significant difference test (LSD) to find inter groupal significance. The association between the parameters was determined using the Pearson's correlation coefficient. $P \le 0.05$ was considered statistically significant.

RESULTS:

As shown in table (1), both ATW and RTW were significantly decreased in T/D group when compared with SHAM rat group. In T/D; D_3 group, ATW and RTW were increased but the increase was only significant for RTW when compared with T/D group, but still significantly less than SHAM group.

Table (1): Mean ± SEM values of Final Body Weight (FBW; gm), Absolute Testicular Weight (ATW; gm) and Relative Testicular Weight (RTW; %) in all studied groups.

Groups Parameters	SHAM	T/D	T/D; D ₃
FBW	169.00±5.28	188.70±3.94 ^a	174.30±7.19
ATW	0.86 ± 0.05	0.58±0.03 ^a	0.72±0.08
RTW	0.51±0.02	0.30±0.01 ^a	$0.41{\pm}0.04$ ab

a: Significance by LSD from SHAM group with $P \le 0.05$.

b: Significance by LSD from T/D group with $P \le 0.05$.

Significant reduction in serum total testosterone and inhibin B levels, with significant elevation in serum level of AsAb were shown in T/D group as compared to SHAM group. However, T/D; D₃ group showed significant elevation in total testosterone when compared with both

SHAM and T/D groups, with significantly increased inhibin B level and significantly decreased AsAb level when compared with T/D group but both not normalized when compared with SHAM group as shown in table (2).

Table (2): Mean \pm SEM values of serum total Testosterone (Testosterone; pg/ml), Inhibin B (pg/ml) and Anti Sperm Antibody (AsAb; ng/ml) in all studied groups.

Groups	SHAM	T/D	T/D; D ₃
Testosterone	123.10±6.41	62.70±2.75 ^a	161.90±4.09 ^{ab}
Inhibin B	38.60±1.31	22.30±1.01 ª	28.85±1.38 ^{ab}
AsAb	0.72±0.03	1.80±0.12 ^a	0.95±0.03 ^{ab}

a: Significance by LSD from SHAM group with $P \le 0.05$.

b: Significance by LSD from T/D group with $P \le 0.05$.

Vitamin D₃ Administration Before And After Detorsion Could Salvage The Testicular

Left (ipsilateral) testicular tissue was examined for MDA, GPx and MPO, all showed significant elevation in T/D group when compared with SHAM group except for T. GPx whose elevation was insignificant. On vitamin D₃ treatment T. MDA was significantly decreased when compared with T/D group being normalized when compared with SHAM group, T. GPx was significantly elevated when compared with both SHAM and T/D groups. T. MPO showed significant reduction as compared to T/D rat group, but still significantly higher than SHAM group.

Table (3): Mean \pm SEM values of testicular tissue malondialdehyde (T. MDA; umol/gm), glutathione peroxidase (T. GPx; mg/gm) and myeloperoxidase (T. MPO; pg/gm) in all studied groups.

Groups Parameters	SHAM	T/D	T/D; D ₃
T. MDA	284.64±14.33	4946.13±671.08 ^a	695.56±83.62 ^b
T. GPx	0.27±0.01	0.59±0.06	3.13±0.32 ^{ab}
T. MPO	36.20±2.03	92.50±2.78 ^a	75.45±1.44 ^{ab}

a: Significance by LSD from SHAM group with P ≤ 0.05 .

b: Significance by LSD from T/D group with P \leq 0.05.

Correlation study:

A correlation study revealed a negative correlation between each of T. MDA, T. MPO, S. Anti-Sperm Ab and RTW (r= - 0.615, - 0.745, - 0.633 respectively), all at P<0.001. Also, a significant positive correlation between RTW and each of S. testosterone level (r= 0.432, P<0.05), S. inhibin B level (r= 0.746, P<0.001) was detected, as shown in figure (2).

Meanwhile, each of T. MDA, T. MPO and S. Anti-Sperm Ab showed significant negative correlation with S. testosterone

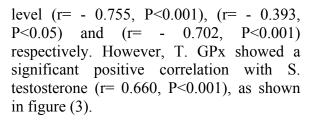

Each of T. MDA, T. MPO and S. Anti-Sperm Ab showed a significant negative correlation with S. inhibin B (r= - 0.640, -0.874, - 0.729 respectively), all at P<0.001). Morover, S. inhibin B showed a positive correlation with S. testosterone level (r= 0.403, P< 0.05), as shown in figure (4).

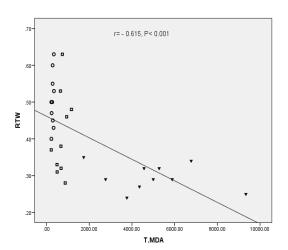

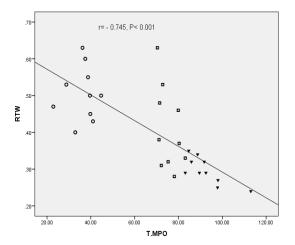

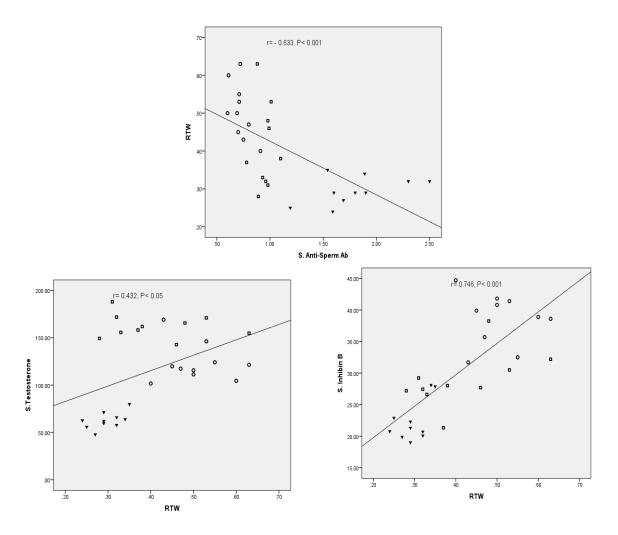

Figure (2): Correlations between relative testicular weight (RTW) and each of testicular malondialdehyde (T. MDA), myeloperoxidase (T. MPO), serum antisperm antibody, testosterone and inhibin B in all studied groups.

 \circ : SHAM group, ▼: IR group, □: IR; D₃ group

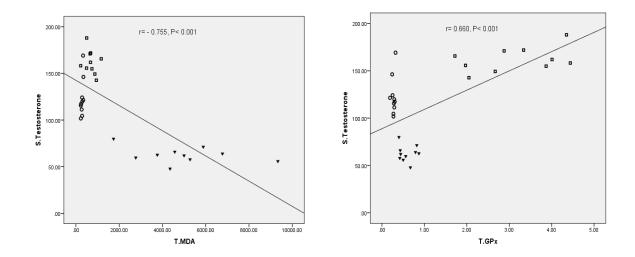

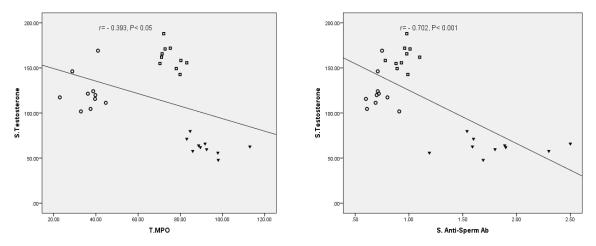

Figure (3): Correlations between each of testicular malondialdyhyde (T. MDA), glutathione peroxidase (T. GPx), myeloperoxidase (T. MPO), serum antisperm antibody and testosterone in all studied groups.

 \circ : SHAM group, ▼: IR group, □: IR; D₃ group

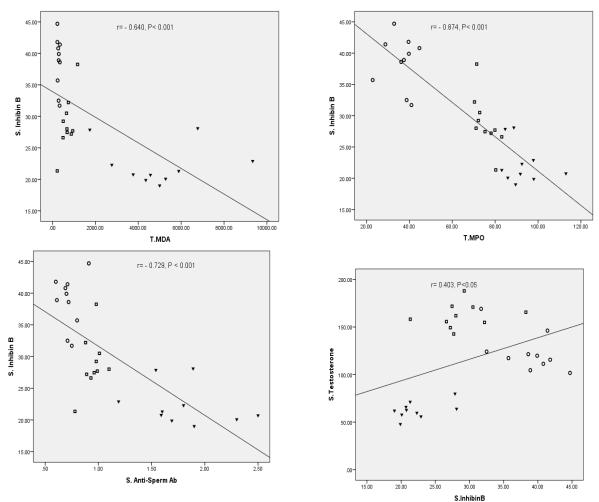

Figure (4): Correlations between each of testicular malondialdyhyde (T. MDA), myeloperoxidase (T. MPO), serum antisperm antibody, testosterone and inhibin B in all studied groups.

 \circ : SHAM group, ♥: IR group, □: IR; D₃ group

DISCUSSION:

Testicular Torsion/Detorsion (T/D) is the commonest urological emergency in young adolescent males, in which oxidative stress, inflammation and immunological responses were implicated in its pathogenesis. In this work vitamin D₃ was chosen because of its recently discovered extra-skeletal effects, aiming to assess the of its antioxidant, effectiveness antiinflammatory and immunological activities in testicular T/D model. Various parameters such as testicular weight, serum testosterone, inhibin-B and antisperm antibody (AsAb), as well as, testicular tissue malondialdehyde (T. MDA), glutathione peroxidase (T. GPx) and myeloperoxidase (T. MPO) were assessed.

This study was carried on 3 months aged male rats representing the target age group, during which the risk of torsion increases as testicular volume increases at a faster rate than the mesenteric structure during puberty as stated by Hyun⁽²²⁾. Previous studies have shown that 30 min to 1 hour of torsion, and then 1 to 4 hours of detorsion is enough to successfully form a testicular T/D model^(23,24). Therefore, we established a model in which a 2 hour testicular torsion of 720° degrees clockwise rotation of the left testis was followed by a 30 days detorsion.

The reduced absolute and relative testicular weight (ATW and RTW respectively) in T/D testicles either treated or not could be explained by the reduced blood supply during the torsion period, as well as the oxidative stress and leukocytic infiltration following its detortion as indicated by high testicular MDA and MPO levels, in addition to the autoimmune reaction against the testicular tissue as indicated by the elevated serum AsAb, this is confirmed by the significant negative correlation between each of T. MDA, T. MPO, serum AsAb and RTW. This is in

accordance with Wei et al.⁽²⁵⁾ who stated that testicular T/D produced pronounced injury in the ipsilateral testis 3 months after detorsion, including significant decreases in testicular weight, mean seminiferous tubular diameter, germ cell layer number and mean testicular biopsy score. Previously, Mansbach et al.⁽²⁶⁾ reported that complete or severe testicular atrophy was detected in all patients with cord twisting higher than 360°.

The reduced serum testosterone and inhibin B level observed in T/D rat group is indicative to testicular tissue damage, this is in accordance with Romeoa et al.⁽²⁷⁾ who demonstrated that testicular torsion is responsible for late impairment of both exocrine and endocrine testicular functions.

Inhibin B has been proposed as a direct marker of Sertoli cell function and indirect marker of spermatogenesis^(27,28), and can be correlated with testis volume and testosterone production⁽²⁹⁾, this was proved in this study by the significant positive correlation between serum inhibin B and testosterone levels. Reduction of inhibin B has been ascribed to an early arrest of spermatogenesis or a depletion of germ cells and associated with a reduced testicular volume⁽²⁹⁾. This was confirmed in this study the significant positive corelation hv between RTW and both S. testosterone and inhibin B.

This testicular dysfunction could be due to oxidative stress, inflammation and autoimmune response as indicated by the significant elevation in T. MDA, T. MPO, serum AsAb with insignificantly elevated T. GPx in T/D rat group, as well as the significant negative correlation between each of T. MDA, T. MPO, serum AsAb and each of serum testosterone and inhibin B.

Aitken and Roman⁽³⁰⁾ stated that both spermatogenesis and Leydig cell steroidogenesis are vulnerable to oxidative stress. Significantly increased T. MPO in T/D could be explained by damage to

vascular endothelium after ischemia/ reperfusion of tissue leads to upregulation of E-selectin expression on endothelial $cells^{(31)}$, with subsequent neutrophil adhesion to vascular endothelium and transmigration through vascular endothelium into tissue and release reactive oxygen species that cause injury⁽³²⁾. tissue MPO is found predominantly in the granules of neutrophils. Therefore, the enzyme activity is used as an indicator of neutrophil accumulation in tissue⁽³³⁾. Moreover, the increase in proinflammatory cytokines (TNF- α , IL-1 β , and IL-8) after ischemia/ reperfusion results in recruitment of neutrophils and macrophages and infiltration of the testis by inflammatory cells⁽⁸⁾. These changes affect the function of Sertoli cells, cause apoptosis of germinal cells⁽¹⁰⁾, impaired spermatogenesis and result in testicular atrophy⁽¹¹⁾.

Elevated serum level of AsAb could be explained by the immunological reaction secondary to blood testicular barrier damage following testicular T/D. The blood-testis barrier physiologically isolates most immune cells out of the testicular tissue and limits the response⁽³⁴⁾. Autoimmune inflammatory response, triggered by blood test is barrier breakdown, secondary to ischemic damage leading to exposition of antigenic material and formation of antibodies against testicular elements⁽³⁵⁾.

Vitamin D₃ administration prior to and long after detorsion significantly minimized the functioning cell loss as evidenced by not only restoration of serum testosterone level but also its significant increase even from sham group despite the still significantly decreased RTW, this might indicate the enhanced stimulatory effect of vitamin D₃ on levdig cells possibly by elevation of FSH, LH level (we didn't follow testosterone hormone changes or assess the hypothalamic-pituitary-gonadal axis in this study), or a possible stimulant effect of vitamin D₃ on Leydig cells. The partial improvement in inhibin B level may reflect the less number of vitamin D receptors on Sertoli cells (i.e. less sensitivity to vitamin D_3). Vitamin D_3 restored the oxidant/ antioxidant balance toward normal, improving the inflammatory outcome and reducing the AsAb level that indicates either immune reaction alleviation or restoration of testicular blood barrier integrity with lack of continuous sensitization of the immune system to testicular proteins which would be beneficial in the context of limiting the immune attack of testicular tissue. The outcome of targeting all these mechanisms minimized the risk of testicular damage and dysfunction.

The observed marked elevation of serum testosterone level on vitamin D₃ treatment is in accordance with Wehr et al.⁽³⁶⁾, the researchers found that men with sufficient vitamin D levels had significantly higher levels of testosterone and free androgen index and significantly lower levels of sex hormone binding globulin when compared to vitamin D deficiency. Moreover, Hajhashemi et al.⁽³⁷⁾ demonstrated a positive association between plasma level of 25OH vitamin D and testosterone level. The elevated inhibin level is in accordance with Blomberg Jensen et al.⁽³⁸⁾ who demonstrated a positive association between vitamin D status and inhibin B levels in infertile men. Moreover, Bouillon et al.⁽³⁹⁾ demonstrated that VDR-knockout mice presented with hypogonadism, low sperm count and motility, and microscopic abnormalities of testicular tissues.

Hofer et al.⁽⁴⁰⁾ reported that the primary human testicular cells which were treated with vitamin D_3 showed a marked increase in testosterone production and enhancement in the expression of mRNA of enzymes involved in testosterone production and its precursors. Moreover, Hussain et al.⁽⁴¹⁾ returned the testosterone-stimulatory effect of vitamin D_3 to the maintenance of the levels of Luteinizing Hormone (LH), and Follicle Stimulating Hormone (FSH), as well as, up-regulating superoxide dismutase, glutathione peroxidase, and the antioxidant pool, with down-regulating malondialdehyde, inducible nitric oxide synthase species and nitric oxide.

Antioxidant effect of vitamin D is between the newest suggested non-calcemic roles of this compound. In a study conducted on rats, it was found out that the antioxidant effects of vitamin D were similar or even further than vitamin $E^{(42)}$. In the present study, vitamin D treatment decreased the T. MDA level but still higher than SHAM group, and significantly increased GPx, an important antioxidant enzyme that rapidly converts hydrogen peroxide (H₂O₂) to water and preventing its accumulation.

This is in accordance with Mokhtari et al.⁽⁴³⁾ who stated that vitamin D induces the expression of several molecules involved in the antioxidant defense system including reduced glutathione (GSH), glutathione peroxidase and superoxide dismutase and suppresses the expression of NADPH oxidase. Moreover, vitamin D₃ could enhance the pathway of reactive oxygen removal, increasing species by the intracellular pool of reduced GSH, partially through upstream regulation of glutamatecysteine ligase (GCL) and glutathione reductase genes expression⁽⁴⁴⁾. GCL is a key enzyme that involved in synthesis of GSH⁽⁴⁵⁾. A positive correlation between the vitamin D and GSH concentrations have been reported by Jain et al.⁽⁴⁶⁾.

The significant reduction in T. MPO and S. AsAb observed in the treated group indicates the anti-inflammatory and immuno-modulatory effect of vitamin D. Helming et al.⁽⁴⁷⁾ reported that vitamin D differentiation induces monocytic to macrophages and reduces the release of inflammatory cytokines and chemokines by these cells. In addition, Griffin et al.⁽⁴⁸⁾ stated that 1, 25 $(OH)_2D_3$ has stimulatory effect on phagocytosis and suppresses its antigen-presenting capacity. Also, 1, 25

 $(OH)_2D_3$ suppresses autoantibody production as stated by Linker-Israeli et al.⁽⁴⁹⁾. Therefore, vitamin D has an important role in increasing the effects of innate immune processes while restraining the adaptive immune system, leading to improved outcomes in autoimmune diseases^(50,51).

Based on the results of the present study, it is highly recommended to administer vitamin D_3 prior to and long after detorsion to salvage the endocrine testicular function. Further studies for hormone changes follow up of the hypothalamicpituitary-gonadal axis, as well as trial of different doses and durations of vitamin D_3 are needed.

Acknowledgement:

Thanks are due to Dr. Nashwa Al-Khazargy, Prof. of Clinical Pathology, Ain Shams University, Faculty of Medicine, Cairo, and Dr. Laila Rashed, Prof. of Medical Biochemistry and Molecular Biology, Cairo University, Faculty of Medicine, El-Giza for doing the biochemical assays.

REFERENCES:

- Mansbach J.M., Forbes P. and Peters C. (2005): Testicular torsion and risk factors for orchiectomy. Arch. Pediatr. Adolesc. Med.; 159 (12):1167–1171.
- Perotti M., Badger W., Prader S. and Moran M.E. (2006): Medical malpractice in urology, 1985 to 2004: 469 consecutive cases closed with indemnity payment. J. Urol.;176 (5):2154-2157.
- Naouar S., Braiek S., and El Kamel R. (2017): Testicular torsion in undescended testis: A persistent challenge. Asian J. Urol.; 4(2): 111–115.
- 4. Parlaktas B.S., Atilgan D., Ozyurt H., Gencten Y., Akbas A., Erdemir F. and Uluocak N. (2014): The biochemical effects of ischemia-reperfusion injury in the ipsilateral and contralateral testes of rats

and the protective role of melatonin. Asian J. Androl.; 16: 314–318.

- 5. Visser A.J. and Heyns C.F. (2003): Testicular function after torsion of the spermatic cord. BJU Int.; 92(3): 200–203.
- Mogilner J.G., Lurie M., Coran A.G., Nativ O., Shiloni E., Sukhotnik I. (2006): Effect of diclofenac on germ cell apoptosis following testicular ischemia-reperfusion injury in a rat. Pediatr. Surg. Int.; 22(1):99-105.
- Dokmeci D., Inan M., Basaran U.N., Yalcin O., Aydogdu N., Turan F.N. and Uz Y.H. (2007): Protective effect of L-carnitine on testicular ischemia-reperfusion injury in rats. Cell Biochem. Funct.; 25 (6): 611-618.
- Altavilla D., Romeo C., Squadrito F., Marini H., Morgia G., Antonuccio P. and Minutoli L. (2012): Molecular pathways involved in the early and late damage induced by testis ischemia: Evidence for a rational pharmacological modulation. Curr. Med. Chem.; 19(8): 1219-1224.
- Filho D.W., Torres M.A., Bordin A.L., Crezcynski-Pasa T.B. and Boveris A. (2004): Spermatic cord torsion, reactive oxygen and nitrogen species and ischemia/reperfusion injury. Mol. Aspects Med.; 25(1-2): 199–210.
- 10. Lysiak J.J. (2004): The role of tumor necrosis factor-alpha and interleukin-1 in the mammalian testis and their involvement in testicular torsion and autoimmune orchitis. Reprod. Biol. Endocrinol.; 2: 9.
- 11. Kapoor S. (2008): Testicular torsion: A race against time. Int. J. Clin. Pract.; 62(5): 821-827.
- Klotz B., Mentrup B., Regensburger M., Zeck S., Schneidereit J., Schupp N., Linden C., Merz C., Ebert R. and Jakob F. (2012): 1,25-dihydroxyvitamin D3 treatment delays cellular aging in human mesenchymal stem cells while maintaining their multipotent capacity. PLoS One; 7(1): e29959.
- 13. Alfawaz H.A., Bhat R.S., Al-Ayadh L. and El-Ansary A.K. (2014): Protective and restorative potency of Vitamin D on persistent biochemical autistic features induced in propionic acid-intoxicated rat

pups. BMC Complement. Altern. Med.; 14: 416.

- 14. Mirzakhani H., Al-Garawi A., Weiss S.T. and Litonjua A.A. (2015): Vitamin D and the development of allergic disease: how important is it? Clin. Exp. Allergy; 45(1): 114-25.
- 15. Blomberg Jensen M., Nielsen J.E., Jorgensen A., Rajert-De Meyts E., Kristensen D.M., Jorgensen N., Skakkebaek N.E., Juul A. and Leffers H. (2010): Vitamin D receptor and Vitamin D metabolizing enzymes are expressed in the human male reproductive tract. Hum. Reprod.; 25(5): 1303-1311.
- Chang E.M., Kim Y.S., Won H.J., Yoon T.K. and Lee W.S. (2014): Association between sex steroids, ovarian reserve, and vitamin D levels in healthy non-obese women. J. Clin. Endocrinol. Metab.; 99 (7): 2526-2532.
- Lee D.M., Tajar A., Pye S.R., Boonen S., Vanderschueren D., Bouillon R., O'Neill T.W., Bartfai G., Casanueva F.F., Finn J.D., Forti G., Giwercman A., Han T.S., Huhtaniemi I.T., Kula K., Lean M.E., Pendleton N., Punab M., Wu F.C., EMAS study group (2012): Association of hypogonadism with vitamin D status: the European Male Ageing Study. Eur. J. Endocrinol.; 166 (1):77 85.
- Drakopoulos P., van de Vijver A., Schutyser V., Milatovic S., Anckaert E., Schiettecatte J., Blockeel C., Camus M., Tournaye H. and Polyzos N.P. (2017): The effect of serum vitamin D levels on ovarian reserve markers:a prospective crosssectional study. Hum. Reprod.; 32(1):208-214.
- Lerchbaum E., Pilz S., Trummer C., Rabe T., Schenk M., Heijboer A.C. and Obermayer-Pietsch B. (2014): Serum vitamin D levels and hypogonadism in men. Andrology; 2(5):748-754.
- Chabas J.F., Stephan D., Marqueste T., Garcia S., Lavaut M.N., Nguyen C., Legre R., Khrestchatisky M., Decherchi P. and Feron F. (2013): Cholecalciferol (Vitamin D3) Improves Myelination and Recovery

after Nerve Injury. PLoS ONE; 8(5): e65034.

- Unsal A., Eroglu M., Avci A., Cimentepe E., Guven C., Balbay M.D. and Durak I. (2006): Protective role of natural antioxidant supplementation on testicular tissue after testicular torsion and detorsion. Scand. J. Urol. Nephrol.; 40(1): 17-22.
- 22. Hyun G.S. (2018): Testicular torsion. Rev. Urol.; 20(2): 104-106.
- 23. Gezici A., Ozturk H., Buyukbayram H., Ozturk H. and Okur H. (2006): Effects of gabexate mesilate on ischemia-reperfusioninduced testicular injury in rats. Pediatr. Surg. Int.; 22: 435-441.
- 24. Wei S.M., Yan Z.Z. and Zhou J. (2011): Protective effect of rutin on testicular ischemia-reperfusion injury. J. Pediatr. Surg.; 46(7): 1419-1424.
- 25. Wei S., Huang Y. and Zhou J. (2017): Probucol Reduces Testicular Torsion/ Detorsion-Induced Ischemia/Reperfusion Injury in Rats. Oxid. Med. Cell. Long.; 2017: 5424097.
- 26. Mansbach J.M., Forbes P. and Peters C. (2005): Testicular torsion and risk factors for orchiectomy. Arch. Pediatr. Adolesc. Med.;159(12):1167-1171.
- Romeoa C., Impellizzeri P., Arrigo T., Antonuccio P., Valenzise M., Mirabelli S., Borruto F.A., Scalfari G., Arena F. and De Luca F. (2010): Late hormonal function after testicular torsion. J. Pediatr. Surg.; 45(2): 411-413.
- 28. Kılınç S., Atay E., Ceran O. and Atay Z. (2019): Evaluation of vitamin D status and its correlation with gonadal function in children at mini puberty. Clin. Endocrinol.; 90:122–128.
- 29. Romeo C., Arrigo T., Impellizzeri P., Manganaro A., Antonuccio P., Di Pasquale G., Messina M.F., Marseglia L., Formica I. and Zuccarello B. (2007): Altered serum inhibin b levels in adolescent with varicocele. J. Pediatr. Surg.; 42(2):390-394.
- 30. Aitken R.J. and Roman S.D. (2008) Antioxidant systems and oxidative stress in the testes. Oxid. Med. Cell. Longev.; 1(1): 15-24.

- Huang J., Choudhri T.F., Winfree C.J., McTaggart R.A., Kiss S., Mocco J., Kim L.J., Protopsaltis T.S., Zhang Y., Pinsky D.J. and Connolly E.S. (2000): Postischemic cerebrovascular E-selectin expression mediates tissue injury in murine stroke. Stroke; 31(12): 3047-3053.
- Lysiak J.J., Turner S.D., Nguyen Q.A., Singbartl K., Ley K. and Turner T.T. (2001): Essential role of neutrophils in germ cellspecific apoptosis following ischemia/reperfusion injury of the mouse testis. Biol. Reprod.; 65(3): 718-725.
- 33. Queiroz-Junior C.M., Pacheco C.M., Fonseca A.H., Klein A., Caliari M.V. and de Francischi J.N. (2009): Myeloperoxidase Content is a Marker of Systemic Inflammation in a Chronic Condition: The Example Given by the Periodontal Disease in Rats. Mediators Inflamm.; 2009: 760837.
- 34. Cheng C.Y. and Mruk D.D. (2012): The Blood-Testis Barrier and Its Implications for Male Contraception. Pharmacol. Rev.; 64(1): 16-64.
- Choi H., Choo M.S., Kim K.M., Lee Y.S. and Chung M.H. (1993): The alterations of cellular metabolism in the controlateral testis following spermatic cord torsion rats. J. Urol.; 150(2 Pt 2): 577-580.
- Wehr E., Pilz S., Boehm B.O., Marz W. and Obermayer-Pietsch B. (2010): Association of vitamin D status with serum androgen levels in men. Clin. Endocrinol. (Oxf); 73(2): 243-248.
- Hajhashemi M., Khorsansdi A. and Haghollahi F. (2017): Comparison of sun exposure versus Vitamin D supplementation for pregnant women with Vitamin D deficiency. J. Matern. Fetal Neonatal Med.; 32(8): 1347-1352.
- 38. Blomberg Jensen M., Gerner Lawaetz J., Andersson A.M., Petersen J.H., Nordkap L., Bang A.K., Ekbom P., Joensen U.N., Prætorius L., Lundstrøm P., Boujida V.H., Lanske B., Juul A., Jørgensen N. (2016): Vitamin D deficiency and low ionized calcium are linked with semen quality and sex steroid levels in infertile men. Hum. Reprod.;31(8):1875 1885.

- Bouillon R., Carmeliet G., Verlinden L., Van-Etten E., Verstuyf A., Luderer H.F., Lieben L., Mathieu C. and Demay M. (2008): Vitamin D and human health: Lessons from Vitamin D receptor null mice. Endocr. Rev.; 29 (6): 726-76.
- Hofer D., Munzker J., Schwetz V., Ulbing M., Hutz K., Stiegler P.H., Zigeuner R., Pieber T.R., Muller H. and Obermayer-Pietsch B. (2014): Testicular Synthesis and Vitamin D Action. J. Clin. Endocrinol. Metab.; 99 (10): 3766-73.
- Hussain F., Malik A., Qureshi M.S., Imran M., Waquar S., Shafique H., Rana Z., Thu H.E. and Hussain Z. (2018): Homeostatic relevance of Vitamin D in maintaining male fertility in human: Down-regulation of oxidative stress and up-regulation of anti-oxidative defense and steroidal hormones. Asian Pac. J. Reprod.; 7(2): 56-61.
- 42. Sardar S., Chakraborty A. and Chatterjee M. (1996): Comparative effectiveness of vitamin D3 and dietary vitamin E on peroxidation of lipids and enzymes of the hepatic antioxidant system in Sprague-Dawley rats. Int. J. Vitam. Nutr. Res.; 66(1):39-45.
- Mokhtari Z., Hekmatdoost A. and Nourian M. (2017): Antioxidant efficacy of vitamin D. J. Parathyroid Disease; 5(1):11-16
- 44. Kanikarla-Marie P. and Jain S.K. (2016): 1, 25 (OH)₂D₃ inhibits oxidative stress and monocyte adhesion by mediating the upregulation of GCLC and GSH in endothelial cells treated with acetoacetate (ketosis). J. Steroid Biochem. Mol. Biol.; 159: 94-101.

- 45. Lu S.C. (2009): Regulation of glutathione synthesis. Mol. Aspects Med.; 30(1-2):42-59.
- 46. Jain S.K., Micinski D., Huning L., Kahlon G., Bass P.F. and Levine S.N. (2014): Vitamin D and L-cysteine levels correlate positively with GSH and negatively with insulin resistance levels in the blood of type 2 diabetic patients. Eur. J. Clin. Nutr.; 68: 1148-1153
- Helming L., Böse J., Ehrchen J., Schiebe S., Frahm T., Geffers R., Probst-Kepper M., Balling R., Lengeling A. (2005): 1 alpha,25-Dihydroxyvitamin D3 is a potent suppressor of interferon gamma-mediated macrophage activation. Blood; 106 (13): 4351-4358.
- Griffin M.D., Lutz W.H., Phan V.A., Bachman L.A., McKean D.J. and Kumar R. (2000): Potent inhibition of dendritic cell differentiation and maturation by vitamin D analogs. Biochem. Biophys. Res. Commun.; 270(3):701–708.
- Linker-Israeli M., Elstner E., Klinenberg J.R., Wallace D.J. and Koeffler H.P. (2001): Vitamin D(3) and its synthetic analogs inhibit the spontaneous in vitro immune-globulin production by SLE-derived PBMC. Clin. Immunol.;99 (1):82-93.
- 50. Arnson Y., Amital H. and Shoenfeld Y. (2007): Vitamin D and autoimmunity: new etiological and therapeutical considerations. Ann. Rheum. Dis.; 66 (9):1137-1142.
- 51. Holick M.F. (2007): Vitamin D deficiency. N. Engl. J. Med.; 357(3):266-281.

Doaa A. Abou-Bakr

إعطاء فيتامين (د) قبل وبعد الإسترداد ينقذ وظيفة الغدد الصماء للخصية في نموذج تجريبي لإلتواء/إسترداد التواء الخصية

دعاء أحمد أبوبكر مدرس الفسيولوجيا الطبية، كلية الطب، جامعة عين شمس

الخلفية: التواء الخصية هي واحدة من الحالات الطارئة التي تحدث في الذكور بسن المراهقه ، والذى يؤدى إلى نقص الخصوبة إذا لم تتم معالجتها بسرعة وكفاءة. ويتورط كل من الإجهاد التأكسدي ، الإستجابة الإلتهابية وكذلك ردود الفعل المناعية في التسبب في المرض. وتزايد الإهتمام بدراسة الآثار غير الهيكلية لفيتامين (د) في الآونة الأخيرة ، تشير العديد من الأبحاث إلى آثاره المضادة للأكسدة والمضادة للالتهابات والإستجابه المناعية.

الهدف من العمل: يهدف هذا العمل إلى توضيح التأثير الوقائي المحتمل لإعطاء فيتامين (د) على نموذج تجريبي لإلتواء/إسترداد التواء الخصية في الجرذان.

المواد والطرق: تم تخصيص ٢٤ من ذكور الجرذان البالغين الصغار، وزنها ١٢٠-١٦٠ جم، وقسمت بشكل عشوائي إلى ٢ مجموعات، ٨ في كل مجموعة، المجموعه الضابطه، مجموعه التواء/إسترداد التواء الخصية ومجموعه التواء/إسترداد التواء الخصية المعالجه بفيتامين (د). وتعرضت جميع الفئران لقياس وزن الخصية المطلق والنسبي، وتقييم وظيفة الخصية كغده صماء بواسطة قياس مستوى هرمون التستوستيرون الكلي و إنهيبين ب في الدم. بالإضافة إلى تحديد الأجسام المضادة للحيوانات المنويه بالدم. كما تم فحص أنسجة الخصية الخصية لكل من علامات الإجهاد التوادياديه إلى الوندياديه والجه والحم.

النتائج: أدى التواء/إسترداد التواء الخصية إلى انخفاض ذو دلاله إحصائيه في الوزن المطلق والنسبي للخصية ، مستويات هرمون التستوستيرون و إنهيبين ب في الدم وارتفاع ذو دلاله إحصائيه في الأجسام المضادة للحيوانات المنويه بالدم، وزيادة في أنسجة الخصية لكل من المالونديالديهايد و المايلوبر اوكسيديز عند مقارنتها مع المجموعة الضابطه. و مع العلاج بغيتامين (د) لوحظ زيادة في الوزن النسبي للخصيه بشكل ذو دلاله إحصائيه مقارنة بمجموعة التواء/إسترداد التواء مقارنته بكل من المجموعة الضابطه. كما زاد مستوى هرمون التستوستيرون في الدم بشكل ملحوظ عند مقارنته بكل من المجموعة الضابطه. كما زاد مستوى هرمون التستوستيرون في الدم بشكل ملحوظ عند مقارنته بكل من المجموعة الضابطه. كما زاد مستوى هرمون التستوستيرون في الدم بشكل ملحوظ عند ملحوظ مقارنة بمجموعة التواء/إسترداد التواء الخصية ولكن لا يزال أقل بكثير من المجموعة الضابطه. وكذلك إنخفض مستوى الأجسام المضادة للحيوانات المنويه بالدم وكلا من المالونديالديهايد والمايلوبر اوكسيديز بنسيج الخصية بشكل ذو للله إحصائيه عند مقارنتهما بمجموعة التواء/إسترداد التواء الخصية، حيز زيج في مستوى الإنهبين ب بالدم بشكل دلاله إحصائيه عند مقارنتهما بمجموعة التواء/استرداد التواء الخصية، حيث رجع للمستوى الابيعي بالنام بشكل دلاله إحصائيه عند مقارنتهما بمجموعة التواء/استرداد التواء الخصية، حيث رجع للمستوى الطبيعى بالنسبة للمالونديالديهايد ولكن لا يزال مستوى الأبيمي الخصية بشكل ذو يمتوى الأجسام المضادة للحيوانات المنويه بالدم وكلا من المالونديالديهايد والمايلوبر اوكسيديز بنسيج الخصية بشكل ذو ديراله إحصائيه عند مقارنتهما بمجموعة التواء/استرداد التواء الخصية، حيث رجع للمستوى الطبيعى بالنسبه دلاله إحصائيه عند مقارنتهما بالمجموعة التواء/استرداد التواء الحصية، حيث رجع للمستوى الطبيعى بالنسبه للمالونديالديهايد ولكن لا يز ال مستوى الأجسام المضادة للحيوانات المنويه بالدم والمايلوبر اوكسيديز بنسيج الخصيه أعلى بشكل ملحوظ عند مقارنتهما بالمجموعه الضابطه مكما زاد مستوى الجلوتائايون بر اوكسيديززيادة كبيرة من خلال علاج

الخلاصة: يمكن لفيتامين (د) أن يخفف من إختلال وظيفة الغدد الصماء للخصية الناجم عن التواء/إسترداد التواء الخصية بسبب آثاره المضادة للأكسدة والمضادة للإلتهابات والمعدلة للإستجابه المناعية.