# Unexpected Presence of Diatom in Pathological Specimens of Fetal Membrane of Aborted Cattle Case Report

#### Y. F. Ahmed

Department of Animal Reproduction and Artificial Insemination, National Research Centre, Cairo, Egypt.

> T HE OBJECTIVE of this article was to report diatom in aborted fetal membrane of cattle. Tissue samples of aborted fetal membrane were fixed in 10% neutral buffered formalin and submitted for pathological evaluation. The tissue samples were prepared for examination and stained with Hematoxylin and eosin, Gram, Gomori's methenamine-silver and Periodic Acid Schiff, and examined using research and phase - contrast microscope. Histopathological examination showed different shapes of diatoms. The most common type of diatoms in the examined tissues was reported. In conclusions, this report is considered the first detection of diatoms in a tissue of aborted fetal membrane of a dairy cows. The source of infection may be from drinking contaminated water, however no pathological changes could be detected around diatoms and the relationship between abortion and algae infection was not detected and further studies were carried out regarding this point.

Keywords: Diatom, Abortion, Cattle, Pathological changes.

Diatoms are considered a major group of algae; they are the most common type of phytoplankton. Diatoms are microscopic, unicellular algae that have intricate glass-like outer cell walls partially composed of silicon. They are abundant in nearly every habitat where water is found in oceans, lakes, streams, mosses, soils, even the bark of trees. Diatoms were detected in cytological samples of aquatic animals (Stacy *et al.*, 2014). Also used in forensic medicine for diagnosis of death by drowning (Hürlimann *et al.*, 2000 and Piette & De Letter, 2006). The aim of this article is to report diatom in aborted fetal membrane of cattle using different stains and novel techniques for detection in fixed tissue sections.

### **Material and Methods**

Tissue samples of two cases of aborted fetus and fetal membrane were submitted from a private dairy farm used desalinated water mixed with water wells located near Giza Governorate, Egypt. The aborted cows did not show specific clinical signs before abortion; the annual rate of abortion in the farm is about 10 %. All cases of abortion were sporadic and the farm is free from Brucella infection. Tissue samples of fetal membrane were fixed in 10% neutral buffered formalin and

# 8

Correspondence: E-mail: yfahmed54@yahoo.com Dokki, Giza, Zip Code: 12622 Egypt. Fax: 33370931 Mobile: 01223377327- 01100098252

## Y. F. AHMED

submitted for pathological examination. The samples were embedded in paraffin, sectioned at 5.0 um thickness, and stained with hematoxylin and eosin (HE), Gram, Gomori's methenamine-silver (GMS) and Periodic Acid Schiff (PAS). The tissue sections were examined using research and phase - contrast microscope. A new novel method for detection of diatoms in tissue by staining with Gram iodine then examined with phase - contrast microscope which give specific reaction with diatoms. The identification of diatom was carried out according to the morphological changes according to Streble and Kraute (1978).

### **Results and Discussion**

The different shape of diatoms were seen and recorded in 2 plates. The most common type of diatoms in the examined tissues were *Melosira granulate* (Fig., 1, 5, 7, 8, 11 & 12), *Cyclotella comta* (Figs. 2, 6, 8 & 9), *Cocconies placentula* (Fig. 3), *Surirella ovalis* (Fig.4), *Nitzschia paradoxa* (Fig.6) *Asterionella gracillima* (Fig. 8) and *Gyrosigma attenuatum* (Fig. 9).

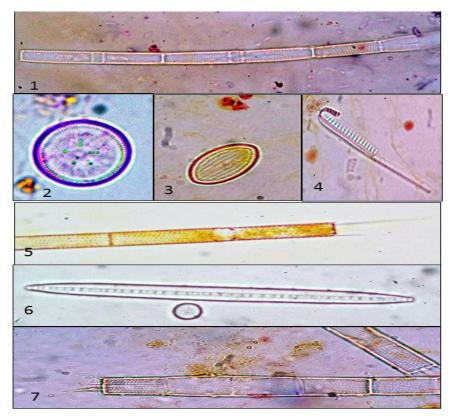

Plate 1. Showing different shapes of diatoms stained with Gram iodine except Fig. 2 with PAS, X 1000). Fig. 1, Melosira granulate .Fig. 2, Cyclotella comta .Fig. 3, Cocconies placentula . Fig. 4, Surirella ovalis .Fig. 5, Melosira granulate .Fig. 6, Nitzschia paradoxa and Cyclotella comta .Fig. 7, Melosira granulate.

Egypt. J. Vet. Sci. Vol. 47, No. 2 (2015)

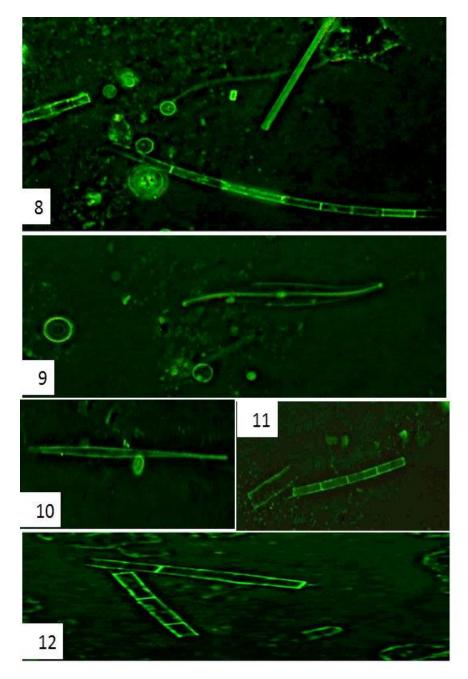

Plate 2. Showing different shapes of diatoms stained with Gram and examined with phase contrast microscope, X 400). Fig. 8, Melosira granulate, Cyclotella comta and Asterionella gracillima .Fig. 9, Cyclotella comta .Fig. 10, Synedra ulna Fig. 11, Melosira granulate .Fig. 12, Melosira granulate .

Egypt. J. Vet. Sci. Vol. 47, No. 2 (2015)

#### Y. F. AHMED

No cellular inflammatory reaction could be seen around the diatoms in tissue may be due to glass-like outer cell walls which partially composed of silicon. The ordinary H&E stain was not recognize diatoms clear in tissue section, and PAS reaction was positive at the outer wall of diatoms and algae (Fig. 2). Diatoms were clear with Gram stain by using research microscope (Fig. 1,3,4-9) however, the best novel method for detection of diatoms in tissue section was by staining the tissue with Gram then examined by phase contrast microscope which gives clear bright green illumination for all types of diatoms in tissue section and dark background for tissues (Fig. 8-12). Detecting methods of diatoms are essential to diagnose drowning and considered one of the hottest topics in forensic medicine. Takeichi and Kitamura (2009) detected diatom in formalinfixed tissue by proteinase K digestion, and Hu et al. (2013) detected diatoms in water and tissues by combination of microwave digestion, vacuum filtration and scanning electron microscopy. The novel method reported in this study is considered beneficial, for the detection and morphological classification of diatoms in formalin fixed tissue without enzymatic digestion microwaves and vacuum filtrations and can easily use for forensic medicine. The use of GMS stain showed positive reaction for all diatoms however, it showed black coloration and the detail structures of some diatoms. Detail identification of diatoms may needed further studies using ultrastructure of the silica cell wall and DNA genome of identification of different species. There are many challenges to pathologist for detection of diatoms and algae in tissue by H&E stain and needed special stains also, tissue response for diatoms and algae is not clear and need further studies. The mechanism of entrance the diatom and algae to placenta and fetal membrane of pregnant cows may be by mouth in drinking contaminated water or feed, and then they invaded the gastrointestinal tract to circulate via blood stream and reach to the fetal tissues. In conclusion the presence of diatom in fetal membrane may be playing a role in abortion in animals.

Acknowledgement : The author wish to express sincere thanks to Prof. Dr. Gamila H Ali Prof. of Hydrobiology. Division of Environmental Science. Water Pollution Control Dept. National Research Centre for helping in identification of diatoms and algae of this work.

#### Conflict of interest

The author declares that they have no conflict of interest.

#### References

- Hu, S. Liu, C., Wen, J., Dai, W., Wang, S., Su, H. and Zhao, J. (2013) Detection of diatoms in water and tissues by combination of microwave digestion, vacuum filtration and scanning electron microscopy. *Forensic Sci Int.*, 226 (1-3), e48-51.
- Hürlimann, J. Feer, P., Elber, F., Niederberger, K., Dirnhofer, R. and Wyler, D. (2000) Diatom detection in the diagnosis of death by *drowning*. Int.. Med., J. Legal, 114, 6-14.

Egypt. J. Vet. Sci. Vol. 47, No. 2 (2015)

114

- Piette, M.H. and De Letter, E.A. (2006) Drowning: still a difficult autopsy diagnosis. *Forensic Sci. Int.*, 163, 1-9.
- Streble, H. and Kraute, D. (1978) Das Leben im Wassertropfen, Mikroflora und Mikrofauna des Süßwassers. Kosmes Gesellschaft der Naturfreunde Franckh' sche Verlagshandlung, Stuttgart.
- Stacy, N., Boylan, S. and Frankovich, T. (2014) Diatoms in cytologic specimens of aquatic animals – Part I – fecal samples. Vet. Clin. Pathol., 43, 123–124.
- Takeichi, T. and Kitamura, O. (2009) Detection of diatom in formalin-fixed tissue by proteinase K digestion. *Forensic Sci Int.*, **190** (1-3), 19-23.

(*Received* 15/11/2016; *accepted* 5/12/2016)

## اكتشاف غير متوقع للدياتوم في عينات باتولوجيه لانسجه أغشيه جنينيه نافقه في الابقار

**يوسف فوزى احمد** قسم النكاثر الحيواني والتلقيح الصناعي - المركز القومي للبحوث - القاهرة - مصر .

الهدف من هذه المقاله هو تسجيل وجود الدياتومات فى الاغشيه الجنينيه المجهضه فى الابقار. وهو ما لم يسجل مثل هذا الكشف سابقا واظهر الفحص الميكروسكوبى لانسجه الاغشيه الجنينيه لحالتي اجهاض متأخر وجود اشكال مختلفه من هذه الدياموتومات وذلك بعد الفحص باستخدام العديد من الصبغات المختلفه Hematoxylin and eosin, Gram, Gomori's methenamine –silver ( hematoxylin and eosin, Gram, Gomori's methenamine –silver د و الفحص باستخدام الميكروسكوب الضوئى ( hematoxylin and eosin, Gram, Gomori's methenamine كذلك و ما متخدام تقنية جديدة الكشف عن كذلك (phase contrast microscope ). وتم استخدام تقنية جديدة الكشف عن الدياتومات في الانسجه المحفوظه فى الفور مالين .تم تسجيل الاشكال والاسماء لهذه الدياتومات. الخلاصه يعتبر هذا التقرير أول اكتشاف من الدياتومات في أنسجة غشاء الجنين المجهض من مزر عة الألبان، ومصدرا للعدوى قد يكون من شرب المياه الملوثة، وبالرغم من عدم وجود مظاهر التهابات حول الدياتوم و الطحالب و علاقتها بالاجهاض فى الابقار فسوف تجرى در اسات اخرى لهذا الموضوع.

Egypt. J. Vet. Sci. Vol. 47, No. 2 (2015)