# THE ROLE OF INDIAN COSTUS AGAINST TOXICITY OF THERMALLY OXIDIZED PALM OIL IN ALBINO RATS

# Mofrih M Hegazy<sup>1</sup>, Osama M Abonama<sup>2</sup>, Asmaa S Mohammad<sup>3</sup>, Elsayed S Abouelnour<sup>4</sup>, Mohammad M Badr<sup>5</sup>, Ibrahim A Elhalfawy<sup>6</sup>

<sup>1</sup>Forensic Medicine and Clinical Toxicology Department, Faculty of Medicine, Menoufia University.

<sup>2</sup>Industrial Biotechnology Department, Genetic Engineering and Biotechnology Research Institute, Sadat City University,

<sup>3</sup> Pathology Department, Faculty of Medicine, Menoufia University, Egypt.

<sup>4</sup>Medical Biochemistry and Molecular Biology Department, Faculty of Medicine, Menoufia University.

<sup>5</sup>Biochemistry Department, Faculty of Pharmacy, Menoufia.

<sup>6</sup>Molecular Diagnostics and Therapeutics Department, Genetic Engineering and Biotechnology Research Institute, Sadat City University.

### **Corresponding author:**

#### Mofrih M. Hegazy

Assistant professor in Forensic Medicine and Clinical Toxicology Department, Faculty of Medicine, Menoufia University, Egypt.

E. mail: mofrihhegazy@yahoo.com

Mobile phone: 01012897290

#### **ABSTRACT**

Background: Indian Costus extract used as traditional herbal therapy for various diseases. Ingestion of thermally oxidized palm oil causes oxidative stress leading to multiple health problems such as hypertension, dyslipidemia, atherosclerosis, as well as kidneys and liver abnormality. Aim: To investigate the toxic effects of thermally oxidized palm oil on the liver, kidneys, heart and lung of Albino rats and to evaluate the role of Indian costus in improving these effects. Methods: Forty adult healthy male albino rats equally assigned into four groups and gavaged by a single daily dose for 45 days as follows group I (control group) gavaged by distilled water, group II gavaged by 80 mg/kg of Indian costus extract, group III gavaged by one-tenth LD50 of thermally oxidized palm oil (LD50 equal 18 gm/kg) and group IV gavaged as group III in addition to 80 mg/kg of Indian costus extract. Serum was collected for biochemical analyses for liver, kidney function tests, lipid profile, malondialdehyde (MDA) and total antioxidant capacity. Also, histological examination for livers, kidneys, heart, and lung from sacrificed rats of all groups were performed. Results: A significant increase in total cholesterol, triacylglycerol, low-density lipoprotein, alanine aminotransferase and aspartate aminotransferase in group III compared to group I but group IV had significantly lower levels of theses parameters than group III. The highest levels of MDA were in group III followed by group IV and the lowest levels were in group II. There was significant lower mean level of MDA in group IV than group III (7.31±0.60 vs 8.25±1.01; respectively). There were significant higher prevalence of steatosis, congestion, and hepatitis in the liver of group III than group IV (p=0.004, 0.014 and 0.012; respectively). Also, there was a significant higher prevalence of atheroma in the heart, moderate and severe interstitial inflammation, and granuloma around cholesterol crystal in the lung, cloudy swelling, and congestion in the kidneys of group III than group IV.

**Conclusion:** Thermally oxidized palm oil had a deleterious effect on liver, kidney, lung and heart ultrastructure, induces hyperlipidemia and oxidative stress. The extract of Indian costus had a potential protective effect against these effects.

Key words: Thermally oxidized palm oil; Indian costus; Liver; Kidney; Heart; Lung.

# **INTRODUCTION**

Palm oil is the most widely produced edible vegetable oil in the world. It is obtained from the reddish pulp of the fruit of the oil palm tree. It is naturally reddish in color due to its high content of betacarotene (**Nwalieji and Ojike, 2018**). Crude palm oil is the richest source of carotenoids. Also, palm oil is rich with saturated fatty acids as palmitic acid and contains small proportions of unsaturated fatty acids as oleic and linoleic acids (**Mukherjee and Mitra, 2009**).

In Egypt, palm oil is widely used in food industry as cheese making, bakery products and many industries (Chandrasekharan et al., 2000). Also, the use of thermally oxidized palm oil has been a usual practice in homes due to its economic advantages over other oils/fats and to increase its palatability (Ismail, 2005). Ingestion of thermally oxidized palm oil has been reported to cause various functional and structural alterations (Falade et al., 2015). These potentially toxic effects result from peroxidation of polysaturated fatty acids (Obeten et al., 2014).

Saussurea costus, synonymous as Saussurea lappa Clarke (Parmar et al., 2012) belong to the genus Asteraceae (Singh et al., 2017) and commonly known as Indian costus (Gwari et al., 2013) or Kuth root (Amara et al., 2017). It was used as a medicinal plant for the treatment ailments of various as asthma. inflammatory diseases, ulcer and stomach problems (Pandey et al., 2007). Moreover, costus has been mentioned in Prophet's medicine for treatment of many diseases (AL-Kattan, 2013) and was used in modern medicine (Amara et al., 2017).

The Saussurea (costus) is one of the antioxidant-rich medicinal plants (**Saleem et al., 2013**). The major components are sesquiterpene lactones such as costunolide and dehydrocostus lactone. It has various biological activities such as, antiinflammatory, immune-modulator, hypoglycemic, anti-hepatotoxic, hypolipidemic, antiparasitic, antiviral and anticancer activities (Zahara et al 2014; Amara et al 2017).

The present study was carried out to investigate the toxic effects of thermally oxidized palm oil on the liver, kidneys, heart and lung of Albino rats and to evaluate the role of Indian costus in improving these effects through biochemical and histological evaluation.

#### MATERIALS AND METHODS I: Materials:

• Raw Malaysian palm oil (2 L) was purchased from Integrated Suez Company for Oils. One portion was oxidized by subjecting it to heating in a stainless steel frypan for 20 min at 180 °C. (Falade et al (2015).

• The dry roots of Saussurea costus were purchased from local herbal market in Cairo. It is identified as Saussurea costus in faculty of pharmacy - Menoufia University

• Plant Processing and Extraction: The powder root of Costus afer (500 g) was soaked in 2500 ml of ethanol (70%) for 72 h. The extract was filtered using and Watman No. 1 filter paper subsequently concentrated at 45°C using a rotary evaporator and stored at 4°C (R) (Tonkiri et al 2015). Ethanolic extract of S. lappa was studied at a dose range of 50-200 mg/kg, for the acute and chronic inflammation induced in rats (Zahara et al **2014**). Aqueous extract at a dose 50 mg/kg body weight was tested in rats (Abd Eldaim et al 2019).

**II: Methods:** Forty adult healthy male albino rats weighing 125-150 gm body weight were included in this study from the 5th September to the 20th of October 2018. The rats were acclimatized for one week then they were randomly allocated into 4 groups, 10 animals in each group and was gavaged by; a single daily dose of distilled water in group (control group); Indian costus extract (therapeutic 80 mg/kg) in group II; a single daily dose of one-tenth LD50 (LD50 equal 18 gm/kg)

(**Bassan et al 2012**) of thermally oxidized palm oil in group III and a single daily dose of 80 mg/kg Indian costus extract and one-tenth LD50 (LD50 equal 18 gm/kg) of thermally oxidized palm oil in group IV. All animals received the above doses daily for 45 days. The study applied the double-blind technique for both the administrator of animal feed and materials and the investigators of biochemical and histopathological examinations.

# **Biochemical assessment**

On the forty-six day of the experiment, blood samples were collected from the orbital plexus of veins of all rats of the studied groups. Serum was separated by centrifugation at 3000 rpm for 15 min and was stored at -20 °C till the time of assay.

-Total lipids were measured by spectrophotometry using Reactivos GPL kid from Chemelex, Barcelona, Spain. (Young, 2001).

-Determination of Serum Total Cholesterol, triacylglycerols, high density lipoproteins were determined by enzymatic colorimetric test, using kits supplied by SPINREACT, Spain. LDLc was calculated according to the formula (**Rifai et al.**, **2006**).

-Lipid peroxide (Malondialdehyde) and total antioxidant capacity (TAC) were assessed by Colorimetric method (Biodiagnostic, Egypt) (**Ohkawa et al.**, **1979; koracevic et al., 2001).** 

-Assay of serum alanine aminotransferase (ALT) and serum aspartate aminotransferase (AST) was done using kinetic UV method, the concentration was calculated using  $\Delta$ absorbance/minute with factor which was 1746 at 37 °C (Henderson and Moss, 2001).

- Measurement of serum albumin was done using modified bromocresol green colorimetric method. The concentration was determined by measuring the absorbance at 630 nm and comparison with the absorbance of the standard solution (**Doumas et al., 1971**). - Assay of alkaline phosphatase enynzyme activity was done by spectrophotometry, kinetic assay using a kit from Biomed, Egypt (Scherwin, 2003).

- Urea was determined by Berthelot enzymatic colorimetric method. Using urease to hydrolyse urea into ammonia and carbon dioxid. The concentration was determined by measuring the absorbance at 572 nm (**Kaplan, 1984**).

- Creatinine was determined spectrophotometrically by the kinetic method (Diamond). The absorbance was read at 30 seconds and 2 minutes later. Creatinine concentration was calculated using standard concentration which is 2 mg/dl (Henry, 1974).

- B2 microglobulin were determinated by competitive chemiluminescence method using a kid provided from Diasorin, Italy using Liaison analyzer Italy (**Turbat– Herrera, 1994**).

- Creatine kinase (CK) was determined spectrophotometrically, kinetic assay, UV method using a kid from Biomed, Egypt (**Young, 2001**).

- Assay of serum lactate dehydrogenase (LDH) was determined spectrophotometrically, kinetic assay, using a kid from Biomed, Egypt. (**Pesce**, 1984)

# Histopathological evaluation:

Animal painless procedures were conducted with appropriate sedation to avoid pain and stress under general inhalation of ether anesthesia. Collected livers, kidneys, heart, and lung from sacrificed albino rats of all groups were prepared for histological examination by fixation in 10% formalin and kept in the fixative overnight. Then, they were dehydrated in an ascending grade of alcohol (70%, 80%, 95% and 100% ethanol for 1 h for each concentration). cleared in xylene and embedded in paraffin wax. Serial sections of 5 mm thickness were obtained using a rotatory microtome. The deparaffinized sections were stained routinely with hematoxylin and eosin reagent. Photomicrographs of the specimens were obtained using digital research photographic microscope (Ramos-Vara et al., 2017).

-Biopsy specimens from the 4 groups were collected then paraffin blocks were prepared and haematoxylin and eosin slides were evaluated by histopatholoical examination as follow:

Liver specimens were evaluated for:

1) <u>Congestion:</u> according to degree of venous and sinusoidal congestion, cases were evaluated into mild, moderate and severely congested.

2) <u>Steatosis:</u> was assessed by NAFLD activity Score (NAS) according to percent of hepatocytes containing fat droplets, cases were evaluated into :

S0:→< 5%

3) S1: Mild steatosis-- $\rightarrow$ 5-33% of hepatocytes

S2: Moderate steatosis--- $\rightarrow$ 34-66%

S3: Sever steatosis-- $\rightarrow$ > 66% (Kleiner et al., 2005).

4) <u>Hepatitis:</u> degree of activity and degree of liver cell injury (grading of hepatitis) were evaluated by using Ishak scoring system and cases were divided into mild, moderate and sever hepatitis (**Brunt**, **2000**).

<u>Kidney specimens were evaluated for:</u> Presence or absence of any pathologic abnormalities including cloudy swelling of tubules, congestion of renal vessels and thickening of renal vessels (close and phrase).

Heart specimens were evaluated for:

1-Degree of congestion of cardiac blood vessels

2- Presence or absence of atheroma changes in the wall of cardiac vasculature.

Lung specimens were evaluated for: Presence or absence of

1-Chronic interstitial inflammation:

graded according to its severity into mild, moderate and sever.

2-Granuloma around cholesterol crystals

The use of experimental animals was prospectively approved by the Ethical Committee, Faculty of Medicine, Menoufia University.

Statistical analysis:

Data was statistically analyzed by SPSS Version 20 software (SPSS, Chicago, IL, USA) on an IBM compatible computer. Mean, standard deviation (SD), number and percent were described. One way analysis of variance (ANOVA) test was applied for comparison between the studied groups regarding the quantitative variables followed by (LSD) post hoc test. P-value < 0.05 was considered А statistically significant.

### **RESULTS**

There were significant differences between the studied groups regarding the mean levels of all lipid profile parameters (p<0.001). The highest levels of lipid profile parameters were in group III followed by group IV and the lowest levels were in group II. Group IV had significant lower mean values of total lipid, cholesterol, TG and LDL than group III (p= 0.001, 0.018, <0.001, <0.001 and 0.013; respectively) while HDL levels were significantly higher in group IV than group III (p= 0.013) as shown in **Table 1** 

Lipid profile	Groups	Mean±SD	p-value
Total lipid	Group I	633.40±91.22	< 0.001
(mg/dl)	Group II	559.60±54.74	P1:0.023
_	Group III	957.00±36.06	P2:<0.001
	Group IV	872.30±34.57	P3:<0.001
	1		P4:<0.001
			P5:<0.001
			P6:0.001
Cholesterol	Group I	140.70±7.72	< 0.001
(mg/dl)	Group II	117.50±9.34	P1:0.018
_	Group III	244.60±38.85	P2:<0.001
	Group IV	200.10±8.12	P3:<0.001
	1		P4:<0.001
			P5:<0.001
			P6:<0.001
TG (mg/dl)	Group I	107.80±10.76	< 0.001
	Group II	87.20±7.32	P1:<0.001
	Group III	164.50±6.47	P2:<0.001
	Group IV	151.10±6.74	P3:<0.001
	1		P4:<0.001
			P5:<0.001
			P6:<0.001
HDL	Group I	56.60±4.40	< 0.001
	Group II	63.90±3.67	P1:0.003
	Group III	26.50±4.97	P2:<0.001
	Group IV	30.60±3.60	P3:<0.001
	1		P4:<0.001
			P5:<0.001
			P6:0.013
LDL (mg/dl)	Group I	105.90±11.95	< 0.001
	Group II	87.80±7.89	P1:0.003
	Group III	164.60±5.93	P2:<0.001
	Group IV	153.20±5.22	P3:<0.001
	1		P4:<0.001
			P5:<0.001
			P6:0.013

**Table** (1: Comparison between the studied groups regarding lipid profile.

P1: group I vs group II	P3: group I vs group IV	P5: group II vs group IV
P2: group I vs group III	P4: group II vs group III	P6: group III vs group IV

The studied groups had significant differences regarding the mean levels of MDA and TAC (p<0.001). The highest levels of MDA were in group III followed by group IV and the lowest levels were in group II. There was significant lower mean level of MDA in group IV than group III ( $7.31\pm0.60$  vs  $8.25\pm1.01$ , p6=0.008) On

the other hand, the highest levels of TAC were in group II followed by group I and the lowest levels were in group III. There was a significant higher mean level of TAC in group IV than group III ( $0.58\pm0.14$  vs  $0.42\pm0.11$ , p6=0.025) as shown in **Table 2**.

). Companson occu	0		
Variables	Groups	Mean±SD	p-value
MDA (mmol/L)	Group I	4.14±0.98	< 0.001
	Group II	2.56±0.89	P1:0.001
	Group III	8.25±1.01	P2:<0.001
	Group IV	7.31±0.60	P3:<0.001
	-		P4:<0.001
			P5:<0.001
			P6:0.008
TAC (mmol/L)	Group I	0.93±0.44	< 0.001
	Group II	$1.81\pm0.40$	P1:0.001
	Group III	0.42±0.11	P2:<0.001
	Group IV	0.58±0.14	P3:<0.001
	-		P4:<0.001
			P5:<0.001
			P6:0.023

Table (2): Comparison between the studied groups regarding MDA and TAC levels.

P1: group I vs group II	P3: group I vs group IV	P5: group II vs group IV
P2: group I vs group III	P4: group II vs group III	P6: group III vs group IV

All liver function tests (ALT, AST, albumin, and alkaline phosphatase) showed no significant difference between group I and group II (p1 > 0.05). There were significant higher mean levels of ALT and AST in group III and in group IV than group I (p2 and p3 = < 0.001). Also, there were significant lower mean levels of

ALT and AST in group IV than group III (p6=0.002 and <0.001; respectively). There were no significant differences in the mean levels of albumin or alkaline phosphatase between the studied groups (p=0.187 and 0.942; respectively) as shown in **Table 3** 

Comparison between the studied groups regarding liver function tests.				
Variables	Groups	Mean±SD	p-value	
ALT	Group I	29.10±7.23	< 0.001	
	Group II	25.40±6.04	P1:0.330	
	Group III	61.40±10.01	P2:<0.001	
	Group IV	51.50±7.01	P3:<0.001	
	_		P4:<0.001	
			P5:<0.001	
			P6:0.002	
AST	Group I	25.30±4.32	< 0.001	
	Group II	21.00±5.50	P1:0.102	
	Group III	57.30±5.03	P2:<0.001	
	Group IV	49.20±4.42	P3:<0.001	
	1		P4:<0.001	
			P5:<0.001	
			P6:<0.001	
Albumin	Group I	4.13±0.53	0.187	
	Group II	8.46±12.15	P1:0.116	
	Group III	3.21±0.53	P2:0.734	
	Group IV	3.35±0.42	P3:0.809	
	_		P4:0.058	
			P5:0.066	
			P6:0.915	
Alkaline	Group I	286.30±74.12	0.942	
phosphatase	Group II	307.30±72.70	P1:0.577	
	Group III	305.40±86.83	P2:0.612	
	Group IV	290.20±96.52	P3:0.729	
			P4:0.960	
			P5:0.821	
			P6:0.862	

 Table (3): Comparison between the studied groups regarding liver function tests.

P1: group I vs group II	P3: group I vs group IV	P5: group II vs group IV
P2: group I vs group III	P4: group II vs group III	P6: group III vs group IV

The studied groups had no significant differences in the mean levels of urea,

creatinine or B2 microglobulin (p=0.946, 0.806 and 0.823; respectively) as shown in **Table 4**.

). Com	Comparison between the studied groups regarding kidney function tests.					
Varia	ables	Groups	Mean± SD	p- value		
Urea		Group I	26.40±7.83	0.964		
		Group II	26.20±7.33	P1:0.948		
		Group III	28.90±6.49	P2:0.871		
		Group IV	25.90±5.93	P3:0.971		
		-		P4:0.820		
				P5:0.971		
				P6:0.788		
Creat	tinine	Group I	$0.60\pm0.18$	0.806		
		Group II	$0.62 \pm 0.20$	P1:0.817		
		Group III	0.64±0.20	P2:0.644		
		Group IV	0.62±0.19	P3:0.667		
		_		P4:0.817		
				P5:0.846		
				P6:0.966		
B2		Group I	1440.50±409.99	0.823		
micro	oglobulin	Group II	1329.20±364.01	P1:0.513		
		Group III	1333.10±425.88	P2:0.528		
		Group IV	1436.60 ±316.51	P3:0.974		
				P4:0.982		
				P5:0.483		
				P6:0.479		

**Table (4):** Comparison between the studied groups regarding kidney function tests.

The mean levels of CK-MB or LDH didn't significantly changed between the studied

groups (p=0.934 and 0.708; respectively) as shown in **Table 5** 

Table (5): Comparison between the studied	d groups regarding CKMB and LDH.
---	----------------------------------

Variables	Groups	Mean±SD	p- value
CKMB	Group I	14.40±4.22	0.934
	Group II	15.40±3.78	P1:0.604
	Group III	14.30±4.47	P2.0.959
	Group IV	14.60±4.67	P3:0.787
			P4:0.568
			P5:0.794
			P6:0.746
LDH	Group I	241.30±54.28	0.708
	Group II	215.10±47.40	P1:0.533
	Group III	235.40±125.50	P2:0.888
	Group IV	202.10±120.35	P3:0.299
	-		P4:0.629
			P5:0.685
			P6:0.369

**Table 6** showed a significant higher prevalence of steatosis, congestion, and hepatitis in the liver of group III than group IV (p=0.004, 0.014 and 0.012; respectively) photomicrograph (1a), (1b) and (1c). Cloudy swelling and congestion were significantly more prevalent in the kidneys of group III than group IV; photomicrograph (2a) and (2b) Also, there were significant higher prevalence of atheroma in the heart of group III than group IV (70% vs zero, p=0.003); photomicrograph (3a), (3b) and (3c). As regards histopathological changes in the

lung, group III showed a significant higher					
prevalence of moderate and severe					
interstitial inflammation and granuloma					
around cholesterol crystal than group IV					

(30%	and	60%	VS	10%	and	10%;
respect	tively)	, p=0	.006;	phot	omicro	ograph
(4a)			and			(4b).

**Table (6):** Comparison between group III and group IV regarding histopathological changes of the studied organs.

Histopathological changes	Group III	Group IV	$\chi^2$	p-value
	( <b>n=10</b> )	(n=10)		
	No (%)	No (%)		
Liver				
Steatosis:				
Negative	0	5 (50.0)	11.11	0.004
Mild	2 (20.0)	4 (40.0)		
moderate	8 (80.0)	1 (10.0)		
Congestion:				
Negative	0	6(60.0)	8.60	0.014
Mild	7 (70.0)	3 (30.0)		
moderate	3 (30.0)	1 (10.0)		
Hepatitis:			10.90	0.012
Negative	0	6 (60.0)		
Mild	1(10.0)	2 (30.0)		
moderate	3 (30.0)	1 (10.0)		
severe	6 (60.0)	1 (10.0)		
Heart				
No changes	0	5 (50.0)	14.00	0.003
Mild congestion	3 (30.0)	3 (30.0)		
Cholesterol crystal	0	2 (20.0)		
atheroma	7 (70.0)	0		
Lung				
No changes	0	5(50.0)	10.57	0.014
Mild interstitial infiltration	1(10.0)	3(30.0)		
Moderate interstitial	3(30.0)	1(10.0)		
infiltration+ granuloma around				
cholesterol crystals				
Severe interstitial infiltration+	6(60.0)	1(10.0)		
granuloma around cholesterol				
crystals				
Kidney	_			
No changes	0	6(60.0)	14.33	0.006
Mild congestion	0	2(20.0)		
Moderate congestion	2(20.0)	1(10.0)		
Marked congestion	3(30.0)	1(10.0)		
Cloudy swelling	5(50.0)	0		

P1: group I vs group II	P3: group I vs group IV	P5: group II vs group IV
P2: group I vs group III	P4: group II vs group	P6: group III vs group
	III	IV

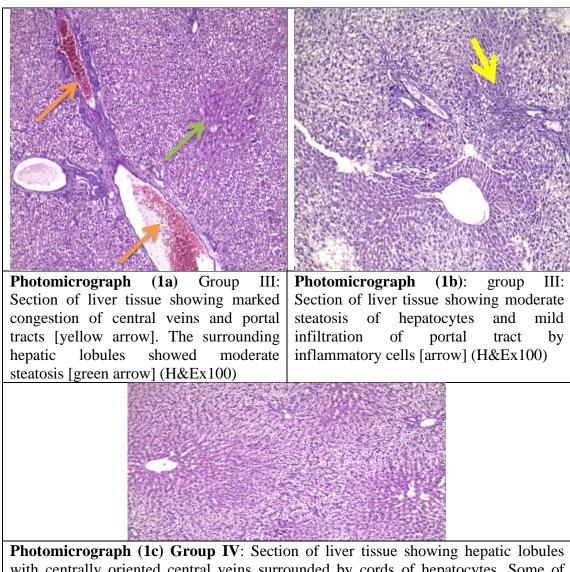

**Photomicrograph (1c) Group IV**: Section of liver tissue showing hepatic lobules with centrally oriented central veins surrounded by cords of hepatocytes. Some of hepatocytes showed cytoplasmic fat vacuoles (H&Ex40)

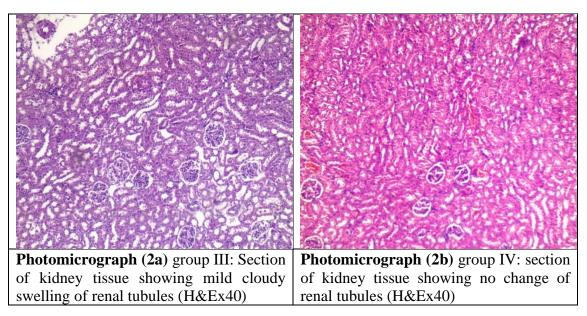

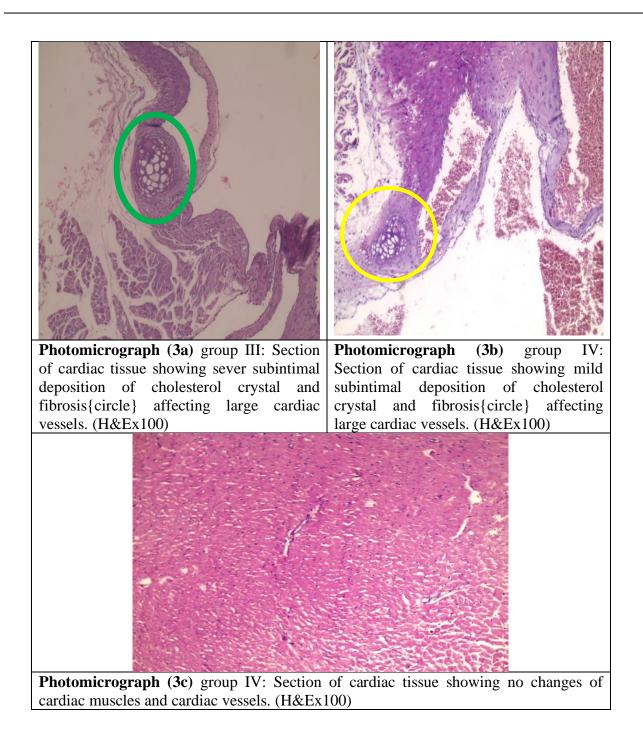

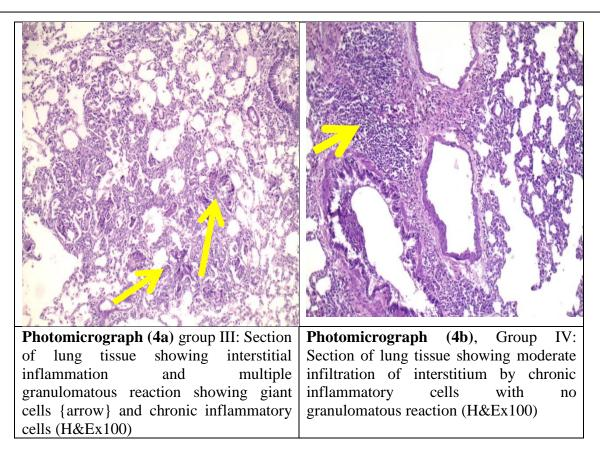

## **DISCUSSION**

The present study aimed to investigate the biochemical and pathological toxic effects of thermally oxidized palm oil on albino rats and the potential protective role of Indian Costus against these effects. The study revealed significant elevations of lipid profile indices with lowered levels of HDL in group III that was fed with thermally oxidized palm oil than the control group I. These parameters were significantly improved when Indian Costus was (given with thermally oxidized palm oil) given to the animals in group IV. In addition, the levels of cholesterol, TG, LDL and total lipid were significantly lowered in group II that was given with Indian Costus than group I. These findings might suggest the protective effects of Indian Costus against hyperlipidemia.

Previous studies had also documented that intake of heated palm oil increased low-density lipoprotein (LDL) and cholesterol levels (Jaarin et al., 2006; Falade et al., 2015). The decline in TAC, LDL, HDL and TG levels in Albino rats treated with Indian Costus in this study agreed with the findings of **Bavarva and Narasimhacharya (2008).** Also, the use of 20 mg/kg body weight of costunolide (hypolipidemic drug isolated from Costus speciosus) in diabetic rats, significantly decreased the plasma levels of total cholesterol, TG, and LDL (**Eliza et al., 2009).** The hypocholesterolemic effect of Costus speciosus rhizomes might be due to the presence of phytochemicals especially flavonoids and other phenolic compounds (**Jha et al., 2010**), which have been reported as scavengers of free radicals.

The significant elevation in Malondialdehyde (MDA) levels a marker for lipid peroxidation and lowered TAC antioxidant capacity)levels (total in thermally oxidized palm oil treated groups compared to the control group in our study may suggest that thermal oxidation of palm oil might increase free radical formation which is in agreement with a study of Adam et al. (2008). Moreover, increasing heating times was associated with a significant increase in the MDA content of the oil (in animal not in oil) due to the breakdown of peroxides to carbonyl and

aldehyde compounds such as malondialdehyde (Serjouie et al., 2010). Although lipid peroxidation may be prevented initially by antioxidants such as vitamin E in palm oil, but the repeated heating also destroys vitamin E content (Adam et al., 2007). Malondialdehyde causes endothelial (MDA) damage. vascular inflammation and cell membrane injury (Adam et al., 2009). MDA levels were significantly decreased when Indian (given with) added to Costus was thermally oxidized palm oil. A study conducted by Kotebagilu et al. (2014) that medicinal plants such reported as Costus speciosus have antioxidant potency and the ability to inhibit oxidation in red blood cells and microsomes due to its content of flavonoid and polyphenol.

Liver enzymes (ALT and AST) were significantly elevated in group III that was gavaged with thermally oxidized palm oil and these findings were associated with pathological changes in the liver such as steatosis, congestion and hepatitis. These results might be due to excessive storage of lipids in the liver that leads to liver damage. Our findings agreed with Falade et al. (2015) who revealed that there was a significant increase in the activities of ALT, AST of the thermally oxidized palm oil group when compared with the control. Chatuphonprasert et Moreover, al. (2019) found that, the hepatic tissues of mice that consumed reused palm oil for 36 weeks showed much more damage and the hepatocytes had become swollen with extensive fat droplet accumulation, degeneration, damage hepatocyte to sinusoid structure, and loss of hepatic architectural integrity.

Indian Costus improve both biochemical and the histopathological changes in the present study when indicated with thermally oxidized palm oil in group IV. Treatment of the hypercholesterolemic mice with aqueous extract of Indian Costus caused reduction in the activity of liver enzymes was reported by previous studies (Eliza et al., 2009; Saad et al., 2018).

Cloudy swelling of renal tubules with moderate to marked congestion was observed in the kidney with thermally oxidized palm oil in this study. This indicates that renal hypoxia could arise secondary to lipid peroxidation with subsequent atherosclerosis. These pathological changes weren't associated significant changes in with serum creatinine or B2 microglobulin levels; these effects might be changed with prolonged use. Similarly, Jaarin et al. (2016) found that the use of heated palm oil in rats causes tubular congestion and inflammation and these histological changes were not accompanied by an increase in serum creatinine level. Palm oil, being a mono-saturated oil may have less detrimental effects on the kidney compared to unsaturated fat or oil. In contrast, Ani et al. (2015) reported that the use of heated palm oil for 6 months increases serum creatinine levels in rabbit compared to the respective baseline readings and had detrimental nephrotoxic effects. The difference of these results from our results could be explained using rabbits and the more time of the study.

**Uboh et al. (2014),** reported that Costus afer leaves' juice on nitrocellular thinner nephrotoxicity in rats due to inhibition of lipid peroxidation and radical scavenging due to its phytoconstituents such as flavonoids, alkaloids, saponins, phenols, terpenoids, tannins, and cardiac glycosides and this might explain the ameliorated effect of Indian Costus on renal pathology in the present study.

The pathological changes of thermally oxidized palm oil in this study on the heart included congestion, cholesterol crystal and atheroma. Also, the cardiotoxic effect of thermally oxidized palm oil including vascular inflammation and dysfunction was revealed by **Ng et al. (2012).** These changes could be due to hyperlipidemia in addition to the oxidative stress. Therefore, the addition of Indian Cosuts in group IV improved the pathological changes induced by the oxidized palm oil. The vascular protective effects of antioxidants were demonstrated in several studies (**de Souza et al. 2010**), vascular inflammation (**Mukai and Sato 2011**) and improvement in endothelial function (**Widmer et al. 2013**).

These were no significant elevation in CK-MB or LHD enzymes that released from the damaged myocardium (**Penttilä** et al. 2000) in the present study. This might be explained by the instability of theses enzymes in plasma after their release from damaged tissues (**Al-Hadi et al. 2009**).

Interstitial pneumonitis with granuloma around cholesterol crystals were detected in lung pathology associated with thermally oxidized oil. Intra-alveolar cholesterol granulomas result from the accumulation of endogenous cholesterol esters in the alveolar and interstitial spaces with lymphocytic infiltrations and alveolar wall-thickening (**Zhang et al. 2016**).

### **CONCLUSION**

These findings suggest that thermally oxidized palm oil had a deleterious effect on liver, kidney, lung and heart ultrastructure, induces hyperlipidemia and oxidative stress. The aqueous extract of Indian costus had a potential protective effect against these effects.

# **RECOMMENDATION**

• Cooking with and/or consumption of repeatedly heated palm oil should be discouraged in our homes as this might have deleterious effects on human health.

• The aqueous extract of Indian Costus could be used as hypolipedemic and antioxidant therapeutics.

• More wide scales researches on the protective role of Indian Costus on the harmful effects of thermally oxidized palm oil for longer duration and using different doses were recommended.

## **REFERENCES**

- Abd Eldaim, M.A.; Tousson, E. ; El Sayed, I.E and Awd, W.M. (2019): Ameliorative effects of Saussurea lappa root aqueous extract against Ethephon-induced reproductive toxicity in male rats. Environmental Toxicology, 34:150–159.
- Adam, S.K.; Das, S. and Jaarin K. (2009): A detailed microscopic study of the changes in the aorta of experimental model of postmenopausal rats fed with repeatedly heated palm oil. Int. J. Exp. Pathol., 90: 321-327.
- Adam, S.K.; Sulaiman, N.A.; Mohamed, N. and Jaarin, K. (2008): Effects of repeatedly heated palm oil on serum lipid profile, lipid peroxidation and homocysteine levels in a postmenopausal rat model. McGill Journal of Medicine, 11 (2): 145–151.
- Adam, S.K.; Sulaiman, N.A. ; Mat Top, A.G. and Jaarin, K. (2007): Heating reduces vitamin E content in palm and soy oils. Malays J Biochem Mol Biol., 15 (2):76-79.
- AL-Kattan, M.O. (2013): Anti-bacterial effect of Indian costus and sea-qust and their water extracts on some pathogenic bacteria of the human respiratory system. Journal of Medicinal Plants Research, 7 (20):1418-1423
- Amara, U.; Mashwani, Z.R.; Khan, A.;
  Laraib, S.; Wali, R.; Sarwar, U.; et al (2017): Conservation Status and Therapeutic Potential of Saussurea lappa: An Overview. American Journal of Plant Sciences, 8: 602-614
- Ani, E.J.; Victor, U.; Daniel, N.U. and Osim, E.E. (2015): Effect of Chronic consumption of two forms on palm oil diet on serum electrolyte, creatinine and urea in rabbits. J. Appl. Pharmaceutical Sci., 5: 115-119.
- Bassan, A.; Fioravanzo, E.; Pavan, M. and Conto, A. (2012): Reports on toxicokinetics, toxicity and allergenicity data on substances to be

evaluated as acceptable previous cargoes for edible fats and oil. Supporting Publications: EN-274.

- Bavarva, J.H. and Narasimhacharya, A.V. (2008): Antihyperglycemic and hypolipidemic effects of Costus speciosus in alloxan induced diabetic rats. Phytother Res, 22 (5): 620–626.
- Brunt, E.M. (2000): Grading and staging the histopathlogical lesions of chronic hepatitis: The Knodell Histology activity Index and Beyond. Hepatology, 31 (1): 241-246.
- Chandrasekharan, N.; Sundram, K. and Basiron, Y. (2000): Changing nutritional and health perspectives on palm oil. Brunei International Medical Journal, 2: 417 – 427.
- Chatuphonprasert, W. ; Sriset, Y.; Jarukamjorn, K. (2019): Continuous Consumption of Reused Palm Oil Induced Hepatic Injury, Depletion of Glutathione Stores, and Modulation of Cytochrome P450 Profiles in Mice. Pol. J. Food Nutr. Sci., 69 (1): 53–61.
- de Souza, M.O.; Silva, M.; Silva, M.E.; Oliveira, R. de P. and Pedrosa, M.L. (2010): Diet Supplementation with Acai (Euterpe Oleracea Mart.) Pulp Improves Biomarkers of Oxidative Stress and the Serum Lipid Profile in Rats. Nutrition, 26 (7): 804–810.
- Doumas, B.; Watson, W. and Biggs, H. (1971): Albumin standard and the measurement of serum albumin with bromocresol green. Clin. Chim. Acta, 31: 87-96.
- Eliza, J.; Daisy, P.; Ignacimuthu, S. and Duraipandiyan, V. (2009): Normoglycemic and hypolipidemic effect of costunolide isolated from Costusspeciosus (Koen.)Sm. in streptozotocin-induced diabetic rat, Journal of Chemico-Biological Interactions, 179: 329–334.
- Falade, A.O.; Oboh, G.; Ademiluyi, A. and Odubanjo, O. (2015): Consumption of thermally oxidized palm oil diets alters biochemical indices in rats, Beni-Suef University

Journal of Basic and Applied Sciences, 151-154.

- Gwari, G.; Bhandari, U.; Andola, H.; Lohani, H. and Chauhan, N. (2013): Volatile constituents of Saussurea costus cultivated from Uttarakh and Himalayas, India. Pharmacogn Res., 5: 179-182.
- Henderson, A. and Moss, D. (2001): Enzymes, Tietz Fundamentals of Clinical Chemistry 5th Edition, In: Burtis, C.A., Ashwood, E.R. W.B. Saunders (eds), Philadelphia, USA.352.
- **Henry, R. J. (1974):** Clinical chemistry. Principals and technics. Harper and Row; 2<sup>nd</sup> edition. 525.
- **Ismail, R. (2005):** Palm oil and palm olein frying applications. Asia Pac J Clin Nutr, 14 (4): 414-419.
- Jaarin, K.; Norhayati, M.; Norzana, G.; Nor Aini, U. and Ima-Nirwana, S. (2006): Effects of vegetable oils on serum lipids and aorta of ovariectomized rats. Pakistan J Nutri., 5(1):19-29.
- Jha, M.K.; Alam, M.B.; Hossain, M.S. and Islam A. (2010): In vitro antioxidant and cytotoxic potential of Costus speciosus (Koen.) Smith rhizome. Int J Pharm Sci Res, 1 (10):138–144.
- Kaplan, A. (1984): Urea. Clin. Chem. The C.V.Mosby Co. St Louis. Toronto. Princeton.1257-1260.
- Kleiner, D.E.; Brunt, E.M.; Van Natta, M.; Behling, C.; Contos, M.J. and Cummings, O.W.; et al. (2005): Design and validation of a histological scoring system for nonalcoholic fatty liver disease; Hepatology, 41(6); 1313-1321.
- Koracevic, D.; Koracevic, G.;Djordjevic, V. and Andrejevic (2001): Method for the measurement of antioxidant activity in human fluids. J Clin Pathol, May, 54 (5):356-361.
- Kotebagilu, N., Palvai, V., and Urooj, A. (2014): Protective effect of selected medicinal plants against hydrogen

peroxide induced oxidative damage on biological substrate. International Journal of Medicinal Chemistry, Article ID 861084, 7 pages http://dx.doi.org/10.1155/2014/861084

- Mukai,Y. and Sato, S. (2009): Polyphenol-Containing Azuki Bean (Vigna Angularis) Seed Coats Attenuate Vascular Oxidative Stress and inflammation in sponaneously hypertensive rats. The Journal of nutritional Biochemistry, 22 (1): 16-21.
- Mukherjee, S and Mitra, A. (2009): Heath effects of palm oil. J Hum Ecol, 26 (3): 196-203.
- Ng, C.Y; Kamisah, Y.; Faizah, O.; Jubri, Z.; Qodriyah, H.S. and Jaarin K. (2012): Involvement of Inflammation and Adverse Vascular Remodelling in the Blood Pressure Raising Effect of Repeatedly Heated Palm Oil in Rats. International Journal of Vascular Medicine, Volume 2012, Article ID 404025, 10 pages http://dx.doi.org/10.1155/2012/404025
- Nwalieji, H.U. and Ojike, H.U. (2018): Characteristics of Small-Scale Palm Oil Production Enterprise in Anambra State. Journal of Agricultural Extension, 22(1): 22-34
- Obembe, A.O.; Owu, D.U.; Okwari, O.O.; Antai, A.B. and Osim, E.E. (2011): Intestinal Fluid and Glucose Transport in Wistar Rats following Chronic Consumption of Fresh or Oxidised Palm Oil Diet. International Scholarly Research Network ISRN Gastroenterology Volume 2011, Article ID 972838. 5 pages doi:10.5402/2011/972838
- Obeten, K.E.; Igiri1, A. O. and Mfem, C. C (2014): Studies on the Chronic Consumption of Thermo Oxidized Palm Oil on the Histomorphology of the Cerebellum in Mice. Journal of Biology, Agriculture and Healthcare, 4 (11): 102-105. Ohkawa, H.; Ohishi, N. and Yagi K.

(1979): Assay for lipid peroxides in

animal tissues by thiobarbituric acid reaction. Anal Biochem., 95(2): 351-358.

- Pandey, M.M.; Rastogi, S. and Rawat, A.K. (2007): Saussurea costus: botanical. chemical and of pharmacological review an ayurvedic medicinal plant. J Ethnopharmacol, 4; 110 (3): 379-390.
- Parmar, M.P.S.; Negi, L.S. and Ramola S (2012): Seeds Germination and Seedlings Analysis of Saussurea Costus Royle Ex Benth. In High and Low Altitudinal Villages of District Uttarkashi. Journal of Pharmacy, (2) 6: 25-30.
- Penttilä, I.; Penttilä, K. and Rantanen T. (2000): Laboratory diagnosis of patients with acute chest pain. Clin Chem Lab Med, 38 (3): 187–197.
- Pesce, A. (1984): Lactate Dehydrogenase. Kaplan, et al. Clin. Chem. The C.V. Mosby Co. St Louis. Toronto. Princeton, 1124–117, 428.
- Ramos-Vara, J., Wohlwend, A., Scheluning, W. and Kruithof K. (2017): Principles and Methods of Immunohistochemistry. Methods Mol Biol, 1641:115-128.
- Rifai, N.; Warnick, G.R. and Nauck, M. (2006): Evolution of methods for measurement of HDL-cholesterol: from ultracentrifugation to homogeneous assays. Clin Chem, 259 (3): 247-258.
- Saad, K.; Alkailani, H.; Mohamad, N.; Saeed, S. and Mohamed, F. (2018): Aqueous extract of Indian costus roots effects on a diet-induced hypercholesterolemia in murine model. Int. J. Adv. Res., 6 (7): 25-29.
- Saleem, T.S.; Lokanath, N.; Prasanthi, A. M.; Madhavi, M.; Mallika, G. and Vishnu, M.N. (2013): Aqueous extract of Saussurea lappa root ameliorate oxidative myocardial injury induced by isoproterenol in rats. J Adv Pharm Technol Res, 4(2): 94–100.
- Scherwin, J.E. (2003): Liver function. Clinical Chemistry: Theory, Analysis,

Correlation. 4<sup>th</sup> Ed., Kaplan LA, Pesce AJ and Kazmierczak SC., Mosby Inc. eds. St Louis USA. 492 and appendix.

- Serjouie, A.; Tan, C.; Mirhosseini, H. and Man Y (2010): Effect of vegetable-based oil blends on physicochemical properties of oils during deep-fat frying. American Journal of Food Technology, 5 (5), 310-323.
- Singh, R.; Chahal, K.K. and Singla N (2017): Chemical composition and pharmacological activities of Saussurea lappa: A review. Journal of Pharmacognosy and Phytochemistry, 6 (4): 1298-1308.
- Tonkiri, A.; Essien, E.B.; Akaninwor, J.O. and Ogbomade RS (2015): Protective Effect of Costus afer on Lipid Profile and Hepatic Damage in Ethanol - Induced Liver Cirrhosis in Rats. Int J Biochem Res, Rev 6: 53-61.
- **Turbat–Herrera, E.A. (1994).** B2 microglobulin and the kidney: An overview. Ultrastructural pathology, 18: 99 – 103.
- Uboh, F.E.; Saviour, U.; Eve, M. and Eyong, E.U. (2014): Effect of

costusafer Leaves' juice on nitrocellular thinner induced nephrotoxicity in rats. Res J of Environ Toxicol., 8 (1): 37–45.

- Widmer, R.J.; Freund, M.A.; Flammer, A.J.; Sexton, J.; Lennon, R.; Romani, A.; et al (2013): A Beneficial Effects of Polyphenol-Rich Olive Oil in Patients with Early Atherosclerosis. European Journal of Nutrition, 52 (3): 1223–1231.
- Young, D.S. (2001): Effect of diseases on clinical lab. Tests. 4<sup>th</sup> edition AACC press.
- Zahara, K.; Tabassum, S.; Sabir, S.; Arshad, M.; Qureshi, R.; Shoaib Amjad, M.; et al. (2014): A review of therapeutic potential of Saussurea lappa-An endangered plant from Himalaya Asian Pac J Trop Med, 7(1): 60-69.
- Zhang, M.; Tie, H.T.; Wang, C.L. and Wu, Q.C. (2016): Pulmonary interstitial cholesterol crystals associated with diffuse lung cysts in adult: a case report and literature review. J Cardiothorac Surg., 11: 11.

دور القسط الهندي ضد التأثير السام لزيت النخيل المؤكسد حراريا في الجرذان البيضاء

مفرح محمد حجازي<sup>1</sup>, أسامه محمد أبونعمه<sup>2</sup>, أسماء شمس الدين محمد<sup>3</sup>, السيد صابر أبو النور<sup>4</sup>, محمد محمد بدر<sup>5</sup>, إبراهيم عبده الحلفاوي<sup>6</sup>.

<sup>1</sup> قسم الطب الشرعي والسموم الإكلينيكية - كلية الطب- جامعة المنوفية, <sup>2</sup> قسم البيو تكنلوجيا الصناعية- جامعة مدينة السادات، <sup>3</sup>قسم الباثولوجي- كلية الطب- جامعة المنوفية, <sup>4</sup> قسم الكيمياء الحيوي- كلية الطب- جامعة المنوفية, <sup>5</sup> قسم الكيمياء الحيوية- كلية الصيدلة- جامعة المنوفية،<sup>6</sup> فسم المشخصات الجزيئية والعلاجيات-جامعة مدينة السادات.

مقدمة: مستخلص القسط الهندي يوصى به في الطب النبوى ويستخدم كعلاج عشبي تقليدي لمختلف الأمراض. إن تناول زيت النخيل المؤكسد حرارياً يسبب الإجهاد التأكسدي الذي يؤدي إلى مشاكل صحية متعددة مثل ارتفاع ضغط الدم، اختلال الدهون بالدم، تصلب الشرايين، وكذلك اختلال بالكلى والكبد.

الهدف من البحث: دراسة التأثيرات السامة لزيت النخيل المؤكسد حرارياً على الكبد والكلى والقلب والرئة لدى الجرذان البيضاء وتقييم دور القسط الهندي في تحسين هذه الأثار.

مواد وطرق البحث: تم تقسيم أربعين جرذا من ذكور الجرذان إلى أربع مجموعات (10 جرذان لكل منها) بطريقة عشوائية وتم إعطائها المواد محل الدراسة عن طريق الفم يومياً لمدة 45 يومًا. المجموعة الأولى (المجموعة الضابطة) تم إعطاؤها جرعة واحدة يوميًا من الماء المقطر، المجموعة الثانية: تم إعطاؤها جرعة واحدة يوميًا بتناول 80 ملجم / كجم من مستخلص القسط الهندي، المجموعة الثالثة: تم إعطاؤها جرعة واحدة يوميًا من زيت النخيل المؤكسد حراريًا (18 جم / كجم) والمجموعة الرابعة: تم إعطاؤها جرعة واحدة يوميًا من زيت النخيل المؤكسد إلى مستخلص القسط الهندي، المجموعة الرابعة: تم إعطاؤها جرعة واحدة يوميًا من عُشر 1050 من زيت النخيل المؤكسد حراريًا (18 جم / كجم) والمجموعة الرابعة: تم إعطاؤها جرعة واحدة يوميًا من خيت النخيل المؤكسد حراريًا بالإضافة إلى مستخلص القسط الهندي بنفس الجرعات السابقة. في نهاية البحث تم سحب عينات دم لقياس وظائف الكبد والكلى والإنزيمات القلبية ومستوى الدهون كما أخذت عينات من الكبد والكلى والقلب والرئة لفحص الأسجة.

النتائج: وجد زيادة كبيرة في الكوليسترول الكلي، ثلاثي الجلسرين، البروتين الدهني منخفض الكثافة، وكان هناك ايضا زيادة في الانزيمات الكبدية في المجموعة الثالثة مقارنة بالمجموعة الأولى ولكن المجموعة الرابعة كان لديها مستويات أقل بكثير وذو دلالة إحصائية من المجموعة الثالثة. وكانت أعلى مستويات المالوندالدهيد (-كان هناك انخاض كبير في متوسط مستوى MDA في المجموعة الرابعة وكانت أدى المستويات في المجموعة الثانية. كان هناك انخفاض كبير في متوسط مستوى MDA في المجموعة الرابعة من المجموعة الثانية وكانت أعلى مستويات في المجموعة المجموعة الثانية المحموعة الثالثة تليها المجموعة الرابعة وكانت أدى المستويات في المجموعة الثانية. كان هناك انخفاض كبير في متوسط مستوى MDA في المجموعة الرابعة من المجموعة الثالثة (7.3 ± 0.60 مقابل المجموعة الثالثة أكثر من المجموعة الرابعة وذات دلالة إحصائية من التنكس الدهني، احتقان والتهاب الكبد في كبير المجموعة الثالثة أكثر من المجموعة الرابعة (p = 0.000، 2004) و 0.010؛ على التوالي). أيضا، كان هناك ارتفاع كبير وذو دلالة إحصائية في نسبة تصلب الشرايين في القاب، والالتهاب الخلالي المعتدل والشديد وتورم حبيبي حول الكوليسترول البللورى في الرئة، واحتقان في الكليتين في المجموعة الثالثة أكثر من المجموعة الرابعة.

**الاستنتاجات والتوصيات**: لزيت النخيل المؤكسد حرارياً تأثير ضار على الكبد والكلى والرئة والقلب، ويؤدى إلى زيادة نسبة الدهون في الدم والإجهاد التأكسدي. وللقسط الهندي دور وقائي محتمل ضد هذه الأثار.