Original Article

Egyptian Veterinary Medical Society of Parasitology Journal



Prevalence and molecular identification of *Sarcocystis* spp. infecting water buffaloes (*Bubalus bubalis*) in Sharkia province, Egypt

Refaat Ras^{1,*}, Asmaa A. Gouda¹, Manar A. AbdelMageed², Hend M. El Damaty³, Reham G. A. Anter¹

ABSTRACT

¹Department of Parasitology, Faculty of Veterinary Medicine, Zagazig University, Zagazig, Egypt.
²Department of Pathology, Faculty of Veterinary Medicine, Zagazig University, 44511-Zagazig, Egypt.
³Section of Infectious Diseases, Department of Animal Medicine, Faculty of Veterinary Medicine, Zagazig University, 44511-Zagazig, Egypt.

*Corresponding author. Refaat Ras Tel.: +2 0100 46 80114. E-mail address: refat_atef2005@yahoo.com; refat@zu.edu.eg

Accepted: 15 January 2021

INTRODUCTION

Sarcocystis spp. is one of the most common protozoan foodborne parasites infecting both humans and many species of animals (Amairia et al., 2016). While, Sarcocystis spp. are intracellular cyst forming parasites, it requires two obligatory hosts; the asexual stages develop in an herbivorous

Sarcocystosis is regarded as one of the most important protozoal infections of buffaloes. This study was conducted to determine the prevalence of Sarcocystis spp. in water buffaloes (Bubalus bubalis) in slaughterhouses in Sharkia province, Egypt. In addition, effect of age and sex on the infection rates was reported. Therefore, Sarcocystis isolates were identified morphologically using macroscopic, microscopic and histopathological examinations, while molecular identification was carried out using amplification of 18S ribosomal subunit RNA (18S rRNA) by PCR and DNA sequencing. The current findings showed that the prevalence of Sarcocystis spp. in water buffaloes was 41.50%. Further, using both morphological and sequences analysis indicated that the isolates obtained from buffaloes were macroscopic S. fusiformis. This is the first morphological and genetic study of S. fusiformis in slaughtered buffaloes in Sharkia province which will provide useful information for monitoring and controlling of Sarcocystis infections.

Key words: Water buffaloes, *Sarcocystis fusiformis*, 18S rRNA, DNA sequencing, Sharkia, Egypt.

intermediate host and the sexual stages develop only in carnivorous definitive hosts (Bucca et al., 2011; El-Dakhly et al., 2011). Hence, more than one *Sarcocystis* spp. can infect one host (Mekibib et al., 2019). Therefore, water buffaloes (*Bubalus Bubalis*) are considered intermediate hosts

for four Sarcocystis species; S. fusiformis and S. buffalonis with cats as their definitive host and S. levinei to which dogs are the definitive host, and S. dubeyi whose the definitive host has not been identified yet (Hilali et al., 2011). Moreover, El-Refaii et al. (1995) suggested that S. fusiformis of buffaloes and S. cameli of camels can be experimentally transmitted to lambs. On the other hand, some Sarcocystis spp. are associated with significant economic losses as they cause decreased weight gain, anemia, low feeding performance, muscle weakness, low milk production, abortion, condemnation of infected carcasses or offal in slaughterhouses and mortality of intermediate hosts in severe cases (Hamidinejat et al., 2015; Ahmed et al., **2016**). Sarcocystosis is also represented as a common zoonotic parasitic disease as humans can be may infected by consuming undercooked infected meat with some Sarcocystis spp. (Metwally et al., 2014); such as Sarcocystis hominis and S. suihominis which cause human intestinal infections with digestive disorders as vomiting, diarrhea, nausea and abdominal pain (Yu, 1991; Oryan et al., 2011).

In Egypt, few reports of sarcocystosis were recorded in buffaloes in different provinces as reported by **Abu-Elwafa et al. (2015a)**

who detected S. buffalonis (8.72%) in Egyptian water buffaloes at Mansoura abattoirs, while El-Dakhly et al. (2011) found that overall prevalence of macroscopic S. fusiformis and microscopic S. levinei was 78.9% in Beni-Suef, Egypt. Furthermore, several global studies were carried out as Jehle et al. (2009) who reported 90% of water buffaloes infected with Sarcocystis spp. in Northern Vietnam. Light and electron microscopy can be used to differentiate between different Sarcocystis spp. based on morphological features as Sarcocystis has unique main characters that can guide to identify species including size and cyst wall ultrastructure, however, those methods are of limiting value, time consuming and, require high number of samples (More et al., 2011). Besides, those characters can be impaired by sarcocysts age, type of host cell and fixation methods (Faver, 2004). Therefore. molecular approaches seem to be an effective specific and sensitive tool for epidemiological analysis and detection of Sarcocystis spp. in the intermediate host (El-Kady et al., 2018). In addition, the 18S rRNA gene with hypervariable regions anticipated a valuable information of identification and description of distinct species, also in the same genus (Fischer and Odening, 1998). Although all

Sarcocystis spp. are host specific in livestock, however, sequences 18S rRNA gene of Sarcocystis derived from water buffaloes were nearly identical to S. hominis (0.1% difference), making the host specificity of certain Sarcocystis spp. of buffaloes controversial with reference to possible sources of human disease of that species (Yang et al., 2001b). Accordingly, reports elucidated the epidemiological and molecular data of Sarcocystis spp. in water buffaloes in Sharkia province are lacking as the majority of studies focused on sarcocystosis in cattle. Also, El-Bahy et al. (2019) claimed that too little attention paid to molecular genetic studies of S. fusiformis in Egypt. Thus, the goal of the current study was to provide the more recent data on the prevalence of Sarcocystis spp. in water buffaloes slaughtered at abattoirs in Sharkia province, Egypt. In addition, we described the morphological and histopathological features of the examined specimens and performed molecular identification of Sarcocystis spp. using 18S rRNA genes sequencing analysis.

MATERIALS AND METHODS Sample collection

The present work was conducted in Sharkia province slaughterhouses during the period between November, 2019 and October, 2020. A total number of 147 of slaughtered buffaloes were randomly examined from different abattoirs (Zagazig, Mina El-Kamah and Abou Hamad) in Sharkia province, Egypt. During normal routine postmortem meat inspection, oesophagus, tongue, heart and masseter muscles were examined. Tissue samples of those organs were sent the laboratory of Parasitology, Fac. Of Vet. Med., Zagazig Univ., Egypt for further macroscopic and microscopic investigations.

Macroscopic examination

Heart and oesophagus, tongue and masseter muscles were examined by the naked eye to detect macroscopic sarcocysts during normal post-mortem examinations at abattoirs (Mohamed et al., 2020).

Microscopic examination

Microscopic examinations were performed through muscle squash method (impression technique); where 1 gm of muscular tissue was sliced into small pieces of about 5 mm thick and pressed forcibly between two glass slides to detect microscopic *Sarcocystis* cysts. Then, slides were fixed with methanol and stained with Giemsa stain to observe bradyzoites using light microscopy at 400x (Hamidinejat et al., 2010).

Pepsin digestion method

Tissues were digested in acidic pepsin according to **Gareh et al. (2020)**. Muscular

tissue of 70 gm was homogenized and incubated with digestion solution of 1.5% HCL acid and 0.5% pepsin at 29 °C overnight. Then, digested liquid filtered, centrifuged at 1500 rpm for 10 min, pour off the supernatant. The sediment was stained with Giemsa stain and examined microscopically to detect bradyzoites.

Histopathological examination

Tissue specimens were fixed in 10% neutral buffered formalin for 48 hours then routinely processed for paraffin embedding and sectioned into 4-5 μ m thick sections. The sections were stained with hematoxylin and eosin (H&E) and examined microscopically (**Bancroft and Stevens, 1996**).

DNA isolation

Genomic DNA was isolated using QIAamp DNA Mini Kit (Qiagen, Germany) with modifications manufacturer's instructions. Briefly, 25 mg of the sample was incubated with 20 μ l of proteinase K and 180 μ l of ATL buffer at 56^oC overnight. After incubation, 200 μ l of AL buffer was added to the lysate, incubated for 10 min. at 72^oC, then 200 μ l of 100% ethanol was added to the lysate. The lysate was then transferred to silica column, and centrifuged. The sample was then washed and centrifuged following the manufacturer's recommendations. Nucleic acid was eluted with 100 μ l of elution buffer provided in the kit.

PCR amplification

18S ribosomal DNA genes were amplified according to protocol described by **Bahari et al. (2014)** and **Elmishmishy et al. (2018)** by using the primer pair Sar-F1 Forward (5'GCACTTGATGAATTCTGGCA3') and Sar-R1 Reverse

(5'CACCACCCATAGAATCAAG3').

PCR reactions were performed in a total volume of 25 μ l containing 1 μ l of each primer, 12.5 μ l Emerald Amp GTPCR master mix (Takara Bio Inc.), 6 μ l template DNA and 4.5 μ l nuclease free water. PCR cycles was as follows: 94 °C for 5 min as a hot start first step, followed by 35 cycles of 94 °C of 45 s, 1 min. at 55 °C, at 72 °C for 1 min, and final extension at 72 °C for 10 min. PCR amplicons were visualized on electrophoresis of 1.5% agarose gel.

Phylogenetic analysis

PCR amplicons were purified using QIAquick PCR extraction product kit (Qiagen, Valencia). Bigdye Terminator V3.1 cycle sequencing kit (Perkin-Elmer) was used for DNA sequence reaction with the aid of Applied Biosystems3130 genetic analyzer (HITACHI, Japan). BLAST was used to align and compare DNA sequences with GeneBank database of sequences (Altschul et al., 1990). The obtained data sequences were submitted into GenBank databases under accession number MW324480.

Phylogenetic analyses were constructed using maximum likelihood and neighbour joining method by MEGA6 software (**Tamura et al., 2013**).

Statistical analysis

Age and sex variables were analyzed with Chi-square (χ 2) test using IBM SPSS Statistics for Windows software version 21. *P*-values ≤ 0.05 were considered statistically significant.

RESULTS

Prevalence of *Sarcocystis* cysts in water buffaloes

The current study revealed that the overall prevalence of *Sarcocystis* spp. in naturally infected water buffaloes was 41.50%. Further, macroscopic sarcocysts were detected but no microscopic cysts were identified. Although oesophagus, tongue, heart and masseter muscles were examined during normal carcass inspection, the highest prevalence rates were recorded in oesophageal muscles 56 (91.80%) followed by tongue 5 (8.20%), while no cysts were detected in heart neither masseter muscles. The findings showed statistically significant difference (*P* values ≤ 0.05) between the infection rate among different age groups

where the old animals of more than two years had a higher infection rate (58.73%) than younger ones (28.57%) (**Table 1**). Results of the present study showed no significant relation (*P* values=0.636) between the sex and the infection rate; although males had higher percentage (42.86%) than females (38.78%) (**Table 2**).

Morphological and histological identification

Macroscopically, the examined eosophageal specimens showed several elongated, fusiform, opaque whitish sarcocysts resembling rice grains of variable sizes embedded in the muscular layer near the serosal surface (**Fig. 1A**).

Microscopically, the sarcocysts were fusiform-shaped measuring 2-3.5 x 1-1.5 mm with a thin cyst wall (5-10 µm) (Fig. **1B**). Eosinophilic thin villar protrusions were evident at some areas of the wall. The sarcocyst wall surrounded an amorphous eosinophilic ground substance among which metrocytes were observed. The ground substance extended eosinophilic septa dividing the sarcocyst into compartments full of banana shaped bradyzoites (Fig. 1C). The compartments were more crowded with bradyzoites at the periphery of the cyst and almost empty towards the center (Fig. 1D). The host muscular layer showed slight intermuscular edema and muscular degeneration represented by hyalinization with loss of striations in some areas. No inflammatory infiltrations were observed.

Molecular analyses

PCR analysis revealed that macrocysts samples showed DNA fragments of 600 bp on agarose electrophoresis gels. Genotype of sequence of 18S rRNA gene was identified by BLAST analysis through comparing with *Sarcocystis* DNA sequences in the GenBank showed that the present macroscopic isolate sequences related to *S. fusiformis* reference sequences. The percent identity with previous Egyptian *S. fusiformis* strains published data of both accession numbers KR186121 and KR186123 were 99.8%. However, nucleotide homology reached 99.8% with Chinese strain (accession number AF176927). Whilst, identity percent of current isolate was 96% with previous identified Egyptian *S. buffalonis* isolate (accession number KU247901 and KU247903). Also, identity of our sequence with *S. hirsuta* reached 95.8% with a study submitted under accession number KT901160.

Phylogenetic analysis revealed that the identified sequence in the current study was closely related and clustered to previously reported data of *S. fusiformis* isolates as well as related somewhat to other clades with other *Sarcocystis* spp. as *S. buffalonis* and *S. hirsuta* (**Fig. 2**).

 Table 1: Rate of infections among age groups

Age groups	No. examined animals	No. infected animals	%
< 2.5 years	84	24	28.57
\geq 2.5 years	63	37	58.73
Total	147	61	41.50

Table 2: Rate of infections related to sex.

Sex	No. examined animals	No. infected animals	%
Males	98	42	42.86
Females	49	19	38.78
Total	147	61	41.50

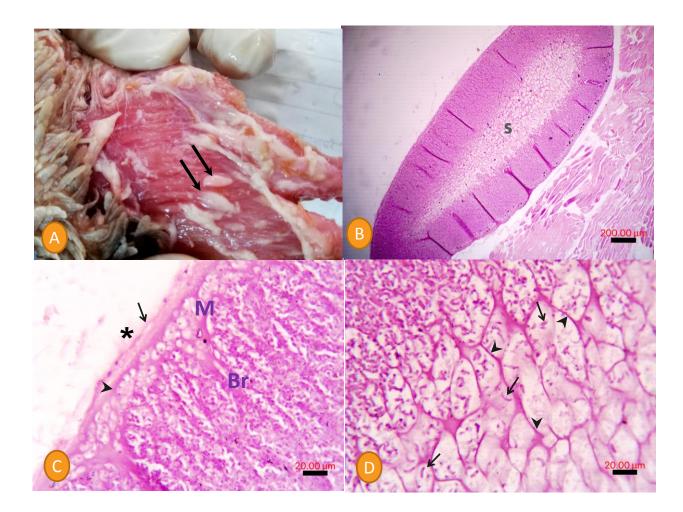

Fig. 1: Macroscopic S. fusiformis cysts in oesophagus of an infected buffalo

A) Macroscopic appearance of *S. fusiformis* in the eosophageal wall. The sarcocysts are elongated, fusiform, opaque whitish in color resembling rice grains and located near the serosal surface of the eosophagus (black arrows). **B-D**) Photomicrographs of a subserosal macroscopic cyst in the wall of the eosophagus. **B**) A longitudinal section of a sarcocyst (S) measuring 3 x 1 mm aligned along the longitudinal axis of the muscular layer which shows slight edema and degeneration. bar=200 μ m C) The wall of the sarcocyst (arrow) is about 5-10 μ m thick with villar protrusions evident at some areas of the wall (asterisk), enclosing a layer of eosinophilic ground substance (arrow head) containing metrocytes (M) and sending septa separating the sarcocyst into compartments containing bradyzoites (Br). bar=20 μ m D) A higher magnification of the center of the sarcocyst showing the septal division (arrow heads) of the cyst into compartments containing banana shaped bradyzoites (arrows). bar=20 μ m

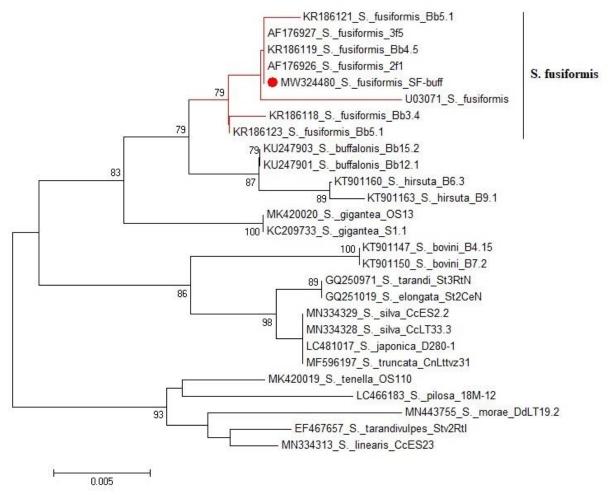

Fig. 2: Phylogenetic tree showing the relationship of the *S. fusiformis* sequences resulting from the present study (red circle), and other *Sarcocystis* spp., based on analysis of a partial sequence of the 18S rRNA gene and inferred by the maximum likelihood (ML) method.

DISCUSSION

Sarcocystosis is an intracellular protozoan disease caused by different Sarcocystis spp. which induce nervous disorders, abortion significant economic losses with and mortality of severe infected host animals (Sun et al., 2021). The current study highlighted the morphology and prevalence of Sarcocystis spp. infecting water buffaloes as well as associated risk factors. To the authors' knowledge, this is the first molecular identification of Sarcocystis spp. isolated from tissues of slaughtered water buffaloes in Sharkia province using 18S rRNA genes sequencing and phylogenetic analysis. Although only one molecular identification of Sarcocystis spp. in water buffaloes using PCR-RFLP, was conducted by Abd-ElRahman (2014) in Sharkia province but this previous study didn't take account of DNA sequencing and phylogenetic approaches.

In the present study, examination of muscular tissues of water buffaloes showed that the prevalence of macroscopic *S*. *fusiformis* was 41.50%. These results were lower than those published in Egypt by Ghaffar et al. (1978); Abu-Elwafa et al. (2015b); El-Bahy et al. (2019) and El Shanawany et al. (2019) who found that the infection rate of water buffaloes with *S*.

fusiformis was 100%, 58.72%, 85.96% and 74% respectively. However, the results observed in this investigation were far higher than those observed by **Khalifa et al. (2008); El-Dakhly et al. (2011)** and **Ahmed et al. (2016)** who reported 28%, 6.9% and 8.33% of water buffaloes infected with *S. fusiformis* respectively. *S. fusiformis* was recorded in water buffaloes of other countries; including Vietnam where **Huong** (**1999**) recorded a prevalence of 41%, Iraq where **Latif et al. (1999**) reported a prevalence of 15.6% and Andhra Pradesh India where the infection rate reached 22.62% (**JyothiSree et al., 2017**).

We postulate that high prevalence of macroscopic *S. fusiformis* with no identified microscopic forms in our results might be explained as regular contact between abundance of infected cats (definitive hosts) with *S. fusiformis* and water buffaloes. Those infected cats can shed many *Sarcocystis fusiformis* sporocysts in their faces and contaminating environment, feed, water as well as pastures which represented a main source of infection for intermediate hosts as buffaloes to harbour macroscopic sarcocysts (**El-Dakhly et al., 2011**). Further, our interpretation supported by **Oryan et al.** (2010) who detected only microscopic

Sarcocystis spp. with no *Sarcocystis* fusiformis in the examined buffaloes which explained by high abundance of dogs than cats in that study region which play an important role in transmission of such form of Sarcocystis. In addition, the inconsistency between the prevalence rates could be also attributed to other factors as viability of Sarcocystis sporocysts for long time under incompatible environmental conditions. suitable climatic conditions needed for survival of sporocysts as well as diagnostic methods in terms of sensitivity and specificity (Anvari et al., 2020).

With regard to location of macroscopic cysts among different organs, Sarcocystis spp. mainly infect muscular tissues as the oesophagus, tongue, heart as well as other types of muscles (Gareh et al., 2020). Our study indicated that the oesophagus was the most infected site followed by tongue which was consistent with JyothiSree et al. (2017) and El-Bahy et al. (2019). Also, these results further accords with obtained data by Huong (1999); Latif et al., (1999); Abu-Elwafa et al. (2015b) and Ardalan (2020) who found a high prevalence rate in oesophagus. In the present study no Sarcocystis cysts were detected in heart muscles which corresponded to those observed in earlier studies by Ahmed et al. (2016). Whereas for *S. levinei* and *S. dubeyi* the most infected muscular tissues were masseter muscles of water buffaloes (Oryan et al., 2010). In accordance with the current investigation, previous studies demonstrated that oesophagus and tongue were the most common organs to be infected with *S. fusiformis*. Meanwhile, El-Dakhly et al. (2011) reported that distribution of *Sarocystis* cysts among affected organs of buffaloes didn't follow a particular pattern.

Concerning to the effect of age on the prevalence rate of S. fusiformis, our data revealed that older buffaloes of more than two years were more likely to be infected than younger ones. Furthermore, this study confirmed that old age was statistically associated with high S. fuisformis infection rate in water buffaloes. These results were in agreement with previous observations by Huong (1999) and Ibrahim et al. (2018) which showed high prevalence of sarcocystosis in old animals and El-Bahy et al. (2019) who reported that infection rate of Sarcocystis fusiformis was higher in animals older than 5 years (92.28%) than in animals 3 - 5 years old (29.32%). This correlation may be explained in part as old age animals were more presumably to prolonged exposure to sporocysts infections as well as macroscopic cysts required more time to be

visible in muscles (Abu-Elwafa et al., 2015b; Ahmed et al., 2016).

The current study found that there was no statistical correlation between sex and the infection rate with S. fusiformis in water buffaloes but marginally higher prevalence was recorded in males (42.86%) than females (38.78%). These findings seemed to be consistent with other observations obtained by Orvan et al., (2010) and Ghorbanpoor et al. (2007). This finding is contrary to previous studies which have suggested that the percentage of infected males was lower than the infected females (Ahmed et al., 2016; Ibrahim et al., 2018; El Shanawany et al., 2019). Other possible explanations of those studies where female animals had higher infection rates than males can be the subjection of females to stress factors such as pregnancy and lactation which supersede the immune system (Ibrahim et al., 2018).

Regarding to morphometric characters of the identified the macroscopic *S. fusiformis* isolated from esophageal muscles, our results have nearly similar pattern of findings reported by **El-Dakhly et al.** (2011); JyothiSree et al., (2017) and **Ibrahim et al.** (2018). The current histopathological findings were in line with those previous studies done by **El-Dakhly et**

al. (2011) who recorded thick cyst wall 2.6 -14.5 µm; while, El-Seify et al. (2014) and Abu-Elwafa et al. (2015b) who reported a size of thin cyst wall of S. fusiformis measured 1-3 µm. Thus far based on macroscopical and histopathological features of previous studies affirmed our findings in terms of S. fusiformis. However, morphological histopathological and findings may be somewhat limited by maturation and age of Sarcocystis cyst as mature sarcocysts were either with thick wall of outer protrusions or thin cyst wall with short protrusions which the differentiation between species related to the mature cysts as young cysts was so far similar (Böttner et al., 1987; Fayer, 2004; Morsy et al., 2018). Thus, those data needed to be interpreted carefully as it was difficult to identify and distinguish Sarcocystis spp. based on to morphological and histopathological findings (Dubey et al., 2014; Hamidinejat et al., 2015). In consequence, molecular approaches were widely used to substantiate the obtained morphology data as well as data of gene sequencing was valuable to delineate if morphologically indiscernible sarcocysts that infect single or several intermediate hosts belongs to same or distinct species (Kia 2011; Gjerde, 2013). et al.,

In the present study, we utilized 18S rRNA gene to identify *Sarcocystis* spp. due to the 18S rRNA gene variable regions considered a relevant genetic target to discern between closely related *Sarcocystis* spp. (Holmdahl et al., 1999; Yang et al., 2002). According to those gene sequence data assembled with morphological criteria analysis, we could infer that the tested isolates collected from water buffaloes belongs to *S. fusiformis*.

The phylogenetic analyses conducted in this study showed a close evolutionary relationship between current S. fusiformis isolate with Egyptian S. fusiformis isolate (accession number KR186121) (Gjerde et Chinese isolate (accession al., 2015), number AF176927) (Yang et al., 2001a) which represented by 99.8 % sequence similarity with only one substitution nucleotide and 100% query coverage. However, (El-Seify et al., 2014) in Egypt; suggested high genetic variability of 18S rRNA gene within different isolates of the same Sarcocystis spp. regarding to geographic distribution. While our present Egyptian S. fusiformis differed from those previously recorded by (El-Seify et al., 2014) in Egypt and (Holmdahl et al., 1994) in Sweden by 3% and 1% respectively in terms of nucleotide sequences. Therefore;

we assumed that high genetic variations within the same species were not related to geographical locations but with a small sample size, however, these findings might be questionable. Although the definitive host of S. fusiformis, S. buffalonis (parasites of water buffaloes) and S. hirsuta (Parasite of cattle) are feline origin, our phylogenetic tree analysis showed that the current S. fusiformis isolate was far relatedness to Egyptian S. buffalonis isolate (accession number KU247901) (Gjerde et al., 2016) and Sarcocystis hirsuta (accession number KT901160) in New Zealand (Gjerde, 2016): whereas our study isolate demonstrated about 96% sequence identity with those two previously sequenced isolates. Hence. (Hamidinejat et al., 2015) and (Morsy et al., 2018) reported that the 18S rRNA gene sequence exhibit variable genotypic behaviors as well as high variable regions triggering assorted multiple copies of this gene which amplified from diverse merozoites in the Sarcocystis cysts. A further study with more focus on ultrastructural and molecular investigations at level of definitive and intermediate hosts therefore is needed to exemplify resemblance and differences of Sarcocystis spp. as well as host range and variations in host specificity in Egypt.

CONCLUSION

The results of the current study indicated macroscopic *S. fusiformis* was common in slaughtered water buffaloes in Sharkia province, Egypt employing structural and genetic data analysis. Those combined results provide an ongoing framework to understand the biology of *Sarcocystis* spp., transmission dynamics, and parasite identification which are necessary for controlling and prevention strategies.

REFERENCES

Abd-ElRahmanMMI(2014):Immunomolecularstudiesonbuffaloe'sSarcocystisspeciesatSharkiaprovince.Zagazig, M.V.Sc.Thesis.Fac.Vet.Med.,Zagazig Univ.Egypt.

Abu-Elwafa S, Abbas I and Al-Araby M (2015a): Ultrastructure of *Sarcocystis buffalonis* (Huong et al., 1997) infecting water buffaloes (*Bubalus bubalis*) from Egypt. International Journal of Advanced Research, 3: 452-457.

Abu-Elwafa SA, Al-Araby MA and Abbas IEA (2015b): *Sarcocystis fusiformis* (Railliet, 1897) infecting water buffaloes (*Bubalus bubalis*) in Dakahlia Province, Egypt. International Journal of Advanced Research 3: 116-120. Ahmed AM, Elshraway NT and Youssef AI (2016): Survey on *Sarcocystis* in bovine carcasses slaughtered at the municipal abattoir of El-Kharga, Egypt. Vet World, 9: 1461-1465.

Altschul SF, Gish W, Miller W, Myers EW and Lipman DJ (1990): Basic local alignment search tool. Journal of Molecular Biology, 215: 403-410.

Amairia S, Amdouni Y, Rjeibi MR, Rouatbi M, Awadi S and Gharbi M (2016): First molecular detection and characterization of *Sarcocystis* species in slaughtered cattle in North-West Tunisia. Meat science, 122: 55-59.

Anvari D, Narouei E, Hosseini M, Narouei MR, Daryani A, Shariatzadeh SA, Pagheh AS, Gholami S, Sarvi S, Sargazi D, Saberi R, Hosseini SA and Siyadatpanah A (2020): Sarcocystosis in ruminants of Iran, as Neglected Food-Borne Disease: A systematic review and metaanalysis. Acta parasitologica, 65: 555-568.

Ardalan NM (2020): The light microscopy and ultrastructural characteristics of *Sarcocystis fusiformis* infecting buffaloes in Iraq. Journal of the Egyptian Society of Parasitology, 50: 235-241.

Bahari P, Salehi M, Seyedabadi M and Mohammadi A (2014): Molecular identification of macroscopic and microscopic cysts of *Sarcocystis* in sheep in North Khorasan Province, Iran. Int J Mol Cell Med, 3: 51-56.

Bancroft JD and Stevens A (1996): Histopathology Theory and Practice of Histological Techniques.: 4th ed. Edinburgh: Churchill Livingstone.

Böttner A, Charleston WAG and Hopcroft D (1987): The structure and identity of macroscopically visible *Sarcocystis* cysts in cattle. Veterinary parasitology, 24: 35-45.

Bucca M, Brianti E, Giuffrida A, Ziino G, Cicciari S and Panebianco A (2011): Prevalence and distribution of *Sarcocystis* spp. cysts in several muscles of cattle slaughtered in Sicily, Southern Italy. Food Control, 22: 105-108.

Dubey JP, Fayer R, Rosenthal BM, Calero-Bernal R and Uggla A (2014): Identity of *Sarcocystis* species of the water buffalo (*Bubalus bubalis*) and cattle (*Bos taurus*) and the suppression of *Sarcocystis sinensis* as a nomen nudum. Veterinary parasitology, 205: 1-6.

El-Bahy N, El-Bagory A, AbouLaila M, Elkhatam A and Mady H (2019): Prevalence of *Sarcocystis fusiformis* and hydatid cyst among different ruminants at Menofia Governorate, Egypt. Journal of Current Veterinary Research, 1: 1-10. **El-Dakhly KM, El-Nesr KA, El-Nahass el S, Hirata A, Sakai H and Yanai T (2011):** Prevalence and distribution patterns of *Sarcocystis* spp. in buffaloes in Beni-Suef, Egypt. Tropical animal health and production, 43: 1549-1554.

El-Kady AM, Hussein NM and Hassan AA (2018): First molecular characterization of *Sarcocystis* spp. in cattle in Qena Governorate, Upper Egypt. Journal of parasitic diseases : official organ of the Indian Society for Parasitology, 42: 114-121.

El-Refaii AH, Mossalam I, Mousa WM and Wahba AA (1995): Studies on sarcocystosis among some farm animals. I-Host Specificity. Egypt. J. Agric. Res., 73: 823-831.

El-Seify M, El-Morsey A, Hilali M, Zayed A, El-Dakhly K, Haridy M, Sakai H and Yanai T (2014): Molecular characterization of *Sarcocytis fusiformis* and *Sarcocystis buffalonis* infecting water buffaloes (*Bubalus bubalis*) from Egypt. American Journal of Animal and Veterinary Sciences, 9: 95-104.

El Shanawany EE, Nassar SA and Ata EB (2019): Detection of humoral and cellular immune responses in buffaloes naturally infected with sarcocystosis with risk factor assessment. Acta Veterinaria, 69: 275-289.

Elmishmishy B, Al-Araby M, Abbas I and Abu-Elwafa S (2018): Genetic variability within isolates of *Sarcocystis* species infecting sheep from Egypt. Veterinary parasitology, regional studies and reports, 13: 193-197.

Fayer R (2004): *Sarcocystis* spp. in human infections. Clinical microbiology reviews, 17: 894-902.

Fischer S and Odening K (1998): Characterization of bovine *Sarcocystis* species by analysis of their 18S ribosomal DNA sequences. The Journal of parasitology, 84: 50-54.

Gareh A, Soliman M, Saleh AA, El-Gohary FA, El-Sherbiny HMM, Mohamed RH and Elmahallawy EK (2020): Epidemiological and histopathological investigation of *Sarcocystis* spp. in slaughtered dromedary camels (*Camelus dromedarius*) in Egypt. Veterinary sciences, 7: 162.

Ghaffar FA, Hilali M and Scholtyseck E (**1978**): Ultrastructural study of *Sarcocystis fusiformis* (Railliet, 1897) infecting the Indian water buffalo (*Bubalus bubalis*) of Egypt. Tropenmedizin und Parasitologie, 29: 289-294.

Ghorbanpoor M, Hamidinejat H, NabaviL, Khadjeh GH and Razi Jalali M(2007): Evaluation of an ELISA for the

diagnosis of sarcocystosis in water buffaloes. Bulletin of the Veterinary Institute in Pulawy, 51: 229-231.

Gjerde B (2013): Phylogenetic relationships among *Sarcocystis* species in cervids, cattle and sheep inferred from the mitochondrial cytochrome c oxidase subunit I gene. International journal for parasitology, 43: 579-591.

Gjerde B (2016): Molecular characterisation of *Sarcocystis bovifelis*, *Sarcocystis bovini* n. sp., *Sarcocystis hirsuta* and *Sarcocystis cruzi* from cattle (*Bos taurus*) and *Sarcocystis sinensis* from water buffaloes (*Bubalus bubalis*). Parasitology research, 115: 1473-1492.

Gjerde B, Hilali M and Abbas IE (2016): Molecular differentiation of *Sarcocystis buffalonis* and *Sarcocystis levinei* in water buffaloes (*Bubalus bubalis*) from *Sarcocystis hirsuta* and *Sarcocystis cruzi* in cattle (*Bos taurus*). Parasitology research, 115: 2459-2471.

Gjerde B, Hilali M and Mawgood SA (2015): Molecular characterisation of three regions of the nuclear ribosomal DNA unit and the mitochondrial cox1 gene of *Sarcocystis fusiformis* from water buffaloes (*Bubalus bubalis*) in Egypt. Parasitology research, 114: 3401-3413.

Hamidinejat H, Razi Jalali MH, Gharibi D and Molayan PH (2015): Detection of *Sarcocystis* spp. in cattle (*Bos taurus*) and water buffaloes (*Bubalus bubalis*) in Iran by PCR-RFLP. Journal of parasitic diseases : official organ of the Indian Society for Parasitology, 39: 658-662.

Hamidinejat H, Razi Jalali MH and Nabavi L (2010): Survey on *Sarcocystis* infection in slaughtered cattle in south-west of Iran, emphasized on evaluation of muscle squash in comparison with digestion method. J Animal Vet Advances, 9: 1724-1726.

Hilali M, El-Seify M, Zayed A, El-Morsey A and Dubey JP (2011): *Sarcocystis dubeyi* (Huong and Uggla, 1999) infection in water buffaloes (*Bubalus bubalis*) from Egypt. The Journal of parasitology, 97: 527-528.

Holmdahl OJM, Mattsson JG, Uggla A and Johansson KE (1994): The phylogeny of *Neospora caninum* and *Toxoplasma gondii* based on ribosomal RNA sequences. FEMS Microbiology Letters, 119: 187-192.

Holmdahl OJM, Morrison DA, Ellis JT and Huong LTT (1999): Evolution of ruminant *Sarcocystis* (Sporozoa) parasites based on small subunit rDNA sequences. Molecular Phylogenetics and Evolution, 11: 27-37. **Huong LTT (1999):** Prevalence of *Sarcocystis* spp. in water buffaloes in Vietnam. Veterinary parasitology, 86: 33-39.

Ibrahim HM, El Sabagh R, Wahba AA and Abd El Rahman EA (2018): The incidence of *Sarcocystis* in slaughtered food animals. Benha Veterinary Medical Journal, 35: 106-122.

Jehle C, Dinkel A, Sander A, Morent M, Romig T, Luc PV, De TV, Thai VV and Mackenstedt U (2009): Diagnosis of *Sarcocystis* spp. in cattle (*Bos taurus*) and water buffalo (*Bubalus bubalis*) in Northern Vietnam. Veterinary parasitology, 166: 314-320.

JyothiSree C, Venu R, Samatha V, Malakondaiah P and Rayulu VC (2017): Prevalence and microscopic studies of *Sarcocystis* infection in naturally infected water buffaloes (*Bubalus bubalis*) of Andhra Pradesh. Journal of Parasitic Diseases, 41: 476-482.

Khalifa RM, El-Nadi NA, Sayed FG and Omran EK (2008): Comparative morphological studies on three *Sarcocystis* species in Sohag, Egypt. Journal of the Egyptian Society of Parasitology, 38: 599-608.

Kia EB, Mirhendi H, Rezaeian M, Zahabiun F and Sharbatkhori M (2011): First molecular identification of *Sarcocystis miescheriana* (Protozoa, Apicomplexa) from wild boar (*Sus scrofa*) in Iran. Experimental parasitology, 127: 724-726.

Latif BMA, Al-Delemi JK, Mohammed BS, Al-Bayati SM and Al-Amiry AM (1999): Prevalence of *Sarcocystis* spp. in meat-producing animals in Iraq. Veterinary parasitology, 84: 85-90.

Mekibib B, Abdisa D, Denbarga Y and Abebe R (2019): Muscular *Sarcocystis* infection in ruminants slaughtered at Municipality abattoir and selected Hotels in Hawassa city, southern Ethiopia: Prevalence and associated risk factors. Veterinary parasitology, regional studies and reports, 18: 100333.

Metwally AM, Abd Ellah MR, Al-Hosary AA and Omar MA (2014): Microscopical and serological studies on *Sarcocystis* infection with first report of *S. cruzi* in buffaloes (*Bubalus bubalis*) in Assiut, Egypt. Journal of parasitic diseases : official organ of the Indian Society for Parasitology, 38: 378-382.

Mohamed T, Hussein S, Shukur M, Mohammad R, Ali A and Khalil L (2020): Survey on *Sarcocystis* infection in imported male cattle carcasses slaughtered at Duhok abattoir, Kurdistan region of Iraq. Microbial Biosystems, 5: 128-134. More G, Abrahamovich P, Jurado S, Bacigalupe D, Marin JC, Rambeaud M, Venturini L and Venturini MC (2011): Prevalence of *Sarcocystis* spp. in Argentinean cattle. Veterinary parasitology, 177: 162-165.

Morsy K, Abdel-Ghaffar F, Dajem SB, Abdel-Gaber R and El Gazar F (2018): First molecular characterization and morphological aspects of *Sarcocystis fusiformis* infecting water buffalo *Bubalus bubalis* in Egypt. Acta parasitologica, 63: 333-345.

Oryan A, Ahmadi N and Mousavi SMM (2010): Prevalence, biology, and distribution pattern of *Sarcocystis* infection in water buffalo (*Bubalus bubalis*) in Iran. Tropical animal health and production, 42: 1513-1518.

Oryan A, Sharifiyazdi H, Khordadmehr M and Larki S (2011): Characterization of *Sarcocystis fusiformis* based on sequencing and PCR-RFLP in water buffalo (*Bubalus bubalis*) in Iran. Parasitology research, 109: 1563-1570.

Sun Y, Ju J, Su X, Xie C, Li Y and Kang M (2021): Infection survey and morphological characteristics of *Sarcocystis* spp. in naturally infected Tibetan sheep from Qinghai in northwestern China. Parasitology international, 80: 102219. Tamura K, Stecher G, Peterson D, Filipski A and Kumar S (2013): MEGA6: Molecular Evolutionary Genetics Analysis version 6.0. Molecular biology and evolution, 30: 2725-2729.

Yang Z-Q, Li Q-Q, Zuo Y-X, Chen X-W, Chen Y-J, Nie L, Wei C-G, Zen J-S, Attwood SW, Zhang X-Z and Zhang Y-P (2002): Characterization of *Sarcocystis* species in domestic animals using a PCR-RFLP analysis of variation in the 18S rRNA gene: a cost-effective and simple technique for routine species identification. Experimental parasitology, 102: 212-217.

Yang Z-Q, Zuo Y-X, Yao Y-G, Chen X-W, Yang G-C and Zhang Y-P (2001a): Analysis of the 18S rRNA genes of *Sarcocystis* species suggests that the morphologically similar organisms from cattle and water buffalo should be considered the same species. Molecular and Biochemical Parasitology, 115: 283-288.

Yang ZQ, Zuo YX, Ding B, Chen XW, Luo J and Zhang YP (2001b): Identification of *Sarcocystis hominis*-like (Protozoa: Sarcocystidae) cyst in water buffalo (*Bubalus bubalis*) based on 18S rRNA gene sequences. The Journal of parasitology, 87: 934-937.

Yu S (1991): Field survey of *Sarcocystis* infection in the Tibet autonomous region. Zhongguo yi xue ke xue yuan xue bao. Acta Academiae Medicinae Sinicae, 13: 29-32.

الملخص العربى

دراسات وبائية وجزيئية لأنواع الساركوسيست التى تصيب الجاموس فى محافظة الشرقية بمصر رفعت راس* - أسماء جودة* - منار عبد المجيد** – هند الدماطى***- ريهام عنتر* * قسم الطفيليات - كلية الطب البيطرى - جامعة الزقازيق - مصر ** قسم الباثولوجيا - كلية الطب البيطرى - الزقازيق – مصر ** قسم طب الحيوان – كلية الطب البيطرى - الزقازيق – مصر

يعتبر داء الساركوسيستوزيس أحد أهم الأمراض الطفيلية التى تصيب الجاموس. حيث أجريت هذه الدراسة لتحديد معدلات إنتشار الأنواع المختلفة من طفيل الساركوسيستس في الجاموس في مجازر محافظة الشرقية ، مصر. بالإضافة إلى ذلك ، تم دراسة تأثير العمر والجنس على معدلات الإصابة.

تم التعرف على عزلات الساركوسيستس من خلال خصائصها المورفولوجية باستخدام الفحوصات الظاهرية والميكروسكوبية والفحص الباثولوجى للانسجة ، بينما تم إجراء التعريف الجزيئي باستخدام تفاعل البلمرة المتسلسل (PCR) أولا ثم تحديد التسلسل لجين (ISS rRNA). حيث أظهرت النتائج الحالية أن معدل انتشار حويصلات الساركوسيست في الجاموس كانت ٥٠,٤١٪. علاوة على ذلك ، بإستخدام التحليل المورفولوجي والتحليل المتسلسل أشارت إلى أن عزلات الساركوسيستس التي تم الحصول عليها من الجاموس كانت للنوع ساركوسيستس فيوزيفورمز. وتعتبر هذه الدراسة الأولى المورفولوجية والوراثية لطفيل الساركوسيست فيوزيفورمز في الجاموس المذبوحة في مجازر محافظة الشرقية والتي ستوفر معلومات ذات أهمية كبيرة فى رصد والسيطرة على العدوى بطفيل الساركوسيست في الجاموس.