# Provided for non-commercial research and education use. Not for reproduction, distribution or commercial use.



The Journal of Medical Entomology and Parasitology is one of the series issued quarterly by the Egyptian Academic Journal of Biological Sciences. It is an important specialist journal covering the latest advances in that subject.

It publishes original research and review papers on all aspects of basic and applied medical entomology, parasitology and host-parasite relationships, including the latest discoveries in parasite biochemistry, molecular biology, genetics, ecology and epidemiology in the content of the biological, medical entomology and veterinary sciences.

In addition to that, the journal promotes research on the impact of living organisms on their environment with emphasis on subjects such a resource, depletion, pollution, biodiversity, ecosystem.....etc.

## www.eajbs.eg.net

Egypt. Acad. J. Biolog. Sci., 10 (1): 11 – 19 (2018)



Egyptian Academic Journal of Biological Sciences E. Medical Entom. & Parasitology

> ISSN: 2090 – 0783 www.eajbs.eg.net



Morphological, Ultrastructural, and Molecular Characterization of *Sarcocystis tenella* from Sheep in Qena Governorate, Upper Egypt

# Nermean M. Hussein<sup>1\*</sup>, Amal A. Hassan<sup>2</sup> Osama H. Abd Ella<sup>3</sup>

1 - Zoology Department, Faculty of Science, South Valley University, Qena, Egypt

2 - Zoology Department, Faculty of Science, Damanhour University, Egypt

3- Medical Parasitology Department, Faculty of Medicine, South Valley University.

#### \*Email: <u>nermeanmohu@yahoo.com</u>

ARTICLE INFO Article History

Received:25/12/2017 Accepted:15/1/2018

*Key words:* Sheep, *Sarcocystis tenella*, TEM, 18 S rRNA gene, DNA sequence analysis, Egypt Small parts of esophagus and cardiac muscles of abattoir sheep from Qena, Upper Egypt between June 2016 to May 2017 were examined by both light microscope (LM), transmission electron microscope (TEM), and DNA sequence analysis of 18 S rRNA gene to determine the rate of infection with *Sarcocystis* spp. and identify the parasite according to morphological, ultrastructure characteristics, and DNA sequence analysis. LM and TEM studies revealed that microscopic, thin walled sarcocysts were detected in 47 of 63 male (74.6 %) and in 32 of 41 female (65.07 %) as a spindle-shaped with size (225 – 431.3  $\mu$ m x 34.7- 82.4  $\mu$ m) in esophagus muscles, and ovoid with size (141.6- 263  $\mu$ m x 51.4- 82.3  $\mu$ m) in cardiac muscles. The result sequences were compared with other previously sequenced *Sarcocystis* species retrieved from Gene Bank it was most closely refered to *Sarcocystis tenella* (identity 99- 100%).

ABSTRACT

## **INTRODUCTION**

Sarcocystis is an intracellular protozoan parasite; it may cause fatal disease for its host (Tenter, 1995 & Fayer, 2004). There are four species of Sarcocystis infected sheep, two species of macroscopic cysts (Sarcocystis gigantea and Sarcocystis medusiformis), and the others of microscopic cysts Sarcocystis tenella and Sarcocystis arieticanis (Collins et al., 1979; O'Donoghue and Ford, 1986; O'Donoghue et al., 1996), the two microscopic species are pathogenic and can lead to death (Dubey et al., 1989), the prevalence of cattle and sheep infections with Sarcocystis are between (70-100%) according to (Pereira and Bermejo, 1988; Woldemeskel and Gebreab, 1996). In addition, Sarcocystis tenella was recorded in sheep in Iran and Brazil (Da Silva et al., 2009; Shahbazi et al., 2013). Jehle et al., 2009 identified Sarcocystis species according to the structure of its wall.

The aim of this study is to determine the infection rate of *Sarcocystis* in sheep slaughtered in Qena governorate, Upper Egypt -both morphologically and molecularly- as it is the first study in that aspect.

## MATERIALS AND METHODS

Parts of esophagus and cardiac muscles of both males and females from ages one to five years slaughtered sheep, were collected from different localities of Qena Upper Egypt and small parts of it were compressed between two glass slides and examined microscopically,

Latif *et al.*, (1999), parts of infected specimens were fixed with 10 % formalin for histological sections that were stained with H & E stain according to Mandour *et al.*, (2011), small parts of infected muscles were fixed in 4% gluteraldehyde for studying by transmission electron microscope, other infected parts were observed in 70% ethyl alcohol for molecular study.

## Method of T.E.M:

After specimens fixation with 4% cold gluteraldehyde for 48 hours, washed in cacodylate buffer (PH 7.2) 3-4 times for 20 minutes every time, post fixed in 2% osmium tetra oxide (OSO4) for 2 hours, then washed in buffer four times, dehvdrated by using ascending grades of ethyl alcohol (50-70 - 80 - 90 and 100% 2 hours for each one), then embedded in epon-araldite mixture (protocol of E.M. unit Assiut Uni, Bozzol and Russell (1991). From the embedded blocks semi thin sections by L K B ultra microtom with thickness of 0.5 um were prepared, then ultrathin section in thickness of 500 – 700A were made by using leica AG ultramicrtome and contrasted in uranyl acetate and lead citrate, examined under JEM 100 CXII electron microscope at 80 KV and photographed using CCD digital camera Model XR-41.

#### Molecular Identification Using 18S Ribosomal Subunit DNA:

Parts of one infected heart and esophagus were kept in ethanol (70%) to be subjected to DNA analysis. After removal of ethanol, genomic DNA was extracted using QIAamp DNA Mini and Blood Mini Kit, OIAGEN according to product manual. We used the following pair of primers Sar-F1 5'GCACTTGATGAATTCTGGCA3' Forward and Sar-R1 Reverse 5'CACCACCCATAGAATCAAG 3'. (Dalimi et al., 2008) for amplification of 18S ribosomal DNA genes. PCR reactions were done using Tag PCR Master Mix Kit, QIAGEN according to product manual for 25-35 cycles using 9700 Applied Biosystems, Thermo-Fisher. Cycles of PCR were set up, The PCR products were run on a 1.5% agarose gel. Subsequently, the gel was stained by using ethidium bromide, and

appropriate bands were excised and purified with a QIAamp PCR Purification Kit, QIAGEN according to the kit manual. Isolates were then sequenced using forward primer to construct a continuous sequence of the tested DNA. Applied Biosystems 3500 automatic Genetic Analyzer was used. Retrieved sequences were compared and aligned with the database in Gene Bank using the NCBI Basic Local Alignment Search Tool (BLAST). Phylogenetic trees were created using Molecular evolutionary Genetics Analysis Version 6.0. (Mega 6) platform, Tamura et al., 2013, choosing muscle, Edgar, 2004, for multiple alignment, and maximum likelihood tree using Tamura-Nei model for generation of tree with gaps removal. Sequences for other Sarcocystis spp. were obtained from Gene Bank, Trypanosoma *cruzi* was used as out-group.

## RESULTS

#### Light and Electron Microscopy Observations:

Sarcocystis tenella with thin cyst wall were isolated from 79 different organ samples (esophagus and heart muscles) from 104 sheep of both sexes (75.96%), they were examined by light microscope, microscopic sarcocysts in 47 of 63 male animals (74.6%). and in 32 from 41 female animals (65.07%). Using LM, sarcocysts of the esophagus were spindle shaped and measured (225-431.3 µm  $\times$  34.7–82.4 µm) as in Figure (1), but sarcocysts of heart were ovoid and smaller in size  $(141.6 - 263 \ \mu\text{m} \times 51.4 - 82.3 \ \mu\text{m})$  as in Figure (2), both sarcocysts wall are thick  $(0.409-0.427 \text{ }\mu\text{m})$ , the cysts were septate and their interior compartments were packed with bradyzoites. TEM revealed that the cyst wall had many trapezoidal-like protrusions μm) in size Figure (3b). The ground substances layers lie beneath the primary wall of sarcocysts and its thickness is (0.082–0.088 µm). Fully formed bradyzoite measured (2.01–2.03  $\mu$ m × 0.45–0.49  $\mu$ m) Figure (3a): At the base of protrusions there are a small vesicles measured (0.0120–0.0122  $\mu$ m × 0.012–0.0122 µm) Figure (3b).

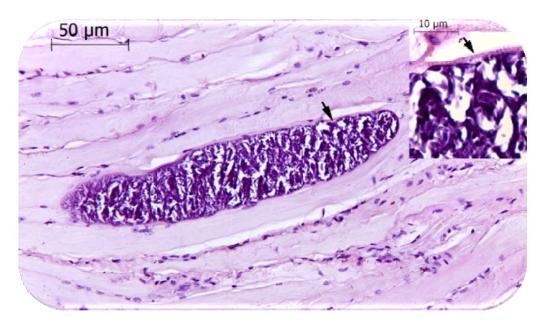

Fig.1: Longitudinal section in oesophagus muscles of sheep infected with *Sarcocystis* sp., the arrow refers to the microscopic *Sarcocystis* sp.

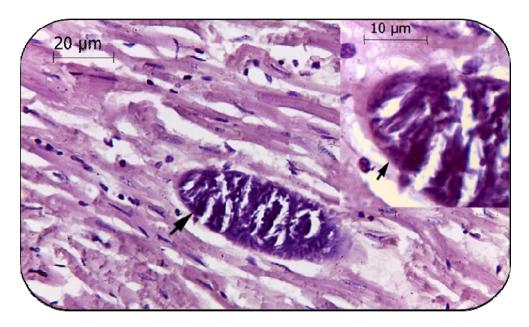

Fig. 2: Longitudinal section in microscopic *Sarcocystis* sp. (black arrow) in cardiac muscles of sheep stained with potassium alum carmine stain.

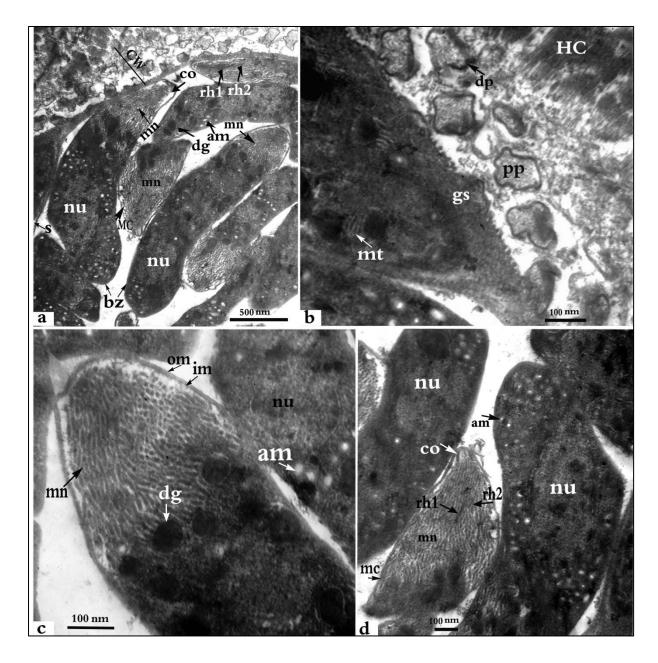

**Fig. 3**: TEM of *Sarcocystis* sp. from esophagus muscles of infected sheep, **a**- showed the cyst wall thickness (CW), bradyzotes (bz), metrocytes (MC), septa (S), nucleus (nu), micronemes (mn), dense granules (dg), conoid (co), amylopectin (am), and rhoptries (rh). **b**- High magnification part showed the palisade-like protrusions (pp), dense plaques (dp), ground substance (gs), host cell (HC), and the mitochondrion inside the metrocyte. **c**- Enlarged part of mature bradyzoites showed the outer membrane (om), inner membrane (im), micronemes (mn), dense granules (dg), nucleus (nu), and amylopectin (am). **d**- High magnification of metrocyte (mc) showed the two rhoptries (rh1 & rh2).

#### Sequencing and Genotyping of Isolates:

Sequencing and genotyping of isolates the partial 18S rRNA gene of Sarcocystis species was amplified at a specific 600 bp band on the agarose gel Figure (4). The results obtained from sequencing of esophagus sample 1 and heart muscles 2 were compared with available Sarcocystis DNA sequences in the Gene Bank based on sequence analysis of 18s r RNA region using BLAST software program, and maximum likelihood tree using Tamura-Nei model for generation of tree with gaps removal. It was genotype of present found that the microscopic cysts Figure (5) corresponds to

Sarcocystis tenella and submitted to the Gene Bank under the accession number KP263759.1. based on the sequence analysis of 18S rRNA region using BLAST software program. The two isolates had a similarity of 99% and 99% coverage to Sarcocystis accession number tenella isolate 8 KP263759.1 Phylogenetic trees Figure (6) were created using Mega 6 platform (Tamura et al., 2013), choosing MUSCLE (Edgar, 2004) for multiple alignment, sequences for other sarcocystis spp. were obtained from Gene Bank, Trypanosoma cruzi was used as out-group.

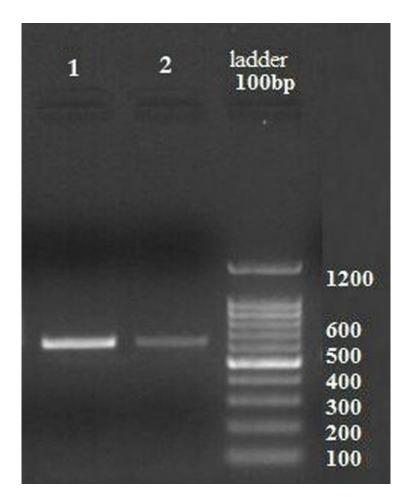

**Fig. 4**: Gel electrophoresis of 1% agarose gel stained with ethidium bromide for DNA extraction of *Sarcocystis* sp. in different muscles, 1 esophagus and 2 cardiac muscles. Molecular weight marker (100bp).

Score 1026 bi	ts(555)	Expect 0.0	Identities 558/559(99%)	Gaps 1/559(0%)	Strand Plus/Plus	
Query	1	ΤϹϾϾͳϾ·ΑΑϾϹϹϾΑϾ	ТАТССТАТТТССААТТА	ттөөөатастөттас	TTTGAGAAAATT	59
Sbjct	725	tegeteadageedag	tAtcctdttttccdAtt/	ttgggytystgttys	tttgagaaaatt	784
Query	60	AGAGTGTTTGAAGCA	GGCTAATTGCCTTGAATA	CTGCAGCATGGAATA	ACAATATAGGAT	119
Sbjct	785	AGAGTGTTTGAAGCA	ddctaattdccttdaata	leteeleeleeleeleeleeleeleeleeleeleeleele	ACAATATAGGAT	844
Query	120	TTCGGTTCTATTTTG	TTGGTTTCTAGGACTGA	ATAATGATTAATAGG	GACAGTTGGGGG	179
Sbjct	845	++¢&&++¢+A++++&	tt66tttctA66Act6A	ataatgattaatagg	gycyger (	904
Query	180	CATTCGTATTTAACT	GTCAGAGGTGAAATTCT	AGATTTGTTAAAGAC	GAACTACTGCGA	239
Sbjct	905	čáttčátátttááčt	gtçygygygygygygygygygygygygygygygygygygy	AGATTTGTTAAAGAC	gaactacteega	964
Query	240	AAGCATTTGCCAAAG	ΑΤGTTTTCATTAATCAA	AACGAAAGTTAGGGG	CTCGAAGACGAT	299
Sbjct	965	AAGCATTTGCCAAAG,	AtgttttcAttAAtcAAc	GAACGAAAGTTAGGGG	ctcgaagacgat	1024
Query	300	CAGATACCGTCGTAG	ΤϹΤΤΑΑϹϹΑΤΑΑΑϹΤΑΤ	CCGACTAGAGATAGG	AAAATGTCATTT	359
Sbjct	1025	ĊĂĠĂŦĂĊĊĠŦĊĠŦĂĠ	+6444664444464446	iccgactagagataga	AAAA†Ġ†ċA†††	1084
Query	360	TGCTGACTTCTCCTG	CACCTTATGAGAAATCAA	AGTCTTTGGGTTCTG	GGGGGAGTATGG	419
Sbjct	1085	táctáActtctcctá	ĊĂĊĊŦŦĂŦĠĂĠĂĂĂŦĊĂ	AGTCTTTGGGTTCTG	ĠĠĠĠĠĂĠŦĂŦĠĠ	1144
Query	420	TCGCAAGGCTGAAAC	TTAAAGGAATTGACGGA/	GGGCACCACCAGGCG	TGGAGCCTGCGG	479
Sbjct	1145	TCGCAAGGCTGAAAC	TTAAAGGAATTGACGGAA	GGGCACCACCAGGCG	TGGAGCCTGCGG	1204
Query	480	CTTAATTTGACTCAA	CACGGGGGAAACTCACCA	GTCCAGACATGGGAA		539
Sbjct	1205	CTTAATTTGACTCAA	CACGGGGGAAACTCACCAC	GTCCAGACATGGGAA	GGATTGACAGAT	1264
Query	540	TGATAGCTCTTTCTT	GATT 558			

**Fig. (5):** DNA sequence alignment of 18S rRNA gene derived from the comparative analysis of the Egyptian *Sarcocystis tenella* with the published sequences of *Sarcocystis tenella* isolate 8 on gene bank (accession No. KP263759.1 showing sequence matches and gaps.

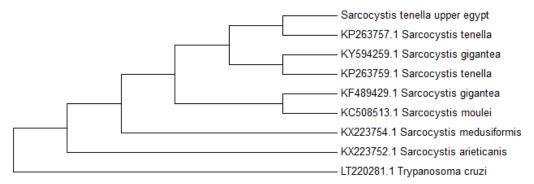

**Fig. (6):** Phylogeny of *Sarcocystis* spp. isolates by the program Mega v.6. using maximum likelihood method and based on 18S rRNA gene. The reference sequences accession numbers are included.

#### DISCUSSION

From the previous studies throughout the world, there were different species of Sacocystis recorded in different animals (Gjerde 1985, Da Silva & langoni 2009, Nourani et al., 2010 & Shahbazi et al., 2013). Gjerde, 1985 isolated and characterized Sarcocystis grueneri from rein deer based on molecular method, Al- Hoot et al., 2005 isolated Sarcocystis moulei from the sheep in Saudi Arabia, Da Silva and Langoni 2009 recorded Sarcocystis tenella from sheep in Brazil and Rafał et al., 2015 recorded and identified Sarcocystis tenella by molecular method from Tatra chamois (Rupicapra rupicapra tatrica) in Poland. Sarcocystis gigantea and **Sarcocystis** arieticanis were recorded from the sheep by PCR-RFLP method in Qazvin province, Iran (Dalimi et al., 2008), and also Sarcocystis tenella recorded from sheep in Iran (Shahbazi et al., 2013). Additionally, 2009 indicated macroscopic Mahran (Sarcocystis gigantean) and microscopic (Sarcocystis tenella) cysts morphometrically in Egypt. Pereira and Bermejo, 1988 and Pejman et al., 2014 identified Macroscopic and microscopic sarcocysts that were isolated from sheep molecularly in Iran.

The rate of infection with *Sarcocystis* sp. from sheep in present study is (75.96%) and this agree with Woldemeskel and Gebreab, 1996. The cyst walls of the present Sarcocysts are thick and their shape and measurements were agreed with *Sarcocystis tenella* in Polish tatra chamois according to Kolenda *et al.*, (2015), Hong *et al.*, (2016) and the shape of protrusions, the ground substance layer thickness of the present are similar to the *Sarcocystis tenella* from sheep (Hu *et al.*, 2017), but differ than *Sarcocystis arieticanis* Hu *et al.*, 2017 that had a thin cyst wall with a hair-like protrusions.

Sarcocystis tenella can lead to acute sarcocystosis in the infected sheep (Heckeroth and Tenter 1998). Non-specific infection symptoms, anorexia, tachycardia, and anemia could be observed following the infection with this parasite. In acute sarcocystosis, it can lead to encephalitis, encephalomyelitis and subsequently death for the infected sheep (Munday 1984 and Jeffrey 1993). Chronic sarcocystosis reduced meat, milk, and wool and that create economic problems (Collind et al., 1976-Munday 1984). Also, Sarcocystis tenella produces microscopic cyst which is invisible so that it remain and causes economic losses. Sarcocystis spp. are common in sheep, goats, cattle, camels, birds, and others. In present study, we used light microscopy, TEM revealed that both of esophagus and heart sarcocysts are similar in thin cyst wall, shape, bradyzoites, and metrocyte structures, presence of septa that divide the cyst into many compartments, ground substances and the presence of small vesicles at the base of size, the protrusions, and shape of protrusions. According to (Heckeroth and Tenter, 1999 and Yang et al., 2001), the most successful method for identification of Sarcocystis species is the analysis of variable regions of 18S rRNA gene, molecular studies on Sarcocystis species are not widely performed on sheep in Egypt. Therefore, the current study was undertaken to identify the Sarcocystis sp. that isolated from different parts of esophagus and cardiac muscles of abattoir sheep in Qena, Upper Egypt by PCR sequence analysis methods and and identifying it as Sarcocystis tenella.

#### REFERENCES

- Al-Hoot, A. S.; Al-Qureishy, S. A. and Al-Rashid, K. (2005): Microscopic study on *Sarcocystis moulei* from sheep and goats in Saudi Arabia. J. Egypt Soc. Parasitol. 35: 295-312.
- -Bozzola, J. and Russell, L. (1991): Electron microseopy principles and techniques for biologists: ISBN 9780867201260/0867201266. https://www.abebooks.com/booksearch/title/electronmicroscopy/author/bozzola-j-j/
- Collins, G. H.; Charleston, W. A. and Moriarty, K. M. (1976): *Sarcocystis* species in sheep

,NZVetJ;24:123-4.

Collins, G. H.; Atkinson, E. and Charleston, W. A. G. (1979): Studies on *Sarcocystis* species III: the macrocystic species of sheep. New Zealand Veterinary Journal27,204– 206.

- Dalimi A. H.; Mutamedi, G. and Paykari, H. (2008): Detection of *Sarcocystis* spp. of slaughtered sheep in Gazvin Ziaran slaughter house by molecular assay. Journal of modarres Medical Science. 11: 65-72.[InPersian].
- Da silva, R. C.; Su, C.; and Langoni, H. (2009): First identification of *Sarcocystis tenella* (Railliet, 1886) Moule, 1886 (Protozoa: Apicomplexa) by PCR in naturally infected sheep from Brazil. Veterinary Parasitology, 165(3),332-336.
- Dubey J. P.; Speer, C. A. and Fayer, R. (1989): Sarcocystosis of Animals and Man. CRC Press Inc., Boca Raton, Florida:105–145.
- Edgar, R. C. (2004): MUSCLE: multiple sequence alignment with high accuracy and high throughput. Nucleic Acids Res. 32(5):1792-1797.
- Fayer, R. (2004): *Sarcocystis* spp. in human infections. Clinical Microbiology Review 17: 894-902.
- Gjerde, M. (1985): Ultrastructure of the cysts of *Sarcocystis grueneri* from cardiac muscle of reindeer (Rangifertarandustarandus). Parasitenkd;71:189-98.
- Heckeroth, A. R. and Tenter, A. M. (1998): Comparison of immunological and molecular methods for the diagnosis of infections with pathogenic *Sarcocystis* species in sheep. Tokai J Exp Clin Med; 23:293-302.
- Heckeroth, A. R.and Tenter, A. M. (1999): Development and validation of species-specific nested PCRs for diagnosis of acute sarcocystiosis in sheep. Int. J. Parasitol. 29, 1331–1349.
- Hong, E. J.; Sim C.; Chae, J. S.; Kim, H. C ; Park J.; Choi, K. S.; Yu, D. H.; Park, C. H.; Yoo, J. G.; and Park, B. K.

(2016): Ultrastructural and molecular identification of *Sarcocystis tenella* (Protozoa, Apicomplexa) in naturally infected Korean native goats. Veterinarni Medicina, 61, (7): 374– 381.

- Hu, J. J. ; Huang, S. ; Wen, T. ; Esch, G. W. ; Liang, Y. and Li, H. L. (2017): Sarcocystis spp. in domestic sheep in Kunming City, China: prevalence, morphology, and molecular characteristics. Parasite, 24, 30
- Jeffrey, M. (1993): Sarcocystosis of sheep; 15: 2-8. In Practice; 15: 2-8.
- Jehle, C.; Dinkel, A.; Sander, A.; Morent, M.; Romig, T.; Luc, P. V.; De, T. V.; Thai, V. V.and Mackenstedt, U. (2009): Diagnosis of *Sarcocystis* spp. in cattle (*Bos taurus*) and water buffalo (*Bubalus bubalis*) in Northern Vietnam. Vet. Parasitol. 166 (3– 4),314–320.
- Kolenda, R.; Schierack, P.; Zieba, F.; Zwijacz-Kozica, T. and Bednarski, M. (2015): First molecular characterization of *Sarcocystis tenella* in Tatra chamois (*Rupicapra rupicapra tatrica*) in Poland. Parasitol Res, 114:3885–3892.
- Latif, B. M ; Al-Delim, J. K.; Mohamed, B.
  S.; Al-Bayati, S. M. and Al-Amiry, A.
  M. (1999): Prevalence of *Sarcocystis* spp. in meat producing animals in Iraq. Vet Parasitol.84:85–90
  - Mahran, О. M. (2009): Sarcocystis infection in sheep and goats slaughtered in Shalatin Abattoir, Red Sea Governorate, Egypt. Assiut Veterinary Medical Journal; 55: 341-55.
- Mandour, A. M.; Rabie, S. A Mohammed;
  N. I. and Hussein, N. M. (2011): On the presence of *Sarcocystis miescheri* sp. nov. in camels of Qena Governorate Egypt. Acad.J. biolog. Sci., 3 (1): 1-7. E. Medical Entom. & Parasitology ISSN: 2090–0783.
- Munday, B. L. (1984): The effect of *Sarcocystis tenella* on wool growth in sheep Vet Parasitol; 15:91-4.

- Nourani, H.; Matin, S. and Nouri, A. (2010): Prevalence of thin-walled *Sarcocystis cruzi* and thick-walled *Sarcocystis hirsuta* or *Sarcocystis hominis* from cattle in Iran. Trop Anim Health Prod; 42: 1225-7.
- O'Donoghue, P. J. and Ford, G. E. (1986): The prevalence and intensity of *Sarcocystis* spp. infections in sheep. Australian Veterinary Journal63,273– 278.
- O'Donoghue, P. J.; Ford, A.; Moghaddar, N. and Gaur, S. N. S. (1996): The distribution pattern of *Sarcocystis* species, their transmission and pathogenesis in sheep in Fars province of Iran. Veterinary Research Communications 20, 243–253.
- Pejman, B.; Mitra, S.; Mohsen, S. and Ahmad, M. (2014): Molecular Identification of Macroscopic And Microscopic Cysts of *Sarcocystis* in Sheep in North Khorasan Province, Iran. Original Article Winter 2014, Vol 3, No 1
- Pereira, A., and Bermejo, M. (1988). Prevalence of *Sarcocystis* cyst in pigs and sheep in Spain. *Veterinary parasitology*, 27(3-4),353-355.
- Rafał, K.; Peter, S.; Filip, Z.; Tomasz, Z. and Michał, B. (2015): First molecular characterization of *Sarcocystis tenella* in Tatra chamois (*Rupicapra rupicapra tatrica*) in Poland Parasitol Res. 114:3885–3892.

Shahbazi, A.; Asfaram, S.; Fallah, E.; Khanmohammadi, M.; Nematollahi, A.; and Moharami, T. (2013): Identification of *Sarcocystis tenella* and *Sarcocystis arieticanis* isolated from slaughtered sheep in tabriz abattoir using parasitological and pcrrflp methods. Journal of pathobiology, 10:959-64.

19

- Tamura, K.; Stecher, G.; Peterson, D.;
  Filipski, A. and Kumar, S. (2013):
  Mega6: Molecular evolutionary
  Genetics Analysis Version 6.0., Mol.
  Biol. Evol. 30(12):2725-2729.
- Tenter, A. M. (1995): Current research on *Sarcocystis* species of domestic animals. International Journal for Parasitology, 29, 89–104.
- Woldemeskel, M., and Gebreab, F. (1996): Prevalence of sarcocysts in livestock of North-West Ethiopia. Journal of Veterinary Medicine, Series B, 43(1-10), 55-58.
- Yang, Z. Q.; Zuo, Y. X.; Yao, Y. G.; Chen, X. W.; Yang, G. C.and Zhang, Y. P. (2001): Analysis of the 18S rRNA genes of *Sarcocystis* species suggests that the morphologically similar organisms from cattle and water buffalo should be considered the same species. Mol. Biochem. Parasitol. 115, 283–288.