# Provided for non-commercial research and education use. Not for reproduction, distribution or commercial use.



The Journal of Medical Entomology and Parasitology is one of the series issued quarterly by the Egyptian Academic Journal of Biological Sciences. It is an important specialist journal covering the latest advances in that subject.

It publishes original research and review papers on all aspects of basic and applied medical entomology, parasitology and host-parasite relationships, including the latest discoveries in parasite biochemistry, molecular biology, genetics, ecology and epidemiology in the content of the biological, medical entomology and veterinary sciences.

In addition to that, the journal promotes research on the impact of living organisms on their environment with emphasis on subjects such a resource, depletion, pollution, biodiversity, ecosystem.....etc.

# www.eajbs.eg.net

Egypt. Acad. J. Biolog. Sci., 8(1): 23 – 33 (2016)



Egyptian Academic Journal of Biological Sciences E. Medical Entom. & Parasitology

> ISSN: 2090 – 0783 www.eajbs.eg.net



Histopathological Studies on *Tilapia zillii* Fish in Relation to Parasitic Infestations at Lake Temsah

Eissa I. A. M.<sup>1</sup>, Mariam M. Sharaf<sup>2</sup>, Safaa I. Tayel<sup>3</sup>, Soaad A. Mahmoud<sup>3</sup> and Mai Nashat<sup>4</sup>

1- Dept. of Fish Diseases and Management, Fac. Of Vet. Medicine, Suez Canal Univ.2- Dept. of Zoology, Fac. Of Science, Suez Canal Univ.

3- Fish Path. Lab., Nat. Inst. of Fisheries and Oceanography, El-kanater Branch.4- Fish Path. Lab., Nat. Inst. of Fisheries and Oceanography, Suez Branch.

**ARTICLE INFO** 

Article History Received: 15/6/2016 Accepted: 30/7/2016

*Key words:* Histopathology *Tilapia zillii* Parasites Growth rate Encysted metacercariae

#### ABSTRACT

This study was carried out on 100 tilapias collected from Lake Temsah, Egypt. All data collected seasonally. Body weight, total length and sex were examined for all fishes. Both parasitological and histopathological examinations of external and internal organs were carried out. The maximum growth in T.zillii was at summer season with body weight 112 g and length 18 cm, but the lowest growth was at spring season with body weight 20 g and length 9.5cm. The highly parasitic infestations appeared at winter season (40%), the parasites ranges between protozoa cysts which appeared clearly inside the intestine which was unidentified species and encysted metacercariae found in several organs such as gills, liver and spleen. Autumn season come next (36%) with infestation only by encysted metacercariae. The summer and spring seasons were equally in parasitic infestations (16%) and both seasons infested by encysted metacercariae in gills, liver, and spleen but at spring season the protozoa cysts appeared clearly inside the intestine. The parasitic infestations lead to severe histopathological alterations of infested organs ranged between low and high which were helped in disease diagnosis. These alterations included hyperplasia, degeneration and fusion of gill filaments. Vacuolar degeneration of hepatocytes, atrophy and necrosis of surrounding hepatocytes. Severe hyperplasia of melanomacrophage centers (MMC).

#### **INTRODUCTION**

Fish disease acts in cultured or wild fishes and diminishing the full fish production especially in tropic countries like Egypt. Parasitic diseases are considered an important problem than bacterial diseases in warm water fishes. Fish frequently serve as intermediate or transport host for larval stages of parasites in many animals, including humans.

Most of fish parasites are causing little or no harm to their hosts under the natural environmental conditions (Ali *et al.* 2015). In the same time, internal parasites are considered the first reason in the most fish diseases, causing low body gain, high mortality, immarketability and some of these diseases may have zoonotic importance. All degrees of harm may range in severity depending on the age and size of fish and parasite, as well as, parasites activity and the intensity of parasites (Eissa, 2002).

Many types of seafoods are a good source of vitamins B6 and B12 and also contain two other B vitamins known as niacin and riboflavin. Fish contain certain type of fatty acids called omega-3, which many scientists believe that it can reduce a person's risk for heart diseases and other illnesses. Minerals provided by various types of seafoods include magnesium, phosphorus, potassium, calcium, copper, iodine, selenium and zinc, so it is recommended that to eat seafoods which include the most important dietary supplements (WHO, 2003).

Fish suffer from diseases and parasites like humans and other animals. Fish defences against disease are specific and non-specific. Specific defences are specialized responses to specific pathogens known by the fish's body. Non-specific defences including skin, scales and the mucus layer which prevent microorganisms to sticks on the body and decreasing their growth. If pathogens penetrated these defences, fish can develop inflammatory responses that increase the flow of blood to infected areas and deliver white blood cells which destroy the pathogens. Lake Temsah in Ismailia city, received a great amount of untreated domestic and industrial waste discharges and agricultural drainage return flows. This is because the lake is surrounded by industrial workshops for shipyards, residential areas and agricultural lands. Consequently, the lake and its beaches decrease the water quality in many locations. Moreover, substantial sediment loads entering the lake produce high accumulation substances rates and seriously obstruct lake transportation (Donia, 2011).

The histopathological studies are considered as a direct evidence referring to any adverse effect on fish. The most important fish organs affected by water pollution are gills, liver, and spleen (El-Sayed, 2015).

The present study aimed to investigate the most effective disease activity by making a general survey to parasites affecting histopathology of green tilapia (*Tilapia zillii*) organs at Lake Temsah.

# MATERIALS AND METHODS Collection of fish samples:

During the period extending from June 2014 to May 2015, a total number of (100) *Tilapia zillii* samples as (25/season) were collected from Lake Temsah, The fish samples were kept at ice box with portable air pump with the same lake water to keep them approximately alive or almost in fresh state and transferred to the Fish Diseases lab in Faculty of "Veterinary Medicine, Suez Canal University, Ismailia, Egypt" to complete examinations.

### Fish morphology:

Body weight, total length and sex of the collected fish samples were recorded.

#### Clinical and postmortem examinations:

Any clinical signs and postmortem lesions of the infested fishes were recorded to investigate any abnormalities using the methods described by Lucky (1977).

#### Parasitological examination:

External and internal parasitic examinations were carried out according to Bartholomew (2003).

# Statistical analysis for parasitic prevalence seasonally:

Chi-square test was used for qualitative data and T-test for quantitative one to find statistical relations with parasitic infestations seasonally. All the analysis were performed using SPSS software.

#### Histopathological examination:

Gills, liver and spleen samples from infested fish were carefully removed and fixed in 10% formalin, dehydrated in ascending grades of alcohol and cleared in xylene. The fixed tissue were embedded in paraffin wax and sectioned into five micrometers thickness, then stained with hematoxylin and eosin method according to Bancroft *et al.* (1996).

#### RESULTS

#### Fish morphology:

As shown in (Table 1) The maximum growth in *T. zillii* was in summer season with

body weight 112 g and length 18cm, while the lowest growth was in spring season with body weight 20 g and length 9.5cm.

Parameters		Summer	Autumn	Winter	Spring
Body Weight (g)		24-112	22-97	30-63	20-62
<b>Total Length</b>		10.5-18	10.5-16	10-14.5	9.5-15
(cm)					
	Μ	14	15	10	15
Sex No.	F	11	10	15	10
Total		25	25	25	25

Table 1: Fish body weight (g), total length (cm) and sex of tested *Tilapia zillii* at Lake Temsah.

(M) males, (F) females

#### Clinical picture of naturally infested fish:

The clinical symptoms ranged from dark coloration (Plate 1,a), erythema on the abdominal and gill parts (Plate 1,b) and enlargement in the internal organs i with dark intestinal coloration (Plate 1,c).

#### **Parasitological Findings:**

#### Protozoa:

The protozoa cysts are single celled with circle or oval shape, with medium wall thickness. The cysts could not be identified due to difficulties facing identification methods. It was found non motile free living inside the intestine. based on the morphological parasitological and investigations, considered protozoa as subkingdom of the kingdom Animalia. (Plate, 2 a).

#### **Digenetic trematodes:**

They are spherical or oval shape, double walled, outer thick and inner shade wall, separated from the metacercaria by a space containing fluid in which the metacercaria was moving. Pigmented granules were present in this space. The layers differed in thickness levels according to the place of metacercariae inside the host. As shown in gills the inner granules locks like H or Y-shaped (Plate, 2 b), but in liver

these granules was spread inside the inner wall, metacercariae usually found alone or collected at groups together (Plate,2 c). In spleen, metacercariae found large with inner granules collected in one side of the inner wall helped in movement (Plate, 2 d). Based on the morphological and parasitological investigations, trematodes identified as phylum Platyhelminthes, class Trematoda, subclass Digenea. All species of encysted metacercariae found as living motile organisms but of unknown species due to difficult methods of identifications.

#### Seasonal parasitic findings:

The highly parasitic infestations appeared in T. zillii fish was found at winter season at a rate of (40%) with protozoa cysts and encysted metacercariae in gills, liver and spleen, followed by autumn (36%) which infested by only encysted Metacercaria in gills, liver and spleen. The summer and spring seasons were equally in parasitic infestation percentage (16%), but in spring the protozoa cysts appeared inside the intestine. All parasitic species appeared during examination were unknown species due to complicated steps required for identification. (Tables 2 & 3).

Season No. of Examined No. of Infested % Parasites species fish Fish 16 25 4 Encysted Metacercariae in liver and spleen Summer 25 9 36 Encysted Metacercaria in gills, liver and spleen Autumn -Protozoa cysts Winter 25 10 40 -Encysted metacercariae in gills, liver and spleen Spring -Protozoa cysts Encysted metacercariae. in gills, liver and spleen 25 4 16 27 Total 100 27

Table 2: Total and seasonal prevalence of parasitic infestations in *T. zillii*.

Season		No. of Examined fish	No. of Infested Fish	%	Parasite Species
М		14	2	14.29	Encysted metacercariae in spleen
Summer N=25	F	11	2	18.18	Encysted metacercariae in spleen and liver
Autumn	М	15	7	46.67	Encysted metacercariae in gills, spleen and liver
N=25	F	10	2	20	Encysted metacercariae in gills, spleen and liver
Winter	Μ	10	4	40	Encysted metacercariae in gills and spleen
N=25	F	15	6	40	-Protozoa cysts -Encysted metacercariae in gills, spleen and liver
Spring	М	15	2	13.33	-Protozoa cysts -Encysted metacercariae in gills
N=25	F	10	2	20	-Protozoa cysts -Encysted metacercariae in gills, spleen and liver
Tota	1	100	27	27	_

Table 3: Total and seasonal prevalence of parasitic infestations in males (M) and females (F) of T. zillii.

N=Samples number

# Seasonal single and mixed parasitic infestations in *T. zillii*

As shown in Table 4, the maximum single parasitic infestations were at autumn season (36%), followed by winter season (20%). The minimum single infestations recorded at spring (12%) and summer (16%) seasons. Mixed infesteations recorded only in winter (20%) and spring (4%) seasons with protozoa cysts and encysted metacercarisa in the same host.

### Body weight and total length in relations with parasitic infestations seasonally in *T. zillii*.

#### **Body weight:**

As shown in Table 5, the maximum group examined was  $\geq$  30-50g (49fishes) with parasitic infestation 28.57% by Protozoa cysts inside the intestine and encysted metacercariae in gills, liver and spleen and the minimum group examined was  $\geq$  70-90g (5fishes) with no parasitic infestations.

Season	Single		Parasitic species	Mixed		Parasitic species
	infestation	%		infestation	%	
Summer N=25	4	16	-Encysted metacercariae In liver and spleen	0	0	-
Autumn N=25			-Encysted metacercariae in gills, liver and spleen)	0	0	-
Winter N=25	5	20	-Encysted metacercariae In gills, liver and spleen	5	20	Protozoal cysts inside the intestine+ Encysted metacercariae in gills, liver
Spring N=25	3	12	-Encysted metacercariae In gills, liver and spleen	1	4	Protozoal cysts inside the intestine +Encysted metacercariae in gills, liver and spleen
Total	21	21		6	6	-

Table 4: Single and mixed parasitic infestations in *T.zillii* seasonally.

N=Samples number

Weight Range (g)	Examined no.	Infested no.	%	Parasitic species
≥ 10-30	27	5	18.52	-Protozoa cysts inside the intestine -Encysted metacercariae in gills, liver and spleen
≥ 30-50	49	14	28.57	-Protozoa cysts inside the intestine -Encysted metacercariae in gills, liver and spleen
≥ 50-70	13	6	46.15	-Encysted metacercariae in gills and liver
≥ 70-90	5	0	0	
≥ 90-120	6	2	33.33	-Encysted metacercariae in spleen
Total	100	27	27	

Table 5: Body weight range of <i>T.zillii</i> and relations between	examined and intested tickes
Table 5. Dody weight lange of Light and relations between	examined and intested fishes.

# **Total length:**

As shown in Table 6, the maximum group examined was  $\geq$  10-15cm (91fishes) with parasitic infestation 26.36% with Protozoal cysts inside the intestine and encysted metacercariae in gills, liver and spleen, while the minimum group examined was  $\geq$  15-20cm (4 fishes) with parasitic infestation 50% with only encysted metacercaria.

# Statistical analysis for parasitic prevalence seasonally:

As shown in Table (7), *T. zillii* males recorded parasitic infestations 25% while

females was 28.3%, so that there were no statistically significant difference (p=0.793) between males and females parasitic infestations.

At the next Table 8, the mean values of body weights of *T. zillii* infested fishes were  $46.73\pm14.96$  which indicated to no statistically significant difference (p=0.114) between the body weight and parasitic infestations, while total length means were  $12.72\pm1.27$  which indicated that there were no statistically significant difference (p=0.61) between total length and the parasitic infestations.

Total length range (cm)	Examined no.	Infested no.	%	Parasitic species
≥ 5-10	5	1	20	-Encysted metacercariae in liver
≥ 10-15	91	24	26.37	-Protozoal cysts inside the intestine
				-Encysted metacercariae in gills,
				liver and spleen
≥ 15-20	4	2	50	-Encysted metacercariae in liver
				and spleen
Total	100	27	27	

Table 6: Total length range of *T.zillii* and relations between examined and infested fishes.

Table 7: Showing significant differences between males (M) and females (F) parasitic infestations

Fis	sh Species	Infested No.	%	<i>p</i> value
T.zillii	Μ	14	25.9	
N=27	F	13	28.3	0.793

(M) Males, (F) Females, (N) Infested fish numbers, (p < 0.05): means there were statistically significant difference between values.

Table 8: Showing relations between body weight and total length Mean±SD and p values in infested T.zillii.

Fis	sh Species	Mean ± SD	<i>p</i> value
T.zillii Body Weight		46.73±14.96	0.114
N=27	Total Length	12.72±1.27	0.61

(N) Infested fish numbers, (SD) Slandered Deviation, (p < 0.05): means there were statistically significant difference between values.

### **Histopathological Findings:**

Micrographs of histological sections from Tilapia zillii fish revealed mild to severe changes in different infected organ. These changes included hyperplasia. degeneration and fusion of gill filaments (Plate 3 a). Concerning liver, vacuolar degeneration of hepatocytes and atrophy and necrosis of surrounding hepatocytes (Plate 3 b & c). However for spleen, severe hyperplasia of melanomacrophage centers (MMC) (Plate 3 d & e). for intestinal histopathological changes showing damage of the villi, inflammation and fibrosis associated with hyperplasia and metaplasia epithelial necrosis and dilation of blood vessels (Plate 3 f).

#### DISCUSSION

Fish in wild and aquaculture farms face a lot of enemies including rivals, predators and parasites, so this study introduced to suppose parasitological and histopathological changes in green tilapia (*Tilapia zillii*) which considered one of the most traditional species at Lake Temsah in Ismailia city around whole of the year; from June 2014 to May 2015.

postmortem Clinical signs and examinations for the examines fishes showed little irritations with excessive mucus on gills and scales if low or moderate infestations, but the fish revealed severe infestations had hemorrhages on the gills and some body parts had dark coloration. These results were in agreement with what found by Elsheikha and Elshazly (2008); Abdallah et al., (2009) and Taher (2009) about finding similar signs associated with presence of encysted metacercariae in Oreochromis niloticus and *Tilapia zillii* in Egypt.

Tilapia fishes are the second most popular cultured species in the world after the carps (FAO, 2009). The examined fishes listed their body weight and total length. The maximum body weight was (112g) and the maximum total length (18cm) which recorded during summer season. This was in agreement with Gophen (2016) who mentioned that the spawning season for tilapia was summer season when the fishes recorded its maximum growth.

The maximum parasitic infestations noticed at winter season (40%) and the low infestations were at spring and summer (16%). This was in agreement with what found by Georges *et al.* (2016) who found that the presence of monogenea presented its maximal prevalence and mean intensity during the winter seasons which starts from November. Blahoua *et al.* (2009) also reported that *Scutogyrus minus* parasite appeared more widespread and more plentiful during the rainy season.

The highly parasitic infestations appeared in males at autumn season (46.67%) followed by males and females of winter season (40%). The lowest infestation appeared in males of spring season (13.33%), so that there was no significant correlation between the host sex and the infestation density seasonally. These were similar with those stated by Boungou et al. (2008) and Tombi et al. (2014) who observed no sex effect on the parasitism of the same host gill filaments of tilapia fishes.

The most common detected parasitic species were intestinal protozoa cysts, this was in agreement with what mentioned by Bichi and Ibrahim (2009) who detect the protozoa cysts inside the intestine, and digenetic trematodes as encysted metacercariae in different parts of the fish body, these findings were in agreement with what stated by Gamal (2009) who listed different species of encysted metacercariae in different body parts of the examined fishes in Assiut Governorate.

Histopathological sections could be used as identification tools for the studies deals with signs of disease Zakia *et al.* (2012). Fish diseases and histopathology, with a broad range of causes, are increasingly being used as indicators of environmental stress since they provide a definite biological end-point of historical exposure. Wild fish have greeter parasite diversity but with lower population abundance and the reverse is true for cultured fish. Consequently, the present study revealed that only undifferentiated nematode larvae and/or heterophyid metacercariae parasitized the gills, liver and spleen of a high percentage of examined cultured tilapia (El-Naggar *et al.*, 2009).

#### CONCLUSION

From the present study, it could be concluded that the highly parasitic distribution in *Tilapia zillii* fish was at winter season with clear histopathological alteraions, and was shown in females higher than males.

It could be also concluded that, the areas of investigation at Lake Temsah are affected by industrialization, agricultural and sewage effluents, which affect water quality, fauna, fish production and human health. It is recommended to treat different wastes before discharging to the lake.

### REFERENCES

- Abdallah, K.F., Hamadto H. H., El-Hayawan I.A., Dawoud H. A., Negm-Eldin M. and Ahmed Wel-A. (2009): Metacercariae recovered from freshwater fishes in the vicinity of Oualkyobia governorate, Egypt. Journal of Egyptian society of parasitology, 39 (2): 467-477.
- Ali S.M., Yones E.M., Kenawy A.M., Ibrahim T.B. and Abbas W.T., (2015): Effect of El-Sail Drain Wastewater on Nile Tilapia (Oreochromis niloticus) from River Nile at Aswan, Egypt. J Aquac Res Development 6: 294. doi:10.4172/2155-9546.1000294.
- Bancroft, J.; Steven, A. and Turner, D. (1996): Theory and practice of histological techniques 4<sup>th</sup> Ed. Churchill, Livingstone, London.
- Bartholomew J. L. (2003): Salmonid ceratomyxosis. In: Suggested Procedures for the Detection and Identification of Certain Finfish and Shellfish Pathogens. Blue Book 5th Edition, 2003, Volume 2, Fish Health Section, American Fisheries Society.

- Bichi, A.H. and Ibrahim, A.A. (2009): A survey of ecto and intestinal parasites of *Tilapia zillii* (Gervias) in Tiga Lake, Kano, Northern Nigeria. *Bajopas*, 2(1): 79–82.
- Blahoua K.G., N'Douba V., Koné T., Kouassi N.J. (2009): Variations saisonnières des indices épidémiologiques de trois Monogènes parasites de Sarotherodon melanotheron (Pisces: Cichlidae) dans le lac d'Ayamé (Côte d'Ivoire). Sci. Nature 6(1): 39-47.
- Boungou M, Kabré G.B, Marques A and Sawadogo L. (2008): Dynamics of population of five parasitic Monogeneans of *Oreochromis niloticus* Linné, 1757 in the dam of Loumbila and possible interest in intensive pisciculture. Pak. J. Biol. Sci. 11(10): 1317-1323.
- Donia, N. (2011): "Water quality management of lake Temsah, Egypt using geographic information system (GIS)," International Journal of Environmental Science and Engineering (IJESE) 2: 1-8.
- El-Naggar A.M, Mahmoud, S.A., Tayel, S.I., (2009): Bioaccumulation of some heavy metals and histopathological alterations in liver of Oreochromis niloticus in relation to water quality at different localities along the river Nile, Egypt. World J. Fish and Marine Sci. 1(2): 105-114.
- El-Sayed, R.M., (2015): Effect pollutants on Oreochromis niloticus on fish inhabiting the water of River Nile Damietta Branch. M.Sc. Thesis Faculty of Women for Art., Science Edu., Ain Shams Univ., Egypt.
- Elsheikha H.M. and Elshazly A.M. (2008): Host-dependent variations in the seasonal prevalence and intensity of heterophyid encysted metacercariae (Digenea: Heterophyidea) in brackish water fish in Egypt. Veterinary Parasitology, 153 (1-2): 65-72.
- Eissa, I. A. M. (2002): Diseases Caused by Microsporidia Parasitic fish disease in

Egypt. Dar El-Nahda El-Arabia Publishing, First Edition 54-58.

- FAO (2009): FISHSTAT Plus. Universal software for fishery statistical time series at http://www.fao.org/fi/statist/ FISOFT/FISH PLUS.asp.
- Gamal (2009): Some studies on metacercarial infection in *Oreochromis niloticus* in Assiut governorate and their role in transmission of some trematodes to dogs. Ass. Univ. Bull. Environ. Res. Vol. 12 No. 1.
- Georges K., Silvain S. Y., Raphaël N. E., and Valentin N. (2016): Distribution of gill Monogenean parasites from Oreochromis niloticus (Linné, 1758) in man-made Lake Ayamé I, Côte d'Ivoire, African Journal of Agricult. Rese., 11(2): 117-129.
- Gophen, M. (2016): Study on the Biology of Tilapia zillii (Gervais, 1848) in Lake Kinneret (Israel). Open Journal of Ecology, 6: 167-175.

- Lucky, Z. (1977): Methods for the diagnosis of fish diseases. Amerined publishing Co., New Delhi.
- Taher G. A. (2009): Some studies on metacercarial infection in Oreochromis niloticus in Assiut governorate and their role in transmission of some trematodes to dogs. Assuit University Bulletin of Environmental Research, 12 (1), 63-79.
- Tombi J., Akoumba J.F., Bilong C.F. (2014): The monogenean community on the gills of Oreochromis niloticus from Melen fish station in Yaounde, Cameroon. Int. J. Mod. Biol. Res. 2:16-23.
- Zakia A.M., Faten F. Mohammed and Abdel-Rahman A. (2012): Ecomonitoring of Climate Impact on *Tilapia niloticus* Performance and Development of Different Histopathological Changes, Global Veterinaria, 8(3): 209-221.



Plate 1: (a) Showing *T. zillii* fish with dark coloration.(b) Showing *T. zillii* fish erythema on the abdominal and gill parts. (c) Showing enlargement in the internal organs of *T. zillii* with dark intestinal coloration.

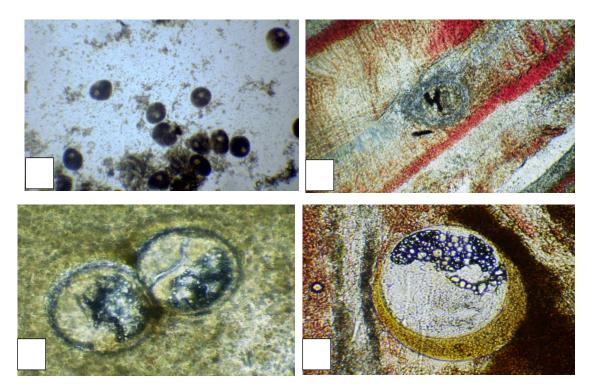

Plate 2: (a) Protozoa Cysts inside the intestine of *T. zillii* (Fresh specimen) 40X. (b) Encysd metacercaria embedded in gills of *T. zillii* (Fresh specimen) 40X. (c) Encysted metacercariae embedded in liver cells of *T. zillii*. (Fresh specimen) 40 X. (d) Encysted metacercaria embedded in spleen cells of *T. zillii*. (Stained with Acetic Acid Alum Carmine) 40X.

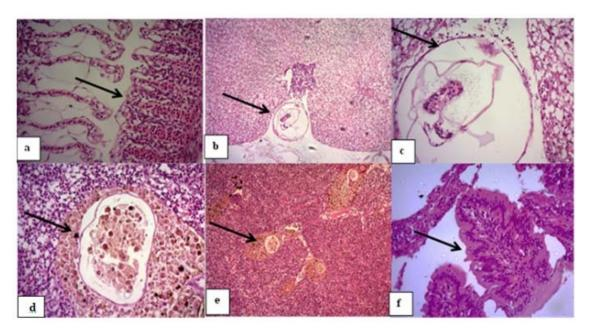

Plate 3: (a) Gills of *T. zillii* showing hyperplasia, degeneration and fusion of gill filaments. H&E. 400X. (b) Liver of *T. zillii* showing encysted metacercaria along with diffuse vacuolar degeneration of hepatocytes and atrophy and necrosis of surrounding hepatocytes. H&E 100X and (c) Liver of *T. zillii* showing encysted metacercaria with degeneration of hepatocytes and necrosis of surrounding hepatocytes. H&E 100X and (c) Liver of *T. zillii* showing encysted metacercaria with degeneration of hepatocytes and necrosis of surrounding hepatocytes. H & E. 400X (d) Spleen of *T. zillii* showing encysted metacercaria with severe hyperplasia of melanomacrophage centers (MMC). 400X (e) Spleen of *T. zillii* showing multiple encysted metacercariae along with severe hyperplasia of melanomacrophage centers (MMC). H&E. 100X. (f) Intestine of *T. zillii* showing damage of the villi, inflammation and fibrosis associated with hyperplasia and metaplasia epithelial necrosis and dilation of blood vessels. H&E. 100X.

#### **ARABIC SUMMERY**

دراسات هستوباتولوجيه على أسماك البلطى الأخضر (الزيللي) وعلاقتها بالاصابات الطفيليه في بحيرة التمساح

اسماعیل عبدالمنعم عیسی، مریم محمود أبوزید، صفاء اسماعیل طایل، سعاد أحمد محمود، می نشأت

أجريت هذة الدراسة على ١٠٠ من أسماك البلطى الأخضر (الزيللي) وقد جمعت هذة العينات عشوائيا بأوزان و أطوال مختلفه بواسطة الصيادين في بحيرة التمساح بمحافظة الاسماعيلية وذلك على مدار الأربع فصول من يونيو ٢٠١٤ حتى مايو ٢٠١٥.

وقد كانت النتائج المجممعة كالأتي:

نتائج الفحص الطفيلى:

- . بعد الفحص الأكلينيكي لأسماك الدراسة وجدت بعض الأعراض المرضيه الواضحه داخليا وخارجيا و كانت تتمثل في بعض النزف والقروح.
- نتائج الفحص الطفيلي أوضحت وجود نوعين من الطفيليات وهي البروتوزوا وكانت حويصلات غير معرفه بداخل المعدة و الميتاسيركاريا المتحوصلة والتي ظهرت في أكثر من عضومتل الخياشيم والكبد والطحال.
- سجلت أعلى نسبة أصابة طفيلية في فصل الشتاء ٤٠% وكانت أكثرها في الأناث ٢٤% أما الذكور فكانت ١٦% أما أقل نسبة أصابة فقد سجلت في فصلى الصيف والربيع ١٦% حيث تساوت الأصابة بين الذكور ةالاناث ٨%.
- تتنوع نسبة الأصابة بالأمراض الطفيليه حسب الأوزان و الأطوال، فقد سجلت مجموعة أوزان ٥٠٥- ٧٠ جرام
  (٤٦.١٥) ومجموعة أطوال ١٠- ١٠ سم (٢٦.٣٧) أعلى نسبة أصابة وكانت معظمها بحويصلات
  البروتوزوا والميتاسيركاريا.
- أظهرت الدراسه عدم وجود فروق معنويه في نسبة الاصابة الطفيليه بين الاناث والذكور في أسماك البلطي الأخضر وأيضا سجلت عدم وجود فروق معنويه بين أطوال وأوزان الأسماك المصابة بالطفيايات على مدار مدة الدراسة

النتائج الفحص النسيجى

كل القطاعات النسيجة التي تمت للأعضاء المصابة بالطفيليات في أسماك الدراسة أظهرت تأثير حاد في الأنسجة كما أظهرت وجود بعض الطفيليات بداخل هذة الأنسجه والذي تسبب في تدمير كامل لهذة الأنسجه ووظائفها.