Protection Against Schistosoma Mansoni In Mice By using UV-Irradiation In Comparing With Soluble Adult Worm Antigen (SWAP)

Tamer, M.M.S. ; Amal, A.A.A. and Hazem, K.A.S. Medical and Radiation Research Dept., Nuclear Material Authority

Abstract

Background: The present study aimed to investigate the dynamics of immunoregulatory factors implicated in the murine model of soluble adult worm antigen preparation (SWAP) and UV-irradiated adult worm extract-induced granulomatous hypo-responsivness.

Material and Methods: Native male mice were classified into four groups. The first negative control (noninfected) group, the second positive control (infected) group, the third SWAP-vaccinated group and the fourth UV-irradiated adult worm extract-vaccinated group. The last two groups were injected subcutaneous by 0.2 ml (contained 100 μ g protein) of the two used vaccines SWAP or UV-irradiated adult worm extract respectively, four weeks prior to infection. The 2nd, 3rd and 4th mice groups were infected by subcutaneous injection with 100 cercariae of Egyptian strain of S. mansoni. All mice groups were sacrificed 8 weeks postinfection.

Results: Parasitological parameters such as worms count, eggs/gram tissues of liver and intestine were studied. Biochemical parameters such as the activities of liver function tests (AST, ALT, ALP and γ GT) were measured. The cellular immune responses were assessed by studying the cytokine measurement. Hepatic histopathological criteria and the morphological changes of adult worms were studied through the scanning electron microscope.

Conclusion: The present results revealed that the UV-irradiated adult worm extract have high efficacy than SWAP as immunizing antigens as shows in our data, which reported that irradiation associated vaccine antigen was shown to achieve a higher protection in mice.

Key words: Schistosomes-Radiation-Liver enzymes.

Introduction

Schistosomes are parasitic platyhelminths (flatworms) of birds and mammals. As a parasitic disease of humans, schistosomiasis ranks second to malaria in global importance. Schistosome larvae (cercariae) must invade and penetrate skin as an initial step to successful infection of the vertebrate host. Proteolytic enzymes secreted from the acetabular glands of cercariae contribute significantly to the invasion process (**McKerrow** *et al.*, **2008**).

The best long-term strategy to control schistosomiasis is thought to be the immunization with an anti-schistosomiasis vaccine (**Berquist** *et al.*, 2002). There is no vaccine against schistosomiasis is yet available. Some achievements has been developed in experimental vaccination as demonstration of a strong and specific immunity following immunization with

irradiated cercariae or schistosomula (Santos et al., 1999) or immunization with crude or purified antigenic extracts of various life cycle stages (Wynn and Hoffmann, 2000). UV-irradiated and gamma-irradiated schistosomula of *Schistosoma mansoni* induce high levels of resistance to challenge infection in experimental hosts (Wales et al., 1992). It seems that the adult worm antigenic preparation (SWAP) possesses several different molecules responsible for inducing the heterogeneity in cell mediated responsiveness (Hirsch and Goes, 1996).

Since schistosomes do not multiply within the final host, a vaccine that induces even a partial reduction in worm burdens could considerably reduce pathology, limit parasite transmission and be less expensive than repetitive drug treatment (**Berquist** *et al.*, **2002**).

The present study is undertaken to use the radiation as a tool to produce vaccine against experimental *Schistosoma mansoni* infection. Ultraviolet irradiated adult worm extract and soluble worm antigen preparation (SWAP) were used as vaccines and study the effects of these vaccines as regarded parasitological, biochemical, immunological, histopathological and scanning electromicroscope aspects on mice challenged by *Schistosoma mansoni* cercariae.

Material and methods

<u>1-Experimental animals:</u>

The present study was done on 80 laboratories bred male, Swiss albino mice, 6-8 weeks old, each weighting 18-20 gram, were obtained from the *Schistosome* Biological supply program unit at Theodor Bilharz Research Institute, Guiza-Egypt (SBSP-TBRI). They were kept under standard laboratory care.

I.2- Fresh adult *Schistosoma mansoni* worms, SWAP and Cercaria for challenge infection:

Fresh adult *Schistosoma mansoni* worms, SWAPvaccine and cercaria for challenge infection were provided by *Schistosome* Biological supply program unit at Theodor Bilharz Research Institute, Guiza-Egypt (SBSP-TBRI).

I.3- Ultra violet rays (UV-irradiation) source:

A Duo- UV-source, (Abnehmbar removable UV-254 nm. From Desaga Heidelberg, W. Germany) giving dose equivalent to 220 Mw/cm-2/min. was used, at the National Center for Radiation Research (NCRRT), Cairo, Egypt.

II. Methods:

II.1-Vaccine preparation:-

<u>Ultraviolt-irradiated</u> <u>Schistosoma mansoni</u> adult worm extract:

Adult Schistosoma mansoni worms were suspended in 50 mL Phosphate buffer saline solution (pH 7.2) and exposed to UV-irradiation at dose equivalent to 220 Mw/cm-2/min for 3 min. was used (**Maghraby** et al., 1999). UVirradiated worms were homogenized with a glass homogenizer pre-cooled for 5 minutes. The homogenate was centrifuged at 6500 g for one hour at 4°C (Salih et al., 1978). The supernatant was collected and the antigen solution was used for measuring the protein content using the Bio-Rad protein assay kit.

II.2-Vaccination method:-

Eighty mice used for experimental vaccination and challenge were divided into four equal groups each containing 20 mice.

1- Mice of **group 1** were injected subcutaneous with 0.2 ml of sterile saline solution as negative control group.

2- Mice of **groups 2** were injected subcutaneous with 0.2 ml of sterile saline solution as positive control group.

2- Mice of **group 3** were vaccinated by SWAP via subcutaneous injection of 0.2 ml (contained $100 \ \mu g$ protein).

3- Mice of **group 4** were vaccinated by UVirradiated adult worm extract via subcutaneous injection of 0.2 ml (contained 100 µg protein).

Mice of 2, 3, and 4 groups were exposed to experimental subcutaneous injection with live *S. mansoni* cercariae (100/mouse) after 4 weeks from vaccination.

All groups were scarified at the end of eight week post-infection. Blood was collected for serum preparation. Evaluation of the effect of vaccines will depend upon:-

II.3- Parasitological parameters:-

II.3.A- Worms count was studied in infected mice by perfusion (hepatic) method (**Kloetzel**, 1967). II.3.B- Egg count in liver & intestinal tissue (**Cheever**, 1968).

<u>II.4- Biochemical parameters:</u> Including liver function tests.

II.4.a- Determination of serum amino transferase activity levels (**Reitman and Frankel, 1957**). II.4.b- Determination of serum alkaline phosphatase activity (**kind and king, 1954**). II.4.c- Determination serum gamma gultamyl transferase activity (**Rosalki, 1975**). **II.5- Immunological parameters:**

II.5.A- Determination of serum Tumor Necrosis factor-alpha (TNF-α) (**MacKichan and DeFranco, 1999**). The Biosource. International, Inc.

II.5.B- Mouse Interlukin-10 (IL-10) (Zeng et al., 1998). The Biosource. International, Inc.

<u>II.6-Histopathological parameters:</u> Including histopathological changes in the liver tissue.

Liver sample from each animal was removed and fixed in 10% buffered formaline solution. Then processed in pathology lab and embedded in paraffin wax to be sectioned. Liver sections were microscopically studied to evaluate the pathological changes including portal tracts and the schistosomal granulomatous reactions (**Botros et al., 1986**).

II.7- -Scanning Electron microscope (E/M) study:

Morphological changes of recovered adult worms of all groups were studied. Worms were fixed in 4% gluteraldehyde and 0.2 M Na-cocodylate (v/v) and then processed for SEM according to **Fallon** *et al.* (1996). Processed worms were dried with CO2 and Methyl alcohol using critical point dryer (Samdri-PVT-3B). Specimens were then subjected to gold coating by JEOL-JFC-1100E ion sputtring device and examined using JEOL-JSM-5400 scanning electron microscopy at the National Center for Radiation Research (NCRRT), Cairo, Egypt.

II.8- Statistical analysis:

Results are expressed as the mean \pm SE. Data were statistically analyzed for variance and the least significant difference (LSD) using one way analysis of variance (ANOVA) according to (**Snedecor and Cochron, 1989**). An IBM computer with a software system SPSS version 13 was for these calculations.

Results

1- The results of parasitological parameters, males, females, couples and total worms counting. In addition to Eggs /grams tissue in liver and intestine counting.

The results indicated that, in the SWAPvaccinated and UV-irradiated adult worm extractimmunized groups there was a very high significant reduction (p < 0.001) of the males, females, couples and total worms number and the Eggs /grams tissue in liver and intestine compared to positive control, but with variable degree where (a slightly reduction of males, females, couples and total worms number and the Eggs /grams tissue in liver in intestine was observed in UV-irradiated adult worm extractimmunized compared to SWAP-vaccinated group (Table 1).

2- The results of biochemical parameters of serum liver enzyme

Estimation of serum AST, ALT, ALP and γ -GT activity:

The results explain that, at eight weeks postinfection, there was a very high significant increase (P<0.001) of AST, ALT, ALP and y-GT activity in infected positive control group versus the uninfected negative control group. Whereas, there was also a very high significant increase (P<0.001) of AST, significant increase (P<0.05) of ALT, high significant increased (P<0.01) of ALP and γ -GT in the SWAP-vaccinated group and significant increase (P<0.05) of AST, ALP and γ -GT and no significant increased of ALT, in the UV-irradiated adult worm extract vaccinated groups as compared to uninfected negative control group. There was significance decrease (P<0.05) of AST, and no significance decreased of ALT, ALP and γ -GT in UV-irradiated adult worm extract vaccinated groups compared to SWAP vaccinated group (Table 2).

3- The results of measurement of splenic cytokine production:

The results explain that, at eight weeks postinfection, there was a very high significant increase (P<0.001) of TNF-a and IL-10 concentration in infected positive control group versus the uninfected negative control group. Likewise, there was also a very high significant increase (P<0.001) of TNF- α and IL-10 in the SWAP and UV-irradiated adult worm extract vaccinated groups as compared to uninfected negative control group, and very high significant decrease (P<0.001) of TNF- α content and very high significant increase (P<0.001) of IL-10 content as compared to infected positive control group. Indeed, There was significance decrease (p<0.05) of TNF- α level in UV-irradiated adult worm extract vaccinated groups compared to SWAP-vaccinated group. On the other hand, there was significance (p<0.01) increased of IL-10 level in UV-irradiated adult worm extract vaccinated group compared to SWAP-vaccinated group (Table 3).

4- The results of histopathological changes in the liver.

The results explain that, at eight weeks postinfection, liver sections of infected control group showed scattered lobular granuoloma around liver ovum, multiple smaller lobular granulomas, large fibrocellular granuoloma in the hepatic lobules around living& degenerated ova, amulgamated (adherent) fibrocellular gramulomes, and Multiple small scattered lobular fibrocellular granulomes formed around living degenerated ova as represented in figures (1, 2, and 3). While small scattered lobular granulomas, single cellular granulomas, small single cellular granuloma in the hepatic lobule formed around degenerated ovas, Cellular fibrocellular granulomas formed around degenerated & calcified ova and lobular granulmes formed around calcified ovum of mouse vaccinated with SWAP (Fig. 4 and 5) and Cellular lobular granuloma formed around degenerative ovum, enlarged portal tract by dilated blood vessels and intensive inflammatory reaction, Lobular cellular & fibrocellular granulomes in UV-irradiated adult worm extract vaccinated group (Fig. 6, 7 and 8).

5- The results of Scanning Electron-Microscope Study on Schistosoma morphological changes:

The results explain that, at eight weeks postinfection, the adult worm from the infected control group have no change in own morphology, while adult worms from both SWAP and UV-irradiated adult worm extract vaccinated groups showed some damage in own morphology. Scanning EM in the present study represents abnormalities in the adult male worms like abnormal suckers, flattens of gynaecophoric canal, strictures, detached of spines and some area of erosion on the posterior surface of the worm as represented in figures (9, 10, 11, 12, 13 and 14).

 Table (1): Effect of SWAP & UV-irradiated adult worm extract on Parasitological parameters in experimental mice.

		Mean ± SE % of reduction from positive control						
Mice group		Male	Female	Couple	Total	Eggs in liver	Egg in intestine	
Positive control	N=20	9.05 ±0.45	8.65 ±0.71	7.2 ±0.54	24.4 ±1.86	3566.55 ±325.83	4095.05 ±382.59	
Immunized with SWAP	N=20	a*** 1.55 ±0.146 82.7%	a*** 1.7 ±0.09 80.2%	a*** 1.15 ±0.07 84%	a*** 4.4 ±0.33 82%	a^{***} 1073.85 ±108.58 70%	^{a***} 990.7 ±77.81 76%	
Immunized with extracts from UV- irradiated worms	N=20	a*** 1.0 ±0.07 88.8%	a*** 1.25 ±0.07 86%	a*** 1.15 ±0.09 84%	a*** 3.2 ±0.31 87%	a*** 453.45 ±39.02 88%	a*** 419.55 ±36.86 89.8%	

- Each value represents the mean of 20 mice \pm SE.

(a): Significant different from positive control group at $p < 0.001^{***}$.

		Mean ± SE % of change from negative control				
Mice group		AST (U/L)	ALT (U/L)	ALP (U/L)	γGT (U/L)	
Negative control	N=20	34.31 ±2.072	34.08 ±2.77	7.37 ±0.57	4.38 ±0.21	
Positive control	N=20	a*** 70.41 ±5.13 105%	a*** 65.3 ±6.13 91%	a*** 13.73 ±0.83 86%	a*** 8.56 ±0.67 95%	
Immunized with SWAP	N=20	a*** b*** 51.377 ±4.12 50%	a* b*** 45.38 ±3.11 33%	a** b*** 10.5 ±0.71 42%	a** b*** 6.43 ±0.52 46%	
Immunized with extracts from UV- irradiated worms	N=20	a* b***c* 41.69 ±3.11 21%	^{b***} 40.9 ±3.91 20%	a* b*** 9.32 ±0.81 26%	a* b*** 5.58 ±0.39 27%	

Table (2): Effect of SWAP & UV-irradiated adult worm extract on biochemical parameters in experimental mice.

- Each value represents the mean of 20 mice \pm SE.

(a): Significant different from negative control group at p<0.05 *, p<0.01 ** and p<0.001***.

(b): Significant different from the positive control group at $p < 0.001^{***}$.

(c): Significant different from the SWAP group at p<0.05 *.

Table (3): Effect of SWAP & UV-irradiated adult worm extract on Immuonological parameters in experimental mice.

			Mean ± SE % of changes from negative control group		
Mice group		TNF-α (pg/mL)	IL-10 (pg/mL)		
Negative control	N=20	17.73 ±0.7	84.45 ± 6.4		
Positive control	N=20	a***	a***		
		63.07 ± 5.4	439.17 ± 37.9		
		255%	420%		
Immunized with SWAP	N=20	a*** b***	a*** b***		
		35.23 ±2.9	536.24 ± 48.44		
		98%	534%		
Immunized with extracts from	N=20	a*** b*** c*	a*** b*** c**		
UV-irradiated worms		30.63 ± 2.78	600.05 ± 51.67		
		72%	610%		

- Each value represents the mean of 20 mice \pm SE.

(a): Significant different from negative control group at $p < 0.001^{***}$.

(b): Significant different from the positive control group at $p < 0.001^{***}$.

(c): Significant different from the SWAP group at p<0.05 * and p<0.01 **.

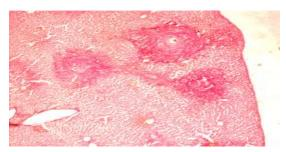

Fig. (1): Section in liver shows scattered lobular granuoloma of infected mouse (control group) (Sirius red X50).

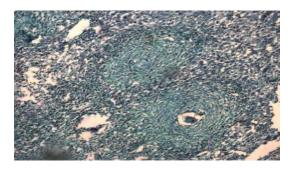

Fig (3): Shows Large fibrocellular granuoloma in the hepatic lobules around living& degenerated ova (Control group) (Masson trichrome X100).

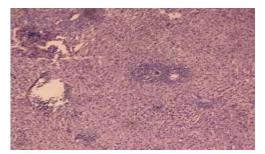

Fig (5): Shows small single cellular granuloma in the hepatic lobule formed around degenerated ova in mouse vaccinated with SWAP (H. & E. X50).

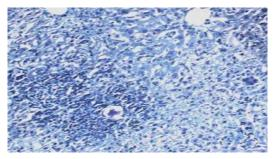

Fig (7): Shows lobular cellular granuloma of mouse vaccinated by UV-irradiated adult worm extract formed around degenerative ovum (Masson trichrome X200).

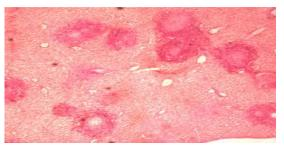

Fig (2): Multiple lobular granulomas in the liver of infected mouse (control group) (Sirius red X 50).

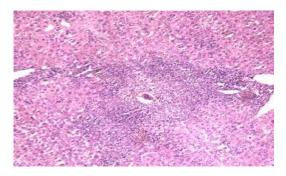

Fig (4): High power view of single cellular granulomas of mouse vaccinated with SWAP around ovum (H. & E.X100). (Masson trichrome x100).



Fig (6): Cellular lobular granuloma formed around degenerative ovum (UV-irradiated adult worm extract vaccinated group) (Masson trichrome X 50).



Fig (8): Higher power view of Lobular cellular & fibrocellular granulomes of mouse vaccinated with UV-irradiated adult worm extract group (Masson trichome X100).



Fig (9): Shows Scanning EM of abnormal male adult worm *Schistosoma mansoni* with abnormal gynaecophoric canal.

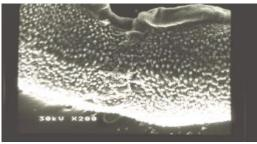

Fig (11): Shows Scanning EM of posterior surface of abnormal male adult worm *Schistosoma mansoni* with stricture.

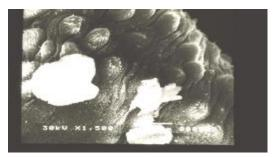

Fig (13): Scanning EM of posterior surface of abnormal male adult worm *Schistosoma mansoni* show detached spines.

Discussion:

Many world health agencies agree that the development of an antischistosomiasis vaccine should be sought. Several studies are in progress in this field, testing different antigens of the parasite and different vaccination strategies (Bergquist *et al.*, 2002).

In the present study the UV-irradiated adult worm extract group has very highly percentage reduction in worm burden, and a very highly percentage reduction of ova count was observed



Fig (10): Shows Scanning EM of abnormal male adult worm *Schistosoma mansoni* with abnormal suckers.

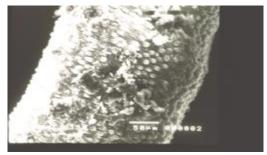

Fig (12): Scanning EM of posterior surface of abnormal male adult worm *Schistosoma mansoni* shows erosion.

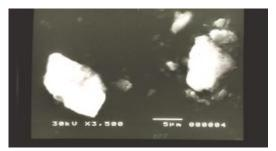

Fig (14): Scanning EM show abnormal separated spines of male adult worm *Schistosoma mansoni*.

in the liver and the intestine tissues compared to positive control (non-immunized infected) group. On the other hand, the SWAP-vaccinated group has less percentage reduction in worm burden, also a less percentage reduction of ova count was observed in the liver and the intestine tissues compared to UV-irradiated adult worm extract group, these reflect the high efficacy of UVirradiated adult worm extract as protective antigen than the SWAP-vaccine where the activity of liver function enzymes, liver histopathology and serum cytokine concentration ensure the host reaction to parasite eggs that are laid in the portal venous system and subsequently trapped in the liver and intestine. This agree with **Cheever** et al. (1997) who reported that in murine schistosomiasis, the pathology resulting from infection with the helminth parasite *Schistosoma mansoni* is predominantly caused by the host reaction to parasite eggs that are laid in the portal venous system and subsequently trapped in the liver and intestine. The associated egg-induced fibrosis could lead to portal hypertension, which causes much of the morbidity and mortality associated with this disease.

The present data shows, a very high significant increase in all parameter of liver functions enzymes activity in infected positive control group versus the uninfected negative control group and amelioration and in all parameters of liver functions enzymes activity of SWAP and UV-irradiated adult worm extract immunized groups was observed, as compared to infected positive control group. This is due to the vaccination which relieves the syndrome of schistosomiasis. This results agreed with (El-Hawary et al., 1972 and Salah et al., 1976), who mentioned that, the schistosomal infection of the liver results in cirrhosis characterized by fibrosis and absence of regeneration. Subsequently, serum transaminases and alkaline phosphatase are frequently elevated in bilharzial hepatic fibrosis. Ebeid et al. (2000) and Ezzat et al. (2001), mention also that, Alanin aminotransferase (ALT) is a useful indicator of hepatocellular damage, and its assay is considered as helpful screening for liver damage. Early elevation of serum level of ALT may be considered as a sensitive clue for functional changes in hepatosplenic bilharziasis rather than other conventional liver function tests (El-Haieg et al., 1978).

Kardorff *et al.* (1997), reported that, Gamma glutamyl transferase (γ -GT) is a sensitive indicator of liver disease. Also Ashton *et al.* (2001), found that the elevated level of serum γ -GT in the infected group of schistosoma was considered as a marker for hepatocellular injury with severs periportal fibrosis. Such elevation may reflect early liver tissue damage from egg secreted proteases, due to the great number of egg deposition occurred after challenge infection. The previous observation was agreed with the elevation values observed in the present study.

In the present study, data shows that very high elevation of type-2 response (IL-10) in positive control group as compared to negative control

group. On the manner, SWAP and UV- irradiated adult worm extract immunized groups recorded high and very high significant increase when compared with positive control this reflects the important role of vaccine to induce type-2 response (IL-10). These results was agreed with Pearce et al. (1998), who found that, because parasite eggs induce a strong type-2 response, it was hypothesized initially that type-2 rather than type-1 cytokines play an integral role in granuloma formation. Also its agreed with Hoffmann et al. (2000), who mentioned that, in murine Schistosomiasis mansoni, IL-10 reduces hepatocyte damage induced by the parasite's eggs and is essential for maintaining a nonlethal chronic infection.

The present data shows that high increase level of TNF- α in positive control, SWAP and UVirradiated adult worm extract immunized groups, the elevated levels of circulating TNF- α appear to correlate with schistosome maturation and oviposition, and the circumoval granulomatous response of the murine host. These results agree with Amiri et al. (1992) who reported that. TNF- α has a pleiotropic effect on the immune response against schistosomiasis: it restores the ability of T cell deficient mice to mount a granuloma around schistosome eggs. Therefore, the primary role of TNF- α in schistosomiasis is a protective effect. Workineh and Asrat (2007), reported that, the increased level of the inflammatory TNF- α after egg excretion may be an indication of its effect in complications of schistosomiasis in the liver, because TNF- α can induce cell-mediated immune responses that could enhance inflammatory reactions due to the activation effects on macrophages, eosinophils and lymphocytes. The previous observation, was agreed with the elevation values observed in the present study.

In the present data the UV-irradiated adult worm extract-immunized group has decrease of TNF- α compared to SWAP-immunized group. While UV-irradiated adult worm extract-immunized group have high increase of type-2 response (IL-10) compared to SWAP-immunized group, this reflects the balance response between TNF- α and IL-10 in schistosomiasis infected mice, and agreed with **Zouain** *et al.* (2002) who reported that, the association of TNF- α and IL-10 has also been found to modulate the *in vitro* granuloma reaction in humans or in experimental schistosomiasis.

In the present study, histopathological examination of liver tissues showed improvement of liver tissues in both UV-irradiated adult worm

extract and SWAP vaccinated groups, as compared to positive control group, this reflect important role of vaccines for amelioration of liver tissues of *S. mansoni*-infected mice, and agreed with **Andrade and Warren (1964)** who reported that, one of the features of schistosomiasis immunobiology is the gradual and spontaneous reduction in the size of granulomatous inflammation around the continuously incoming eggs.

Scanning electron microscopy in the present study represents abnormalities in the adult male worms likes abnormal suckers, flattens of gynaecophoric canal, strictures, detached of spines and some area of erosion on the posterior surface of worm of UV-irradiated adult worm extract-immunized group more than SWAPvaccinated group. This agrees with Xiao et al. (2002) who reported that, adult male worms showed severe deformation in anterior and and a wide ventral suckers abnormal gynacoventral groove, in addition, intensive corrugation and lesions in the tegumental surface have been observed in the male worms accompanied with increased loss of spines and tegumental disruption.

The present study suggested that the UVirradiated adult worm extract have high efficacy than SWAP as immunizing antigens.

References

-Amiri P, Locksley R M, Parslow T G, Sadick M, Rector E, Ritter D, and McKerrow J H. (1992): Tumour necrosis factor alpha restores granulomas and induces parasite egg-laying in schistosome-infected SCID mice. Nature., **356**: 604–607.

-Andrade Z A, and Warren K S. (1964): Hepatic Schistosomiasis. Morphological aspects.Trans. R. Soc. Trop. Med. Hyg., 58:53-57.

-Ashton M S, Noya O T, and Rowe D S. (2001): Effect of Schistosomiasis on liver enzyme in mice infected with *Schistosoma mansoni* cercariae, Am. J. Med. Hyg., **62**; 55-64.

-Bergquist N R. (1995): Schistosomiasis vaccine development: approaches and prospects. Mem. Inst. Oswaldo Cruz., 90: 221–227.

-Bergquist N R, Al-Sherbiny M, Barakat R, and Olds R. (2002): Schistosomiasis: from risk assessment to control. Acta. Trop., 82: 183–192.

-Botros S S, El-Badrawy N, and El-Raziky E H. (1986): Subcutaneous implantation of the spleen as a new technique for experimental induction of hepatic *Schistosoma mansoni* egg granulomas. Trans. Roy. Soc. Trop. Med. Hyg., **80**: 515-516.

-Cheever A W. (1968): Conditions affecting accuracy of KOH digestion techniques for counting *S. mansoni* eggs in tissues Bull. WHO, **39**: 329-331.

-Cheever W P, Yap G, Caspar A, Jankovic D, and Sher A. (1997): Unimpaired down-modulations in CD8 T cell– and gamma interferon–deficient mice chronically infected with *Schistosoma mansoni*. Infect. Immun., 65: 2583–2586.

-Ebeid F A, Seif el-Din S H, and Ezzat A R. (2000): Effect of Praziquantel treatment on the activities of some liver microsomal enzymes in mice infected with *Schistosoma mansoni*. Drug Res., **50** (11): 867-874.

-El-Haieg M O, Aboul-Enein M M, Mustafa M A, El-Khodary M I, Refaat M M, Ibrahim I A, and Aboul-Fadl M A M. (1978): Studies on certain serum enzymatic activities in hepatosplenic bilharziasis. Egypt. J. Bilh., 5: 19-28.

-EI-Hawary F S, Ibrahime A M, Shakir M H, and Saif M. (1972): Vaccination with Calpain Induces a Th1-Biased Protective Immune Response against *Schistosoma japonicum*. Med. Assoc., **55** (1): 23-33.

-Ezzat A R, Saif El-Din S H, and Ebeid F A. (2001): Effect of Praziquantel treatment on the activities of some liver microsomal enzymes in mice infected with *Schistosoma mansoni*. Drug Reg., **51** (1): 325-331.

-Fallon P G, Fookes R E, and Wharton G A. (1996): Temporal differences in Praziquantel and Oxamniquine-induced tegumental damage to adult *S. mansoni* implication for drug-antibody synergy. Parasitol., 112: 47-58.

-Hirsch C, and Goes A M. (1996): Characterization of fractionated *Schistosoma mansoni* soluble adult worm antigens that elicit human cell proliferation and granuloma formation *in vitro*. Parasitology., **112**: 529–35.

-Hoffmann K F, Wynn T A, and Dunne D W. (2002): IFN- γ , IL-12 and TNF- α are required to maintain reduced liver pathology in mice vaccinated with *Schistosoma mansoni* eggs and IL-12. Adv. Parasitol., **52**: 265-307.

-Kardorff R, Gabone R M, Mugashe C, Obiga D, Ramarokoto C E, Mahlert C, Spannbrucker N, Lang A, Gunzler V, Gryseels B, Ehrich J H, Doehring E. (1997): *Schistosoma mansoni*-related morbidity on Ukerewe Island, Tanzania, clinical, ultrasonographical and biochemical parameters. Trop. Med. Int. Health., 2: 230-239.

-Kind P R, And King E J. (1954): Estimation of plasma phosphatase by determination of hydrolysed phenol with amino-antipyrine. J. Clin. Pathol., 7: 322-326.

-Kloetzel K. (1967): A rationale for the treatment of *schistosomiasis mansoni*, even when reinfection is expected. Trans. R. Soc. Trans. R. Soc. Trop. Med. Hyg., **61**: 609–610.

-MacKichan M L, and DeFranco A L. (1999): Role of Ceramide in Lipopolysaccharide (LPS)-induced Signaling. LPS increases ceramide rather than acting as a strucrural homolog. J. Biol. Chem., 274: 17671775.

-Maghraby A S, Gad H S, and Hafez M N. (1999): Topographical alterations and increased Anteginic exposure at the outer tegumental surface of *Schistosoma mansoni* adult worms as a consequence of Praziquntel treatment and UV-irradiation. The Egyptian Journal of Immunology, **6**(1): 133-141.

-McKerrow J H, Dvor'a'k J, Mashiyama S T, Braschi S, Sajid M, Knudsen G M, Hansell E, Lim K, Hsieh I, Bahgat M, Mackenzie B, Medzihradszky K F, Babbitt P C, and Caffrey C R. (2008): Differential use of protease families for invasion by schistosome cercariae. Biochimie., 90: 345-358.

-Pearce E J, La Flamme A, Sabin E, and Brunet L R. (1998): Down regulation of Th1 cytokine production accompanies induction of Th2 responses by a parasitic helminth, Adv. Exp. Med. Biol., 452: 67–73.

-Reitaman S, and Frankel S. (1957): A colourimetric method for the determination of serum glutamic oxaloacetic and glutamic pyruvic transaminases. Am. J. Clin. Pathol., 28: 56-63.

-Rosalki S B. (**1975**): Determination of serum gamma gultamyl transferase activity. Advances Clin. Chem. N.Y. Academic press., **17**: 53-55.

-Salah L, Khiereldin A A, Mansour M M, and Hussein F. (1976): Levels of some serum enzymes in patient with schistosomiasis. J. Trop. Med. Hyg., **79**: 270-274.

-Salih S Y, Bartlett A, and Voller A. (1978): Detection of antibodies by enzyme immunoassay in human *Schistosoma mansoni* infection: a clinical and chemotherapeutic study. Treponmand dizinund Parasitol., **29**: 409-412. -Santos T M, Johnston D A, Azevedo V, Ridgers I L, Martinez M F, and Marotta G B. (1999): Analysis of the gene expression profile of *Schistosoma mansoni* cercariae using the expressed sequence tqg approach. Mol. Biochem. Parasitol., 103: 79–97.

-Snedecor G W, and Cochron W G. (1989): Statistical methods. 8th ed., Lowa state Univ. press, Ames, Lowa, USA.

-Wales A, Kusel J R, and Jones J T. (1992): Inhibition of protein synthesis in irradiated larvae of *Schistosoma mansoni*. Parasite Immunol., 14(5): 513-30.

-Workineh T, and Asrat H. (2007): Serum cytokines of the 20Krad-irradiated *S. mansoni* cercariae vaccinated, primary and superinfected *Cercopethicus aethiops aethiops*. Experimental Parasitology, **115**; 121–126.

-Wynn T A, and Hoffmann K F. (2000): Cytokine regulation of granuloma formation in schistosomiasis. Parasitol. Today, **16**(11): 497–501.

-Xiao S H, Shen B, Jürg U, Jacques C, and Tanner M. (2002): The prophylactic effects of artemether against *Schistosoma japonicum* infections. Mem. Inst. Oswaldo Cruz., Rio de Janeiro, **97**(5): 717-724.

-Zeng D, Dick M, Cheng L, Amano M, Dejbakhsh-Jones S, Huie P, Sibley R, and Strober S. (1998): Subsets of Transgenic T Cells That Recognize CD1 Induce or Prevent Murine Lupus: Role of Cytokines. J. Exp. Med., 187 (4): 525-536.

-Zouain C S, Gustavson S, Silva-Teixeira D N, Contigli V C, Rodrigues J R, Leite M F, and Go'es A M. (2002): Human immune response in schistosomiasis: the role of P24 in the modulation of cellular reactivity to *Schistosoma mansoni* antigens.Hum. Immunol., **63**: 647-656. الوقاية ضد الإصابة ببلهارسيا المستقيم في الفئران باستخدام الأنتيجينات المحضرة من الديدان البالغة المعرضة للأشعة فوق البنفسجية مقارنته بالأنتيجينات الذائبة

> تامر محمد محمود سعد، أمل أحمد أبو بكر عمار و حازم كامل عبد العزيز سرحان قسم البحوث الطبية و الإشعاعية هيئة المواد النووية ، القاهرة، مصر

هدّفتُ الدراسةُ الحاليةُ لتَحرّي ديناميكية عوامل التنظيم المناعى في الفئر ان التي تم تحصينها من خلال الحقن تحت الجلد بكل من الانتيجينات الذائبة المحضرة للديدان البالغة و المستخلص الناتج من الديدان البالغة المعرضة للاشعة الفوق بنفسجية للوقاية ضد الاصابة ببلها رسيا المستقيم في الفئر ان.

ثم صُنّفت ذكور الفئران إلى أربعة مجموعات؛ المجموعة الأولى الضابطة (غير مصابة), المجموعة الثانية الإيجابية (مُصَابة), المجموعة الثالثة المحصنة ب 0.2 ملليتر (المحتوى على 100 ميكروجرام بروتين) من الانتيجينات الذائبة المحضرة للديدان البالغة , و المجموعة الرابعة المحصنة ب 0.2 ملليتر (المحتوى على 100 ميكروجرام بروتين) من الانتيجينات الذائبة المحضرة للديدان البالغة , و المجموعة الرابعة المحصنة ب 0.2 ملليتر (المحتوى على 100 ميكروجرام بروتين) من من الانتيجينات الذائبة المحضرة للديدان البالغة , و المجموعة الرابعة المحصنة ب 0.2 ملليتر (المحتوى على 100 ميكروجرام بروتين) من 100 ميكروجرام بروتين) من المستخلص الناتج من الديدان البالغة المعرضة للاشعة الفوق بنفسجية. مع الاخذ في الاعتبار انه قد تم تحصين الفئران في كل من المجموعتين الثالثة و الرابعة و الرابعة قبل اربعة السابيع من الاصابة حيث انه تم اصابة كل من المجموعة الثالثة و الرابعة ب 100 من العائل المصيب لبلهارسيا المستقيم لكل فأر من المجموعة الثالثة و الرابعة ب 100 من العائل المعارسيا المستقيم لكل فأر من المعموعة الثالثة و الرابعة من الاعائل المعائل العائل العائل العائلة و الرابعة و الرابعة قبل اربعة السابيع من الاصابة لكل فأر من المجموعات الثالثة و الرابعة من الامائل المحموية المحصيب لللهارسيا المستقيم لكل فأر من المجموعات الثالثة و الرابعة من الامائل المحمويان المعائل المحموية النوني المعنوي التائية و الرابعة من العائل المحمويان وذلك لتتبع التغيرات لكل فأر من المجموعات المصابة, بعد مرور ثمانى اسابيع من الاصابة تم ذبح الفئران وذلك لتتبع التغيرات لكل فأر من المجموعات المصابة, بعد مرور ثمانى اسابيع من الاصابة تم ذبح الفئران وذلك لتتبع التغيرات الناتجة فى الناتجة فى التحربة.

تم تتبع كل من التغيرات الطفيلية مثل عدد الديدان, عدد البيض لكل جرام من الانسجة الخاصة بالكبد والامعاء والتغيرات البيوكيميائية مثل تقييم النشاط الوظيفى لانزيمات الكبد (AST, ALT, ALP and γGT), ودراسة الاستجابة المناعية الخلوية من خلال قياس التغيرات الناتجة على نوعين من السيتوكين وهما عامل تنخر الورم-الفا والانترليوكين-10 والتغيرات المرضية لانسجة الكبد واخيرا التغيرات الناشئة فى الشكل الخارجى للديدان من خلال استخدام الميكروسكوب الالكترونى الماسح.

دلت النتائج ان التحصين بالمستخلص الناتج من الديدان البالغة المعرضة للاشعة الفوق بنفسجية قد اعطى وقاية افضل فى الفرق بنفسجية قد اعطى وقاية افضل فى الفئران المصابة ببلهارسيا المستقيم مقارنة باستخدام الانتيجينات الذائبة المحضرة للديدان البالغة هذا يؤيد ان استخدام الانتيجينات المشععة مما يستلزم البالغة هذا يؤيد ان استخدام الانتيجينات المشععة يعطى نتائج افضل من الانتيجينات غير المشععة مما يستلزم التوصيه باستخدام الاشعه فوق البنفسجية لتحضير اللقاحات للوقاية من مرض البالغة من مرض البالغة هذا يؤيد ان المتحدام الانتيجينات المشعفة يعطى نتائج افضل من الانتيجينات غير المشععة مما يستلزم التوصيه باستخدام الاشعه فوق البنفسجية لتحضير اللقاحات للوقاية من مرض البلهارسيا.