

Journal of Home Economics

http://homeEcon.menofia.edu.eg

ISSN 1110-2578

StudyThe Potential EffectsOfSomePlant Parts InRaisingTheFertilityLevelIn MaleRats

Mai M. Khafagy

Department of Nutrition and Food Science, Faculty of Home Economics, Minoufiya University, Shebin El-kom, Egypt

Abstract : This study was conducted to investigate the effect of alpinia(Alpiniaofficinarum) and valerian (Vaierianaofficinalis) powder on fertility level in male rats. Thirty mature Sprague dawley male rats were randomly distributed into equal six groups. Group (1) was negative (normal) control and group (2) was injected with a dose of cadmium chloride (Cdcl₂, 0.1%) at 0.1ml/100g Body weight, and the group was a positive control.Rats of the other three groups were injected with Cdcl₂ and fed into the powder of the plantalpinia valerian with 5% and their mixture. At the end of the experiment, blood samples were collected for determination of serum levels of testosterone (T), follicle-stimulating hormone (FSH) and luteinizing hormone (LH), The testicles were extracted for a pathological examination and measured the activity of antioxidant enzymes. The results showed that consuming the powder and mixture of alpiniaandvalerianat 5% for 4 weeks caused asignificant (P \leq 0.05) increases in serum levels of T, FSH and LH hormones and relative weight of testes as compared to control positive group. There was also increased tests tissue antioxidant activities associated with alleviation of testicular degeneration.Inconclusion,the study recommendd that using some plant parts such as alpinia and valerianin food, may be useful for male patients with low fertility and oxidative stress.

Key words:Cadmium chloride, luteinizing hormone (LH), fertility level, follicle -stimulating hormone(FSH).

Introduction

Non Fertility is one of the major health problems in life and approximately about 30 percent of this problem is due to male factors (Isidoriet al., 2006). Several factors can interfere with the process of spermatogenesis; reduce sperm quantity and quality and decrease male fertility. Not only semen deficiency or abnormality (testicular dysfunction) and anatomical abnormalities in the male reproductive (obstructive azoospermia) have been discussed system in complementary alternative medicine evidences as causes of male infertility, but also decreased libido and erectile dysfunction because of their general effect on the impairment of sexual functions (Weiss et al., 2011 and Nejatbakhshet al., 2012).

Many diseases such as coronary heart diseases, diabetes mellitus and chronic liver diseases as well as insufficient vitamins intake have deleterious effect on spermatogenesis and production of normal sperm (Mosher and Pratt,1991; Mahgoup and EL-Medany,2001; Agbajeet *al.*, 2007 and Abdulbariet *al.*, 2009).However, intake of natural antioxidants with vitamins E and C Protected sperm DNA from oxidative stress in rat testes (Jedlinskaetal., 2006).

Plants are considered to have valuable health promoting effects mainly due to the high levels of wide range of antioxidant compounds present in their tissues (Liu,2003 and Moselhy and Ali,2009).alpinia and valerianare most abundant in potent natural antioxidant polyphenols and flavonoids.

Alpiniabelong to the ginger family, cultivated in Southeast Asia. It originated in China, where its name ultimately derives.alpiniaused as, remedial properties, pharmacological effects. It is commonly used for anti-inflammatory, antihyperlipidemic bioactivity, anticancer, its dysmenorrhea, osteoblast, anti-influenza virus activity, antibiotic resistance, antimicrobial effect and male infertility. The results from this study was shown that alpiniais a multi-purpose medicinal candidate. While alpiniahas been used in traditional medicine for many centuries, further clinical trials are needed to confirm its remedial use.Major chemical constituents of alpiniainclude volatile oil, diaryheptanoid,sterol and flavonoids .The chemical components of this plant are galangoflavonoid, 1'S-1'-acetoxychavicol acetate ,phenylpropanoids and phydroxybenzaldehyde, acetoxycineoles (trans and cis)-2-and 3acetoxy-1, 1, 8-cineoles, 1'-acetoxychavicol acetate (galangal acetate), β -Sitosteroldiglucoside (AG-7) and β -sitsterylArabinoside (AG-8) ,The phenylpropanoids. (Adams, 2011; Miraj, 2016 andMak, 2013).

Valerian is a perennial flowering plant, with heads of sweetly scented pink or white flowers that bloom in the summer and can reach a height of 1.5 metres (5 ft). Valerian flower extracts were used as a perfume in the 16th century. Valerian has been used as a medicinal herb since at least the time of ancient Greece and Rome. Hippocrates described its properties, and Galen later prescribed it as a remedy for insomnia. compounds detected in valerian that may contribute to its method of areAlkaloids: actinidine, chatinine, shyanthine, valerianine, and action valerine, Isovaleramide may be created in the extraction process., gammaaminobutyricacid (GABA), Isovalericacid, Iridoids, including valepotriates: isovaltrate and valtrateSesquiterpenes (contained in the volatile oil): valerenic acid, hydroxyvalerenic acid and flavanones: hesperidin, 6-methylapigenin, and acetoxyvalerenic acid, linarin(Yuan et al, 2004; Shohet, 2009 and Van et al., 2015).

The present study was designed to determine the impact of the alpiniaand valerian powderplant to increasing fertility in male rats injected with cadmium chloride.

Materials and Methods

Materials

-**Plants** (Alpinia and valerian) were obtained fromAgricultural Seed, Spices and Medicinal Plants Co. (Harras), Cairo, Egypt.

- Experimental animals

Thirty adult male albino rats, Sprague Dawley, weigheing (210-215 g) were purchased from Medical Insects Research Institute, Dokki, Cairo, Egypt. Rats were housed in environmentally controlled atmosphere and were fed on standard diet according to AIN-93 guidelines (**Reeves** *et al.*, **1993**)in Animal laboratory in Faculty of Home Economics.Minoufiya University.

-All chemicals, solvents and buffers in analytical grade, cadmium chloride, vitamin and salt mixtures components used for rats feeding were purchased from El-Gomhoriya Company for Trading Drugs, Chemicals and Medical Instruments Cairo, Egypt. Casein was obtained from Morgan Chemical Co., Cairo, Egypt.

Methods

Alpinia and valerian powder preparation: Alpinia and valerian were powdered by electric grinder (Moulinex, France), packed in dusky stoppard glass bottles until use at 4°C.

Basal diet: The basic diet prepared according to the following formula as mentioned by **AIN**, (1993) as follow: protein (10%), corn oil (10%), vitamins mixture (1%), mineral mixture (4%), choline chloride(0.2%), methionine (0.3%), cellulose (5%), and the remained is corn starch (69.5%). The used vitamin mixture component was that recommended by **Campbell**, (1963) while the salts mixture used was formulated according to (**Hegested***et al.*,1941).

Induction of rat fertility

Normal healthy male albino ratswere injected by cadmium chloride (Cdcl₂, 0.1%) at 0.1ml/100g body weight, twice during the experiment (**Rekhaet al.,2009**),Also itis a teratogen which is commonly used in industry.Although it is well known to cause toxicity in testes,kidney, heart and liver. Cadmium, a toxic heavy metal is an effective short-and ion cadmiuma toxic heavy metal with short and long term effects particularly showing accumulation in organs as kidney, liver, brain and testis(**Holt and Webb,1987**).

Experimental design

All rats were fed on standard diet for one week for adaptation then rats were randomly divided into two main groups, the first group, negative control group (n=6) fed standard diet, and the second group: fertility groups (n=24) were injected with a dose of Cadmium chloride $(Cdcl_2, 0.1\%)$ at 0.1ml/100g body weight, twice during the experiment (Rekhaet al., 2009) and divided into four sub groups (6 rats per each), as follow: subgroup1: positive control group fed standard diet and sub group 3,4 and 5 fed on standard diet containing 5 % of alpiniaor valerian and their mixture, respectively. At the end of the experiment, rats were fasted overnight and anesthetized with diethyl ether. Blood samples were collected into a dry clean centrifuge glass tubes. Serum was separated by centrifugation at 4000 rpm for 15 minutes at room temperature according to Schermer (1967) Serum was carefully aspirated and transferred into clean quiet fit plastic tubes and kept frozen at $(-20 \text{ C}^{\text{O}})$ until analysis.

Hormonal assay:

Serum testosterone concentration was measured by enzymelinked immunosorbant assay (ELISA) according to **McCann and Kirkish (1985).** In brief, the unknown or standards samples were incubated with radioactive iodine labeled testosterone in antibody-coated tubes. After incubation, the liquid contents in the tubes were withdrawn and the bound radioactivity was determined using gamma counter. The serum total testosterone levels were then calculated. Serum levels of follicle-stimulating hormone (FSH) and luteinizing hormone (LH) hormones were determined by an enzyme-linked immunosorbent assay (ELISA) Using specific commercial kits (Amersham, Buckinghamshire, UK) According the method described by **Ballesteret al., (2004).**

Histological procedure

Specimens from liver were collected after fixing in formalin, embedded in paraffin,4-6 thick sections were prepared and stained with hemetoxlin and eosin according to **Bancroft** *et al.*, (1996)

The fixed specimens of testes were then trimmed, washed and dehydrated in ascending grades of alcohol. These specimens were cleared in xylene, embedded in paraffin, sectioned at 4-6 microns thickness and stained with Hematoxylin and Eosin (H & E) then examined microscopically according to **Carleton (1978).**

Statistical analysis

The data were statistically analyzed using a computerized costat program by one way ANOVA. The results are presented as mean \pm SD. Differences between treatments at p \leq 0.05 were considered significant according to **Snedecor and Cochran (1986)** using computerized SPSS program.

Results and Discussion

Table (1): Effect of alpiniaand valerian and their mixture combination on serum levels of total testosterone (T),FSH and LH hormones in rats with testicular damage induced by Cadmium Cloride.

Groups	Serum levels of hormones(Mean±SD,ng/ml)		
	Т	FSH	LH
Group(1):negative control	4.70 ^a ±0.03	9.95 ^a ±0.3	1.95 ^a ±0.4
Group(2):positive control	2.15 ^c ±0.01	5.65 ^c ±0.2	$0.95^{d} \pm 0.3$
Group(3):5% alpinia	$2.65^{\circ} \pm 0.02$	6.69 ^c ±0.4	1.33 °±0.1
Group(4):5% valerian	$3.55^{a} \pm 0.01$	$7.75^{b} \pm 0.02$	1.75 ^b ±0.03
Group(5):5% mixture	$4.55^{a} \pm 0.04$	9.70 ^a ±0.3	1.90 ^a ±0.3

MeansWith Different Superscript Letters In The Same Column Are Significant Differentat $P \le 0.05$. Mixture Mean Alpinia Plus Valerian By Equal Parts.

Table (2): Effect of alpiniaand valerian and their mixture on weights of Liver and Testis in rats with testicular damage induced by Cadmium Cloride.

Groups	Relative weight of organs(g/100g b.wt)		
	Liver	TESTIS	
	Mean ±SD	Mean ±SD	
Group(1):negative control	1.634 ^e ±0.073	1.56 ^a ±0.05	
Group(2): positive control	2.5 ^a ±0.158	0.90 ^d ±0.03	
Group(3): 5% alpinia	2.35 ^b ±0.079	1.25 °±0.06	
Group(4): 5% valerian	2.2 ^c ±0.090	$1.35^{b} \pm 0.04$	
Group(5): 5%mixture	$2.05^{d} \pm 0.079$	$1.45^{b} \pm 0.02$	

Means with different superscript letters in the same column are significant different at P \leq 0.05. Mixture Mean Alpinia Plus Valerian By Equal Parts.

Table (3): Effect of alpiniaand valerianand their mixture on activity of testicular superoxide dismutase (SOD), glutathione peroxidase (GPx) and catalase (CAT).

	SOD (u/mg protein)	GPX (nmol/min/mg protein)	CAT (nmol/min/mg protein)
	Mean ±SD	Mean ±SD	Mean ±SD
Group(1):negativencontrol	22.09 ^a ±0.5	244.5 ^a ±8.6	372.9 ^a ±9.5
Group(2):positive control	$11.20^{d} \pm 0.3$	$136.6^{d} \pm 8.5$	290.5 ^d ±8.2
Group(3):5% alpinia	$16.25^{\circ}\pm0.6$	180.6 ^c ±6.2	305.6 ^c ±9.2
Group(4)5% valerian	$19.25^{b} \pm 0.9$	198.6 ^b ±6.3	325.6 ^b ±8.6
Group(5)5%mixture	$1.25^{a} \pm 0.8$	212.6 ^b ±8.8	367.2 ^a ±7.3

Means with different superscript letters in the same column are significant different at $P \le 0.05$. Mixture Mean Alpinia Plus Valerian By Equal Parts.

Results

Tables (1-3) show the results in cocern to the effect of alpinia and valerian and their mixture at 5% level to male rats with testicular damage induced by $Cdcl_2$ significantly($P \le 0.05$) increased the weight of liver and testes; normalized serum levels of testosterone, FSH and LH hormones . There were also significant increases ($P \le 0.05$) of antioxidant enzyme activities in testicular tissue. These findings were similar to those of Williamsonet al., (1996) who reported that medicinal plants have been reported to possess anti fertility effects by various mechanism of actions. One of the major action is their effect on sex hormones particularly for suppressing fertility, regularizing menstrual cycle, relieving dysmennoroea, treating enlarged prostate, menopausal symptoms. Moreover plants with estrogenic property can directly influence pituitary action by peripheral modulation of luteinzing hormone (LH) and follicle stimulating hormone (FSH), decreasing their secretions and blocking ovulation (Brinker,1997).looking forward to the tradition of usingherbal medicines, which have minimum and lessside effects(Jain et al., 2012). However, in the recent past much interesthas been shown to control regulation f fertility by using medicinal plants (Chowdhuryet al.,2001), fertility regulation comprising contraceptionand management of infertility forms animportant component of reproductive health(AllagandRangari, 2002).

There were also a significant decrease in malondialdehyde (MDA) level and marked increases in reduced glutathione (GSH), glutathione peroxidase (GPx) and catalase (CAT) activities in rats treated with testicular damage induced by Cdcl₂.Alpiniarhizome showed a concentration- depent radical scavenging activity by inhibiting diphenylpicrylhydrazyl (DDPH)- free radical, also the hydroalcoholic extract prepared by hot maceration process showed better reducing and total antioxidant activity . The activities of superoxide dismutase (SOD), catalase (CAT) and glutathione peroxidase (GPx) were dose dependently enhanced in cells treated with the extract (**Srividyaet** al., **2010**).

Thy dry root and rhizome of Alpiniahas long been used in traditional chinese medicine for its antioxidant, anti diabetic ,anti cancer, anti diarrhoea, anti inflammatory and anti co agulation effects (Xieet al., 2013). Antioxidant activity of the plants is attributed to their

phytochemicals such as flavonoids, phenolic acids and polyphenolic compounds. They play an important role in cancer, emphysema, cirrhosis, atherosclerosis, aging and various other degenerative diseases by neutralizing free radicals naturally occuring in human metabolism, lead reducing the oxidative damage(Soong and Barlow, 2004 and Patricia et al., 2005)Therefore, they can be used as their possible utilization in foods or functional foods and pharmaceutical supplements.Valeriangrown in Turkey was studied in this work. Plant material was dried, powdered and extracted with methanol. Antioxidant activity of the methanolic extract of Valerianawas determined by different antioxidant activity methods such as DPPH radical scavenging assay, Cupric reducing antioxidant capacity assay and Ferric reducing antioxidant capacity (Apaket al., 2004 and Soong and Barlow, 2004) Histopathologicalexamination of Testis :

Histopathologicalexamination of the testis of normal control rats showed normal histological structure. Microscepically, testis of rat from group 1 showed the normal histological structure of seminiferous tubule with normal spermatogoneal cells and complete spermatogenesis (photoes 1 and 2). However, some examined sections from group 2 revealed slight degeneration and desquamation of spermatogoneal cells lining seminiferous tubules (Photo. 3), Testis of rats from groups 3, 4 and 5 revealed no histopathological changes (Photo.4,5and 6).

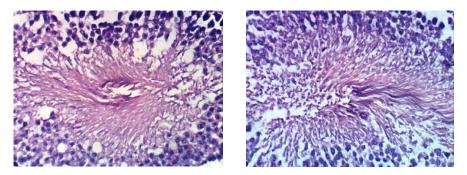

Photo.(1&2): Testis of rat from group 1 showing the normal histological structure of seminiferous tubule with normal spermatogoneal cells and complete spermatogenesis (H&E X 400).

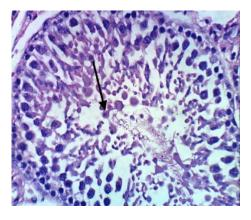

Photo.(3): Testis of rat from group2 showing slight degeneration of spermatogoneal cells lining seminiferous tubules (H&E X 400).



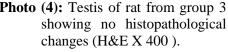

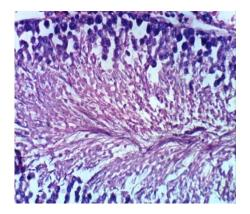

Photo(5):Testis of rat from group 4 showing no histopathological changes (H&E X 400).

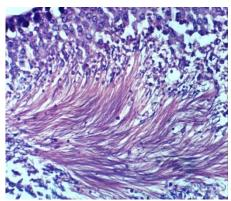

Photo(6):Testis of rat from group 5 showing no histopathological changes (H&E X 400).

Histopathological examination of liver

Microscopically, liver of rats from group 1 showed the normal histological structure of hepatic lobule (Photoes7and8). Meanwhile, liver of rats from group 2 revealed cytoplasmic vacuolation of hepatocytes, portal oedema and inflammatory cells infiltration (Photoes9and10). However, liver of rats from group 3 revealed no changes except binucleation of hepatocytes (Photo.11). Examined sections from group 4 showed cytoplasmic vacuolation of hepatocytes (Photo. 12and13), binucleation of hepatocytes (Photo. 14) and Kupffer cells activation (Photo. 15). Moreover, liver of rats from group 5 revealed slight cytoplasmic vacuolation of some hepatocytes (Photoes16and17) and congestion of hepatic sinusoids (Photo. 18).

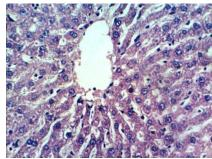

Photo. (7): Liver of rat from group 1 showing the normal histological structure of hepatic lobule (H & E X 400).

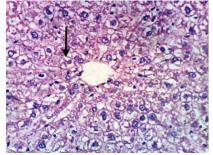

Photo. (9): Liver of rat from group 2 showing cytoplasmic vacuolation of hepatocytes (H & E X 400).

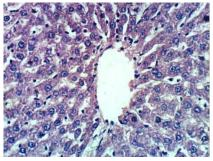

Photo. (8): Liver of rat from group 1 showing the normal histological structure of hepatic lobule (H & E X 400).

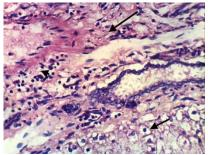

Photo. (10): Liver of rat from group 2 showing cytoplasmic vacuolation of hepatocytes, portal oedema and inflammatory cells infiltration (H & E X 400).

Journal of Home Economics, Volume 26, Number (3), 2016

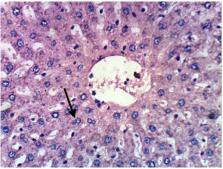

Photo. (11): Liver of rat from group 3 showing binucleation of hepatocytes (H & E X 400).

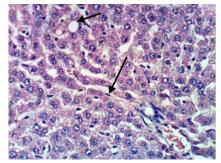

Photo. (13): Liver of rat from group 4 showing cytoplasmic vacuolation of hepatocytes and Kupffer cells activation (H & E X 400).

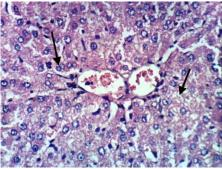

Photo. (12): Liver of rat from group 4 showing cytoplasmic vacuolation of hepatocytes and binucleation of hepatocytes (H & E X 400).

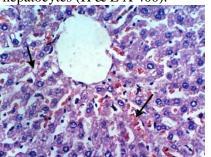

Photo. (14): Liver of rat from group 5 showing slight cytoplasmic vacuolation of some hepatocytes and congestion of hepatic sinusoids (H & E X 400).

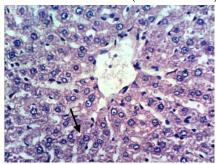

Photo. (15): Liver of rat from group 5 showing slight cytoplasmic vacuolation of some hepatocytes (H & E X 400).

In conclusion, the study therefore recommends that both Alpinia and Valerianplant be used to improve and raise the level of fertility, while no improvement in hepatic tissue is evident through pathological screeing. it is clear that medicinal plants play an important role as anti fertility agents. Despite of various commercially available oral contraceptives in the market, herbal anti fertility agents shows promising output by minimizing the number of adverse drug properties. Current research towards traditional medicine is growing rapidly because of its safety and less cost consumption.

References

Abdulbari,B.; Al Ansari, A.A.; Zirie, M. and AL Hamaq,O.A.A. (2009): Is male fertility associated with type 2 diabetes mellitus? Inter.J.Urol.Nephrol.; 41(4): 777-784.

- Adams, L.S. (2011): Whole blueberry powder modulates the growth and metastasis of MDA-MB-231 triple negative breast tumors in nude mice, The Journal of Nutrition, 141(10) : 1805-1812.
- Agbaje , I.M.; Roger, D.A.; Mc-Vicar, C.M.; Mc-Clure, N.; Atkinson, A.B.; Mallidis. C. and Lewis S.E.M. (2007): Insulin dependent diabetes mellitus: implications for male reproductive function. Hum. Exper. Repord.; 22(7): 1871-1877.
- AIN. American Institute of Nutrition. (1993). Purified diet for laboratory Rodent, Final report. J. Nutrition. 123:1939-1951.
- Allag ,I.S .and Rangari, K.(2002):Extragenomic action of steroids on spermatozoa. Prospects for regulation of fertility. Health Popul.,25(1):38-44.
- Apak, R.;Güçlü, K.; Özyürek, M. and Karademir, S.E. Novel (2004): Total antioxidant capacity. Index for dietary polyphenols and vitamins C And E, using their cupric ion reducing capability in the presence of neocuproine: CUPRAC Method, J. Agric. Food Chem., 52: 7970-7981.
- Ballester,J.;Munoz,M.C.;Dominguez,J.;Rigaue,T.;Guinovart,J.J.an d Rodriguez,J.E.(2004):Insulin-dependent diabetes affects testicular function by FSH-and LH-linked mechanisms.J.Androl.;25(5):706-719.

- **Bancroff, D.;Steven, A . and Tunner,R.(1996):** Theory and Practices of Histological Technique,4thEd.Churchill Livingstone Edinburg, London, Melbourn.
- Brinker ,F. (1997): Inhibition of endocrine function by botanical agents, antigonadotropic activity. Br. J. Phytother.; 4:123-145.
- Campbell, J. A. (1963). Methodology of Protein Evaluation. RGA Nutr. Document R. 10 Led.37.June meeting, New York.
- **Carleton,H.(1978):** Carleton's Histological Technique ,4thEdition ,London,Oxford University press,NewYork,Toronto.
- Chowdhury ,S.R.; Gupta ,C.M.; Kamboj ,V.P. (2001): Current status in fertility regulation: Indigenous and modern approaches.Central Drug Research Institute, Lucknow;.
- Hegested, D.; Mills, R. and Perkins, E. (1941). Salt mixture .J. Biol. Chem, 138:459 222.
- Holt, D. and Webb, M. (1987): Teratogenicity of ionic cadmium in the Wistar rat. Arch. Toxicol., 59(6):443-447.
- **Isidori ,A.M.; Pozza,C.;Gianfrilli,D.andIsidori,A.(2006):** Medical treatment to improves sperm quality.J.Reprod.Biomed.;12:704 714.
- Jain ,S.; Jain,A.; Paliwal ,P. and Solanki ,S.S. (2012): Antifertility effect of chronically administered *Tabernaemontana divaricate* leaf extract on male rats. Asian Pac. J. Trop. Med.,5(7):547-551.
- Jedlinska,M.; Bomba,G.; Jakubowski,k.; Rotkiewicz,T.; Jana,B.andPenkowski,A.(2006): Impact of oxidative stress and supplementation with vitamins E and C on tests morphology in rats.J.Reprod.,52:203-209.
- Liu,R.H.(2003): Health benefits of plants are from additive and synergistic combinations of phytochemicals.Am.J.Clin.Nutri.; 78:517S-520S.
- Mahgoup and EL-Medany,2001; Evaluation of chronic exposure of the male rat reproductive system to the insecticide methomyl.Pharmacol.Res.,44(2):70-83.
- Mak, K.K. (2013):Pterostilbene, a bioactive component of blueberries, suppresses the generation of breast cancer stem cells within tumor microenvironment and metastasis via modulating NF-kappaB/microRNA 448 circuit. Molecular Nutrition & Food Research.57(7): 1123-1134.

- McCann, D. and Kirkish, L. (1985): Evaluation of free testosterone in serum. JClin. Immunoassay., 8:234-236.
- **Miraj, S. (2016):** Study of anti bacterial, anti mycobacterial, anti fungal, and anti oxidant activities of *Alpiniaofficinarum*: A review, Der Pharmacia Lettre.; 5:108-110.
- Moselhy.S.S.andAli,H.K.H.(2009): Hepatoprotective effect of cinnamon extracts against carbon tetrachloride induced oxidative stress and liver injury in rats .Biol.Res.,42:93-98.
- Mosher, W.D. and Pratt, W.F. (1991): Fecundity and infertility in the United States: incidence and trends. J. Fertil.; 56:192-193.
- Nejatbakhsh, F.; Nazem, E.;Goushegir, A.; Isfahani, M. M.; Nikbakht N.A., and Baygom ,S.M. (2012): Recommended foods formale infertility in Iranian traditional medicine. Iranian Journal of Reproductive Medicine, 10:511–516.
- Patricia, I.; Oteiza, A.G.; Erlejman, S.; Verstraete, V.; Keen, C.L. and Frag, C.S.(2005): Flavonoid-membrane interactions: A protective role of flavonoids at the membrane surface. Clinical Developmental Immunology, 12: 23–25.
- Prakash, D.; Upadhyay, G.; Singh, B.N.and Singh, H.B.,(2007): Antioxidant and free radical-scavenging activities of seeds and agri-wastes of some varieties of soybean (*Glycine max*). Food Chem., 104: 783–790.
- Reeves, P.G.; Nielsen, F.H. and Fahey, G.C. (1993). AIN-93 purified diets for laboratory rodents: final report for the American Institute of Nutrition adhoc writing committee on the reformulation of the AIN-76A rodent diet. Journal of Nutrition, 123: 1939-1951.
- Reka,D.K.;Nyanatara,A.K.;Ramswamy,C.;Sheila,R.P.;Ramesh,B.M .andVenkappa,S.M.(2009): "Infertility in male wistar rats induced by cadmium chloride: Role of ascorbic acid".Journal of Chinese Medicine,41(11):616-621.
- Schermer, D. (1967): The Blood Morphology of Laboratory Animal.Longmans, Printed in Great Britain, Green and Co.Ltd.,PP.550.
- Shohet, D. (2009): Changes in valerenic acids content of valerian root (*Valerianaofficinalis*, *L*.) during long-term storage". Food Chemistry, 115 (1): 250–253.

- **Snedecor,G.W.andCochran,W.G.(1986):** Statistical Methods,4th Ed.lowa State University Press, Ames,Iowa,USA.Page91.
- Soong, Y.Y. and Barlow, P.J.(2004): Antioxidant activity and phenolic content of selected fruit seeds, Food Chemistry, 88: 411–417.
- Srividya,A.R.; Dhanabal,S.P.;Misra,V.K.;Suja,G.(2010): Antioxidant and antimicrobial activity of *Alpiniaofficinarum*.Indian. J. Pharm .Sci; 72(1):145-148.
- Van, D. C. J.; Pen, I.; Staal, M.; Stavenga, D. G. and Elzenga, J. T. M. (2015): "Competition for pollinators and intra-communal spectral dissimilarity of flowers". Plant Biology, 18: 56.
- Weiss, D. A.; Harris, C. R. and Smith, J. F. (2011): The use of complementary and alternative fertility treatments. Current Opinion in Obstetrics and Gynecology, 23: 195–199.
- Williamson, E.M.; Okpako,D.T. and Evans,F.J.(1996): Pharmacological methods in phytotherapy research: Selection preparation and pharmacological evaluation of plant material.Ltd.,London, 1:191-212.
- Xie,Z.S.;Xu,X.J.; Xie, C.Y.; Huang, J.Y.; Yang, M.and Yang,
 D.P.(2013): Volatile Components of Rhizomes
 Alpiniaofficinarum using three different extraction methods combined with gas chromatography- mass
 spectrometry.J.Pharm.Anal, 3(3):215:220.
- Yuan, C.S.;Mehendale S, Xiao, Y.; Aung, H.H.; Xie, J.T.andAng, M.K .(2004): The gamma-aminobutyricacidergic effects of valerian and valerenic acid on rat brainstem neuronal activity. AnesthAnalg, 98 (2): 353–8.

الدراسات المحتملة لبعض الأجزاء النباتية فى رفع مستوى الخصوبة فى الفئران

می محمود خفاجی					
قسم التغذية وعلوم الأطعمة كلية الاقتصاد المنزلي جامعة المنوفية مصر.	i				

الملخص العربي

صممت هذه الدراسة لمعرفة التأثيرات المحتملة لبعض الأجزاء النباتية لنباتات الناردين والخولنجان على مستوى الخصوبة في ذكور الفئران. تم توزيع ثلاثونمن ذكور الفئران بطريقة عشوائية إلى خمس مجموعاتمتساوية استخدمت المجموعة الأولى كمجموعة ضابطة سالبة (فئران سليمة), وتم حقن فئران المجموعة الثانية بجرعة من كلوريد الكادميوم (١مل/كجم من وزن الجسم) داخل التجويف البريتوني, وكانت مجموعة ضابطة موجبة (فئران مصابة), وتم حقن فئران المجموعات الثلاثة الأخرى بكلوريد الكادميوم كذلك ,والتي تغذت على مسحوق نباتات الناردين والخولنجان ومخلوط منهم بنسبة ٥% من الوجبة الأساسية .وفي نهاية التجربة تم تجميع عينات الدم لقياس مستوى كل من هرموناتالتستيستيرون الكلي و هرمون

Hormone, LuteinizingFollicle Stmulating Hormone (FSH) ((LH) كما تم إجراءالفحص المستوباثولوجي و قياس نشاط الإنزيمات المضادة للأكسدة

كما لم إجراء المحتص المهسوبا ولوجي و فيش تساط المريفات المصادة للإلسان وخليطما بأسريفات المصادة للإلسان وخليطهما بأسبة الخصية. وأظهرت النتائج أن إعطاء مسحوق نباتات الناردين والخولنجان وخليطهما معا بنسبة (٥%) لمدة ٤ أسابيع أدى إلى زيادة معنوية في مستويات هرموناتالتستوستيرون, FSH و LH .وكانت هناك زيادة معنوية في وزن الخصيتين بالمقارنة بالمجموعة الضابطة الموجبة (المصابة) كما أدى تناول مسحوق النباتات إلى زيادة نشاط الإنزيمات المضادة للأكسدة بأسرجبة الخصية و وكنت هرموناتالتستوستيرون, الموجبة (المصابة) كما أدى تناول مسحوق النباتات إلى زيادة نشاط الإنزيمات المضادة للأكسدة بأسجة الخصية و وكذلك تحسن ملحوظ في التغيرات المستوبا ولوجية الضارة التي سببها كلوريد الكادميوم. وتوصي الدراسة أن تناول مسحوق نباتات الناردين والخولنجان في الغذاء قد يكون الكادميوم. وتوصي الدراسة أن تناول مسحوق نباتات الناردين والخولنجان في الموريد الكادميوم. وتوصي الدراسة أن تناول مسحوق نباتات الناردين والخولنجان و الخولنجان مويدا الموريد الكاميدي الموريد الكادميوم. وتوصي الدراسة أن تناول مسحوق نباتات الناردين والخولنجان و الموريد الكادميوم. وتوالي موري الخوليزيان الموريد الكادميوم. وتوصي الدراسة أن تناول مسحوق نباتات الناردين والخولنجان في الغذاء قد يكون الكادميوم. وتوصي الدراسة أن تناول مسحوق نباتات الناردين والخولنجان في الموريد الكاديون الكادميوم. وتوصي الدراسة أن تناول مسحوق نباتات الناردين والخولنجان موريا للمرضى الكاديون الذين يعانون من ضعف الخصوبة الناتج عن الإجهاد التأكسدي.

التغيرات الهيستوباثولوجية