IMMUNOHISTOCHEMICAL STUDY OF ESTROGEN AND PROGESTERONE RECEPTORS IN DIFFERENT SIZE CLASSES OF OVARIAN FOLLICLES IN DROMEDARY CAMELS

A.M. SALEH *; E.A. ABDELHAFEZ* and D.R.I. DERAR **

* Dept. of Anatomy and Histology, Fac. Vet. Med., Assiut University

** Dept. Theriogenology, Fac. Vet. Med., Assiut University

ABSTRACT

The present study aimed to investigate the normal distribution of estrogen (ER α) and progesterone (PR) receptors in the different classes of the ovarian follicles of the shecamel and their relation with the serum and follicular estrogen and progesterone hormonal level. The ER α and PR were detected using an indirect immunohistochemistry method (streptavidin-biotin immunoperoxidase method). Serum and follicular hormone levels were measured by radioimmunoassay. ERa was **Received at: 8/6/2012** detected at low amounts in the follicular cells of the primordial, primary follicles and corpora lutea while, detected at moderate in the secondary follicles and high in the oocytes and in the tertiary follicles. On other hand, PR was detected in low reaction Accepted: 25/8/2012 in secondary follicles and tertiary follicles. Moreover, it was estimated in a moderate reaction corpora lutea and corpora albicantia and stroma cells and in a strong reaction in the blood vessels. Estrogen concentration in both follicular fluid and serum correlated negatively (not significantly) with the size of the follicle while a positive non significant correlation was found between serum progesterone and the size of the corpus luteum. Serum and follicular fluid estrogen was higher in follicles exceeding 15 mm more than the lesser follicular categories. Slight difference in the concentration of estrogen was found between follicles less than 10 mm in diameter and those between 10 - 15 mm. The expression of ER and PR and the secretion of their specific hormones in the ovary of she-camel were not always correlated with the presence of the hormones.

Key words: Immunohistochemistry, ER, PR, Camel ovary.

INTRODUCTION

Steroid hormones are important regulators of reproductive processes in female mammals. Estrogens and progesterone receptors mediate respectively the action of estrogens and progesterone by regulating transcription target genes. Estrogens possess an intrafollicular action by stimulating in synergic manner with FSH the aromatase activity (Adashi *et al.*, 1982 and Fitzpatrick and Richards, 1992). They increase granulosa proliferation (Palter *et al.*, 2001) and are essential to GnRH receptor expression in the growing ovarian follicles (Kogo *et al.*, 1999).

Receptors for estrogen (ER) are expressed as 2 structurally related subtypes in mammals, ER α and ER β , which are encoded by 2 distinct genes. The existence of these 2 subtypes may partly explain the selective action of estrogen in different target tissues and in the same tissue in different physiological statuses (Conneely, 2001). Studies on several species have confirmed the differential distribution of these 2 receptors in the ovary: ER β was detected mainly in granulosa cells, whereas ER α was detected in theca cells, stromal cells, and germinal epithelium (Pelletie and Al-afy. 2000; Van den Broeck *et al.*, 2002; Berisha *et al.*, 2002; Amrozi *et al.*, 2004; Sanchez-Criado *et al.*, 2005 and Salvetti *et al.*, 2007). Progesterone plays a major role in controlling

ovulation and pregnancy (Graham *et al.*, 1997). The importance of estrogen and progesterone receptors in the female reproductive function was revealed by many authors in different mammalian ovaries. There is a shortage in the studies dealing with the role of these receptors and their distribution in the ovarian follicles of she-camel. Therefore, the present study aimed to investigate the normal distribution of estrogen and progesterone receptors in the different classes of the ovarian follicles in the she-camel and their relation with the serum and follicular estrogen and progesterone hormonal level.

MATERIALS and METHODS

Collection of samples

Ovaries of 35 adult female one-humped camels (*Camelus dromedarius*) slaughtered at a Cairo abattoir, were collected immediately after slaughter. The period from November to April was taken as the peak breeding season, while May-October was considered as the low breeding season.

Pre-slaughter information regarding the nutritional or reproductive status of these camels was not available. After cleaning each ovary off the extraneous tissue, diameter of Graafian follicles was measured using Vernier Calipers. On the basis of their size, follicles were

classified into three groups viz. small (5-9 mm) and large (10-20 mm). Fluid from each follicle was aspirated aseptically and stored at -20° C. Animals having ovaries with any pathological lesions, or those with cystic follicles (>20 mm in diameter; Tibary and Anouassi, 1996) were not included in the study. Before slaughter, about 15 ml peripheral blood was collected from each animal, serum was separated and stored at -20° C for hormonal analysis.

Histological and immunohistochemsitry:

Ovaries of non-pregnant she camel were collected and fixed in 4% neutral buffered formalin for 18-20 hours at 4°C, and then washed in phosphate-buffered saline and processed for paraffin embedding. Histological slides of 5 μ m in thickness from each ovary were stained with haematoxylin and eosin for histological examination.

An indirect immunohistochemistry method (as described by Salvetti, (2004)) was used to detect estrogen receptor (ER α) protein and progesterone receptor (PR) protein using antibodies obtained from (Dako - Life Trade, Cairo, Egypt). Follicles were classified according to the criteria listed in the Nomina Histologica into the following groups: secondary, tertiary, atretic, and cystic follicles (Nomina Histologica, 1994).

Immunoassay for hormones

Blood serum and follicular fluid samples were analyzed for progesterone, estrogen, through EIA technique, using a Microstrip Elisa Reader (Stat-Fax-303, Awareness Technology, Inc.). Progesterone and estradiol concentrations were determined by using kits from Bremancos Diagnostic INC–GmbH, Germany (Cat. # BC-1113 & BC-1111, respectively). The lowest detectable level of progesterone during this test was 0.05 ng/ml, while the cross reactivity with other steroid hormones was <0.74%. For estradiol, the lowest detectable level was 5.9 pg/ml and cross reactivity with other steroids was <2.10%.

Statistical analysis:

Statistical analysis of the collected data was carried out according to procedures of completely random design, SAS (1995).

RESULTS

Morphologically, the ovary of the she-camel was flattened, lobulated measuring 3.17, 2.21 and 0.8 cm length, width and thickness respectively. Both right and left ovaries exhibited follicles in various stages of development, including primordial, primary, secondary and tertiary follicles, corpora albicantia, and late CL, as well as follicles with different degrees of atresia. The

measurements of the different follicles and corpora lutea during different stage of the estrus cycle were summarized in (Table. 1) and the morphmetric measurements of the oocytes in different types of the ovarian follicles.

Immunohistochemically: In all examined she- camels, ER α was detected at low amounts in the follicular cells of the primordial and primary secondary follicles, moderate corpora lutea and corpora albicantia. Moreover, it was recorded at high amount in the vital and attretic tertiary follicles. Also, ER α was detected in cells of the deep and superficial stroma, tunica albuginea and surface epithelium but the reaction was weak in stroma cells surrounding the follicles. The reaction was strong in the cytoplasm of the ova of the primary and secondry follicles (Fig.1-3).

In mature ovarian follicles (Fig. 4); ER α was strongly expressed in the cellular nuclei and cytoplasm of the granulose, and moderate in that of theca interna, and theca externa layers. The reaction products in this cell type were granular in the nuclei and in the cytoplasm of the granulose cells but were homogeneous distribution in theca interna and theca externa. In corpora lutea, ER α was detected in low amount in the lutein cells and stroma cells. Moreover, it was higher in the capsular stroma than in the internal stroma.

On other hand, PR was detected as moderate reaction in cells of the stroma, corpora lutea and corpora albicantia, tunica albuginea and stroma cells surrounding the follicles surface epithelium but the reaction was strong in the blood vessels (Fig. 5). In addition, PR was detected in low amounts in secondary follicles and tertiary follicles. Furthermore in mature ovarian follicles, PR was expressed weak reaction in the cellular cytoplasm and nuclei of the granulose cells. The immunostaining was low or absent in the theca externa cells and strong in the cytoplasm and nuclei in the superficial layer of the mature follicles.

Serum and follicular fluid estrogen (Table. 2& 3 and Hist. 1& 2) was higher in follicles exceeding 15 mm more than the lesser follicular categories. Slight difference in the concetration of estrogen was found between follicles less than 10 mm diameter and those between 10 - 15 mm. A highly positive correlation (Table. 2 and Hist. 2) was detected between the size category of the corpus luteum and serum progesterone concentration (r= 0.99, p<0.0001).

Table 1: The morphmetric measurements of the oocytes in µm in the different ovarian follicles measured from histological sections of the she-camel ovaries stained with H&E

cell stage	cell diameter	cell surface	nucleus diameter	nucleus surface
Primordial follicle	12.9	143.5	7.9	45.7
Primary follicles	11.01	123.6	7.5	43.9
Secondary follicle	24.59	543.2	8.8	41.9
Growing follicle	22.2	499.5	8.2	33.9
Tertiary follicle	43.5	1229.3	10.1	35.7

Size of the ovarian follicle (mm)	Follicular E ₂ (pg/ml)	Serum E ₂ (pg/ml)
> 10	67.18 ± 11.23	21.91 ± 2.06
10 to 15	69.33 ± 6.41	31.72 ± 3.65
>15	88.62 ± 7.46	44.98 ± 6.84

Table 2: Estrogen (E₂) concentration in follicular fluid and serum of different size classes of ovarian follicles of she camels.

Table 3: Progesterone concentration in she camels relative to the size of the CL

Size of the ovarian CL (mm)	Serum P4 (ng/ml)	
> 10	0.89 ± 0.01	
10 to 20	2.50 ± 0.61	
>20	4.67 ± 1.46	

Hist. (1): Estrogen (E2) concentration in follicular fluid and serum of different size classes of ovarian follicles of she camels. Hist. (2): progesterone concentration in she camels relative to the size of the CL

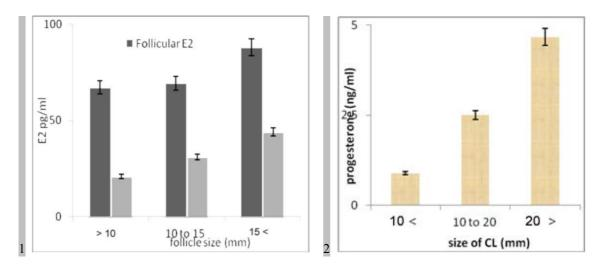

Fig. 1- 4: Micrographs of different she-camel ovarian cell types at various estrous stages showing immunostaining of ERα. By Streptavidin-Biotin method, Mayer's hematoxylin counterstain.

1- Outer region of the ovarian cortex during estrus with high immunoreactivity for ER α (SER α) in the surface epithelium, low immunoreactivity in the superficial stroma, and strong expression in the tunica albuginea, cytoplasm and nuclus of oocytes of the primordial follicles.X200.

2- Primary follicle of she-camel ovary showed ER α strong immunoreactions in the cytoplasm of oocyte and moderate reaction in the follicular cells. X100.

3- Low ER α immunostaining in the wall of a secondary follicle (s), stroma cells and atric follicles during proestrus. X100 .

4- Wall of the mature ovarian follicle presented strong immunoreactivity in the cytoplasm and nuclei granulosa, whereas theca interna and externa show moderate reaction but few nuclei show strong reaction. X200.

Fig. 5-6: Micrographs of different she-camel ovarian cell types showing immunostaining of PR. By Streptavidin-Biotin method, Mayer's hematoxylin counterstain.

5- PR immunoreactivity was moderated in corpus luteum, cells of the stroma and blood vessels. X40.

6- In the mature ovarian follicle, the PR immunoreactivity was low in the theca interna and externa but high in granulose layer X40

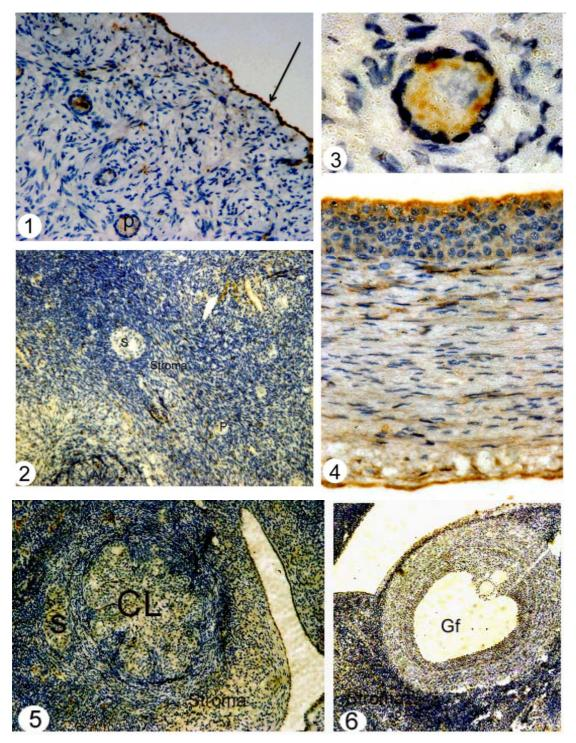

DISCUSSION

The obtained immunohistochemical observations indicate that the expression of ER and PR and the secretion of their specific hormones in the ovary of Arabian shecamel were well correlated with the reproductive cycle. But during ovarian activity, the expression of ER and PR is not always correlated with the presence of the follicles and hormones in the serum. The immunohistochemical expression of the ER was detected in the nuculei and cytoplasm of the ovarian cells whereas in the primate ovaries, the ER of the granulosa cells was nuclear only (Billiar et al., 1992; Suzuki et al., 1994 and Saunders *et al.*, 2000). In rat, hamster and pig, the ER is nuclear and cytosolic, and the cytosolic fraction is more important (Kawashima and Greenwald 1993). According to Guiochon-Mantel and Milgrom (1993), ER is essentially localized in the nucleus in the absence of estrogens. In addition, at the hypothalamic and hypophysal level, the estradiol injection induces the increase of the cytosolic fraction of the ER (Kawashima *et al.*, 1987). In she-camel ovary, the variation during the reproductive cycle would translate a functional action. Numerous studies show on the contrary that the theca cells are the major sites of ER expression in different species including rats, mice and primate (Chandrasekher

et al., 1994; Kuiper, et al., 1996; Sanchez-Criado et al., 2005) or total absence of the ER in the ovary (Saunders et al., 1997).

As reported in the bovine ovaries (Van den Broeck *et al.*, 2002), in the present study, the PR localized in the different ovarian structure of the she-camel additionally shows that the various ovarian cell types exhibit different patterns of PR immunoreactivity during the ovarian activities. In the follicle cells of primordial, primary and secondary follicles the scores for PR were high and increased from primordial to secondary follicles. These data are in accordance with findings in primates (Hild-Petito *et al.*, 1988) and dogs (Vermeirsch *et al.*, 2001), and they indicate that progesterone may regulate follicular growth during the early stages of follicular development.

In she-camel follicular structures examined, the follicle/granulosa cells showed the high PR immunostaining during oestrus, when ovulation occurs. These results are concomitant with earlier observations in the dog (Vermeirsch et al., 2001) and with a study on PR mRNA in the bovine ovary (Cassar et al., 2002). The crucial role of PR in the ovulatory process has been demonstrated in PR-deficient mice, since such mice develop large follicles but fail to ovulate (Lydon et al., 1995). All these findings emphasize the important role of progesterone and its receptor in the ovulation process. The expression of PR in granulosa cells in tertiary follicles is induced by the LH surge (Hild-Petito et al., 1988). The induction of PR mRNA has also been observed in monkey granulosa cells during periovulatory stages (Chandrasekher et al., 1994) and in porcine granulosa cells cultured in vitro after LH stimulation (Iwai et al., 1991). The progesterone receptors are reported to mediate the protective effects of progesterone against apoptosis in the granulosa cells of preovulatory follicles (Quirk et al., 2004).

The presence of PR in corpora lutea reflects the role of progesterone in corpus luteum activity (Revelli et al., 1996; Rueda et al., 2000). Progesterone regulates the proliferation and development of luteinized granulosa and theca cells in an autocrine and paracrine way (Sasano and Suzuki, 1997). The presence of PR in all lutein cells of the corpora lutea suggests the influence of progesterone in the luteinization process (Revelli et al., 1996; Duffy et al., 1997). However, in the present study, the PR immunostaining in the corpus luteum was lower than in most other ovarian structures, which can be due to a negative effect of the locally produced high levels of progesterone to the PR production. In contrast to all other ovarian cells, the lutein cells of the corpora lutea showed PR immunostaining not only in the nuclei, but in the cytoplasm as well.

A low but manifest PR immunoreactivity was observed in cells of the tunica albuginea and the surface epithelium. This corresponds with a study on ovine ovaries in which it has been suggested that cells of the ovarian surface epithelium are enzymatically involved in the ovulation process by the influence of progesterone and its receptors (Murdoch, 1998). Further investigations in cattle are necessary to verify the role of PR and progesterone in the ovarian surface epithelium.

The present study indicated that estrogen concentration in both the follicular fluid (r = 0.06) and serum (r = 0.15) correlated negatively (non-significantly) with the size of the follicle while a positive non significant correlation was found between serum progesterone and the size of the corpus luteum. However, positive non significant correlation was detected between serum progesterone and the size of the corpus luteum in the studied animals throughout the days of the cycle (r = 0.25). On other hand. present immunohistochemical observations indicate that the expression of ER and PR and the secretion of their specific hormones in the ovary of camel was not always correlated with the presence of the hormones.

REFERENCES

- Adashi, EY. and Hsueh, AJW. (1982): Estrogens augment the stimulation of ovarian aromatase activity by follicle stimulating hormone in cultured Rat granulosa cells. J. Biol. Chemistr., 257:6077-6083.
- *Amrozi, Kamimura, S.; Ando, T. and Hamana, K. (2004):* Distribution of estrogen receptor α in the dominant follicles and corpus luteum at the three stages of estrous cycle in Japanese black cows. J. Vet. Med. Sci., 66: 1183–1188.
- Berisha, B.; Pfaffl, M. and Schams, D. (2002): Expression of estrogen and progesterone receptors in the bovine ovary during estrous cycle and pregnancy. Endocrinol., 17: 207–214.
- *Billiar, RB.; Loukides, JA. and Miller, MM. (1992):* Evidence of the presence of estrogen receptor in the ovary of baboon (Papio anubis). J. Clin Endocrinol. Metabol., 75 (4): 1159-1165.
- Cassar, CA.; Dow, MPD.; Pursley, JR. and Smith, GW. (2002): Effect of the preovulatory LH surge on bovine follicular progesterone receptor mRNA expression. Domestic Anim. Endocrinol., 22: 179-187.
- Chandrasekher, YA.; Melner, MH.; Nagalla, SR. and Stouffer, RL. (1994): Progesterone receptor, but not estradiol receptor, messenger ribonucleic acid is expressed in luteinizing granulosa cells and the corpus luteum in rhesus monkeys. Endocrinol., 135: 307-314.
- Conneely, OM. (2001): Perspective: female steroid hormone action. Endocrinol., 142: 2194–2199,
- Duffy, DM.; Wells, TR.; Haluska, GJ. and Stouffer, RL. (1997): The ratio of progesterone receptor isoforms changes in the monkey corpus luteum during the luteal phase of the menstrual cycle. Biol. Reprod.; 57: 693-699.
- *Fitzpatrick, SL. and Richards, JS. (1992):* Regulation of cytochrome P450 aromatase messenger ribonucleic acid and activity by steroids and gonadotropins in rat granulosa cells. Endocrinol., 129(3): 1452-1462.
- Graham, JD. and Clarke, CL. (1997): Physiological action of progesterone in target tissues. Endocrinol. Rev., 18(4): 502-519.

- Guiochon-Mantel, A. and Milgrom, E. (1993): Cytoplasmic-nuclear trafficking of steroid hormone receptors. Trends Endocrinol. Metabol., 4: 322-328.
- *Hild-Petito, S.; Stouffer, RL. and Bremmer, RM. (1988):* Immunocytochemical localization of estradiol and progesterone receptors in the monkey ovary throughout the menstrual cycle. Endocrinol., 123: 2896-2905.
- Iwai, M.; Yasuda, K.; Fukuoka, M.; Iwai, T.; Takakura, K.; Taii, S.; Nakanishi, S. and Mori, T. (1991): Luteinizing hormone induces progesterone receptor gene expression in cultured porcine granulosa cells. Endocrinol., 129: 1621-1627.
- Kawashima, M. and Greenwald, G. (1993): Comparison of follicular estrogen receptors in rat, hamster and pig. Biol. Reprod., 48: 172-179.
- Kawashima, M.; Kamiyoshi, M. and Tanaka, K. (1987): Presence of estrogen receptors in the hen hypothalamus and pituitary. Endocrinol., 120: 582-588.
- Kogo, H.; Fujimoto, T. and Mori, T. (1999): Evidence for gonadotropin releasing hormone receptor mRNA expression by estrogen in rat granulosa cells. Cell Tissue Res., 297: 459-465.
- Kuiper, GGJM.; Enmark, E.; Pelto-Huikko, M.; Nilsson, S. and Gustafsson, JA. (1996): Cloning of a novel estrogen receptor expressed in rat prostate and ovary. Proc. Nalt. Acad. Sci., 93: 5925-5930.
- Lydon, JP.; DeMayo, FJ.; Funk, CR.; Mani, SK.; Hughes, AR.; Jr Montgomery, CA.; Shyamala, G.; Conneely, OM. and O'Malley, BW. (1995): Mice lacking progesterone receptor exhibit pleiotropic reproductive abnormalities. Genes & Development., 9: 2266-2278.
- *Murdoch, WJ. (1998):* Perturbation of sheep ovarian surface epithelial cells by ovulation: evidence for roles of progesterone and poly (ADP-ribose) polymerase in the restoration of DNA integrity. J. Endocrino., 157: 503-508.
- Nomina Histologica (1994): International Committee on Veterinary Histological Nomenclature, revised 2nd ed., p. 38. Cornell, NY,
- Palter, SF.; Tavares, AB.; Hourvitz, A.; Veldhuis, JD. and Adashi, EY. (2001): Are estrogens of import to primate/human ovarian folliculogenesis? Endocrine Rev., 22(3): 389-424.
- Pelletier, G. and Al-Alfy, M. (2000): Immunocytochemical localization of estrogen receptors α and β in the human reproductive organs. J. Clin. Endocrinol. Metabol., 85: 4835-4840.
- *Quirk, SM.; Cowan, RG. and Harman, RM. (2004):* Progesterone receptor and the cell cycle modulate apoptosis in granulosa cells. Endocrinology, 145: 5033-5043.
- Revelli, A.; Pacchioni, D.; Cassoni, P.; Bussolati, G and Massobrio, M. (1996): In situ hybridization study of messenger RNA for estrogen receptor and immunohistochemical detection of estrogen and progesterone receptor in the human ovary. Gynecol. Endocrinol., 10: 177-186.

- Rueda, BR.; Hendry, IR.; Stormshak, F.; Slayden, OD. and Davis, JS. (2000): Decreased progesterone levels and progesterone receptor antagonists promote apoptotic cell death in bovine luteal cells. Biol. Reprod., 62: 269-276.
- Salvetti, NR.; Acosta, JC.; Gimeno. EJ.; Mueller, LA.; Mazzini, RA.; Taboada, AF. and Ortega, HH. (2007): Estrogen Receptors a and b and Progesterone Receptors in Normal Bovine OvarianFollicles and Cystic Ovarian Disease. Vet Pathol 44: 373–378
- Salvetti, NR.; Gimeno, EJ.; Lorente, JA. and Ortega, HH. (2004): Expression of cytoskeletal proteins in the follicular wall of induced ovarian cysts. Cells Tissues Organs, 178: 117–125.
- Sanchez-Criado, JE.; Martin De Las Mulas, J.; Bellido, C.; Aguilar, R. and Garrido-Gracia, JC. (2005): Gonadotrope oestrogen receptor α and β and progesterone receptor immunoreactivity after ovariectomy and exposure to oestradiol benzoate, tamoxifen or raloxifene in the rat: correlation with LH secretion. J. Endocrinol., 184: 59-68.
- SAS. (1995): Statistical Analysis System. SAS/ STAT Users's Guide, Release 6.12 Edition. Cary, NC. SAS inst., Inc.
- Sasano, H. and Suzuki, T. (1997): Localization of steroidogenesis and steroid receptors in human corpus luteum. Seminars in Reproductive Endocrinology, 15: 345-351.
- Saunders, PTK.; Maguire, SM.; Gaughan, J. and Millar, MR. (1997): Expression of estrogen receptor ERβ in multiple rat tissues visualisedby immunohistochemistry. J. Endocrinol., 154: 13-16.
- Saunders, PTK.; Millar, MR.; Williams, K.; Macpherson, S.; Harkiss, D.; Anderdon, RA.; Orr, B.; Groome, NP.; Scobie, G. and Fraser, HM. (2000): Differential expression of estrogen receptor α and β and androgen receptor in the ovaries of Marmosets and humans. Biol. Reprod.,63: 1098-1105.
- Suzuki, T.; Sasano Kimura, N.; Tamura, M.; Fukaya, T.; Yajima, A. and Nagura, H. (1994): Immunohistochemical distribution of progesterone, androgen and oestrogen receptors in the human ovary during the menstrual cycle: relationship to expression of steroidogenic enzymes. Hum. Reprod., 9: 1589-1595.
- *Tibary, A. and Anouassi, A. (1996):* Ultrasonographic changes of the reproductive tract in the female camel (*Camelus dromedarius*) during the follicular cycle and pregnancy. J. Camel Prac. Res., 3 : 71 90.
- Van den Broeck, W.; D'Haeseleer, M.; Corijn, M. and Simoens, P. (2002): Cell-specific distribution of progesterone receptors in the bovine ovary. Reprod. Domestic. Anim., 37: 164-170.
- Vermeirsch, H.; Simoens, P.; Corijn, M. and Van den Broeck, W. (2001): Immunolocalization of progesterone receptors in the canine ovary and their relation to sex steroid hormone concentrations. Reproduction, 122: 73-83.

دراسة كيميائية هستومناعيه على مستقبلات هرمون الاستروجين والبروجستيرون في جريبات المبيض المختلفة في الجمال العربية

عبد المهيمن مصطفى صالح ، ايناس احمد عبدالحافظ ، ضرار رفعت ضرار

تهدف هذه الدراسة إلى دراسة توزيع مستقبلات هرمون الاستروجين والبروجستيرون في مختلفة جريبات المبيض من الناقة وعلاقتها مع مستوى هرمون الاستروجين والبروجسترون فى السائل الجريبى والدم. تم دراسة مستبقبلات الاستروجين والبروحستيرون بواسطة طريقة تفاعل كيمياء النسيج المناعى الغير مباشرة. وتم قياس مستويات الهرمونات في الدم بواسطة المقايسة المناعية الاشعاعية. وجدت مستقبلات الاستروجين في كميات قليلة فى الخلايا الجريبية لجريبات المبيضية الأساسية والاولية وكذلك فى الجسم الاصفر في حين وجدت متوسطة في الخلايا الجريبية للجريبات المبيضية النافية وعالية فى البويضات والخلايا الجريبية الأساسية والاولية وكذلك فى الجسم الاصفر في حين وجدت متوسطة في الخلايا الجريبية للجريبات الثانوية و عالية فى البويضات والخلايا الجريبية للجريبات المبيضية الناضجة. في المقابل وجدت مستقبلات البروجستيرون فى كميات منخفضة في الجريبيات المبيضية الثانوية و والناضجة، ومعتدلة التفاعل فى الأحسام الصفراء و عالية التفاعل في الأوعية الدموية. وجد ان العلاقة بين تركيز هرمون الاستروجين في كل من السائل و الناضجة، ومعتدلة التفاعل فى الأجسام الصفراء و عالية التفاعل في الأوعية الدموية. وجد ان العلاقة بين تركيز هرمون الاستروجين في كل من السائل و حجم الجس الأصفر. وكما حد التروجين كانت عكسية، ولكن ليست بشكل كبير، في حين وجد ان العلاقة بين تركيز هرمون الاستروجين في كل من السائل و حجم الجس الأصفر. وكما وجد التروجين فى مصل الدم والسائل الجريبي كان عاليا في الجريبات الكثير من ما من معرفية معرون في مصل الدم و حجم الجسم الأصفر. وكما وجد ان تركيز الاستروجين فى مصل الدم والسائل الجريبي كان عاليا في الجريبات الكثير من ١٥ مم أكثر من المرائق و حجم الجسم الأصفر. وكما وجد ان تركيز الاستروجين فى مصل الدم والسائل الجريبي كان عاليا في الجريبات الكثر من ما من وحمن ولائل ما المزوجين ما المربيات الألقل و حجم الجسم الأصفر. وكما وجد المربين فى الدم والسائل الجريبي كان عاليا في الجريبات الأكبر من ما مع أكثر من الجريب