Protective Effect of Simvastatin Against Adriamycin-Induced Nepherotoxicity in Rats; Biochemical and Histological Study

Nayira A. Abd Elbaky¹, Lamiaa N. Hammad², Tarek A. Atia³

¹ Department of Pharmacology, ² Department of Biochemistry, Faculty of Pharmacy (girls), ³Department of Histology, Faculty of Medicine (boys). Al-azhar University, Cairo, Egypt.

Abstract

Introduction: The usefulness of adriamycin (ADR), a potent anti-tumor antibiotic, is limited by the development of life-threatening cardiomyopathy and nephropathy. The cellular changes leading to these toxicities are suggested to be mediated by increased free radicals and lipid peroxidation

Aim of the study: The current study was aimed to investigate the protective role of simvastatin (SIM) on adriamycin-induced nephrotoxicity in rat using biochemical, and histological approaches.

Material and methods: Twenty eight healthy male Swiss albino rats were used and divided into four groups : CONT (control), ADR (adriamycin treated), SIM (simvastatin treated), and SIM+ADR (simvastatin plus adriamycin treated). Blood samples were collected and used to determine the serum urea, creatinine, albumin, and total protein levels. Both kidneys were removed ,one of them was prepared for histological examinations and the other was stored at -70 °C for subsequent measurement of malondialdehyde (MDA), glutathione (GSH) contents and phase II antioxidants enzymes activities.

Results: Glutathione (GSH) level, glutathione-s-transferase (GST) and DT-diphorase activities were decreased, while the lipid peroxidation was increased in kidney tissue. Administration of SIM (cumulative dose, 60 mg/kg body wt) in 12 equal injections (PO), before and concurrent with ADR, more or less prevented these nephropathic changes, normalized kidney function, and eliminated ascitis. Treatment with SIM was also accompanied by an increase in kidney GSH level as well as DT-diphorase_activities with a concomitant decrease in lipid peroxidation. Histological examination revealed extensive and marked tubular necrosis in the ADR-treated kidney. Administration of Simvastatin reversed kidney damage with a marked reduction in tubular damage induced by ADR

Conclusion: These data show that SIM can provide coma protection against ADR nephropathy. This protective effect of SIM may be related to the antioxidant status on the kidney

Key wards: Adriamycin, Nephrotoxicity, Simvastatin, antioxidant enzymes, DT diaphorase.

Introduction

Since 1969, adriamycin (ADR) an anthracycline antibiotic is widely used as anticancer agent. In spite of its high antitumor efficacy, the use of ADR in therapeutic doses is limited due to its diverse toxicities, including cardiac, renal, hematological and testicular toxicity (Gillick, et al., 2002; Kang et al., 2002; Yagmurca et al., 2004). Intravenous administration of ADR was noticed to induce kidney functional changes in rats, nephrotic syndrome like effect. characterized by proteinuria, albuminuria, hypoalbuminemia and hyperlipidemia (Desassis et al., 1997). This experimental nephropathy resembles histologically and clinically minimal change nephropathy, or focal and segmental glomerulosclerosis (Zima et al., 1997). ADR also increases glomerular capillary permeability and cause glomerular atrophy (Saad et al., 2001). ADR-induced toxicity has been believed to be mediated through different mechanisms including free radical

formation; and iron-dependent oxidative damage to the biological macromolecules and membrane lipid peroxidation (Oslon and Mushlin, 1990; Deman et al., 2001 and Fadillioglu et al., 2004). Two different pathways of free radical formation by ADR have been described. First; formation of a semiquinone free radical by the action of several NADPH-dependent reductases that produce one-electron reduction of ADR to the corresponding ADR semiquinone. In the presence of oxygen, redox cycling of ADR-derived quinine-semiquinone yields superoxide radicals $(O_{2^{\bullet}})$ (Venditti *et al.*, 1998). Second; ADR free radicals are produced by a non-enzymatic mechanism that involves reactions with iron. Iron-DXR complex can reduce oxygen to H_2O_2 and other active oxygen species, which cause oxidative damage of a variety of tissues including the kidneys (DeBeer et al., 2001).

However, the dose and the duration of ADR for inducing renal diseases were variable. Wapstra et al. (1999) has demonstrated that a dose of 3 mg/kg ADR induced renal damage after 6 weeks. On the other hand, it was shown that nephrotoxicity was induced by a dose of 25 mg/kg ADR after 2 days (Saad et al., Pharmacological 2001). methods of preserving renal function and the investigation of the effects of nephroprotective intervention therapy have been studied by OKasora et al. (1992).

Statins are widely used clinically for lowering hypercholesterolemia because of their inhibitory effect on 3-hydroxy-3methylglutaryl coenzyme A (HMG-CoA) reductase, the enzyme that catalyzes the rate-limiting step of the cholesterol synthesis in the liver and other tissues (Corsini et al., 1995). Many investigators suggest that statins exhibit" pleiotropic effect" such as anti-inflammatory, antithrombotic, anti-angiogenic, antihypertropic, and plaque modifying effects that are not directed to their cholesterollowering activity (Weitz-Schmidt, 2002; Bonetti et al., 2003). Since inflammatory processes have an important role in the pathogenesis of coronary heart disease, stroke and transplant rejection. Statin therapy is beneficial to decrease the incidence of rejection and to improve survival in heart-transplant patients (Wenke et al., 1997; Plutzky and Ridker, 2001). Nephrotic syndrome in experimental adriamycin nephrotoxicity in rats may be prevented based on suggestion that the possible role of hyperlipidemia in the pathogenesis of glomerular damage and glomerulosclerosis using effective hypolip-idemic therapy (Wahio et al., 1993; Tesar et al., 1995; Montilla et al., 1997). There is increasing evidence for an ameliorative effect of statin in renal disease (Oda and Keane, 1999; Buemi, et al., 2002).

The aim of the present study was to investigate the protective activity of commonly used statin, simvastatin, in particular, against ADR-induced nephrotoxicity and the changes in oxidantantioxidant status.

Material and Methods :

Chemicals:

Simvastatin (simvastat) was produced by FARCO and Alexandria Pharmac-euticals Co., Egypt. Adriamycin (doxor-ubicin hydrochloride) was used in the form of an injectable commercial product (Adriablastina, Farmitalia Carlo Italy). Erba, Milan, Concentrated, diethylether, Ellman's reagent (5,5'-dithiobis-(2-nitro-benzoic acid): DTNB. thiobarbituric acid (TBA), trichloroaceticacid (TCA), glutath-ione (GSH), 2,6dichloropenol indophenol, 1-chloro-2, 4dinitrobenzene (CDNB), and Malondialdehyde (MDA);1,1,3,3 tetra-methoxypropane used in this study were analytically pure product of Sigma-Aldrich Chemical Co., St. Louis, MO, USA. n-Butanol, orthophosphoric acid, produced by Merck Co., Darmstadt, Germany. Potassium dihydrogen phosph-ate, sodium dihydrogen phosphate, dipota-ssium hydrogen phosphate anhydrous and sodium hydroxide pellets produced by El-Nasr Chemical Co., Cairo, Egypt.

Animals:

Twenty eight healthy male Swiss albino rats, weighing 160 ± 10 g, were used and housed in an animal facility that was maintained with conditioned atmosphere at 25 ± 2 °C and kept on standard diet pellets (El-Nasr, Cairo, Egypt), and tap water.

Experimental protocol:

Rats were divided into four groups, seven rats each: CONT (control), ADR (adriamycin treated), SIM (simvastatin treated), and SIM+ADR (simvastatin plus adriamycin treated). Adriamycin (doxorubicin hydrochloride) was injected intraperitoneally in six equal doses of (2.5 mg/kg ADR) to animals in ADR and SIM+ADR groups over a period of 2 weeks for a total cumulative dose of 15 mg/kg body weight. Simvastatin (cumulative dose 60 mg/kg body wt) was also administered orally to SIM and SIM+ADR groups in 12 equal doses (each treatment containing 5mg/kg) over a period of 4 weeks, 2 weeks before adriamycin administration and 2 weeks alternating with adriamycin injections. CONT animals were injected with saline on the same regimen as ADR group.

Treated as well as control animals were observed during injections for their body weight changes and mortality. Rats were sacrificed 24 hours after the last dose adriamycin. Blood samples of were collected and used for determination of serum urea, creatinine, albumin, and total protein levels. Kidneys were removed and either fixed in 10% formaldehyde for histological examinations or stored at -70 °C for subsequent measurement of malondialdehyde glutathione (MDA), (GSH) contents and phase II antioxidants enzymes activities.

Biochemical analysis:

1. Estimation of lipid peroxidation:

Lipid peroxidation products of kidney homogenate were determined as thiobarbituric acid- reactive substances. Kidneys from control and treated rats were homogenized in ice-cold 0.9% saline to get 10% homogenate. 0.5ml of the supernatant after differential centrifugation was allowed to react with 3 ml of 1% orthophophoric acid and 1 ml of 0.6% thiobarbituric acid. The tubes were heated in a boiling water bath for 45 min, cooled, and then 4 ml of nbutanol was added to each test tube, mixed vigorously and centrifuged for 5 min at 1000 rpm. The supernatant was used for thiobarbituric acid-reactive substance determination at 535 nm against a reagent blank. Commercially available 1,1,3,3-tetraethoxypropane was used as a standard for MDA. TBARS are expressed as nmol/gm wet wt (Mihara and Uchiyama ,1978).

2. Estimation of reduced glutathione (GSH):

The level of GSH was determined as non-protein sulfhydryl contents (NPSH) of kidney tissue and from the standard curve commercially available with GSH according to Ellman (1959). Add 0.5 ml of tissue homogenate to each tube containing 0.5 ml TCA (10%). The tubes were gently shaken intermittently for 10 min, followed by centrifugation at 2000 rpm for 5 min at room temperature. Accurately, 0.1 ml of the resulting clear supernatant was mixed with 1.8 ml of 0.1 M phosphate buffer (pH 8) in separate test tubes. At least, a duplicate was made for each sample. 0.01 ml Ellman's reagent (0.39%) was added to each tube, and then, after 5 min, the optical density was measured at 412 against a reagent blank. The data were expressed as µmol/g tissue. NPSH content is expressed as umole per gm wet weight.

3. Phase II antioxidant enzymes:

Determination of DT-diaphorase ctivity:

The activity DT-diaphorase was assayed as described by Benson et al. (1980) which involve measurement of reduction of NADH at 600 nm as the electron donor and 2,6-dichloropenol indophenol as the electron acceptor. The enzyme activity was calculated using the extinction coefficient 21 mM⁻¹ cm⁻¹.

Determination of glutathione-Stransferase (GST) activity:

The GST activity was determined using spectrophotometry according to Habig et al. (1974). The reaction mixture (3 ml) contained 1.0 ml of 0.3 mM phosphate buffer (pH 6.5), 0.1 ml of 30 mM 1-chloro2, 4-dinitrobenzene (CDNB) and 1.7 ml of double distilled water. After pre-incubating the reaction mixture at 37°C for 5 min, the reaction was started by the addition of 0.1 ml of tissue homogenate and 0.1 ml of glutathione as substrate. The absorbance was followed for 3min at 340 nm. Reaction mixture without the enzyme was used as blank. The activity of GST is expressed as μ moles of GSH-CDNB con-jugate formed/min/mg protein using an extinction coefficient of 9.6 mM⁻¹ cm⁻¹.

4. Estimation of tissue protein content:

Protein was determined according to Lowry et al. (1951) using Bovine Serum Albumin (BSA) as standard, at 660 nm.

5. Kidney function tests:

Blood urea nitrogen levels were determined according to Patton and Crouch (1977), while creatinine was estimated by the alkaline picrate according to Bonsnes and Taussky (1945). Total protein conc. was measured according to Henry (1974), and serum albumin was determined according to Doumas *et al.* (1971).

Histological technique:

The animals were anaesthetized & scarified, both kidneys from each animal were collected and part of them bisected sagitally the specimens were fixed in 10% neutral buffered formalin then processed to obtain 6 μ /micvare thick paraffin sections and stained with Hx&E for detection of general morphology, PAS to demonstrate mucopolysacchrides and Masson's Trichrome stains to demonstrate connective tissues (Drury & Wallington, 1980)

Statistical Analysis:

The experimental data were statistically analyzed using one-way analysis of variance (ANOVA) followed by Bonferroni test for multiple comparisons. Data were expressed as mean \pm SEM. GRAPHADA Using INSTAT (ISI Software) computer program (1993).

Optical density for PAS reactivity in renal tissue was done using Optimas Image Analyzer, version 6.2. Then, mean, standard error were calculated, and using the Student T-test to get the variant significance among all groups.

Results

A- Biochemical results

1- General Observations and Hemodynamics:

Within 24 hours of the last injection, no mortality was seen in any of the control, ADR, SIM, and SIM+ADR group. However, during the treatment period, the mortality rate was approximately 28.5% in the ADR group, with no deaths in the CONT, SIM, nor SIM+ADR groups (table 1). After the completion of treatment with adriamycin, animals in the ADR-treated group produced the characteristic signs of a nephrotic syndrome including enlarged abdomen, enlarged kidneys and liver, fluid accumulation in the peritoneal cavity, and animals looked weaker and lethargic. All ADR group animals had a significant amount of peritoneal fluid, while in the SIM+ADR animals showed minimal amount of peritoneal fluid (data is not shown). Animals in the ADR and ADR+SIM groups showed a significant loss in body weights (fig. 1). This reduction in body weight is attributed to reduced food intake and inhibition of protein synthesis due to adriamycin.

2- Effect of Simvastatin on ADRinduced kidney dysfunction:

ADR caused a marked reduction in renal functions as characterized by significant increased serum BUN (71.1 %), creatinine levels (99.65 %), and decreased serum albumin (24.8 %) and total protein levels (42.1 %) compared with control levels (at P < 0.05).

These data indicated that ADR impair kidney function. Treatment with simvastatin markedly reversed ADR-induced increase in serum creatinine (11.6 %) and BUN levels (11.9 %). Simvastatin was also effective to reverse ADR-induced decrease in serum albumin and total protein (table 2& fig. 2).

3- Effects of Simvastatin on kidney lipid peroxidation as an Index of Oxidative Damage:

Data in (fig. 3) showed that MDA level increased in kidney tissues in the

ADR group in comparison with the control group (27%). While treatment with simvastatin alone or concurrently with ADR provided marked reduction in MDA concentration (12.65% & 31.22%). Compared to control or ADR treated group respectively.

4- Effects of simvastatin on kidney antioxidant status:

The activities of enzymatic antioxidants GST, DT-diphorase and non-enzymatic antioxidant GSH were measured to study the effect of SIM on antioxidant status. Administration of SIM to normal rats significantly increased the antioxidants levels (34 % in NPSH content & 88 % in DT diphorase activity) compared to normal control group. In addition, SIM administration to nephropathic rats significantly decreased ADR-induced alterations in NPSH content and DT-diphorase activity in renal tissues, but without significant effect on GST activity. SIM treatment significantly increased renal NPSH content ~ 2 times and DT-diphorase activity 7 times compared to that produced by ADR alone (table. 3 & fig. 3).

B- <u>Histological results:</u>

Sections stained with Hx & E of control group (fig. 5), showed the normal pattern of renal tissue in the form of renal corpuscles surrounded by cross and oblique sections of proximal and distal convoluted tubules, sections of loops of Henle and collecting tubules were also seen in the medulla. In ADR treated animals, there were distorted and dilated renal tubules with extensive cellular necrosis, with shrinked renal corpuscles (fig. 6). Whereas, the animals treated with Simvastatin and ADR (fig. 7) showed slightly distorted tubules and corpuscles; but those treated with Simvastatin alone (fig. 8) showed relatively normal renal picture.

PAS stained sections of the normal control group showed a bright red PAS positive reactivity in basement membrane of distal tubules with intense reaction in tubular brush border, and the glomerular basement membrane of the capillary loops (fig. 9). On the other hand, there were a significant reduction of the PAS activity in renal tissues in ADR-treated animals (fig. 10). A moderate PAS positive reactivity, significantly increased from those of ADR treated animals and decreased from those of the control group, were noticed in the basement membrane and brush border in some distal tubules concerning Simvastatin ADR treated animals (fig. + 11). Additionally, PAS reactivity was improved in animals treated with Simvastatin alone, but without statistical significant when compared to the control group (fig. 12). Table 4, and figure 4 show the distribution PAS activity with its statistical of evaluation among all treated groups in comparison to the control group.

In sections stained with Masson's trichrome stain, the capsular and minimal cortical and medullary connective tissue were noticed in normal control group (fig. 13). ADR-treated group showed slightly increased in connective tissue in the glomeruli, and in between the tubules (fig. 14). On the other hand, animals treated with Simvastatin and ADR, or those with Simvastatin alone showed a relatively normal connective tissue distribution of the renal tissues (fig. 15 & fig. 16).

Group	No. of animals	Body weight (g)	Mortality %
CONT	7	213.9±2.05	0
SIM	7	216.0±3.06 ^b	0
SIM+ADR	7	169.5±5.21 ^{abc}	0
ADR	7	140.1±3.53 ^a	28.5

Table (1): Effects of sin	mvastatin on	adriamycin-induced	changes	in body	weight and
mortality % in	ı rats.				

Values are means of 7 experiments \pm SEM.

* Statistical analysis was done using one way ANOVA followed by Bonferroni test for multiple comparisons.

a significantly different from normal control group at $P \le 0.05$.

b significantly different from adriamycin-treated group at $P \le 0.05$.

c significantly different from simvastatin-treated group at $P \le 0.05$.

Fig (1): Effects of simvastatin on adriamycin-induced body weight_changes in rats.

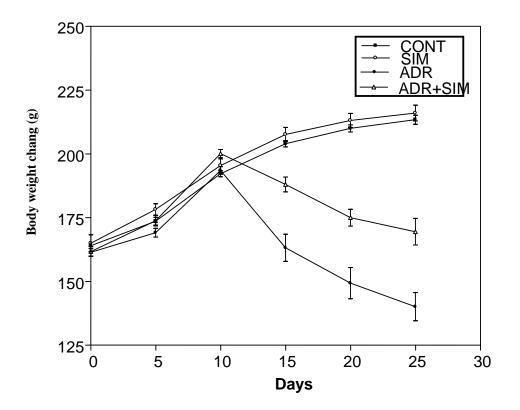

Nayira A. Abd Elbaky et al

Protective Effect of Simvastatin Against.....

Group	Serum BUN mg/dl	Serum creatinine mg/dl	Serum albumin <i>ş</i> g/dl	Serum total protein g/dl
CONT	32.22± 4.503	0.871 ± 0.061	4.599± 0.029	6.233± 0.319
SIM	42.11± 1.475 ^{ab}	1.061 ± 0.0758^{b}	4.063±0.126 ^b	5.429± 0.049 ^b
SIM+ADR	48.57 ± 1.556^{abc}	1.53 ± 0.026^{abc}	$3.711 \pm 0.207^{\text{ abc}}$	4.978±0.083 ^{ab}
ADR	55.13± 0.541 ^a	1.739± 0.331 ^a	3.458± 0.033 ^a	3.61± 0.738 ^a

Table (2): Effect of Simvastatin on ADR- induced kidney dysfunction:

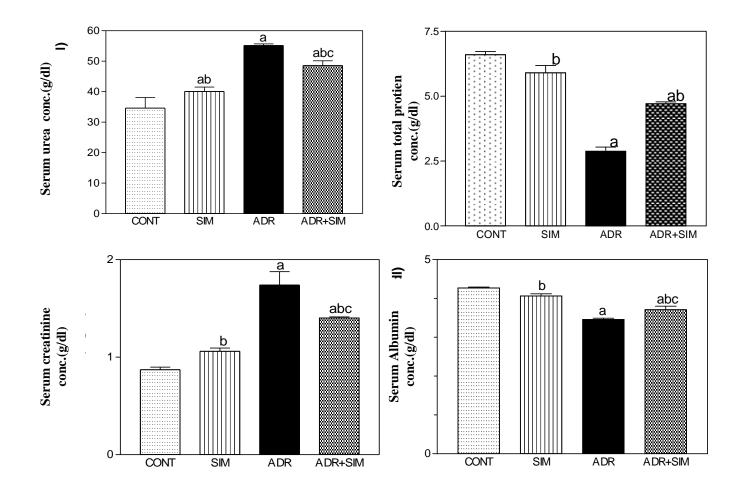

Fig. (2) : Effect of simvastatin (SIM) on serum urea, creatinine, albumin and total protein level of normal and doxorubicin (ADR)-induced nephrotic rats. Rats were treated with SIM (cumulative dose, 60 mg/kg body wt ,o.p. in 12 equal injections) before and concurrent with ADR(cumulative dose, 15 mg/kg body wt, i.p. in six equal injections), and 24 hours after last ADR injection, serum urea, creatinine, albumin and total protein concenteration were determined in renal tissues.

Bars are means \pm S.D. of seven observations. a, b or c indicates a significant difference from control, ADR, or SIM groups, respectively, at *P*<0.05 using one-way analysis of variance (ANOVA) followed by Bonferroni test for multiple comparison

Nayira A. Abd Elbaky et al

Group	TBRAS (nmol/g tissue)	NPSH (µmol/g tissue)	GST (µmol/min/g tissue)	DT-diphorase (µmol/min/gtissue)
CONT	123.3±1.31	4.4 ± 0.07	3.49± 0.08	1.61 ± 0.11
SIM	51.8 ± 0.0758^{ab}	5.9±.21 ^{ab}	3.86± 0.15 ^b	3.03± 0.19 ^{ab}
SIM+ADR	107.7 ± 4.6^{abc}	3.9 ± 0.01^{bc}	2.86± 0.11 ^{ac}	$2.34 \pm 0.03^{\text{ abc}}$
ADR	156.6± .97 ^a	1.8± 0.16 ^a	2.45± 0.10 ^a	0.28 ± 0.03^{a}

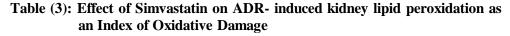

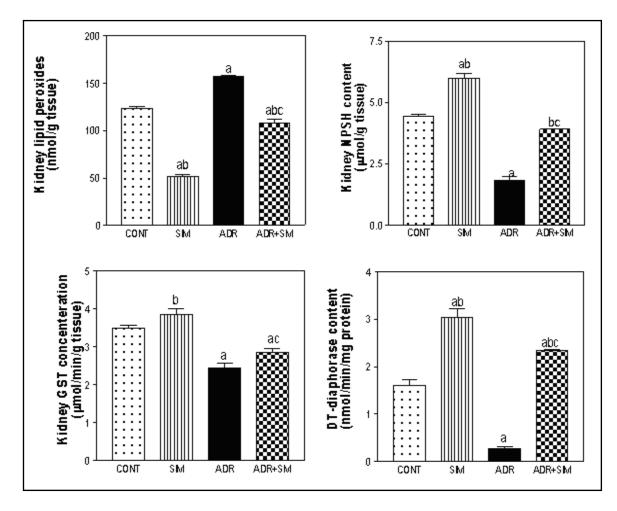

Fig (3) : Effect of SIM on lipid peroxide (thiobarbituric acid – reactive substances, TBARS) level, non-protein sulfhydyl (NPSH) content, glutathione-s- transferees (GST) activity and DT- diphorase activity in the kidney of normal and doxorubicin (ADR)- induce nephritic rats. Rats were treated with SIM (cumulative dose, 60 mg/kg body wt., o.p. in 12 equal doses) before and concurrent with ADR (cumulative dose, 15 mg/kg body wt., i.p. in sis equal doses), and 24 hours after last ADR injection, NPSH, TBARS and GST and DT-diphorase activity were determined in renal tissues.

Bars are means \pm S.D. of seven observations. a, b or c indicates a significant difference from control, ADR, or SIM groups, respectively, at *P*<0.05 using one-way analysis of variance (ANOVA) followed by Bonferroni test for multiple comparisons

Group	Optical density of PAS reactivity in brush border of renal tubules	Optical density of PAS reactivity in the glomerular basement membrane
CONT	0.76723 ± 0.0073	$0,1775 \pm 0,0018$
SIM	0,7115± 0,0213 ^b	$0,171 \pm 0,0022^{b}$
SIM+ADR	$0,5455 \pm 0,0062$ ^{abc}	$0,1549 \pm 0,0009^{ m abc}$
ADR	0.15283 ± 0.015^{a}	0,1151± 0,0022 ^a

(Table 4): Optical density of PAS reactivity in the glomerular basement membrane, and in renal tubules in different groups

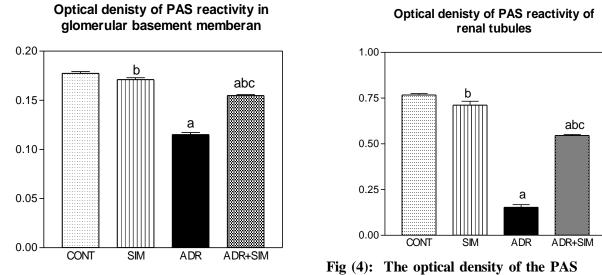

reactivity in the glomerular basement membrane, and renal tubules of different groups.

Bars are means \pm S.D. of ten observations. a, and c indicates a significant difference from control, ADR, or SIM&ADR groups, respectively, at *P*<0.05 using one-way analysis of variance (ANOVA) followed by Bonferroni test for multiple comparison

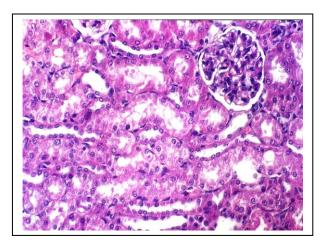

Fig (5): A photomicrograph of a kidney section of the control group showing normal renal tubules, and glumeruli. (Hx&E X400)

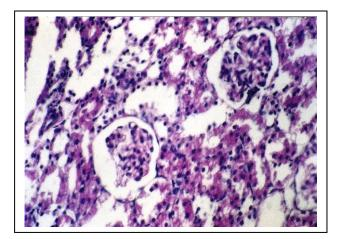

Fig (6) : A photomicrograph of a kidney section treated with ADR showing distorted renal tubules, and collapsed glumeruli.

(Hx&E X400)

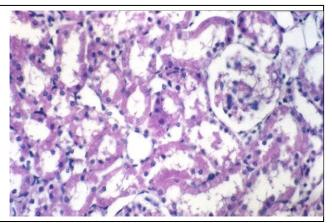

Fig (7) : A photomicrograph of a kidney section treated with ADR and SIM showing renal tubules, and more or less normal glumeruls slightlydilated. (Hx&E X400)

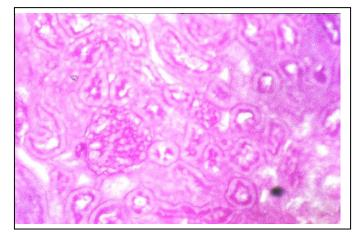

(Fig. 9) A photomicrograph of a kidney section of the control group showing normal PAS reactivity in renal tubules, and glumeruli. (PAS X400)

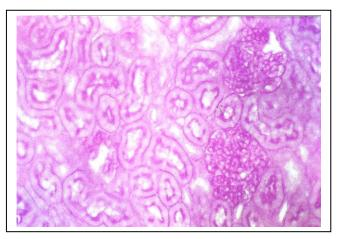

(Fig. 11) A photomicrograph of a kidney section treated with ADR and SIM showing improved PAS reactivity in the renal tubules, and glumeruli. (PAS X400)

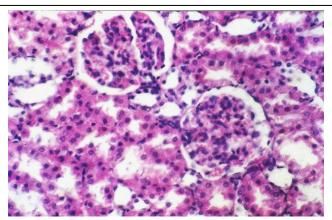

Fig. 8) A photomicrograph of a kidney section treated with SIM showing more or less normal renal tubules, and glumeruli. (Hx&E X400)

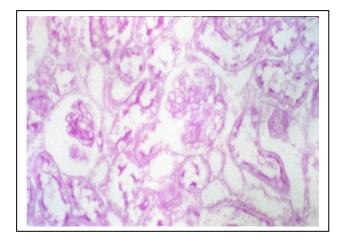

(Fig. 10) A photomicrograph of a kidney section treated with ADR showing distorted PAS reactivity in the renal tubules, and glumeruli. (PAS X400)

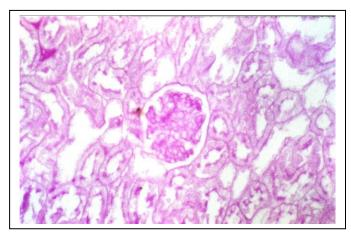

(Fig. 12) A photomicrograph of a kidney section treated with SIM showing more or less normal PAS reactivity in the renal tubules, and glumeruli. (PAS X400)

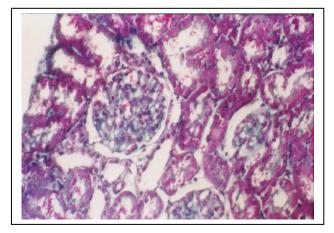

(Fig. 13) A photomicrograph of a kidney section of a control group showing normal distributed connective tissue in the renal tissue. (Masson's tricrome X400)

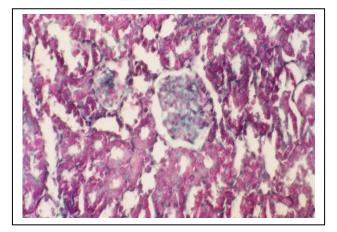

(Fig. 15) A photomicrograph of a kidney section treated with ADR and SIM showing more or less normal distributed connective tissue in the renal tissue.

(Masson's tricrome X400)

Discussion

Our results demonstrated that administration of simvastatin improved ADR-induced kidney dysfunction and organ damage as confirmed by microscopic examination and biochemical assays. Functional nephrotoxicity indices such as BUN, serum creatinine, were markedly elevated, whereas serum albumin was reduced in ADR treated group compared to control group. Several mechanisms seem to account for the effect of anthracycline, both

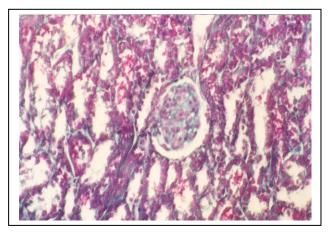

(Fig. 14) A photomicrograph of a kidney section treated with ADR showing connective tissue distribution in the renal tissue. (Masson`s tricrome X400)

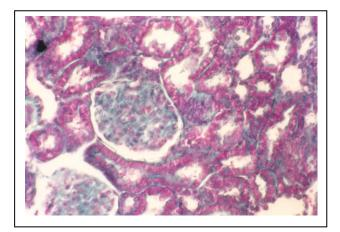

(Fig. 16) A photomicrograph of a kidney section treated with SIM showing more or less normal distributed connective tissue in the renal tissue. (Masson's tricrome X400)

in term of anticancer action and of cardiac and other organ toxicity (Quiles *et al.*, 2002).

It is well known that oxidative stress and free radicals production are involved in ADR action, in relation to its anticancer and toxic effect. Thus, it has been reported that ADR leads to direct oxidative injury to DNA and generates lipid peroxidation (Mataix *et al.*, 1997). Plasma oxidant/ antioxidant studies may reflect the extracellular response to the external agents or to the tissue status regarding these oxidant and antioxidant systems. The biochemical and physiological changes in the renal tissues could affect extracellular components because of the close relationship between cellular environment and extracellular space. Fadillioglu and Erdogan (2003). have demonstrated that ADR elevated lipid peroxidation in plasma and myocardial tissue. Two different mechanisms of free radical formation by ADR have been described. The first implicates the formation of semiguinone free radical by the action of several NADPH-dependent reductases that produce one-electron reduction of the ADR to the corresponding ADR semiquinone. In the presence of oxygen, redox cycling of ADRquinine-semiquinone derived yields superoxide radicals. In the second, ADR free radicals are produced by a nonmechanism enzvmatic that involves reaction with iron. Iron-ADR complex can reduce oxygen to H_2O_2 and other active species (Nakano and Gemba, 1989; Singal et al., 2000; De Beer et al., 2001).

The findings of the present study showed that ADR administration increased MDA in rat kidney. The impaired renal function was accompanied by increasing MDA concentrations in kidney tissue. Our results are similar to those obtained by Deman *et al.* (2001) and Yagmurca *et al.* (2004). Where, they demonstrated that treatment with ADR significantly reduces antioxidant capacity in kidney, which accounts for increasing suitability to oxidative stress of the cellular structures.

One of the most important intracellular antioxidant systems is glutathione redox cycle. GSH is one of the essential compounds for maintaining cell integrity because of its reducing properties and participation in the cell metabolism. The increased concentration of GSH in the renal tissue supports the idea of ROS involvement in our experimental conditions. GSH synthesis has been shown to be induced in cells exposed to oxidative stress as an adaptive process (Salvemini et al., 1999). Reduced glutathione was reported to protect the cells from cytotoxic damage induced by many compounds and it is generally known as a potent factor in the control of lipid peroxidation (Ketterer et al., 1983). The findings of the present study indicated that ADR administration decreased the glutathione content in rat kidney and increased lipid peroxidation, which are consistent with the previous report done by Babu et al. (1995), and Mansour et al. (1999), which explained that ADR-induced nephrotoxicity due to depletion of glutathione content in kidney tissues. It seems that lipid peroxidation is the main cause of ADR-induced nephrotoxicity and that ADR-induced lipid peroxidation is probably due to depletion non-protein sulfhydral containing of compounds.

The above observations correlated well with the renal histological finding which revealed extensive and marked tubular necrosis in the ADR-treated kidney. Similar changes were also reported by Wang *et al.* (2000) and Yagmurca *et al.* (2004). They have demonstrated structural changes in renal tissue of ADR-treated animals and the protective effect of various agents. Administration of Simvastatin improved kidney damage with especially a marked reduction in tubular changes induced by ADR.

In summary, the present results demonstrated that simvastatin has а protective effect on the kidney against the toxic effects of ADR both at the biochemical and histological level. Our findings support the idea suggested that the simultaneous use of simvastatin could be effective clinically by its antioxidant properties. However, further investigations should be done to elucidate the exact mechanism of protection and potential usefulness of simvastatin as a protective agent against drugs or xenobiotics toxicity in clinical trials.

References

 Benson A M, Hunkeler M J and Talalay P (1980): Increase of NAD(P)H: quinine reductase by dietary antioxidants: possible role in protection against Carcinogenesis and toxicity. Proc. Nati. Acad. Sci. USA. 77: 5216-5220.

- 2. Bonetti PO, Lerman LO, Napoli C and Lerman A (2003): Statin effects beyond lipid lowering---- are they clinically relevant? Eur. Heart J. 24: 225-248.
- 3. **Bonsnes RW and Taussky HN (1945):** On the colorimetric determination of creatinine by the Jaff reaction. J Biol Chem., 158:581–591.
- 4. Buemi M, Acnatore M, Corica F, Aloisi C, Romeo A, Cavallaro E, Floccari F, Tramontana D and Frisina N (2002): Statins and progressive renal disease. Med. Res. Rev. 22: 76-84.
- Corsini A, Maggi FM and Catapano AL (1995): Pharmacology of competitive inhibitors of HMG-CoA reductase. Pharmacol. Res. 31, 9-27.
- 6. **DeBeer EL, Bottone AE and Voest EE** (2001): Doxorubicin and mechanical performance of cardiac trabeculae after acute and chronic treatment: a review. *Eur. J. Pharmacol.* 415, 1-11.
- Deman A, Ceyessens B, Pauwels M, Zhang J, Houte KV, Verbeelen D and Van den Branden C (2001): Altered antioxidant defence in mouse adriamycin model of glomerulosclerosis. *Nephrol. Dial. Transplant. 16, 147-150.*
- Desassis JF, Raat CJ, Bakker MA, van den Born J and Berden JH (1997): Antiproteinuric effect of ciclosporin A in adrimycin nephropathy in rats. *Nephron*; 75 (3): 336-341.
- 9. Doumas BT, Waston WA, Biggs HG (1971): Albumin standards & the measurement of serum albumin with bromcresol green. Clin Chim Acta; 31(1): 87-96.
- 10. **Drury R A B and Wallington E** (1980):Carleton's histological technique, 5th ed, lodnon. Oxford univ. Press. pp 137-145 &175.
- 11. Ellman GL (1959): Tissue sulfhydryl groups. Arch Biochem Biophys., 74:214–226.
- **12.** Fadillioglu E and Erdogan H (2003): Effects of erdosteine treatment against doxorubicin-induced toxicity through erythrocyte and plasma oxidant/antioxidant status in rats. Pharmacol Res; 47: 317-322.
- Fadillioglu E, Oztas E, Erdogan H, Yagmurca M, Sogut S Ucar M Irmark MK (2004): Protective effect of caffeic acid phenylethyl ester on doxorubicininduced cardiotoxicity in rats. J. Appl. Toxicol. 24, 47-52.
- 14. Gillick J, Giles S, Bannigan J, Puri P (2002): Cell death in early Adriamycin rat model. Pediatric Surgery International .;18, 576-580.

- **15. Habig WR, Pbst MJ, Jakpoly WB** (**1974**): Glutathione transferase. A first enzymatic step in mercaturic acid formation. J. Biol. Chem.; 249: 7130-7139.
- 16. **Henry RJ** (1974): Clinical chemistry, principle and techniques. Second Edition, Harper and row, P525.
- 17. Kang J, Lee Y, No K, Jung E, Sung J, Kim Y, Nam S (2002): Ginseng intestinal metabolite-I (GIM-I) reduces doxorubicin toxicity in mouse testis. Reprod. Toxicol. 16, 291-298.
- 18. **Ketterer B, Cloes B, Meyer DJ (1983):** The role of glutathione in detoxification. Environ Health Prespect; 49: 59-69.
- 19. Lowry OH, Roesborough MJ, Farr AL, Randall RJ (1951): Protein measurement with Folin-Phenol reagent. J. Biol. Chem., 193: 265-275.
- 20. Mansour MA, El-Kashef HA, Alshabanah OA (1999): effect of captopril on doxorubicin-induced nephrotoxicity in normal rats. Pharm Res., 39 (3):233-237.
- Mataix J, Manas M, Quiles J, Battino M, Cassinello M, Lopez-Frais M, Huertas JR (1997): Coenzyme Q content depends upon oxidative stress and dietary fat unsaturation. Mol. Aspects Med.18, S129-S135.
- 22. **Mihara M and Uchiyama M (1978):** Determination of malondialdehyde precursor in tissues by thiobarbituric acid treat. Anal Biochem; 86:271–8.
- 23. Montilla P, Tunez I, Munoz MC, Lopez A and S oria J. V. (1997): Hyperlipidemic nephropathy induced by adriamycin: effect of melatonin administration. Nephron. 76 (3): 345-350.
- 24. Nakano S and Gemba M (1989): Potentiation of ci-induced lipid peroxidation in kidney cortical slices by glutathione depletion. Jpn. J. Pharmacol. 50, 87-92.
- 25. Oda H and Keane WF (1999): Recent advances in statins and the kidney. Kidney Int. Suppl. 71: S2-S5.
- 26. OKasora T, Takikawa T, Utsunomiya Y, Senoh I, Hayashibara H, Shiraki K (1992): Suppressive effect of superoxide dismutase on adriamycin nephropathy. Nephron; 60: 199-203.
- 27. Oslon RD and Mushlin PS (1990): Doxorubicin cardiotoxicity: analysis of prevailing hypotheses. FASEB J. 4, 3076-3086.
- 28. **Patton CJ and Crouch SR (1977):** Determination of serum urea enzymatically. *Ann Chem.*, 49: 464–469.

- 29. Plutzky J and Ridker PM (2001): Statins for stroke. Circulation 103, 348-350.
- 30. Quiles JL, Huertas JR, Battino M, Mataix J, Ramirez-Tortosa MC (2002): Antioxidant nutrients and adriam-ycin toxicity. Toxicology 180: 79-95.
- *31.* Saad SY, Najjar TA, Al-Rýkabý AC (2001): The preventive role of deferoxamine against acute doxorubicin-induced cardiac, renal and hepatic toxicity in rats. Pharmacol. Res. 43, 211-218.
- **32.** Salvemini F, Franze A, Iervolino A, Filosa S, Salzano S, Urisini MV (1999): Enhanced glutathione levels and oxidor-esistance mediated by increased glucose-6-phosphate dehydrogenase expression. J. Biol. Chem. 274, 2750-2757.
- Sies H (1986): Biochemistry of oxidative stress. *Angew.* Chem., Int. Ed. Engl. 25, 1058-1071.
- **34.** Singal PK Li T, Kumar D, danelisen I,Iliskovic N (2000): Adriamycin-indu-ced heart failure: mechanism and mod-ulation. Mol. Cell. Biochem. 207, 77-86.
- 35. Tesar V Zima T, Poledne R, Stejskalova A, Teminova J, Stipek S, (1995): the effect of lovastatin on development of adriamycin nephropathy in *rats. Sb Lek. 96* (1): 35-42.
- 36. Uchiyama M and Mihara M (1978): Determination of malondialdehyde precursor in tissues by thiobarbituric acid teat. Anal Biochem. 86:271–278.
- 37. Venditti P, Balestrieri M, De Le T, Di Meo S (1998): Free radical involvement in doxorubicin-induced electrophysiological alterations in rat papillary muscle fibers. *Cardiovasc. Res. 38, 695-702.*
- **38. Wahio M, Nanishi F, Onoyama K, Okuda S, Fujishima M (1993):** Effects of anti-hyperlipidaemic agent or dietary protein restriction on progressive renal

deterioration in adriamycin-induced nephropathy in rats. Int. Urol Nephrol. 25 (3): 295-303.

- 39. Wapstra FR, van Goor H, de Jong PE Navis G, de Zeeuw D (1999): Dose of doxorubicin determines severity of renal damage and responsiveness to ACEinhibition in experimental nephrosis. J Pharmacol Toxicol; 41: 69-73.
- Weitz-Schmidt G (2002): Statin as antiinflammatory agent. Trends Pharmacol Sci. 23: 482-486.
- **41.** Wenke K, Meiser B, Thiery J, Nagel D, Von Scheidt W, Steinbeck G, Seidel D, Reichart B (1997): Simvastatin reduces graft vessel disease and mortality after heart transplantation. Circulation 96, 1398-1402.
- 42. Yagmurca M, Erdogan H, Iraz M, Songur A, Ucar M, Fadillioglu E (2004): Caffeic acid phenylethyl ester as a protective agent against doxorubicin nephrotoxicity in rats. *Clinica Chim. Acta* 348, 27-34.
- 43. Zima T, Tesar V, Stipek S, Crkovska J, Polendne R, Teminova J, Platenik J, Pychilk I, Merta M, Nemecek K (1997): The influence of cyclosporine on lipid peroxidation and superoxide dismutase in adriamycin nephropathy in rats. *Nephron*; 75 (4): 464 - 468.
- 44. Babu E, Gopalakrishnan VK, Sriganth IN, Gopalakrishnan R and Sakthisekaran D. (1995): Cisplatin induced nephrotoxicity and the modulating effect of glutathione ester. *Mol. Cell Biochem.,; 144: 7–11.*
- 45. Wang Y, Wang YP, Tay YC and Harris D.C. (2000): Progressive adriamycin nephrotherapy in mice: sequence of histologic and immunohistochemical events. Kidney Int.; 58 (4): 1797-1804.

Protective Effect of Simvastatin Against.....

التأثير الوقائي لعقار السيمفستاتين ضد التأثير السام لعقار الأدرياميسين على الكلي للفئران ؛ دراسة كيميائيه حيوية و هستولوجيه

نيره عبد الباقي (1)؛ لمياء حماد (2)؛ طارق عبدا لله عطية (3) (1) قسم الفار ماكولوجي؛(2) قسم الكيمياء الحيوية. كليه الصيدلة (بنات) الاز هر ؛ (3) قسم الهستولوجي. كليه الطب (بنين)؛ جامعة الأز هر - القاهرة

استخدام عقار الأدرياميسين (مضاد حيوي و مضاد للأورام) يعتبر محدودا نظراً لتأثيره السام على عضلة القلب و الكلى. و يعتبر هذا التأثير السلبي نتيجة لزيادة الشقاق الحرة و الاكسده الفوقية للدهون.

الغرض من البحث: در اسة التأثير الوقائي لعقار السيمفستاتين ضد التأثير السام لعقار الأدرياميسين على الكلي للفئر ان ؛باستخدام الوسائل الكيميائية الحيوية و الهستولوجيه.

وقد استخدم لهذا البحث ثمان و عشرون من ذكور الفئران السويسرية البيضاء السليمة حيث قسمت إلى أربع مجموعات؛ المجموعة الأولى ضابطة؛ و المجموعة الثانية تم حقنها بعقار السيمفستاتين؛ و المجموعة الثالثة تم حقنها بعقار الأدرياميسين؛ المجموعة الرابعة تم حقنها بعقار السيمفستاتين و الأدرياميسين. و قد أخذت عينات من الدم لقياس نسبة اليوريا والكرياتنين و الزلال و البروتين الكلى. كما أخذت عينات من الكلى لدراسة التغيرات الهستولوجية و الهستوكميائية و كذلك بعض الإنزيمات مثل الجلوتاثيون و غيرها فى الدم . وقد لوحظ انخفاض نسبة الجلوتاثيون و بعض الإنزيمات الأخرى و زيادة الاكسده الفوقية للدهون في نسيج الكلى؛ كما لوحظ تشوهات و ضمور في النسيج الكلوي و خاصةً الأنابيب الكلوية نتيجة لتأثير الأدرياميسين. و بعد الحقن بعقار السيمفستاتين مع الأدرياميسين لوحظ تحسن ملحوظ في أنزيمات و تركيب نسيج الكلى. الأدرياميسين لوحظ تصان ملحوظ في أنزيمات و تركيب نسيج الكلى. الأدرياميسين الوط تشيم السيمفستاتي على النسيج الكلوي و معار السيمفستاتين مع الأدرياميسين لوحظ تحسن ملحوظ في أنزيمات و تركيب نسيج الكلى. الأدرياميسين الوط تشيم السيمفستاتي على النسيج الكلوي من الأدريامين السيمفستاتين مع الأدرياميسين الوحظ تصان السيمفستاتي على النسيج الكلوي الميم الأدريامية الدراسة قد الأدرياميسين الوط تر السيمفستاتي على النسيج الكلوي مند التأثير الضار و السام عقار النسيج الكلوي.