## **Image Case:Endoscopic Banding of Dieulafoy's Lesion in 9 Years Old Girl**

## Mohamed Refaey, Tarik Zaher

*Tropical Medicine Department, Faculty of Medicine, Zagazig University, Egypt. tareqzaher@gmail.com* 

A 9 years old girl presented with first attack of hematemesis and melena .Upper gastrointestinal endoscopy revealed active blood spurting from Dieulafoy's lesion ~ 5 cm away from the cardia .Endoscopic banding was performed ,followed by mucosal tattooing using methylene blue, with excellent hemostasis.

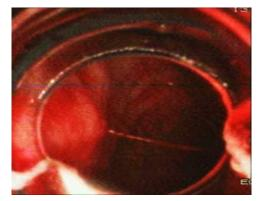

**Figure 1:**Active blood spurting from Dieulafoy's lesion.

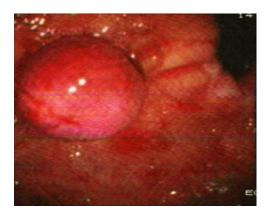

Figure 2: Dieulafoy's lesion after banding.

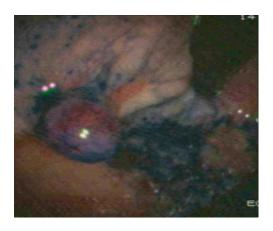

Figure 3: Mucosal tattooing using methylene blue, with excellent hemostasis.