Biochemical and histopathological studies on the influence of aqueous extract of fenugreek seed (Trigonella foenum graecum) on alloxan diabetic male rats.

Enas A. M. Khalil

National Organization For Drug Control And Research

Abstract

Diabetes and the related complications continue to be a major medical problem in Egypt. In spite of the warning of adaptation for regime diet, practicing exercise and administering hypoglycaemic drugs.

The toxic side effects, contraindication and sometimes diminutions in response after prolonged use of antidiabetic drugs encouraged to search for therapeutic herbal remedies for safety, efficacy and economy. Diabetes is manifested by multiple disturbances in the metabolic processes of the body, which are attributed to an insufficient supply of insulin. Many plants were known for their activity as antidiabetic agents

This investigation aims to clarify the role of fenugreek seed aqueous extract in its therapeutic dose on beta cells number, blood glucose and plasma insulin levels in alloxan diabetic rats. Also to illustrate the functional biochemical changes and the associated histopathological alternations in pancreas, liver, kidney, aorta and testes as influenced by fenugreek and alloxan induced diabetes for 4-weeks of treatment.

24 adult male albino rats were divided into four groups, control, diabetic, diabetic rats treated with 0.1mg/kg B.W. of fenugreek seed aqueous extract and 0.1mg/kgB.W. fenugreek treated group for 4-weeks.The results indicated that, in the diabetic state significant increase in plasma glucose accompanied by significant reduction in plasma insulin and beta cells number. Significant increase in serum AST, ALT and ALP associated with dilatation and severe congestion of central vein and sinusoids, vacuolization and necrotic areas. Inflammatory area around portal tract. Significant increase in serum urea and creatinine accompanied by atrophy of most glomerular tuft, others displaying swelling and hyperemia. Diffuse extravagations of red blood cell between the degenerated renal tubules. Dilatation and severe congestion of blood vessels. Dilated convoluted tubules, contain hyaline casts in their lumens were observed. Significant increase in serum total cholesterol and triglycerides accompanied by degenerative changes in aorta and formation of medial calcinosis in some cases, significant decrease in serum testosterone levels associated by germ cells depletion as well as sloughing and degeneration of sperms.

In conclusion, fenugreek seeds exhibited antioxidant property could ameliorate the alternations induced in diabetes.

This investigation recommended that higher concentrations of debitterized fenugreek seeds may double the regeneration of beta –cells in pancreas, further studies would be done in mammals.

Fenugreek seed aqueous extract exhibited antioxidant property which ameliorated the biochemical and histopathological alternation induced by alloxan.

In conclusion, higher concentrations of debitterized fenugreek seeds can regenerate beta cells in pancreas; further studies would be done in mammals.

Introduction

Fenugreek-El Helba- (Trigonella Foenum Graecum) L.[Fam.Fabaceae]. It used for thousands of years to reduce blood sugar , increase lactation , stomach ulcers, appetite loss, Fever, catarrh of the respiratory tract, bronchitis, pellagra and eczema (Blumenthal *et al*,2000).

Many studies have shown that the fenugreek seeds exhibit anti diabetic action (Sharma *et al*,1996), hypolipidaemic effect (Sharma, *et al*,1996),hypocholesterolemic effect(Al-Habori and Raman 1998) & (Thompson and Ernst, 2003), antitumor activity (Sur, *et al*, 2001), antiulcer property (Pandian *et al*, 2002), immunomodulatory effects (Bin-Hafeez *et al*, 2003) and lactation induction (Tiran, 2003).

Feungreek seed contains 45-60% carbohydrates, mainly mucilaginous fiber (galactomannans); 20-30 proteins high in lysine and tryptophan, 5-10% fixed oils (lipids),pyridine-type alkaloids mostly trigonelline (0.2-0.36%), choline (0.5%), gentianine, and carpaine, flavonoids ,free amino acids, calcium and iron ,saponins, glycosides , cholesterol and sitosterol, vitamins A1,B2,B3,B,C and D, nicotinic acid and volatile oils (Blumenthal *et al*, 2000, and Shang *et al*, 1998).

Diabetes is a common chronic disease of man race is manifested by multiple disturbances in the metabolic processes of the body, which are directly attributed to an insufficient supply of insulin.

This investigation aims to clarify the role of fenugreek seed aqueous extract in its human therapeutic dose on beta cells number, blood glucose and plasma insulin levels in alloxan diabetic rats. As well as to illustrate the functional biochemical changes and the associated histopathological alternations in pancreas, liver, kidney, aorta and testes as influenced by fenugreek and alloxan for 4-weeks of treatment.

Materials and Methods Plant material

Fenugreek seeds were obtained from local market, cleaned of extraneous matter and ground into a fine powder .200ml boiling distilled water were added to 2.5gm powder fenugreek seed ,left it for 10minutes and filtered .The filtrate was dried at 35-45C° in incubator.

Animals

Male albino rats weighing 120 ± 10 gm bodyweights were purchased from Helwan Farm.

The animals were kept at the room temperature of 25 \pm 5C° with a natural lighting cycle (12) hours . They were kept

under observation for about two weeks before the initiation of the experiment.

Diabetes were induced in overnight fasted animals by a single subcutaneous injection of alloxan monohydrate (Sigma USA). In a dose of 120mg /kg Bwt.

Dissolved in acetate buffer immediately prepared before usage. Seven days after injection of alloxan blood glucose levels of all surviving rats were determined. Only rats with glucose levels above 200mg/ml were considered diabetic and employed for the assay.

Experimental design

Twenty –four adult male albino rats weighing (110-130gm). They divided into four groups 6 each. Group I, represented control, group II diabetic rats, group III diabetic rats treated with 0.1mg of fenugreek seed aqueous extract and group IV treated with 0.1mg of fenugreek extract, that dose equivalent to human therapeutic dose (Paget and Barnes, 1964) daily for 4 weeks.

Blood Sampling

Blood samples were collected from retro-orbital vein in three separate tubes, one tube with EDTA for determination of haematological parameter .Red blood cells (RBCs) and (WBCs) were counted in Neubarer Hemocytomter. The second tube containing potassium oxalate and sodium glucose for estimation of fluoride (Trinder, 1969) and insulin . The third containing the blood was allowed to clot at room temperature and the serum obtained after centrifugation was used for determination serum aspartate amino transferase (AST), alanine amino transeferase (ALT) (Reitman and Frankle, 1957), alkaline phosphtase (ALP) (German Society for clinical chemistry, 1972), urea (Tabacco et al,1979) ,creatinine (Bartles et al,1971) ,total cholesterol (Allain et al., 1974), Triglycerides (Bucolo and David, 1973), total protein (Doumas, 1975), albumin (Doumas et al. ,1971), and globulins were calculated as the difference between total protein and albumin. Insulin and testosterone were estimated by Kits obtained from IMX Abbott Labs, IL/USA.

Histological examination

Fresh liver, kidney, aorta and pancreas samples were collected in formol saline. Testes were collected in Bouin' fluid. All samples were stained with H&E. Some sections of pancreas were fixed with modified aldehyde –Fuchsine (M.A.F.) (Kiernan, 1999).

Statistical analysis

All data obtained were analyzed using student 't'-test according to (Sendecor and Coebram ,1969).

Results and Discussion

Diabetes is manifested by multiple disturbance in the metabolic processes of the body, which are directly attributed to an insufficient supply of insulin. This investigation aims to clarify the role of fenugreek seed aqueous extract in its human therapeutic dose on beta cell numbers, blood glucose and plasma insulin levels in alloxan diabetic rats. As well as to functional biochemical illustrate the changes and the associated histopathological alternations in pancreas, liver, kidney, aorta and testes as influenced by fenugreek and alloxan induced diabetes for 4-weeks of treatment.

A decrease in rat body weight was noted in alloxan –induced diabetic rats for 4-weeks in comparison with control (table 1). A significant decline in rat body weights treated with alloxan (Joy and Kuttan, 1999), and streptozotocin (Bwititi *et al*, 2000). Alloxan a cytoxic agent affect organs and metabolism which lead to significant decline in the growth rate. But when the diabetic rats treated with fenugreek seed aqueous extract, the decrease in body weight was nearly suppressed after 4weeks. Fenugreek extract treated rats showed non-significant increase in body weight over the experimental period.

Fenugreek aqueous extract exhibited antioxidant property (Thirunavukkarasu *et al*., 2003), which protects the functional organs and increase body weight

Table (1) displayed lower blood parameters of the diabetic rats against the control values The red blood cells were significantly decreased after 30 days in diabetic rats due to the increase in lipid peroxidation of the erythrocyte cell membrane and destruction of red blood cells (anemia) (Kang-Xin *et al* ,1990). Reduction in haemoglobin concentration is considered as useful indicator for lower number of red blood cells.

Non-significant change of white blood cell at 4-weeks by alloxan treatment was detected Rats treated by fenugreek extract displayed non-significant variation from the corresponding control after month in RBCs, Hb% and in WBCs. Fenugreek treated diabetic displayed non-significant alternation in RBCs, Hb% and in WBCs comparable to control (table 1).

The anti-oxidant property of fenugreek (Thirunavukkarasu etal, 2003), inhibit lipid peroxidation of the erythrocytes. Fenugreek contains iron (Blumenthal *et al*,2000), it can improve anemia conditions .

Plasma glucose levels were significantly elevated in alloxan diabetic rats and this was associated with low plasma insulin concentration (table1). This result was due the cytotoxic agent alloxan which cause a massive reduction of the β cells of the islets of langerhans in pancreas of diabetic rats comparable to control (figs.1 & 1a) . Also severe β -cells necrosis and intracellular vacuolation were observed (figs. 2 & 2a), which induced hyperglycemia. Diabetic animals treated with fenugreek extract had lower blood glucose and this was accompanied by an increase in plasma insulin concentration (table1) .The number of β -cells relatively increased ,the islets appeared more organized and less vacuolated (figs. 3 & 3a).Fenugreek extract treated rats(figs.4 & 4a)displayed lower blood glucose and increase insulin level. The hypoglycemic effect of fenugreek extract may be due to the major existence of 4- isohydroxy leucine which stimulates insulin secretion from pancreas (Al-Habori and Raman 1998) & (Haefele et al, 1997). Sharma et al (1996) recorded that 100gm of fenugreek debitterized powdered seeds for 10 days significantly reduced blood sugar for type I diabetes .It may be due to the regeneration β cells number. Puri *et al*, (2002) reported that hypoglycemic effect

of fenugreek may be mediated through stimulating insulin synthesis and /or increasing secretion β pancreatic cells of langerhans.

In the diabetic non -treated rats (table 1) serum aspartate aminotransferase, alanine aminotransferase and alkaline phosphatase increased significantly compared to their corresponding control .The augmentation in these enzymes may be due to the hepatotoxic effect of alloxan or may following hepatic necrosis be a result (Tanak et al, 1988 and Cornelius, 1989). Also liver obtained various pathological changes in comparison with control(fig.4) were dilatation and severe congestion of central veins and sinusoids necrotic areas of hepatocytes (figs.4a & 4b). Inflammatory area around portal tract was observed (fig.4c). Diabetic rats treated with fenugreek displayed significant decrease in Serum AST, ALT and ALP (table 1). Liver showed amelioration in histological pattern (fig.5). Fenugreek extract treated rats showed non significant increase in serum AST, ALT and ALP (table1). Liver displayed nearly normal architecture (fig.6). Bin-Hafeez et al, (2003) observed that, no elevation in liver function enzymes by fenugreek treatment. As well as (Duke, & (Kapoor, 1990) recorded 1985) that fenugreek has no inflammatory disorder in liver

Significant increase in urea and creatinine was observed in diabetic rats (table 2) ,which attributed to increased protein catabolism (Finco, 1984) and to glomerular or tubular destructive changes (Ravel, 1984). The pathology of kidney dilatation appeared as and severe congestion of blood vessels (fig.10). Majority of convoluted tubules cloudy swelling, contained hyaline cast in their lumen and vacuolar degenerative changes were observed in some renal tubules (fiq.10c). Diffuse extravagations of red blood cells between the degenerated renal tubules (fiq.10). The glomerular tuft were congested, atrophied (fq.10a) and some of them were swollen(fiq10b) . In fenugreek treated diabetes significant decrease was noticed in urea and creatinine levels .An improvement in kidney structure occurred (fiq.11). The involvement of free radicals in alloxan nephrotoxicity may be normalize by fenugreek (Ravikumar and Anuradha 1999). fenugreek treated rats, showing normal appearance in kidney (fiq.12)

The analysis of data showed marked increase in serum total cholesterol and triglycerides (table,2) which accompanied by degenerative changes of aorta (fiq.14) and in some cases formation of medial calcinosis (Fiq.14a)in diabetic rats comparable to control ones (fiq.13).

Atherosclerosis is a diabetes macrovascular complication, which account for most of mortality in diabetic population (king, *et al.*,1990). Fenugreek treated diabetic rats significantly reduced serum total cholesterol and triglycerides (table,2) and prevented degenerative changes in aorta and atherosclerosis (Fiq.15). In rats treated with fenugreek aorta revealed normal pattern (fiq.16).

Fenugreek contains lecithin which dissolve cholesterol and contains lipotropic (fat dissolving) substances ,which dissolves deposits of fat ,prevents fatty accumulates and water retention (Blumenthal *et al.*, 1998) . Al-Habori and Raman (1998) reported that fenugreek hypocholesterolemic effect has been attributed to increased conversion of hepatic cholesterol to bile salts due to loss,of complexes of these substances ,in the feces, with fenugreek fiber and saponins.

Serum total protein and albumin was significantly reduced in diabetic rats comparable to control ones (table1). The decrease in serum total protein was due to a reduction in ribosomal protein synthesis as a result of insulin deficiency (Jefferson et al., 1983). The decrease of serum albumin and the increase in globulin level (table 2) was another confirmation of liver damage (Kanko, 1989). In diabetic rats treated with Fenugreek, serum total protein and albumin levels restored to normal values (table 2). was due to fenugreek result This antioxidant property which improves organ functions (Devasena and Menon, 2002 & Thirunavukkarasu et al, 2003). Rats treated with Fenugreek recorded non-significant increase in serum total protein, albumin and globulin compared with the control ones.

Alloxan induced diabetes in male rats significantly lowered serum testosterone level . Also the testis of diabetic animals showed inactive seminiferous tubules, characterized by focal disorganization of germ cells (fig.18) in comparison with control (fiq 17). The testis has been described to be a sensitive target for diabetic complications (Tarleton et al., 1990 & Gondos and Bevier, 1995). Fenugreek treated diabetic rats serum testosterone level revealed non significant decrease from control group . Testis showed partial recovery (fiq.19) .Rats treated with fenugreek recorded significant increase from the control ones. Testis pattern displayed normal (fig.20). Fenugreek has estrogenic effect (Duke et

al., 2002), low levels of dietary phytoestrogen have a biological effect in the testis (Robertson *et al*, 2002).

Fenugreek seeds are rich in flavonoids (Gupta and Nair, 1999),thus the phenolic structure of fenugreek makes it a radical scavenger for the alternations induced by cytotoxic alloxan.

In conclusion, fenugreek seeds exhibited antioxidant property could ameliorate the alternations induced in diabetes.

This investigation recommended that higher concentrations of debitterized fenugreek seeds may double the regeneration of beta –cells in pancreas, further studies would be done in mammals.

Table (1): Showing the effect of treatment 0.1mg/kgBW fenugreek seeds aqueous extractfor 4 weeks in body weights , some haematological parameters, blood glucose, insulin and some liver function tests in normal and diabetic rats.

Control	Diabetic	Diabetic treated with fenugreek	Normal treated with fenugreek
145.83	123.33*↓	140	155.83
±4.92	±6.83	4.2 ±	± 5
535	2.25*↓	4.5	6.2
±0.66	±2	±0.5	±0.35
4.66	6.76	6	4.6
±0.6	±0.8	±1	± 0.54
16.33	12.5*↓	15.16	17.33
±1	±0.8	± 0.75	1.63
85	280*↑	150*↑	79*↓
±2	±5	±10	± 2.1
12.5	7.5*↓	10	14
±0.5	±0.8	± 1	±0.5
39	52*↑	42	40
±4.5	±2.3	± 4	±3.5
24	44*↑	35	27
±2.5	±3.1	± 4	±3
56	97*↑	70	58
±6	±3.4	±3.8	4.8
	$ \begin{array}{c} 145.83 \\ \pm 4.92 \\ 535 \\ \pm 0.66 \\ 4.66 \\ \pm 0.6 \\ 16.33 \\ \pm 1 \\ 85 \\ \pm 2 \\ 12.5 \\ \pm 0.5 \\ 39 \\ \pm 4.5 \\ 24 \\ \pm 2.5 \\ 56 \\ \end{array} $	145.83 $123.33^*\downarrow$ ± 4.92 ± 6.83 535 $2.25^*\downarrow$ ± 0.66 ± 2 4.66 6.76 ± 0.6 ± 0.8 16.33 $12.5^*\downarrow$ ± 1 ± 0.8 85 $280^*\uparrow$ ± 2 ± 5 12.5 $7.5^*\downarrow$ ± 0.5 ± 0.8 39 $52^*\uparrow$ ± 4.5 ± 2.3 24 $44^*\uparrow$ ± 2.5 ± 3.1 56 $97^*\uparrow$ ± 6 ± 3.4	145.83 ± 4.92 123.33* \downarrow ± 6.83 140 $4.2\pm$ 5.35 ± 0.66 2.25* \downarrow ± 2 4.5 ± 0.5 4.66 ± 0.6 6.76 ± 0.8 6

Number of rats in each group=6 P<0.05 in

P<0.05 in comparison to control group

Table (2): Showing the effect of treatment 0.1mg/kg BW fenugreek seeds aqueous extractfor 4 weeks in some kidney function tests , cholesterol, triglycerides, totalproteins, albumin, globulins and testosterone in normal and diabetic rats.

Groups Parameters	Control	Diabetic	Diabetic treated with fenugreek	Normal treated with fenugreek
Urea	22	34*↑	28	24
mg%	±2	±1.5	± 1	± 2.5
Creatinine	0.7	1.5*↑	1.1	0.8
mg/dl	±0.035	±0.05	±0.05	±0.03
Cholesterol	128	200*↑	140	113
mg/dl	±4.2	±6	±3.8	±3
Triglycerides	50	105*↑	70	45
mg/dl	±7	±5.7	± 6	±5
Total proteins	6.5	5*↓	6	7
g/dl	±0.5	±0.3	±0.5	± 0.3
Albumin	3.5	3	3.5	4
g/dl	±0.2	±0.1	± 0.2	±0.1
Globulins	3	2	2.5	3
g/dl	±0.3	±0.2	± 0.3	±0.2
Testosterone	1.6	0.71*↓	1.5	2.5↑
ng/ml	±0.02	±0.05	± 0.06	±0.1

Number of rats in each group=6 *P<0.05 in comparison to control group

Legend of figures

Fig.1: Control rat pancreas showing islet of langerhans containing α , β and δ cells. β cells are the most abundant cells M.A.F. x 200.

Fig.1a: Control rat pancreas M.A.F. x1000

- Fig.2 : Diabetic rat pancreas showing, reduction in the pancreatic β cell numbers, β cell vacuolization and necrosis in some surviving β cells M.A.F. x 400.
- Fig.2a:Diabetic rat pancreas M.A.F. x1000
- **Fig.3:** Fenugreek extract treatment, showing relatively increasing ß cells number M.A.F. x x400

Fig. 3a : Fenugreek extract treated rats M.A.F. x1000

Fig.4: Fenugreek extract treated diabetic rats showing slight improvement in β cell numbers

M.A.F. x400

- Fig. 4a: Fenugreek extract treated diabetic rats M.A.F. x1000
- **Fig. 5:** Control rat liver showing the normal histological structure of hepatic , with hepatic cords ,hepatic sinusoids and central vein H & E x400.

Fig.6 : Diabetic rat liver ,showing dilatation and severe congestion of central vein, vacuolization and necrotic area of hepatocytes. Inflammatory cells in the hepatocytes.

H & E x400.

Fig.6a: Diabetic rat liver , showing dilatation and severe congestion of sinusoids and inflammatory cells in the hepatocytes.

H & E x400.

- **Fig.6b:** Diabetic rat liver , showing dilatation and severe congestion of portal tract and inflammatory area around it. H & E x400.
- **Fig.7:** Liver of diabetic rat treated with fenugreek extract, showing ameliorating in the histological structure. H & E x100.
- **Fig.8:** Normal rats treated with fenugreek extract showing nearly normal appearance of hepatic architecture H & E x100.
- **Fig.9:** Kidney of rats in control group, showing normal histological structure of glomeruli and renal tubules H & E x400.
- **Fig.10:** Kidney of diabetic rats , showing dilatation and severe conge-stion of blood vessels ,diffuse extravagation s of red blood cells between renal tubules H & E x200.
 - Fig.10a: Kidney of diabetic rats showing glomerular atrophy

H & E x200.

- **Fig.10b:** Kidney of diabetic rats showing glomerular swelling and tubular degenerative changes H&Ex400.
- **Fiq.10c:** Kidney of diabetic rats showing glomerular atrophy ,dilated convoluted tubules contain hyaline cast in their lumen

H & E x400.

Fig.11: Kidney of diabetic rats treated with fenugreek , showing amelio-rated histological structure

H & E x400.

- **Fig.12:** Kidney of normal rats treated with fenugreek extract ,showing normal appearance H & E x400
- **Fig.13:** Aorta of rat in control group H & E x200
- Fig.14: Aorta of diabetic rat showing degenerative changes

H & E x400.

- Fig.14a: Aorta of diabetic rats , showing formation of medial calcinosis H & E x200
- Fig.15: Aorta of diabetic rats treated with fenugreek extract , showing normal histological appearance H & E x200.
- Fig.16: Fenugreek treated rats , showing normal pattern H & E x400.
- Fig.17: Testis of rat in control group showing the normal histological structure of the seminiferous tubules with different series of spermtogenic layers and spermatozoa H & E x400
- **Fig.18:** Testis from diabetic rats showing abnormal seminiferous tubules characterized by germ cells depletion as well as sloughing ,degeneration of sperm and debris of spermatogenesis cells could be observed H & E x400
- Fig.19: Testis of diabetic rat treated with fenugreek extract , showing partially recovery in seminiferous tubules H & E x400
- **Fig.20:** Testis of normal rats treated with fenugreek for 4weeks showing well developed seminiferous tubules and well developed spermatogenetic activity and leyding cells. H & E x400.

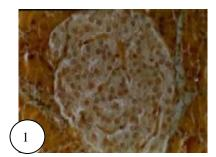

M.A.F X 400

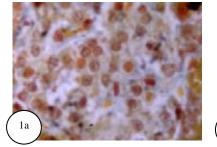

M.A.F X 1000



M.A.F X 400

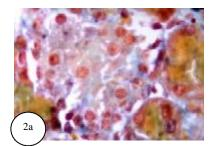

M.A.F X 1000

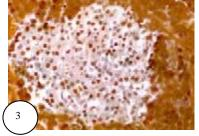

M.A.F X 400

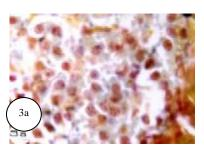

M.A.F X 1000

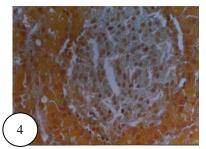

M.A.F X 200

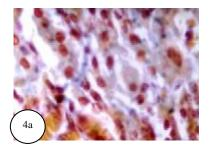

M.A.F X 1000

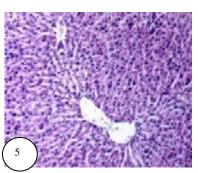

H & E X 400

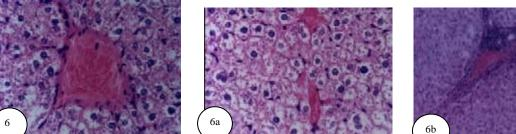

H&E X 400



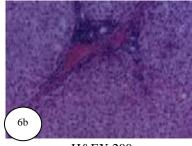

H&EX 200

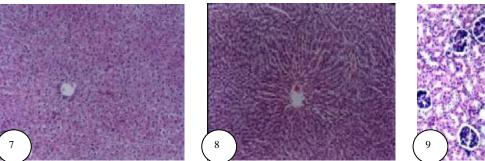

H&E X 100

H&E X 100

H & E X 400 90

Enas A. M. Khalil

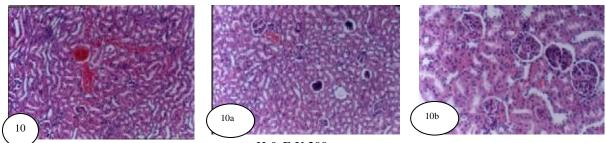

H & E X 200

H & E X 200

H & E X 400

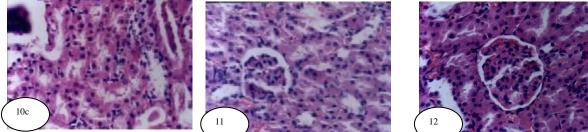

H & E X 400

H & E X 400

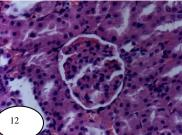

H & E X 400

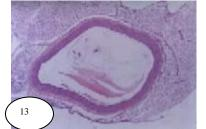

H & E X 200

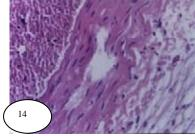

H & E X 400

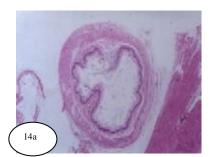

H & E X 200

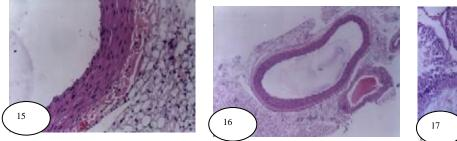

H & E X 200

H & E X 200

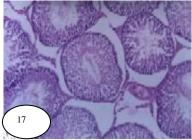

H & E X 400

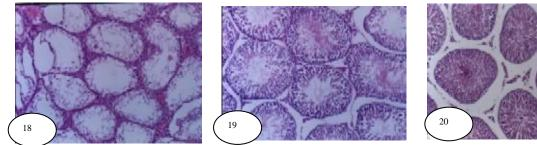

H & E X 400

H & E X 400

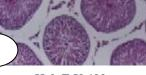

H & E X 400

References

- 1. **Al-Habori,M. and Raman,A .(1998):** Antidiabetic and hypocholesterolemic effects of fenugreek [Review].Phytotherapy Research 12,233.
- Allain,C.C.; Poon,L.S.; Chem,C.S.; , Richamond, W.and Fu,P.C. (1974): Enzymatic determination of total serum cholesterol .Clin ,Chem,20,4.
- Bartles, H.; Bohmer, M.; Filler G., Priem F and Lepage, N. (1971): Micro- determination of creatinine. Clin Chem Acta 32,81.
- Bin-Hafeez, B.; Haque ,R.; Parvez,S. Pandy, S.Sayeed,I and S.Raisuddin(2003): Immunomodulatory effects of fenugreek (Trigonella foenum graecum L.) extract in mice .Int. Immunopharmacol., Feb (2): 257
- Blumenthal, M.; Busse, W. and Goldberg, A. (1998):The Complete Commission E Monographs. Therapeutic Guide to Herbal Medicines, Boston ,M.A.: Integrative Medicine Communications ,pp.130
- Blumenthal, M.; Goldberg A. and Brinckmann, J. (2000): Herbal Medicine Expanded commission E, Monographs copy right American Botanical Council Published by Integrative Medicine .Communications1029, Chesinut Street, Newton, MA)2464 P.130
- 7. **Bucolo, G. and David, H.(1973):** Quantitative determination of serum triglycerides by the use of enzymes .Clin,Chem.,19,476.
- 8. **Bwititi,P.;Musabayane,C.and Nhachi, F.(2000):**Effects of Opuntia megacantha on blood glucose and kidney function in streptozotocin diabetic rats J.Ethnopharma.69,247
- Cornelius, C.E., (1989): Liver function In:Clinical biochemistry of domestic animals. Jiro Kaneko 4th ed .Academic Press P.364
- Devasena, T.and Menon, V.(2002): Enhancement of circulatory antioxidants by fenugreek d 1,2 –dimethylhydrazineinduced rat colon carcinogenesis. J.Biochem MolBio,Aug.,6(4) 289.
- Doumas,B.T.; Waston, W.A .and Briggs, H.I. (1971): Albumin standers and measurements of serum albumin with Bromocresol .Clin .Chem.Acta,31:8
- 12. **Doumas,B.T.(1975):**Standards for total serum protein assays .A colloborative study.Clin.Chem.21(8) :1159.

- 13. **Duck, J.A.(1985):** HandBook of Medicinal Herbs ,CRC Press, Boca Raton ,EL,CRC
- Duck,J.A.; Codwin, M.J.,and Cillier, J.(2002):Hand Book of Medicinal Herbs CRC press P.296
- 15. **Finco,D.R** (1984): Kidney function In :Clinical diagnosis and management by laboratory methods .Henry ,J.B. editor (17Th edition)W.B.Saunders .company Philadelphia.p.441.
- 16. German Society for clinical chemistry (1972):Standard method for clinical chemistry ,standard method for determination of alkaline phosphatase (ALP)activity J.Clin.Chem.Clin.Biochem,0, 290
- 17. Gondos,B.and Bevier ,W.(1995):Effect of insulin on testicular alternations in the nonobese diabetic mouse .Ann.Clin. Lab. Sci, 25:272.
- Gupta, R.and Nair, S. (1999): Antioxidant flavonoids in Indian diet .South Asian J.Prev Cardiol. 3:83 Haefele, C.; Bonfils,C.and Sauvaire,Y. (1997): Characterization of a dioxygenase from Trigonella foenum involved in 4-hydroxy isoleucine biosynthesis .Phytochemistry ,44,563
- 19. Joy, K.L. and Kuttan, R.(1999): Antidiabetic activity of Picrorrhiza kuroa extract .J. Ethnopharama. 167,143.
- 20. Jefferson ,L.S.;Warren,S.L;Peavy .D.E.; Miller, J.B.;Appel,M.;Taylor T.M.(1983)
 Diabetes induced alternations in liver protein synthesis : Changes in the relative aboundance of mRNA for albumin and other plasma proteins.
- 21. **Kaneko, J.** (1989):Clinical Biochemistry of Domestic Animal 4th ed.Academic press,inc.New York,London Tokyo
- 22. Kang-Xin;Fang-Yunzhong;Xin-Wanjuan and Sunchunr ,P.U.(1990): Observation on the effects of irradiation in vitro and in vivo on the SH-group of rat erythrocyte membrane by spine lable technique.j.Rad.Res.Rad.process,8(2):103
- 23. **Kapoor, L. D.(1990):** Handbook of Ayurvedic Medicinal plants ,CRC Press Boca Raton, fl
- 24. **Kiernan, J.A. (1999):**Histological and histochemical Methods. Theory and Practice 3rd ed P.161.Printed in Great Britain by the both Press, Somerest.
- 25. **King,G.L.;Kosinski,E.and Kwok,c.** (**1990**): Cardio-vascular complications of diabetes. In:Principle and practice of endocrinology and metabolism by Becker ,K. J.B. Lippincott company p.1127

- 26. **Paget, G. E. and Barnes, J.M.(1964):**"In toxicity tests" Vol.(1). Chapter (6) P.135, Editor: Laurance, D.R. and A. L. Academic Press, London, New York.
- 27. Pandian, R.S. ;Anuradha C.V. and Viswanathan, P.(2002).:gastroprotective effect of fenugreek (Trigonella foenumg graecum) on experimental gastric ulcer in rats .J.Ethnopharma.;Aug,81(3):393.
- Puri, D.;Prabhu, K.M.; Murthy, P.S.(2002): Mechanism of action of a hypoglycemic principle isolated From fenugreek seeds. Indian J Physiol Pharmacol. Oct;46(4):457
- 29. **Ravel, R.(1984):** Renal function tests .In: Clinical laboratory medicine .Clinical application of laboratory data 4th ed. Year Book Medicalpublishers,Inc.P.129
- Ravikumar,P. and Anuradha C.V. (1999):Effect of fenugreek seeds on blood lipid peroxidation and antioxidants in diabetic rats.PhytotherRes.May;13(3):197
- Reitman ,S. and Frankle,S.(1957) : A colorimetric method for determination of serum glutamic oxaloacetic and glutamic pyruvic transaminases .Am. J. Clin Path.28:56
- 32. Robertson, K. M.; O'Donnell, I. L. ;Simpson, E.R. and Jones, M.E. (2002):The phenotype of the aromatase knockout mouse reveals dietary phytoestrogens impact significantly on testis function .Endocrinology Aug; 143980;2913
- 33. Sendecor, G.W. and Coebram, W.C.,(1969): In "statistical Methods "6th ed Iowa State Univ. Press Anes, Iowa, U. S.A. P.70
- Sharma, R. D. ;Raghuram, T.C. and Rao, N.S.(1990):Effect of fenugreek seeds on blood glucose and serum lipids in type I diabetes. Eur. J. of clin.Nutr.44,301.
- 35. Sharma, R. D.; Sarkar A. and Hazara D.K. (1996): Use of fenugreek seed powder The management of non-insulin dependent diabetes mellitus Nutrit.Res.,16(18)1339.

- 36. Sharma R.D., Sarkar DKand Hazra B(1996): Hypolipidaemic effect of fenugreek Seed Chronic study in non – insulin dependent diabetic patients. Phytother; 1:334.
- Shang, M.;Cai, S.;Han,J.;,Li.J.; Zhao,X.; Zheng, J.;Namba, T.; Kadota S.;Tezuka, Y.and Fan,W. (1998): Studies on flavonoids from fenugreek (Trigonella foenumg graecum L.).Zhonggue ZhongYooZaZhi.Oct.,23(10):614-639.
- 38. Sur, P.;Das, M.;Gomes, A.;Vedasiromoni, J.R.;Sahu, N.P., Banerjee, s; Sharma R.M.;Ganguly, D.K.(2001): Trigonella foenumg graecum (fenugreek) seed extract as an anti neoplastic agent. Phyto Ther. Res.May;15 (3):257
- 39. Tabacco,A.; Meiattini, F.; Moda, E. and Tarli P.(1979): Simplified enzymatic /colorimetric serum urea nitrogen determination .Clin. Chem.Feb.25,(2):336.
- Tanaka,K.;Nanbara,S.;Tanaka,T;Koide, H. and Hayshi,T.(1988): Aminotransferase activity in liver of diabetic mice. Diabetes Res. Clin.Pract.,5(1):71
- Tarleton ,G.W.;Gondos,B. and Fomby ,B.(1990): Testicular alternations in nonobese diabetic mouse.Endocr.Pathol.,1;85.
- 42. **Tiran, D.(2003):** The use of fenugreek for breast feeding women .Complement Ther. Nur. Midwifery;Aug.,9(3) :155
- 43. Thirunavukkarasu V., Anuradha C., and Viswanathan P.(2003):Protective effect of fenugreek (Trigonella Foenum graecum) seeds in experimental ethanol toxicity J.Ethnoph.3,APR.80(30):237
- 44. Thompson Coon J.S. and Ernst, E.(2003): Herbs for serum cholesterol reduction : a systemat Fam. Pract; Jun,52(6):468
- 45. **Trinder,P.(1969):** Determination of glucose in blood using glucose oxidase with an alternative acceptor .Ann. of Clinc.Biochem.6,24

دراسات كيميائيه حيويه وهستوباتولوجيه على تأثير المستخلص المائى لبذور الحلبه فى ذكور الجرذان المصابه بمرض السكر المستحد ث بالأ لوكزان

أيناس على مهدى خليل الهيئه القوميه للرقابه والبحوث الدوائيه

لازال مرض السكر ومضاعفاته من أكبر المشاكل الطبيه في مصر رغم التحذير لاتباع رجيم غذائي وممارسة الرياضه وتناول الأدويه المضادة لمرض السكر وتظهر الأدويه المضادة لمرض السكر وتظهر الأدويه المضادة لمرض السكر أعراض جانبيه ضاره وعكسيه وأحيانا عدم إستجابة الجسم للدواء بعد الاستعمال لفترة طويله .

ويرجع مرض السكر الي نقص هرمون الأنسولين وهذا يؤدى الى أضطراب العمليات الحيويه فى الجسم وتعرف بعض النباتات لفاعليتها كعلاج لمرض السكر ولذلك صمم البحث لتوضيح دور المستخلص المائى لبذور الحلبه بجرعته العلاجيه للأنسان على خلايا بيتا وعلى مستوى السكر والأنسولين فى الدم وأيضا توضيح التغييرات الكيميائيه الحيويه والهستوباتولوجيه المصاحبه لها فى الكبد والكلى والأورطى والخصيه لمدة أربعة أسابيع.

وقد تم تقسيم عدد24من ذكور الجرذان البالغه الى أربع مجموعات مجموعه ضابطه و ومجموعه مصابه بمرض السكر و مجموعه تعامل فقط بالمستخلص المائى لبذور الحلبة ومجموعه مصابه بمرض السكر ومعامله بالمستخلص المائى لبذور الحلبه

ونتج عن معاملة الفئران بمرض السكر أرتفاع فى مستوى سكر الدم ونقص الأنسولين مصحوبا بنقص عدد خلايا بيتاو أيضا أرتفاع فى مستوى الأنزيمات الناقله للأمين والفوسفاتيز القاعدى كذلك اتساع وأحتقان شديد فى الوريدالمركزى الكبدى وخلو خلايا الكبد من المحتوى السيتو بلازمى مع تنكرز خلايا الكبد ووجود خلايا التهابيه حول المنطقة البابيه وقد لوحظ أيضا أرتفاع ذات دلاله إحصائيه في نسبة مصل اليوريا والكرياتنين مع تضخم وأضمحلال وأحتقان فى معظم كرات ملبيجى إتساع وأحتقان الاو عيه الدمويه وتضخم وتصلل لبعض الخلايا المبطنه لأنابيب الكلى ولوحظ أيضا أرتفاع ذو دلاله إحصائيه لكل من الكوليستيرول الكلى والدهون الثلاثيه مصحوب بتغيرات مرضيه فى الشريان الأورطى وظهر فى بعض الحلات تكلس جدار الأورطى ووجد أيضا أنخفاض فى مستوى هرمون التيستسيرون مصحوب بنقص عدد الخلايا

ويكتسب المستخلص المائى لبذور الحلبه ظاهره مضاده لللأكسدة حيث تم تحسن فسالتغييرات الكيميائية الحيوية والهستوباثولوجيه المستحدثه بالألوكزان في ذكور الجرذان

ويحث هذا البحث على إجراء تجارب على الحلبه المنزوعة المرارة ذات التركيز الأعلى لتقد ير مدى ذيادة عدد خلايا بيتا في الثدييات