

The Effect Of Acyclovir On The Kidney Of Albino Rats; Histological And Immunohistochemical Study

Amir M. Bassam*, El-Sayed G. Khedr*, Salah E. Mourad** And
Gamal.M. Abou L Hassan**

Departments of Histology* and Anatomy** Al Azhar University

Absrract

Introduction: Acyclovir was the first agent in a novel group of antiviral medications called nucleosides analogues. Acyclovir is commonly used in the treatment of many types of viral infections with minimal side effect.

Aim of the work: The aim of this study was to evaluate the histological and immunohistochemical effect of Acyclovir, antiviral drug, on the kidney of albino rats.

Material and methods: Forty male albino rats have been used and divided into four groups, ten rats each. The first was served as a control group; the second group was treated for one week with 432 mg/Kg B.Wt acyclovir; the third group was treated for 2 weeks; and finally the fourth group was served as recovery group, where animals were examined two weeks after stopping the drug. Rats were decapitated and kidney specimens were taken and stained with Haematoxylin and Eosin as well as immunostaining using Bcl2 monoclonal antibody.

Result: Microscopic examination of the treated groups showed multiple changes in the renal tubules and renal glomeruli including congestion, cellular infiltration, tubular degeneration, glomerular hypercellularity and glomerular tuft shrinkage. The expression of Bcl2 was increased in the treated groups and was focused in the glomerular endothelium and the epithelium of renal tubules; the expression in the tubules was more intense. The previous microscopic changes were also present in recovery group but at lesser degree.

Conclusion: The microscopic changes in the kidneys have been found to be similar to the picture of *interstitial tubulonephritis*, which was reversible changes.

Introduction

Acyclovir was the first agent in a novel group of antiviral medications called nucleosides analogues (Moomaw *et al.*, 2003). Acyclovir is poorly absorbable via both oral and cutaneous administration (Hoglund *et al.*, 2001). It is widely distributed in the body fluids including vesicular fluids, aqueous humor and cerebrospinal fluid (De Clercq 2004). Handerson *et al.* (1997) have stated that acyclovir cross placental barrier, secreted in the breast milk (Bork *et al.*, 2000), and its main route of excretion is the kidney (Moomaw *et al.*, 2003). Within the virally infected cells, acyclovir is metabolized into acyclovir triphosphate that inhibits the synthesis of viral DNA by competing with 2-deoxyguanosine-triphosphate as a substrate for the viral DNA polymerase (Balfour, 1999). *In vitro*, acyclovir is greatly effective against Herpes simplex type 1, followed by Herpes simplex type 2 and Varicella Zoster virus. Whereas, the least

effectiveness is against Epstein- Barr virus, Cytomegalo virus and Herpes type 6 (Balfour, 1999). Resistance to acyclovir is still uncommon, but could be more prevalent in immunocompromised patients (Christophers *et al.*, 1998). Acyclovir is available as tablets, oral suspensions, and injectable solutions (Tod *et al.*, 2001).

Many side effects have been reported after treatment with acyclovir, where neutropenia is the commonest finding (Klimberlin *et al.*, 2001). Amor and Amero (1983) have reported megaloblastic haemopoiesis in patients treated with acyclovir against viral encephalitis. Moreover, neuropsychiatric disorders have been reported in patients treated with acyclovir (Helldin *et al.*, 2003). In rats, Bucur (1995) reported toxic effects on the liver, after administrations of the drug. Also, Sakiba *et al.*, (1995) reported local retinal pigmented epithelium hypertrophy in the retina of rabbits injected with

acyclovir.

Two models of cell death were recorded, the first was necrosis, and the second was apoptosis. A large family of genes that regulate apoptosis has been identified. The first anti-apoptotic gene identified is Bcl-2, which is a member of a large family of homodimerizing and heterodimerizing proteins, some of them inhibit apoptosis such as (Bcl-2 itself and Bcl-xl), while others (Bax, Bad, and Bcl-xl) favor programmed cell death (McDonnell 1996). Bcl2 protein is localized in the membrane of endoplasmic reticulum, nuclear envelop, and mitochondria. Over expression of Bcl2 suppresses apoptosis by preventing the activation of caspases that carry out the process (Wei *et al.*, 2005)

Material And Methods

Forty adult male albino rats, weighing 300 – 350 g, were subjected to the present study. Animals were divided into 4 groups; ten rats each. Animals were housed with free access to food and water, and maintained on a 12 hour light/dark cycle. The first group was served as control group. In the second group rats were intubated with the drug for one week . Each rat received 432 mg/Kg B.Wt acyclovir suspended in distilled water by gavage once daily (Maximum therapeutic daily dose in rats) according to Tartaglione *et al.* (1991) using Paget table. In the third group rats were intubated with the drug for two weak. The fourth group served as recovery group, where animals were examined two weeks after cessation of the drug.

Acyclovir was obtained in the form of Zovirax suspension. Each 5 ml contains 800 mg acyclovir. Zovirax suspension is manufactured for Smithkline Beecham, for Glaxo Wellcome, Egypt. Rats were sacrificed by rapid decapitation, and samples from the kidney were taken, fixed, and processed into paraffin sections of 5 μ thickness.

Haematoxylin and Eosin Staining (H &E) was done to demonstrate the morphological changes in the kidney and Paraffin serial sections of the kidney tissue were processed for immunohistochemical staining (Sternberger *et al.*, 1970). Sections

were incubated with ready to use primary antibody against Bcl2 at room temperature for 1 hour (Bio-Genex laboratories, San Ramon, CA, U.S.A). After washing, the sections were immunostained by Dako En Vision system. Diaminobenzidine (D.A.B.) was used as a chromagen. The first anti serum by phosphate buffered saline. The sections were counterstained with Haematoxylin.

Results were interpreted on the basis of quantitative analysis using OPTIMAS 6.5 software for image analysis and laboratory automation.

Results

Histological examination of the treated animals showed progressive morphological changes in the renal tubules, renal glomeruli and interstitial tissues. These changes were in the form of, congestion and cellular infiltration, which were more prominent in group 3 (fig.4&6). The glomeruli showed hypercellularity and capillary tuft shrinkage as prominent pathological changes (Fig.5). The tubules showed tubular degeneration in the form of cloudy swelling (Fig. 4&6), tubular dilatation and tubular casts as pathological changes (Fig. 4&8). The interstitial tissue showed inflammatory reactions in the form of congestion, and inflammatory cell infiltration (Fig. 6&8). In group 4; the recovery group; congestion, cloudy swelling of renal tubules and glomerular hypercellularity were present but less than that of the treated groups (Fig. 8). In control group minimal Bcl2 expression was found in the epithelium of the glomeruli and tubules (Fig. 9). The expression of Bcl2 was increased in the treated groups in both the glomerular endothelium and the epithelium of renal tubules (Fig.10&11), whereas the expression in the tubules was more intense (Fig. 10). The expression of Bcl2 was more intense in the group 3 than in group 2 (Fig.11&12). In recovery group Bcl2 expression still present in both the glomerular endothelium and the epithelium of renal tubules but less than that of the treated group (Fig. 13). The relation between the Bcl2 exepression in the three groups were exepressed in (Fig 1)

Table 1: the mean optical density values of different groups of rats examined for acyclovir.

GROUPS	Control	1 Week	2Weeks	Recovery
Mean O.D	0.231678	0.293617	0.306622	0.264031

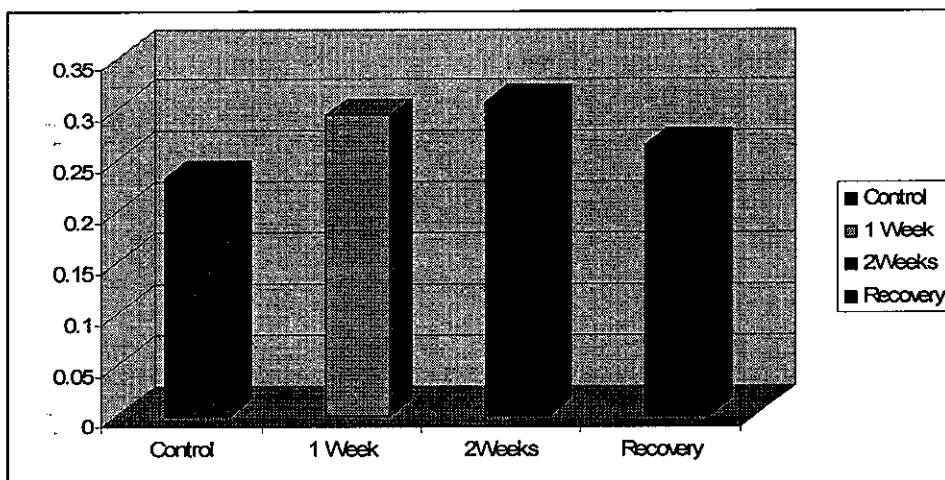

Fig. (1): histogram representing the relation between the mean optical density values of different groups of rats examined for acyclovir.

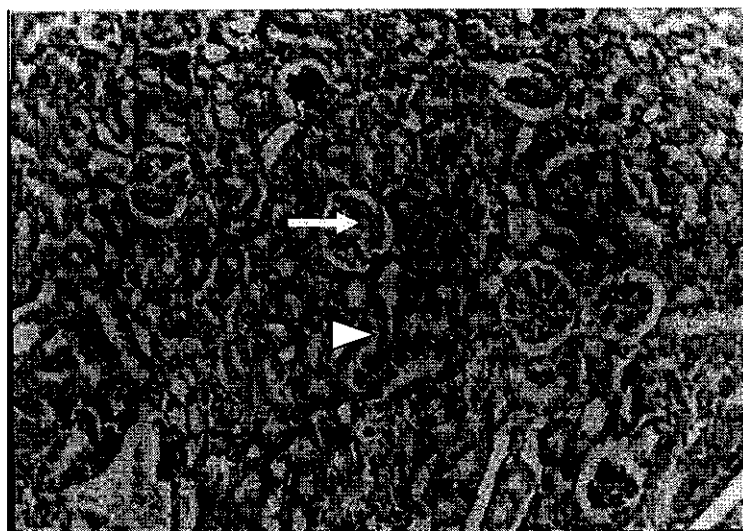

Fig. (2): A photomicrograph of a section in a control rat's kidney showing normal glomerular tuft (arrow) and tubules (arrow head).

(Hx & E X100)

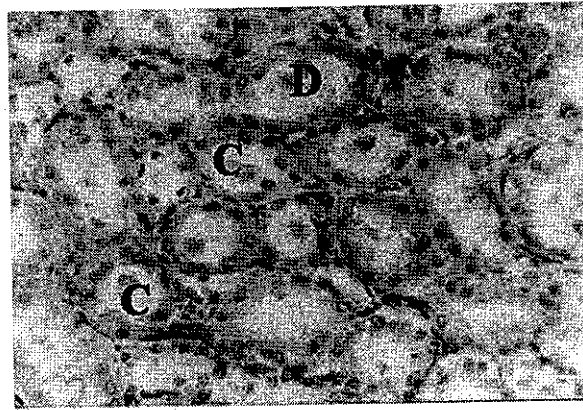

Fig. (3): A photomicrograph of a section from the kidney of a rat orally gavaged with the maximum therapeutic dose of acyclovir daily for 1 week showing tubular dilatation (D) with hyaline casts (C) and congestion of blood vessels. (H & E X200)

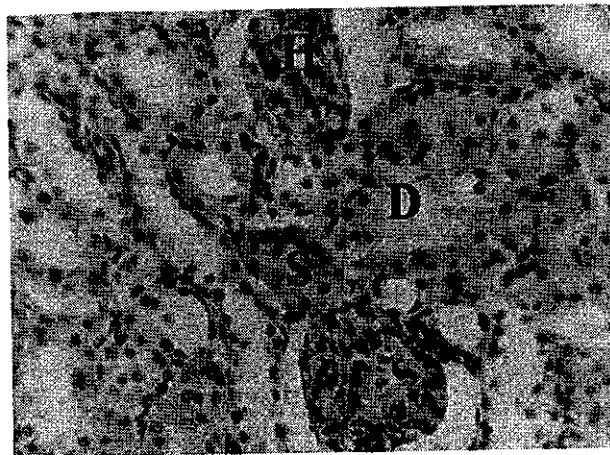

Fig. (4): A photomicrograph of a section from the kidney of a rat orally gavaged with the maximum therapeutic dose of acyclovir daily for 1 week showing glomerular hypercellularity (H) and cloudy swelling of the tubular epithelium (S) with tubular dilation (D). [H&E X200]

Fig. (5): A photomicrograph of a section from the kidney of a rat orally gavaged with the maximum therapeutic dose of acyclovir daily for 2 weeks showing marked tubular dilatation (arrow) with monocellular inflammatory cell infiltrates (arrow head). (H & E X200)



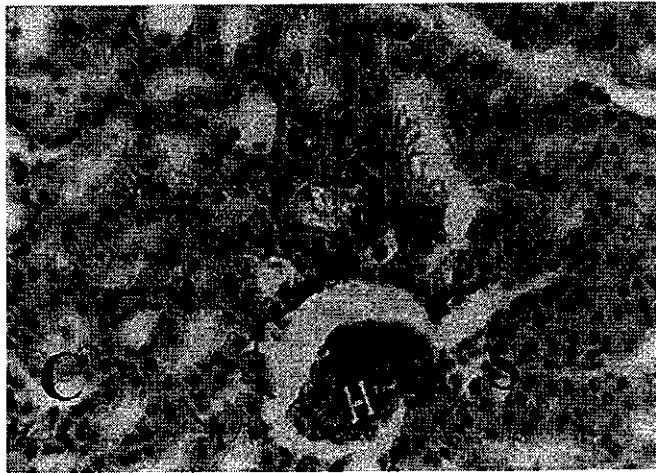

Fig. (6): A photomicrograph of a section from the kidney of a rat orally gavaged with the maximum therapeutic dose of acyclovir daily for 2 weeks showing glomerular hypercellularity and shrinkage of glomerular tuft (H), cloudy swelling of the tubular epithelium (S).
(H & E X200)

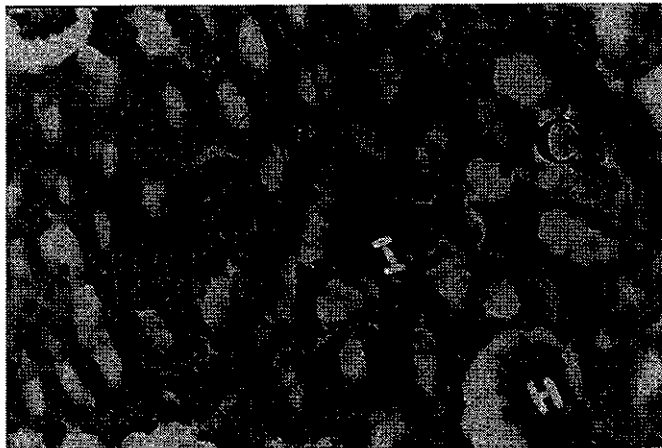

Fig. (7): A photomicrograph of a section from the kidney of a rat orally gavaged with the maximum therapeutic dose of acyclovir daily for 2 weeks showing glomerular hypercellularity (H) with monocellular inflammatory cell infiltrates (I) and a congested blood vessel (C).
(H & E X200)



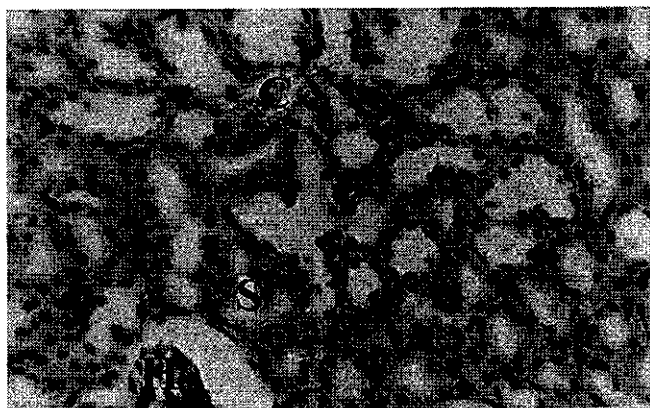

Fig. (8): A photomicrograph of a section from the kidney of a recovery group, 2 weeks of follow up, showing glomerular hypercellularity (H) cloudy swelling of the tubular epithelium (S) and a congested blood vessel (C).
(H & E X200)



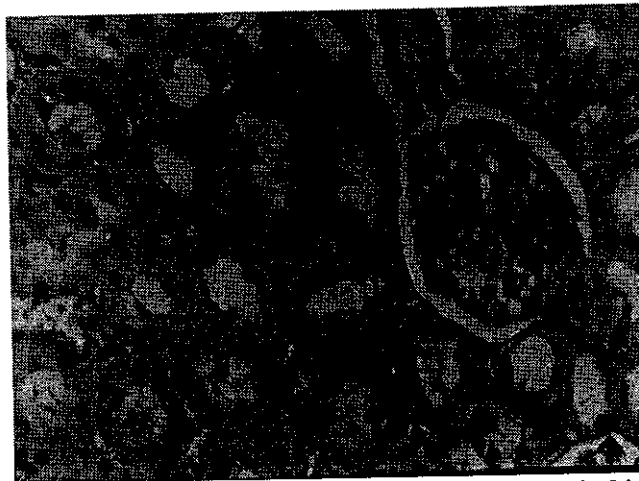

Fig. (9) A photomicrograph of a section in a positive control rat's kidney showing weak expression of bcl-2 in renal tubular epithelium and glomerular epithelium (arrows)
(Immunostaining with anti-Bcl-2 & Mayer's Hx counter stain X 400)

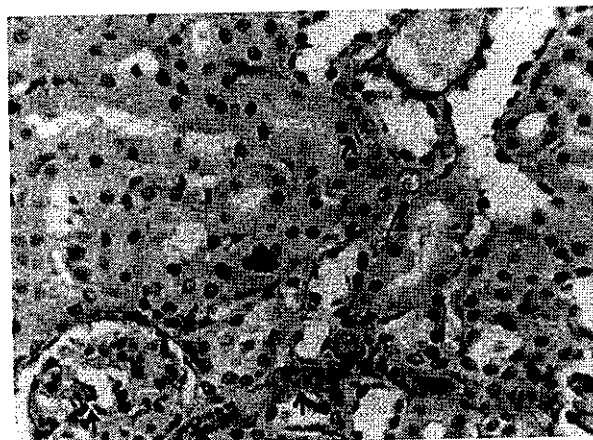

Fig. (10) A photomicrograph of a section from the kidney of a rat orally gavaged with the maximum therapeutic dose of acyclovir daily for 1 weeks showing moderate expression in renal tubular epithelium (arrows).
(anti-Bcl-2 & Mayer's Hx counter stain x 400)

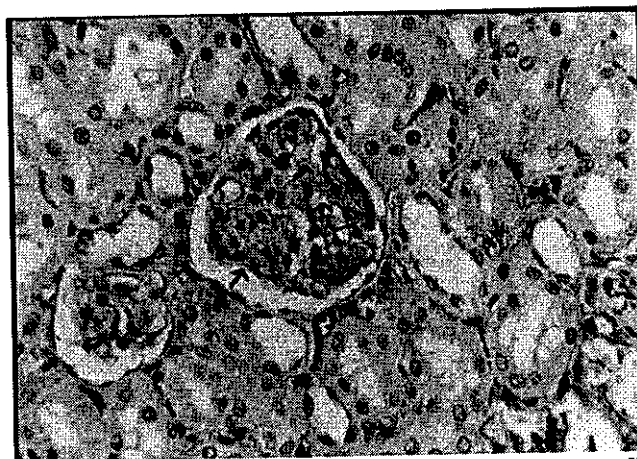

Fig. (11) A photomicrograph of a section from the kidney of a rat orally gavaged with the maximum therapeutic dose of acyclovir daily for 1 weeks showing moderate expression of bcl-2 in glomerular epithelium, (arrows).
(anti-Bcl-2 & Mayer's Hx counter stain X 400)

Fig. (12) A photomicrograph of a section from the kidney of a rat orally gavaged with the maximum therapeutic dose of acyclovir daily for 2 weeks showing marked expression of bcl-2 in renal tubular epithelium (arrows). (anti-Bcl-2 & Mayer's Hx counter stain x 400)



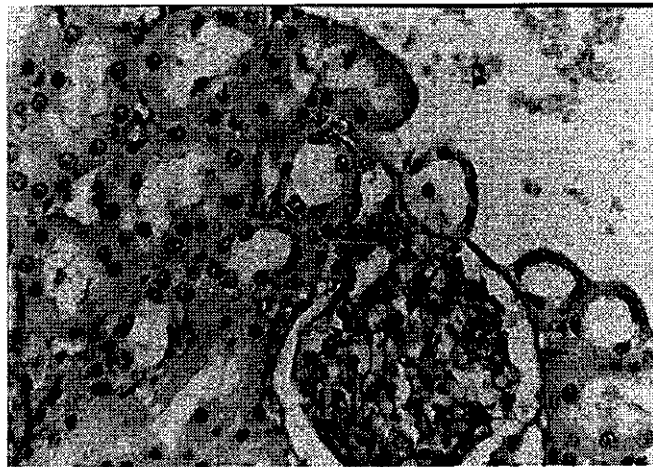

Fig. (13) A photomicrograph of a section from the kidney of recovery group showing mild expression of Bcl2 in glomerular endothelium and mild expression in renal tubules (arrows). (anti-Bcl2 & Mayer's Hx counter stain X 400)

Discussion

Acyclovir has a clearance of about 250 ml/min /1.73 m²; three times that of the glomerular filtration rate, indicating that both glomerular filtration and active tubular secretion contribute in its excretion (Moomaw *et al.* 2003). About 62% to 91% of acyclovir is excreted in unchanged form (Parfitt, 1999). Microscopic examination of kidney sections in treated rats for one week revealed pathological changes in both renal glomeruli and renal tubules. The glomerular changes were in the form of focal glomerular hypercellularity and capillary tuft shrinkage while those in the tubules

were in the form of tubular degeneration, tubular dilatation, tubular casts, inflammatory cell infiltrates and congestion. On the other hand, administration of the drug for another week has resulted in progressive increase in the morphological changes. In the recovery groups these changes were present in less degree. The picture of these changes was similar to either tubulointerstitial nephritis or focal glomerulonephritis.

Eknoyan (1997) has defined tubulointerstitial nephritis as a pathological condition where the morphological changes

involve predominately the tubules and interstitium. Glomerular abnormalities may also be present but either mild or occur only in the advanced stages of the disease. Also, Heptinstall (1992) has defined focal glomerulonephritis as a condition in which certain number of glomeruli were affected but others remaining normal. The deference between the two conditions is of great importance due to the fact that renal failure resulted from tubulo-interstitial nephritis is reversible while the other is irreversible. Additionally, Jordan (1992) has stated that acute renal failure due to renal tubular injury is usually reversible provided that the cause (e.g. ischemia or nephrotoxins) is withdrawn. However glomerulonephritis and vasculitis may need immunotherapy for complete recovery of the renal functions.

In the present study the morphological changes induced by acyclovir were indicative of tubulo-interstitial nephritis and the glomerular changes were secondary to tubulo-interstitial nephritis. These pathological changes were predominant in the tubules. This result was more obvious in immunostaining, where Bcl2 reaction was more predominant in the renal tubules of treated animals. On the other hand, the reaction in the glomerular epithelium was much weaker than that of the tubules. This result was also obtained by Sawyer and co-workers (1988) who examined the kidney biopsies of 2 cases developed acute renal failure after oral administration of acyclovir at a dose of 800 mg/day for one month. They have found focal lesions of interstitial hemorrhage, congestion, and inflammatory infiltrates comprised of lymphocytes, plasma cells and eosinophils. Occasional tubules were ruptured but none exhibited necrosis. The glomeruli and vessels were normal. Becker et al (1993) studied 3 cases with acyclovir induced renal failure by electron microscopy, which revealed flattening of the lining cells of the proximal and distal tubules with focal nuclear loss. The result of the present study were consistent with Rashed *et al.*, (1990) who have reported two cases developed acyclovir-induced tubulo-interstitial nephritis that terminated with acute renal failure following acyclovir infusion. Renal biopsies that have been done during the acute phase of renal failure demonstrated

interstitial edema, esinophils and cellular aggregates. The histopathological changes recorded in the present study could be explained by the fact that the kidney accounts for 75-80% of the total clearance of acyclovir. This elimination occurs mainly by active tubular secretion (Al-Matter *et al.*, 2004; Filer *et al.*, 1994). Acyclovir crystallization in the renal tubules with subsequent obstructive nephropathy has been suggested by many studies as a generally presumed mechanism of acyclovir induced nephrotoxicity (Saywer *et al.*, 1988). On the other hand, Becker *et al.* (1993) attributed acyclovir induced nephrotoxicity to direct toxic effects of the drug on renal tubules with no evidence of crystalluria or crystal deposition.

Immunolocalization of Bcl-2 in kidney specimens of control groups revealed that Bcl-2 was weakly expressed in both the tubules and the glomeruli. This result was parallel to Ortiz *et al.*, (1993) and Vecchione *et al.*, (2004) who have stated that Bcl-2 is expressed by normal renal cells including mesangial cells, tubular epithelium, fibroblasts and metanephric stem cells. Over expressing of Bcl-2 is either refractory to apoptosis or have a cell cycle delay (Janumyan *et al.*, 2003). Acyclovir treatment has induced changes in the pattern of immunolocalization of Bcl-2 that found in kidney of control group. It was concluded that Bcl-2 has two genetically separated functions; the first is anti apoptotic and the second is cell cycle regulator (Janumyan *et al.*, 2003). Experimental studies have established a role for Bcl-2 in slowing the progression of cell cycle (Vairo *et al.*, 2000 and Ortiz 2000). Bcl2 could control the cell cycle events by delaying cell cycle entry into S phase. Cells over expressing Bcl2 were found to be arrested at all phases of cell cycle (Basu and Halder, 1998).

Acyclovir treatment has resulted in progressive over-expression of Bcl-2 in the tubular epithelium. The Bcl-2 expression of recovery group was less than that of treated group but higher than that of control group. The pattern of tubular-interstitial damage with over-expressed Bcl2 by the renal tubules was observed in treated animals and also reported by Chevalier *et al.*, (2000)

who observed Bcl2 over expression in renal tubules in case of experimental chronic obstructive nephropathy. This over-expression was explained by Zhang *et al.*, (2001) as a compensatory tubular epithelial proliferation. Moreover, Rodriguez-Lopez *et al.*, (2002) observed that Bcl-2 was over expressed during the genesis of early tubule-interstitial damage in the experimental model of uninephrectomized hypertensive rats.

The results of the present work were in agreement with Ortiz *et al.*, (1996) who stated that over expression of Bcl-2 was associated with many renal diseases. In contrast to the present results was Ortiz-Arduan and Neilson (1994) who have observed that acute toxic renal failure was accompanied by bcl2 down-regulation in mice. Down-regulation of this protective protein had resulted in renal damage. Ortiz *et al.*, (1996) stated that Bcl-2 does not protect against all forms of cell death which could be explained by the need that this protein has to work in union with other associated proteins to exert its anti apoptotic effect.

In conclusion the antiviral drug, acyclovere, has nephrotoxic effect, which is mainly interstitial tubulonephritis. Which in turn could cause secondary glomerulonephritis, these kidney changes were reversible.

References

1. Al-Matter E R, Bourahma M H and Aboobacker K C (2004): Acyclovir Induced Reversible Renal Failure in an Immunocompromised Child with Extensive Cutaneous Herpes Zoster. *Kuwait Medical Journal*, 36 (1): 47-48
2. Basu A and Haldar S (1998): The relationship between Bcl2, p53 and Bax: consequence for cell cycle progression and cell death. *Molecular Human Reproduction*, 4(12): 1099-1109.
3. Becker BN, Fall P, Hall C, Milam D, Leonard J, Glick A and Schulman G (1993): Rapidly progressive acute renal failure due to acyclovir: case report and review of literature. *Am. J. Kidney Dis.*, 22(4): 611-5.
4. Chevalier RL, Smith CD, Wolstenholme J, Krajewski S and Reed J C (2000): Chronic ureteral obstruction in the rat suppresses renal tubular Bcl-2 and stimulates apoptosis. *Exp. Nephrol.*, 8 (2) : 115-22.
5. Eknayan G (1997): Acute tubulointerstitial nephritis. In: *Diseases of the Kidney*. Schreier, R.W. and Gottschalk, C.W. (eds.). (sixth ed). Little, Brown and Company; vol II: 1249-72.
6. Filer CW, Allen GD, Brown TA, Fowles SE, Hollis FJ, Mort EE, Prince WT and Ramji JV (1994): Metabolic and pharmacokinetic studies following oral administration of 14C-famciclovir to healthy subjects. *Xenobiotica*, 24 (4) :357-68.
7. Helldén A, Odar-Cederlöf I, Diener P, Barkholt L, Medin C, Svensson J-O, Säwe J and Ståhle L (2003): High serum concentrations of the acyclovir main metabolite 9-carboxymethoxymethylguanidine in renal failure patients with acyclovir-related neuropsychiatric side effects: an observational study. *Nephrol Dial Transplant*, 18: 1135-1141.
8. Heptinstall RH (1992) : Classification of glomerulonephritis; focal, and mesangial proliferative forms of glomerulonephritis; recurrent hematuria. In: *Pathology of the kidney*, 4th edition, Little, Brown and Company, Boston, Toronto, London, chp.4, (1) pp 261-274.
9. Janumyan Y M, Sansam CG, Chattopadhyay A, Cheng N, Soucie E L, Penn L Z, Andrews D, Knudson CM and Yang E (2003): Bcl-xL/Bcl-2 coordinately regulates apoptosis, cell cycle arrest and cell cycle entry. *EMBO J.*, 22: 5459-5470.
10. Jordan C (1992): Vascular Disorders of the Kidney chapter in *Cecil Textbook of Medicine*. Edited by Wyngaarden, Smith and Bennett, 19th Edition, Saunders, pp 598-599
11. McDonnell TJ (1996): Importance of the Bcl2 family in cell death regulation. *Experientia*, 952--1008
12. Ortiz A, Karp SL, Danoff TM and Neilson EG (1993): Expression of survival promoting bcl2 oncogene by renal cells and whole kidney. *J Am Soc Nephrol.*, 4,742 (abst.).
13. Ortiz A Cuadrado S G, Lorz C and Egido J (1996): Apoptosis in renal diseases. *Frontiers in Bioscience*, 1(1): 30-47.
14. Ortiz A (2000): Nephrology forum: Apoptotic regulatory proteins in renal injury. *Kidney Int.* 58: 467-485.
15. Ortiz-Arduan, A. and Neilson EG (1994): Apoptotic cell death in renal disease. *Nefrología*, 14:391-407 (abst.).
16. Rashed A Azadeh B and Abu Romeh S.H. (1990): acyclovir-induced acute

- tubulo-interstitial nephritis. *Nephron*; 56(4): 436-8.
17. **Rodriguez-Lopez AM, Flores O, Werevalo MA and Lopez-Novoa JM (2002):** Tubular cell apoptosis and proliferation in the early phase of renal damage in uninephrectomized SHR. *Kidney Blood Press Res.*, 25(1):13-9.
 18. **Sawyer MH, Weeb DE, Balow J E and Straus S E (1988):** Acyclovir induced renal failure: clinical course and history. *The American Journal of Medicine*, 48: 1067-1071
 19. **Sternberger *et al* .,(1970):** Immunohistochemistry 2nd ed.,PP. 104-169,wiley medical Pup.New York
 20. **Tartaglione TA, Collier AC, Ophein K and Corey L (1991):** Pharmacokinetics evaluation of low and high dose acyclovir in patient with symptomatic human immune deficiency viral infection. *Antimicrob. Agent Chemther.*, 35(11): 2225-2231.
 21. **Vairo G Soos TJ, Upton TM, Zalvide J, DeCaprio JA, Ewen ME, Koff A and Adams JM (2000):** Bcl-2 retards cell cycle entry through p27 (Kip1), pRB relative p130, and altered E2F regulation. *Mol Cell Biol.*, 20: 4745-4753
 22. **Vecchione A, Galetti T P, Gardiman M, Ishii H, Giarnieri E, Pagano F, Gomella L G, Croce C M and Baffa R (2004):** Collecting duct carcinoma of the kidney: an immunohistochemical study of 11 cases. *BMC Urolog*, 4:11-14
 23. **Wei P, Jin X, Zhang X-S, Hu ZY, Han CS and Liu, YX (2005):** Expression of Bcl-2 and p53 at the fetal-maternal interface of rhesus monkey. *Reproductive Biology and Endocrinology*, 3(1):4
 24. **Zhang G, Oldroyd SD, Huang LH, Yang B, Li Y, Ye R and El Nahas AM (2001):** Role of apoptosis and Bcl-2/Bax in the development of tubuloin-terstitial fibrosis during experimental obstructive nephropathy. *Exp. Nephrol.* , 9(2):71-80

البيضاء الجرذان كلي السيكلوفير على تأثير عقار
وكيميائية مناعية هستولوجية دراسة

أمير محمد بسام – السيد جلال خضر – صلاح الدسوقي مراد – جمال أبو الحسن
بقسمى الهستولوجى والتشريح بكلية الطب جامعة الأزهر

يستخدم عقار السيكلوفير فى علاج كثير من الامراض الفيروسية مثل التهاب الكبد الوبائى والقوباء الجلدى ومرض نقص المناعة الذاتية كما يستخدم فى علاج بعض انواع السرطانات . وقد سجلت كثير من الاثار الجانبية لهذا العقار على الكبد وشبكية العين والجهاز العصبى والكلى , ولتقييم اثر هذا الدواء على الكليتين صممت هذه الدراسة حيث استخدم اربعون من ذكور الجرذان البيضاء قسمت الى اربع مجموعات الاولى كمجموعة ضابطة والثانية اعطيت العقار لمدة اسبوع والثالثة اعطيت العقار لمدة اسبوعين اما المجموعة الرابعة فقد اوقف عنها العقار لمدة اسبوعين لدراسة مدى تأثير توقف العقار على الاثار الجانبية . وقد تم ذبح الحيوانات المستخدمة فى نهاية كل فترة مصممة فى البحث وتم اخذ عينات من الكليتين حيث تم فحصها بصبغة الهيماتوكسيلين والايوسين وكذلك بصبغة كيمياء الانسجة المناعية الخاصة وقد اثبتت الدراسة ان للعقار تأثير سام على الكلى وظهر ذلك فى صورة انكماش فى كيببات الكلى وفرط فى انقسام الخلايا وايضا احتقان النسيج الخلالى الكلوى وتتركز انيببات الكلى فى حين ظهر تحسن واضح فى نسيج الكلى مع توقف اعطاء العقار لفترة اسبوعين.