# **Paravertebral Block and Thoracotomy: Review Article**

Ahmed Elsaied AbdElrahman<sup>1</sup>, Omima Emad Eldin Mohamed<sup>\*1</sup>,

Ayman Mohamed Abd Elghaffar<sup>2</sup>, Ahmed Talaat Mohamed, Asmaa Saad Eldin Farghaly<sup>1</sup>,

Wael Alham Mahmoud<sup>1</sup>

Departments of Anesthesia, I.C.U. and Pain Management and

<sup>2</sup>Cardiothoracic Surgery, Faculty of Medicine, Sohag University, Egypt

\*Corresponding author: Omima Emad Eldin Mahran, Mobile: (+20) 01093181802, E-Mail: omimaemad2008@yahoo.com

## ABSTRACT

**Background:** First described paravertebral block (PVB) to provide abdominal analgesia in 1905. This technique has been modified for rib fracturing, flail chest, hepatic-biliary operations, open cholecystectomy, inguinal hernia repair, breast tumors operations and thoracotomies. PVB was shown to be as successful as thoracic epidural analgesia with less minimal complications in recent systematic reviews and meta-analyses.

**Objective:** To evaluate the effect of paravertebral block and Thoracotomy to the other technique in issues analgesia, complications.

**Conclusion:** Paravertebral block is a very useful regional anaesthetic technique for surgeries, Paravertebral block was shown to be as successful as thoracic epidural analgesia with less minimal complications.

Keywords: Paravertebral block, Thoracotomy.

## **INTRODUCTION**

Hugo Sellheim first described paravertebral block (PVB) to provide abdominal analgesia in 1905.

Along with Arthur Lawen, Hugo Sellheim are merited as being the first to administer local anesthetic (LA) into the paravertebral (PV) space in order to identify the intra-thoracic and intra-abdominal organs' innervation<sup>(1)</sup>.

**Indications:** Indications for TPVBs are illustrated in table 1 <sup>(2)</sup>.

	Surgical		Non-
			surgical
Acute	Chest area	Abdomen area	
	• Breast	<ul> <li>Inguinal</li> </ul>	• Rib
	<ul> <li>Lung</li> </ul>	<ul> <li>hernia repair</li> </ul>	• fractures
	Cardiovascular	• Renal	
	<ul> <li>Esophagus</li> </ul>	• Cholecystectomy	
	<ul> <li>Spine</li> </ul>	<ul> <li>Gynecological</li> </ul>	
	_	(open)	
Chronic	Post-operational pain		• Post-
			herpetic
			neuralgia

 Table (1): Common indications for TPV <sup>(2)</sup>

#### **Role in Thoracotomy:**

PVB was shown to be as successful as thoracic epidural analgesia (TEA), which is the traditional local technique, in recent systematic reviews and metaanalyses with less minimal complications <sup>(3-5)</sup>.

## **Techniques:**

## • Conventional Technique:

To access the PV region, traditional strategies represented a loss-of-resistance. A small-gauge Tuohy

needle is placed 2.5 cm lateral to the upper edge of the spinous process perpendicular to all planes and progressed until it came into contact with the transverse process (TP) planes.

After that, a needle is retracted to the skin, rotated 15 degrees, and progressed without resistance to the upper costotransverse ligament. To stop pleural puncture, the needle is progressed one centimeter (maximum 1.5 centimeters) beyond the point where the TP was touched.

To reduce the chance of local anaesthetic injection through a dural sleeve, the anesthetist should prevent medial angulation of the needle. It's also a good idea to stop lateral angulation because the PV area is smaller laterally, putting the anesthetist at risk of pleural puncture  $^{(6,7)}$ .

## • Ultrasound Guidance Technique:

The application of ultrasound (US) guidelines in the thoracic PVB has made it easier to determine the needle injection locations, needle tip position, and depth to the TP and pleura. The traditional loss-of-resistance approach is used when the TP has been reached under US guidance.

The US probe is positioned 2.5 cm from the midline in a longitudinal parasagittal plane to visualize the TP. The US probe is positioned 2.5 cm from the midline in a longitudinal parasagittal plane to visualize the TP. A "thumbprint symbol" is what this is known as. The parietal pleura can be seen as a sharp hyperechoic line about 1 cm extending to the TP on either side (Figure (1) <sup>(7)</sup>.



Received:8 /5 /2021 Accepted:4 /7 /2021

This article is an open access article distributed under the terms and conditions of the Creative Commons Attribution (CC BY-SA) license (http://creativecommons.org/licenses/by/4.0/)

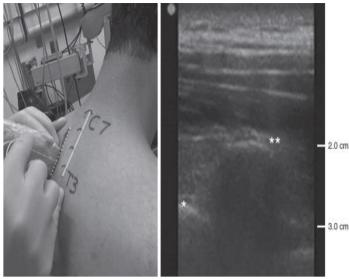

**Figure (1):** Paravertebral block. dashed line constitutes 2.5 cm lateral of midline of spinous process; \*, parietal pleura; \*\*, transverse process <sup>(7)</sup>.

When the needle has met up with the TP, the depth is measured, and a Tuohy needle or blunt-bevel block needle is inserted. A closed needle-syringe device and a needle with centimeter labeling compared to ambient pressure are helpful in reducing the chance of pleural puncture. The TP process is touched and after that diverted caudad 1 cm (maximum 1.5 cm) beyond the TP using an out-of-plane needle procedure <sup>(7)</sup>.

Loss of saline resistance is verified, and an assistant administers a LA injection with occasional aspiration while retaining US visualization. It's essential to mention that resistance reduction can be gradual and doesn't always happen. On ultrasound, the downward displacement of the parietal pleura can be observed, confirming proper LA placement. When a Tuohy needle was used, a catheter could be inserted while keeping the needle tip oriented lateral or cephalad. Passing the catheter should be met with some resistance. It's likely that the needle tip is in the intrapleural space if there's no resistance. Another method uses an in-plane or out-of-plane solution to the PV space, which is a minor modification of the first <sup>(8)</sup>.

Within the same longitudinal parasagittal plane, the probe is positioned as previously mentioned, and the PV space is reached before even engaging the TP process. It's crucial to visualize the needle tip precisely while using this method. Saline or LA can be injected incrementally to detect needle tip progress by hydrodissection if the tip tracking is difficult. Whenever the posterior costotransverse ligament is traversed, a "pop" can be sensed along with a lack of resistance. Another method is to photograph the TP with a longitudinal parasagittal view, then rotate the probe obliquely to provide the better view of the posterior costotransverse ligament and the PV wedge. Using an in-plane needle technique, the needle is cautiously advanced (Figure (2)<sup>(9)</sup>.

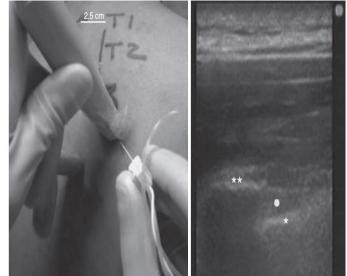

**Figure (2):** Paravertebral block. \*, parietal pleura; \*\*, transverse process; *dot*, paravertebral space <sup>(7)</sup>.

The last injection site is usually at the intersection of the intercostal and PV spaces, instantly ventrolateral to the tip of the adjacent TP. Since it is more lateral and more superficial than the parasagittal technique, this approach allows for perfect needle depiction. <sup>(10)</sup>.

## • Nerve stimulation:

Nerve stimulation may help LAs be placed more precisely in the PV space, which is located anterior to the endothoracic fascia <sup>(11)</sup>.

## Dosing:

In single-dose thoracic paravertebral block (TPVB), injection of 20–25 mL of LA is used in aliquots, while injection of 4–5 mL of local anaesthetic is used at each stage expected in multiple-injection TPVB. In old, malnourished, and frail cases, the maximum dosage of LA should be regulated <sup>(12)</sup>.

Anesthesia lasts 3–4 hours after TPVB, but analgesia continues for 8–18 hours. In cases such as thoracotomy or constant pain ease for broken ribs, continuous TPVB infusion can be initiated. Levobupivacaine 0.25% or bupivacaine or ropivacaine 0.2% at the rate of 0.1–0.2 mL/kg/h after the initial bolus injection and extended for 3–4 days or as specified <sup>(12)</sup>.

## **Complications:**

According to published reports, the risk of complications following TPVB is mild, ranging from 2.6% to 5%. These might include pneumothorax, pleural puncture, hypotension and vascular puncture. Since the sympathetic blockade is unilateral, contrasting TEA, hypotension in normovolemic patients is uncommon following TPVB. TPVB, on the other hand, might unmask hypovolemia and cause hypotension. As a result, TPVB should be used rationally in hypovolemic or hemodynamically unstable patients. Even with bilateral TPVB, rare incidence of hypotension is attributed to the segmental nature of the bilateral sympathetic blockade<sup>(12)</sup>. Bolus dosing, which may unintentionally be inserted into a blood vessel, or into the epidural or intrathecal space, results in life-threatening problems from PV blocks <sup>(13)</sup>.

#### REFERENCES

- 1. D'Ercole F, Arora H, Kumar P (2018): Paravertebral block for thoracic surgery. J Cardiothorac Vasc Anesth., 32: 915-27.
- 2. Pawa A, Wojcikiewicz T, Barron A *et al.* (2019): Paravertebral blocks: anatomical, practical, and future concepts. Curr Anesthesiol Rep., 9: 263-70.
- **3.** Yeung J, Gates S, Naidu B *et al.* (2016): Paravertebral block versus thoracic epidural for patients undergoing thoracotomy. Cochrane Database Syst Rev., 2: 912-9.
- 4. Norum H, Breivik H (2010): A systematic review of comparative studies indicates that paravertebral block is neither superior nor safer than epidural analgesia for pain after thoracotomy. Scand J Pain, 1 (1): 12-23.
- 5. Baidya D, Khanna P, Maitra S (2014): Analgesic efficacy and safety of thoracic paravertebral and epidural analgesia for thoracic surgery: a systematic review and meta-analysis. Interact Cardiovasc Thorac Surg., 18: 626-35.
- 6. Racz G, Racz G, Racz T (2020): Interventional pain management procedures. Pain Manag Clin, Springer, 20: 523-653.
- 7. Rahangdale R, Tureanu L, Benzon H (2018): Truncal Blocks: Paravertebral, Intercostal, Pectoral Nerve,

Suprascapular, Ilioinguinal, Iliohypogastric Nerve, and Transversus Abdominis Plane Blocks. Essentials of Pain Medicine: Elsevier, Pp: 779-88. https://aneskey.com/truncal-blocks-paravertebralintercostal-pectoral-nerve-suprascapular-ilioinguinaliliohypogastric-nerve-and-transversus-abdominis-planeblocks/

- 8. Riain S, Donnell B, Cuffe T *et al.* (2010): Thoracic paravertebral block using real-time ultrasound guidance. Anesth Analg., 110: 248-51.
- **9.** Shibata Y, Nishiwaki K (2009): Ultrasound-guided intercostal approach to thoracic paravertebral block. Anesth Analg., 109: 996-7.
- **10.** Krediet A, Moayeri N, van Geffen G *et al.* (2015): Different Approaches to Ultrasound-guided Thoracic Paravertebral Block: An Illustrated Review. Anesthesiology, 123: 459-74.
- **11. Boezaart A, Raw R (2006):** Continuous thoracic paravertebral block for major breast surgery. ASRA., 31: 470-75.
- 12. Ho AM-H, Buck R, Latmore M, Levine M, Karmakar MK (2017): Intercostal Nerve Block–Landmarks and Nerve Stimulator Technique. https://accessanesthesiology.mhmedical.com/content.as px?sectionid=157607494&bookid=2070
- **13.** Ho A, Karmakar M, Ng S *et al.* (2016): Local anaesthetic toxicity after bilateral thoracic paravertebral block in patients undergoing coronary artery bypass surgery. Anaesth Intensive Care Med., 44: 615-9.