Protective Effect of Nettle and Olive Leaves on Hyperlipidemia in Experimental Rats

Aya Salah Elden Mohamed Anies Hafeez, Suzan A.E. Saad and Suzan S. Ibraheim*

Nutrition and Food Science Dept., Faculty of Home Economics, Al-Azhar University, Egypt *Corresponding Author, Suzan Sami Ibraheim Email:suzansamiibraheim@azhar.edu.eg

ABSTRACT

yslipidemia is a major contributor to atherosclerotic cardiovascular disease. Recently, World Health Organization (WHO) reported that cardiovascular diseases (CVD) account for 46% of ever all mortality in Egypt. So that; the present study investigated, the protective effect of nettle and olive leaves on hyperlipidemia in experimental rats. Thirty six male albino rats weighing 130 ± 20 g used in this study and divided into equal six groups (6 rats each), the first kept as anegative control group (-ve) received basal diet throughout the experiment period, while the second was the (+ve) control group which fed on hyperlipidemic diet for four weeks, while the four others groups given hyperlipidemic diet supplemented with nettle leaves (5%), (10%) and olive leaves (5%), (10%) respectively for four weeks (astreatment groups). The chemical composition and phenolic compounds of both leaves were done. At the end of the experiment, biological data were calculated; blood samples were taken to biochemical analysis. In addition, histopathological examination was done. The results revealed that hyperlipidemic diet in the (+ve) control group increased body weight gain , relative organ weight, serum lipid profile, Malondialdhyde (MDA), liver enzymes and serum glucose, decreased in serum HDL-C, serum Superoxide Dismutase (SOD), and Glutathione Peroxidase (GPx). All treated groups with two leaves showed improvement previously parameters compared with positive control group. In conclusion, the consumption of nettle and olive leaves could be used for improving lipid profile, liver function and protect from hyperlipidemia in *experimental rats.*

Key words: lipid profile- nettle - olive - leaves - antioxidant enzymes- liver function

Bulletin of the National Nutrition Institute of the Arab Republic of Egypt. December 2020 (56) 69

INTRODUCTION

Hyperlipidemia (HLD) is a condition that incorporates various genetic and acquired disorders that describe elevated lipid levels within the human body (**Hill and Bordoni**, **2021**). HLD is characterized by high levels of low-density lipoprotein cholesterol (LDL-C) or high triglycerides (TG), and plays an important role in the pathogenesis of cardiovascular diseases (Li *et al.*, **2021**).

From ages, human diseases are treated by herbal medicines in almost every infection. In modish age, it choice to make use of them instead of the synthetic ones as there are fewer side effects of traditional medicines .Plants are natural source of treatment and are used from ages for food and medicine (Shah et al., 2021). Herbal plants have also been found to nourish the body and provide vitamins, minerals, and many trace elements that are easy to absorb (Melkegna and Jonah, 2021).

Stinging nettle (*Urticadioica L*.) is a perennial herb with a long history of traditional medicinal uses in many countries.Nettle leaves are rich in chlorophyll, carotenoids, vitamins, proteins, fats, carbohydrates, organic acids. minerals, and trace elements. The leaves of stinging nettle contain of abundant amounts natural phenolic compounds, which may effective function as natural antioxidants (Paulauskienė et al., **2021).** This herb has a history of use in traditional medicine to treat diverse conditions including lipid disturbances. Positive effect of Urticadioica L. against lipid derangements has been demonstrated in vivo studies (Namazi et al., 2018).

Olive tree leaves have been widely used as traditional remedies to cure several diseases Chemical characterization analysis revealed that olive tree leaves contain several bioactive compounds that may exert beneficial effects in certain morbidities such as metabolic syndrome, hypertension and (Ranieri et al., 2021).

Since little information is available regarding the preventive influences of *Uritcadioica L.* and *Oleaeuropaea L.* leaves, on hyperlipidemia in vivo, this study was carried out.

MATERIALS & METHODS Plant materials:

Dry Uritcadioica L. and Oleaeuropaea L. leaves were purchased from The Local Company for Herbs and Medicinal Plants, Cairo Governorate, Egypt.

Preparation of plant:

Dry Uritcadioica L. and Oleaeuropaea L. leaves were homogenized in the blender then stored at room temperature in closed glass bottles in the dark until using.

Animals:

Thirty-six adult male albino rats *Sprague Dawley* strain weighing $(130 \pm 20 \text{ g})$ were housed in wellaerated cages under hygienic condition and were fed on basal diet for one week to adapt.

Methods:

Chemical analysis

- Chemical composition (protein, fat, moisture, ash and carbohydrates calculated by difference) determined according to (A.O.A.C, 2010).
- Phenolic compounds and flavonoids of both powder evaluated by method of **Tarola** *et al.*, (2013).

Experimental design:

The Animals were divided into equal six groups. The first group (6 rats) fed on basal diet according to Reeves et al., (1993), and served as a negative control group (-ve) control, while the second was the (+ve) control group which fed on hyperlipidemic diet for four weeks according to Rashwan (1994), the third and fourth groups hyperlipidemic fed diet on supplemented with nettle leaves powders (5%)and (10)%) respectively. The fifth and sixth groups fed on hyperlipidemic diet supplemented with olive leaves powders (5%) and (10)%) respectively for four weeks (astreatment groups). At the end, animals were weighed. fasted overnight, and then sacrificed after anesthesia ones this. Blood samples will be was collected from hepatic portal vein of each rat into dry clean centrifuge tubes. Serum was carefully separated by centrifugation of blood samples at 3500 rpm (round per minute) for 15 minutes at room temperature, transferred into dry clean Eppendorf tubes, then kept frozen at _ $20^{\circ}C$ for latter determinations. Liver, kidney and hearthas been removed from rats by careful dissection and washed in saline solution (0.9%), dried using filter paper and independently weighed.

Biological evaluation

During the experiment (28days), feed intake was recorded every day and body weight was recorded every week. Biological evaluation of the different diets was carried out by calculating of body weight gain % (BWG %) and feed efficiency ratio (FER) according to **Chapman** *et al.*, (1959).

Biochemical analysis of serum

Serum was analyzed for various biochemical parameters like profile, lipid total cholesterol, triglycerides and HDL-C were evaluated on the authority of Allain et al., (1974); Trinder and Ann, (1969) and Lopes -Virella et al., (1977) but LDL-C and VLDL-C calculated as claimed by Friedwald et al., (1972). The atherogenic indexe was calculated as stated by Tilvis and Miettinen (1986). Antioxidant enzymes super oxide dismutase (SOD), glutathione peroxidase (GPx) and Malondialdehyde (MDA) level as а parameter for the lipid peroxidation were evaluated in the opinion of Kakkar et al., (1984), Ellman (1959) and Draper et al., (1993).

Aspartate aminotransferase (AST), Alanine aminotransferase (ALT), Alkalinephosphatase (ALP) were measured on the report of **Bergmeyer** *et al.*, (1986) and **Roy**, (1970). Glucose was estimated in the serum as maintained by **Trinder** (1959).

Histopathology investigation

The heart and liver were fixed in 10% buffered neutral formalin immediately following excision from animals. Fixed tissues were subsequently processed for histopathology examinations as previously described by **Carleton** (1979).

Statistical analysis

Results are expressed as mean \pm standard deviation (SD). Differences between means indifferent groups were tested for significance using а one-way analysis of variance (ANOVA) followed by Duncan's test and probability value of 0.05 or less was considered significant. Comparative of means were performed according to least significant differences test (LSD) according to (Snedecor, 1969) using SPSS (version 20).

Bulletin of the National Nutrition Institute of the Arab Republic of Egypt. December 2020 (56) 72

RESULTS & DISCUSSION

Table (1) showed the averages (g) of moisture, protein. fat, carbohydrate and ash (g/100gm) in nettle and olive leaves powder. The results of chemical composition for nettle revealed that ashrecorded the highest average followed by carbohydrate, crude protein, fiber, moisture and crude fat respectively. While, the results of chemical composition for olive leaves powder revealed that carbohydrate recorded the highest average followed by fiber, crude protein, ash, moisture and crude fat respectively. These results agree with Maria et al., (2019)who revealed that carbohydrates, protein and minerals of nettle leaves powder were high. While, moisture and crude fat contents were relatively low. Salama et al., (2020) who reported that the olive leaves powder have high carbohydrate, Crude protein contents while moisture and crude fat contents were relatively low.

Data in table (2) clarified the nettle leaves powder recorded the higher content from Benzoic acid, rosemarinic, Neringein, Myricetin, 3-Hydroxytyrosol, Quercitin, Resvertol, p- Hydroxy benzoic acid, Catechol, Ellagic, Kampherol and Quinol , o-Coumaric acid, Catechin, Syringic acid ,Gallic acid, Ferulic acid, Cinnamic acid as shown in fig.(1). This is accordance with **Repajić** *et al.*, (2021) who reported that nettle leaves accumulate higher amounts of polyphenols and chlorophylls. In general, leaves are the richest part of a nettle in bioactive compounds; therefore, they are mostly used in processing.

Statistical data in table (3) observed the olive leaves powder recorded the higher content from Ellagic, Quercitin rosemarinic. "Myricetin, Benzoic acid, Rutin, Kampherol, Resvertol, 3-, Catechol, p- Hydroxybenzoicacids, Caffeic acid, Vanillic acid , Chlorogenic .Ferulic acid .cinnamic acid as shown in fig. (2).This is accordance with Ghanem et al ., (2019)who reported that Chemically, leaves of olive contain considerable biophenols such as the other parts of the olive tree Oleuropein and its metabolites. including tyrosol and hydroxytyrosol, are the most abundant phenolic compounds known in the olive leaf. Oleuropein antibacterial. has antiviral, antitumor, blood pressure, and blood lipid-reducing factor, anticancer, and cardio-protective activities.

In table (4) hyperlipidemic control (+ve) group revealed more BWG %, FI and FER compared with the control (-ve). All hyperlipidemic rats fed on olive and nettle leaves showed significant decreases in mean values as compared to control (+ve) group. The mean value of (FI) control (-ve) group was lower than control (+ve)group, being 20.95 ± 2.38 and 23.23 ± 2.94 respectively, the best results for FI (g/day) recorded by group fed on olive leaves 10% which closed to normal group. It could be noticed that the mean value of FER of control (-ve) group was higher than control (+ve) group, being $.087 \pm .02$ and 0.15±.02 respectively, the best FER results for recorded bv hyperlipidemic rats fed on Nettle 5% being 0.14 ± 0.015 . This result is harmony with Fan et al., (2020) who reported that the high fat (HF) diet supplemented with U. dioica (HFUT) had significantly reduced weight gain compared to the HF diet over the 12 weeks. U. dioica protects against diet-induced obesity through mechanisms involving lipid accumulation and glucose metabolism in skeletal muscle, liver, and adipose tissue. It may be due to the U. dioica are likely attributed to the high fiber content, phytochemical components, high protein content.

The finding in **table** (5) suggest that, significant ($p \le 0.05$) increased in (cholesterol and triglyceride) in (+ve) control group compared with (-ve) control group. While, these parameters decreased in all treated groups especially Olive 10% and Nettle 10%. On the other hand, HDL parameter recorded high increase in Olive 10% followed by Nettle 10% group. These results agree with Eldamaty, (2018) who observed that the Urticadioica leaves powder has lowered the levels oflipids and lipoproteins in blood. The significant decrease was found in lipid profile as total cholesterol, cholesterol fractions and LDL/HDL ratios via lower concentrations of LDL. On the other hand, these results agree with Fki et al ., (2020) who indicated the hypolipidemic effect of the olive leaf phenolic in high-fat and highcholesterol diet rats It is mainly due to the typical phenolic composition linked to potent biological activities . The major active component in olive leaves is oleuropein.

Resultsintable(6)revealed that, significant ($p \le 0.05$)increased in (LDL, VLDL and AI)

in (+ve) control group compared with (-ve) control group. While, these parameters decreased in all treated groups especially Olive 10% and Nettle 10%. On the other hand, HDL parameter recorded inOlive high increase 10% followed by Nettle 10% group Leaves of olive might be an excellent and promising source of bioactive-compounds, which in turn have high antioxidative properties reported as by Elmaadawy and Alsadeq (2015). Also, these results agree with Eldamaty, (2018) observed that the Urticadioica leaves powder has lowered the levels of lipids and lipoproteins in blood; this is due to that the uniquely high level of polyphenols in Urticadioica leaves may play an important role in contributing to the health benefit such as lowering cholesterol and hyperlipidmia level. The protective effect of U. dioica leaf hydroalcoholic against extract atherosclerosis in rats. Atheroexperimentally sclerosis was induced in the laboratory by highfat diet atherosclerotic rats (UD) that received 100 mg/kg/day of ethanolic extract of UD orally. Authors showed. through histopathological evaluations of the

aortic arch, that UD group had an improvement of atherosclerotic. UD significantly reduced medial (p < 0.05) but not intimal thickness. The LDL-C/HDL-C ratio significantly decreased in UD groupas reported by (Grausoet al., 2020). More than hypolipidemic effects of olive leaf extracts have been proved in a number of studies. It was found that 50 and 100 mg/kg/day doses of olive leaf extract may positively affect atherosclerosis by decreasing total cholesterol and low-density cholesterol lipoprotein (LDL) levels (Tek in rats and Ağagündüz 2020).

Biomarker data in table (7): showed that, significant ($p \le 0.05$) decreased in (SOD and GPx) in (+ve) control group compared with (-ve) control group. While, MDA was increased in (+ve) control group. However, the reverse recorded for treated groups especially Olive 10% and Nettle 10%. This significant observation could be explained by the capacity of oleuropein to reduce free radical accumulation, generated after the lipid per-oxidation (Jemai et al., 2020). These results agree with Telo et al.. (2017)who administrated that the group fed withnettle showed a slight increase in SOD and GPx activities and decreased in the lipid peroxidation.

Liver function enzymes in table (8): showed that, significant (p ≤ 0.05) increase in (AST, ALT and ALP) in (+ve) control group compared with (-ve) control group. While, these parameters decreased in all treated groups especially Olive 10% and Nettle 10%.Similar results were obtained by Shaheen and Elkersh (2019) who revealed that, olive leaf extract had very high phenol content and possess strong antioxidant activity administration, which resulted in improved serum ALT, AST and ALP activities and increased serum total antioxidant capacity. So, the improving effect of olive may related to its antioxidant activity Hepatoprotection is the ability to prevent damage to the liver, prevent the liver affections prophylactically and maintains balance in liver enzymes as reported by Eldamaty, (2018) who showed that diabetics rat fed on Urticadioica leaves in basal diet were decreasedin AST and ALT compared with control positive.

Data of glucose analysis in **table (9)** revealed that, significant (p ≤ 0.05) increase in Serum Glucose

in (+ve) control group compared with (-ve) control group. While, this decreased in parameter treated groups especially Olive 10% and Nettle 10%. These results agree with Fan et al., (2020) revealed that U. dioica reduced fasting glucose determined by glucometer. Also Eldamaty, (2018) reported that Stinging nettle (Urticadioica) has a great medicinal value such as relieve of lowering glucose in blood. In the other study revealed that olive leave extracts ameliorated the level of glucose as reported by Sakr et al., who concluded (2016)that theameliorative effect of olive leave extracts againsttoxicity of diabetes in rats may be attributed to of its phenolic thepresence compounds.

Histopathological examination of liver tissue:

This study examined the effect of high fat high on liver tissues using histological examination. indicated Present results that. Microscopic pictures of H&E stained liver sections showing normal hepatic architecture with radially arranged hepatic cords around central veins (CV) with (PA) and normal portal areas sinusoids in control normal group as

Bulletin of the National Nutrition Institute of the Arab Republic of Egypt. December 2020 (56) 76

shown in photo (1). Liver sections of (+ve) group showing highly disrupted hepatic architecture due to diffuse ballooning degeneration (black arrows) with multifocal necrosis (blue arrows) of hepatocytes, portal inflammation (yellow arrows)Low magnification X:100 bar 100 and high magnification X:400 bar 50 as shown in **photo** (2). These results agree with Giammanco et al., (2016) examined the histological sections of liver tissue from high fat diet rats. Note the widespread intracellular vacuolization of the resulting hepatocytes and relocation of cell nuclei in a peripheral position. This results agree with Lasker et al., (2019) who showed that the hepatic tissue from the control group revealed a normal architecture of hepatocytes, with no appearance of lipid/fat deposition and inflammatory cell infiltration, whereas HF diet-fed showed degenerative groups changes in hepatocyte along with lipid/fat droplet deposition and inflammatory cell infiltration.

While the group which received olive 5% showing mildly disrupted hepatic architecture due to moderate per portal hydropic degeneration (black arrows) of hepatocytes and mild lobular inflammation (vellow arrows)as shown in **photo** (3). Liver sections from group received 10% olive showing greatly restored hepatic architecture with few cytoplasmic vacuoles (black arrows) in hepatocytes around PAas shown in photo (4). Liver sections from group received nettle 5% showing hepatic moderately disrupted architecture due to hydropic degeneration (black arrows) and large cytoplasmic vacuoles in hepatocytes (red arrows) around CV and PAas shown in photo (5). Liver sections from group received nettle 10% showing partially restored hepatic architecture with few minute cytoplasmic vacuoles in hepatocytes around CV (red arrows) and mild hydropic degeneration in hepatocytes (black arrows) around PA. Low magnification X: 100 bar 100 and high magnification X: 400 bar 50. As shown in **photo** (6). This results agree with Omagari et al., (2021) reported that Oleuropein, an active constituent of olive leaf, have effects protective against nonalcoholic fatty liver disease (NAFLD) in vivo. The oleuropein with which the HFD was supplemented reduced the hepatic mRNA level of the genes that

encoded the key regulators of the hepatic fatty acid uptake and transport. In addition, the oleuropein reduced the expression of a number of hepatic genes involved in the oxidative stress responses and detoxification of lipid peroxidation pro-inflammatory products and cytokine genes. These results agree with Fan et al., (2020) who concluded that U. dioica protects against diet induced obesity through mechanisms involving lipid accumulation and glucose metabolism in skeletal muscle, liver, and adipose.

Histopathological examination of Heart tissue:

This study examined the Effect of high fat high on Heart tissues using histological examination. Our results indicate that.: Microscopic pictures of H&E stained heart sections showing normal longitudinally and crossly sectioned cardiac muscle fibers with normal blood vessels and interstitial tissue in control normal groupas shown in **photo** (1). Heart sections of +ve group showed congested blood vessels (red arrows), marked perivascular edema (blue arrows) and macro-vesicular vacillations of crossly sectioned cardiac muscle fibers (black arrows) as shown in photo (2). These results agree with Sahraoui et al., (2016) revealed that High fat diet induced structural disorganization and interstitial associated with edema the accumulation of infiltrating cells and lipids within the mvocardium. suggesting cardiomyopathy. High fat diet exacerbated myocardial interstitial and perivascular fibrosis.

Microscopic pictures of H&E stained heart sections showing from group received olive 5% showing mildly congested blood vessels (red arrows), perivascular and interstitial edema (blue arrows) and few macro vesicular vacillations of crossly sectioned cardiac muscle fibers (black arrows) as shown in **photo** (3). Heart sections from group received olive10 % showing greatly restored histological appearance as shown in photo (4). Heart sections from group received nettle 5% showing congestion (red arrows), perivascular and interstitial edema edema (blue arrows) with some macro vesicular vacillations of crossly sectioned cardiac muscle fibers (black arrows) as shown in **photo** (5). Heart sections from group received nettle 10% showing mild congestion (red arrows) as shown in photo (6). These results agree with Namazi et al., (2018) who Showed there was a significant decrease in The aortic arch thickness of rats in groups treated with UD In histopathological evaluations of the aortic arch, which Conclusion Ethanolic extract of UD prevents establishment of atherosclerotic lesions in rat aorta. which is associated with positive effects serum lipid profile without on significantly affecting antioxidant status. Also, Tesfave et al ., (2021) reported The cardio protective activity of the crude extract and solvent fractions of Urticasimensis leaves were confirmed bv the histopathologic examination of the cardiac tissues The cardioprotective effect could be attributed to the antioxidant activity of the plant extracts. The cardioprotective solvent fractions activity of of Urticasimensis leaves were confirmed by the histopathologic examination of the cardiac tissues of treated animals. The cardiac tissues in the normal control group showed normal morphological architecture with no cellular necrosis. interstitial space edema and hemorrhage.

CONCLUSION:

This is study evaluated the protective effect of the nettle and olive leaves on hyperlipidemia in rats. Which in the leaves of nettle and olive have contain abundant amounts of natural phenolic compounds, flavonoids, phenolic acids. anthocyanins, and other phenols, which may function as effective natural antioxidants. The consumption of nettle and olive leaves could be used for improving lipid profile, liver function and protect from hyperlipidemia in experimental rats.

REFERENCES AOAC (2010):

Association of Official Analytical Chemists. Official Method of Analysis, *19th Edition, Washington*, D. C.

Allain CC; Poon LS and ChanCS (1974):

Enzymatic determination of serum total cholesterol. *Clin. Chem.*, 20:470-475.

Bergmeyer HU; Horder M and Rej J (1986):

Approved recommendation (1985) on IFCC methods for the measurement of catalytic concentration of enzymes. Part 2. IFCC method for aspartate aminotransferase (Laspartate: 2-oxoglutarate aminotransferase, EC 2.6.1.1). J. Clin. Chem. Clin. Biochem., 24:497–510.

Carleton H (1979):

"Histological Technique". *4th Ed.*, London.

Chapman DG; Castilla R and Campbell JA (1959):

Evaluation of protein in food. I. A method for determination of protein efficiency ratio. *Can. J. Biochem. Physiol.*, 37:679-689.

Draper HH; Squires EJ; Mahmoodi H J and Agarwal M (1993):

"A comparative evaluation of thiobarbituric acid methods for the determination of malondialdehyde in biological materials". *Free Radicals Biol. Med.*, 15: 353–363.

Eldamaty H (2018):

Effect of Adding Nettle Leaves (*UritcadioicaL.*) powder on Basal Diet to Lower Diabetes in Rats. *Egyptian Journal of Food Science*, Vol. 46, pp. 141 – 151.

Ellman GL (1959):

"Tissue sulphydry1 groups" *Arich Biochem. Biophys.*, 82 : 70-77.

Elmaadawy AA and Alsadeq HA (2015):

Effect of cheese supplemented with olive leaves extract on blood lipid profile of hyperlipidemic rats. *Journal of Studies and Searches of Specific Education*, Volume (1) No. (2): 133-143.

Fan S; Raychaudhuri S; Kraus O; Shahinozzaman M; Lofti L and Obanda DN (2020):

Urticadioica Whole Vegetable as a Functional Food Targeting Fat Accumulation and Insulin Resistance-a Preliminary Study in a Mouse Pre-Diabetic Model. *Nutrients* 12(4):1059.

Friedwald WT; Levee RI and Fredrickson DS (1972):

Estimation of the concentration of low-density lipoprotein separated by three different methods. *Clin. Chem.*, 18:499-502.

ki; Sayadi; Mahmoudi; Daoued I; Marrekchi and Ghorbel (2020):

"Comparative Study on Beneficial Effects of Hydroxytyrosol- and Oleuropein- Rich Olive Leaf Extracts on High-Fat DietInduced Lipid Metabolism Disturbance and Liver Injury in Rats", *Bio Med Research International*, vol. 15 pages

Ghanem MTM; Tawfik WA; Mahdy E M; Abdelgawad ME; Abdel -Azim N S and El-Missiry MM (2019):

> Chemical and biological evaluation of olive leaves as a waste by-product of olive oil industry. *Egyptian Pharmaceutical Journal.* Volume: 18 | Issue Number: 2 | Page: 172-177.

Giammanco M; Aiello S; Casuccio A; La Guardia M; Cicero L; Puleio R; Vazzana I; Tomasello G; Cassata G; Leto G and Di Majo D (2016):

> Effects of 3,5-diiodo-lthyronine on the liver of high fat diet fed rats. *Journal of Biological Research*; volume 89:566

Grauso L; de Falco B; Lanzotti V and Motti R (2020):

> Stinging nettle, Urticadioica L.: botanical, phytochemical and pharmacological overview. *Phytochem Rev* 19, 1341–1377.

Hill MF and Bordoni B (2021):

Hyperlipidemia. In: Stat Pearls Publishing LLC. Treasure Island (FL). *http:// creativecommons.org/licens es/by/4.0/*).

Jemai H; Mahmoudi A;Feryeni A;Fki I;Bouallagui Z;Choura S;Chamkha M and Sayadi S.(2020):

> Hepatoprotective Effect of Oleuropein-Rich Extract from Olive Leaves against Cadmium-Induced Toxicity in Mice. *Biomed Res Int.* 3;2020:4398924.

Kakkar P; Das B and Viswanathan PN (1984):

"A modified spectrophotometric assay of superoxide dismutase". *Ind. J. Biochem. Biophy.*, 131 : 132.

Lasker S; Rahman MM; Parvez F; Zamila M; Miah P; Nahar K;KabirF;SharminSB;SubhanN;

Ahsan GU and Alam MDA (2019):

Highfatdiet-inducedmetabolicsyndromeandoxidativestressin obeserats

Bulletin of the National Nutrition Institute of the Arab Republic of Egypt. December 2020 (56) 81

are ameliorated by yogurt supplementation. *SciRep* 9, 2 0026.

Li P; Lu X; Teng C; Hadley M; CaiP; Dai Q and WangB (2021):

The Association between Hyperlipidemia and In-Hospital Outcomes in Takotsubo Cardiomyopathy. *Diabetes Metab-Syndr. Obes.* 14:117-126.

Lopes-Virella MF; Stone, S., Ellis, S. and Collwell, J.A. (1977):

Cholesterol determination in high-density lipoprotein separated by three different methods. *Clin. Chem.*, 23(5): 882-884.

Maria M S; Paucean A; Chis MS; Muste S; Pop A; Muresan AE and Martis G (2019):

Effect of nettle leaves powder (urticadioica l.) addition on the quality of bread. Hop and Medicinal Plants., vol 27, no 1-2 *issn. 2360-0179 print 2360-*0187 electronic.

Melkegna TH and Jonah SA (2021):

Elemental Analysis of Medicinal Plants Used for the Treatment of Some Gastrointestinal Diseases in Ethiopia Using INAA Technique. *Biol Trace Elem Res.* 199(3):1207-1212.

Namazi F; Shomali T; Taghikhani P and Nazifi S (2018):

Protective effect of
Urticadioica leaf hydro
alcoholic extract against
experimentally-induced
atherosclerosis in rats.
Avicenna J Phytomed; 8(3):
254–262.

Omagari K; Koba C; Nagata A; Ngo LCT ; Yamasaki M; Fukuda A; YuasaM ; Suruga K; Inada N; Shimizu MI and Tsuneyamad K (2021):

> Olive leaf powder prevents nonalcoholic steatohepatitis in SpragueeDawley rats fed a high fat and high-cholesterol diet. *Clinical Nutrition Open Science.*, volume37, p 47-59.

Paulauskienė A; Tarasevičienė Ž and Laukagalis V (2021):

Influence of Harvesting Time on the Chemical Composition of Wild Stinging Nettle (*Urticadioica* L.). *Plants*, 10, 686.

Ranieri M; Di MiseA; Centrone M; D'Agostino M; Tingskov JS; Venneri M; Pellegrino T; Difonzo G; Caponio F; Norregaard R; Valenti G and Tamma G (2021):

Olive Leaf Extract (OLE) impaired vasopressin induced aquaporin-2 trafficking through the activation of the calcium-sensing receptor. *Sci Rep* 11, 4537.

Rashwan NM (1994):

Special Diet for Inducing Hypercholesterolemia, Ph.D. Thesis, Nutrition and Food Science Dep. Faculty of Home Economics. Helwan University

Reeves PG; Nielsen FH and Fahey GC (1993):

AIN-93 purified diets for laboratory rodents: Final report of the American Institute of Nutrition Ad Hoc Writing Committee on the Reformulation of the AIN-76A Rodent Diet. *J. Nutr.*, 123(11): 1939-1951. Repajić M; Cegledi E, Zorić Z; Pedisić S; Garofulić IE; Radman S; Palčić I and Uzelac DV(2021):

BioactiveCompoundsinWildNettle(UrticadioicaL.)Leavesand Stalks:PolyphenolsPigmentsuponSeasonalandHabitatVariations.2021;10(1):190.

Roy SE (1970):

Colorimetric determination of serum alkaline phosphatase". *Clin. Chem.*, 16:431-432.

Sahraoui A; Dewachter C; de Medina G; Naeije R; Aouichat Bouguerra S and Dewachter L (2016):

> Myocardial Structural and Biological Anomalies Induced by High Fat Diet in *Psammomysobesus* Gerbil s. PLOS ONE 11(2): e0148117.

SakrS; Abdel-Aziz K; El-kott Aand Khalifa H (2016):

Ameliorative effect of oliveleavesextracthepatotoxicityand oxidativestressinstreptozotocin-induceddiabetic

rats.. Journal of Bioscience and Applied Research, 2016; 2(8): 549-560.

Salama Z A; *Aboul-Enein* AM; Gaafar A A; Asker MA; Aly H F and Ahmed HA (2020):

In-vitro Antioxidant. Antimicrobial and Anticancer Activities of Banana leaves (Musa acuminata) and Olive leaves (Oleaeuropaea L.) as byproducts. Research J. Pharm.: 13(2):687-696.

Shaheen KAA and Elkersh MSM (2019):

Potential effect of some fruit leaves to reduce weight in obese experimental animals. *Journal of Home Economics*, Volume 29, Number (1).

Shah S ; Nisar Z ; Nisar J ; Akram M ; GhotekarS and Oza R (2021):

Nanobiomedicine: A New Approach of Medicinal Plants and Their Therapeutic Modalities. J. Mater. Environ. Sci. 12(1): 01-14.

Snedecor GW (1969):

Statistical methods "Fourth Ed., The low state, college press, Ames lowa.

Tarola AM; Van de Velde F; Salvagni L and Pretti R (2013):

Determination of phenolic compounds in strawberries (*Fragariaananassa Duc*h) by high performance liquid chromatography with diode array detection. *Food Anal. Methods*,6:227–237.

Tek NA and Ağagündüz D (2020):

Olive Leaf (Oleaeuropaea L. folium): Potential Effects on Glycemia and Lipidemia. Annals of Nutrition and Metabolism An interdisciplinary journal on human and clinical nutrition, 76:10– 15

Telo S; Halifeoglu I and Ozercan IH (2017):

Effects of Stinging Nettle (*UrticaDioica* L.,) on Antioxidant Enzyme Activities in Rat Model of Mammary Gland Cancer. *Iran J Pharm Res*.16 (Supp 1):164-170.

Tesfaye BA; Berhe AH, Wondafrash DZ and Berhe DF (2021):

Cardio protective Effect of Crude Extract and Solvent Fractions of *Urticasimensis*. Leaves on Cyclophosphamide- Induced Myocardial Injury in Rats. *J Exp. Pharmacol.* 13:147-160.

Tilvis RS and Miettinen TA (1986):

"Serum plant sterols and their relation to cholesterol absorption". *Am. J. Clin. Nutr.*, 43: 92-97.

Trinder P (1959):

"Determination of blood glucose using 4aminophenazone". *J. Clin. Path.*, 22:246.

Trinder P and Ann S (1969):

Enzymatic Colorimetric test with lipid clearing factor to determine triglycerides. *Clin.Biochem*, 6:24-27.

Table 1: The averages of moisture, protein, fat, carbohydrate and ash(g/100g) dryin nettle and olive leave powder

Proximate composition(g/100g)	nettle leaves	olive leaves
Moisture	9.4	7.1
Crude protein	18.60	10.36
Crude fat	1.15	3.42
Ash	41.61	8.39
Carbohydrate	29.24	69.73
Fiber	17.16	22.60

Flavonoids	mg / g leaves	Penolic acids	mg / g leaves
Pyrogallol	-	Gallic acid	6.74126
Quinol	18.75611	p- Hydroxy benzoic acid	31.97594
3-Hydroxytyrosol	148.37622	Vanillic acid	-
Catechol	29.86980	Caffeic acid	4.41400
Catechin	8.31606	Syringic acid	6.89341
Chlorogenic	-	p- Coumaric acid	3.78981e-1
Rutin	-	Benzoic acid	1137.97205
Ellagic	25.24869	Ferulic acid	4.77484
Resvertol	53.28780	o- Coumaric acid	11.61914
Quercitin	102.62865	Cinnamic acid	1.00435
rosemarinic	420.34409		
Neringein	261.62098		
Myricetin	189.87756		
Kampherol	22.11440		

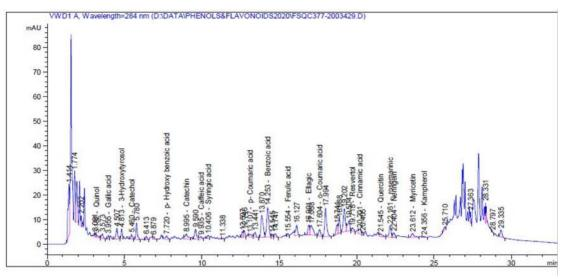

Fig 1. Phenols & flavonoids of nettle leaves

Table 5. The phenone and navonolus promes in onve leaves				
Flavonoids	mg / g leaves	Penolic acids	mg / g leaves	
Pyrogallol	-	Gallic acid	-	
Quinol	-	p- Hydroxy	182.71399	
		benzoic acid		
3-Hydroxytyrosol	430.31062	Vanillic acid	102.01740	
Catechol	280.73027	Caffeic acid	157.46667	
Catechin	-	Syringic acid	-	
Chlorogenic	61.71219	p- Coumaric acid	-	
Rutin	809.39698	Benzoic acid	1153.61157	
Ellagic	1916.31634	Ferulic acid	40.43528	
Resvertol	609.78548	o- Coumaric acid	111.57746	
Quercitin	1288.72774	Cinnamic acid	29.61781	
rosemarinic	3181.04967			
Neringein	-			
Myricetin	1232.29864			
Kampherol	621.19737			

Table 3: The phenolic and flavonoids profiles in olive leaves

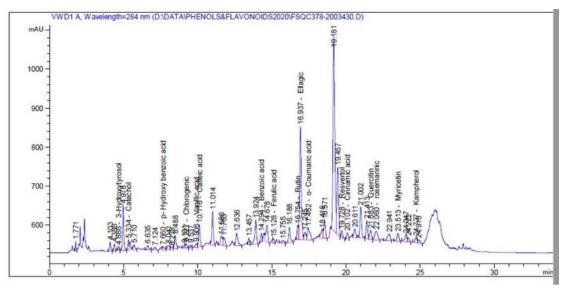

Fig 2. Phenols & flavonoids of olive leaves

Table 4: Protective effect of nettle and olive leaves on body w	eight gain
(BWG %) and feed efficiency ratio (FER) of hyperlipidemia rats	(n= 6 rats)

Parameters	FI (g)	BWG (%)	FER
Groups			
Control – ve	20.95 ± 2.38^{f}	42.93±12.35°	.087±.02°
Control + ve	23.23±2.94 ^b	78.23±19.66 ^a	0.15±.02 ^a
Nettle 5%	22.8 ±4.26°	73.03±12.78 ^a	$0.14 \pm .015^{ab}$
Nettle 10%	27.6±6.44 ^a	53.97±9.50 ^{bc}	0.09±.012 ^c
Olive 5%	22.4 ± 7.49^{d}	63.25±16.24 ^{ab}	0.12±.02 ^b
Olive 10%	21.23 ±5.93 ^e	46.70±14.12 ^{bc}	.09±.02°
LSD	6.19	17.06	0.02

Values denote arithmetic means \pm SD. Means with different letters (in the same column are significantly at ($p \le 0.05$) using one-way ANOVA test, while those with similar letters are non-significant.

Table 5:	Protective effect of ne	ettle and olive	leaves on	Total cholesterol
(T.C) and	Triglycerides (T.G) of	hyperlipidemie	c rats (n= (6 rats)

parameters	Total cholesterol	Triglycerides
Groups	(mg/dl)	(mg/dl)
Control – ve	68.0 ± 7.87^{d}	86.16 ± 12.38^{d}
Control + ve	$150.8\pm11.90^{\rm a}$	$200.5 \pm 22.58^{\rm a}$
Nettle 5%	116.3 ±15.90 ^b	153.6 ± 22.43^{b}
Nettle 10%	$89.0 \pm 9.31^{\circ}$	118.3 ± 17.61 ^c
Olive 5%	$112.0\pm10.80^{\text{b}}$	145.83 ± 16.30^{b}
Olive 10%	$75.3\pm5.78^{\rm d}$	106.66 ± 14.19^{cd}
LSD	12.6	21.23

Values denote arithmetic means \pm SD. Means with different letters (in the same column are significantly at ($p \le 0.05$) using one-way ANOVA test, while those with similar letters are non-significant.

Table 6: Protective effect of nettle and olive leaves on lipoprotein fractions (HDL-C, LDL-C, VLDL-C) and atherogenic index (AI) of hyperlipidemia

Parameters				AI
Groups	HDL-C	LDL-C	VLDL-C	
	mg/ dl	mg/ dl	mg/ dl	
Control – ve	47.33 ± 4.41^{a}	7.36 ± 4.12^{d}	17.23 ± 2.47^{d}	$.445 \pm .163^{e}$
Control + ve	$32.00 \pm 5.79^{\circ}$	78.73 ± 10.52^{a}	40.10 ± 4.51^{a}	$3.82 \pm .781^{a}$
Nettle 5%	34.16 ± 4.26^{bc}	51.43 ± 10.98^{b}	30.73 ± 4.48^{b}	$2.43 \pm .552^{b}$
Nettle 10%	$45.00\pm4.93^{\mathrm{a}}$	$20.33 \pm 7.22^{\circ}$	$23.67 \pm 3.52^{\circ}$	$.995 \pm .277^{d}$
Olive 5%	$38.83\pm4.26^{\mathrm{b}}$	$44.0\pm4.21^{\rm b}$	29.17 ± 3.26^{b}	1.89 ±.157 ^c
Olive 10%	45.33 ± 4.41^{a}	$8.66\pm2.93^{\rm d}$	21.33±2.83 ^{cd}	$.671 \pm .154^{de}$
LSD	5.56	8.5	4.24	0.49

Values denote arithmetic means \pm SD. Means with different letters (in the same column are significantly at ($p \le 0.05$) using one-way ANOVA test, while those with similar letters are non-significant.

Table 7: Protective effect of nettle and olive leaves on SOD, GPX and MDA of hyperlipidemic rats (n= 6 rats)

Parameters	SOD U/L	GP _x ng/ml	
Groups			MDA
			m mol/gm
Control – ve	52.06±3.826 ^a	91.4±6.82 ^a	10.5 ± 2.41^{d}
Control + ve	27.46±3.75 ^d	54.03±7.11 ^d	26.4±3.66 ^a
Nettle 5%	36.23±6.13 ^c	64.3±8.24 ^c	21.3±2.71 ^b
Nettle 10%	42.43 ± 5.52^{bc}	82.3±3.74 ^b	12.4 ± 2.07^{d}
Olive 5%	39.40±5.88 ^{bc}	70.3±5.78°	17.2±1.55°
Olive 10%	45.63±5.25 ^b	83.7±7.97 ^{ab}	13.1 ± 1.32^{d}
LSD	6.07	8	2.8

Values denote arithmetic means \pm SD. Means with different letters (in the same column are significantly at ($p \leq 0.05$) using one-way ANOVA test, while those with similar letters are non-significant.

Table 8:	Protective effect of nettle and olive leaves on serum liver function
enzymes	of hyperlipidemic rats (n= 6 rats)

Parameters Groups	AST U/L	ALT U/L	ALP U/L
Control – ve	70.67±12.92 ^d	26.6 ± 6.86^{d}	126.0±23.7 ^d
Control + ve	185.33±31.65 ^a	61.5 ±12.21 ^a	258.1±38.9 ^a
Nettle 5%	142.33±20.22 ^b	50.1 ±9.45 ^b	216.1±31.5 ^b
Nettle 10%	105.83±14.83°	39.1 ±9.10 ^{bc}	169.3±19.9°
Olive 5%	123.50±19.72 ^b	44.6 ±9.77 ^{bc}	190.3±32.2 ^{bc}
Olive 10%	98.83±17.03°	35.6 ±5.24 ^{cd}	160.5±19.7°
LSD	23.9	10.67	33.7

Values denote arithmetic means \pm SD. Means with different letters (in the same column are significantly at ($p \le 0.05$) using one-way ANOVA test, while those with similar letters are non-significant.

Table 9: Protective effect of nettle and olive leaves on serum glucose ofhyperlipdemic rats (n= 6 rats)

parameters	
	Serum Glucose
Groups	(mg/dl)
Control – ve	78.1±10.79 ^d
Control + ve	136.5±22.1ª
Nettle 5%	116.0±14.02 ^b
Nettle 10%	94.6±13.17 ^{cd}
Olive 5%	108.5±17.07 ^{bc}
Olive 10%	93.3±8.80 ^{cd}
LSD	17.6

Values denote arithmetic means \pm SD. Means with different letters (in the same column are significantly at ($p \le 0.05$) using one-way ANOVA test, while those with similar letters are non-significant.

• Liver tissue

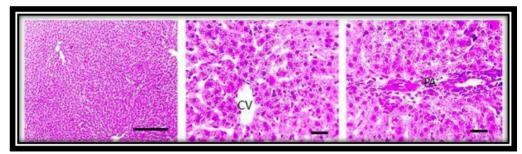

Photo 1: Microscopic pictures of H&E stained liver sections showing normal hepatic architecture with radially arranged hepatic cords around central veins (CV) with normal portal areas (PA) and sinusoids in control normal group.

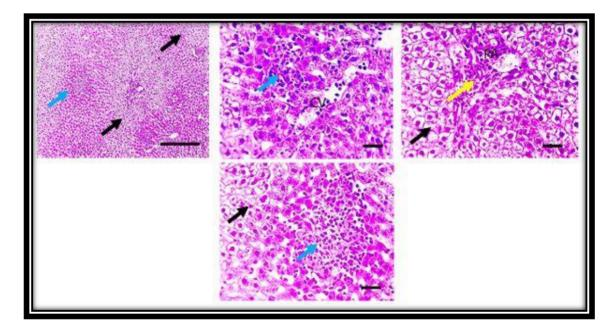

Photo 2: liver sections from untreated rat group kept on Liver sections of +ve group showing highly disrupted hepatic architecture due to diffuse ballooning degeneration (black arrows) with multifocal necrosis (blue arrows) of hepatocytes, portal inflammation (yellow arrows).

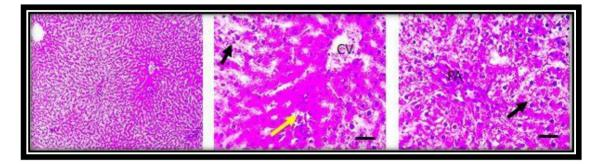

Photo 3: Liver sections from group treated with olive5% showing mildly disrupted hepatic architecture due to moderate periportalhydropic degeneration (black arrows) of hepatocytes and mild lobular inflammation (yellow arrows).

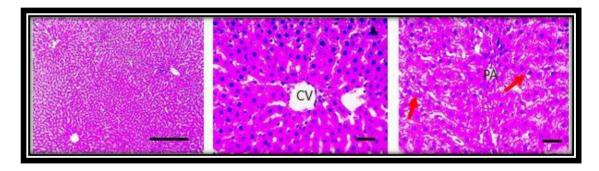

Photo 4: Liver sections from group treated with olive 10 % showing greatly restored hepatic architecture with few cytoplasmic vacuoles (red arrows) in hepatocytes around PA.

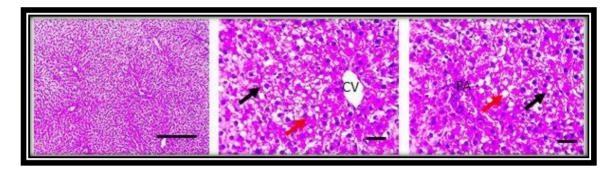

Photo 5: Liver sections from group treated with nettle 5% moderately disrupted hepatic architecture due to hydropic degeneration (black arrows) and large cytoplasmic vacuoles in hepatocytes (red arrows) around CV and PA.

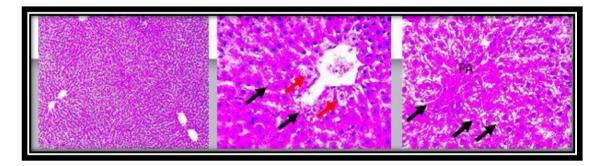

Photo 6: Liver sections from group treated with nette 10% showing partially restored hepatic architecture with few minute cytoplasmic vacuoles in hepatocytes around CV (red arrows) and mild hydropic degeneration in hepatocytes (black arrows) around PA.

• Heart tissue

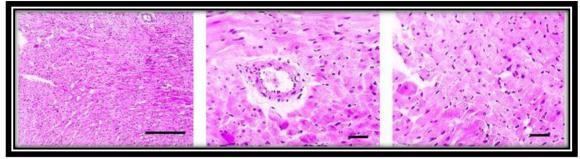

Photo 1: Microscopic pictures of H&E stained heart sections showing normal longitudinally and crossly sectioned cardiac muscle fibers with normal blood vessels and interstitial tissue in control normal group.

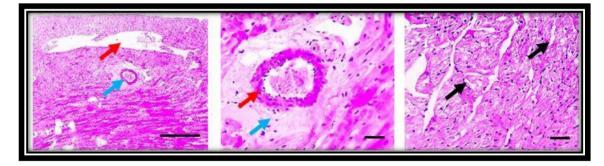

Photo 2: Heart sections of +ve group showing congested blood vessels (red arrows), marked perivascular edema (blue arrows) and macro vesicular vacillations of crossly sectioned cardiac muscle fibers (black arrows).

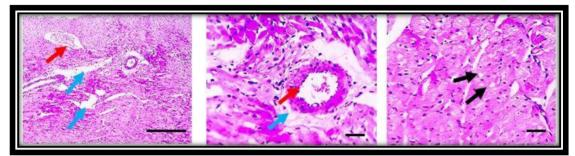

Photo 3: Heart sections from group treated with olive 5% showing mildly congested blood vessels (red arrows), perivascular& interstitial edema (blue arrows) and few macrovesicular vacuolations of crossly sectioned cardiac muscle fibers (black arrows).

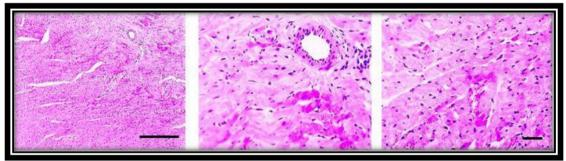

Photo 4: Heart sections from group treated with olive 10% showing showing greatly restored histological appearance.

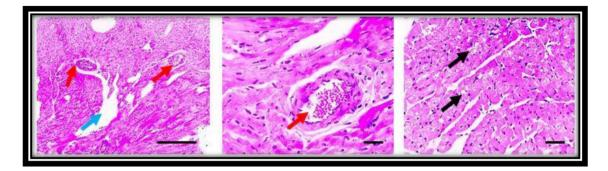

Photo 5: Microscopic pictures of H&E stained heart sections showing from group treated with nettle 5% congestion (red arrows), perivascular&interstitial edema edema (blue arrows) with some macrovesicularvacuolations of crossly sectioned cardiac muscle fibers (black arrows).

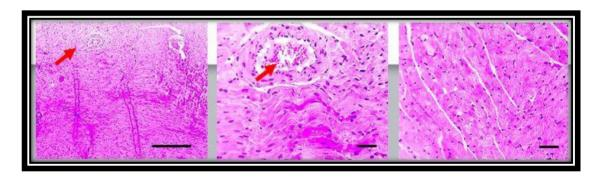

Photo 6: Heart sections from group treated with nettle 10% showing mild congestion (red arrows).

التأثير الوقائي لأوراق نبات القراص والزيتون على ارتفاع دهون الدم في جرذان التجارب آية صلاح الدين محمد أنيس حفيظ ، سوزان عبد الرحمن سعد ، سوزان سامي ابراهيم قسم التغذية وعلوم الأطعمة – كلية الاقتصاد المنزلي – جامعة الأزهر - مصر. الملخص العربي

يعتبر ارتفاع دهون الدم هو السبب الرئيسي في حدوث تصلب الشرابين وأمراض القلب والأوعية الدموبة. فقد ذكرت منظمة الصحة العالمية أن أمراض القلب والأوعية الدموية تمثل٤ ٢٪ من إجمالي الوفيات في مصر. ولهذا السبب؛ تتناول الدر اسة الحالية التأثير الوقائي لأوراق نبات القراص والزيتون على ارتفاع دهون الدم في جرذان التجارب. تم استخدام ستة و ثلاثين من ذكور الجرذان البيضاء وزنها ١٣٠ ± ٢٠ جرامًا وتم تقسيمهم إلى ست مجموعات متساوية كل مجموعة تحتوى على (٦ جر ذانلكل منها) ، المجموعة الأولى تم تغذيتها على الغذاء الأساسي طوال فترة التجربة كمجموعة ضابطة سالبة (٧ -) ، بينما كانت المجموعة الثانية (٧ +) المجموعة الضابطة الموجبة التي تغذت على نظام غذائي عالى الدهون لمدة أربعة أسابيع ، في حين أن المجموعات الأربع الأخرى أعطيت نظامًا غذائيًا عالى الدهون مدعما بأوراق نبات القراص (٪٥). (١٠٪) ، أوراق الزيتون (٪٥) . (١٠٪) على التوالي لمدة أربعة أسابيع (كمجموعات معالجة). تم إجراء التحليل الكيميائي والمركبات الفينولية لكلا من اوراق القراص والزبتون. وفي نهاية التجربة تم حساب البيانات البيولوجية وأخذ عينات الدم للتحليل البيوكيميائي. بالإضافة إلى ذلك ، تم إجراء فحص الأنسجة. وأظهرت النتائج أن النظام الغذائي المرتفع الدهن في المجموعة لجر ذان التجارب المصابة الموجبة أدى إلى زيادة نسبة كلا من وزن الجسم ، ووزن الأعضاء النسبي ، ونسبة الدهون في الدم، و انزيم المالون دابالدهيد (مؤشر حدوث الأكسدة) ، وإنزيمات الكبد وجلوكوز الدم بينما انخفض البروتين الدهني عالى الكثافة في الدم HDL، و سوبر أكسيد ديسميوتان (إنزيم هام في مضادات الأكسدة). وانزيم الجلوتاتيونبير وكسيديز. وقد أظهرت جميع المجموعات المعاملة في كلا من النباتين تحسنًا في المؤشرات السابقة مقارنة بالمجموعة المصابة الموجبة في الختام يمكن استخدام أوراق القراص وأوراق الزيتون لتحسين مستوى الدهون ووظائف الكبد والحماية من ارتفاع دهون الدم في جرذان التجارب.

الكلمات المفتاحية:: صورة الدهون – أوراق نبات القراص / الزيتون – أنزيمات مضادات الأكسدة – وظائف الكبد