المجلد السابع - العدد السابع والثلاثون - نوفمبر 2021

مجلة البحوث فى مجالات التربية النوعية

The potential protective effect of alcoholic extracts of some herbs on hepatotoxicity induced by paracetamol in experimental rats

Asmaa M. EL-Gawish¹, Eman S. EL-Gezawy ¹and Neveen M. Zeima¹ ¹Nutrition and Food Science Dept., Faculty of Home Economics Al-Azhar University, Egypt <u>Asmaael-gawish@azhar.edu.eg, emansobhy.el20@azhar.edu.eg</u>, neveenzeima@azhar.edu.eg

مجلة البحوث في مجالات التربية النوعية

معرف البحث الرقمي DOI: 10.21608/jedu.2021.77041.1354

المجلد السابع . العدد 37 . نوفمبر 2021

الترقيم الدولى

E- ISSN: 2735-3346

موقع المجلة

P-ISSN: 1687-3424

موقع المجلة عبر بنك المعرفة المصرى /https://jedu.journals.ekb.eg

http://jrfse.minia.edu.eg/Hom

1349

العنوان: كلية التربية النوعية . جامعة المنيا . جمهورية مصر العربية





-

The potential protective effect of alcoholic extracts of some herbs on hepatotoxicity induced by paracetamol in experimental rats.

Abstract

There are many plants which are used as herbs by many people such as Laurus nobilis and Elettaria cardamomum. The purpose of this study was to find out protective alcoholic Extract's effect of *Laurus* nobilis and *Elettaria* cardamomum on hepatotoxicity induced by paracetamol in experimental rats. 30 healthy adult rats of male albino weighing $(150\pm10 \text{ g})$ were used and divided into 6 equal groups, one of them was kept as a negative control, Group (2): was fed on basal diet as a positive control group, All groups were fed on basal diet + orally doses of herbs as the following: (3 and 4) treated with Laurus nobilis extract 100and 200 mg/ Kg b.w. respectively ; (5 and 6) treated with Elettaria cardamomum extract 100 and 200 mg/ Kg b.w. respectively Once a day for twenty- eight days on twenty -one day, during the administration of the respective treatments, all animals of groups 2, 3, 4, 5 and 6were administered with paracetamol 400 mg/kg orally for one week. At the end of experiment, biological evaluation was calculated. Liver enzymes, bilirubin, proteins and lipid profile were determined in serum. In liver tissue (GPX, SOD, CAT, MDA and α –TNF) were determined. Livers of rats were histopathologically examined. The results showed that alcoholic extract of Laurus nobilis and cardamomum improved biological evaluation, liver functions, and antioxidant enzymes compared with positive control groups. It could be concluded that take *Laurus nobilis* and *cardamomum* have markedly protected against the harmful effects of paracetamol on liver.

Key words: *Laurus nobilis, Elettaria cardamomum,* paracetamol, Liver functions and antioxidant enzymes.

INTRODUCTION

As one of the body's most vital organs, liver has vital roles to perform (Mayuren et al., 2010). To maintain normal physiological function, the liver must be kept in a healthy condition. It is believed that drugs are the primary cause of liver damage, which leads to major medical issues worldwide (Lakshmi et al., 2018). Paracetamol is recognized as acetaminophen as the greatest usually used painkillers (Sheen et al., 2002). Paracetamol is known to be relatively non-toxic in a therapeutic dose (Siemionow et al., 2016). Its toxicity is caused by a lone or frequent high dosage or chronic intake Tittction of the liver and kidneys is regarded as an example many drug therapy *al.*, 2018). Cytochrome P450 (Cepan *et* and troubles glucuronidation or sulfations mainly lead to the metabolisation of the swallowed curative dosage of PCM. Fatigued GSH levels are depleted; NAPQI can bind freely to other cellular proteins that are responsible for oxidative stress and necrosis. (Hamza and Al-Harbi, 2015). Many diseases can be prevented and improved with the use of herbs and spices. Such as liver disease, which require immediate care and priority treatment modern medicines do not always help to increase renewable activity and prevent fibrosis and cirrhosis development. The search for new drugs including herbal products with a broad range of pharmacological activities and economic affordability has increased in recent years (Singh et al., 2013). Various researchers have positively evaluated and explored a broad range of pharmacological activities among them Laurus nobilis ethanolic extract has antioxidant and wound healing effect (Vardapetvan et al., 2013). In the treatment of gastrointestines. rheumatism. migraines, and diuretic. antimicroscopic, improving appetite and digestion are also used (Santos & Rao, 2000). The volatile laurel oils suppress tuberculosis development and stimulate immunity. Phytoncides are abundant in the leaves of L. nobilis, a large number of necessary tannins and trace elements which assistance to control body poisons (Rukhkyan et al., 2013). L. nobilis is help to prevent and treat type II diabetes as lowers blood serum glucose levels. L. nobilis lowers total cholesterol (TC) and LDL levels in

body (Khan et al., 2009). And cardamonum is the member of the Zingiberaceae family. Its dried fruit is one of the world's most expensive spices. The dehydrated fruit is used as a flavouring agent in whole or in ground form and also for flatulence intake medicines. Cardamonum was used in curative herbs for urinary and kidney diseases and in addition to culinary purposes (Ballabh et al., 2008). Cardamom extracts have antimicrobial properties, according to studies. (Hammad et al., 2014 & Winarsi et al., 2014) hepatoprotective activity, anti-hyperlipidemic and antidiabetic effect (Kandasamy et al., 2010, & Chacko et al., 2012).

Current study is undertaken to examined the protective effects of alcohol extracts of *Laurus nobilis & Elettaria cardamomum* on liver toxicity and hematological parameters of rats suffering from hepatotoxicity induced by paracetamol.

Materials and Methods

Materials:

Laurus nobilis and *Elettaria cardamomum* were purchased from the Cairo-based Agricultural Seeds, Herbs, and Medicinal Plants Company. Thirty adult male albino rats (*Sprague Dawley* strain) were procured from the Helwan farm animal colony, Vaccine and Immunity Organization, Ministry of Health, Cairo Governorate, Egypt. El-Gomhoria Company for Trading Drugs, Chemicals, and Medical Appliances, Cairo, Egypt, supplied all essential chemicals. We purchased casein, vitamins, minerals, cellulose, and choline chloride from El-Gomhoria Company in Cairo, Egypt.

Methods:

Chemical analysis of herbs

The polyphenolic compounds of plants extract were fractionated and identified for phenolic compounds by HPLC (**Tarola** *et al.*, **2013**).

Preparation of herbs:

Dried herbs were purchased then heated in oven for ten minutes then triturates into a well powder and saved till for preparation alcohol extract.

Preparation of alcohol herbs extract:

Approximately 200 g of ground herbs were steeped for 3 days in 70% ethanol at room temperature $(23-25 \ ^{\circ}C)$ with intermittent shaking. It went through a muslin cloth and then a Whatman qualitative grade 1 filter paper. The combined filtrates were evaporated on a rotary evaporator at reduced pressure (760 mmHg) after this procedure was done twice (Chacko *et al.*, 2012).

Experimental animal

Thirty mature white Albino rats of an average body weight 150 ± 10 g of *Sprague Dawley* Strain was used in this study. Rats were fed on basal ration supplying the essential vitamins and trace elements and water supply was given ad-libitum.

Preparation of Experimental diet

Basal diet was prepared from fine ingredient per 100 g as follows: Casein ($\geq 80\%$ protein) 14%, Sunflower oil 4 %, salts mixture 4%, vitamins mixture 1%, DL-methionine 0.3%, choline chloride 0.2% which was added at the expense of corn starch up to 100g (**Reeves** *et al.*, **1993**).

Experimental design

Rats were divided into six groups 5 animals each as a following:

Group (1): was fed on basal diet as a negative control group (G-). **Group** (2): was fed on basal diet as a positive control group (G+).

Groups (3 and 4): were fed on basal diet and treated daily orally with *Laurus nobilis* extract (100 and 200 mg / Kg body weight. **Groups (5** and **6)** were fed on basal diet and treated daily orally with *Elettaria cardamomum* extract (100 and 200 mg / Kg body weight). Once a day for twenty- eight days. On twenty -one day, during the administration of the respective treatments, all animals of groups 2, 3, 4, 5 and 6were administered with paracetamol 400 mg/kg orally for one week according to (**Ravindran** *et al.*, **2013**). Body weight and feed intake were checked once a week. At the end of experimental period animals were weighed, fasted overnight, and then sacrificed under very light ether anaesthesia.

Biological evaluation

Body weight gain, feed intake, feed efficiency ratio, and relative organs weight were calculated at the end of the experiment according to **Chapman** *et al.*, (1959).

Biochemical analysis of serum:

After sacrifice of rats, blood samplings were collected from hepatic portal vein of each rat in dried clean centrifuge tubes. Serum was carefully separated by centrifugation of blood samples at 3500 round per minute (rpm) for 15 minutes at room temperature, transferred into dry clean ebendorf tubes, then kept frozen at - 20°C for later determinations.

Alanine aminotransferase (ALT) and aspartate aminotransferase (AST) were determined according to

المجلد السابع - العدد السابع والثلاثون - نوفمبر 2021

مجلة البحوث فى مجالات التربية النوعية

Bergmeyer *et al.*, (1986), serum (ALP) was determination according to the colorimetric method of Roy (1970), albumin according to Drupt, (1974) total protein according to Sonnenwirth and Jaret, (1980). Globulin was calculated according to Busher, (1990) using the following equation:

Globulin = Total protein – Albumin. Total bilirubin was determined in the serum according to **Doumas** *et al.*, (1973), direct and indirect bilirubin were determined in the serum according to Chary and Sharm (2004)

Total cholesterol was determined in the serum according to the method described by Allain *et al.*, (1974). Triglycerides were determined in the serum according to the method described by Trinder and Ann (1969). HDL-C was determined in the serum according to the method described by Lopes- Virella *et al.*, (1977). Serum LDL-c and VLDL-C were calculated according to Friedwald *et al.*, (1972).

Organ sampling:

Livers was removed from rats by careful dissection, washed in saline solution (0.9%), dry using filter paper and independently weighed. A specimen from liver was kept at (-20 °C) for preparation of tissue homogenate for determination of antioxidant parameters. The homogenation was centrifuged at 1000 r.p.m for 10 minutes.

Histopathological examinations

The livers of sacrificed rats were submerged in a 10% formalin solution. After that, the fixed specimens were cut, cleaned, and dehydrated in increasing degrees of alcohol. They were then washed with xylol, fixed in paraffin, sectioned at 4-6 microns thickness, and stained with heamtoxylin and eosin for examination of liver components according to **Carleton (1979).**

1356

Statistical analysis:

Statistical analysis were carried out using one-way analysis of variance (ANOVA) test followed by Duncan test through the program of (SPSS). Results were expressed as mean \pm SD. The differences among means at p < 0.05 were considered significant (Snedecor and Cochran, 1989).

Results

Phenolic compounds of *Laurus nobilis* and *Elettaria* cardamomum by HPLC analysis

Laurus nobilis analyzed for their phenolic Compounds. The obtained results showed in table (1):*Laurus nobilis* recorded higher content of Gallic acid, Catechin, Chlorogenic acid, Naringenin and Ellagic acid while recorded lower content of Syringic acid, Vanillin, Coumaric acid and Pyro catechol.

Elettaria cardamomum analyzed for their phenolic Compounds. The obtained results showed in table (2): *Elettaria cardamomum* recorded higher content of Gallic acid, Chlorogenic acid and Rutin while recorded lower content of Methyl gallate, Vanillin, Cinnamic acid and Naringenin.

Laurus nobilis (1g/15ml)							
Area Conc. (µg/ml) Conc.(µg/15ml=µg/g)							
Gallic acid	717.20	63.03	945.42				
Chlorogenic acid	648.08	48.41	726.22				
Catechin	512.49	61.41	921.09				
Methyl gallate	1986.88	26.97	404.59				
Caffeic acid	204.07	8.72	130.83				
Syringic acid	50.28	2.20	33.00				
Pyro catechol	49.95	3.54	53.16				

 Table (1): Phenolic compounds of Laurus nobilis (1g/15ml)

لنوعية 🗕 💴	فى مجالات التربية ا	💳 مجلة البحوث	
Rutin	258.34	35.17	527.48
Ellagic acid	701.10	46.91	703.65
Coumaric acid	180.62	3.07	46.05
Vanillin	134.60	3.03	45.38
Ferulic acid	242.80	8.47	127.10
Naringenin	860.29	47.55	713.28
Taxifolin	278.98	20.28	304.18

Table (2): Phenolic compounds of *Elettaria cardamomum* (1g/15ml)

Elettaria cardamomum (1g/15ml)					
	Area	Conc. (µg/ml)	Conc.(µg/15ml=µg/g)		
Gallic acid	117.79	10.35	155.27		
Chlorogenic acid	62.42	4.66	69.94		
Catechin	4.80	0.57	8.62		
Methyl gallate	10.85	0.15	2.21		
Caffeic acid	24.70	1.06	15.84		
Syringic acid	35.01	1.53	22.98		
Rutin	22.78	3.10	46.52		
Ellagic acid	16.15	1.08	16.21		
Coumaric acid	104.24	1.77	26.58		
Vanillin	12.03	0.27	4.06		
Naringenin	8.70	0.48	7.22		
Cinnamic acid	46.96	0.47	7.11		

Biological evaluation:

Results of FI, BWG% and (FER) were shown there is significant decrease of these parameters in positive control

مجلة البحوث فى مجالات التربية النوعية

compared to normal group. But, there was significant increase in the other treated groups when compared with positive control. Regarding to FI, the best results were found in groups *Laurus nobilis* (100 and 200 mg/kg). The best results for BWG% and FER was recorded for *Laurus nobilis* (200 mg/kg) which recorded non-significant with normal group.

Table (3): Protective effect of *Laurus nobilis* and *Elettaria* on feed intake (FI), body weight gain (BWG %) and feed efficiency ratio (FER) in rats

Parameter	FI	BWG	FER
Groups	(g/28 day)	(%)	
(- ve) Control	507.40 ± 2.23^{a}	74.00 ± 3.33^{a}	0.145 ± 0.01^{a}
(+ve) Control	386.40 ± 1.25^{e}	40.58 ± 1.39^{d}	0.105 ± 0.00^{d}
Laurus nobilis (100 mg /kg)	497.40 ± 1.83^{b}	62.36 ± 1.56^{b}	0.125 ± 0.00^{b}
Laurus nobilis (200 mg /kg)	497.20 ± 2.18^b	71.45 ± 2.72^a	0.143 ± 0.01^a
Elettaria (100 mg /kg)	471.20 ± 2.53^d	53.00 ± 2.23^{c}	0.112 ± 0.00^c
Elettaria (200 mg /kg)	470.80 ± 2.45^d	55.00 ± 3.80^{c}	0.116 ± 0.01^{c}

Means in the same column with completely different letters are significantly different at p<0.05.

Relative liver weight:

Positive control group have increase in relative liver weight as compared with negative group. Relative liver weight showed significant decrease in all treated groups as compared to positive control. The best results were found in groups *Laurus nobilis* and *Elettaria* (200 mg/kg) because these treatments showed significant decrease, when compare with other treated groups as shown in (Table 4).

Parameter	Relative Liver weight%
Groups	
(- ve) Control	2.80 ± 0.01^{d}
(+ve) Control	4.20 ± 0.03^{a}
Laurus nobilis (100 mg /kg)	3.72 ± 0.02^{b}
Laurus nobilis (200 mg /kg)	3.10 ± 0.01^{c}
Elettaria (100 mg /kg)	3.75 ± 0.03^{b}
Elettaria (200 mg /kg)	3.10 ± 0.01^{c}

 Table (4): Protective effect of Laurus nobilis and Elettaria on relative

 liver weight rats (mean ± SD)

Means in the same column with completely different letters are significantly different at p<0.05.

Liver functions:

Mean values of AST, ALT and ALP in the (+ve) control group showed significant increase as comparison with the (-ve) control group. All treated groups recorded significant decrease in all liver enzymes as compared to control (G+). Best results in ALT and AST were found in rats received *Laurus nobilis* (200 mg/kg) and *Elettaria* (200mg/kg), while *Laurus nobilis* (200 mg/kg) only recorded the best result in ALP.

Table (5): Protective effect of *Laurus nobilis* and *Elettaria* on serum liver enzyme (ALT, AST and ALP) in rats (mean ± SD)

Parameter	ALT	AST	ALP
Groups	(u/l)	(u/l)	(u/l)
(- ve) Control	43.29 ± 1.62^{e}	70.33 ± 3.55^{d}	137.00 ± 1.89^{e}
(+ve) Control	100.31 ± 1.37^{a}	118.59 ± 1.80^{a}	160.46 ± 2.21^a
Laurus nobilis (100 mg/kg)	60.35 ± 3.04^c	85.39 ± 1.70^{b}	152.16 ± 2.38^{bc}
Laurus nobilis (200 mg /kg)	53.41 ± 2.37^{d}	$77.26 \pm 3.71^{\circ}$	143.24 ± 2.06^d

1360

المجلد السابع - العدد السابع والثلاثون - نوفمبر 2021

مجلة البحوث في مجالات التربية النوعية				
Elettaria (100 mg /kg)	63.49 ± 2.37^{b}	86.43 ± 1.65^{b}	155.00 ± 3.61^{b}	
Elettaria (200 mg /kg)	55.50 ± 2.64^d	74.51 ± 2.75^c	150.21 ± 3.48^c	

Means in the same column with completely different letters are significantly different at p<0.05.

Serum Albumin, Globulin and Total protein

The results revealed that mean value of total protein, albumin and globulin in paracetamol rats group (G+) was significantly decreased as compared with normal group (G-).while All treated groups recorded significant increase as comparison with control (G+). highest level of total protein and globulin recorded by treated group with *Elettaria* (200 mg/kg) ,best result in albumin found in groups *Elettaria* (200 mg/kg) and *Laurus nobilis* (200 mg/kg) as shown in (Table 6)

Parameter	TP (mg/dl)	Alb (mg/dl)	Glob (mg/dl)
Groups	(mg/dl)	(mg/dl)	(mg/dl)
(- ve) Control	7.75 ± 0.01^{a}	4.07 ± 0.04^a	3.68 ± 0.03^{a}
(+ve) Control	$4.86\pm0.01^{\rm f}$	$2.57\pm0.02^{\text{d}}$	$\textbf{2.29} \pm \textbf{0.04}^{d}$
Laurus nobilis (100 mg /kg)	5.52 ± 0.04^e	2.89 ± 0.02^{c}	$2.63 \pm 0.01^{\circ}$
Laurus nobilis (200 mg /kg)	5.90 ± 0.03^{c}	3.20 ± 0.15^b	2.70 ± 0.02^{c}
<i>Elettaria</i> (100 mg /kg)	5.74 ± 0.01^{d}	2.95 ± 0.01^{c}	$2.79 \pm 0.01^{\circ}$
Elettaria (200 mg /kg)	6.50 ± 0.22^{b}	3.30 ± 0.15^b	$\textbf{3.20} \pm \textbf{0.36}^{b}$

 Table (6): Protective effect of Laurus nobilis and Elettaria on total protein, albumin and globulin in rats

Means in the same column with completely different letters are significantly different at p < 0.05.

Total bilirubin, direct bilirubin and indirect bilirubin

The results indicated that mean values of total bilirubin, direct bilirubin and in direct bilirubin in the (+ve) control group were significantly increased as compared with (-ve) control group. All treated groups recorded significant decreased comparison with (+ve) control group. The best results in total bilirubin and indirect bilirubin found in *Elettaria* (200mg/kg), while groups treated with *Laurus nobilis* (200 mg /kg) and *Elettaria* (100mg/kg) recorded the best result in direct bilirubin.

 Table (7): Protective effect of Laurus nobilis and Elettaria on Total

 bilirubin, direct bilirubin and indirect bilirubin in rats

Parameter	T.BIL (mg/dl)	D.BIL (mg/dl)	IN.BIL (mg/dl)
Groups			
(- ve) Control	$0.50 \pm 0.02^{\rm e}$	0.13 ± 0.01^{d}	0.37 ± 0.02^{d}
(+ve) Control	1.42 ± 0.02^a	0.23 ± 0.01^a	1.19 ± 0.01^{a}
Laurus nobilis (100 mg /kg)	0.76 ± 0.02^{b}	0.17 ± 0.02^{b}	$\textbf{0.59} \pm \textbf{0.03}^{b}$
Laurus nobilis (200 mg /kg)	0.61 ± 0.01^{c}	0.14 ± 0.01^{cd}	0.47 ± 0.02^{c}
Elettaria (100 mg /kg)	0.63 ± 0.01^{c}	0.14 ± 0.02^{cd}	0.49 ± 0.03^{c}
Elettaria (200 mg /kg)	0.55 ± 0.02^{d}	0.15 ± 0.02^{c}	$\textbf{0.40} \pm \textbf{0.03}^{d}$

Means in the same column with completely different letters are significantly different at p<0.05.

Serum lipid profile:

The mean values of cholesterol, triglyceride low-density lipoprotein and very low-density lipoprotein were significantly increased in the (+ve) control rats comparison with the (-ve) control group. All treated groups showed significant decrease (P<0.05) comparing with the (+ve) control rats. The best result was obtained in rats treated with *Elettaria* (200 mg /kg) in Parameter VLDL-c groups Treated with *Elettaria* (200 mg /kg) and *Laurus nobilis* (200 mg /kg) recorded the best result.

The mean values of HDL-c were low in (+ve) control comparison with the (-ve) control rats. All treated groups recorded significant increase (P<0.05) as compared with (+ve) control rats. The best result was obtained in rats treated with *Elettaria* (200 mg /kg).

Parameter	ТС	TG	HDL-c	LDL-c	VLDL-c
	(mg/dl)	(mg/dl)	(mg/dl)	(mg/dl)	(mg/dl)
Groups					
(- ve) Control	95.24 ±	85.00 ±	51.37 ±	26.87 ±	17.00 ±
	1.63 ^e	1.58 ^e	1.57^{a}	$2.18^{\rm e}$	0.32^{d}
(+ve) Control	$247.49~\pm$	$130.00 \pm$	$37.26 \pm$	$184.23 \pm$	$26.00 \pm$
	1.80^{a}	1.60^{a}	1.55 ^e	2.71^{a}	0.31 ^a
Laurus nobilis (100	$143.45~\pm$	$110.00 \pm$	$43.49 \pm$	$77.96 \pm$	$22.00 \pm$
mg /kg)	1.55 ^b	1.20^{b}	1.39 ^c	0.85^{b}	0.32^{b}
Laurus nobilis (200	$123.00 \pm$	$102.00 \pm$	$45.31 \pm$	$57.29 \pm$	$20.40 \pm$
mg /kg)	2.49 ^c	2.00°	1.43 ^c	2.28°	1.58 ^c
Elettaria (100 mg	$143.45 \pm$	$109.00 \pm$	$41.28 \pm$	$80.37 \pm$	$21.80 \pm$
/kg)	1.55 ^b	1.58^{b}	1.49^{d}	3.22 ^b	0.31 ^b
Elettaria (200 mg	100.75 \pm	$97.00 \pm$	$48.37 \pm$	$32.98 \pm$	$19.40 \pm$
/kg)	1.66 ^d	1.50 ^d	1.60 ^b	1.73 ^d	1.76 ^c

Table (8): Protective effect of *Laurus nobilis* and *Elettaria* on lipid profile in rats (mean ± SD)

Means in the same column with completely different letters are significantly different at p<0.05.

Antioxidant enzymes (GP_x, SOD, CAT, Lipid peroxidation parameter (MDA) and tumor necrosis factor $-\alpha$ (α –TNF) in liver tissue.

Table illustrated activity of liver glutathione peroxidase (GPX), superoxide dismutase (SOD) and catalase (CAT) were significantly decrease in positive control group when comparison with negative control group while increased in all treatment groups when comparison with (+ve) control and best results found in groups treated with *Laurus nobilis* (200 mg /kg) and *Elettaria* (200 mg /kg).

Table (9) also showed that positive control group recorded a significant increase in the mean value of MDA and TNF- α compared with the negative control group while all treatment groups showed significant decrease compared with the (+ve) control rats and the best results found in groups treated with *Laurus nobilis* (200 mg/kg)and *Elettaria* (200 mg/kg).

Parameter	GPx (U/mg)	SOD (U/mg)	MDA (nmol/mg)	CAT (ng/mg)	α -TNF (Pg/mg)
Groups					
(- ve) Control	$200.00 \pm$	$205.33 \pm$	$2.50 \pm$	$15.00 \pm$	30.0 ±
	2.00^{a}	2.51 ^a	0.100 ^d	1.00 ^a	2.00 ^d
(+ve) Control	$70.00 \pm$	$45.00 \pm$	$44.00 \pm$	$3.06 \pm$	150.0 ±
	2.00 ^e	1.00 ^d	1.00^{a}	1.00 ^d	2.00^a
Laurus nobilis (100	$174.00 \pm$	$170.00 \pm$	$10.86 \pm$	$6.00\pm$	53.0 ±
mg /kg)	2.00^{d}	3.00 ^c	1.00^{b}	2.00°	3.00^b
Laurus nobilis (200	$190.00 \pm$	$190.00 \pm$	6.71 ±	$10.00 \pm$	44.0 ±
mg /kg)	1.00^{b}	2.00^{b}	2.00°	2.00^{b}	2.00 ^c
Elettaria (100 mg	$180.00 \pm$	$173.00 \pm$	9.37 ±	$7.00 \pm$	50.0 ±
/kg)	2.00°	3.00 ^c	1.00^{b}	1.00 ^c	1.00^b
Elettaria (200 mg	$192.00 \pm$	$194.0 \pm$	$5.00 \pm$	$12.00 \pm$	40.0 ±
/kg)	2.00 ^b	2.00^{b}	1.00 ^c	2.00 ^b	4.00^c

Table (9): Protective effect of *Laurus nobilis* and *Elettaria* on GP_X , SOD lipids peroxidation MDA, CAT and tumor necrosis factor $-\alpha$ in liver tissue in rats (mean \pm SD)

Means in the same column with completely different letters are significantly different at p<0.05.

Histological Results:

The results obtained from histological liver sections stained with H&EX 400 are illustrated in Fig.1 Liver section show no normal histological structure of hepatic lobules in (- ve) Control group (A). However, liver from paracetamol (+ ve) control group showed congestion of central vein, Kupffer cells activation , vacuolar degeneration of hepatocytes and dilatation with congestion of hepatic sinusoids as well as focal hepatocellular necrosis associated with inflammatory cells infiltration (B),while congestion of central vein and Kupffer cells activation observed in paracetamol + *Laurus nobilis* (100 mg /kg) group (C) when compared to no histopathological changes except Kupffer cells activation in paracetamol + *Laurus nobilis* (200 mg /kg) group (D). However, exhibited Kupffer cells activation and microvesicular steatosis observed in paracetamol + *Elettaria* (100 mg /kg) group (E). No histopathological changes except Kupffer cells activation observed in *Elettaria* (200 mg /kg) group (F).

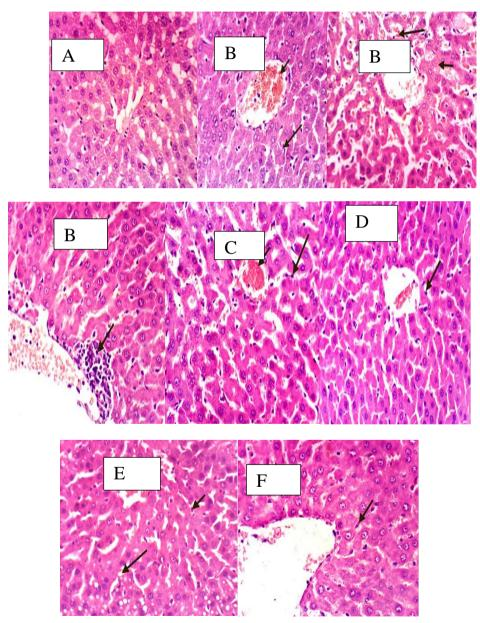

Fig. 1: Microscopic images of hematoxylin and eosin (H & E X 400) stained liver sections showing (A) Normal (-ve) Control group. (B) Paracetamol (+ve) Control group. (C) Paracetamol + *Laurus nobilis* (100 mg /kg) group.

1365

المجلد السابع - العدد السابع والثلاثون - نوفمبر 2021

(D) Paracetamol + *Laurus nobilis* (200 mg /kg) group. (E) paracetamol+*Elettaria* (100 mg /kg) group. (F) Paracetamol+*Elettaria* (200 mg /kg) group.

Discussion

Muñiz-Márquez *et al.*, (2014) who found that the HPLC analysis showed that presence of *L. nobilis* extract of four phenolic compounds, which responsible for its antioxidant activities: resorcinol, pyrogallol, gallic acid and coumaric acid. Caffeic, vain, and ferulic acids in leaves extracts *L. nobilis* reported by **Muchuweti**, *et al.*, (2007). Nihal *et al.*, (2016) told about presence of gallic acid, tannic acid, 4, 5-Dicaffeoyl quinic acid and caffeic acid in HPLC extract analyses of cardamomum. Polyphenolic are natural antioxidants, as caffeic acid and gallic acids that decrease oxidation of vital biomolecules (**Beltran-Ramirez** *et al.*, 2008).

These findings are in agreement with Kanchana and Sadiq, (2011) who concluded that the body weight gain of the group of rats treated with paracetamol is lower than the normal control group. Dwivedi et al., (2015) investigated that the bodyweight and feed consumption in the treated group with paracetamol decreased statistically significantly in comparison to normal group. Adil *et al.*, (2016) told that body weight of acetaminophene rats decreased significantly from normal rats. Al Chalabi *et al.*, (2020) who noticed that *Laurus nobilis* extract treated group achieved an amelioration in body weight gain comparison with rat suffering from diabetes. El-Segaeyn *et al.*, (2007) reported that *cardamomum* elements can improve nutrient status and appetite and enhance element metabolism in the *cardamomum* group.

In positive group, hepatic weight is increased and this effect may be caused by hepatic cell inflammatory. In the histopathetic studies of the group treated with paracetamol in the liver tissue, clearly the central vena was dilated with bleeding and the presence of inflammatory cells in hepatic cells, according to the **Dwivedi** *et al.*, (2015). Also, **Kane** *et al.*, (2016) investigated the increase in mean liver weight in all acute acetaminophen-treated groups (as percentage of body weight). In acetaminophene rats, Adil *et al.*, (2016) who told that relative liver weight was improved comparison with ordinary rats. Alam *et al.*, (2017) mentioned that a significant increase in relative liver weight of the experimental groups of animals treated with paracetamol compared with normal group.

Those findings are line with Ahmed et al., (2001) who mentioned that acetaminophen induced hepatotoxicity caused over-production of AST and ALP due to liver parenchymal injuries and increased (ALP) synthesis, which indicated that bile in response ALP cholesterol ducts affected to and increased biliary pressure. In paracetamol administered rats Ravindran et al., (2013) found that elevated serum activity of SAT and SAT caused by an increased permeability, damage and/or hepatocytes necrosis. Sanchez-Valle et al., (2012) and Al Chalabi et al., (2020) who mentioned that statistical reduction of the ALT, AST and ALP liver function in diabetic group which gives Laurus nobilis alcoholic extract compared to normal control group .The possible mechanism of the results because of the antioxidant compounds in this extract is proof of the diabetesassociated phénomene of fat oxidation and of its effect on necrosis and liver cell damage, thereby regulating the function of the liver. Prevent diabetic liver damage by improving and increasing the activity of antioxidants, leading to a reduction in hepatic lesions markers such as ALT, AST and ALP (Alam et al., 2014). Casamassima et al., (2017) who told decrease of the liver enzymes of ALT and AST was the resulted of dried leaves Laurus nobilis meals. Girish et al., (2009) who told that the cardamomum activity of the ALT, AST, and ALP enzymes has decreased significantly. This may be because the extracts protect hepatic cells and preserve their functional integrity. Darwish and Abd El Azime, (2013) found that AST, ALT, and ALP levels were reduced, indicating hepatoprotective effects by treatment with extract of *Elettaria cardamomum* seeds.

This finding are emphasized by **Elkomy** *et al.*, (2016) told that administration of paracetamol by oral caused significantly lower levels of albumin when comparison with the normal rats. **Mohammed** *et al.*, (2021) mentioned that albumin and total protein in *L. nobilis* extract group are insignificantly increased comparison to diabetic group of rat. **Aboubakr and Abdelazem**, (2016) who revealed that aqueous extract of *cardamomum* increased the lowered serum level of albumin in hepatotoxicity rats induced by gentamicin.

The results are supported by Hegde and Joshi, (2010) who indicated that the administration of acetaminophen caused hepatic abnormalities by significant increases in total bilirubin and direct bilirubin level hyperbilirubinemia caused by biliary tract obstruction and heme destruction. Ravindran et al., (2013) observed a substantial increase in serum bilirubin levels compared to all other treated groups with paracetamol intoxicated rats. Higher bilirubin levels are an indication of biliary obstruction and hemolysis a consequence of a reduced hepatocyte blood supply. Parekh and Klag, (2001) who told that L. nobilis methanol extract treatment significantly reduces increased serum liver enzymes and bilirubin levels to almost normal levels, which could be the result of membrane of plasma stabilization and preserving of functional state of liver of paracetamol toxicity. Mahmood et al., (2014) who reported that cardamomum extract has significantly decreased total bilirubin in serum towards normal which indicate that cardamomum has anti-hepatotoxic effect.

Results supported by **Rajkapoor** *et al.*, (2008) & Elkomy *et al.*, (2016) mentioned that comparison with normal control groups the oral administration of paracetamol has led to a considerable decrease in HDL-c. HDL-Cholesterol attributed to the overproduced of H2O2generated during microsomal metabolism of paracetamol generated during the cytochrome P450. Honmore *et al.*, (2015) who cleared that administration of acetaminophen increases the total serum cholesterol, LDL and triglyceride and decreases the HDL level significantly. Because the lipoprotein and cholesterol metabolism have been impaired by

acetaminophen. Casamassima et al., (2017) mentioned that significant decrease in the lipid profile of the blood and increased HDL were the result of dried L. nobilis on meal. Al Chalabi et al., (2020) who indicated that decreased cholesterol concentration, TG, LDL and VLDL in diabetic groups treated with alcoholic extract of Laurus nobilis this is may be due to flavonoids found in Laurus nobilis which participated in lipid profile management, or could relate to the role of laurel leaves in decreasing the concentration of cholesterol. Chbili et al., (2020) recommended L. nobilis tea in healthy volunteer groups to improve blood lipid profile (increased HDL level and reduced triglycerid and LDL levels) and have possible positive effects on reducing risk for coronary heart disease (Musa et al., 2011 and Titilayo et al., 2018). Shobana and Naidu, (2000) and Sadeek and Abd el-Razek, (2010) indicated that cardamomum decreased in cholesterol and triglyceride concentrations has reflected its protective hepatocellular effects because cardamomum has phenolic compounds and essential oil which reduce the hyperlipidemia. Darwish and Abd El Azime, (2013) found that serum triglyceride and cholesterol levels in the diet of rats receiving cardamomum are attributed to inhibition of hepatic -HMG CoA reductase activity. In addition to its effectiveness in reducting LDL-c susceptibility to oxidation. Aboubakr and Abdelazem, (2016) who revealed that significant improvement in HDL-c, serum levels in cardamomum aqueous extract in hepatotoxicity rats induced by gentamicin

Ravindran *et al.*, (2013) who observed that rats treated with paracetamol significant reduction in SOD activity in tissues and erythrocytes this decline could be due to inefficient ROS scavenging which could be involved in the in activation of oxidative enzymes. Sakran *et al.*, (2014) told that liver and total plasma antioxidant GPx, CAT and SOD in the Paracetamol group decreased significantly from their normal control group and the concentration of MDA increased markedly comparison with the standard control group. Honmore *et al.*,(2015) studied that acetaminophen administered significantly decreased SOD and increased MDA in hepatic tissue due to toxicity induced by the

acetaminophene, increased peroxidation of free radicals and/or decreased antioxidant protection system activity. Rathee et al., (2018) have shown that a significant increase is observed in paracetamol group comparing with standard control group in oxidative stress malondialdehyde and inflammatory mediators. Also, Mallikarjuna et al., (2008) told that reduction in catalase activity during the ingestion of paracetamol which caused by inefficient scavenging of H₂O₂. Ravindran et al., (2013) who investigated that a significant modulation of antioxidant modulation by co-administration of methanolic extract of Laurus nobilis in erythrocytes, plasma, and tissue with paracetamol to suggest an enhanced effect of Laurus nobilis on cellular antioxidant defence Elevation of antioxidant status presumably provides a protection against the peroxidation of lipids by quenching and detoxifying free radicals that almost normalize them. Yadav and Bhatnagar, (2007) reported cardamomum inhibits lipid peroxidation because it's strong reducing power and superoxide radical scavenging activity. Cardamomum has a significantly lower level of MDA in irradiated animals and increases the activity of antioxidant enzymes SOD & CAT. Nihal et al., (2016) reported that cardamomum treatment decreased liver damage and also significantly inhibited the formation of hepatic MDA as well as increased antioxidant enzyme activities in the liver such as SOD GPx and catalase CAT in the hepatic of diethylnitrosamine treated rats due to antioxidant effect of cardamomum and has inhibit of inflammatory markers.

Conclusion

Paracetamol has toxic side effects on experimental animals proved by biochemical and histological results. The results concluded that using high doses of alcoholic extracts of *Laurus nobilis* and *Elettaria cardamomum* improved liver function and hematological parameters so we recommended people to use *Laurus nobilis* and *Elettaria cardamomum* as spices or tea to benefit from their health benefits.

References

- Aboubakr, M. and Abdelazem, A. M. (2016): Hepatoprotective effect of aqueous extract of cardamomum against gentamicin induced hepatic damage in rats. *International Journal of Basic and Applied Sciences*, 5 (1): 1-4.
- Adil, M.; Kandhare, A. D.; Ghosh, P.; Venkata, S.; Raygude, S. S. and Bodhankar, S. L. (2016): Ameliorative effect of naringin in acetaminophen induced hepatic and renal toxicity in laboratory rats: role of FXR and KIM-1, Renal Failure. 38(6): 1007-1020.
- Ahmed, B.; Alam, T. and Khan, S.A. (2001): Hepatoprotective activity of Luffa echinata fruits. *J. Ethnopharmacol.* 76:187–189.
- Al Chalabi, S. M. M.; Majeed, D. M.; Jasim, A. A. and Al-Azzawi, K. S. (2020): Benefit effect of ethanolic extract of Bay leaves (*Laura nobilis*) on blood sugar level in adult diabetic rats induced by alloxan monohydrate .Ann Trop Med & Public Health; 23(S16): SP231608.
 - Alam, J.; Mujahid, M. D.; Badrudden.; Jahan,Y.;Bagga, P. and Rahman,
 A. M. (2017): Hepatoprotective potential of ethanolic extract of Aquilariaagallocha leaves against paracetamole induced hepatotoxicity in S.D. rats. *Journal of Traditional and Complementary Medicine*, 7:9-13.
- Alam, M. M.; Meerza, D. and Naseem, I. (2014): Protective effect of quercetin on hyperg-lycemia, oxidative stress and DNA damage in alloxan induced type 2 diabetic miceLife Sci., 109, 8-14.
- Allain, C. C.; Poon, L. S. and Chan, C. S. (1974): Enzymatic determination of serum total cholesterol. Clin. Chem., 20: 470-475.
- Ballabh, B.; Chaurasia, O.P.; Ahmed,Z. and Singh, S.B. (2008): Traditionalmedicinal plants of cold desert Ladakh—used against kidney andurinary disorders. *J. Ethnopharmacol*, 118(2-3): 331–339.
- Beltran-Ramirez, O.; Beltran-Ramirez, L.; Aleman-Lazarini, M; Salcido-Neyoy, S; Hernandez-Garcia, S. and Fattel-Fazenda, S. (2008): Evidence that the anticarcinogenic effect of caffeic acid phenethyl ester in the resistant hepatocyte model involves modifications of cytochrome P450.Toxicological Sciences, 10: 100-106.
- Bergmeyer, H.U., Horder, M. and Rey, J. (1986): Approved recommendation on IFCC methods for the measurement of catalytic enzymes. Part 3:

IFCC method for alanine aminotransferase. J. Clin. Chem. Clin. Biochem., 24: 481–495.

- **Busher, J.T. (1990):** Serum albumin and globulin.clinical methods: the history, physical and laboratory examinations.3rd edition. Boston. Chapter: 101.
- Carleton, H. (1979): Histological Technique. 4th Ed., London. J. Clin. Chem., (20): 470-475.
- Casamassima,D.; Palazzo,M.; Vizzarri,F.; Coppola,R.; Costagliola,C. and Corino,C.(2017): A. Di Costanzo, Dietary effect of dried bay leaves (Laurus nobilis) meal on some biochemical parameters and on plasma oxidative status in New Zealand white growing rabbit, *J. Anim. Physiol. Anim. Nutr.*, 101 (5): 175–e184.
- Cepan S.; Potter, D.; Wong, L.; Schutt ,L.; Tarrant, J.; Pang, J.; Zhang, X.; Andaya, R.; Salphati, L.; Ran, Y.; An, L.; Morgan, R. and Maher, J. (2018): Individual serum bile acid profiling in rats-aids in human risk assessment of drug-induced liver injury due to BSEP inhibition. Toxicol. Appl. Pharmacol., 338: 204–213.
- Chacko, N.; Thomas, A.; Shastry, C. S. and Shetty, P. (2012): Hepatportective activity of (*Elettaria cardamomum*) against paracetamol induced hepatotoxicity. *Int. J. Pharm &Pharm. Sci.*, 4(3): 611-613.
- Chapman, D. G.; Gastilla, R. and Campbell, T. A. (1959): Evaluation of protein in food. I. A. Method for the determination of protein efficiency ratio. *Can.J. Biochem. Physio.*, 1(37): 679- 686.
- Chary, T.M. and Sharma, H. (2004): "Practical Biochemistry for Medical and Dental Students". Jaypee Brothers Medical Publishers (P) LTD, New Delhi. 9: 984-993.
- Chbili, C.; Maoua, M.; Selmi, M.; Mrad, S.; Khairi, H.; Limem, K.; Mrizek, N.; Saguem, S. and Ben Fredj, M. (2020): Evaluation of daily Laurus nobilis tea consumption on lipid profile biomarkers in healthy volunteers, J. Am. Coll. Nutr., 39 (8):733–738.
- **Darwish, M. M. and Abd El Azime, A. Sh. (2013):** Role of Cardamonum (*Elettaria cardamonum*) in Ameliorating Radiation Induced Oxidative Stress in Rats. *Arab Journal of Nuclear Science and Applications*, 46(1): 232-239.
- Doumas, B.T.; Ferry, B. W.; Sasse, E. A. and Straum, J. V. (1973): "Clinica. Aplicada. Amposta. Spain.Clin. Chem.,

- Drupt, F. (1974):"Depression of human serum albumin." Farm. Boil., 9: 222-229.
- Dwivedi, V. K.; Mishra, J. and Shirvastava, A. (2015): Efficacy study of livartho against paracetamol induced hepatotoxicity in adult Sprague Dawely rats. J. Druge Metab. Toxicol., 5(6):175.
- Elkomy, A.; Aboubakr, M.; Soliman, A.; Abdeen, A.; Abdelkader, A.; Hekal, H. (2016): Paracetamol induced hepatic toxicity and ameliorationby cin namon in r ats. *International Journal of Pharmacology and Toxicology*, 4 (2): 187-190.
 - El-Segaeyn, O.; Ab-Allah, A. and Abu Al-Nooman, S. (2007): Experimental study of antioxidant and hepatoprotective effects of clove and cardamomum in ethanol induced hepatotoxicity. *Tanta Medical Sciences Journal*, 2 (1): 27-36.
- Friedwald, W. T.; Leve, R. I. and Fredrickson, D. S. (1972): Estimation of the concentration of low-density lipoprotein separated by three different methods. Cli. Chem., 18: 499-502.
- Girish, C.; Koner, B. C.; Jayanthi, S.; Rao, K. R.; Rajesh, B. and Pradhan, S. C. (2009): Hepatoprotective activity of picroliv, curcumin and ellagic acid compared to silymarin on paracetamol induced liver toxicity in mice. *Indian Journal of Medical Research*, (129): 569-578.
- Hammad, A.Y.; Eltegani, S. E. and Abdelgadir, W. S. (2014): Comparative *in vitro*antimicrobial activity of *(Elettaria cardamomum)* fruit and *Menthaspicata* leaves. *Eur. J. Bio. & Pharm. Sci.*, 1(3): 37-45.
- Hamza, R. Z. and Al-Harbi, M. S. (2015): Amelioration of paracetamol hepatotoxicity and oxidative stress on mice liver with silymarin and Nigella sativa extract supplements. *Asian Pac. J. Trop. Biomed.*, 5(7): 521–531.
- Hegde, K. and Joshi, A. B. (2010): Hepatoprotective and antioxidant effect of Carissa spinarum root extract against CCl4 and paracetamol-induced hepatic damage in rats. *Bangladesh. J. Pharmacol.*, 5:73–76.
- Honmore, V.; Kandhare, A.; Zanwar, A. A.; Rojatkar, S; Bodhankar, S. and Natu, A. (2015): Artemisia pallens alleviates acetaminophen induced toxicity via modulation of endogenous biomarkers. J. Pharm Biol., 53: 571–581.
- Kanchana, N. and Sadiq, M. A. (2011): Hepatoprotective effect of plumbago zeylanica on paracetamole induced liver toxicity in rats. *Int. J. Pharm. Pharm sci.*, 3(1): 151-154.

المجلد السابع - العدد السابع والثلاثون - نوفمبر 2021

- Kandasamy, C.S.; Basil, M.; Thasnim, P.S.S.; Siva, K.R.; Gopal, V. and Venkatnarayanan, R. (2010): Hepatoprotective activity of polyherbal formulation containing some indigenous medicinal plants in rats. *Res. J. Pharm. and Tech.*, 3(3): 828-831.
- Kane, A. E.; Mitchell, S. J.; Mach, J.; Huizer-Pajkos, A.; Mckenzie, C.; Jones, B.; Cogger, V.; Couteur, G. Le.; Rafael, D. and Hilmer, S.N. (2016): Acetaminophen hepatotoxicity in mice: Effect of age, frailty and exposure type. Experiments Gerontology, 73: 95-106.
- Khan, A.; Zaman, G. Anderson, R. A. (2009): Bay leaves improve glucose and lipid profile of people with type 2 diabetes. *Journal of Clinical Biochemistry and Nutrition*, 44: 52–56.
- Lakshmi, T.; Sri, R. B.; Senthilkumar ,S.; Haribalan, P.; Parameshwari, R.; Vijayaraghavan, R. and Rajeshkumar, S. (2018): Seed and bark extracts of *Acacia catechu* protects liver from acetaminophen induced hepatotoxicity by modulating oxidative stress, antioxidant enzymes and liver function enzymes in Wistarrat model. Biomed. Pharmacother. 108: 838–844.
- Lopes-Virella, M. F.; Stone, S.; Ellis, S. and Collwell, J. A. (1977): Cholesterol determination in high-density lipoprotein separated by three different methods .Clin. Chem., 23(5): 882.
- Mahmood, N.; Haleh, M.; Mohammad, P.; Mohsen, F. and Hos-sein, K. J. (2014): Pathological changes of gentamicin in liver tissue and antioxidant property of cinnamon extract on wistar rats. *Biomedical and Pharmacology Journal*, (7): 341-347.
- Mallikarjuna, K.; Sahitya, P.;Sathyavelu, K. and Rajendra ,W. (2008): Ethanol toxicity: Rehabilitation of hepatic antioxidant defense system with dietary ginger. Fitoterapia. 79:174-178.
- Mayuren, C.; Reddy, V.V.; Priya, S.V. and Devi, V. A. (2010): Protective effect of Livactine against CCl4 and paracetamol induced hepatotoxicity in adult Wistar rats. *N. Am. J. Med. Sci.*, 491-495.
- Mohammed, R. R.; Omer, A. K.; Yener, Z.; Uyar, A. and Ahmed, A. K. (2021): Biomedical effects of *Laurus nobilis L*. leaf extract on vital organs in streptozotocin-induced diabetic rats: Experimental research. Annals of Medicine and Surgery, 61:188–197.
- Muchuweti, M.; Kativu, E.; Mupure, C. H.; Chidewe, C.; Ndhlala, A. R. and Benhura, M. A. N. (2007): Phenolic composition and antioxidant properties of some spices. *American Journal Food and Technology*, 5: 414-420.

مجلة البحوث في مجالات التربية النوعية

- Muñiz-Márquez, D. B.; Rodríguez, R.; Balagurusamy, N.;Carrillo, M. L.; Belmares, R.; Contreras, J. C.; Nevárez, G.V. and Aguilar, C. N. (2014): Phenolic content and antioxidant capacity of extracts of *Laurus* nobilis L., Coriandrum sativum L. and Amaranthus hybridus L.Contenido fenólico y capacidad antioxidante de extractos de Laurus nobilis L., Coriandrum sativum L. y Amaranthus hybridus L.CyTA – Journal of Food, 12(3): 271–276.
- Musa, K.; Mahfuz, E.; Nusret, G.; Metin, S.; Musa, Y. and Mehmet, O. (2011): Bay Laurel (*Laurus nobilis L.*) in Japanese quails feeding 1. Performance and egg quality parameters. *Journal of Animal and Veterinary Advances*, 10(4): 1883-1889.
- Nihal M. Elguindy; Galila A. Yacout; Eman F. El Azab; Hala, K. and Maghraby, B. (2016): Chemoprotective Effect of *Elettaria cardamomum* against Chemically induced Hepatocellular Carcinoma in Rats by Inhibiting NF-κB, Oxidative Stress, and Activity of Ornithine Decarboxylase. *South African Journal of Botany*, 105(26): 251-259.
- Parekh, R. S. and Klag, M. J. (2001): Alcoholextract of Laururs nobilis role in the development of hypertension and end-stage renal disease. Curr Opin Nephrol Hypertens. 10:385-390.
- Rajkapoor, B.; Venugopal, Y.; Anbu, J.; Harikrisshnan, N.; Gobi-nath, M. and Ravichandran, V. (2008): Protective effect of Phyllanthuspolyphylluson acetaminophen induced hepatotoxicity in rats. *Pakistan. J. Pharm. Sci.*, 21(1): 57-62.
- Rathee, D.; Kamboj, A.; Sachdev, R. K. and Sidhu, S. (2018): Hepatoprotective effect of Aegle marmelos augmented with piperine co-administration in paracetamol model. Revista Brasileira de Farmacognosia. 28: 65–72.
- Ravindran, C. A.; Murugaiyah,V.; Kok-Khiang, P. and Xavior, R. (2013): Hepatoprotective activity of leaf of methanol extract of Laurus nobils.L against paracetamol induced hepatotoxicity in rats. *Asian J Pharm Clin Res.*, 6 (4): 153-157.
- Reeves, P. G.; Nielson, F. H. and Fahmy, J. H. (1993): Reports of the American Institute of Nutrition, adhoc Willing Committee on Reformulation of AIN 93, *Rodent diet. J. Nutri.*, 123: 1939-1951.
- Roy, S. E. (1970):"Colorimetric determination of serum alkaline phosphatase". J. *Clin. Chem.*, 16:431-432.

- Rukhkyan M, Tiratsuyan S, Zilfyan A, Vardapetyan H (2013): Wound healing activity of *Laurus nobilis* leaves extracts. Issues in theoretical and clinical medicine, 16: 20-24.
- Sadeek, E. A. and Abd El-Razek, F. H. (2010): the Chemo-Protective Effect of Turmeric, Chili, Cloves and Cardamomum on Correcting Iron Overload-Induced Liver Injury, Oxidative Stress and Serum Lipid Pro-file in Rat Models. *Journal of American Science*, (6); 702-712.
- Sakran, M.; Selim, Y. and Zidan, N. (2014): A new Isoflavonoid from Seeds of Lepidium sativum L. and Its Protective Effect on Hepatotoxicity Induced by Paracetamol in Male Rats. J. Molecules, 19: 15440-15451.
- Sanchez-Valle, V.; Chavez-Tapia, N.C.; Uribe, M. and Mendez-Sanchez, N. (2012): Role of oxidative stress and molecular changes in liver fibrosis: A review. Curr. Med. Chem., 19: 4850–4860.
- Santos, F. A. and Rao, V. S. N. (2000): Anti-inflammatory and anti- nociceptive effects of 1,8-cineole a terpenoid oxide present in many plant essential oils. Phytotherapy Research, 14: 240-244.
- Sheen, C. L.; Dillon, J. F.; Bateman, D. N.; Simpson, K. J. and MacDonald, T. M. (2002): Paracetamol-related deaths in Scotland, 1994-2000. Br. J. Clin. Pharmacol., 54:430-432.
- Shobana, S. and Naidu, K. A. (2000): Antioxidant activity of selected Indian spices. Prostaglandins LeukotEssent Fatty Acids, (62): 107-110.
- Siemionow, K.; Teul, J.; Dragowski, P.; Palka, J. and Miltyk, W. (2016): New potential biomarkers of paracetamol-induced hepatotoxicity. Adv. Med. Sci., 61:325-330.
- Singh, D.; Ram, T. C.; Astava, A. K. S. and Roy, B. K. (2013): Free radicals, antioxidants and culinary spices: inhuman health and disease response. *Int. J. Bot. &Res.*, 3(3): 1-14.
- **Snedecor, G. W. and Cochran, W. G. (1989):** Statistical Methods. 8th ed., Iowa State University Press, Ames, Iowa 50014, USA.
- Sonnenwirth, A. and Jaret, L. (1980): Grad Wholes Clinical Laboratory Methods and Diagnosis. 18 ed Mosby, London: 258-259.
- Tarola, A. M.; Velde, F.V.; Salvagni, L. and Preti, R. (2013): Determination of Phenolic Compounds in Strawberries (Fragaria ananassa Duch) by High Performance Liquid Chromatography with Diode Array Detection. Food Anal. Methods, 6:227–237

مجلة البحوث في مجالات التربية النوعية

- **Titilayo, F.; Mojisola, S. and Osheiza, H. (2018):** Fermentation Conditions and Process Optimization of Citric Acid Production by Yeasts. *International Journal of Biotechnology*, 7(1): 51-63.
- Tittarelli, R.; Pellegini, M.; Scarpellini, M. G.; Marinelli, E.; Bruti, V.; Diluca, N. M.; Busardo, F. P. and Zaami, S. (2017): Hepatotoxicity of paracetamol and related fatalities. Eur. Rev. Med. Pharm. Sci., 21(1): 95-101.
- Trinder, P. and Ann, S. (1969): Enzymatic Colorimetric test with lipid clearing factor to determine triglycerides. Clin. Biochem., 6: 24-27.
- Vardapetyan, H.; Tiratsuyan, S.; Hovhannisyan, A.; Rukhkyan, M. and Hovhannisyan, D. (2013): Phytochemical composition and biological activity of *Laurus nobilis L*. leaves collected from two regions of South Caucasus, *Journal of Experimental Biology and Agricultural Sciences*, 1:45-51.
- Winarsi, H.; Sasongko, N. D.; Purwanto, A. and Nuraeni, I. (2014): Effect of cardamomumleaves extract as antidiabetic, weight lost and hypocholesterolemia toalloxan-induced sprague dawley diabetic rats. *Int. Food. Res. J.*, 21 (6):2253-2261.
- Yadav, A. S. and Bhatnagar, D. (2007): Free radical scavenging activity, metal chelation and antioxidant power of some of the Indian spices. Biofactors, 29(2-3):147-157.

مجلة البحوث فى مجالات التربية النوعية

التأثير الوقائي المحتمل للمستخلصات الكحوليه لبعض الأعشاب على التسمم الكبدي المحدث بالباراسيتامول في فئران التجارب. أسماء محمد الجاويش ، إيمان صبحي الجيزاوي، نيفين مصطفي زعيمة قسم التغذية وعلوم الأطعمة – كلية الاقتصاد المنزلي – جامعة الأزهر – مصر

المستخلص العربى

يوجد العديد من النباتات التي يستخدمها الكثيرون من الناس كتوابل مثل اللورا و الحبهان (الهيل) ، أجريت الدراسة الحالية لمعرفة التأثير الوقائي للمستخلصات الكحوليه لكلا من ورق اللورا والحبهان بتركيزين مختلفين (100و 200 مجم / كجم من وزن الجسم) على السمية الكبدية التي يسببها الباراسيتامول (400 مجم / كجم من وزن الجسم) في فئران التجارب. تم استخدام 30 فأر تتراوح أوزانهم بين (150 ± 10 جم). وتم تقسيم الفئران إلى 6 مجموعات متساوية تركت أحد المجموعات كمجموعة ضابطه سالبه ، المجموعة (2) تم تغذيتها على الغذاء القياسي كمجموعة ضابطه موجبة ، جميع المجموعات الأخري تم تغذيتها على الغذاء القياسي بالإضافه إلى جرعات من الأعشاب عن طريق الفم كالاتي : المجموعه (3 و 4) تم إعطائهم ورق اللورا بتركيزين (100و 200 مجم / كجم من وزن الجسم) ، و المجموعة (5 و 6) تم إعطائهم الحبهان بتركيزين (100و 200 مجم / كجم من وزن الجسم) وذلك يوميا لمدة 28 يومًا ، وفي اليوم الحادي والعشرين بالإضافة لمستخلصات الأعشاب تم إعطاءالمجموعات (2 ، 3 ، 4 ، 5 ، 6)الباراسيتامول بتركيز (400 مجم / كجم من وزن الجسم) عن طريق الفم لمدة أسبوع. في نهاية فترة التجربة تم حساب التقييم البيولوجي. كما تم تقدير مستوى إنزيمات الكبد والبيليروبين والبروتينات ودهون الدم في السيرم ومضادات الأكسدة وعامل النخر في أنسجة الكبد. أظهرت النتائج أن المستخلص الكحولي لورق اللورا و الحبهان أدي إلى حدوث تحسن في التقييم البيولوجي ومستوى إنزيمات الكبد ومضادات الأكسدة مقارنة بالمجموعة الضابطة الموجبة. يمكن أن نستنتج أن تناول مستخلصات أوراق اللورا والحبهان يحميان الكبد بصوره ملحوظه من الآثار الضارة للباراسيتامول.

الكلمات المفتاحية: اللورا، الحبهان، الباراسيتامول، وظائف الكبد، الإنزيمات المضاده للأكسدة