



## Egyptian Academic Journal of Biological Sciences D. Histology & Histochemistry ISSN 2090 – 0775 http://eajbsd.journals.ekb.eg



Biological Effects of DMBA and *Lagenaria siceraria*:2: Modulatory Role of *Lagenaria siceraria* on The Ileum of Females Swiss Albino Mice Induced by The Possible carcinogenic effect of DMBA

# Abdel-Baset M. Aref <sup>1,\*</sup> Ph.D., Margit Semmler<sup>2,\*</sup>, Hoda S. Mohamadain<sup>3,\*</sup>, and Mariam M. Jad<sup>1</sup>

- 1-Cell Biology & Histochemistry Division, Zoology Department, Faculty of Science, South Valley University, Qena, 83523, Egypt.
- 2-Diabetes Research Institute, Düsseldorf University, Düsseldorf, Germany.
- 3-Parasitology, Zoology Department, Faculty of Science, South Valley University, Qena, 83523, Egypt.
- \*IACUC of SVU in Egypt.

E.Mail: aref322189@yahoo.com & abdelbasset.aref@sci.svu.edu.eg

#### **ARTICLE INFO**

Article History Received:4/8/2021 Accepted:26/9/2021

# Keywords: DMBA, Lagenaria siceraria, Albino Mice, Ileum

#### **ABSTRACT**

**Background:** Cancer is constituted as the most famous fatal disease among human-being. DMBA is a common carcinogen and immunosuppressant and experimentally used for the induction of mutations via the creation of DNA adducts.

**Aim:** Evaluation of the therapeutic effect of *Lagenaria siceraria* on 9,10 dimethyl-1, 2-benzanthracene (DMBA)-induced changes.

Materials and Methods: A total number of thirty adult female albino rats within average age 3 months classified into 3 groups as follow: Group1 is designated as control. Group 2 was subcutaneously injected with a single dose of DMBA (10 mg/ 100 g b. wt) and after 90 days, animals have received a daily injection of distilled water for 30 days. Group 3 was subcutaneously mice were injected with a single dose of DMBA and after 90 days, mice were received morning and night daily injection of *Lagenaria siceraria* (100 μg/ 100 g b.w) for 30 days. After scarifying the mice, ileum samples were taken and passed the histological examination, also Histochemical stains were done.

**Results:** From the cell biological, histochemical, and histopathological points of view, the carcinogen DMBA has a highly stimulatory effect on the cellular activities, DNA synthesis, RNA synthesis, and cell proliferative in the normal epithelial cells lining villi of the ileum of female mice, while *Lagenaria siceraria* has a highly inhibitory effect on the volume of the nuclei, DNA synthesist, and the cell proliferation of the DMBA-induced cells lining villi of the ileum of female mice.

**Conclusion:** Finally, it could be said that the carcinogen DMBA has a proliferative and/or possibly a carcinogenic effect on the ileum of female mice. Also, It could be concluded that *Lagenaria siceraria* could be offered an antiproliferative and/or possibly an anticarcinogenic effect against DMBA.

Citation: Egypt. Acad. J. Biolog. Sci. (D-Histology and histochemistry) Vol.13(2) pp87-99(2021)

DOI: 10.21608/EAJBSD.2021.198270

#### INTRODUCTION

Malignancy is one of the most frequent causes of mortalities world widely recorded in humans. World Health Organization (WHO) expected that cancer in 2030 tends to increase. Malignant neoplasm is a disease; since a crowd of cells has undergone abnormal growth sometimes termed metastasis (Samudral et al., 2015). This disease once attacks the body; it begins to grow without control (Jones and 2012). Carcinogens Johnson. accelerate cancer have many precursors (Tomasetti et al., 2017). Multiple exogenous and endogenous factors shared cancer development (Gutiérrez and Salsamendi, 2001) like nutritional habits associated with food processing, social conditions, life activity, physical agents as radiation with all types, chemical compounds, and biological agents as infected virus (Lutzwk, 2002). DMBA is a prevalent carcinogen experimentally induced mutation through the creation of DNA adducts (Chatterjee et al., 2010).

Carcinogens are compounds that can be used to induce cause cancer. Carcinogenesis is defined as multiple processes of developing cancer due to exposure to carcinogenic substances. It passed many stages including initiation, promotion, and progression. The process of carcinogenesis is dose and times of carcinogenic material-dependent (Wibowo *et al.*, 2010).

The carcinogenicity enhanced by DMBA is due to its capability to occur imbalance between cytochrome P4501A1 (CYP1A1) and quinone oxidoreductase 1 (NQO1) genes (Dias *et al.*, 1999).

DMBA is considered one of the common polycyclic aromatic hydrocarbons; known as a potent, immunosuppressant, and teratogen which is more familiar in rodents. It can exert major toxic effects as an imitation of cancer in variant tissues (Matikainen *et al.*, 2001).

In the mature organism, every cellular community has special behavior in the process of cell proliferation that causes it to divide naturally at a rate proportional to the natural rate of loss of its cells by the programmed mortality, therefore each cellular community proliferates via its special behavior under the abnormal conditions, whether experimental stress events pathological (Aref al.,2020).

Medicinal plants possess anticancer character attributed to antioxidant properties due to phenol constituents. Seriously, it exerts its anticancer effects with antioxidant activity by scavenging function (Pahari *et al.*, 2012). Moreover, are capable of modulating oxidative stress (Nasri and Rafieian-Kopaei, 2013).

Phenolic compounds provided anticancer activity through acting on cell proliferation processes via arrest of G2/M cell cycle and inhibition of topoisomerase II). Also, it has a role to control apoptosis and upset angiogenesis mechanisms (Memmott and Dennis, 2009).

Lagenaria siceraria is a large herb cultivated in many countries as Africa, Asia and recently cultivated in Egypt. This plant fruit is rich in some vitamins especially vitamin-B complex along with β-carotene and vitamin-C (Kirtikar and Basu, 2001). The fruits offered antimicrobial. cytotoxicity, anticancer, antihepatotoxicity and activities (Shiwaikar and Sreenivasan, 1996). Lagenin is an active principal substance isolated from Lagenaria siceraria possesses immune protective, antitumor, and anti-proliferative characters (Wang and Ng, 2000).

Methanolic extract of Lagenaria siceraria fruit exhibited a significant decrease in cells associated with chromosomal aberration assay. The significant antimutagenic activity of selected plants against Cyclophosphamide is attributed to antioxidant components as a poly-

phenolic compound, flavonoids, and other micronutrients (Hasmukhlal *et al.*, 2016).

The objective, the based work aimed to study the biological effects of DMBA and/or *Lagenaria siceraria* on the ileum of the female mice. Also, study the modulatory and antiproliferative, and/or antineoplastic functions of *Lagenaria siceraria* on DMBA.

## MATERIALS AND METHODS Materials:

#### 1. Animals:

Thirty adult female mice within the average age of 90±3 days and weigh of  $25 \pm 2$  gm were used. It was obtained from the Autoradiographic lab. of Cell Biology and Immunology studies, Faculty of Science, South Valley University. All animals were subjected to the same experimental conditions of temperature  $(23 \pm 2 c^{\circ})$ , an artificial light-dark cycle (12h-12h), humidity (37-40 %)., and feed supplied ad libitum. experiments The conducted in the lab. achieve stability environmental conditions, separation between treated animals and control ones, and IACUC goals.

**IACUC** approval of project number:

IACUC-SVU-EYGPT			
SVU/ F S 4/2016	0	0	2 (2)

### **Chemicals:**

- 1- DMBA (dimethyl-1, 2-benzanthracene):9,10-dimethyl-1,2-benzanthracene (DMBA) purchased from Sigma Company for Chemicals, Louis, Mo.
- 2- Lagenaria siceraria: special preparation of Lagenaria Siceraria (Aref1) was prepared via Dr. Abdelbaset Aref (Aref et al., 2018 & Aref et al., 2020 & Aref et al., 2021).

#### **Methods:**

## 1. Experimental Design:

Thirty female mice were classified into 3 groups; each one was containing 10 as following.

**Group** (1): Animals administrated a single injection of corn

oil at 0.2 ml/ 100 gm subcutaneously, and served as a control group.

Group (2): Mice subcutaneously received one dosage of DMBA at 10 mg/ 100 gm. Mice after 3 months, received daily dose orally morning and night of distilled water (0.2 ml/ 100 g b.wt.) for 30 days.

Group (3): female mice subcutaneously injected a single dose of DMBA; then after 90 days, received daily dose orally morning and night *Lagenaria siceraria* at 100 μg/ 100 g b.wt. for 30 days.

The administrations of Lagenaria siceraria were by gavage. The number of doses of it was detrained according to the animal therapeutic (Aref et al., 2021) where Lagenaria siceraria using as treatment gave good results by this dose, and according to human therapeutics based on the opinion of doctor's cancer oncology.

All animals from each group were anesthetized by Chloroform and sacrificed after the last oral dose by a day. Any clinical signs and abnormalities in animals were daily noted.

#### 2. Organ Collection:

Ileum was dissected from all groups then preserved in 10 % neutral buffered for histological examinations.

# 3. Cell Biological, Histochemical and Histopathological Examination:

Specimens from the ileum were collected and fixed in 10% formalin solution followed by dehydration in serial grades of ethyl alcohol. After samples were dehydrated, they were cleared in xylene and paraffin blocks were made. Serial sections of about 5 microns were prepared and subjected to hematoxylin and eosin (H&E) (Bancroft and Gamble, 2002). histochemical techniques: the Feulgen reaction for DNA, toluidine blue for RNA, bromophenol blue for protein, Masson's trichrome for collagen, and Schiff Periodic Acid (PAS,) polysaccharides.

Karyometric Studies: According to nuclear shape, the measurements were carried out in two ways (Lewinski, et al. (1984).

- 1. The first way concerned the oval nuclei of cells. The volume of the nucleus was obtained utilizing revolution spheroid:  $V = \pi/6 \text{ AP}^2$ .
- 2. The second way concerned the rounded nuclei of cells where the formula of the sphere was applied:  $V = \frac{4}{3} \pi r^3$ . Where: A longer diameter & P- short diameter.

#### **RESULTS**

#### Cell Biological Study:

The mean volume of the nuclei in the epithelial cells lining villi of the ileum of the female mice in the three groups C, D, and DL was  $83\pm3.7\mu$ ,

 $211\pm4.5\mu$ , and  $165\pm4.6\mu$  respectively (Table 1).

The short-term exposure time (120 days) of DMBA highly increased by 154% volume of the nuclei of the cells versus the control mice, while the treatment with *Lagenaria siceraria* decreased by 22% volume of the nuclei of the cells comparing with that of DMBA-induced mice.

From the cell biological point of view, the carcinogen DMBA has a highly stimulatory effect on the cellular activities of the epithelial cells of the ileum in the female mice, while the treatment via *Lagenaria siceraria* resistant this the carcinogenic effect of DMA.

**Table 1**: Mean volume of nuclei in the epithelial cells lining villi of the ileum of the female mice.

Ileum	Experiment		
Groups Measurements	C	D	DL
Mean volume nuclei (±S.E.) of the epithelial cells lining the villi	83±3.7μ	211±4.5μ	165±4.6μ
(S%) or (I%) of mean volume nuclei of the epithelial cells lining the villi	<b>←</b>	S=154%	I=22% S=99%

Mean volume of the nuclei in the epithelial cells lining villi in the ileum of the control female mice (**C**) and DMBA-exported-male mice for 120 days (**D**) and DMBA exported-female mice for 120 days and treated daily morning and night with *Lagenaria siceraria* in last 30 days (**DL**). The percentage of mean volume stimulation (S %) or inhibition (I %) is given. S.E.: standard error of the mean.

## Histochemical Special Staining: DNA:

Control mice showed normally stained DNA contents of the epithelial cell in the vellie of the ileum (Fig. 1 a). Group (2) showed highly stained DNA content with the deep red coloration in the cells lining the ileum of DMBA-induced female mice (Figs. 1 b & c). While group (3) showed slight stained DNA contents with faint red color in the cells of ileum villi of *Lagenaria siceraria*-treated female mice (Fig. 1 d).

The short-term exposure time of DMBA highly increased DNA content in the cells of ileum of mice versus of control animals, while, treatment with *Lagenaria siceraria* highly decreased DNA content versus DMBA-induced female mice.

From the histochemical point of view, DMBA carcinogen has a highly stimulatory effect on DNA synthesis and cell proliferation of the lining epithelial cells of the normal ileum. of female mice, while the treatment via

Lagenaria siceraria resistant this carcinogenic effect of DMBA.

#### RNA:

Usage of RNA stain exhibited normally stained RNA contents in the epithelial cells of the ileum of female control animals (Fig. 2 a). the ileum of the group (2) showed deeply stained RNA content with sharp blue coloration in epithelial cells (Figs. 2 b & c). Lagenaria siceraria group showed moderately stained RNA contents with moderate blue color in the target cells (Fig. 2 d).

120 days of exposure time of carcinogen DMBA pronounced increased RNA content in the cells of villi compared with the normal animal, while the *Lagenaria siceraria* slightly decreased RNA in the cells versus the DMBA-induced female mice.

Histochemically, the carcinogen DMBA has a stimulatory effect on RNA synthesis in the epithelial cells of the ileum.

## **Bromophenol Technique for Protein:**

The ileum of control mice showed deep protein distribution with deep blue discoloration in the epithelial cells (Fig. 3 a). DMBA induced mice showed weakly infiltrated protein content with faint stained blue color in the target cells (Figs. 3 b & c). Group 3 showed moderate protein content with moderate stained blue color (Fig. 3 d).

DMBA moderately decreased the total protein content in cells of the ileum versus the normal ileum, while *Lagenaria siceraria* slightly increased protein content versus DMBA-induced cells.

Histochemically, carcinogen DMBA has an inhibitory effect on protein synthesis.

# Masson Trichrome Stain for Collagen:

Control mice showed few collagen fibers (Fig. 4 a). Group 2 showed moderate infiltrated collagen fibers (Figs. 4 b & c). Group 3 showed few infiltrated collagen fibers (Fig. 4 d).

The carcinogen DMBA increased collagen content in the ileum of female mice versus control animals, *Lagenaria siceraria* decreased collagen content in the ileum of DMBA-induced mice.

From the histochemical point of view, the carcinogen DMBA has a stimulatory effect on normal collagen synthesis, while *Lagenaria siceraria* has an inhibitory effect on DMBA-induced collagen synthesis.

#### **PAS Technique for Polysaccharides:**

Deeply infiltrated glycogen with intense stained red color detected in control mice (Fig. 5 a). While groups 2 and 3 showed a moderate degree of glycogen distribution (Figs. 5; b & c & d).

Both DMBA and *Lagenaria* siceraria did not change the collagen content in the epithelial cells of the ileum of both normal and DMBA-induced mice respectively.

Both DMBA and *Lagenaria* siceraria do not affect both normal and DMBA-induced collagen synthesis respectively.

# Histopathological Findings by Light Microscopy:

Ileum of control showed normal intestinal structure (Fig. 6 a). Mice that received DMBA detected a high proliferation of the lining epithelial cells of the ileum (Figs. 6 b & c). Group 3 showed mild proliferation of the epithelial cells in the ileum (Fig. 6 d).

The carcinogen DMBA highly increased the normal cell proliferation of the epithelial cells in the ileum of female mice, while *Lagenaria siceraria* highly decreased the DMBA-induced cell proliferation.

From the histopathological point of view, the carcinogen DMBA has a stimulatory effect on normal cell proliferation, while *Lagenaria siceraria* treatment has an inhibitory effect on the DMBA-induced cell proliferation of the epithelial cells in the ileum of the female mice.

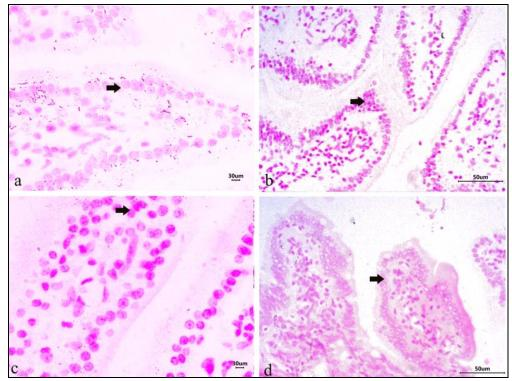

**Fig. 1** (a-d): Photomicrograph of ileum of control female mice showing normally stained DNA contents (a). Ileum of the group (2) of 9,10-dimethyl-1,2-benzanthracene (DMBA) injection for 30 days showing highly stained DNA with deeply red coloration (b & c). Ileum of the group (3) of 9,10-dimethyl-1,2-benzanthracene (DMBA) injection and *Lagenaria siceraria* for 30 days showing mild stained DNA contents with faint red color (d). (DNA stain, bar=50 μm).

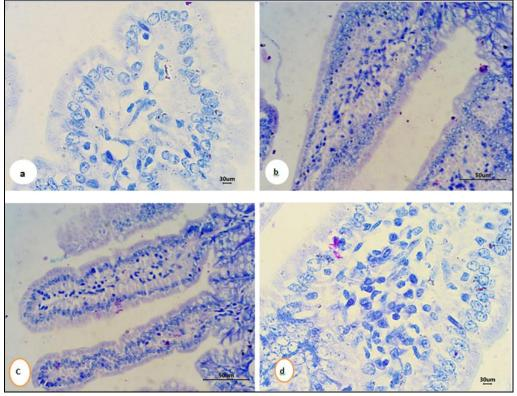

**Fig. 2 (a-d):** Ileum of control mice showing normally stained RNA contents (a). Ileum of DMBA exposed group showing deeply stained RNA with marked blue coloration (**b & c**). Ileum of DMBA and *Lagenaria siceraria* showing moderately stained RNA contents with moderate blue color (**d**). (RNA stain, bar=50 μm).

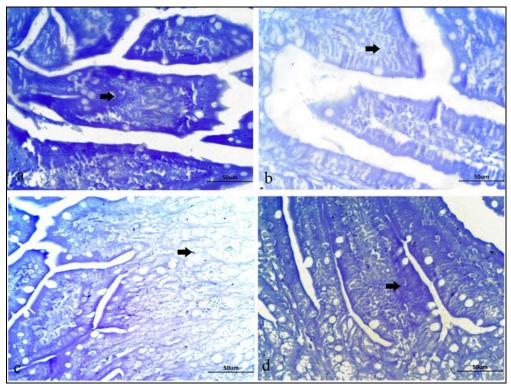

**Fig. 3(a-d):** Control female mice showing deep blue discoloration (a). Ileum of DMBA group days showing weakly infiltrated protein (b & c). Group 9,10-dimethyl-1,2-benzanthracene (DMBA) and *Lagenaria siceraria* showing moderate protein with moderate stained blue color (d). (Bromophenol technique, bar=50  $\mu$ m).

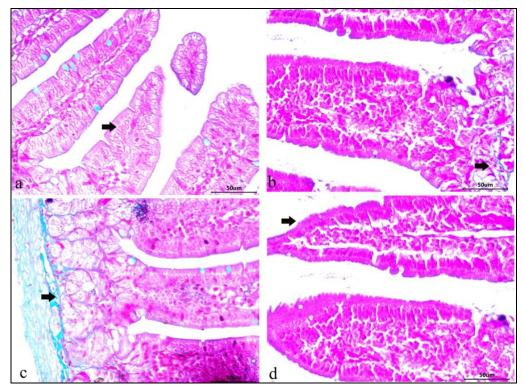

**Fig. 4 (a-d):** Ileum of control mice showing few collagen fibers (a). Ileum of 9,10-dimethyl-1,2-benzanthracene (DMBA) group showing moderate infiltrated collagen fibers (b & c). Ileum of DMBA and *Lagenaria siceraria* group showing few infiltrated collagen fibers (d). (Mallory trichrome technique, bar=50 μm).

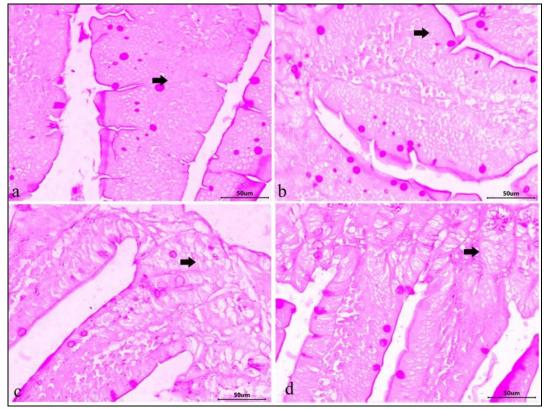

**Fig. 5(a-d):** Control female mice showing deeply infiltrated glycogen with intense stained red color (a). Group 2 (9,10-dimethyl-1,2-benzanthracene) showing moderate glycogen content (b & c). Group 3 (9,10-dimethyl-1,2-benzanthracene plus lagenaria siceraria) showing moderate glycogen content (d).(PAS, bar=50  $\mu$ m).

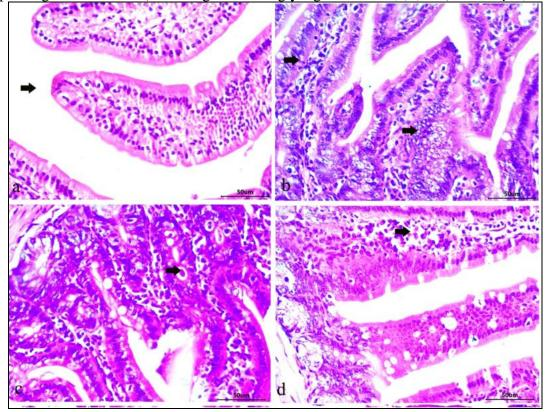

**Fig. 6 (a-d):** Ileum of control mice showing normal histological structure (a). DMBA group showing the obvious proliferative degree of malignant cells (b & c). DMBA and *Lagenaria siceraria* group showing mild proliferation of malignant cells (d). (H&E., bar=50  $\mu$ m).

#### **DISCUSSION**

The present data showed that the carcinogen DMBA highly increased the volume of the nuclei, DNA content, RNA content, and cell proliferation in the normal epithelial cells lining villi of the ileum of the female mice.

While *Lagenaria siceraria* highly decreased the volume of the nuclei, DNA content, and cell proliferation and changed the contents of RNA, protein, and collagen in the epithelial cells lining villi of the ileum of the DMBA-induced female mice.

"From a biological point of view, the chemistry of cellular structure and function is well established. Therefore, studying the chemical components in their natural locations in the cells and tissues, and tracking the changes that occur to them under abnormal conditions. whether pathological or experimental, is very important, as any change that occurs to these substances is often accompanied by some pathological manifestations" (Aref et al., 2021).

One well-established model the study tumor system for of development involves the use of a dose of 7,12dimethylbenz(a)anthracene (DMBA) to initiate carcinogenesis in many tissues and organs of mammals, example includes intestinal tumors in the Japanese house musk shrew (Tsubura et al., 1992), ileum carcinogenesis in male mice (Aref et al., 2020), mammary cancer (Nesaretnam et al., 1998), liver carcinogenesis (Nesaaretnam et al., 1998),lymphpma (Qing et al., 1997), skin tumors in mice (Satomi, 1993). Husain et al., (1991) has been reported a single dose of DMBA did not produce melanoma in mice.

Every cellular community, in the mature organism, has special behavior in the process of cell proliferation that causes it to divide naturally at a rate proportional to the natural rate of loss of its cells by the programmed mortality, therefore each cellular community proliferates via its special behavior under the abnormal conditions, whether experimental stress or pathological events (Aref *et al.*, 2020).

There is little or no published literature concerning to study of the biological effect of carcinogen DMBA or/and *Lagenaria siceraria* on the ileum of female mice, therefore may it is difficult to discuss the results of the present work with the other published works previously.

From the cell biological, histochemical, and histopathological points of view, our present results showed the carcinogen DMBA has a highly stimulatory effect on cellular activities, DNA synthesis, and cell proliferation, and a stimulatory effect on RNA synthesis and collagen synthesis, while Lagenaria siceraria has an inhibitory effect on the carcinogenic effect of DMBA in the epithelial cells lining villi of the ileum of the female mice. These present results agree with the results of Aref et al., (2020) who showed that the Carcinogen **DMBA** cellular has activities, a proliferative, and carcinogenic efficacy on the ileum of the DMBA-induced male mice. In contrast, Lagenaria siceraria has anticellular-activities, anti-proliferative, and anti-carcinogenic effects via usage, BAX, and BCL2 immune reactions could be a helpful tool in demonstrating the abnormalities such as hyperplasia /and or dysplasia, which may have occurred before the tumor development of the ileum of male mice induced by DMBA.

Cancer is a fatal disease that demonstrated higher distribution among the human population. Nowadays, there were synthetic and natural sources are used alone or in combination to manage cancer. Different allopathic medicine of natural sources is preferred mainly to control the development of cancer due to resistance. Where, herbal plants exhibited various and vital chemical

moiety involving flavonoids, terpenoids, and steroids (Gangwal, 2010).

DMBA is a procarcinogen act as an active metabolite that performs a crucial effect in the formation of malignant via covalently arise DNA adducts (Lenoir al.. et2005). Interaction between **DNA** with carcinogenic hydrocarbon materials catalyzed by the enzyme 7.12-DMBA-3,4-diol and to 7.12- DMBA-3,4-diol-1,2-epoxide by the enzyme CYP1A1 and epoxide hydrolase which will convert the compound benzo[a] pyrene into active intermediates that can bind covalently with DNA (Androutsopoulos et al., 2009).

DMBA was capable of initiation of carcinogenesis via the release of a group of pro-inflammatory cytokines such as tumor necrosis factor α (TNF- $\alpha$ ), interleukin-1 $\beta$ , 16 & 18, Such cyclooxygenase 2 (COX2). inflammation-related cvtokines potential in inflammation progression (Lofrumento et al., 2014). NF-κB phosphorylation is crucial for the release of inflammation-associated, (Yuan et al., 2014 where resultant NFκB is shared in skin damage and evident in various stages of carcinogenesis (Kim et al., 2015). subsequently induced TNF- $\alpha$ , IL-1 $\beta$ , and IL-6cytokines, that are participating in the inflammation process.

Recently, there was the direction plants as alternative for herbal medicine. It turned to its pharmacological functions comprising cytotoxic and anti-carcinogenic effects (Kundu Sen et al., 2011). Since, herbs are rich in active natural products like flavonoids, terpenoids, alkaloids, and steroids.

Lagenaria siceraria remarkably suppressed the proliferative action induced in mice by DMBA; Lagenaria siceraria possesses a multifunctional role as an antioxidant, cytoprotective, and anti-cancer. The antimutagenic agents of Lagenaria siceraria are generated from the antioxidant

So property. that, due to the genotoxicity of free radicals plays the function as stabilizers of homeostasis (Amit et al., 2012). Sharma et al., (2013) assessed the antioxidant role of methanolic extract of Lagenaria siceraria leaves (MELS). It was assured that the extract possesses variant phenols to exceed 99.09  $\pm 0.10$  µg/mg that are considered as a potential and natural level of antioxidant against reactive tissues species-mediated Traditionally, methanolic diseases. extract of Lagenaria siceraria possesses antitumor activity. Moreover, Lagenaria siceraria is known for its antimutagenic potential and supplied chemopreventive pharmacological importance. For this reason, we could encourage its usage as a functional food (Thakkar et al., 2013).

#### **Conclusion:**

From cell the biological, histochemical, and histopathological points of view, the carcinogen DMBA has a highly stimulatory effect on the cellular activities, DNA synthesis, RNA synthesis, and cell proliferative in the normal epithelial cells lining villi of the ileum of female mice, while Lagenaria siceraria has a highly inhibitory effect on the volume of the nuclei, DNA synthesist, and the cell proliferation of the DMBA-induced cells lining villi of the ileum of female mice. Finally, it could be said that the carcinogen DMBA has a proliferative and/or maybe a carcinogenic effect on the ileum of female mice. Also, It could be concluded that Lagenaria siceraria could be offered an antiproliferative anti-carcinogenic and/or an against DMBA.

#### **REFERENCES**

Amit, K, Sangh, P, Sharma, N, Jha, K. K. (2012). Phytochemical, Ethnobotanical and Pharmacological Profile of Lagenaria siceraria: A Review. *Journal of Pharmacognosy and Phytochemistry*, 1:27-35. Androutsopoulos, VP, Tsatsakis, A. M.

(2009). Spandidos, DA:

- Cytochrome P450 CYP1A1: wider roles in cancer progression and prevention, *BMC Cancer*; 9:187.
- Aref, A. B. M., Momenah, M. A., Jad, M. M., & Semmler, M. (2018). Tramadol Biological Effects: I: Effective Therapeutic Efficacy of Lagenaria siceraria Preparation (Gamal & Aref1) Melatonin and on Cell Biological, Histochemical and histopathological Changes in Ileum of Tramadol-Induced Male Mice. Egyptian Academic Journal ofBiological Sciences. *C*, Physiology and Molecular Biology, Vol. 10(2), 99-124.
- Aref, A. B. M., Momenah, M. A., Jad, M. M., Semmler, Mohamedaiin, H. S., Ahmed, A., & Mohamedien, D. (2021). Tramadol Biological Effects: Effective Therapeutic 4: Efficacy of Lagenaria siceraria Preparation (Gamal & Aref1) and Melatonin on Cell Biological, Histochemical, and Histopathological Changes in the Kidney of Tramadol-Induced Male Mice. and *Microscopy* Microanalysis, 1-13.
- Aref, A. B. M., Semmler, M., Jad, M. Mohamadain, M., (2020). DMBA and Lagenaria Siceraria Biological Effects: 1: Is it Possible for Lagenaria Siceraria to be a Treatment for The Carcinogenesis in The Ileum of DMBA-Induced Male Swiss Albino Mice. Egyptian **Journal** Academic of **Biological** Sciences, D. Histology & Histochemistry, Vol.12(2), 59-75.
- Bancroft, JD and Gamble, M. (2002). Theory and Practice of Histological Technique". (5th edition), Churchill Livingstone Edinburg London.

- Chatterjee, M, Janarthan, M. Manivannan, R. Rana, A. Chatterjee, M. (2010).Combinatorial effect of fish oil (Maxepa) and 1alpha,25dihydroxyvitamin D(3) in the chemoprevention of DMBAinduced mammary carcinogenesis in rats. Chemico-Biological Interactions, 188: 102–110.
- Dias, M, Cabrita, S, Sousa, E, Franca, B, Patricio, J, Oliveira, C. (1999). Benign and malignant mammary tumors induced by DMBA in female Wistar rats. *European Journal of Gynaecological Oncology* (EJGO), 20, 285–288.
- Gangwal, A, Parmar, SK, Gupta, GL, Rana, AC, Sheth, NR. (2008). Immunomodulatory effects of Lagenaria siceraria fruits in rats. *Pharmacognosy Magazine*, 4: 240-244.
- Gutiérrez, JB, Salsamendi, A.L. (2001).Fundamientos de ciênciatoxicológica. Diaz de Santos, Madrid, 155-177.
- Hasmukhlal, TJ, Das, SD, Amrutlal, PC, Kantilal, JG. (2016). Evaluation of antimutagenic potential of Lagenaria siceraria, Desmodium gangeticum and Leucas aspera. *PTB Reports*, 2: 56-60.
- Hussong, J. W.; Polverini, P. J.; and Solt, D. B. (1991). Resistant keratinocytes in 7,12-dimethylbenz(a)anthraceneinitiated hamster buccal pouch epithelium. *Carcinogenesis*, 12: 617-22
- Jones, S, Johnson, K. (2012). Women's awareness of cancer symptoms: a review of the literature. *Women's Health*, 8(5):579–591.
- Kim, BH, Choi, MS, Lee, HG, Lee, SH, Noh, KH, Kwon, S, Jeong, AJ, Lee, H, Yi, EH, Park, JY. (2015). Photoprotective potential of penta-O-galloyl-β-

- Dglucose by targeting NF-κB and MAPK signaling in UVB radiation-induced human dermal fibroblasts and mouseskin. *Molecular of Cells*, 38: 982-990.
- Kirtikar, KR, Basu, BD. (2001). Indian Medicinal Plants. Ed 2nd, Oriental Enterprises Dehradun, 1116-1119.
- KunduSen, S, Gupta, M, Mazumder, UK, Haldar, PK, Saha, P, Bala, A. (2011). Antitumor activity of Citrus maxima (Burm.) Merr. leaves in Ehrlich's Ascites Carcinoma cell-treated mice. *ISRN Pharmacology*, 1: 1-4.
- Lenoir, V, Canonico, MBY, Perrin, MH, Martin, A, Scholler, R et al. (2005). Preventive and curative effect of melatonin on mammary carcinogenesis induced by dimethylbenz [a]anthracene in the female Sprague–Dawley rat. *Breast Cancer Research*, 7: R470-R476.
- Lewiński, Vaughan, A., M. K., Champney, T. H., Reiter, R. J., Smith, N. K. (1984). Inhibitory action of the pineal gland on the nuclear volume of thyroid follicular cells in male (Meriones gerbils unguiculatus). **Experimental** and Clinical Endocrinology & Diabetes, 84(05), 239-244.
- Lofrumento, DD, Nicolardi, G. Cianciulli, A, De Nuccio, F, La Pesa, V, Carofiglio, V, T, Calvello, R, Dragone, MA. Panaro, (2014).Neuroprotective effects resveratrol in an MPTP mouse modelof Parkinson's-like disease: Possible role in reducing pro-SOCS-1 inflammatory responses. Innate Immune, 20: 249-260.
- Lutzwk. (2002). Differences in individual susceptibility totoxic effects of chemicals

- determine the doseresponserelationship and consequences of setting exposure stan-dards. *Toxicological Letter*, 126: 155–158.
- Matikainen, T, Perez, GI, Jurisicova, A, Pru, JK, Schlezinger, JJ, Ryu, HY, Laine, J, Sakai, T, Korsmeyer, SJ, Casper, RF, Sherr, DH, Tilly, JL. (2001). Aromatic hydrocarbon receptor-driven Bax, gene expression is required for premature ovarian failure caused by biohazardous environmental chemicals. Nature Genetics, 28: 350
- Memmott, RM, Dennis, PA. (2009). Akt-dependent and independent mechanisms of mTOR regulation in cancer. *Cell Signaling*, 2:656-664.
- Nasri, H. and Rafieian-Kopaei, M.. (2013). Tubular kidney protection by antioxidants. *Iran journal Public Health*, 42:1194-1196.
- Nesaretnam, K.; Hales, E.; Sohail, M.;
  Krausz, T.; and Darbre, P.
  (1998). 3,3,4,4Tetrachlorobiphenyl (TCB)
  can enhance DMBA-induced
  mammary carcinogenesis in
  rat. European Journal of
  Cancer, 34: 389-393
- Pahari, B, Chakraborty, S, Chaudhuri, S, Sengupta, B, Sengupta, PK. (2012). Binding and antioxidant properties of therapeutically important plant flavonoids in biomembranes: Insights from spectroscopic and quantum chemical studies. *Chemical Physiology of Lipids*, 165:488-496.
- Qing, W.; Conti, C. J.; LaBate, M.; Johnston, D.; Slaga, T. J.; and MacLeod,M.C. (1997). Induction of mammary cancer and lymphoma by multiple, low oral doses of 7,12dimethylbenz(a)anthracene in

- SENCAR mice. *Carcinogenesis*, 18 (3): 553-559
- Samudrala, PK, Augustine, BB, Kasala, ER. (2015). Evaluation antitumor activity and antioxidant status of Alternantherabrasiliana against Ehrlich ascites carcinoma in **Swiss** albino mice. Pharmacological Research, 7(1).
- Satomi, Y. (1993). Inhibitory effects of 3-methyl-3-hydroxy-chalcone on proliferation of human malignant tumor cells and on skin carcinogenesis.

  International Journal of Cancer, 55: 506-14
- Sharma, S, Upadhyay, S, Mistry, S, Shukla, K, Upadhyay, Mahajan, S. (2013).Comparative anti-bacterial activity of Lagenaria siceraria, Momordica charantia Chenopodium ambrosioides against certain human pathogens. Pharma Science Monitor (PSM),4: 3376-3390.
- Shiwaikar, A, Sreenivasan, K.K. (1996). Chemical investigation and antihepatotoxicity activity of the fruits of Lagenaria siceraria. *Indian Journal Pharmacological Science*, 58: 197-202.
- Thakkar, JH, Chirag, PA, Santani, DD, Jani GK: (2013); Evaluation of Invitro Antimutagenic Potential of Lagenaria Siceraria Using Ame's Test.

- American Journal of Cancer Biology, 1 (2): 1-5.
- Tomasetti, C, Li, L, Vogelstein, B. (2017). Stem cell divisions, somatic mutations, cancer etiology, and cancer prevention". *Science*, 355 (6331): 1330-1334.
- Tsubura, A.; Takahashi, H.; and Morii, S. (1992): DMBA-induced intestinal tumors in the Japanese house musk shrew, Suncus murinus (insectivora). *In Vivo*. 6: 255-60
- Wang, HX, Ng, TB. (2000). Lagenin, a novel ribosome inactivating protein with ribonucleatic activity from bottle gourd (Lagenaria siceraria) seeds. *Life Science*, 67: 2631-2638.
- Wibowo, AE, Sriningsih, Wuyung, PE, Ranasasmita, R. 2010.The Influence of DMBA (7,12-dimethylbenz-[a]anthracene) Regimen in The Development of Mammae Carcinogénesis on Sprague Dawley Female Rat. *Indonesian Journal of Cancer Chemoprevention*, ISSN: 2088-0197.
- Yuan, L, Wu, Y, Ren, X, Liu, Q, Wang, J, Liu, X. (2014). Isoorientin attenuates lipopolysaccharideinduced pro-inflammatory through downresponses regulation of **ROS-related** MAPK/NF-κB signaling pathway in BV-2 microglia. Molecular Cell Biochemistry, 386: 153-165.