http://bjas.journals.ekb.eg

# **Carotid Duplex Ultrasound Versus Computed Tomography Angiogram For Detecting** Cerebral Revascularization Selection Criteria In ICU Patients in The Transient and **Permanent Neurological Deficit**

M.M.Refaat<sup>1</sup>, K.S.Mesehy<sup>2</sup>, A.K.Allam<sup>3</sup> and E.S.Badr<sup>4</sup>

<sup>1</sup>Radiodiagnosis, Dept., Faculty of Medicine, Benha Univ., Benha, Egypt <sup>2</sup>Neurology, Dept., Faculty of Medicine, Benha Univ., Benha, Egypt <sup>3</sup>vascular surgery and endovascular surgery, Dept., Faculty of Medicine, Benha Univ., Benha, Egypt <sup>4</sup>Critical care, Dept., Faculty of Medicine, Benha Univ., Benha, Egypt

E-mail: emanbadr2986@gmail.com

# Abstract

Background: All medical illnesses that affect the heart, blood, or blood vessels are known as cardiovascular diseases (CVDs). If the atherosclerotic plaque develops as a reaction to physical or metabolic harm, a stroke may occur, and this can be life-altering. It is now common practise to use duplex ultrasonography (DUS) to detect carotid disease. An overall sensitivity of 97% and a specificity of 100% were established for CTA in detecting the degree of carotid obstruction. The purpose of this study is to compare the findings of carotid duplex examinations of the extracranial carotid circulation with those of CT angiography. First assault of transient and non-transient cerebral insults in patients brought to the ICU. 40 ICU patients with a transitory or persistent neurological disability owing to carotid atherosclerosis were studied in a prospective case-serious research. Analysis of each parameter was done using a statistical tool for social science data that was used to revise, code, tabulate, and introduce the data to a PC. Results There was an overall concordance of 77.5 percent (31/40) between CDUS and CTA, with CDUS underestimating the degree of stenosis in 7/40 (17.5 percent) and CTA overestimating the degree of stenosis in 2/40 (5 percent). Other criteria were not linked to concordance or disconcordance. The stenosis grades of the duplex US and CT angiograms were identical, with 100% sensitivity, 100% specificity, 100% PPV, 100% NPV, and 100% accuracy. As a result, DCUS and CTA were shown to have good agreement, whereas CDUS remains the first-line non-invasive imaging approach for the evaluation of ICA stenosis.

Key words: Stroke, cardiovascular disease, duplex ultrasound, Ct angiography.

# 1. Introduction

As a general practitioner, I often see patients with severe narrowing of the carotid arteries, which may lead to stroke and other cardiovascular problems. Nearly one-fifth of all patients who have an acute ischemic stroke have this condition. Treatment options for CAS are vastly different depending on whether it is diagnosed as a symptomatic or asymptomatic condition. It is possible that lacute neurologic ischemia or amaurosis may represent symptoms of illness. If a carotid bruit is detected or an accidental discovery on imaging is made while doing an imaging test, then CAS may be diagnosed asymptomatically [1]. It is believed that CAS is linked to the formation of atherosclerotic plaque in the internal carotid artery (ICA), which runs through the neck and skull (extracranially) (intracranial). As a chronic artery disease, atherosclerosis is caused by the buildup of cholesterol, fat and calcium deposits in the inner wall of blood vessels [2]. An embolism of atherosclerotic material that goes into the brain might cause artery blockage and lead to neurological ischemia. There are two types of acute neurological ischemia: transient ischemic attacks (TIA) and stroke. [2]The symptoms that are experienced are determined by the areas of the brain and arteries that have been damaged. CAS mainly affects the anterior circulation or the retinal artery, which is where the ischemia occurs and what causes the symptoms. A turbulent flow pattern and regions of varying shear stress along the carotid artery

walls result from the preponderance of carotid occlusive disease occurring around the carotid bifurcation. There are several ways in which fibro intimal thickening of the carotid artery proceeds to become symptomatic, and this progression may be seen in a number of ways. [5, 6] Near the middle of the plaque, rather than at the borders or shoulders, most plaque ruptures occur. Hypo echoic and homogeneic patterns on duplex ultrasonography have been linked to embolic potential and symptomatic condition. [8] Individuals who have recently encountered signs of carotid stenosis have a greater risk of stroke than patients who have never had symptoms of carotid stenosis. First-week post-event stroke risk is greatest; however, this risk diminishes with time. It's also critical to consider the sort of presentation taking place. [9] Another key risk factor to identify future stroke risk is the severity of the ipsilateral carotid stenosis, which is higher in patients who had a hemispheric stroke than in those who had a transient ischemic attack (TIA) or an ocular event (amaurosis fugax or retinal ischemia). [9] Those with significant carotid stenosis are most at risk of having a stroke. Other factors include ageing, an uneven and ulcerated plaque surface morphology, hypertension, and coronary heart disease.. With strong histological correlation, MRI may show structural correlates of plaque instability. IPH is a potential biomarker for plaque instability because of its capacity to show intraplaque bleeding. [11] More over half of individuals with symptomatic carotid stenosis (approximately 30-50 percent) have IPH; in contrast, only 20-30 percent of patients with asymptomatic carotid narrowing do. [12] Even individuals with modest carotid stenosis (50 percent according to the criteria employed in the North American Symptomatic Carotid Endarterectomy Trial (NASCET)) had an elevated risk of ipsilateral stroke in a recent meta-analysis of individual patient data.[12] ]Symptoms of carotid disease include numbness, paresthesias, slurred speech, paralysis, or monocular blindness in [12] percent of patients (amaurosis fugax). A transient ischemia attack occurs if the symptoms disappear within 24 hours and there is no long-term brain damage (TIA). The National Institutes of Health Stroke Scale may be used to classify symptoms that have persisted for more than 24 hours as those of a completed stroke. Crescendo TIAs are defined as recurrent bouts of localised neurological impairment marked by a failure to recover to baseline.[13] Stroke-in-evolution is defined as a condition in which a patient's symptoms increase and worsen over a period of hours to days. Patients with these symptoms should have a bilateral carotid duplex ultrasound performed to see whether carotid stenosis is to blame. The vast majority of individuals show no signs or symptoms of their condition. Health care clinicians use the NIH Stroke Scale (NIHSS) to measure the severity of stroke-related disability in their patients. The NIHSS consists of 11 items, each of which assigns a score ranging from 0 to 414 based on a certain skill.

CVDs often appear as diseases of the carotid arteries or peripheral vascular disease. The condition known as carotid artery stenosis (CAS) has the potential to result in a devastating stroke. Shockingly, according to the American Heart Association (AHA), stroke killed 6.5 million people worldwide in 2013. It is estimated that stroke would cost the United States an additional 129 percent of its national health expenditures by 2030. [16] A patient with a stenosis of 60% or more has a 16% chance of having a stroke over the course of five years[17]. Russia and France had the highest and lowest incidence rates, with 627 and 638 cases per 100,000 people, respectively, while the remainder of the areas had rates between 300 and 500 cases per 100,000 people. [18]. After the age of 50, males are more likely to suffer with moderate/severe CAS than women. An ultrasound examination or CTA/MRA is then recommended to establish the existence and degree of carotid stenosis in a clinical context if the physician identifies the presence of carotid bruit Hemodynamic forces have a significant role in carotid plaque development near the bifurcation. TIAs and strokes may occur if the carotid artery narrows over time or if a rapid plaque rupture causes thrombus blockage or embolization. [20]. Contrast material injections under X-ray exposure in the form of DSA or mask mode subtraction may be used to better view the cardiovascular system. Carotid artery DSA visualisation is 95% sensitive, 97%

specific, and 97% accurate compared to conventional carotid angiography [22]. The ECST criteria of 75% stenosis are nearly equivalent to the NASCET standards of 50% stenosis. For patients with severe stenosis (NASCET 70-99 percent, and ECST 80% stenosis), both investigations revealed that CEA was more effective than medicinal treatment in alleviating symptoms. The development of the cerebral hyper perfusion phenomenon (HPP) after carotid procedures may be predicted using DSA. HPP is a rare condition, but it may lead to serious health complications and even death.[24] Watershed cerebral infarction is a possible complication of HPP. DSA has a sensitivity and specificity of 75% and 100%, respectively, for predicting HPP (prolonged CCT) by measuring the time it takes to attain the maximum contrast intensity. It was in 1973 that the first effective CT scanner was released, which claimed to be 100 times more sensitive than the standard X-ray angiography. Slicebased imaging of the three-dimensional body is used in CTA, resulting in a sequence of two-dimensional slice pictures of the whole three-dimensional body. A 3D reconstruction may be created from the 2D slices for a more accurate representation. In comparison to traditional angiography, CTA requires less contrast agent and so uses less of it. A number of semi- and fully automated 3D CTA analysis tools have been created and evaluated as a result of the advancements in image processing and analysis methods [28]. Segmentation reference points and adequate contrast intensity higher and lower bounds must be identified manually in semi-automated techniques (in Hu units). The correlation coefficient (r: 0.53 to 0.82) between semi-automated CTA and DSA 31 improved by 55% after post-processing human adjustments.

Recently, a fully-automated CTA revealed a carotid artery recognition rate of 75 percent on a small dataset of 14 individuals. Automatic detection of a circular area of interest in a 200-450 Hu and 2-6 mm diameter range that correlates to the carotid artery labelling is conducted after normalising the raw slice pictures in this manner. [33] High contrast pictures of the body's interior structures may be obtained using magnetic resonance imaging (MRI), where radio frequency pulses are used to excite the proton spinning in a tissue. As a result of flow information being recorded, Magnetic resonance angiography was developed (MRA). MRA projection imaging is used to reduce the amount of static tissue in the picture while increasing the image contrast related to blood flow in the arteries. Projection pictures are created by the use of techniques such as temporal subtraction, inversion excitation, stimulation of neighbouring areas, and phase shift. [34]. More than half of the vessels in the 50-69 percent and 70-99 percent stenosis ranges were found to have an agreement rate of 57% and 77%, respectively. An index of similarity (Dice overlap) of 0.87 was attained in a recent first-of-its-kind effort to identify the lumen border using a hierarchical tree model and the deployment of k-NN supervised classifier in both normal (15) and atherosclerotic (20) participants [35]. Duplex ultrasonography (DUS) is a highly reliable, noninvasive, and cost-effective way of carotid diagnosing illness. Color-Doppler ultrasonography visualises the movement of moving components or fluid (blood) to detect speed and other flow characteristics in a way that regular B-mode (greyscale) ultrasound cannot. [36]. Ultrasound in Bmode, often known as brightness mode, provides a cross-sectional view in two dimensions. Pulse-echo principle is a term for this. When it comes to Doppler ultrasonography, there are two main types: continuous-wave Doppler (CWD) and pulsed-wave Doppler (PWD) (PWD). For a more realistic evaluation of interior anatomy, a greyscale B-mode picture and blood flow information are shown on the same screen[37]. As blood flow increases, the existence of a stenosis is visible in the grayscale pictures, and this serves as a foundation or criteria for noninvasive Doppler stenosis assessment ultrasonography, which measures the blood flow in the artery, is an essential tool in the CAS diagnostic process. There have been several studies looking at the relationship between risk factors such as age, gender, race, diabetes, pulse rate, and cigarette smoking and the development of carotid atherosclerosis. [40]. Since the IMT [41] is essential for B-mode diagnosis, a precise delineation of the wall borders is necessary. A multi-detector CTA (MDCTA) has been developed to quantify the plaque volume and its correlation with ulceration [42]. In addition to the degree of stenosis, plaque characterisation and progression are critical factors in clinical treatment choices [42]. [43]. Because of its apparent capacity to create high contrast pictures of soft tissues with high sensitivity and specificity, MRA may be superior at characterising the susceptible plaque. [44]. Researchers should consider looking at the possibility of using the link between MRI-detectable brain damage and the presence of high-grade carotid stenosis (> 50%) as a diagnostic tool for CAS [45]. Utilizing CFD, a patient-specific carotid hemodynamic may be explored using geometry from CTA and blood flow data from MRI (CFD) [46]. The administration of an ultrasonography contrast agent is contraindicated in patients who have heart failure, severe coronary disease or acute myocardial infarction, ventricular arrhythmias, or unstable breathing. With DUS, it is possible to link the strain of the plaque during the heartbeat to the measure of physical plaque instability, which is likely to be more clinically significant than stenosis level assessment. [47]. DUS in 2D relies heavily on the operator's ability to work with little planar information. Since DUS may be relied upon for an accurate CAS diagnosis, a 3D volume-based plaque measurement may prove useful. A high-repeatability volumetric picture of the luminal plaque is provided by a 3D ultrasound in 3D space[49].

An acoustic wave is generated by the thermal expansion of human tissue in the presence of

modulated electromagnetic radiation. The tissue absorbs the delivered energy according to its specific absorption characteristics. This resulted in an auditory signal as a consequence of tissue expansion as a result of heating. A transducer is used to detect these acoustic waves, and a picture is produced using a back projection technique either in time or frequency. Photoacoustic tomography (PAT), optoacoustic tomography (OAT), and thermoacoustic tomography (TAT) are all terms for this kind of imaging. Multispectral OAT with Nd:YAG laser allows visualisation of human carotid artery and jugular vein [51]. There is also an immediate inflammatory response that causes an increase in temperature at these sites of lesion, in addition to the physiological changes that occur there. As a result, the local skin temperature rises. In 57% of the instances, aberrant thermal maps were detected as a probable indicator of carotid illness during a standard IR thermography assessment. In addition, a proactive thermography test using head clamp cooling may be employed, and the test's sensitivity was increased by 83%. Patients with carotid artery stenosis are the major focus of carotid artery revascularization. The following are possible treatment options: Carotid endarterectomy, Carotid artery stenting, and best medical treatment (CAS). The following considerations are considered when deciding which treatment option is best for a patient: Factors that affect the health and well-being of a patient, as well as the resources available to CAS is linked with a higher incidence of periprocedural complications as compared to CEA in patients younger than 70 years of age. Results of the CREST (Carotid Revascularization Endarterectomy vs Stenting Trial) subanalysis[54].

The most common non-neurological side effect of carotid revascularization is myocardial infarction. Compared to CAS in recent RCTs, CEA has been linked with an increased incidence of periprocedural myocardial infarctions. [55] As a result, each patient's heart health should be assessed before a suitable carotid revascularization technique is selected. [56]. Both CEA and CAS have been linked to a higher risk of problems in patients with chronic renal disease, but nothing is known about the influence of diabetes mellitus on either procedure. [57]. Patients with clinically significant cardiac disease (congestive heart failure, abnormal stress tests, or the need for openheart surgery) and severe pulmonary disease were defined as being at high risk for carotid revascularization in the SAPPHIRE trial, which showed non inferiority of CAS in high-risk patients. [58]. When weighing the benefits of carotid artery revascularization vs the risks, it's critical to consider the patient's life expectancy. There was a substantial decrease in stroke rates in the two to three-year follow-up period of RCTs with symptomatic carotid artery stenosis. [59]

Risk of Stroke includes, Symptomatic status, Degree of stenosis, Plaque characteristics, Contralateral disease, Hostile neck, Hostile carotid, Aortic arch and When it comes to CAS, the availability of resources is critical. [60]. Increased operator and institutional experience has also been associated with lower rates of stroke/death following CAS, with operator volume of  $\geq 6$  cases per year and center experience of >150 CAS procedures associated with the best outcomes. Therefore, if CAS is considered, patients should be referred to an operator and center with endovascular expertise in this procedure [61].Reducing cardiovascular risk factors Medical management of patient with carotid stenosis is always warranted and applied to any patient with atheromatous lesions. Carotid endarterectomy consists of surgical removal of the atherosclerotic material causing stenosis at the carotid bifurcation, although only local anaesthetic offers the opportunity to directly observe and monitor the patient's neurological status throughout the procedure [62]. Carotid artery stenting is more frequently carried out under local anaesthetic. It involves passing a wire beyond the stenotic lesion and either employing an umbrella-like filter or using balloon inflation in the external/ common carotid arteries to encourage reverse flow down the internal carotid whilst the stent is placed across the stenosis and expanded to restore the normal luminal diameter [63]. More recently, a direct common carotid approach (called'TCAR' for Transcarotid Arterv Revascularization) has been shown to be safe and is likely to be employed more frequently in the future; The indications for CEA and CAS are similar: for symptomatic patients (non-disabling stroke, TIA within the last 6months, or multiple episodes of amaurosis fugax) if stenosis>50% [64]. For asymptomatic patients: tight stenosis (>60%) and a perceived high long-term risk of stroke. Choice of procedure may be influenced by anatomy prior illness or treatment or patient risk [65]. Risks from undertaking CEA include stroke, cranial nerve palsy, a moderate risk of MI and some risk of infection and bleeding. Risks from CAS include stroke, lower bleeding risk than CEA, and a smaller risk of MII [66]

# .2.Subjects and methods

This is a prospective case series study. It was conducted on 40 ICU patients of both genders who were be admitted to ICU at Benha University hospital with transient and permenant neurological deficit due to carotid atherosclerosis. Exclusion criteria: were age < 40 years old, patients known to have contrast hypersensitivity patients with renal failure, patients with previous neck surgeries, and patients with neck tumors or previous irradiation. All enrolled patients were subjected to history taking, examination, ESR, CBC, ABG, liver, kidney function, Duplex U/S, bilateral examination of CCA, ICA, ECA with vertebrobasilar arterial system. Measurement parameters were PSV and EDV. In addition, CTA was performed with toshiba multislice(16)CT. Slice thickness was 1.5mm at an increment of 1.0 mm. Area imaged was from aortic arch to pituitary gland. Non iodinated contrast media 80-100ml was injected by automated injector.

The mean age of studied cases was 63 years, ranged from 52 to 73 years. They were 26 males (65%) and 14 females (35%). The mean weight of all studied cases was 83.2 kg, ranged from 68 to 98 kg. All studied patients were subjected to carotid duplex for evaluation of extracranial carotid circulation, mean PSV was 182.3, ranged from 110 to 240, mean EVD was 90 ranged from 20 to 150, mean stenosis was 66.6, ranged from 30 to 83. Stenosis grades were stratified into mild (12.5%), moderate (50%) and severe (37.5%). All studied patients were subjected to carotid duplex for evaluation of extracranial carotid circulation, mean PSV was 182.3, ranged from 110 to 240, mean EVD was 90 ranged from 20 to 150, mean stenosis was 66.6, ranged from 30 to 83. Stenosis grades were stratified into mild (12.5%), moderate (50%) and severe (37.5%). Moreover, all studied patients were subjected to CT angiography for evaluation of extracranial carotid circulation. Mean NASCET criteria was 66.8, ranged from 30 to 85. Stenosis grades were stratified into mild (12.5%), moderate (50%) and severe (37.5%).

### 2.1Statistical Analysis

The collected data was analysed using Statistical package for Social Science The collected data was revised, coded, tabulated and introduced to a PC using Statistical package for Social Science (IBM Corp. Released 2017. IBM SPSS Statistics for Windows, Version 25.0. Armonk, NY: IBM Corp.). Data were presented and suitable analysis was done according to the type of data obtained for each parameter. Student T Test was used to assess the statistical significance of the difference between two study group means. For the comparison of more than two groups' means, one way analysis of variance (ANOVA) was used. Chi-Square test was used to examine the relationship between two qualitative variables. Correlation analysis: To assess the strength of association between two quantitative variables.. Intra class Correlation Coefficient and correlation coefficient were analyzed for agreement between methods. Bland-Altman plot: For each pair of values, limits of agreement were assessed by evaluating the mean difference (bias) and the standard deviation of the differences using the Bland-Altman plot which was used to visually assess agreement between the methods. A p value is considered significant if <0.05 at confidence interval 95%. **3.Results** 

The overall concordance between both CDUS and CTA was 77.5% (31/40), CDUS under-estimated the degree of stenosis in 7/40 (17.5%), and over-estimated the degree of stenosis in 2/40 (5%), respectively. The overall disconcordance was 9/40 (22.5%). The overall disconcordance was 9/40 (22.5%). Figure 1. Regarding the agreement between mild, moderate and severe grades of stenosis assessed by duplex and CTA, there was perfect agreement between both methods (table 1).

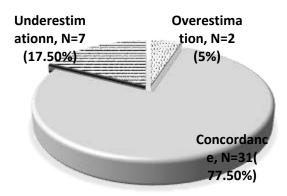

Fig. (1) Concordance among all studied cases.

Table (1) Agreement of stenosis grades of duplex US and CT angiogram.

		CT angiogram stenosis grades			
		mild	moderate	severe	
Duplex stenosis	mild	5	0	0	
grades	moderate	0	20	0	
-	severe	0	0	15	
	Sensitivity		100%		
	Specificity		100%		
	PPV		100%		
	NPV		100%		
	Accuracy		100%		

No significant association was found between concordance of duplex and CT angiogram with smoking, hypertension, DM, hyperlipidemia, CAD, COPD, ESRD and LCF, diagnosis, DCL, bulbar palsy, hypertension and hyperglycemia, PSV, EDV, stenosis and degree of stenosis. Among concordant cases, 16.1% had mild, 38.7% had moderate and 45.2% had severe stenosis. Among overestimated cases, 2 (100%) had moderate stenosis. Among underestimated cases, 85.7% had moderate and 14.3% had severe stenosis (**table 2**).

			Overestimation	Concordance	Under estimation	р	
			n=2	n=31	n=7	•	
Age (years)		mean±SD	63.5±5	63.0±4.9	63.1±8.5	0.000	
		range	60-67	52-69	53-73	0.990	
Gender	males	N (%)	1(50%)	19(61.3%)	6(85.7%)	0 459	
	females	N (%)	1(50%)	12(38.7%)	1(14.3%)	0.458	
Weight (kg)		mean±SD	82.5±9.2	83.4±8.5	82.3±9.5	0.046	
		range	76-89	69-98	68-94	0.946	
Risk factros	Smoking	N (%)	0(0%)	5(16.1%)	3(42.9%)	0.215	
	HTN	N (%)	1(50%)	14(45.2%)	1(14.3%)	0.308	
	DM	N (%)	1(50%)	8(25.8%)	3(42.9%)	0.551	
	Hyperlipidem ia	N (%)	0(0%)	4(12.9%)	0(0%)	0.525	
Comorbidities	CAD	N (%)	1(50%)	11(35.5%)	3(42.9%)	0.872	
	COPD	N (%)	0(0%)	7(22.6%)	4(57.1%)	0.121	
	ESRD	N (%)	0(0%)	6(19.4%)	0(0%)	0.359	
	LCF	N (%)	1(50%)	7(22.6%)	0(0%)	0.222	
Diagnosis	Stroke	N (%)	2(100%)	22(71%)	4(57.1%)	0.692	
C	TIA	N (%)	0(0%)	9(29%)	3(42.9%)	0.682	
cause of	DCL	N (%)	1(50%)	11(35.5%)	1(14.3%)	0.481	
admission to	Bulber palsy	N (%)	1(50%)	8(25.8%)	3(42.9%)	0.551	
ICU	Hypertension	N (%)	0(0%)	6(19.4%)	3(42.9%)	0.298	
	Hyperglycemi a	N (%)	0(0%)	6(19.4%)	0(0%)	0.359	

Table (2). Association of concordance between CDUS and CTA with studied parameters.

#### 54 Carotid Duplex Ultrasound Versus Computed Tomography Angiogram For Detecting Cerebral Revascularization

severe	2(100%) 0(0%)	12(38.7%) 14(45.2%)	6(85.7%) 1(14.3%)	9 p2=0.57 1 p3=0.02 4 0.166
	2(100%)	12(38.7%)	6(85.7%)	p2=0.57 1 p3=0.02
	2(100%)	12(38.7%)	6(85.7%)	p2=0.57 1
	2(100%)	12(38.7%)	6(85.7%)	-
	2(100%)	12(38.7%)	6(85.7%)	-
				9
				0
				p1=0.08
moderate	е			p=0.028
mild	0(0%)	5(16.1%)	0(0%)	0.436
eria range	60-67	30-82	60-85	0.001
SCET mean±SI	<b>b</b> 63.5±5.0	66.6±14.9	$68.7 \pm 7.8$	0.881
range	62-69	30-82	58-83	0.774
osis mean±SI	<b>)</b> 65.5±5	66.6±14.9	66.6±7.9	0.994
range	50-70	20-140	50-150	0.77
v mean±SI	<b>b</b> 60±14.1	93.6±41	82.9±33.5	0.447
range	140-170	110-230	140-240	0.527
mean±SI	<b>)</b> 155±21.2	185.2±39.7	177.1±34	0.527
	range W mean±SI range osis mean±SI range	range 140-170   W mean±SD 60±14.1   range 50-70   tosis mean±SD 65.5±5   range 62-69	range 140-170 110-230   w mean±SD 60±14.1 93.6±41   range 50-70 20-140   nosis mean±SD 65.5±5 66.6±14.9   range 62-69 30-82	range 140-170 110-230 140-240   w mean±SD 60±14.1 93.6±41 82.9±33.5   range 50-70 20-140 50-150   nosis mean±SD 65.5±5 66.6±14.9 66.6±7.9   range 62-69 30-82 58-83

overestimation and concordance; p2, comparison between overestimation and underestimation; p3, comparison between concordance and underestimation.

Bias of all the individual differences was calculated as a measure of variability (repeatability); from which the limits of agreement (LOA) are determined. The limits of agreement represent the range of values in which agreement between methods will lie for approximately 95% of the sample. The overall mean difference between the DUS and CTA was (-0.275) $\pm$ 0.99 and the limits of agreement were from (-2.21) to 1.66. We compared the degree of agreement with the Bland–Altman method. About 95% of the errors on measurements estimated by the

difference between the two groups lay within the limits of agreement. The distribution of the dots on the scatter diagrams shows a higher distribution of the dots on the zero line as no differences between both methods (concordance). Most of the measurements were located between the upper and the lower limits of agreement. This indicates that the results of DUS and CTA measurements were not graphically different from each other and denoting good agreement between them. Two cases of overestimation and 1 case of underestimation lie beyond LOA (**Figure 2,3**)

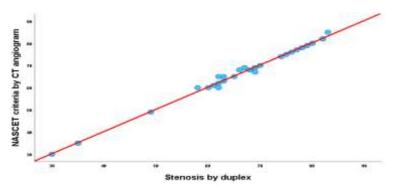

Fig. (2) Correlation between duplex US and CT angiogram results

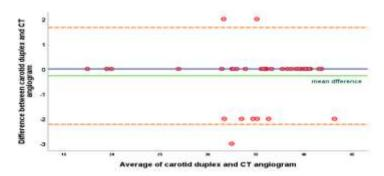

Fig. (3) Bland Altamn plot between duplex US and CT angiogram results. Green line indicate the mean of difference between both methods, Blue line indicate the zero difference between both methods, Dotted lines indicate limits of agreement (the 95% Confidence Interval).

No significant association was found regarding concordance between duplex and CT angiogram with NASCET criteria and degree of stenosis. Among concordant cases, 16.1% had mild, 38.7% had moderate and 45.2% had severe stenosis. Among overestimated cases, 2 (100%) had moderate stenosis. Among underestimated cases, 85.7% had moderate and 14.3% had severe stenosis. Moderate stenosis was significantly associated with different degrees of concordance, this was attributed to significant association of moderate stenosis with underestimation when compared to concordance. Concordance showed significant differences among mild, moderate and severe cases, this was due to significant higher association of concordance with severe than moderate. Over estimation and underestimation did not differ significantly between mild, moderate and severe cases (Table 3).

Table (3). Association of degree of stenosis with studied parametrs among all studied cases.

			mild n=5	Stenosis moderate n=20	severe n=15	р
Age (years)		mean±SD	62.6±4.2	62.8±6.1	63.5±5.3	0.906
iige (jeuis)		range	57-68	52-73	53-69	01700
Gender	males	N (%)	3(60%)	13(65%)	10(66.7%)	0.964
Stillet	females	N (%)	2(40%)	7(35%)	5(33.3%)	01701
Weight (kg)	remarcs	mean±SD	83.2±9.3	80±8	87.4±7.3	p=0.033
Weight (Kg)		range	73-98	68-94	72-97	p=0.033 p1=0.424
		Tunge	10 70	00 7 1		$p_{2}=0.311$
						p3=0.010
Risk	Smoking	N (%)	0(0%)	4(20%)	4(26.7%)	0.435
NBK	HTN	N (%)	1(20%)	9(45%)	6(40%)	0.594
	DM	1((/0)	4(80%)	5(25%)	3(20%)	p=0.032
	DM		4(00/0)	5(2570)	5(2070)	p=0.032 p1=0.022
		N (%)				$p_{1=0.022}$ $p_{2=0.015}$
						p2=0.013 p3=0.727
	Hyperlipidemia	N (%)	0(0%)	2(10%)	2(13.3%)	0.690
Comorbidities	CAD	N (%)	1(20%)	9(45%)	2(13.3%) 5(33.3%)	0.537
Comoi bluttics	COPD	N (%)	2(40%)	4(20%)	5(33.3%)	0.545
	ESRD	N (%)	1(20%)	4(20%)	1(6.7%)	0.520
	LCF	N (%)	1(20%)	3(15%)	4(26.7%)	0.694
Diagnosis	Stroke	N (%)	4(80%)	13(65%)	11(73.3%)	0.896
Diagnosis	TIA	N (%)	1(20%)	7(35%)	4(26.7%)	0.890
cause of admission	DCL	N (%)	1(20%)	9(45%)	3(20%)	0.241
to ICU	Bulber palsy	N (%)	1(20%)	6(30%)	5(33.3%)	0.241
	HTN	N (%)	1(20%)	3(15%)	5(33.3%)	0.833
			2(40%)	2(10%)	2(13.3%)	0.433
CDUS findings	Hyperglycemia	N(%)		2(10%) 167.5±19.2	2(13.3%) 222.7±9.6	
CDUS findings	PSV	mean±SD	$120\pm7.1$			p<0.001
		range	110-130	140-200	210-240	p1 < 0.001
						p2<0.001 p3<0.001
	EDV	maan	29 1 5	73.5±18.4	132.7±9.6	-
	EDV	mean±SD	28±4.5 20-30	$75.5 \pm 18.4$ 50-100	132.7±9.0 120-150	p<0.001
		range	20-30	30-100	120-130	p1<0.001
						$p^{2} < 0.001$
	atomogia in dumlor	maan   SD	36.8±7.2	65.3±3.6	78.1±3.4	p3<0.001
	stenosis in duplex	mean±SD	30.8±7.2 30-49	63.3±3.6 58-69	78.1±3.4 70-83	p<0.001
		range	50-49	38-09	70-85	p1 < 0.001
						p2<0.001
CTA findings	NASCET	maan	260,70	65 9 2 5	79 2 2 6	p3<0.001
CTA findings	NASCET criteria	mean±SD	36.8±7.2	65.8±3.5	78.3±3.6	p<0.001
		range	30-49	60-69	70-85	p1 < 0.001
						p2<0.001
Comoundaries	<b>O</b>	N. (0/)	0(00)	2(100/)	$\Omega(\Omega \alpha)$	p3<0.001
Concordance	Overestimation	N (%)	0(0%)	2(10%)	0(0%)	0.349
	Concordance	N (%)	5(100%)	12(60%)	14(93.3%)	p=0.028
						p1=0.086
						p2=0.554
						p3=0.026

Underestimationn	N (%)	0(0%)	6(30%)	1(6.7%)	0.108	
P, comparison between mild, moderate a	nd severe st	enosis; p1, compari	son betwee	n mild, modera	ate stenosis;	
p2, comparison between mild, and severe stenosis; p3, comparison between moderate and severe stenosis.						

# 4. Discussion

An initial development of localised neurologic signs in a vascular region that results in long-term neurological damage is known as a stroke. Neurologic impairment that lasts for less than 24 hours, most typically minutes, is known as a transient ischemic attack (TIA). [68]. A stroke is classified as either an ischemic (85%) or a hemorrhagic (5%). (15 percent) Carotid artery stenosis is one of the most common causes of stroke. In the over-65 demographic In proximal carotid stenosis, embolism from an unstable plaque or hypo-perfusion owing to severe stenosis with weak collaterals may cause stroke or transient ischemic attack. [70] Duplex ultrasonography (DUS) has supplanted angiography as the "Gold Standard" in the majority of diagnostic situations. [71] Detecting occlusive lesions in the carotid vessels is made easier with the use of a carotid Doppler examination. Cerebral infarction is more likely to occur in patients with severe stenosis (70%). [72] Angiography (CTA) is a more precise method of diagnosing blocked arteries than CT angiogram (CTA). Compared to invasive angiography, DUS and CTA imaging technologies provide excellent sensitivity and specificity in defining anatomy and planning revascularization [74]. CDUS has been well recognized[75] for its diagnostic accuracy in a variety of vascular diseases. CDUS is a non-invasive, bedside or outpatient imaging method that is safe and effective. [76]. In addition, it examines the state of the artery wall and offers significant information on the dynamics of blood flow through the stenosis [77] CEA [78] treatment decisions in certain facilities are primarily based on CDUS test findings. CDUS and CTA concordance was 77.5 percent overall in our research. Approximately 17.5 percent of CDUS patients were under- or over-estimated in the degree of stenosis, respectively. The total concordance was reported to be 79.1 percent, which was in accord with this. Studies on peripheral arteries [80] have shown similar results, and this study's findings support their findings. CDUS may overestimate the stenotic degree in situations of contralateral internal carotid stenosis, which may explain the overestimation. Different calf filling rates, inadequate arterial opacification distal to occlusions, and other factors may create discrepancies between CDUS and CTA. CDUS is also operator dependant and has certain limitations[82], and the blooming effect of calcium may again be misinterpreted for an occluded artery [83]. Another factor that may have contributed to the inconsistencies between the CDUS examination results and the CDUS results is potential arrhythmia. It is true that the ICA and/or CCA PSV may be considerably changed if it is assessed shortly after a premature ventricular contraction or a compensating pause is taken into

account. In our investigation, the stenosis grades of duplex US and CT angiograms were in perfect agreement, with 100% sensitivity, 100% specificity, 100% PPV, 100% NPV, and 100% accuracy in stenosis grades. Detection of iliac stenosis and obstruction was confirmed in 85 of the studies that revealed comparable outcomes. There were 16.1 percent mild, 38.7 percent moderate, and 45.2 percent severe stenosis among the concordant cases in the present series. Two (one hundred percent) of the exaggerated instances had mild stenosis. On average, 85.7% of those with moderate and 14.3% with severe stenosis were underreported. Underestimation was shown to be a major risk factor for moderate stenosis. According to the second report, [85], this was the case There was no correlation between CDUS and CTA concordance based on age, gender, weight, smoking status or any of the other risk factors examined in this study. The researchers also found that no other factors such as diagnosis, DCL and bulbar palsy, blood pressure and blood sugar levels, PSV and EDV, NASCET criteria stenosis, or the degree of stenosis could explain the discrepancy. Age and gender, smoking, hypertension, hyperlipidemia, CAD, COPD, ESRD, LCF, diagnosis, DCL, bulbar palsy, hypertension, and hyperglycemia are all associated with this condition. Others, on the other hand, discovered a considerable decline in carotid blood flow velocities with age [86]. We found that more weight was related with more severe stenosis in our study subjects. In accordance with the opinions of others[86,87]. Possibly because of the greater levels of atherosclerosis. While minor stenosis was seen in diabetes individuals in our investigation. DUS [88, 89] may not be able to see the complete length of calcified arteries, particularly in diabetics and those with chronic renal insufficiency. In instances with carotid web [88], a combination of CDUS and CTA might boost the likelihood of a correct diagnosis. PSV ratio measurements have greatly improved the quantitative accuracy for assessing the hemodynamic importance of stenosis in patients with multilayer segmental occlusions or widespread stenotic illness. There was a strong correlation between stenosis grade and PSV and EVD levels in the present study. Like many others, I believe [89] For stenosis more than 70 percent, the PSV ratio helps detect the true importance of the ultrasonography lesion when assessment is inconclusive. There are a few drawbacks to using PSV instead of PSV, such as the effect of heart activity on arterial velocity and false-negative results at the distal stenosis owing to lower preexisting proximal flow due to tandem stenoses or blockages. Additionally, the PSV ratio helps reduce the variability in ultrasound results between observers. Stenosis was assessed using both the PSV and the EVD in this research. The

inclusion of the proposed EDV threshold, according to Hersant and his colleagues[90], might have reduced the number of differences. The study's key drawback was that only a limited number of patients could be analysed. There was a selection bias due to the fact that stroke and TIA are clinical diagnoses, which can't be avoided. Further trials should be multicentric and cover a greater number of patients, according to the authors. Analysis of individuals with significant carotid calcification would also be extremely helpful in establishing the diagnostic quality of CDUS vs CTA in the most problematic instances.

#### 5. Conclusion

It could be concluded that, DCUS and CTA showed excellent agreement, while CDUS remains the first-line non-invasive imaging technique for assessment of ICA stenosis; it is subject to several limitations. CTA provides an excellent adjunctive technique in the pre-operative assessment of carotid disease and may significantly affect the decision regarding operative treatment

#### References

- EJ.Benjamin, SS.Virani, CW.Callaway. Heart disease and stroke statistics – 2018 update:A report from the American Heart Association.Circulation.vol.137(12),pp.67– 492,2018.
- [2] J.Golledge, RM.Greenhalgh, AH.Davies The symptomatic carotid plaque. Stroke.vol.31(3),pp.774–81,2000.
- [3] RL.Sacco, SE.Kasner, JP.Broderick. An updated definition of stroke for the 21st statement for healthcare century:A professionals from the American Heart Association/American Stroke Association. Stroke.vol.44(7),pp.2064–89,2013.
- [4] WD.Tao, M.Liu, M.Fisher. Posterior versus anterior circulation infarction: How different are the neurological deficits? Stroke .vol.43(8),pp.2060–65, 2012.
- [5] AM.Imparato, TS.Riles, F.Gorstein The carotid bifurcation plaque: pathologic findings associated with cerebral ischemia.vol.10(3),pp.238–245,1979.
- [6] MK.Salem, RD.Sayers, MJ.Bown.Features of unstable carotid plaque during and after the hyperacute period following.vol. 45(2),pp.114– 120,2013.
- [7] S.Carr, A.Farb, WH.Pearce, R.Virmani, JS.Yao Atherosclerotic plaque rupture in symptomatic carotid artery stenosis.vol.23(5),pp.755– 765,1996.
- [8] TJ.Tegos, P.Stavropoulos, MM.Sabetai, P.Khodabakhsh, A.Sassano, AN.Nicolaides Determinants of carotid plaque instability: echoicity versus heterogeneity. *Eur J Vasc Endovasc .vol.*22(1),pp.22–30,2001.
- [9] PM.Rothwell, M.Eliasziw, SA.Gutnikov. Endarterectomy for symptomatic carotid stenosis in relation to clinical subgroups and

timing of surgery. Lancet.vol.363,pp.915-924,2004.

- [10] PM.Rothwell, M.Eliasziw, SA.Gutnikov. Analysis of pooled data from the randomised controlled trials of endarterectomy for symptomatic carotid stenosis. Lancet.vol.361,pp.107–116,2003.
- [11] C.Yuan, WS.Kerwin, MS.Ferguson.Contrastenhanced high resolution MRI for atherosclerotic carotid artery tissue characterization. J Magn Reson Imaging.vol.15,pp.62–67,2002.
- [12] Z.Teng, U.Sadat, AJ.Brown. Plaque carotid hemorrhage in artery disease: pathogenesis. clinical and biomechanical considerations. J Biomech.vol.47,pp.847-858,2014.
- [13] JC. Gautier Stroke-in-progression. Stroke.vol.16(4),pp.729–733,1985.
- [14] A.Schindler, R.Schinner, N.Altaf. Prediction of stroke risk by detection of hemorrhage in carotid plaques: metaanalysis of individual patient data. JACC Cardiovasc Imaging.vol.13,pp.395–406,2020.
- [15] R.Bond, K.Rerkasem, PM. Rothwell Systematic review of the risks of carotid endarterectomy in relation to the clinical indication for and timing of surgery. Stroke.vol.34(9):,pp.2290–2301,2003.
- [16] EJ.Benjamin, MJ.Blaha, SE. Chiuve, M.Cushman, SR.Das, R.Deo . Heart disease and stroke statistics-2017 update: a report from the American Heart Association. Circulation.vol.135,pp. 1–458,2017.
- [17] B.Ovbiagele, LB.Goldstein, RT.Higashida, VJ.Howard, SC.Johnston, OA.Khavjou. Forecasting the future of stroke in the united states: a policy statement from the American heart association and American stroke association. Stroke.vol.44:,pp.2361–75,2013.
- [18] D.Inzitari, M.Eliasziw, P.Gates, BL.Sharpe, RKT.Chan, HE.Meldrum. The causes and risk of stroke in patients with asymptomatic internal-carotid-artery stenosis. N Engl J .vol.342,pp.1693–701,2000.
- [19] CL.Sudlow, CP.Warlow Comparable studies of the incidence of stroke and its pathological types: results from an international collaboration. Stroke.vol.28,pp.491–9,1997.
- [20] M.De Weerd, JP.Greving, B.Hedblad, MW.Lorenz, EB.Mathiesen, DH.O'Leary. Prevalence of asymptomatic carotid artery stenosis in the general population: an individual participant data meta-analysis.vol.41,pp.1294– 7,2010.
- [21] HA.Hall, HS.Bassiouny Pathophysiology of carotid atherosclerosis. In: Nicolaides A, Beach KW, Kyriacou E, Pattichis CS, editors. Ultrasound Carotid Bifurc Atheroscler. New York: Springer.vol.15,pp. 27–39,2012.

- [22] L.Hrvoje, W.Grinstaff M.X-ray computed tomography contrast agents. Chem Rev.vol.113,pp.1641–66,2012.
- [23] WR.Brody Digital subtraction angiography. IEEE Trans Nucl. vol. 29,pp.1176–80,1982.
- [24] F.Buchmann Digital subtraction angiography (DSA): new perspectives in angiography. Neurosurg Rev.vol.8,pp.35–40,1985.
- [25]C. Warlow MRC European Carotid Surgery Trial: interim results for symptomatic patients with severe (70–99%) or with mild (0–29%) carotid stenosis. Lancet.vol.337,pp.1235– 43,1991.
- [26] North American Symptomatic Carotid Endarterectomy Trial Collaborators. Beneficial effect of carotid endarterectomy in symptomatic patients with high-grade carotid stenosis. N Engl J .vol.325,pp.445–53,1991.
- [27] X. Zhang, G.Jie, X.Yao, Z.Dai, G.Xu, Y.Cai. DSA-based quantitative assessment of cerebral hypoperfusion in patients with asymmetric carotid stenosis. Mol Cell Biomech.vol.16,pp.27–39,2019.
- [28] K.Yamauchi, Y.Enomoto, K.Otani, Y.Egashira, T.Iwama Prediction of hyperperfusion phenomenon after carotid artery and carotid angioplasty stenting using quantitative DSA with cerebral circulation time imaging. J Neurointerv Surg.vol.10,pp.579-82,2018.
- [29] GN.Hounsfield Computerized transverse axial scanning (tomography): part I. Description of system. Br J Radiol. Saxena . BioMed Eng OnLine.vol.46,pp.1016–22,2019.
- [30] WA. Kalender X-ray computed tomography. Phys Med Biol.vol. 51,pp.29–43,2006.
- [31] JL.Claves, SW.Wise, KD.Hopper, D.Tully, Ten Have TR, Weaver J. Evaluation of contrast densities in the diagnosis of carotid stenosis by CT angiography. Am J Roentgenol.vol.169,pp.569–73,1997.
- [32] DS.Jodas, AS.Pereira, A.Tavares JMRS review of computational methods applied for identification and quantification of atherosclerotic plaques in images. Expert Syst Appl.vol.46,pp.1–14,2016.
- [33] Z.Zhang, MH.Berg, AEJ.Ikonen, RL.Vanninen, HI.Manninen Carotid artery stenosis: reproducibility of automated 3D CT angiography analysis method. Eur Radiol.vol.14,pp.665–72, 2004.
- [34] RA.Bucek, S.Puchner, A.Kanitsar, T.Rand, J.Lammer Automated CTA quantification of internal carotid artery stenosis: a pilot trial. J Endovasc Ther.vol.14,pp.70–6,2007.
- [35] FLC.dos Santos, A.Joutsen, M.Paci, J.Salenius, H.Eskola Automatic detection of carotid arteries in computed tomography angiography: a proof of concept protocol. Int J Cardiovasc Imaging.vol.32,pp.1299–310,2016.

- [36] F.Bozkurt, C.Kose, A.Sarı An inverse approach for automatic segmentation of carotid and vertebral arteries in CTA. Expert Syst Appl.vol.93,pp.358–75,2018.
- [37] S.Gao, R.van't Klooster, PH.Kitslaar, BF.Coolen, van den AM.Berg, LP.Smits. Learning-based automated segmentation of the carotid artery vessel wall in dual-sequence MRI using subdivision surface fitting. Med Phys.vol.44,pp.5244–59, 2017.
- [38] K.Martin Introduction to B-mode imaging. In P.Hoskins, Martin K, Thrush A, editors. Diagnostic ultrasound: physics and equipment. 2nd ed. New York: Cambridge University Press.vol.15,pp. 1–10, 2010.
- [39] G.Van Reutern, M.Goertler, NM.Bornstein, F.Perren, A.Razumovky, T.Shiogai Grading carotid stenosis using ultrasonic methods. Stroke.vol.1,pp.916–21,2012.
- [40] G.Howard, R.Sharrett, G.Heiss, GW.Evans, LE.Chambless, W.Riley. Carotid artery intimal-medial thickness distribution in general populations as evaluated by B-mode ultrasound ARIC Investigators. Stroke.vol.24,pp.1297– 304,1993.
- [41] TZ.Naqvi, M-S.Lee Carotid Intima-media thickness and plaque in cardiovascular risk assessment. JACC Cardiovasc Imaging Saxena . BioMed Eng OnLine.vol.66pp.1025–38, 2019.
- [42] RH.Selzer, HN.Hodis, FUH.Kwong, WJ.Mack, PL.Lee, C.Liu. Evaluation of computerized edge tracking for quantifying intima-media thickness of the common carotid artery from Bmode ultrasound images. Atherosclerosis.vol.111,pp.1–11,1994.
- [43] CP.Loizou.A review of ultrasound common carotid artery image and video segmentation techniques. Med Biol Eng Comput.vol.52,pp.1073–93,2014.
- [44] RM.Menchón-Lara, JL.Sancho-Gómez, A.Bueno-Crespo Early-stage atherosclerosis detection using deep learning over carotid ultrasound images. Appl Soft Comput J.vol.49,pp.616–28,2016.
- [45] T.Adla, R.Adlova Multimodality imaging of carotid stenosis. Int J Angiol.vol.24,pp.179– 84,2014.
- [46] L.Saba, R.Sanfilippo, S.Sannia, M.Anzidei, R.Montisci, G.Mallarini. Association between carotid artery plaque volume, composition, and ulceration: a retrospective assessment with MDCT. Am J Roentgenol.vol.199,pp.151–6, 2012.
- [47] A.Huibers, GJ.De Borst, S.Wan, F.Kennedy, A.Giannopoulos, FL.Moll. Non-invasive carotid artery imaging to identify the vulnerable plaque: current status and future goals. Eur J Vasc Endovasc Surg Saxena et al. BioMed Eng OnLine.vol.50,pp.563–72,2015.

- [48] J.Vymazal, E.Spuentrup, G.Cardenas-Molina, AJ.Wiethoff, MG.Hartmann, P.Caravan. Thrombus imaging with fibrin-specific gadolinium-based MR contrast agent EP-2104R: results of a phase II clinical study of feasibility. Invest Radiol.vol.44,pp.697– 704,2009.
- [49] A.Den Hartog, S.Bovens, W.Koning, J.Hendrikse, G.Pasterkamp, F.Moll. PLACD-7T study: atherosclerotic carotid plaque components correlated with cerebral damage at 7 tesla magnetic resonance imaging. Curr Cardiol Rev.vol.7,pp.28–34, 2011.
- [50] J.Liu, J.Sun, N.Balu, MS.Ferguson, J.Wang, WS.Kerwin. Semiautomatic carotid intraplaque hemorrhage volume measurement using 3D carotid MRI. J Magn Reson Imaging.vol.14,pp.1–8,2019.
- [51] AJ.DE Rotte, W.Koning, AG.Den Hartog, SM.Bovens, JJM.Zwanenburg, DWJ.Klomp. MRI detection of cerebral microinfarcts in patients with a symptomatic high-grade carotid artery stenosis. J Cereb Blood Flow Metab.vol.34,pp.1–5,2014.
- [52] JJ.Barfett, J.Fierstra, DJ.Mikulis, T.Krings Blood velocity calculated from volumetric dynamic computed tomography angiography. Invest Radiol.vol.45,pp.778–81,2010.
- [53] H.Zhou, L.Meng, W.Zhou, L.Xin, X.Xia, S.Li. Computational and experimental assessment of influences of hemodynamic shear stress on carotid plaque. Biomed Eng Online.vol.16,pp.1–11,2017.
- [54] F.Kabinejadian, F.Cui, Z.Zhang, P.Ho, HL.Leo A novel carotid covered stent design: in vitro evaluation of performance and influence on the blood flow regime at the carotid artery bifurcation. Ann Biomed .vol. 41,pp.1990– 2002,2013.
- [55] RJ.Dempsey, T.Varghese, DC.Jackson, X.Wang, NH.Meshram, CC.Mitchell. Carotid atherosclerotic plaque instability and cognition determined by ultrasound-measured plaque strain in asymptomatic patients with significant stenosis. J Neurosurg.vol.128,pp.111–9,2017.
- [56] GC.Makris, A.Lavida, M.Griffin, G.Geroulakos, AN.Nicolaides Threedimensional ultrasound imaging for the evaluation of carotid atherosclerosis. Atherosclerosis.vol.219,pp.377–83,2011.
- [57] A.Landry, JD.Spence, A.Fenster Measurement of carotid plaque volume by 3-dimensional ultrasound. Stroke.vol.35,pp.864–9,2004.
- [58] E.Regar, JA.Schaar, E.Mont, R.Virmani, PW.Serruys Optical coherence tomography. Cardiovasc Radiat .vol.4,pp.198–204,2003.
- [59] A.Graham Bell Upon the production and reproduction of sound by light. J Soc Telegr .vol.9,pp.404–26,1880.

- [60] A.Dima, V.Ntziachristos Non-invasive carotid imaging using optoacoustic tomography. Opt Express.vol.20,pp.25044,2012.
- [61] M.Naghavi, M.Madjid, K.Gul, MS.Siadaty, S.Litovsky, JT.Willerson. Thermography basket catheter: in vivo measurement of the temperature of atherosclerotic plaques for detection of vulnerable plaques. Catheter Cardiovasc Interv.vol.59,pp.52–9,2003.
- [62] W.Casscells, B.Hathorn, M.David, T.Krabach, WK.Vaughn, HA.McAllister. Thermal detection of cellular infiltrates in living atherosclerotic plaques: possible implications for plaque rupture and thrombosis. Lancet.vol.347,pp.1447–9,1996.
- [63] TD.Capistrant, RJ.Gumnit Detecting carotid occlusive disease by thermography. Stroke.vol.4,pp.57–64,1973.
- [64] PB.Morgan, JV.Smyth, AB.Tullo, N.Efron Ocular temperature in carotid artery stenosis. Optom.vol.76,pp.850–4,1999.
- [65] Carotid Stenting Trialists' Collaboration, LH.Bonati, J.Dobson, A.Algra, A.Branchereau, Chatellier, G.Fraedrich, G. WP.Mali H.Zeumer, MM.Brown, JL.Mas, Ringleb PA.Short-term outcome after stenting versus endarterectomy for symptomatic carotid stenosis:a preplanned meta-analysis of individual patient data. Lancet.vol.376,pp.1062-1073,2010.
- [66] TG.Brott, RW.Hobson 2nd, G.Howard, GS.Roubin, WM.Clark, W.Brooks, A.Mackey, MD .Hill. PP.Leimgruber, AJ.Sheffet. WS.Moore, JH.Voeks, VJ.Howard, LN.Hopkins, DE. Cutlip, DJ.Cohen, JJ.Popma, RD.Ferguson, SN.Cohen, JL.Blackshear, FL Silver JP.Mohr. BK.Lal, JF.Meschia;CREST Investigators. Stenting versus endarterectomy for treatment of carotidartery stenosis.N Eng.vol.363,pp.11–23, 2010.
- [67] DW.Taylor, HJ.Barnett, RB. Haynes, GG.Ferguson, DL.Sackett, KE.Thorpe, D.Simard, FL .Silver, V.Hachinski, GP.Clagett, R.Barnes, JD.Spence Low-dose and high-dose acetylsalicylic acid for patients undergoing carotid endarterectomy: а randomised controlled trial. ASA and Carotid Endarterectomy (ACE) Trial Collaborators. Lancet.vol.353,pp.2179-2184,1999.
- [68] MB.Malas, HD.Aridi, VS.Kashyap, GJ.Wang, RL.Motaganahalli, J.Cronenwett, J.Eldrup-Jorgensen, ML. Schermerhorn Outcomes of transcarotid revascularization with dynamic flow reversal versus carotid endarterectomy in the transcarotid revascularization surveillance project. J Vasc .vol.69,pp.95–96,2019.
- [69] European Carotid Surgery Trialists' Collaborative Group. Randomised trial of endarterectomy for recently symptomatic carotid stenosis: final results of the MRC

European Carotid Surgery Trial (ECST).Lancet.vol.351,pp.1379–1387,1998.

- [70] HJM.Barnett, DW.Taylor, RB.Haynes, DL.Sackett, GG.Peerless SJ,Ferguson, AJ.Fox, RN .Rankin, VC.Hachinski, DO.Wiebers, M.Eliasziw; North American Symptomatic Carotid Endarterectomy Trial Collaborators. Beneficial effect of carotid endarterectomy in symptomatic patients with high-grade carotid stenosis. N Engl J Med.vol.325,pp.445– 453,1991.
- [71] MR.Mayberg, SE.Wilson, F.Yatsu, DG.Weiss, L.Messina, LA.Hershey, C.Colling, J. Eskridge, D.Deykin, HR. Winn Carotid endarterectomy and prevention of cerebral ischemia in symptomatic carotid stenosis. Veterans Affairs Cooperative Studies Program 309 Trialist Group.vol.266,pp.3289–3294,1991.
- [72] P.Tadi, F.Lui Acute Stroke. [Updated 2021 Sep 29]. In: StatPearls [Internet]. Treasure Island (FL): StatPearls Publishing.vol.12,pp.144-180,2022.
- [73] KK.Panuganti, P.Tadi, F.Lui Transient Ischemic Attack. [Updated 2021 Sep 29]. In: StatPearls [Internet]. Treasure Island (FL): StatPearls Publishing.vol.40,pp.520-580,2022.
- [74] F.Zafar, W.Tariq, RF.Shoaib, A.Shah, M.Siddique, A.Zaki, S.Assad Frequency of Ischemic Stroke Subtypes Based on Toast Classification at a Tertiary Care Center in Pakistan. Asian J Neurosurg.vol.13(4),pp.984-989,2018.
- [75] JH.Park, J.Lee, SU.Kwon, H.Sung Kwon, M.Hwan Lee, DW.Kang Elevated Pulse Pressure and Recurrent Hemorrhagic Stroke Risk in Stroke With Cerebral Microbleeds or Intracerebral Hemorrhage. J Am Heart Assoc.vol.11(3),pp. 22-37,2022.
- [76] N.Timmerman, Galyfos Get al. all partners of the TAXINOMISIS Consortium. The TAXINOMISIS Project: A multidisciplinary approach for the development of a new risk stratification model for patients with asymptomatic carotid artery stenosis. Eur J Clin Invest. .vol.50(12),pp.13-411,2020.
- [77] S.Garg, SV.Kashikar, S.Phatak Colour Doppler Evaluation of Extracranial Carotid Arteries: A Clinical and Radiological Correlation. J Clin Diagn Res.vol.10(1),pp. 60-10,2016.
- [78] D.Liebeskind, and J.WardlawImaging Advances. Stroke.vol.52(4), pp.1486-1489,2021.
- [79] R.Collins, G.Cranny, J.Burch, R.Aguiar-Ibanez, D.Craig, K.Wright . A systematic review of duplex ultrasound, scanning magnetic resonance angiography and computed tomography angiography for the diagnosis and assessment of symptomatic, lower limb peripheral arterial disease. Health Technol.vol.11,pp.1-202,2007.

- [80] A.Corvino, O.Catalano, de G.Magistris, F.Corviino, F.Giurazza, N.Raffaella, G.Vallone Usefulness of doppler techniques in the of peripheral diagnosis iatrogenic pseudoaneurysms secondary to minimally invasive interventional and surgical procedures: imaging findings and diagnostic performance study. J Ultrasound.vol.17,pp.450-480,2020.
- [81] T.Wessels, JU.Harrer, S.Stetter, M.Mull, C.Klotzsch Three-dimensional assessment of extra cranial Doppler sonography in carotid artery stenosis compared with digital subtraction angiography. Stroke.vol.35(8),pp. 1847-51,2004.
- [82]CSG.Murray. T.Nahar. H. Kalashvan. H.Becher, NC. Nanda Ultrasound assessment of carotid arteries: Current concepts, methodologies, diagnostic criteria, and technological advancements. Echocardiography.vol.35(12),pp.2079-2091, 2018.
- [83] RE. Zierler Carotid duplex criteria: What have we learned in 40 years? Semin Vasc .vol.33(3-4),pp.36-46,2020.
- [84] M.Belsky, D.Gaiting, D.Goldsher, A.Hoffman, M.Daitzchman Color-coded duplex ultrasound compared to CT angiography for detection and quantification of carotid artery stenosis. Eur J UltrasoundBirenbaum D, Bancroft LW, Felsberg GJ. Imaging in acute stroke. West J Emerg .vol.12(1),pp.67-76,2011.
- [85] A.Bueno, F.Acín, C.Cañibano . Diagnostic accuracy of contrast-enhanced magnetic resonance angiography and duplex ultrasound in patients with peripheral vascular disease. Vasc Endovascular .vol.44,pp.576–585,2010.
- [86] AJ.Kallen, MA.Jhung, S.Cheng Gadoliniumcontaining magnetic resonance imaging contrast and nephrogenic systemic fibrosis: a casecontrol study. Am J Kidney Dis.vol.51(6),pp.966–975,2008.
- [87] J.Hersant, P.Ramondou, D.Douillet, S.Abrard, P .Vandeputte, FX.Lapébie, P .Abraham, S.Henni Comparison between conventional duplex ultrasonography and the dual-gate Doppler mode for hemodynamic measurements of the carotid arteries. Ultrasonography.vol.10,pp.40-495,2021.
- [88] D.Mozaffarian, EJ.Benjamin, AS.Go. American Heart Association Statistics Committee. Stroke Statistics Subcommittee. Heart Disease and Stroke Statistics-2016 Update: A Report From the American Heart Association. Circulation.vol.26;133(4),pp.38-360,2016.
- [89] HR.Tahmasebpour, AR.Buckley, PL.Cooperberg, CH.Fix Sonographic examination of the carotid arteries. Radiographics.vol.25,pp.1561–1575,2005.

- [90] O.Martinelli, A.Alunno, F.M. Drudi. Duplex ultrasound versus CT angiography for the treatment planning of lower-limb arterial disease. J Ultrasound.vol.24,pp.471–479,2021.
- [91] M.Titi, C George, D.Bhattacharya, A.Rahi, P.Woodhead, W.Stevenson, A.Pillai, and Al-H.Khaffaf. Comparison of carotid Doppler ultrasound and computerised tomographic angiography in the evaluation of carotid artery stenosis. The Surgeon.vol.5(3),pp.132-136,2007.
- [92] S .Aly, K.Sommerville, M.Adiseshiah, M.Raphael, PD.Coleridge Smith, CC.Bishop Comparison of duplex imaging and arteriography in the evaluation of lower limb arteries. Br J .vol.85(8),pp.1099–1102,1998.