Original Research

Ultrastructure Comparison of The Mouth Opening between Two Marine Fishes with Different Feeding Habits (Red Porgy and Boops Boops Fish)

Seif, M.A¹*, Alsafy, M.A.M², Elgendy, S.A.A², Elbeskawy, M³, Eldakroury, M⁴

¹ Department of Anatomy and Embryology, Faculty of Veterinary Medicine, Matrouh University, Matrouh, Egypt; ² Department of Anatomy and Embryology, Faculty of Veterinary Medicine, Alexandria University, Alexandria, Egypt; ³ Department, of Animal Medicine, Faculty of Veterinary Medicine, Matrouh University, Matrouh, Egypt; ⁴ Department of Pharmacology, Faculty of Veterinary Medicine, Matrouh University, Matrouh, Egypt.

Correspondence*

Manal Amir Seif, Department of Anatomy and Embryology Faculty of Veterinary Medicine, Matrouh University, Matrouh, Egypt.

Email: manalamirseif@gmail.com

Received: 30/10/2021 Accepted: 6/12/2021

ABSTRACT

INTRODUCTION

Fishes are divided into 3 species according to its main type of food eaten, Herbivores fish which depends on plant food, Carnivores one that depends on animal material food and the last one Omnivore eating fish which eat both plant and animal related food (Evans and Claiborne, 2006). The mechanism of fish feeding and this point become significant to show the alimental relation inside the watery system and give full picture on the community of fishes (Beukers-Stewart & Jones, 2004 and Matich et al., 2011). There are a great difference in both of morphological and histological description of the lips and even in buccopharyngeal cavity of fishes that may returns to their difference in feeding habit, processed food, body format and over these the various environmental conditions they live in (Bone & Moore, 2008 and Khalaf -Allah, 2009). Aristizaba and Suarez (2006) reported that the Red porgy is play an important

The present investigation aimed to of describe two types of marine fish different eating behavior (Carnivorous and omnivorous). The samples were collected from two different places, the Red porgy fishes were collected from the Red Sea while the Boops boops fishes were collected from the Mediterranean Sea. The total length of the Red porgy was fishes 20:23 while boops fishes cm in Boops were gross and 17:18 cm. The morphology scanning electron (SEM) explored the microscopy following. The mouth of the Red porgy fish was and broad, very large in size, very wide half circle shaped with a very prominent and strong Boops boops was very thin. By premaxila while SEM, the Red upper lip was surrounded porgy by different size teeth, it showed very striated and corrugated surface with different lines in its surface while the lower lip appeared with a cilia- like structure with different tall length and its apex somewhat thinner than its base. Boops boops fish upper lip appeared as a thick round with multiple prominent structure bumps which look-like small bushes gets out along the surface while its lower lip appeared very close to the teeth, it narrow anteriorly and increased in width posteriorly.

Keywords: Red porgy, Boobs boops, mouth opening, gross morphology, scanning electron microscopy.

species of the commercially role in fish Libyan Mediterranean Sea coast and it considered as a carnivorous fish type. The lips of fish species had different to correlated with the frequent functions as; picking, catching, food particles, deglutition, and pre-digestive mechanism of the different food particles inside the oral cavity (Elsheikh et al., 2012, El-Gendy et al., 2016, Alsafy et al., 2021.) The upper lip had of a median labial fissure or elongated ridge-like structure (Yashpal et al. 2006). Santos et al (2015) in Trachelyopterus striatulus fish describe that, the oral cavity is surrounded anteriorly by the upper and lower lips. With terminal mouth, the lips are thin, the upper lip appear to be attached with maxilla and pre-maxilla and the lower one attached to the mandible otherwise, Parenti (2019) said that the mouth of sparidae fish always small, horizontal or oblique. The present work was designed to give a detailed gross morphological and ultrastructural study to the floor of the mouth opening of the red porgy and Boobs boops fishes.

16

MATERIALS AND METHODS

Samples The samples collected from two different places a Red porgy fish from Red Sea and Boobs boops fish from Mediterranean Sea, they are collected in spring season. A total of 10 fishes were used in our study at total length of 20:23 cm in Red porgy fish and 17:18 cm in Boobs boops fish, firstly wash the oropharyngeal cavities by normal saline then preserved at formalin 10%. Then those were preserved at formalin 10%. These collected fishes must be free from any oral injuries or any abnormalities, especially in the oropharyngeal cavity. Gross Anatomy The gross morphological examination was performed on a three fishes of about 20:23 cm total length in Red porgy fish and about three fishes of 17:18 cm total length of Boobs boops fish. The full gross morphological picture to the mouth of both examined species was photographed by a digital camera. Scanning Electron Microscopy The specimens of the mouth cavity were extracted from a number of two studied fishes of Red porgy and another two fishes of Boobs boops. The specimens were then fixed in fixation buffered solution (2% formaldehyde, 1.25% glutaraldehyde in 0.1M sodium cacodylate buffer, pH 7.2) at 48C. Once fixed, the samples were washed in 0.1M sodium cacodylate containing 5% sucrose, processed through tannic acid, and finally dehydrated in increasing concentrations of ethanol (15 min each in 50, 70, 80, 90, 95, and 100% ethanol). The samples were then at critical point dried in carbon dioxide, attached to stubs with colloidal carbon, and coated with gold palladium in a sputtering device. Specimens were examined and photographed with a JEOL JSM 5300 scanning electron microscope operating at 15 kV (Faculty of Science, Alexandria University).

RESULTS

Red porgy (pagrus pagrus) lineaus 1857.

Gross anatomy

In our work the mouth of the Red porgy fish is somewhat very large in size, very wide half broad, shaped and surrounded and circle dorsally by both of upper lip and its related upper jaws where, ventrally surrounded by the the opposite lower lip and (Fig.1/A). lower iaw Mouth opening high was 2.2cm and mouthat opening width the angle point was 1.1cm. prominent premaxila Verv and strong appeared by the naked eye and it forms the upper lip of the fish which appears well, it related ventrally with the dentary that resemble the lower lip by specific connection part, that present in а both right and left side of the mouth which look like and joint also, they form the oral the commissure in the Pagrus Pagrus fish (Fig.1/A).

The both lips appeared very strong and the upper one appeared as a very wide, strong, large cartilage surrounds all the upper part of the mouth till its point of connection with the opposite lower one. (Table 1)

SEM

SEM On examination mouth of the the fish surrounded the red porgy by ridged, semilunar upper lip (Fig.2/A) that surrounds the different size upper teeth, it shows very striated corrugated surface with different lines in its and where, surface the lower lip (Fig.3/A) appears with а cilialike structure with different tall length and its apex somewhat thinner than its base.

BOOPS BOOPS (BOGUE) (Linnaeus, 1758)

Gross anatomy

In our investigation, we found that, appears to Boops boops fish have a somewhat small, oblique mouth opening in compare with previous type of examined fish the mouth 1.1cm opening high and mouth opening was width at the angle point was 0.6cm .The two lips are attached together on both lateral side of mouth angle or it called mouth the mouth at its (Fig.1/B) the lips here appears commissure well but it seems to be less in strength than that in wide with Red porgy fish not very relatively small mouth opening in compare with Red porgy mouth opening.

In the same time the lips appears as a very thin, weak sheath and thus come in contrast to that present in Red porgy (Fig.4 and Table 1).

SEM

The upper lip (Fig.2/B) appears as a thick round structure with multiple prominent bumps which look-like small bushes gets out along the dorsal surface lower lip which (Fig.3/B) appears well it very close to the lower teeth surrounding them, take the shape of the relating jaw, get narrow anteriorly and increase in width posteriorly toward the esophagus, the lower lip gets striated in several irregular layers arranged behind each other.

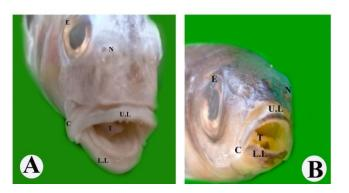

Figure (1): Gross morphological image of the mouth of two different marine fish type.

(A): opened mouth of Red porgy fish: Lower lip (L.L), Connection part (C), Upper lip (U.L), Tongue (T), Nostrils (N), Eye (E).
(B): opened mouth of Boops boops fish: Lower

lip (L.L), Connection part (C), Upper lip (U.L), Tongue (T), Nostril (N), Eye (E).

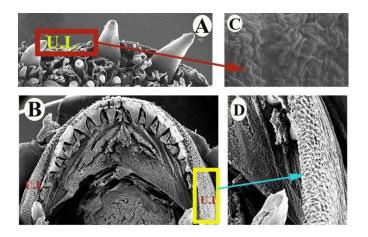

Figure (2) SEM (A): Red porgy upper lips. (C): show corrugated much-striated surface. (B): Boops boops fish shows the upper lip.

(D): the prominent like pumps in the (U.L).

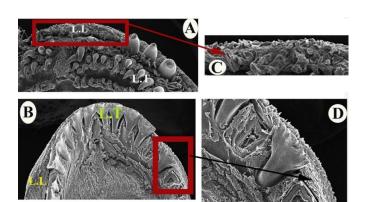

Figure (3) SEM (A): Red porgy fish lower lips.

(C): shows a cilia- like structure adjacent to each other in its whole surface with different tall length.

(B): Boops boops fish shows the lower lip.

(D): shows much-striated rows of lower lips.

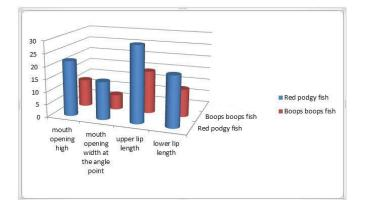

Fig.4. some measurements related to mouth opening and lips by mm.

Table(1)somemeasurementsrelatedtomouth opening and lips by mm

Items	Red podgy fish	Boops boops fish
mouth opening high	22	11
mouth opening width	15	6
at the angle point		
upper lip length	30	17
between the two		
commissure point		
lower lip length	20	11
between the two		
commissure point		
Width of the lower lip	0.498	0.190
at anterior part of		
mouth		
Width of the lower lip	1.200	0.650
at lateral part of		
mouth		
Width of the upper	0.505	0.190
lip at anterior part of		
mouth		
Width of the upper	1.240	0.700
lip at lateral part of		
mouth		

DISCUSSION

Red porgy (pagrus pagrus) lineaus 1857. Our study revealed that, the Red porgy fish is a bony fish which belong to Sparidae family and depends on its nutrition on the crustacean and other surrounding fish so, we can say that it considered a carnivorous fish type, similar observations obtained by Menezes and Figueiredo (1980), Manooch (1976) and Divanach et al. (1993), Aristizaba and Suarez (The mouth opening of the Red porgy fish is 2006). somewhat large in size and supported by the presence of both upper and lower lip, moreover the maxillae is seem to be longer than the opposite mandible, this finding is agree with that obtained by Hassan (2013) in brown-spotted grouper fish and Elgendy et al. (2016) in gilthead sea bream (Sparus aurata) fish. The mouth here is protrusible in which premaxilla and dentary parts can be extended anteriorly freely, that is thought to be an important mechanism in fish life as it thought that it acts as a help factor in picking their prey. BOOPS BOOPS (BOGUE) (Linnaeus, 1758) Boops boops fish in our recorded data appears that, it has a relatively small mouth with oblique direction, the mouth not free, but it attached in both upper and lower part, the upper part of the mouth is attached to the relating upper lip, where the other opposing lower part is attached to the lower jaw, in the same time both of jaws related to upper and lower lips, the upper lip called the premaxillae and the lower one called the denteries. Both jaws are connected to each other at the mouth angle. These results come in the same line with that recorded by Santos et al. (2015) In Trachelyopterus striatulus fish. In our work on Bogue fish, we found that, the upper jaw is seemed to be longer that its opposing, related lower one. In addition, the upper jaw is relating anteriorly with the upper lips, the premaxillae. Thise agree with that reported by Parenti (2019) in Sparidae fish.

CONFLICT OF INTEREST

The authors declare no conflicts of interest related to this report.

REFERENCES

- Adel A. Hassan (2013) Anatomy and Histology of the digestive system of the carnivorous fish, the brown spotted grouper, Epinephelus chlorostigma (Pisces; Serranidae) from the Red Sea Life Sci. J. (2013). 10(2):2149-2164] (ISSN: 1097-8135).
- Alsafy, M., Madkour, N. F., El-Bakary, R., Karkoura, A., El-Gendy, S., & Abumandour, M. M. Ultrastructural comparison between the oral cavity floor of the juvenile and adult Epinephelus aeneus: New vision of aging development and its carnivorous adaptation. *Microscopy Research and Technique*.
- Aristizaba, O. and Suarez, J. (2006) Efficiency of cofeeding red porgy (Pagrus pagrus L. 1758) larvae with live and compound diet. Revista de biología marina oceanografía; 41 (2): 203 – 208.
- Ashpal m, kumari u, mittal s & kumar mittal A (2006) Surface architecture of the mouth cavity of a carnivorous fish Rita rita (Hamilton, 1822)(Siluriformes, Bagridae) Belgian Journal of Zoology 136, 155.
- Beukers-Stewart, B. D. and Jones, G. P. (2004) The influence of prey abundance on the feeding ecology of two piscivorous species of coral reef fish. J. Exp. Mar. Biol. Ecol 299:155–184.
- Bone Q. and Moore, R. H., (2008) Biology of fishes.3rd edition, Taylor and Francis Group, UK, PP: 478.
- Divanach, P., Kentouri, M., Charalambakis, G., Pouget, F. and Sterioti, A. (1993) Comparison of growth performance of six Mediterranean species reared under intensive farming conditions in Crete (Greece), in raceways with the use of self-feeders. In: Barnabe G, Kestemont P (eds) Production, environment and quality. Bordeaux Aquaculture '92. Special Publication No. 18, European Aquaculture Society, Gent, p. p 285-297.
- Elsheikh, E. Nasr, E. and Gamal, A. (2012) Ultrastructure and distribution of the taste buds in the buccal cavity in relation to the food and feeding habit of a herbivorous fish: Oreochromis niloticus. Tissue and cell 44, 164-169.
- 9. Evans, D. H. and Claiborne, J. B. (2006) The physiology of fishes, third edition. Taylor and 458 Francis Group, Boca Raton, 54-57.

- Khalaf–Allah, H. M. M., (2009) Biological studies on some Mediterranean Sea fish species with special reference to their feeding habits, growth and reproduction. Ph.D. Thesis, Zool. Dep. Fac. Sci., Al-Azhar Univ., Egypt., PP: 432.
- Manooch, C. S (1976) Reproductive cycle fecundity and sex ratios of the red porgy, Pagrus pagrus (Pisces: Sparidae) in North Carolina. Fish Bull US 74: 775-781.
- Marcella, L. dos Santos, Fábio, P., Arantes, Tiago, C., Pessali and José, E., dos Santos (2015) Morphological, histological and histochemical analysis of the digestive tract of Trachelyopterus striatulus (Siluriformes: Auchenipteridae), ZOOLOGIA 32 (4): 296–305.
- Matich, P., Heithaus, M. R., Layman, C. A. (2011) Contrasting patterns of individual specialization and trophic coupling in two marine apex predators. J. Anim. Ecol. 80:294–305.
- Menezes, N. A. and Figueiredo, J. L. (1980) Manual de PeixesMarinhos do Sudeste do Brasil. IV. Teleostei (3). São Paulo: Museu de Zoologia, Universidade de São Paulo.
- 15. Paolo Parenti (2019) An annotated checklist of the fishes of the family Sparidae. FishTaxa 4(2): 47-98.
- Samir, A. A., Elgendy, Mohamed, A. M., Alsafy and Mahmoud. Tanekhy, (2016) Morphological Characterization Of The Oral Cavity Of The Gilthead Seabream (Sparus Aurata) With Emphasis On The Teeth-Age Adaptation, Microscopy Research And Technique 79:227–236.

Cite this Paper

Seif M.A., Alsafy, M.A.M., Elgendy S.A.A., Elbeskawy M., Eldakroury M. (2021). Ultrastructure Comparison of The Mouth Opening between Two Marine Fishes with Different Feeding Habits (Red Porgy and Boops Boops Fish). MJVM., 1(1): 15-18.

About the Journal

Matrouh Journal of Veterinary Medicine (MJVM) The official journal of the faculty of veterinary medicine, Matrouh University, Egypt. Publisher: Matrouh University, Egypt. ISSN (Online): 2735-4903 ISSN (Print): 2735-458X Indexed in EKB Database