**Original Research Article** 

Possible Nigella Sativa and Curuma longa Ameliorative Effect on the Hazardous properties of chicken broiler Aflatoxicosis

Rabab R. Elzoghby<sup>1</sup>, Mohamed Abd Elaziz Mahmoud<sup>2\*</sup>, and Ahlam Farouk Hamouda<sup>3</sup>

#### ISSN (Print) 2786-0272 ISSN (Online) 2786-0280

\* Corresponding Author Mohamed Abd Elaziz Mahmoud, Department of Physiology, Faculty of Veterinary Medicine, New Valley University, Egypt Email. barhoma56@gmail.com Submitted 7/31/2022 Accepted 9/28/2022

<sup>1</sup>Department of Pharmacology, Faculty of Veterinary Medicine, New Valley University, Egypt
 <sup>2</sup>Department of Physiology, Faculty of Veterinary Medicine, New Valley University, Egypt
 <sup>3</sup>Department of Forensic Medicine and Toxicology, Faculty of Veterinary Medicine, Benha University, Egypt

## Abstract

Study presented here was conducted to find out the possible positive effect and adding benefits for chicken ration supplement with *Nigella Sativa* (NS) and *Curuma longa* in reducing the aflatoxicosis negative effect on some physiological body parameters, antioxidant status. Two hundreds broiler chicks (Arbor Acres) were arbitrarily divided into 4 groups (5 replicates for each). During the experimental period (45 days), first group (negative control) received basal diet. Other experimental groups (second to fourth) during the first 25<sup>th</sup> days received basal diet containing 20ppm of aflatoxin (AFB1) then after (26<sup>th</sup> to 45<sup>th</sup> days) second group continue in AFB1 free basal diet, while group 3 received (AFB1) free plus *Nigella Sativa* (black seeds) at dose of 2% of basal diet, though the 4<sup>th</sup> group was fed a AFB1 free plus (*Curcuma longa*) turmeric rhizome at a dose 1% of the basic ration. Results disclosed that AFB1 caused decreased body weight, increased morality, edematous carcasses, bleeding, liver surface appeared pale yellowish with reddish strikes, enlarged swollen kidneys, thymus, and bursa atrophy with necrosis. Serum analysis declared *Curuma longa* and *Nigella Sativa* significantly (P ≤ 0.5) reduced liver enzymes (AST and ALT), albumin compared to group 2 (aflatoxicated). As well as creatinine, urea, Cholesterol, malonaldehyde and triglycerides showed significant (P ≤ 0.5) improved. Addition of *Curuma longa* and *Nigella Sativa* to broiler chicks' basal diets can ameliorate aflatoxins hazard effect and improve general health, growth rate, liver, and kidney's function. Notably NS results were more promising

Keywords: Aflatoxicosis, Arbor Acres broilers, Nigella Sativa and Curuma longa.

## Introduction

Aflatoxins (AF) are naturally occurring extremely toxic mycotoxins groups, these mycotoxins are the metabolites of Aspergillus parasiticus (Uysal and Agar, 2005). AF malignant, mutagenic, and teratogenic effects have been recorded (Mishra and Das, 2003). Aflatoxin B1 possess carcinogenic and genotoxic effect and can produce acute liver necrosis, cirrhosis, and carcinoma (Ehrlich et al., 2007). Aflatoxins negative effect may be attributed to their intermediate metabolic reactive, that bind to macromolecules results in transnational and transcriptional disruption (Diaz et al., 2005). Aflatoxin B1(AFB1) represent the most common form, although the aflatoxin intermittent occurrence, it represents a remarkable threat for human as well as livestock health (Abdelhamid, 2009). Poultry ration occasionally contaminated with one or more mycotoxin, climatic conditions (hot and humid) of the Mediterranean countries favors molds growth and infestation (Bacha et al., 1988). Contaminated food with AF ingestion considered as major source for AF exposure, it causes a lot of poultry industry economical and financial losses (Tedesco et al., 2004). Characteristics feature and cardinal signs of chicken aflatoxicosis are listlessness, reduced feed intake, negative feed conversions, decreased growth rates, fatty liver, decreased egg production, faulty pigmentation, mortality and reduced immuneresponse (Gholami-Ahangaran and Zia-Jahromi, 2013; Tedesco et al., 2004; Yarru et al., 2009). NS contains alkaloids, volatile, nonvolatile oils, and some active pharmacological substances such as carvacrol, Nigellicine-N-Oxide, Nigellidine, dithymoquinone, thymoquinone, and thymol (AlHomidan et al., 2002;

Nasir, 2005). Several pharmacological uses for NS have been demonstrated, such as antioxidant, antineoplastic and anti-inflammatory effect (Aggarwal et al., 2003), hypolipidemic activities (Arun and Nalini, 2002), it is believed that NS is use is beneficial in management of these pathological conditions (Menon and Sudheer, 2007). From the biological point of view, NS possess several properties, authors (Mahmoud et al., 2002) have proven the anthelminthics rule of NS, others (Al-Hader et al., 1993) assured its ant-diabetic, while Zaoui et al. (2000) confirmed its diuretic like effects. Microbiologically few studies declared that NS possess anti-bacterial activities (Nair et al., 2005), likewise it is used for biliary diseases and hepatic disorder (Ammon and Wahl, 1991). Recently poultry rations were supplemented with antioxidants to decrease the aflatoxicosis negative effect (Surai, 2002). Curuma longa, dimethoxy-Curuma longa and bisdemethoxy Curuma longa are the active ingredients present in the turmeric Rhizomesand plant extracts, it is believed that this extract has antifungal (WuthiUdomler et al., 2000), and antioxidant properties (Osawa et al., 1995). Protective effects of food turmeric supplement against aflatoxin induced mutagenicity and hepatic-carcinogenogenicity Soni et al. (1997). Pharmacologically, Curuma longa is tolerable, this fact is proven through human studies that stated no dose toxicity recorded administered at higher doses up to 10g/day (Aggarwal et al., 2003). Turmeric has protective effects against AFB1 (Soni et al., 1997). It is hypothesized that both Curuma longa and NS diet supplement possess beneficial effect on growth parameters and toxicity reduction, so the current study is conducted to show the possible beneficial effects and adding benefits of NS and Curuma longa on aflatoxicosis hazardous effect, general health, body weight, restoration of vital serum parameters closes to their normal values in chicken broilers.

# **Materials and Methods**

## Case History and clinical sings

Broiler chicks farm at 25-day old chicks present in Kaluobia Governorate, Egypt was suffered from reduced feed intake, un-thriftiness, ruffled feather, decreased body weight and high mortality

## Feed Examination

Samples from broiler feed were used for AFB1 extraction and quantification according to Matumba et al. (2009), High Performance Liquid Chromatography was applied according to (AOAC, 1995) in Agriculture Research Center, Egypt.

# Diet

Basal diet contains (28.2% soya bean meal (44% CP), 63.1% grounded yellow corn, 4.3% corn gluten meal (60% CP), 0.6% vegetable oils, 1.8% dicalcium phosphate, 1.1% ground limestone, 0.4% common salts, 0.3% mineral and vitamin premix, 0.1% lysine and 0.1% methionine).

# **Medical Plants preparation**

Nigella sativa seeds and Curcumin were purchased from commercial market in Kalubia governorate, purified, finally ground and added to the diet along the experimental period.

## **Experimental design**

Two hundreds one day old chicks (Arbor Acres) were obtained from local hatchery, chicks were equally allocated into four groups (5 replicates for each). Stocking density initially was 15 birds/m2. All Experimental groups were subjected to continuous light thought out the experimental period, a stable brooding temperature ( $35-37^{\circ}$ C), that gradually declined to reach the chicks comfort zone ( $24-26^{\circ}$ ) on the day 21. Sensitive thermo-hygrometer was used for regular temperature and relative humidity check. Through experimental period, feeding and water were ad libitum

# Animal grouping

Group1 (control negative) received normal basic diet throughout the experimental period (45 days). Groups (2, 3, 4) at days 1 - 25 received basal diet containing aflatoxin (20ppb). At days 26 - 45, group2 just receive basal diet, group3 fed basal diet containing 2% black seeds (Nigella Sativa) according to Guler et al. (2006), while group4 fed on basal diet containing 1% Rhizomes of turmeric according to (Ayoub et al., 2011). The Ethics statement for Animal care and maintenance were in accordance with the guidelines of the Egyptian Research Ethics Committee and the guidelines for care and laboratory animals use by Benha University (BUFVTM02-05-22).

# Samples collection

At the end of experimental period (45 days) blood samples and serum separation were done for biochemical analysis, 10 chickens from each group were dissected, careful examination for liver and kidneys abnormal macroscopic changes were done, small tissue specimens were collected from liver and kidneys of chickens, fixation was directly occurred using neutral buffered formalin (10%) and prepared for histopathology examinations according to (SK, 2019), liver samples were collected for antioxidant activity determination

#### **Biochemical examination**

Serum biochemical analysis was performed, determination of both Aspartate aminotransferase (AST) and Alanine aminotransferase (ALT) were done according to Reitman and Frankel (1957). Creatinine was determined according to Henry (1974). Urea determination occurred according to (Patton and Crouch, 1977). Determination of cholesterol (Zak et al., 1954) and triglyceride (Fossati and Prencipe, 1982), 0.5 gm of liver samples were taken for Malonaldehyde (MDA) and Total Antioxident Capacity (TAC) owing to Ohkawa et al. (1979) and Erel (2004) respectively.

### Statistical analysis

Statistical analysis was done using SPSS (Windows version 20, USA). Data (body weight, antioxidants, liver and kidney functions, cholesterol, triglycerides, MD and TAC) were assessed using one way ANOVA, Duncan (P value $\leq 0.05$ ), followed by post hoc multiple comparison tests

## Results

### **HPLC** resolution

Aflatoxins residues in broiler feed was 20ppb by HPLC apparatus (fig. 2)

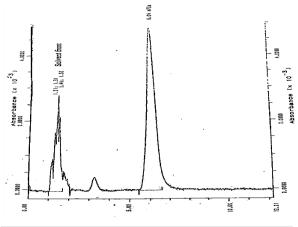

**Figure 2**. HPLC resolution of aflatoxin B1 on reverse phase. C18 column (10  $\mu$ m, 4  $\mu$ m, id × 30).

### **Body weight**

By the 6th week, average body weight of the experimental groups has shown variation (table:1) where group 2, 3, 4 have shown significant ( $p \le 0.05$ ) decrease in body weight compared to the group1, while at the 6th week, groups 3, 4 showed significant

 $(p \le 0.05)$  increase in body weight compared to group 2. Notably group 4 has shown significant  $(p \le 0.05)$  improvement in body weight compared to the group 3.

**Table 1.** Effect of Aflatoxin B1, Nigella sativa and

 Curcumin on body weight of broiler chicks along the

 experiment

	1 <sup>st</sup> day gm (mean± SE)	1 <sup>st</sup> week gm (mean± SE)	2 <sup>nd</sup> week gm (mean± SE)	3 <sup>rd</sup> week gm (mean± SE)	4 <sup>th</sup> week gm (mean± SE)	5 <sup>th</sup> week gm (mean± SE)	6 <sup>th</sup> week gm (mean± SE)
Group1	50.17 ± 0.48ª	171.96 ± 0.99a	350.44 ± 0.47a	610.34 ± 0.61a	961.38 ± 0.62a	1336.5 ± 1.30a	1878.8 ± 0.23a
Group2	48.71 ± 0.83a	150.60 ± 0.31d	291.71 ± 0.37c	510.90 ± 0.12c	798.40 ± 0.52d	1110.1 ± 0.89c	1391.2 ± 0.44d
Group3	49.36 ± 0.61a	158.08 ± 0.80b	316.81 ± 0.37b	316.81 ± 0.37b	876.44 ± 0.39b	1225.1 ± 1.01b	1598.3 ± 0.64b
Group4	50.0 ± 0.58a	155.73 ± 0.37c	314.64 ± 1.32b	559.37 ± 0.58b	87380 ± 0.50c	1219.7 ± 0.36b	1566.1 ± 0.55c

Means with different superscript at same column are significantly (p  $\leq$  0.05) different

#### **Postmortem Examination**

Postmortem examinations have shown, low body weight carcass, abdominal ascites, friable discolored liver with reddish strikes on its surface, bile engorged gallbladder (fig:1a), enlarged congested kidney (fig:1b) and different body organs showed petechiae hemorrhage.

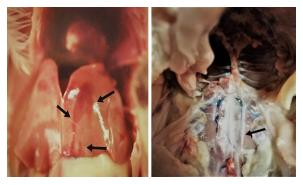

**Figure 1.** (a) Pale liver with reddish strikes, (b) Swollen kidney with whitish ureters

### **Liver Function Test**

This study revealed that the activities of AST and ALT (table. 2) showed significant (P $\leq$ 0.5) increased in group2 (729.00 ± 39.58 U/ml and 470.00 ± 30.61 U/ml) respectively in comparison with group 1 (257.80 ± 16.71 U/ml and 105.00 ± 6.0 U/ml) control negative ones, while these enzymes have shown a significant (P  $\leq$  0.5) reduction in group3, 4 (305.00 ± 23.13 U/ml and 264.00± 20.34 U/ml) and (381.00 ± 33.67 U/ml and 305.00± 25.72 U/ml) respectively when compared to group 2. In respect to plasma total protein (TP) and Albumin, they showed significant (P  $\leq$  0.5) decrease in group2 (2.68 ± 0.13 mg/dl) and 1.57 ± 0.04 mg/dl) respectively compering with group1

(6.28  $\pm$  0.72mg/dl and 2.69  $\pm$  0.17mg/dl) respectively, while they showed significant (P $\leq$ 0.5) increased in groups 3, 4 (3.93  $\pm$  0.30mg/dl and 2.17  $\pm$  0.06 mg/dl) and (3.89  $\pm$  0.42mg/dl and 1.92  $\pm$  0.97mg/dl) respectively in comparison with group 2.

### Urea and creatinine

Results obtained by the current study (table: 3) showed significant ( $p \le 0.05$ ) increase in both urea and creatinine in group2 (77.7  $\pm$  0.43 mg/dl and 0.92  $\pm$  0.09 mg/dl) respectively comparing to group1 (4.8  $\pm$  0.18 mg/dl and 0.35  $\pm$  0.05 mg/dl) concurrently group3 and 4 have shown significant ( $p \le 0.05$ ) improvement (16.44  $\pm$  2.11 mg/dl and 0.49  $\pm$  0.31 mg/dl) compared to group 2.

## Lipid profile and antioxidant activities

Data obtained (table 4) revealed that cholesterol, triglyceride and malonaldehyde showed significant (p  $\leq 0.05$ ) elevation in group2 (193.8 ± 26.93 g/dl, 102.1± 64.01g/dl and 61.1± 3.2 nmol/g) respectively compared to group1 (91.27 ± 6.07 g/dl, 67.39 ± 5.39 g/dl and 61.1 ± 3.2 nmol/g) respectively. while TAC has shown significant (p  $\leq 0.05$ ) reduction (4.30 ± 0.51) in group 2 compared to group1 (7.20 ± 1.10). Concurrently groups 3, 4 showed significant decrease in cholesterol, triglyceride and malonaldehyde (101.63 ± 5.51g/dl, 70.49 ± 4.8g/dl and 40.3 ± 2.1 nmol/g) and (91.58 ± 4.53 g/dl, 56.11 ± 3.84g/dl and45.1 ± 5.3 nmol/g) in comparison with group2. While TAC was significantly decreased (4.3 ± 0.51Mm/g) in group 2 compared to other experimental groups.

### Histopathological findings

Hepatic microscopic examination of group1 (control negative) chickens revealed parenchymal cells are arranged in plates with two cells thick and sinusoids between these hepatic plates (Fig. 3 A). The broiler chicks (group1) examined kidneys showed that glomeruli consist of capillary tuft, Bowman's capsule and Bowman's space, peritubular capillary sinuses that surrounded convoluted tubules (proximal and distal) (Fig.3B) The microscopic changes in the liver of broiler chicks(group2) with aflatoxicosis showed fatty degeneration and necrosis of hepatocytes (Fig.3C). The examined portal areas showed bile ducts hyperplasia with periductal fibrous tissue proliferation (2D). In addition, mononuclear cellular infiltration, and occasionally portal thrombosis with periportal fibrosis were also seen (Fig. 3E). While the examined kidney of chickens in the same group showed hemorrhagic areas (Fig. 3F), tubular epithelium multifocal necrosis (Fig. 3G), in addition, peritubular capillary sinuses congestion and extensive tubular

degeneration were observed (Fig. 3H). Meanwhile, examined liver of aflatoxins intoxicated and Nigella Sativia supplemented chickens just showed central veins, hepatic sinusoids congestion and pyknosis of some hepatic cell nuclei (Fig. 4A). The examined kidneys tubules of same group chickens showed epithelial degeneration and nuclear pyknosis (Fig.4B). The microscopic examination of the liver of chickens intoxicated with aflatoxin and co-treated with curcumin revealed enhancement in the microscopic picture where congestion of sinusoids, portal and central veins with vacuolar degeneration of some hepatic cells and pyknosis of the nuclei of few hepatocytes (Fig. 4C). While the examined kidneys of chickens in this group showed cloudy swelling and vacuolar degeneration of the renal tubules with pyknosis of the nuclei of some renal tubular epithelium (Fig.4D).

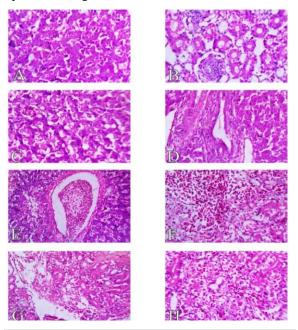

**Figure 3.** Photomicrograph of liver (A) and kidney (B) of broiler chicks in negative control group, liver (C-E) and kidney (F-H) of broiler chicks with aflatoxicosis. H&E stain X200

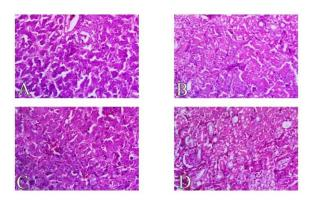

**Figure 4.** Photomicrograph of liver (A) and kidney (B) of broiler chicks intoxicated with aflatoxin and co-treated with Nigella sativa, liver (C) and kidney (D) of chickens intoxicated with aflatoxin and co-treated with curcumin H&E stain X200.

## Discussion

Liver is the principal aflatoxins detoxifying organ that, protects body against their deleterious effects, liver is one of vital assets handling metabolism and utilization of lipid, protein, and amino acid Fouad and El-Senousey (2014); Hiramoto et al. (1990), besides Shanmugasundaram and Selvaraj (2012) assured its rule in calcitriol (active vitamin D3) formation through hydroxylation of cholecalciferol to 25hydroxycholecalciferol. Current study findings showed aflatoxicosis significantly increased liver enzymes (AST and ALT), these findings cope with the usual deleterious effects of AFB1 on hepatocytes result in high concentrations of ALT and AST in poultry blood after feeding diets containing AFB1 (Gómez-Espinosa et al., 2017; He et al., 2013), this may be attributed to hepatocytes damages caused by AFB1 that results in release of AST and ALT enzymes that present in the hepatocytes cytosol into blood stream. Adamson et al. (1976); Thabrew and Bababunmi (1980) revealed that the hepatocytes damage results from the 8,9 epoxide (produced by aflatoxin B1) union to protein forming DNA adducts that leads to disruption in cellular functions and division. Feed consumption and final body weight are affected with liver malfunction, negatively interestingly Curuma longa dietary supplement significantly improved final body weight, this may be attributed to its ability to increase the intestinal lining mitochondrial function and decrease the peroxidation (Ruan et al., 2019). Similar findings have been recorded by Rajput et al. (2012) who stated that overall performance and growth rate have been enhanced,

when broilers diets were fortified with Curuma longa in rate of 200 mg kg<sup>-1</sup>, he attributed that improvement to the increased intestinal segments villus heights. Congruently with this finding several studies declared that broiler diets Curuma longa supplement at 0.5-1% rate significantly managed to improve feed intake, efficiency and body gain (ALKassie et al., 2011; Gowda et al., 2009). Durrani et al. (2006); Yarru et al. (2009) reported that aflatoxin-exposed chicks body weights showed remarkable improvement when they received diet supplemented with 0.5% turmeric. In a recent study, Ruan et al. (2019) declared that Curuma longa diets supplement significantly enhanced feed intake, average daily gain and the end body weight of growing ochratoxin-exposed ducklings. Unlike, authors (Rajput et al., 2012) recorded Curuma longa supplement to broilers diets has no significant effect. some authors (Zhu et al., 2014) declared that blood biochemistry can indicate the nutritional, metabolic and health condition of broiler chickens. Blood biochemistry can be used for evaluating different physiological responses to different dietary supplements (Toghyani et al., 2010b). Curuma longa supplement for broilers diets subject to heat stress caused marked decrease in serum ALT and AST Concentration, this indirectly indicates decreased hepatocytes destructions (Polat et al., 2011; Zhang et al., 2018) Regarding to serum total proteins and albumin, Curuma longa supplemented diet showed significant elevations in total proteins and albumin this observation matches the ones reported by Zhu et al. (2014) who attributed this effect for the Curuma longa rule in improving protein metabolism, cellular protective effect through enzymatic and nonenzymatic mechanism. Study presented here showed that adding Curuma longa to basal diet restore the serum concentrations of TAC in which is indicator of scavenging capability for superoxide radicals. These fining is matches with former studies done with various antioxidant supplements in the diet (Cai et al., 2012; Sahin et al., 2012). Many authors ((Cai et al., 2012; Sankar et al., 2012)) have proven that Curuma longa supplements have a potent capability for lipid peroxidation reduction. Similarly, Kalpana and Menon (2004) suggested that Curuma longa exerts its protective effect through modulating the biochemical marker enzymes and augmenting antioxidant defense system. In this sense Pita et al. (2004) suggested that Curuma longa possesses several antioxidant properties that reduce and neutralize the free radical

injurious effect, consequently, improves vital process. Curuma longa is good antioxidant as it contains several phenolic compounds that minimize hydrogen peroxide formation (Farag et al., 1989). On the same aspect poultry fed Curuma longa treated diet, showed marked recovery (body weight, liver and kidney function), Similar findings have been revealed by Koul et al. (1994); Zhang et al. (2016) who declared the possible rule of Curuma longa in cytochrome toxin isozymes activities and transcription suppression, this leads to reduction in the level of 8hydroxydeoxyguanosine (that destroy DNA). Furthermore serum total protein and albumin showed significant decreases in aflatoxicated group in compered to negative control one ,on other wise significant increase of in albumin serum total protein were recorded in groups that fed on diet containing Nagella Sativia (group 3) and diets containing Curuma longa (group4), this findings agreed the ones recorded by Cullen and Newberne (1994); Soliman et al. (2012) who recorded endoplasmic degranulation due to protein biosynthesis and DNA transcription deterioration caused by Aflatoxin B1, that manage to irreversibly binds with DNA forming DNA-adducts that inhibits DNA-RNA polymerase activity. Congruently authors (Al-Jishi and Hozaifa, 2003) revealed significant elevation in serum total protein and albumin in NS fed poultry, they justified this improvement to NS contain some enzymes that cause remarkable improvement to liver protein and albumin biosynthesis. Histopathological findings that the examined liver of broiler chicks intoxicated with aflatoxin and treated with Nigella saliva showed just central veins and hepatic sinusoids congestions with some hepatocytes nuclear pyknosis (Fig. 4 A). Microscopic examination of chickens intoxicated with aflatoxin and co-treated with Curuma longa liver showed enhancement in the microscopic picture where just congestion of sinusoids, portal, and central veins with vacuolar degeneration and pyknosis of some hepatocytes (Fig.4 C). It is postulated that liver is site where creatine is synthesized, then after passes into circulation and almost entirely is taken up by skeletal muscle where it is converted into creatine phosphate, both creatine & creatine phosphate are spontaneously converted into creatinine (McLauchlan, 1988). Present study showed significant elevation of urea and creatinine in aflaxotin fed group in comparison with negative control one similar results obtained by Soliman et al. (2012); Verma and Raval (1997) they

NVVJ. 2 (2), 2022

dosed male Sprague-Dawley rats with Aflatoxin B1 through single intraperitoneal injection (1.0mg AFB1 /kg body weigh), this significant increase in urea and creatinine concentration in serum could be due to increased release from muscles and/or decrease excretion from the kidney due to reduced glomerular filtration rate (GFR) caused by hazardous aflatoxin B1 renal functional unite (nephrons). Similarly, Damiano et al. (2021) showed that adding 150 mg/kg of Curuma longa to a broiler diet containing 100 µg AFB1/kg. may altering AFB1 metabolism to alleviate its toxicity and improve organs functions as renal functions, Aflatoxin B1 is metabolized to a highly reactive chemical compound, called the 8, 9-epoxide where it binds very rapidly to protein, DNA and other important constituents of living cells, forming 'adducts'. Formation of these adducts disrupts the normal working processes of the cell, and in the case of DNA adducts, can ultimately lead to a loss of control over cellular growth and division. This toxic adducts causing cellular injury, which come in the same line of our present results showing significant elevation of MDA level in aflatoxicated group 2 comparing with negative control one. Concerning wit TAC (antioxidant enzymes activity) in current work results have shown that aflatoxins caused significant reduction in TAC (group2) compared to control negative (group 1) this finding matches the results obtained by Li et al. (2014); Liu et al. (2016). Congruently Abdel-Sattar et al. (2019) declared that giving broiler 100µg aflatoxin/kg feed resulted in MDA serum elevation, that indicates increased oxidative stress condition which leads to high serum level of ROS, the increased serum MDA led to variable decrease in serum level of TAC, that decrease varies according to the stress degree, lipid peroxidation and MDA formation levels. However, these levels of free radical molecules and lipid peroxidation are controlled by an antioxidant defense system of enzymatic components such as SOD, CAT, and GR, and non-enzymatic components such as GSH and vitamin E (Delles et al., 2014). On the opposite side NS and Curuma longa fed groups showed marked improvement of these results compared to aflatoxicated group, this may be due to NS can be used as antioxidant agent as it inhibited the non-enzymatic peroxidation which may increase the immune response (A.A., 2012). similarly, Curuma longa possesses antioxidant, anti-inflammatory, antiapoptosis, and anti-cancer properties (Benzer et al.,

2018; Divya and Pillai, 2006). The antioxidant activity of *Curuma longa* may be due to it acts as oxygen free radicals' scavenger and protect hemoglobin from oxidation, also Curuma longa protection of liver from inflammatory condition may be due to its antiinflammatory effect through cyclo-oxygenase-2 inhibition and expression (Shakibaei et al., 2007). Curuma longa lowers the production of nitrite radicals and ROS like super oxide anions generation (Chattopadhyay et al., 2004; Masuda et al., 2001). Reduced the increase in the lipid peroxidation, increased the antioxidant capacity and protein production, and offset the reduced average daily gain so enhance the efficiency of the antioxidant defense system. Moreover, our results revealed significant increased lipid profile (cholesterol a triglycerides) in aflatoxicated group in comparison with control negative one. Concerning lipid fractions, current work results showed that, NS supplementation significantly total cholesterol and total decrease lipids concentrations, this finding matches the one recorded by Tollba (2003) who declared that Nigella Sativa significantly decreased serum levels of triglyceride and total cholesterol, unlike Toghyani et al. (2010a) found that serum triglyceride and total cholesterol concentrations showed no significant changes with NS supplementation. The decrease in serum cholesterol level may be attributed to Nigella Sativa possess high contents from unsaturated fatty acids which may stimulate the cholesterol oxidation and excretion into the intestine (Khodary et al., 1997). NS diet supplement decreases the total serum cholesterol, this may be to NS high contents of unsaturated fatty acids (linoleic and oleic) that interfere with cholesterol synthesis (Cheikh-Rouhou et al., 2007). While (Atta, 2003) assigned the reduction reason to the compound  $\beta$ -sitosterol of Nigella Sativa oil that may inhibit the absorption of dietary cholesterol. Similarly, Curuma longa supplementation significantly decreased total cholesterol and total lipids concentrations. However, triglycerides concentration showed no significant changes, these finding pass hand in hand with Khattab et al. (2011). Curuma longa significantly lowered serum of LDL, vLDL and total cholesterol levels, Itocopherol level elevation in rats, this suggesting the possible interaction between Curuma longa and  $\alpha$ tocopherol, this fact may increase bio- availability of vitamin E decrease cholesteroll levels (Patil et al., 1971; Rao et al., 1970).

# Conclusion

Based on this study data one could conclude that both *Curuma longa* and *Nigella Sativa* diet supplement can reduce aflatoxins hazard effects, improve body weight, liver and kidneys functions. Wisely, to some extend *Nigella Sativa* is more effective than *Curuma longa*. Further studies with higher doses of NS and *Curuma longa* may be required for adjusting the optimal diet supplement level.

# **Conflict of interest**

The authors haven't conflict of interest to declare.

# References

A.A., H. A. E. T. (2012). Effect of *Nigella Sativa* or *Curuma longa* on daily body weight gain, feed intake and some physiological functions in growing zaraibi goats during hot summer season. In *Third International Conference on Radiation Sciences Applications*, page 920.

Abdel-Sattar, W., Sadek, K., Elbestawy, A., and Mourad, D. (2019). Biochemical protective role of phoenix dactylifera seeds against aflatoxicosis in broilers. *Damanhour Journal of Veterinary Sciences*, 1(1):5–12.

Abdelhamid, A. (2009). Thirty years (1978-2008) of mycotoxins research at faculty of agriculture, almansoura university, egypt. *Egyptian Journal of Nutrition and Feeds*, 12(1):1–14.

Adamson, R. H., Correa, P., Sieber, S. M., McIntire, K. R., and Dalgard, D. W. (1976). Carcinogenicity of aflatoxin b1 in rhesus monkeys: two additional cases of primary liver cancer. *Journal of the National Cancer Institute*, 57(1):67–78.

Aggarwal, B. B., Kumar, A., Bharti, A. C., et al. (2003). Anticancer potential of *Curuma longa*: preclinical and clinical studies. *Anticancer research*, 23(1/A):363–398.

Al-Hader, A., Aqel, M., and Hasan, Z. (1993). Hypoglycemic effects of the volatile oil of *Nigella Sativa* seeds. *International journal of pharmacognosy*, 31(2):96–100.

Al-Homidan, A., Al-Qarawi, A., Al-Waily, S., and Adam, S. (2002). Response of broiler chicks to dietary rhazya stricta and *Nigella Sativa*. *British poultry science*, 43(2):291–296.

Al-Jishi, S. and Hozaifa, B. A. (2003). Effect of *Nigella Sativa* on blood hemostatic function in rats. *Journal of ethnopharmacology*, 85(1):7–14.

AL-Kassie, G. A., Mohseen, A. M., and Abd-AL-Jaleel, R. A. (2011). Modification of productive performance and physiological aspects of broilers on the addition of a mixture of cumin and turmeric to the diet. *Research Opinions in Animal & Veterinary Sciences*.

Ammon, H. P. and Wahl, M. A. (1991). Pharmacology of curcuma longa. *Planta medica*,

57(01):1-7.

AOAC, A. (1995). Official methods of analysis 16th ed. association of official analytical chemists. washington dc, usa. *Sci. Educ*.

Arun, N. and Nalini, N. (2002). Efficacy of turmeric on blood sugar and polyol pathway in diabetic albino rats. *Plant foods for human nutrition*, 57(1):41–52.

Atta, M. B. (2003). Some characteristics of nigella (*Nigella Sativa* 1.) seed cultivated in egypt and its lipid profile. *Food chemistry*, 83(1):63–68.

Ayoub, M., El-Far, A., Taha, N., et al. (2011). The biochemical protective role of some herbs against aflatoxicosis in ducklings: I. turmeric. *Lucrari stiintifice. Seria ZootehnieUniversitatea de Stiinte Agricole si Medicina Veterinara Ion Ionescu de la Brad (Romania).* 

Bacha, H., Hadidane, R., Creppy, E., Regnault, C., Ellouze, F., and Dirheimer, G. (1988). Monitoring and identification of fungal toxins in food products, animal feed and cereals in tunisia. *Journal of Stored Products Research*, 24(4):199–206.

Benzer, F., Kandemir, F. M., Kucukler, S., Comaklı, S., and Caglayan, C. (2018). Chemoprotective effects of *Curuma longa* on doxorubicin-induced nephrotoxicity in wistar rats: by modulating inflammatory cytokines, apoptosis, oxidative stress and oxidative dna damage. *Archives of physiology and biochemistry*, 124(5):448–457.

Cai, W., Zhang, B., Duan, D., Wu, J., and Fang, J. (2012). *Curuma longa* targeting the thioredoxin system elevates oxidative stress in hela cells. *Toxicology and applied pharmacology*, 262(3):341–348.

Chattopadhyay, I., Biswas, K., Bandyopadhyay, U., and Banerjee, R. K. (2004). Turmeric and *Curuma longa*: Biological actions and medicinal applications. *Current science*, pages 44–53.

Cheikh-Rouhou, S., Besbes, S., Hentati, B., Blecker, C., Deroanne, C., and Attia, H. (2007). *Nigella Sativa* 1.: Chemical composition and physicochemical characteristics of lipid fraction. *Food chemistry*, 101(2):673–681.

Cullen, J. M. and Newberne, P. M. (1994). Acute hepatotoxicity of aflatoxins. In *The toxicology of aflatoxins*, pages 3–26. Elsevier.

Damiano, S., Jarriyawattanachaikul, W., Girolami, F., Longobardi, C., Nebbia, C., Andretta, E., Lauritano, C., Dabbou, S., Avantaggiato, G., Schiavone, A., et al. (2021). *Curuma longa* supplementation protects broiler chickens against the renal oxidative stress induced by the dietary exposure to low levels of aflatoxin b1. *Frontiers in Veterinary Science*, 8.

Delles, R. M., Xiong, Y. L., True, A. D., Ao, T., and Dawson, K. A. (2014). Dietary antioxidant supplementation enhances lipid and protein oxidative stability of chicken broiler meat through promotion of antioxidant enzyme activity. *Poultry Science*, 93(6):1561–1570.

Diaz, D., Smith, T., et al. (2005). Mycotoxin sequestering agents: practical tools for the neutralisation of mycotoxins. *The mycotoxin blue book*, pages 323–339.

Divya, C. S. and Pillai, M. R. (2006). Antitumor action of *Curuma longa* in human papillomavirus associated cells involves downregulation of viral oncogenes, prevention of nfkb and ap-1 translocation, and modulation of apoptosis. *Molecular Carcinogenesis: Published in cooperation with the University of Texas MD Anderson Cancer Center*, 45(5):320–332.

Durrani, F., Ismail, M., Sultan, A., Suhail, S., Chand, N., and Durrani, Z. (2006). Effect of different levels of feed added turmeric (curcuma longa) on the performance of broiler chicks. *Journal of Agricultural and Biological Science*, 1(2):9–11.

Ehrlich, K. C., Kobbeman, K., Montalbano, B. G., and Cotty, P. J. (2007). Aflatoxin-producing aspergillus species from thailand. *International journal of food microbiology*, 114(2):153–159.

Erel, O. (2004). A novel automated method to measure total antioxidant response against potent free radical reactions. *Clinical Biochemistry*, 37(2):112–119.

Farag, R., Daw, Z., Hewedi, F., and El-Baroty, G. (1989). Antimicrobial activity of some egyptian spice essential oils. *Journal of food protection*, 52(9):665–667.

Fossati, P. and Prencipe, L. (1982). Serum triglycerides determined colorimetrically with an enzyme that produces hydrogen peroxide. *Clinical chemistry*, 28(10):2077–2080.

Fouad, A. and El-Senousey, H. (2014). Nutritional factors affecting abdominal fat deposition in poultry: a review. *Asian-Australasian journal of animal sciences*, 27(7):1057.

Gholami-Ahangaran, M. and Zia-Jahromi, N. (2013). Nanosilver effects on growth parameters in experimental aflatoxicosis in broiler chickens. *Toxicology and Industrial Health*, 29(2):121–125.

Gómez-Espinosa, D., Cervantes-Aguilar, F. J., Río-García, D., Carlos, J., Villarreal-Barajas, T., Vázquez-Durán, A., and Méndez-Albores, A. (2017). Ameliorative effects of neutral electrolyzed water on growth performance, biochemical constituents, and histopathological changes in turkey poults during aflatoxicosis. *Toxins*, 9(3):104.

Gowda, N. K., Ledoux, D. R., Rottinghaus, G. E., Bermudez, A. J., and Chen, Y. C. (2009). Antioxidant efficacy of *Curuma longa*oids from turmeric (*Curuma longal.*) powder in broiler chickens fed diets containing aflatoxin b1. *British Journal of Nutrition*, 102(11):1629–1634.

Guler, T., Dalkilic, B., Ertas, O., and Ciftci, M. (2006). The effect of dietary black cumin seeds (*Nigella Sativa* 1.) on the performance of broilers. *Asian-australasian journal of animal sciences*, 19(3):425–430.

He, J., Zhang, K., Chen, D., Ding, X., Feng, G., and Ao, X. (2013). Effects of vitamin e and selenium yeast on growth performance and immune function in ducks fed maize naturally contaminated with aflatoxin b1. *Livestock Science*, 152(2-3):200–207.

Henry, R. J. (1974). *Clinical chemisitry*, *principles* and techniques. Harper & Row, Hagerstown, MD.

Hiramoto, K., Muramatsu, T., and Okumura, J. (1990). Effect of methionine and lysine deficiencies on protein synthesis in the liver and oviduct and in the whole body of laying hens. *Poultry Science*, 69(1):84–89.

Kalpana, C. and Menon, V. P. (2004). *Curuma longa* ameliorates oxidative stress during nicotineinduced lung toxicity in wistar rats. *The Italian journal of biochemistry*, 53(2):82–86.

Khattab, H., El Basiony, A., Hamdy, S., and Marwan, A. (2011). Immune response and productive performance of dairy buffaloes and their offspring supplemented with black seed oil.

IRANIAN JOURNAL OF APPLIED ANIMAL SCIENCE.

Khodary, R., El-Azzawy, M., and Hamdy, I. (1997). Effect of *Nigella Sativa* on egg production hatchability percentage and some biochemical values in laying hens with reference to fertility in cockerels. In 7. *Scientific Congress, Faculty of Veterinary Medicine, Assiut (Egypt), 17-19 Nov 1996.* 

Koul, I., Kapil, A., et al. (1994). Effect of diterpenes from andrographis paniculata on antioxidant defense system and lipid peroxidation. *Indian Journal of Pharmacology*, 26(4):296.

Li, Y., Ma, Q., Zhao, L., Guo, Y., Duan, G., Zhang, J., and Ji, C. (2014). Protective efficacy of alpha-lipoic acid against aflatoxinb1-induced oxidative damage in the liver. *AsianAustralasian Journal of Animal Sciences*, 27(6):907.

Lin, Y. G., Kunnumakkara, A. B., Nair, A., Merritt, W. M., Han, L. Y., Armaiz-Pena, G. N., Kamat, A. A., Spannuth, W. A., Gershenson, D. M., Lutgendorf, S. K., et al. (2007). *Curuma longa* inhibits tumor growth and angiogenesis in ovarian carcinoma by targeting the nuclear factor- $\kappa$ b pathway. *Clinical Cancer Research*, 13(11):3423–3430.

Liu, T., Ma, Q., Zhao, L., Jia, R., Zhang, J., Ji, C., and Wang, X. (2016). Protective effects of sporodermbroken spores of ganderma lucidum on growth performance, antioxidant capacity and immune function of broiler chickens exposed to low level of aflatoxin b1. *Toxins*, 8(10):278.

Mahmoud, M., El-Abhar, H., and Saleh, S. (2002). The effect of *Nigella Sativa* oil against the liver damage induced by schistosoma mansoni infection in mice. *Journal of ethnopharmacology*, 79(1):1–11.

Masuda, T., Maekawa, T., Hidaka, K., Bando, H., Takeda, Y., and Yamaguchi, H. (2001). Chemical studies on antioxidant mechanism of *Curuma longa*: analysis of oxidative coupling products from *Curuma longa* and linoleate. *Journal of Agricultural and Food Chemistry*, 49(5):2539–2547.

Matumba, L., Monjerezi, M., Chirwa, E., Lakudzala, D., and Mumba, P. (2009). Natural occurrence of afb1 in maize and effect of traditional maize flour production on afb1 reduction, in malawi. *African Journal of Food Science*, 3(12):413–425.

McLauchlan, D. (1988). Creatinine, urate and urea. *Varley's Practical Clinical Biochemistry*, pages 350–66.

Menon, V. P. and Sudheer, A. R. (2007). Antioxidant and anti-inflammatory properties of *Curuma longa*. *The molecular targets and therapeutic uses of Curuma longa in health and disease*, pages 105–125.

Mishra, H. N. and Das, C. (2003). A review on biological control and metabolism of aflatoxin. *Critical Reviews in Food Science and Nutrition*, 43(3):245–264. PMID: 12822672.

Nair, M. K. M., Vasudevan, P., and Venkitanarayanan, K. (2005). Antibacterial effect of black seed oil on listeria monocytogenes. *Food control*, 16(5):395–398.

Nasir, Z. (2005). Effect of kalongi (*Nigella Sativa*) seeds on egg production and quality in whiteleghorn layers. *The Journal of Animal and Plant Sciences* (*Pakistan*).

Ohkawa, H., Ohishi, N., and Yagi, K. (1979). Assay for lipid peroxides in animal tissues by thiobarbituric acid reaction. *Analytical Biochemistry*, 95(2):351–358.

Osawa, T., Sugiyama, Y., Inayoshi, M., and Kawakishi, S. (1995). Antioxidative activity of tetrahydro*Curuma longa*oids. *Bioscience, biotechnology, and biochemistry*, 59(9):1609–1612.

Patil, T., Srinivasan, M., et al. (1971). Hypocholesteremic effect of *Curuma longa* in induced hypercholesteremic rats. *Indian journal of experimental biology*, 9(2):167–169.

Patton, C. J. and Crouch, S. (1977). Spectrophotometric and kinetics investigation of the berthelot reaction for the determination of ammonia. *Analytical chemistry*, 49(3):464–469.

Pita, M. C. G., Piber Neto, E., Nakaoka, L. M., and Mendonça Junior, C. X. d. (2004). Efeito da adição de ácidos graxos insaturados e de vitamina e à dieta de galinhas e seu reflexo na composição lipídica e incorporação de alfa-tocoferol na gema do ovo. *Brazilian Journal of Veterinary Research and Animal Science*, 41(1):25–31.

Polat, U., Yesilbag, D., Eren, M., et al. (2011). Serum biochemical profile of broiler chickens fed diets containing rosemary and rosemary volatile oil. *J Biol Environ Sci*, 5(13):23–30.

Rajput, N., Muhammah, N., Yan, R., Zhong, X., and Wang, T. (2012). Effect of dietary supplementation of *Curuma longa* on growth performance, intestinal morphology and nutrients utilization of broiler chicks. *The Journal of Poultry Science*, page 0120065.

Rao, D. S., Sekhara, N. C., Satyanarayana, M., and Srinivasan, M. (1970). Effect of *Curuma longa* on

serum and liver cholesterol levels in the rat. *The Journal of nutrition*, 100(11):1307–1315.

Reitman, S. and Frankel, S. (1957). A colorimetric method for the determination of serum glutamate oxaloacetate transaminases. *Am J Clin Pathol*, 28:56–63.

Ruan, D., Wang, W., Lin, C., Fouad, A., Chen, W., Xia, W., Wang, S., Luo, X., Zhang, W., Yan, S., et al. (2019). Effects of *Curuma longa* on performance, antioxidation, intestinal barrier and mitochondrial function in ducks fed corn contaminated with ochratoxin a. *Animal*, 13(1):42–52.

Sahin, K., Orhan, C., Akdemir, F., Tuzcu, M., Iben, C., and Sahin, N. (2012). Resveratrol protects quail hepatocytes against heat stress: modulation of the nrf2 transcription factor and heat shock proteins. *Journal of animal physiology and animal nutrition*, 96(1):66–74.

Sankar, P., Telang, A. G., and Manimaran, A. (2012). Protective effect of *Curuma longa* on cypermethrininduced oxidative stress in wistar rats. *Experimental and Toxicologic Pathology*, 64(5):487–493.

Shakibaei, M., John, T., Schulze-Tanzil, G., Lehmann, I., and Mobasheri, A. (2007). Suppression of  $nf-\kappa b$  activation by *Curuma longa* leads to inhibition of expression of cyclo-oxygenase-2 and matrix metalloproteinase-9 in human articular chondrocytes: implications for the treatment of osteoarthritis. *Biochemical pharmacology*, 73(9):1434–1445.

Shanmugasundaram, R. and Selvaraj, R. (2012). Vitamin d-1 $\alpha$ -hydroxylase and vitamin d-24hydroxylase mrna studies in chickens. *Poultry science*, 91(8):1819–1824.

SK, S. (2019). Layton c, bancroft jd. bancroft's theory and practice of histological techniques, eighth edt, china.

Soliman, G., HASHEM, A., and ARAFA, M. (2012). Protective effect of *Curuma longa*or *Nigella Sativa* on aflatoxin b1-induced hepato-toxicity in rats in relation to food safety on public health. *The Medical Journal of Cairo University*, 80(2).

Soni, K., Lahiri, M., Chackradeo, P., Bhide, S., and Kuttan, R. (1997). Protective effect of food additives on aflatoxin-induced mutagenicity and hepatocarcinogenicity. *Cancer letters*, 115(2):129–133.

Surai, P. F. (2002). *Natural antioxidants in avian nutrition and reproduction*. Nottingham University Press Nottingham.

Tedesco, D., Steidler, S., Galletti, S., Tameni, M., Sonzogni, O., and Ravarotto, L. (2004). Efficacy of silymarin-phospholipid complex in reducing the toxicity of aflatoxin b1 in broiler chicks. *Poultry science*, 83(11):1839–1843.

Thabrew, M. I. and Bababunmi, E. A. (1980). Levels of microsomal drug-metabolizing enzymes in animals which are highly susceptible to aflatoxin carcinogenicity: The case of the duck. *Cancer Letters*, 9(4):333–338.

Toghyani, M., Toghyani, M., Gheisari, A., Ghalamkari, G., and Mohammadrezaei, M. (2010a). Growth performance, serum biochemistry and blood hematology of broiler chicks fed different levels of black seed (*Nigella Sativa*) and peppermint (mentha piperita). *Livestock science*, 129(1-3):173–178.

Toghyani, M., Tohidi, M., Gheisari, A. A., and Tabeidian, S. A. (2010b). Performance, immunity, serum biochemical and hematological parameters in broiler chicks fed dietary thyme as alternative for an antibiotic growth promoter. *African journal of biotechnology*, 9(40):6819–6825.

Tollba, A. (2003). Using some natural additives to improve physiological and productive performance of broiler chicks under high temperature condition. 2. black cumin (*Nigella Sativa*) or garlic (allium sativum). *Egyptian Poultry Science*, 23:327–340.

Uysal, H. and Agar, G. (2005). Selenium protective activity against aflatoxin b1 adverse effects on drosophila melanogaster. *Brazilian Archives of Biology and Technology*, 48(2):227–233.

Verma, R. and Raval, P. (1997). Nephrotoxicity during aflatoxicosis. *Medical science research*, 25(10):655–657.

Wuthi-Udomler, M., Grisanapan, W., Luanratana, O., and Caichompoo, W. (2000). Anti-fungal activities of plant extracts. *Southeast Asian J Trop Med Public Health*, 31:178–182.

Yarru, L., Settivari, R., Gowda, N., Antoniou, E., Ledoux, D., and Rottinghaus, G. (2009). Effects of turmeric (curcuma longa) on the expression of hepatic genes associated with biotransformation, antioxidant, and immune systems in broiler chicks fed aflatoxin. *Poultry science*, 88(12):2620–2627.

Zak, B., Dickenman, R., White, E., Burnett, H., and Cherney, P. (1954). Rapid estimation of free and total cholesterol. *American Journal of Clinical Pathology*, 24(11\_ts):1307–1315. Zaoui, A., Cherrah, Y., Lacaille-Dubois, M., Settaf, A., Amarouch, H., and Hassar, M. (2000). Diuretic and hypotensive effects of *Nigella Sativa* in the spontaneously hypertensive rat. *Therapie*, 55(3):379–382.

Zhang, J., Bai, K. w., He, J., Niu, Y., Lu, Y., Zhang, L., and Wang, T. (2018). *Curuma longa* attenuates hepatic mitochondrial dysfunction through the maintenance of thiol pool, inhibition of mtdna damage, and stimulation of the mitochondrial thioredoxin system in heat-stressed broilers. *Journal of Animal Science*, 96(3):867–879.

Zhang, N.-Y., Qi, M., Zhao, L., Zhu, M.-K., Guo, J., Liu, J., Gu, C.-Q., Rajput, S. A., Krumm, C. S., Qi, D.-S., et al. (2016). *Curuma longa* prevents aflatoxin b1 hepatoxicity by inhibition of cytochrome p450 isozymes in chick liver. *Toxins*, 8(11):327.

Zhu, X., Liu, W., Yuan, S., and Chen, H. (2014). The effect of different dietary levels of thyme essential oil on serum biochemical indices in mahua broiler chickens. *Italian Journal of Animal Science*, 13(3):3238.