ROLE OF ULTRASOUND AND DIFFUSION WEIGHTED MRI IN DETECTION OF THYROID CARTILAGE INVASION IN PATIENTS WITH LARYNGEAL CARCINOMA

Hala Ali Mohamed Rashad*, Osama Mansour**, Mohamed Amir**, Ehab Kamal** and Ahmed S. Abdelrahman***

ABSTRACT:

*ENT Department, Helwan University, Cairo, Egypt ** ENT Department, and ***Radiology Department Ain Shams University, Cairo, Egypt

Corresponding author: Hala Ali Mohamed Rashad,

Mobile: +201227705289

E.mail:

hala.ali.ent@gmail.com,.

Received: 28/12/2021 Accepted: 31/1/2022

Online ISSN: 2735-3540

Background: Cartilage invasion is one of the critical determinants of tumour staging for laryngeal cancer and of particular importance in assessing the suitability for partial laryngectomy and/or chemoradiation therapy

Compared to CT, diffusion-weighted magnetic resonance imaging (MRI) has a similar ability to define the interface between fat and tumor, but is superior for assessing muscle and cartilage invasion. Diffusion-weighted MRI may be indicated if there are equivocal findings in the CT, including possible cartilage invasion. ultrasonography has the advantage of its non-invasive and real-time imaging features and it has been used to evaluate laryngeal tumours and it could assist tumour staging in patients with advanced laryngeal cancer.

Aim of the work: To compare between the role of US and diffusion weighted MRI in the detection of thyroid cartilage invasion in patients with laryngeal malignancy by correlating the radiological findings with the postoperative histopathological findings of the total or partial laryngectomy specimen.

Patients and Methods: A prospective study was carried out between December 2018 to September 2021. The study included 36 patients. Thirty five patients underwent total laryngectomy and one patient underwent partial laryngectomy. Histopathology reports of resected specimens and pre-operative staging were blind to the consultant radiologist who reviewed the scans to comment on thyroid cartilage invasion with special emphasis on inner and outer lamina invasion by conventional MRI criteria, and DWI and ultrasound.

Results: our study showed that DWMRI has sensitivity of 81.2%, specificity 50%, PPV of 86.7%, NPV of 40% and accuracy of 75% in detection of inner lamina invasion and it has sensitivity of84.6%, specificity of 71.4%, PPV of 84.6%, NPV of 71.4% and accuracy of 80% in detection of outer thyroid lamina invasion. In our study, we found that ultrasound has sensitivity of 78.6%, specificity of 60%, PPV of 84.6%, NPV of 50% and accuracy of 73.7% in detection of inner cortex invasion. & it has sensitivity of 75%, specificity of 66.7%, PPV of 90%, NPV of 66.6% and accuracy of 78.9% in detection of outer thyroid cortex invasion.

Conclusion: Diffusion-weighted MRI and ultrasound showed high validity and precision in detecting inner and outer thyroid lamina invasion. This can have an important impact on the decision making for management of laryngeal carcinoma.

Hala Ali Mohamed Rashad, et al.,

Key Words: Laryngeal neoplasm, Magnetic resonance imaging, Ultrasound, Thyroid cartilage/pathology

INTRODUCTION:

The aim of cross-sectional imaging in laryngeal carcinoma is to determine deep extension into laryngeal spaces, muscles and cartilages, including pre-epiglottic space, paraglottic space, thyro-arytenoid muscle thyroid cartilage. Of and particular importance is assessing the suitability for partial laryngectomy and/or chemoradiation therapy in an attempt to preserve voice⁽¹⁾. The cartilaginous invasion determines the T and is one of the most frequent sources of error in tumor staging, it is of big significance when planning any therapeutic options as the majority of authors agree that cartilage invasion contraindicates partial surgical techniques⁽²⁾ radiotherapy⁽³⁾ and it is in addition considered a poor indication of organ preservation treatment with chemo and radiotherapy; (2) Compared to CT, diffusionweighted MRI (DW-MRI) has a similar ability to define the interface between fat and tumor, but is superior for assessing muscle and cartilage invasion⁽³⁻⁵⁾, DW-MRI is indicated if there are equivocal findings on multidetector CT, including possible cartilage invasion. DW-MRI has the following advantages: does not require iodinated contrast, has no exposure to ionizing radiation, has no dental amalgam artifact, and has superior soft tissue contrast.

Ultrasonography is one of the few diagnostic techniques that could be done at the bedside and gives a lot of advantages over other techniques. It is willingly available and moveable, and images are seen concurrently. As well, it is cheap and noninvasive than other modalities. Sedation and contrast dye are seldomly required; but, recent studies with contrast are emerging. Most significantly it is a harmless study and, consequently is the initial suggested imaging of choice for pregnant women and children⁽⁶⁾.

The majority of the laryngeal tumors can be identified via sonography, Once the tumor is identified by ultrasonography, the localization of the main focus and the evaluation of tumour extension inside and outside the larynx are possible, the outcome of which can be comparable to those of CT. Obviously, a higher specificity can be obtained by ultrasonography than by CT in the assessment of paraglottic space involvement, and a real-time feature of ultrasonography might be used to examine the mobility of the vocal folds ⁽⁷⁾.

AIM OF THE WORK:

This work was designed to compare between the role of US and diffusion weighted MRI in the detection of thyroid cartilage invasion in patients with laryngeal malignancy by correlating the radiological findings with the postoperative histopathological findings of the total or partial laryngectomy specimen.

MATERIAL AND METHODS:

Study population: Thirty -six patients with histological confirmation of laryngeal carcinoma were enrolled in this study. Patients scheduled to have partial or total laryngectomy for newly diagnosed laryngeal carcinoma were included.

Methods: Prior to surgery, all participants had routine laboratory investigations, chest X-ray, contrastenhanced CT, DW-MRI and ultrasound. Histopathology reports of resected specimens and pre-operative staging were blind to the consultant radiologist, who reviewed the scans to comment on thyroid cartilage invasion; with special emphasis on inner and outer lamina invasion by conventional MRI criteria, DWI

ultrasound. The criteria used to diagnose thyroid cartilage invasion included one or more of the following: (1) T1WI: low to intermediate signal; (2) T2WI: cartilage signal iso-intense to the tumor signal suggests invasion; (3) proton density fat suppression (PD FS) which is a specific sequence for cartilage evaluation; further evaluate inner versus outer cortex invasion; (4) T1WI + C: cartilage enhancement similar to the tumor suggests cartilage invasion; more likely, however, enhancement more than tumor suggests that cartilage invasion is less likely; (5) DWI: restricted diffusion as high signal in DWI and low signal in (apparent diffusion coefficient) ADC maps; (6) on evaluation of ADC value ranging from 0.6 to 0.8×10^{-3} , the cutoff value was 1.2×10^{-3} .(7) US:interruption of inner and/or outer membranes that normally are hyperechoic lines on ultrasonography images and the replacement of the central medulla by hypoechoic tumors

Radiological findings were then compared with histological findings, and sensitivity, specificity, negative and positive predictive values, and effectiveness of the MRI and ultrasound in detecting inner and outer thyroid lamina invasion were analyzed.

MRI protocol:

The study was hold in the MRI unit, at Ain Shams University Hospitals (1.5 T, Philips[®], Healthcare). There were two blinded radiologists one for MRI and another for US. Using surface coil coverage from skull base to supra clavicular fossa, the following sequences was obtained: axial and coronal T1WI, axial and coronal T2WI, and axial proton density with fat suppression. DWI 3b values and axial, coronal, and sagittal T1WI post-contrast fat saturation parameters were: FOV, 20-22 cm; slice thickness, 4 mm; interslice gap, 0.5–1 mm, matrix, 192×256 .

Ultrasoud protocol:

The ultrasonography examination was performed by a radiologist, who only know

that the patient suffered from a laryngeal neoplasm and was unaware of other clinical or imaging information.

In a supine position with the neck extended slightly, each patient was scanned from the hyoid bone down to the inferior border of the cricoid cartilage in transverse, longitudinal and oblique planes. Acoustic windows that were suitable for the penetration of ultrasound beams was located at the thyrohyoid membrane, cricothyroid membrane and thyroid cartilage lamina, where the structure have less calcification.

During scanning, the patient was instructed to hold and relax their breath or talk softly to evaluate the mobility of vocal cords and arytenoid cartilages. These manoeuvres were used to observe the relative movement of the paraglottic fat to the adjacent internal perichondrium of the thyroid cartilage.

An iU22 ultrasound scanner with L9-3 and L17-5 probes (Philips Healthcare, Bothell, WA) and a LOGIQ 9 machine with 7L and M12L probes (GE Healthcare, Milwaukee, WI) were used⁽⁷⁾.

The collected data were coded and entered to a personal computer utilizing Microsoft Office Excel 2007.

- The data was analyzed with the program (SPSS) statistical package for social science to give real information and to demonstrate the relation between particular items and the final result.
- The results were analyzed to detect the significance of DW MRI for evaluation of thyroid cartilage invasion in cases with advanced caner larynx in comparison to ultrasound findings.
- The following quality indices were calculated: sensitivity, specificity, positive predictive value, and negative predictive value.

Ethical Considerations: Verbal consent was obtained from all patients

before imaging after explaining the aim of the study.

RESULTS

Thirty-six patients were studied, 36 (100 %) male and no female. Their median age was

59 years with an interquartile range of 39–74. Thirty-five patients underwent total laryngectomy and one patient underwent partial laryngectomy with block neck dissection when needed (Table 1).

Table (1): Descriptive for demographic and characteristics of the studied patients.

		No.= 36		
Age (years)	$Mean \pm SD$	59.11 ± 8.12		
	Range	39 – 74		
Sex	Male	36 (100.0%)		
Smoking	Negative	No.= 36		
_	positive	0 (0.0%)		
		36 (100.0%)		
Site	Glottic	7 (19.4%)		
	Supraglottic	9 (25.0%)		
	Infraglottic	3 (8.3%)		
	Transglottic	17(47.2%)		
Size (cm)	$Mean \pm SD$	3.12 ± 1.08		
	Range	1.5 – 6		
Histological type and grade	Moderately differentiated scc	22 (61.1%)		
	Poorly differentiated scc	5 (13.9%)		
	Well differentiated scc	6 (16.7%)		
	Basaloid SCC	3 (8.3%)		

Due to the fact that the line of management and the prognosis depend on the degree of thyroid cartilage invasion, we investigated the ability of DW-MRI and ultrasound to detect inner and outer lamina invasion by the tumor.

Inner lamina invasion:

There is non-significant relationship between ultrasound and pathology, DW MRI and pathology in detection of thyroid cartilage inner lamina invasion.

Table (2): Showing statistical relationship between ultrasound pathology DW MRI in detection of thyroid cartilage inner lamina invasion.

		Pathology (inner)			Test	P-value	Sig.
			Negative	Positive	value		
US (inner lamina)		Negative	3 (60.0%)	3 (21.4%)	2.537*	0.111	NS
		Positive	2 (40.0%)	11 (78.6%)			
DW	MRI	Negative	2 (50.0%)	3 (18.8%)	1.667*	0.197	NS
(inner lamina)		Positive	2 (50.0%)	13 (81.2%)			

Consequently, the sensitivity, specificity, Accuracy, and positive and negative predictive values of MRI for identification of inner lamina involvement in this study were: 81.2%, 81.2%, 75%, 86.7%,

and 40.0%, respectively while ultrasound has a sensitivity of 78.6%, specificity of 60% with accuracy of 73.3% in detection of inner lamina invasion in relation to pathological results.

Table (3) Diagnostic value of MRI and ultrasound for identification of inner lamina invasion

(inner)	TP	TN	F	F	Sensitivity	Specificity	PPV	NPV	Accuracy	P-value
			P	N						
US	11	3	2	3	78.6%	60.0%	84.6%	50.0%	0.737	0.624
DW MRI	13	2	2	3	81.2%	81.2%	86.7%	40.0%	0.750	

Outer lamina invasion:

There is significant relationship between ultrasound and pathology, DW MRI and

pathology in detection of thyroid cartilage outer lamina invasion.

Table (1): Showing statistical relationship between ultrasound pathology DW MRI in detection of thyroid cartilage outer lamina invasion.

		Pathology (outer)	Test value	P-value	Sig.	
		Negative	Positive			
US (outer lamina)	Negative	6 (85.7%)	3 (25.0%)	6.537*	0.011	S
	Positive	1 (14.3%)	9 (75.0%)			
DW MRI	Negative	5 (71.4%)	2 (15.4%)	6.282*	0.012	S
(outer lamina)	Positive	2 (28.6%)	11 (84.6%)			

Our study showed that the ultrasound has a sensitivity of 75%, specificity of 66.7% with accuracy of 78.9% in detection of outer lamina invasion in relation to pathological results

while the DW MRI has a sensitivity of 84.6%, specificity of 71.4% and accuracy of 80% with no statistically significant difference between both methods with p-value = 0.535

Table (5) Diagnostic value of MRI and US for identification of outer lamina involvement

Outer	TP	TN	FP	FN	Sensitivity	Specificity	PPV	NPV	Accuracy	P-value
US	9	6	1	3	75.0%	66.7%	90.0%	66.7%	0.789	0.535
DW MRI	11	5	2	2	84.6%	71.4%	84.6%	71.4%	0.800	

Fig. 1: Patients whose c: CT scan showed right supraglottic and glottic mass with invasion of both outer and inner lamina of thyroid cartilage in right side(c). The patient has evidence of thyroid cartilage

invasion (both inner and outer cortex) in DWMRI images and US (a, b) This patient was proved to have right sided thyroid cartilage invasion in histopathology.

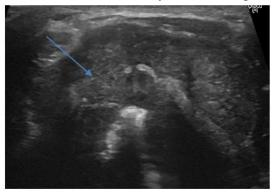

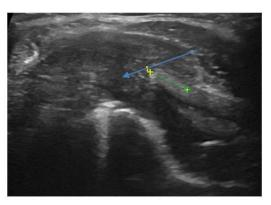

Figure (a): Us shows both invasion of outer and inner lamina of thyroid cartilage

Hala Ali Mohamed Rashad, et al.,

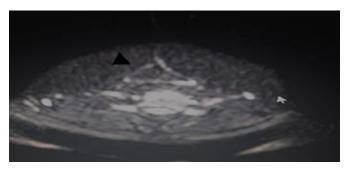

Figure (b): DW MRI shows restricted diffusion

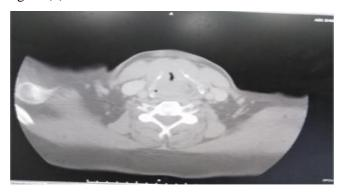

Figure (c): CT shows invasion of both outer and inner lamina of thyroid cartilage in right side

DISCUSSION:

To facilitate therapeutic decision making, the accurate pre-treatment assessment of cartilage invasion is of great significance.

The diagnosis of thyroid cartilage invasion in cases presenting with SCC of the larynx is vital for pre-therapeutic staging of laryngeal carcinoma. Thyroid cartilage invasion is associated with a worse response rate to radiation therapy and a greater risk of tumor recurrence⁽⁸⁾. Cartilage invasion has frequently been recommended as a contraindication to partial laryngectomy

It has been previously documented that both CT and MRI have restrictions in predicting tumor invasion of thyroid cartilage⁽⁹⁾. CT may fail to spot minor or early cartilage invasion, owing to ordinary irregular patterns of calcification and ossification of thyroid cartilage⁽¹⁰⁾, and MRI can show details of non-ossified and ossified cartilage better than CT.^(11& 12), fulfilled that in recurrent laryngeal cancer, CT imaging has

obvious limitations for identification of cartilage invasion or tumor spread. Moreover, ⁽⁹⁾ found that pre-operative CT was not efficient in detecting thyroid cartilage invasion in early to mid-stage cancer and overestimating cartilage invasion for anterior commissure lesions.

DW-MRI can make fine abnormality more clear⁽¹³⁾. It gives better description of tissues and their physiological processes because it reflects the haphazard motion of water protons, which is disturbed by the intracellular organelles and macromolecules situated in tissues ⁽¹⁴⁾.

Ultrasonography has been posited as a promising method for examination of the larynx since the 1960s ⁽¹⁵⁾. By the late 1980s, ultrasound was found to be valuable for real-time assessment, not only of the true vocal folds, but also of the false vocal folds and the vocal fold mobility⁽¹⁶⁾.

Ultrasonography is a noninvasive technique; it is available at nearly all institutions, cheap, simply reproducible

technique for examining the larynx in infants and children, can be used safely throughout pregnancy in contrast to CT scan, is transferable and could be easily transported to patients with trouble in mobilization. As well it is painless and Anaesthesia is not essential during laryngeal ultrasonographic assessment.

Regarding the DWMRI, our study showed that DWMRI has sensitivity of 81.2%, specificity 50%, PPV of 86.7%, NPV of 40% and accuracy of 75% in detection of inner lamina invasion and it has sensitivity of 84.6%, specificity of 71.4%, PPV of 84.6%, NPV of 71.4% and accuracy of 80% in detection of outer thyroid lamina invasion.

In our study, we found that ultrasound has sensitivity of 78.6%, specificity of 60%, PPV of 84.6%, NPV of 50% and accuracy of 73.7% in detection of inner cortex invasion. & it has sensitivity of 75%, specificity of 66.7%, PPV of 90%, NPV of 66.6% and accuracy of 78.9% in detection of outer thyroid cortex invasion.

Our study showed overall higher sensitivity (81.2% for inner and 84.6% for lamina invasion) **DWMRI** of compared to US (78. 6% for inner and 75% for outer lamina invasion). Higher accuracy of DWMRI (75% for inner and 80% for outer lamina invasion) compared to US (73% for inner and 78% for outer lamina invasion), but higher specificity (60% for inner and 71% for outer lamina invasion) of US compared to DW MRI (50% for inner and 71% for outer lamina invasion)

These results were as well similar to the study of *Priya in* (2013)⁽¹⁷⁾, who found that DWMRI had a higher sensitivity in the recognition of neoplastic thyroid cartilage invasion and reported sensitivity of 91.7% DWMRI

Our results regarding ultrasound sensitivity and specificity came in concordance with (*Xia et al., 2013*)⁽⁷⁾, who found a sensitivity of 83% and a specificity of

90% in a prospective study of 72patients with cancer larynx, who were treated surgically.

Many authors therefore recommend MRI as the primary means of evaluating cartilage invasion in patients with laryngeal carcinomas (18-20). Another study concluded that CT may be the primary imaging method hypopharyngeal and laryngeal but DW-MRI carcinomas, should reserved for cartilage invasion assessment in candidates for partial laryngectomy. On the contrary, Kinshuck et al. in their study found that the specificity was higher than the sensitivity (71 and 64 %) for detecting cartilage invasion. thvroid recommended that surgeons should be aware of the fact that pre-operative MRI will often overpredict thyroid cartilage invasion. Reliance on the findings of pre-operative MRI in these circumstances may easily result in overtreatment. Consequently, treatment judgments should rely on clinical assessment rather than MRI results.

The agreement between MRI scanning and histopathologic examination and ultrasound and histopathologic examination with regard to the identification of inner lamina involvement showed that there was no good agreement between both.

The value of MRI for identification of outer lamina invasion in this study showed that the sensitivity, specificity, accuracy (Correct classification rate), and positive and negative predictive values were: 84.6 %, 71.4%,80%, 84.6%, 71.4% ,respectively so, there was good agreement between DWI scanning and histopathologic examination as regards the identification of outer lamina involvement.

The value of ultrasound for identification of outer lamina invasion in this study showed that the sensitivity, specificity, accuracy, and positive and negative predictive values were: 75%, 66.7%,78.9%, 90%, 66.6% ,respectively .so, there was good agreement between ultrasoundand

histopathologic examination as regards the identification of outer lamina involvement.

From our results we can conclude that both DWI and ultrasound can play a vital role in decision making for treatment and pre-therapeutic staging of cancer larynx, where DW MRI is more sensitive, while US is more specific in identification of thyroid cartilage invasion. So both methods can be complementary to each other in pre-therapeutic staging of laryngeal carcinoma.

Conclusion

- DW-MRI showed high validity and precision in detecting inner and outer thyroid lamina invasion. This can have an important impact on the decision making for management of laryngeal carcinoma.
- Ultrasonography could be used as a valuable supplementary imaging method to CT and laryngoscopy in the assessment of laryngeal carcinoma, even in male adults with some calcifications of the thyroid cartilage
- In our study DWMRI was more sensitive but ultrasound was more specific in assessment of malignant invasion of inner and outer laminae of thyroid cartilage.
- We can conclude that both DWI and ultrasound can play an important role in decision making for management and pretherapeutic staging of laryngeal carcinoma, so both method can be complementary to each other in pretherapeutic staging of laryngeal carcinoma.
- DW-MRI showed high validity and precision in detecting inner and outer thyroid lamina invasion. This can have an important impact on the decision making for management of laryngeal carcinoma.

Conflicts of Interest: The authors state that the publishing of this paper is free of any conflicts of interest.

REFERENCES:

- 1. Curtin HD (1989) Imaging of the larynx: current concepts. Radiology 173(1):1–11
- Pfister DG, Laurie SA, Weinstein GS, Mendenhall WM, Adelstein DJ, Ang KK, Clayman GL, Fisher SG, Forastiere AA, Harrison LB, Lefebvre JL. American Society of Clinical Oncology clinical practice guideline for the use of larynxpreservation strategies in the treatment of laryngeal cancer. Journal of clinical Oncology. 2006;24(22):3693-704.
- 3. Murakami R, Nishimura R, Baba Y, Furusawa M, Ogata N, Yumoto E, Yamashita Y. Prognostic factors of glottic carcinomas treated with radiation therapy: value of the adjacent sign on radiological examinations in the sixth edition of the UICC TNM staging system. International Journal of Radiation Oncology* Biology* Physics. 2005; 61(2):471-5.
- 4. Castelijns JA, Gerritsen GJ, Kaiser MC, Kaiser MC, Valk J, van Zanten TE, Golding RG et al (1988) Invasion of laryngeal cartilage by cancer: comparison of CT and MR imaging. Radiology 167(1):199–206
- 5. Castelijns JA, Gerritsen GJ, Kaiser MC, Kaiser MC, Valk J, van Zanten TE, Golding RG et al (1988) Erratum to invasion of laryngeal cartilage by cancer: comparison of CT and MR Imaging. Radiology 168(2):582
- 6. Schon R, Düker J, Schmelzeisen R(2002). Ultrasonographic imaging of head and neck pathology. Atlas of the oral and maxillofacial surgery clinics of North America.; 10(2):213-41
- 7. Xia CX, Zhu Q, Zhao HX, Yan F, Li SL, Zhang SM(2013). Usefulness of ultrasonography in assessment of laryngeal carcinoma. The British journal of radiology.; 86(1030):20130343.
- 8. Abdel-Razek AA, Soliman NY, Elkhamary S, Alsharaway MK, Tawfik A(2006). Role of diffusion-weighted MR imaging in

- cervical lymphadenopathy. European radiology.; 16(7):1468-77.
- 9. Hartl DM, Landry G, Bidault F, Hans S, Julieron M, Mamelle G, Janot F, Brasnu DF. (2013). CT-scan prediction of thyroid cartilage invasion for early laryngeal squamous cell carcinoma. European Archives of Oto-Rhino-Laryngology.;270(1):287-91.
- 10. Kazkayasi M, Onder T, Ozkaptan Y, Can C, Pabuscu Y (1995)Comparison of preoperative computed tomographic findings with postoperative in laryngeal histopathological findings cancers. Eur Arch Otorhinolaryngol 252:325-331
- 11. Zbaren P, Becker M, Lang H (1997) Staging of laryngealcancer: endoscopy, computed tomography and magnetic resonance versus histopathology. Eur Arch Otorhinolaryngol 254(suppl 1):S117–S122
- 12. Han MW, Kim SA, Cho KJ, Lee JH, Lim HK, Roh JL et al (2013) Diagnostic accuracy of computed tomography findings for patients undergoing salvage total laryngectomy. Acta Otolaryngol 133(6):620–625
- 13. Becker M, Zbaren P, Casselman JW, Kohler R, Dulguerov P, Becker CD (2008) Neoplastic invasion of laryngeal cartilage: diagnosing thyroid cartilage and thyroid gland cancer invasion 305 reassessment of criteria for diagnosis at MR imaging. Radiology 249:551–559
- 14. Maeda M, Maier S (2008) Usefulness of diffusion-weighted imaging and the apparent diffusion coefficient in the

- assessment of head and neck tumors. J Neuroradiology 35:71–78
- 15. Hertz CH, Lindström K, Sonesson B. Ultrasonic recording of the vibrating vocal folds. A preliminary report. Acta Otolaryngol. 1970;69:223–230.
- Raghavendra BN, Horii SC, Reede DL, Rumancik WM, Persky M, Bergeron T(1987). Sonographic anatomy of the larynx, with particular reference to the vocal cords. J Ultrasound Med.;6:225–230
- 17. Priya S(2013). Evaluatation the efficacy of MRI in detection of cartilage invasion and submucosal space involvement in laryngeal cancer for accurate pretherapeutic staging. European Society of Radiology,; poster no: B-0396 Available at URL:
- 18. Castelijns JA, van den Brekel MW, Smit EM, Tobi H, van Wagtendonk FW, Golding RP et al (1995) Predictive value of MR imaging-dependent and non-MR imaging-dependent parameters for recurrence of laryngeal cancer after radiation therapy. Radiology 196(3):735–739
- 19. Castelijns JA, Golding RP, van Schaik C, Valk J, Snow GB et al (1990) MR findings of cartilage invasion by laryngeal cancer: value in predicting outcome of radiation therapy. Radiology 174(3Pt 1):669–673
- 20. Declercq A, Van den Hauwe L, Van Marck E, Van de Heyning PH, Spanoghe M, De Schepper AM (1998) Patterns of framework invasion in patients with laryngeal cancer: correlation of in vitro magnetic resonance imaging and pathological findings. Acta Otolaryngol 118(6):892–895

Hala Ali Mohamed Rashad, et al.,

دور الموجات الصوتيه ونشر مرجحه التصوير بالرنين المغناطيسي في الكشف عن غزو الغضروف الدرقي في المرضى الذين يعانون من سرطان الحنجرة

هاله علي محمد رشاد واسامه منصور ** و محمد امير ** و ايهاب كمال ** و احمد سامي عبد الرحمن **

*قسم الانف والاذن والحنجره كليه الطب-جامعه عين شمس

**قسم الانف والاذن والحنجره كلية الطب حامعة عين شمس

** قسم الاشعة كلية الطب حامعة عين شمس

الخلفية: يعد تشخيص غزو الغضروف الدرقي أمرًا حيويًا لتحديد مرحلة ما قبل العلاج لسرطان الحنجرة ويعتبر ذو أهمية كبيرة القابليه للاستئصال الجزئي للحنجرة والعلاج الإشعاعي .

مقارنة بالاشعه المقطعيه ، فإن نشر مرجحه التصوير بالرنين المغناطيسي لديه قدرة مماثلة على اكتشاف الحدود بين الدهون والورم ولكنه أفضل لتقييم غزو العضلات والغضاريف الموجات فوق الصوتية هي تقنية متوفره في جميع المؤسسات تقريبًا ، وهي رخيصة الثمن ، ويمكن استخدامهااكثر من مره لفحص الحنجرة .

الهدف: المقارنة بين الموجات فوق الصوتية و نشر مرجحه التصوير بالرنين المغناطيسي في تشخيص غزو الغضروف الدرقي لسرطان الحنجرة بالمقارنة بين نتائج الاشعه وتحليل الأنسجة بعد الاستئصال الكلي او الجزئي للحنجرة

المرضي والطرق: اجريت الدراسه من ديسمبر ٢٠١٨ الي سبتمبر ٢٠٢١ علي ٣٥ مريض اجريت له استئصال كلي للحنجرة و مريض اجري له استئصال جزئي للحنجرة وتقارير تحليل الأنسجة للعينات المستئصله كان مخفيا عن استشاري الاشعه الذي يعلق علي غزو الغضروف الدرقي مع التعليق علي غزو الصفيحه الخارجيه والداخليه للغضروف الدرقي بنشر مرجحه التصوير بالرنين المغناطيسيو الموجات فوق الصوتية

النتائج: وقد اظهرت الدراسهان نشر مرجحه التصوير بالرنين المغناطيسي لديه حساسيه ١٩١٨, نوعيه ٥٠ وقيمه تيبؤيه ايجابيه ١٩١٨, وقيمه تيبؤيه سلبيه ٤٠ ١٨٨, وقيمه تيبؤيه الدخليه للغضروف الدرقي و لديه حساسيه ٢٠ ٤٨٨, نوعيه ١٠ ١٠ وقيمه تيبؤيه سلبيه ١٠ ١٠ المروقيه ١٠ ١٠ وقيمه تيبؤيه سلبيه ١٠ ١٠ المروقيه ١٠ الموجات فوق الصوتية لديها حساسيه ٢٠ ١٠ المروقيه ١٠ الدرقي والموجات فوق الصوتية لديها حساسيه ٢٠ ١٠ الدخليه و لديها حساسيه ايجابيه ١٠ ١٠ الدرقي و الديها حساسيه ١٠ ١٠ الدخليه و الديها حساسيه ١٠ ١٠ الخارجيه الخارجيه الخارجيه الخارجيه الخارجيه الخارجيه الخارجيه الخارجيه الداخليه و الحقيحه الخارجيه الخارجيه الخصروف الدرقي.

الخلاصه: نشر مرجحه التصوير بالرنين المغناطيسي و الموجات فوق الصوتية لديهما صلاحيه ودقه في تحديد غزو الصفيحه الخارجيه والداخليه للغضروف الدرقي مما قد يكون له تاثير هام في اتخاذ القرار لمرضي سرطان الحنجرة.