Enterococcus faecalis Infection in the Cultured *Clarias* gariepinus Fish from Ismailia Governorate

Alshimaa Eid Nada¹, Hasnaa M. Elsheshtawy², Fatma M. Youssef³ ¹ Directorate of Veterinary Medicine in Ismailia, ²Fish Diseases and Management Dept., Fac. of Vet. Medicine, Suez Canal University, ³Pathology Department, Animal Health Research Institute, Ismailia.

Abstract

Fish are susceptible to infectious diseases brought on by a variety of phylogenetically distinct bacterial pathogens. This study was aimed at the isolation and identification of Enterococcus faecalis in cultured catfish (Clarias gariepinus) and the detection of its effect on fish culture. For this purpose, 200 moribund and freshly dead Clarias gariepinus were randomly collected from private fish farms in the Ismailia governorate. The clinical signs, postmortem lesions, isolation and identification of Enterococcus faecalis as well as molecular identification were investigated. The clinical picture displayed hemorrhages, ulcers, macerated muscles on the flank, redness at the base of fins, enlarged liver, an engorged spleen, a congested kidney, and an inflamed heart. Results of bacterial investigation revealed (53%) of Enterococcus faecalis. The highest prevalence was in summer (39.6%), while the lowest was in winter (11.32). The results of molecular identification revealed that all isolates harbored the EF3314 gene of Enterococcus faecalis at a fragment size of 566 bp. Finally, it could be concluded that Enterococcus faecalis is a threatening bacterial infection in Clarias gariepinus culture and it can be easily detected by molecular identification of the causative pathogen

Keywords: Clarias gariepinus, Enterococcus faecalis, PCR, EF3314 gene

Introduction

Aquaculture has become a worldwide economically important industry which requires continuing research with scientific and technical developments and innovations (Bektaş et al., 2017). To cover the increasing need of food in the world, an intensive production in fisheries has been a must which ended with the emergence of diseases (Food and Nations, 2016) especially bacterial diseases (Pridgeon and Klesius, 2012) at warm temperature. The annual economic loss in the aquaculture industry due to diseases is estimated to be billions of US dollars worldwide (Klesius and Pridgeon, *2011*). Bacterial pathogens can survive well in aquatic independently environments without their hosts but when invade fish tissue become responsible for heavy mortalities (*Oladosu-Ajayi et al., 2011*) Many bacterial species belonging to at least 13 genera have been reported to be pathogenic to aquatic animals, including grampositive bacteria such as *Enterococci (Sudheesh et al., 2012 and Khalil and Abdel-Latif, 2016*.

Enterococcus spp. is considered commensal microbiota of the oral cavity, genitourinary and gastrointestinal tract of humans and animals, and is widely distributed in the environment, occurring in plants, soil and water. Enterococcal species have great genomic plasticity, high versatility to occupy broad ecological roles, able to grow in temperatures ranging from 10 and 45 °C, with optimum growth at 35 °C and salt tolerance (6.5% NaCl) (Lebreton et *al.*. 2014). Enterococcus spp. may result in streptococcosis. Stress is usually one of the predisposing factors resulting in streptococcosis outbreaks such as rising in the environmental temperature, harvesting, handling, bad transportation, and poor water quality (Francis-Floyd and Yanong, 2013).

The present study was planned to investigate *Enterococcus faecalis* infection in the cultured *Clarias gariepinus* from Ismailia governorate through observation of the clinical picture, isolation and identification of the *Enterococcus faecalis* pathogens and molecular identification of *Enterococcus* faecalis gene (EF3314 gene) using PCR.

Material and Methods: Fish:

Two hundred moribund and freshly African catfish (Clarias dead gariepinus) of an average body weight of $310 \pm 10g$ were collected freshly, randomly and seasonally from different private fish farms in Ismailia Governorate, Egypt from March 2019 to February 2020. Moribund fish were transferred to the laboratory of Fish Diseases and Management Department in polyethylene bags containing 1/3 of their volume farm water and the other 2/3 air while dead ones were kept in strong plastic bags and iceboxes. Clinical packed in examinations were done according to Buller (2004).

Bacteriological examination:

Bacterial isolation was done from skin lesions, external body surface, gills, liver, and kidneys under complete aseptic conditions upon the arrival of the live and/or freshly dead fish and incubated in 9 ml brain heart infusion broth over night at 37 °C. Then a loopful from incubated broth was streaked into the surface of Kanamycin bile esculin azide agar plate (RemelTM KBE Agar) and incubated for 24-48 hrs at 37 °C. The plates were examined for observing the suspected colonies (Benson et al., 2016). Identification suspected colonies of was performed by Gram staining and biochemical identification (2012).

Molecular characterization of	as followed 12.5 µl PCR master
<i>Enterococcus faecalis</i> (Detection	mix, 5.5 µl PCR grade water, 1µl
of virulence gene (EF3314))	for each primer (forward and
DNA extraction were done	reverse) and 5μ l template DNA.
according to manufacture instruction of the QIA amp (Qiagen,	Specific primers used in this study for detection of virulence genes
Germany). PCR reaction was	(Table 1) and PCR conditions used
performed in a total volume of 25 µl	were illustrated in table (Table 2).

Table (1): Oligonucleotide prim	er sequences.
---------------------------------	---------------

Gene	Primer sequence 5'-3')	Length of amplified product (bp)	Reference
EF3314	F-AGAGGGACGATCAGATGAAAAA R-ATTCCAATTGACGATTCACTTC	566	(Creti et al., 2004)

Table (2): Temperature and time conditions used for amplification of and E.faecalis

Gene	Primary denaturation	Secondary denaturation	Annealing	Extension	No. of cycles	Final extension
EF3314	94°C 5 min.			72°C 30 sec.	35	72°C 10 min.

Results Clinical findings

diseased Most fish displayed hemorrhages on the operculum, mouth, pectoral and anal fins (Fig.1, A). Others showed ulcers and macerated muscles on the flank and abdomen, with mild fin erosions (Fig.1, B). Some cases showed sloughed skin, scattered hemorrhagic batches all over the body surface, and redness at the base of the fins.

Postmortem examination revealed enlarged liver, engorged spleen, congested kidney, inflamed heart and distended intestine (Fig.1, C) and slight inflamed serosa. Many cases showed severe congested liver and kidney, signs of enteric septicemia, and pale necrotic gills.

Bacteriological examination

The bacteria on Kanamycin bile esculin agar gave pinpoint grayish white colonies surrounded by a black zone.

Table (3) summarizes the phenotypic and biochemical characters of the detected *E. faecalis* isolates.

Molecular characterization of *E*. *faecalis*

All retrieved isolates harbored *EF3314* (a conserved gene of *E. faecalis*) at fragment size of 566 bp (Fig. 2).

Prevalence of *E. faecalis* among naturally infected *C. gariepinus*

The total prevalence of the detected *E. feacalis* isolates were 53% (106/200). The seasonal prevalence was illustrated in Table (4) as it was the highest in summer (39.6%) and the lowest in winter (11.32%).

Intensity of *E. faecalis* isolates in different organs.

The detected isolates were 207. Liver was the highest organ harbored *E.feacalis* (43.5%) (Table, 5).

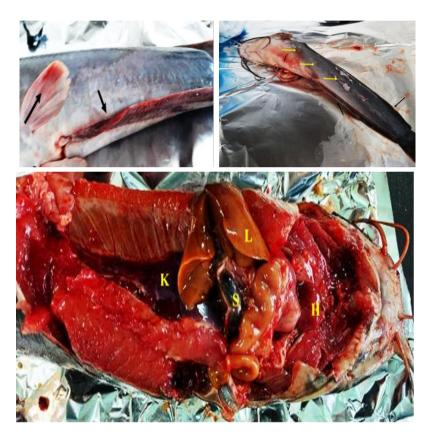

Fig. (1): *Clarias gariepinus* showing (A) hemorrhages on pectoral and anal fins (black arrows), (B) ulcers and macerated muscle in the flank and abdomen (yellow arrows), and mild fin erosions (black arrows), (C) enlarged liver (L), engorged spleen (S), congested kidney (K), inflamed heart (H) and distended intestine (I).

Basic Characteristics	Properties
Shape	Cocci
Capsule	-ve
Motility	-ve
Spore	-ve
Pigment	-ve
Flagella	-ve
Catalase	-ve
Citrate	-ve
Gelatin Hydrolysis	Variable
Gram Staining	Gram-positive
H_2S	-ve
Hemolysis	-ve
Indole	-ve
6.5% NaCl	+ve
OF (Oxidative- Fermentative)	Fermentative
Oxidase	-ve
Bile resistance	Bile resistant 40%
Urease	-ve
Voges Proskauer	+ve

Table (3): Phenotypic and biochemical characteristics of Enterococcusfaecalis isolates

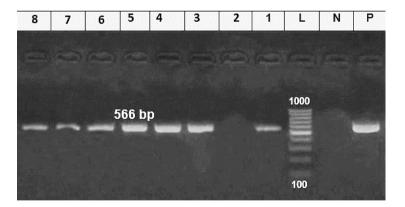

Figure (2): PCR amplification of *EF3314* gene of *E. faecalis*. Lane marked L:100 bp DNA ladder. P: control positive. N: negative control (DNA free template). Lanes 1–8, the electrophoretic patterns of the representative retrieved isolates with expected fragments of 566 bp.

Table (4). Seasonal prevalence of <i>E. juecuus</i> .										
No. of	Winter		Spring		Summer		Autumn			
infected fishes	No.	%	No.	%	No.	%	No.	%		
106	12	11.32	19	17.9	42	39.6	33	31.13		

 Table (4): Seasonal prevalence of E. faecalis.

Table (5): Intensities of E. *faecalis* in different organs of naturally infected C. gariepinus.

Bacterial species	Total No.	Gills		Kidney		Liver	
Bacterial species	of isolates	No.	%	No.	%	No.	%
E. faecalis	207	55	26.6	62	29.9	90	43.5

Discussion

Fish diseases play an important role as a limiting factor for fish production and cause heavy mortalities especially in fish hatcheries affecting fish profiled (*Eissa et al.*, 2016).

Pisciculture were increasing nowadays to compensate the shortage of animal protein all over the world among which the African catfish (AFC) culture is increasing and so there is a need to pursue and advance production techniques for its culture (*Onyekwelu et al., 2020*)

In this study, the observed clinical signs in the naturally infected *Clarias gariepinus* with *E. faecalis* infections displayed hemorrhages on operculum, mouth, pectoral and dorsal fins. Other cases showed ulcers and macerated muscle on the flank and abdomen, with mild fin erosions. Some cases displayed petechial hemorrhage and erosions on body surface and hemorrhagic fins. These results are agreed with those obtained by *Cetinkaya et al.*

(2000), Araújo et al. (2020), Rizkiantino et al. (2020), and Elgohary et al. (2021) who noted that clinical signs of enterococcus infection in fishes were generalized hemorrhage, scale detachment and skin darkening. These results may attributed to that the bacteria are capable for causing mild lesion changes; however, physiologically, it is suspected that the fish can neutralize the infectious process started by the bacterium (Abou El-Gheit, 2005).

Most of the observed postmortem findings in the naturally infected C. gariepinus with the bacterial diseases were enlarged liver. engorged spleen, congested kidney, inflamed heart and distended intestine. These results are matched with those obtained by BRR and Basyoni (2005) and Ikpi and Offem (2011). These lesions were mainly attributed to the ability of the invading pathogen to multiplicate inside the host intestine, inducing hemorrhages. Some cases showed slight inflamed serosa. These results are matched with those obtained by Oladosu-Ajayi et al. (2011), Udeze et al. (2012), and Das et al. (2018). While many other cases showed severe congested liver and kidney, signs of enteric septicemia, and pale necrotic gills. These results are in agreement with Horsley et al. (2013) and Araújo et al. (2020b).

All *E. faecalis* isolates were Grampositive cocci arranged in chains. These results are similar to these recorded by *Araújo et al. (2020a)*, *Osuntokun et al. (2020), and Rizkiantino et al. (2020).* The bacteria on Kanamycin bile esculin agar gave pinpoint grayish white colonies surrounded by a black zone. This is in agreement with *Elgohary et al. (2021)*.

Regarding the biochemical characterization of Е. faecalis isolates, they were catalase and oxidase negative, D glucose fermentative, and methyl red, Voges proskaur and indole negative. They grew well in presence of 6.5% NaCl and were positive for glucose fermentation .These results are similar to those recorded by Arumugam et al. (2017) and Sakandar et al. (2018).

Regarding the results of PCR, the morphologically and biochemically identified isolates were harbored a virulent gene (EF3314 gene) and gave fragments size of 566 bp., so they confirmed to be *E. faecalis*. The EF3314 gene was always present and specific for *E. faecalis* strains from human, food and animal origin. This result is in agreement

with that reported by *Abou Zeid et al.* (2019) who detected virulent genes from 8 *Enterococcus faecalis* isolates which were (esp gene) from 3 isolates, (asa1 gene) from 7 isolates and (EF3314 gene) from all isolates.

Total prevalence of Enterococcus faecalis in this study was 53%. This result is higher than that of *Torky et* al. (2006) and Udeze et al. (2012) who recorded a total prevalence of 22.33%, 18.6% respectively. On other hand, these result is nearly similar to that obtained by Araújo et al. (2020a)who found the prevalence of Entercococcus *faecalis* as (44.3%).

Regarding the seasonal prevalence of *E.faecalis*, summer was the highest season of infection (39.6%) followed by autumn(31.13%) then spring (17.9%)and winter (11.23%). These results are in agreement with Abdel-Naiem (2019) who recorded the same bacterium in the summer (76%), followed by autumn (68%), then spring (52%) and winter (40%). This may be due to the enterococcus causes septicemia to all fish in the farm primarily during late spring and early summer when water temperature is high.

Regarding the intensity of infection in different organs, liver was the most prominent affected organ 43.5%, followed by kidney 29.9%, then gills (26.6%). In contrast to our findings, *Abdel-Naiem* (2019) recorded the highest prevalence of *Entercococcus faecalis* in gills (93.2%) followed by liver (64.4%) and kidney (66.1%).

Conculsions

infection Enterococcus faecalis flourished in Clarias garipinus fish farms during summer season so, of adjustment water criteria especially temperature has become a Clarias must in gariepinus aquacultures to avoid stresses which indeed predispose for bacterial diseases. Liver, kidney and gills are affected organs with E. faecalis. the highest Liver was organ harboring bacteria followed by kidney then gills. So, we recommend using immunostimmulants from the onset of the farming period to avoid E. feaclais in Clarias gariepinis farms.

Refrences

Abdel-Naiem, S.N. (2019). Studies on Streptococcosis in some marine and fresh water fishes. Thesis(Mscv) Department of aquaculture diseases control Suez Canal University.

Abou El-Gheit, E.-S.N. (2005). *Streptococcus* infections among farmed and wild tilapia fish in Egypt. The Egyptian Journal of Experimental Biology (Zoology) 1, 1-7.

Abou Zeid, M.A.M., Abd El-Hady, A.M.H. and Gad, M.D. (2019). Molecular detection of virulence and antibiotic resistance genes in Enterococcus faecalis isolated from diseased tilapia fish. Animal Health Research Journal 7 (5), 81-95.

Araújo, A., Grassotti, T., and Frazzon, A. (2020a). Characterization of *Enterococcus* spp. isolated from a fish farming environment in southern Brazil. Brazilian Journal of Biology *81*, 954-961.

Araújo, A.J.G.d., Grassotti, T.T., and Frazzon, A.P.G. (2020b). Characterization of *Enterococcus* spp. isolated from a fish farming environment in southern Brazil. Brazilian Journal of Biology *81*, 954-961.

Arumugam, U., Stalin, N., and Rebecca, G.P. (2017). Isolation, molecular identification and antibiotic resistance of *Enterococcus faecalis* from diseased Tilapia. Int J Curr Microbiol Appl Sci 6, 136-146.

Austin, B., and Austin, D.A.(2012).Aeromonadaceaerepresentative(Aeromonassalmonicida).In Bacterial FishPathogens (Springer), pp. 1.228-47

Austin, B., and Austin, D.A. (2016). Bacterial fish pathogens: disease of farmed and wild fish (Springer)

Austin, B., Austin, D.A., Austin, B., and Austin, D.A. (2012). Bacterial fish pathogens, Vol 481 (Springer.(

Bektaş, Z.H., UÇar, F.B., and Savaşer, S. (2017). Isolation and identification of *Streptococcus parauberis* from freshwater fish in Turkey. Journal of Limnology and Freshwater Fisheries Research *3*, 175-182.

BRR, A.H., and Basyoni, S.R. (2005). contamination of *clarias gariepinus* fish with psychrotrophs particularly aeromonas species. Kafrelsheikh Veterinary Medical Journal *3*, 29-42.

Buller, N.B. (2004). Bacteria from fish and other aquatic animals: a practical identification manual (Cabi).

Cetinkaya, Y., Falk, P., and Mayhall, C.G. (2000). Vancomycin-resistant enterococci. Clinical microbiology reviews *13*, 686-707.

Creti, R., Imperi, M., Bertuccini, L., Fabretti, F., Orefici, G., Di Rosa, R., and Baldassarri, L. virulence (2004): Survey for determinants among Enterococcus faecalis isolated from different sources. Journal of medical microbiology, 53(1), 13-20.

Das, A., Acharya, S., Behera, B., Paria, P., Bhowmick, S., Parida, P., and Das, B. (2018). Isolation, identification and characterization of *Klebsiella pneumoniae* from infected farmed Indian Major Carp *Labeo rohita* (Hamilton 1822) in West Bengal, India. Aquaculture 482, 111-116.

Eissa, I., El Lamei, M., Ismail, T., Youssef, F., and Mansour, S. (2016). Advanced Studies for Diagnosis of Aeromonas Septicemia in *Oreochromis Niloticus*. Suez Canal Veterinary Medical Journal SCVMJ 21.233-221, Elgohary, I., Eissa, A.E., Fadel, N.G., Ibrahim Abd Elatief, J., and Mahmoud. M.A. (2021). Bacteriological, molecular. and pathological studies on the Grambacteria positive Aerococcus viridans and Enterococcus faecalis and their effects on Oreochromis niloticus in Egyptian fish farms. Aquaculture Research 52, 2220-2232.

Food, and Nations, A.O.o.t.U. (2016). The State of World Fisheries and Aquaculture 2016 (United Nations).

Francis-Flovd, R. and Yanong, R. (2013): Streptococcal Infections of Fish. EDIS of IFAS; Circular 57, one of a series of the Fisheries and Aquatic Sciences Department, Florida Cooperative Extension Service, Institute of Food and Agricultural Sciences, University of EDIS website Florida. at http://edis.ifas.ufl.edu.

Horsley, H., Malone-Lee, J., Holland, D., Tuz, M., Hibbert, A., Kelsey, M., Kupelian, A., and Rohn, J.L. (2013). *Enterococcusfaecalis* subverts and invades the host urothelium in patients with chronic urinary tract infection. PloS one 8, e83637.

Ikpi, G., and Offem, B. (2011). Bacterial infection of mudfish *Clarias gariepinus* (Siluriformes: Clariidae) fingerlings in tropical nursery ponds. Revista de biologia tropical *59*, 751-759.

Khalil,R.H., andAbdel-Latif,H.M.(2016).MolecularIdentification of Extended Spectrum

B-Lactamase (Esβl) Producing Klebsiell.Abbassa Int. J. Aqua., 9 (2) 401- 423

Klesius, P., and Pridgeon, J. (2011). Live attenuated bacterial vaccines in aquaculture. Paper presented at: Proceedings of the 9th International Symposium on Tilapia in Aquaculture.

Lebreton, F., Willems, R.J., and Gilmore, M.S. (2014). *Enterococcus* diversity, origins in nature, and gut colonization. Enterococci: from commensals to leading causes of drug resistant infection.

Oladosu-Ajayi, R., George, F., Obasa, S., Ajayi, A., and Bankole, M. (2011). Bacterial load, composition and succession in the African catfish, *Clarias gariepinus* (Burchell, 1822) held at ambient temperatures. Researcher *3*, 67-73.

Onyekwelu, I., Anyadike, C.C., Ossai, N.I., Nwoke, O.A., and Ndulue, E.L. (2020). Interrelationship between some morphometric parameters and bodyweight of tankbased cultured African catfish (*Clarias* gariepinus Burchell, 1822). Aquaculture and Fisheries.

Osuntokun, O.T., Muniru, A.A., and Morenike, K.T. (2020).Bacteriological Assessment of African Catfish (*Clarias gariepinus*) Isolated from Earthen and Concrete Fish Pond. Asian Journal of Biochemistry. Genetics and Molecular Biology, 17-34.

Pridgeon, J.W., and Klesius, P.H. (2012). Major bacterial diseases in aquaculture and their vaccine development. Anim Sci Rev 7, 1-16. Rizkiantino, R., Wibawan, I., Pasaribu, F., Soejoedono, R., Arnafia, W., Ulyama, V., and Wibowo, D. (2020). Isolation and characterization of the *Enterococcus faecalis* strain isolated from red tilapia (*Oreochromis hybrid*) in Indonesia: A preliminary report. Survey in Fisheries Sciences 7, 27-42.

Sakandar, H.A., Usman, K., and Imran, M. (2018). Isolation and characterization of gluten-degrading *Enterococcus mundtii* and Wickerhamomyces anomalus, potential probiotic strains from indigenously fermented sourdough (Khamir). LWT 91, 271-277.

Sambrook, J., Fritsch, E., and Maniatis, T. (1989). Molecular Cloning. Section 16.32–16.40 (Cold Spring Harbor, NY: Cold Spring Harbor Laboratory.(

Sebastião, F., Furlan, L., Hashimoto, D., and Pilarski, F. (2015 .(Identification of bacterial fish pathogens in Brazil by direct colony PCR and 16S rRNA gene sequencing. Advances in Microbiology 5, 409.

Sebastião, F., Lemos, E.M., and Pilarski, F. (2018). Development of an absolute quantitative Real-Time PCR (qPCR) for the diagnosis of *Aeromonas hydrophila* infections in fish. Acta Scientific Microbiology 1, 23-29.

Shadyeva, L., Romanova, E., Romanov, V., Spirina, E., Lyubomirova, V., Shlenkina, T., and Fatkudinova, Y. (2019). Forecast of the nutritional value of catfish (*Clarias gariepinus*) in the spawning period. Paper presented at: IOP Conference Series: Earth and Environmental Science (IOP Publishing.(

Sharifuzzaman, S., Abbass, A., Tinsley, J.W., and Austin, B. (2011). Subcellular components of probiotics Kocuria SM1 and Rhodococcus SM₂ induce protective immunity in rainbow (Oncorhynchus mvkiss. trout Walbaum) against Vibrio anguillarum. Fish shellfish & immunology 30, 347-353.

Shields, P., and Cathcart, L. (2010). Oxidase test protocol.

Sipos, D.K., Bakos, K., Ősz, Á., Hegyi, Á., Müller ,T., Urbányi, B., and Kovács, B. (2019). Development and characterization of 49 novel microsatellite markers in the African catfish, *Clarias gariepinus* (Burchell, 1822). Molecular biology reports *46*, 6599-6608.

Siti-Zahrah, A., Padilah, B., Azila, R., Rimatulhana, A., and Shahidan, H. (2008). Multiple streptococcal species infection in cage-cultured red tilapia but showing similar clinical signs. Diseases in Asian Aquaculture VI Manila: Fish Health Section, Asian Fisheries Society 2008, 313-320.

Søgaard, M ,.Hansen, D.S., Fiandaca, M.J., Stender, H., and Schønheyder, H.C. (2007). Peptide nucleic acid fluorescence in situ hybridization for rapid detection of *Klebsiella pneumoniae* from positive blood cultures. Journal of medical microbiology *56*, 914-917. Sørensen, T.L., Blom, M., Monnet, D.L., Frimodt-Møller, N., Poulsen, R.L., and Espersen, F. (2001). Transient intestinal carriage after ingestion of antibioticresistant *Enterococcus faecium* from chicken and pork. New England Journal of Medicine *345*, 1161-11.66

E., Abdelrazek, S.M.. Soto. Basbas, C., Duignan, P.J., Rios, C., and Bvrne, B.A. (2020). Environmental persistence and susceptibility disinfectant of Klebsiella pneumoniae recovered from pinnipeds stranded on the California Coast. Veterinary microbiology 241, 108554.

Stratev, D., Stoev, S., Vashin, I., and Daskalov, H. (2015). Some varieties of pathological changes in experimental infection of carps (*Cyprinus carpio*) with Aeromonas hydrophila. Journal of Aquaculture Engineering and Fisheries Research .202-191,1

Stratev, D., and Vashin, I. (2014). *Aeromonas hydrophila* sensitivity to disinfectants. Journal of FisheriesSciences com 8, 324.

Sudheesh, P.S., Al-Ghabshi, A., Al-Mazrooei, N., and Al-Habsi, S. (2012). Comparative pathogenomics of bacteria causing infectious diseases in fish. International journal of evolutionary biology 2012.

Torky, A., Soliman, K., El-Ashram, A., and El-Refaee, A. (2006). Studies on Streptococcal infections among cultured fresh water fishes with special reference to its diagnosis by Polymerase Chain Reaction test.

Udeze, A., Talatu, M., Ezediokpu, M., Nwanze, J., Onoh, C., and Okonko, I. (2012). The effect of *Klebsiella pneumoniae* on catfish *(Clarias gariepinus).* Researcher 4, 51-59.

الملخص العربي عدوى المكورات المعوية البرازية في أسماك القرموط المستزرع من محافظة الإسماعيلية الشيماء عيد1 ، حسناء الششتاوي² ، فاطمه يوسف³ مديرية الطب البيطري بالإسماعيلية، ²قسم امراض ورعاية الإسماك، كلية الطب البيطري، جامعة قناة السويس، تمعهد بحوث صحة الحيوان، قسم الباثولوجيا

الأسماك عرضة للإصابة بالأمراض المعدية التي تسببها مجموعة متنوعة من مسببات الأمراض البكتيرية المتميزة نسبيًا. هدفت هذه الدراسة إلى عزل وتعريف بكتيريا Senterococcus faecalis في القرموط المتنزرع (Clarias gariepinus) والتعرف على تأثير ها على الاستزراع السمكي. لهذا الغرض ، تم جمع 200 نوع من أنواع كلارياس غاريبينوس المحتضرة والميتة حديثًا بشكل عشوائي من المزارع السمكية الخاصة في محافظة الإسماعيلية. تم فحص العلامات السريرية وآفات ما بعد الوفاة وعزل والتعرف على غلم محافظة الإسماعيلية. تم فحص العلامات السريرية وآفات ما بعد الوفاة وعزل والتعرف على وتعريف المتزراع السمكي. لهذا الغرض ، تم جمع محافظة الإسماعيلية. تم فحص العلامات السريرية وآفات ما بعد الوفاة وعزل والتعرف على وضلات ما بعد الوفاة وعزل والتعرف على وعضلات متعسنة معلى المحاصرة والميتة حديثًا بشكل عشوائي من المزارع السمكية الخاصة وعن حوافظة الإسماعيلية. تم فحص العلامات السريرية وآفات ما بعد الوفاة وعزل والتعرف على وعضلات متعسنة على المحاصرة واحمرار في قاعدة الزعانف وتضخم الكبد واحتقان المحلى وعضلات متعسنة على الخاصرة واحمرار في قاعدة الزعانف وتضخم الكبد واحتقان المحلي وعضلات متعسنة على المحال واحتقان الكلى وعضلات متعسنة على الخاصرة واحمرار في قاعدة الزعانف وتضخم الكبد واحتقان الطحال واحتقان الكلى وعضلات متعسنة على المعامرة واحمرار في قاعدة الزعانف وتضخم الكبد واحتقان المحال واحتقان الكلى وعضلات متعسنة على المنتفخة. أظهرت نتائج التحاليل الجرثومية (53٪) من بكتيريا (11.32). أظهرت نتائج والتهاب القلب والأمعاء المنتفخة. أظهرت نتائج التحاليل الجرثومية (55٪) من بكتيريا روحالي الحريف التعريف الحري أولي انتشار في الميان (20.3%)، بينما كان أدنى انتشار في الشتاء (20.1%). أظهرت نتائج التعريف الجريئي أن جميع العزلات تحتوي على جين 1334 ما مان ولي الحرال في المرت الجريثومية (59.3%) من بكتيريا (20.3%). المعرب نتائج التعريف الجريفي أولي التشاء في الميان الحرال في المرات التعريف الجريئي أن جميع العزلات تحتوي على جين 1334 ما ما ما ما الحرار في المرت ال حرال في التعرب التعربي أولي التربي أولي التراب والع في التريون المراض التعريف الحري الحديد الجريئي المسبات الأمراض المراض المربي الحديد الحريئي الحديد الحراض والغري التحديد المري الحدين الأمراض المول ما محولي التحديد المريئي المراض ا