Journal of Recent Advances in Medicine



Ophthalmology

Original Article

Effects of preservative-free and preservative prostaglandin analogs on ocular surface by impression cytology in glaucoma patients

Shahenda M. Mohamed¹, Asmaa M. Gamal El-Deen², Amany I. Abosaif³, Naglaa A. El-Koussy²

¹Ophthalmology Department, Faculty of Medicine, Zagazig University, Egypt.

² Ophthalmology Department, Faculty of Medicine for Girls, Cairo, Al-Azhar University, Egypt.

³ Histopathology Department, Faculty of Medicine for Girls, Cairo, Al-Azhar University, Egypt.

ABSTRACT

Background: Glaucoma represents a significant health problem and is an important cause of blindness worldwide. In order to delay the onset of advanced irreversible optic nerve injury and visual field abnormalities, topical medication treatment is typically used as first-line therapy.

Objectives: To compare the effects of preservative-free and preservative-containing prostaglandin analogs on ocular surface by using impression cytology (IC) in newly diagnosed primary open angle glaucoma (POAG) patients.

Methodology: A prospective randomized controlled clinical trial was done on 60 eyes of 30 patients with POAG and randomly divided into group A (n = 30) received preservative- free prostaglandin analogs and group B (n = 30) received preservative-containing prostaglandin analogs.

Results: Clinical assessment of ocular surface features showed a significant difference between two study groups after 3 months of treatment. Schirmer test, tear film break up time (TBUT) and Fluorescein corneal staining (P<0.001). IC was significantly different between the two groups (P < 0.001). Also, the ocular surface disease index (OSDI) questionnaire score was significantly different between the two groups (P < 0.001). There was a significant difference in intra ocular pressure (IOP) between the two study groups (P=0.018).

Conclusion: Our study concluded that glaucoma patients treated with preservative-free prostaglandin analogs have less ocular surface side effects than those treated with preservative-containing prostaglandin analogs. This finding suggests improving the tolerability of the topical medications that reflected on the patient compliance, efficacy of treatment, and control of glaucoma.

JRAM 2023; 4(1:) 65-73

Keywords: Primary open angle glaucoma, tear film breakup time test, impression cytology, prostaglandin analogs, preservative-free antiglucoma.

Submission Date: 6 December 2022

Acceptance Date: 18 January 2023

Corresponding author: Shahenda Mohamed Mohamed, Ophthalmology department, Faculty of Medicine, Zagazig University, Egypt. **Tel:** 01099766426. **E-mail:** d.cheetos2010@gmail.com

Please cite this article as: Mohamed SM, Gamal El-Deen AM, Abosaif AI, and El-Koussy NA. Effects of preservative-free and preservative prostaglandin analogs on ocular surface by impression cytology in glaucoma patients. JRAM 2023; 4(1): 65-73. DOI: 10.21608/jram.2023.178388.1192

INTRODUCTION

Glaucoma is a serious disease and a leading cause of blindness in the world. In order to delay the onset of advanced irreversible optic nerve injury and visual field abnormalities, topical medication treatment is typically used as first-line therapy^[1]. Glaucoma drugs' lifespan are increased by the addition of preservatives. Some studies revealed that their detergent characteristics facilitated the penetration of the glaucoma drops' active components. Moreover, it has powerful bactericidal and fungicidal

properties that can reduce the development of pathogenic organisms ^[2]. Benzoalkonium chloride (BAK) might cause harmful effects include a worsening of dry eyes and a minor inflammatory reaction in the epithelial cells of the conjunctiva and cornea. Additionally, it may result in tear film instability, decreased tear secretion, impaired Schirmer's test, accelerated tear evaporation, shortened tear film break up time(TBUT), apoptotic of conjunctival cells, destruction of corneal epithelial cells and damage

of conjunctival goblet cells ^[3]. Conjunctiva is a semipermeable natural barrier to topical medications. In response to stressful conditions ,the conjunctiva gets irritated, loses its vascularization, and displays a range of metaplasia, including the loss of goblet cells along with stratification and keratinization. Ocular toxicity symptoms including superficial punctate keratitis are a sign of persistent cell injury ^[4]. Impression cytology (IC)was regarded as a secure, non-invasive technique. It is simple to repeat and may be used to diagnose and track progress at the cellular level caused by a variety of diseases. The principle IC is to collect epithelial samples by affixing cellulose filter paper to the conjunctival surface. It examines the cytological level of conjunctival surfaces. This approach aims to assess a variety of the ocular surface according to the cell morphology of the conjunctival epithelium, the ratio of cytoplasm nucleus and the goblet cell density ^[5]. The aim of this work is to compare the effects of preservative-free and preservativecontaining BAK prostaglandin analogs (PGAs) on ocular surface by using IC in newly diagnosed primary open angle glaucoma (POAG) patients.

PATIENT AND METHODS

A Prospective randomized controlled clinical trial was performed at the ophthalmology department and Histopathology department, Al-Zahraa University Hospital, Al-Azhar University from September 2021 to April 2022. This study was approved by the Ethics Board of Al Azhar University and was conducted in accordance with the World Medical Association Declaration of Helsinki Guidelines. All participants received a full explanation about the study with informed consent was obtained. Study population: The study included 60 eyes of 30 newly diagnosed POAGwho randomly divided into two groups:

- **Group A (30 eyes):** received preservative-free PGAs eye drop Tafluprost 0.015% (Taflupro; Orchidia ,Pharmaceuticals Industries ,Cairo, Egypt).
- **Group B (30 eyes):** received preservativecontaining PGAs eye drop Latanoprost 0.005% (Ioprost; Orchidia, Pharmaceuticals Industries, Cairo, Egypt).

Inclusion criteria: Age between 40 and 70 years old and patients newly diagnosed with POAG.

Exclusion criteria: Patients younger than 40 or older than 70, patient incompliant for treatment or follow up, patient received other topical ocular treatment, history of ocular surgery, ocular surface diseases, collagen Vascular disease, hypersensitivity to therapy, contact lenses wearer, allergic conjunctivitis, ocular surgery within 3 months prior to the study, corneal abnormalities affecting tonometry including refractive corneal surge.

Methods

Every patient was scheduled for 4 visits throughout the study: a baseline visit, visits at 30, 60, and 90 days of therapy.

At baseline visit, Patients underwent full clinical examination including:

Detailed medical and surgical history of the patient about family history of glaucoma, history of receiving any topical or systemic treatment previously and history of symptoms of dryness like burning, stinging, foreign body sensation, tearing, or itching were taken.

Measurement of best corrected visual acuity (BCVA), full ophthalmological examination by TOPCON slitlamp bio-microscopy using +90 D noncontact lens. , intra ocular pressure (IOP) measurement was done using Gold mannapplanation tonometer.

Examination of anterior chamber angle using Gonio lens 3mirror; after installation of topical anesthesia, the angle was examined for its width and presence of pigmentation ,angle grades were classified according to the Shaffer-Etienne scale, based on the visibility of angle structures and giving numerical grade (0-4) to each angle with corresponding anatomical description. Angle should be graded 3 or 4 for diagnosis of POAG.

Investigations include; Field of vision (Automated perimetry central 24-2) using Humphery Field Analyzer (HFA, Carl Zeiss Meditec, Jena, Germany), spectral-domain optical coherence tomography (OCT) of the optic disc using RTVue XR Avanti instrument (AngioVue; optoVue, Inc, Fremont, Californi, USA), were done for every patient at the base line visit.

Recording symptoms and signs of Ocular surface disease as follow: Ocular symptoms including: tears, itching, foreign body feeling, irritation, burning, and dry eye sensation. The ocular surface disease index(OSDI) questionnaire organized into three parts. Questions regarding ocular symptoms of dry eye syndrome, ocular symptoms when reading or watching television, and questions about ocular symptoms brought on by environmental variables make up the first category of questions. The OSDI questionnaire was rated on a scale from 0 to 4, where 0 denotes never, 1; represents the majority of the time, and 4; represents always^[6].

Ocular signs including

Schirmer 1 test: Measures the amount of total tear flow that are produced when a filter sheet is inserted into the conjunctival sac at the intersection of the middle and lateral 1/3 of the lower eyelid. The amount of sheet wet by tear during 5 minutes was measured in millimeters. Normal;>10 mm soaking of the paper, moderate; 6-10 mm soaking of the paper and sever ;3-5 mm soaking of the paper ^[7].

TBUT: Using a fluorescein paper dipped in a drop of normal saline, a little amount of fluorescein was inserted into the inferior fornix. The patient was instructed to maintain open eyelids after a few blinks, and the time between the last completed blink and the first black point, or breakage of the tear film, which observed through the use of a cobalt blue filters, was noted. Normal; >10sec; Moderate; Severe; 6-10sec; and 5 sec ^[8].

Fluorescein corneal staining: Assessing corneal epitheliopathy. Using a scale of 0-3, the van Bijsterveld grading method was used to assess the amount and distribution of the spots. On the cornea and two exposed conjunctival zones, intensity was assessed using the VAN BIJSERVELD scale. Each zone is scored 0–3, with a maximum score of 9. (1 indicates no staining, 2 indicates significant staining, and 3 indicates extensive staining)^[9].

IC: After instillation of 0.4% benoxinate hydrochloride (Benox; International Pharmaceutical Industries Co.E.I.P.I.Co, Egypt), the conjunctival epithelium's outermost layers were removed from the ocular surface using 5 mm x 5 mm cellulose acetate filter paper (0.22 mm pore size), and the slides were stained with hematoxylin and eosin for examination under a light microscope. Grading by Nelson's grading system from 0 to III^[5]

- *Grade 0*: shows small and rounded epithelial cells with excessive in the no. of goblet cells.
- **Grade 1:** shows bigger and polygonal epithelial cells and decrease in the no. of goblet cells.
- *Grade* 2: shows much bigger and polygonal epithelial cells and few goblet cells.
- *Grade 3*: shows biggest epithelial cells with basophilic cytoplasm. The nucleus is small, picnotic and goblet cells are totally disappeared [10]

Statistical analysis

Recorded data were analyzed using the statistical package for social sciences, version 23.0 (SPSS Inc., Chicago, Illinois, USA). The quantitative data were presented as mean± standard deviation and ranges. Also qualitative variables were presented as number and percentages. Data were explored for normality using Kolmogorov-Smirnov and Shapiro-Wilk Test. Independent-samples t-test of significance was used when comparing between two means & Mann Whitney U test: was used for comparisons between two-group with non-parametric data. The Comparison between groups with qualitative data was done by using Chi-square test. The confidence interval was set to 95% and the margin of error accepted was set to 5%. So, the p-value was considered significant p- <0.05, and p >0.05 was considered insignificant.

RESULTS

Table (1): Comparison between group A	A and group B according to severity of glaucoma

Severity of glaucoma	Group A n =15 patients	Group B n =15 patients	Stat. test	p-value
Advanced	1 (6.6%)	2 (13.3%)	$\mathbf{X}^2 =$	
Early	7 (46.7%)	7 (46.7%)	$\mathbf{X} = 0.410$	0.815
Moderate	7 (46.7%)	6 (40.0%)	0.410	
	X ² : Chi-square	test		

Table (2) .	Comparison	hetween	group A	and	oroun R	hased	on IOP
Table (2) :	Comparison	Detween	group A	anu g	group D	Daseu	OII I'UF

IOP	Group A n = 30 eyes	Group B n = 30 eye	Stat. test	P-value
Baseline				
- Mean \pm SD	24.80±2.66	25.10±3.64	t = -0.364	0.717
- Range	20-29	15-32	t = 0.504	0.717
After 1 month				
- Mean \pm SD	20.34±2.88	22.11±1.85	t =2.832	0.006*
- Range	14-26	16-27	t -2.032	0.000
After 2 month				
- Mean \pm SD	18.20±2.97	$20.24{\pm}1.97$	t =3.135	0.003*
- Range	12-25	14-26	t =5.155	0.005
After 3 month				
- Mean \pm SD	16.17±3.35	18.03±2.51	t = 2.440	0.018*
- Range	10-23	12-22		0.010

t: t-Independent Sample t-test, * Significant p-value (<0.05), IOP: Intraocular pressure

Pretreatment of c1inical features	Group A n=30 eyes			p-value	
leatures	n (%)	n (%)			
TBUT					
- Normal	26 (86.7)	30 (100.0)			
- Moderate	4 (13.3)	0 (0.0)	$X^2 = 2.411$	0.121	
- Severe	0 (0.0)	0 (0.0)			
Schirmer test					
- Normal	26 (86.7)	30 (100.0)			
- Moderate	4 (13.3)	0 (0.0)	$X^2 = 2.411$	0.121	
- Severe	0 (0.0)	0 (0.0)			
F1uorescein stain					
- Normal	26 (86.7)	30 (100.0)			
- Moderate	4 (13.3)	0 (0.0)	$X^2 = 2.411$	0.121	
- Severe	0 (0.0)	0 (0.0)			
OSDI					
- Normal	22 (73.3)	20 (66.7)			
- Mild	8 (26.7)	10 (33.3)	$X^2 = 0.079$	0.778	
- Moderate	0 (0.0)	0 (0.0)	A = 0.079	0.778	
- Severe	0 (0.0)	0 (0.0)			
Impression cytology					
- Grade G1	26 (86.7)	30 100.0)			
- Grade G2	4 (13.3)	0 (0.0)	$X^2 = 2.411$	0.121	
- Grade G3	0 (0.0)	0 (0.0)			

Table ((3)	: Com	parison	between	grout) A 8	k grou	o B	pre-treatment	based	on clinical	features

X²: Chi-square test, * Significant p-value (<0.05)

In the present study, the two study groups did not have significant difference in glaucoma severity. Group A had 7(46.7%) mild cases similar to 7 (46.7%) in group B. In group A, there were 7 (46.7%) moderate cases and 1 (6.6%) severe case compared to 6 (40%) and 2 cases (13.3%) respectively in group B. P=0.0815 (table 1).

The two study groups did not differ significantly in term of Baseline IOP (p = 0.717) but the mean IOP was highly significantly lower in group A than in group B throughout the study period of follow up after 1 month (p = 0.006), 2 months (p = 0.003) and 3 months (p = 0.018) (table 2).

Regarding the clinical assessment of ocu1ar surface features in the two groups pretreatment there was not a significant difference, TBUT (p=0.121), Schirmer 1 test (p=0.121), Fluorescein stain (p=0.121), OSDI (p=0.778), IC (p=0.121) (table 3 and figure 1, 2).

Regarding the clinical assessment of ocular surface features in the two groups after 3months of treatment there was highly significant difference TBUT (p<0.001), Schirmer 1 test (p<0.001), F1uorescein stain (p<0.001), OSDI (p<0.001), and IC (p<0.001) (table 4 and figure 1, 2).

Table (4): Comparison between group A and group B post treatment based on clinical features

Post-treatment of clinical	Group A n =30 eyes	-		p-value	
features	n (%)				
TBUT					
- Normal	24 (80.0	4 (13.3)			
- Moderate	4 (13.3)	20 (66.7)	$X^2 = 26.952$	<0.001*	
- Severe	2 (6.7)	6 (20.0)			
Schirmer test					
- Normal	24 (80.0)	4 (13.3)			
- Moderate	4 (13.3)	20 (66.7)	$X^2 = 26.952$	< 0.001*	
- Severe	2 (6.7)	6 (20.0)			
Fluorescein stain					
- Normal	24 (80.0)	4 (13.3)			
- Moderate	4 (13.3)	20 (66.7)	$X^2 = 26.952$	< 0.001*	
- Severe	2 (6.7)	6 (20.0)			
OSDI					
- Normal	14 (46.7)	0 (0.0)			
- Mild	8 (26.7)	2 (6.7)	$X^2 = 31.400$	< 0.001*	
- Moderate	6 (20.0)	10 (33.3)	A = 31.400	<0.001	
- Severe	2 (6.6)	18 (60.0)			
Impression cytology					
- Grade G1	24 (80.0)	4 (13.3)			
- Grade G2	4 (13.3)	20 (66.7)	$X^2 = 26.952$	< 0.001*	
- Grade G3	2 (6.7)	6 (20.0) * Significant p-value (<0.05)			

 X^2 : Chi-square test, * Significant p-value (<0.05)

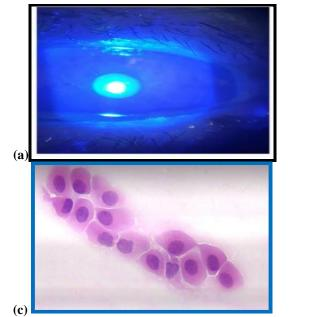

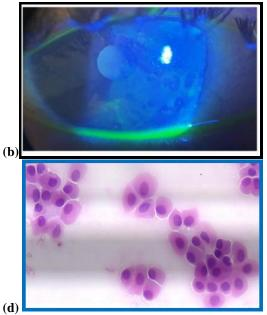

Figure(1):Images of Fluorescein stain in group A (a) pretreatment .(b) post treatment. Images of Impression cytology in group A (c) Pretreatment shows G1: small and polygonal cells with eosinophilic cytoplasm and bignucleus (H&E x200 magnification power). (d) Post treatment shows G1: small and polygonal cells with eosinophilic cytoplasm and bignucleus (H and E x200 magnification power).

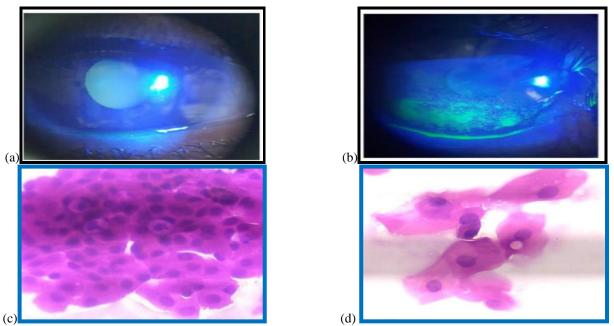

Figure (2):Images of fluorescein stain in group B (a) Pretreatment .(b) post treatment. Images of Impression cytology in group B (c) pretreatment shows G1: small and polygonal cells with eosinophilic cytoplasm and big nucleus (H&E x200 magnification power). (d) Post treatment shows G3:Biggest and polygonal cells with eosinophilic cytoplasm and small nucleus (H&E x200 magnification power).

DISCUSSION

Glaucoma requires long-term, typically life-long therapy because it is a symptomless but sight-threatening disease. Gaining patient agreement and persistence to treatment is essential if chronic deterioration and possible vision loss are to be prevented. While there are many obstacles to effective adherence, one of the biggest is drug side effects. Initial evidence indicates that treating SD in glaucoma patients can enhance their clinical outcome and early treatment adherence patterns are associated with improved long-term adherence. Therefore, improvements in the tolerability of topical glaucoma medications are likely to have a positive effect on adherence as well as the quality of life of patients ^[11].

The European Glaucoma Society (EGS) has authorized the use of PGAs as first-line glaucoma therapy due to their ability to effectively lower IOP and their wellestablished safety profile. These agents represent the basis of treatment for ocular hypertension and POAG^[12]. But most PGAs contain BAKas a preservative which is accused to be the cause of many ocular surface problems in patients receiving anti-glaucoma medications. In the present study, we aimed to clarify the effect of topical preservatives on ocular surface, and to compare the ocular surface adverse effects in patients receiving preservative-free and preservative-containing PGAs. In this study, regarding baseline IOP (mean± SD), no significant difference was found between the group received preservative-free PGAs (24.8±2.66) and the other group received preservative-containing PGAs (25.1 ± 2.364). After three months of follow up, every patient in our study had been assessed clinically and histologically to evaluate the efficacy of the drug in controlling IOP as a secondary outcome measure, and also to detect any side effect developed other than ocular surface effects.

Regarding the clinical evaluation of patient's ocular surface characteristics of the two groups in our study, Schirmer1 test was significantly different between the two groups (80% of patients who received preservativefree PGAs had normal values (>10mm wetting of the schirmer paper) compared with 13.3% in the other group (P < 0.001); while, (13.3%) of patients in the PF group showed moderate schirmer 1 test (≤ 10 mm wetting of the paper) and (6.7%) showed sever decrease in schirmer test (<5 mm wetting of schirmer paper) compared to (66.7% &20% respectively) in preservative group. Similar results were obtained by Uusitalo et al. [13] who found that the percentage of patients exhibiting abnormal schirmer test at baseline during latanoprost treatment was (71.5%), and at 6 and 12 weeks of treatment with PF tafluprost was (61.5%) & (59.4%) respectively (p = 0.003at 12 weeks).

Regarding TBUT test, the current results were significantly different among the two groups: 80% of patients received PF-PGAs had normal values (>10 seconds) compared to 13.3% of patients received preserved-PGAs (P value<0.001), in addition, 13.3% of patients received preserved-PGAs showed moderate (\leq 5 seconds) and 6.7% showed severe (immediate appearance of dry spot) dryness compared to (66.7% & 20% respectively) of patients received preserved-PGAs. In agreement, Leeet al. ^[14] showed that TBUT using

preserved-PGAs was proportionally worse to that using PF -PGAs (P=0.06).

Regarding fluorescein corneal staining we found that there were significant differences between the two groups :80% of patients received preservative-free PGAs (taflupro ED) had normal values compared to 13.3% of patients received preserved-PGAs (Ioprost ED) (P<0.001), 13,3% of patients received preserved-PGAs showed moderate increase in corneal staining score compared to 66,7% of patients received preserved-PGAs ,and 6.7% of patients of patients received preservativefree PGAs showed severe increase in corneal staining compared to 20% of patients received preserved. Also, Walimbe et al. ^[15] reveled similar result in his study as he found that inferior corneal staining score decreased significantly (P=0.003) when patients switched to BAKfree Latanoprost ophthalmic solution.

Regarding the histological assessment of ocular surface features, conjunctival samples were obtained by IC and analyzed by light microscopy using Nelson's grading scheme (grades 0-3), and we found that IC differed significantly between the two groups after three months of treatment (P < 0.001). Similarly, Cvenkel et al. ^[16]found that IC grade in patients received preservative-containing anti-glaucoma medications was significantly higher than the control group (P <0.001).

Concerning the OSDI Questionnaire in the two groups, the score was significantly different between the two groups (46.7% of patients in preservative-free group had normal OSDI score compared to 0% in preservative group, also, 26.7% of patients in preservative-free group had mild complaints in OSDI questionnaire, 20% had moderate complaints and 6.6% had sever complaints versus (6.7% &33.3% and 60.0% respectively) among preservative group (P value=0.001). Asieduand Abu [17] found that the mean OSDI value was considerably decreased in the BAK free travoprost 0.004% group opposed to the BAK preserved-latanoprost 0.005% group.

Regarding IOP follow up, both preservative and preservative-free groups reduced IOP significantly, but with follow-up preservative-free taflupro showed more IOP reduction than the other medication. As we noticed in our study that some side effects in the preservative-containing eye drops caused patients to miss days without putting the eye drop which may be the cause of difference in IOP control in both groups. in agreement, Konstas et al. ^[18] found that comparing PF-tafluprost treatment to preserved latanoprost, PF-tafluprost showed statistically higher 24-hour efficacy and increased tolerability. It also resulted in a higher decrease in the mean, peak, and fluctuation of the 24-hour IOP, incvolving the 02:00 and 06:00 time periods (P< 0.05).

CONCLUSION

Glaucoma patients treated with PF-PGAs have less ocular surface side effects than those treated with preservative-containing PGAs. This may increase the tolerability of the topical medications which may be reflected on the patient compliance, efficacy of treatment, and control of glaucoma.

Funding: No fund

Conflicts of Interest: The authors declare no conflicts of interest regarding the publication of this paper.

REFERENCES

- 1. Verde J, Lee D and Agahan A. Effects of Topical Timolol and Latanoprost by Tear Film Evaluation and Impression Cytology. Ophthalmol Case Rep. 2017;01(01).
- Steven D, Alaghband P and Lim K. Preservatives in glaucoma medication. Br J Ophthalmol. 2018;102(11):1497-1503.
- Chamard C, Larrieu S, Baudouin C, Bron A, Villain M and Daien V. Preservative-free versus preserved glaucoma eye drops and occurrence of glaucoma surgery. A retrospective study based on the French national health insurance information system, 2008-2016. ActaOphthalmol. 2020; 98(7).
- 4. **Zhu S, Wang D and Han J.** Effect of a Topical Combination of Latanoprost and Pranoprofen on Intraocular Pressure and the Ocular Surface in Open-Angle Glaucoma Patients. J Ophthalmol. 2018; 1-7.
- 5. **Turan G, Oltulu P and Oltulu R.** The Use of Impression Cytology in Ocular Surface Diseases. Selcuk Tip Dergisi. 2019;1(35):43-46. (English summary).
- Calonge M, Pinto-Fraga J, González-García MJ, Enríquez-de-Salamanca A ,López-de la Rosa A, Fernández I, et al. Effects of the external environment on dry eye disease. IntOphthalmolClin. 2017;57(2):23-40.
- 7. **Suphakasem S, Lekskul M and Rangsin R.** Assessment of different wetting time and paper strip size of Schirmer test in dry eye patients. J Med Assoc Thai. 2012;95:107-110.
- 8. Savini G, Prabhawasat P and Kojima T. The challenge of dry eye diagnosis. ClinOphthalmol. 2008;2(1):31-55.
- Pellegrini M, Bernabei F, Moscardelli F, Vagge A, Scotto R, Bovone C, et al. Assessment of Corneal Fluorescein Staining in Different Dry Eye Subtypes Using Digital Image Analysis. Transl Vis Sci Technol. 2019;8(6):34-36.
- Nelson JD. Ocular surface impression using a cellulose acetate filter material. Arch Ophthalmol. 2012;27: 67–69.
- 11. **Thygesen J.** Glaucoma therapy: preservative-free for all? ClinOphthalmol. 2018;12:707-717.

- 12. Orme M, Collins S, Dakin H,Kelly S and Loftus J. Mixed treatment comparison and meta-regression of the efficacy and safety of prostaglandin analogues and comparators for primary open-angle glaucoma and ocular hypertension.Curr Med Res Opin. 2010;26(3):511-528.
- 13. Uusitalo H, Chen E, Pfeiffer N, Brignole-Baudouin F, Kaarniranta K, Leino M, et al. Switching from a preserved to a preservative-free prostaglandin preparation in topical glaucoma medication. ActaOphthalmol. 2010;88(3):329-336.
- 14. Lee W, Lee S, Bae H,Kim CY and Seong GJ. Efficacy and tolerability of preservative-free 0.0015% tafluprost in glaucoma patients: a prospective crossover study. BMC Ophthalmol. 2017;17(1).
- 15. Walimbe T, Chelerkar V, Bhagat P, Markus C, Joshi A and Raut A .Effect of benzalkonium chloride-free latanoprost ophthalmic solution on

ocular surface in patients with glaucoma. ClinOphthalmol. 2016;10:821-827.

- Cvenkel B, Štunf Š, KirbišIS and Strojan Fležar M. Symptoms and signs of ocular surface disease related to topical medication in patients with glaucoma. ClinOphthalmol. 2015;9:625-628.
- 17. AsieduK and Abu SL. The impact of topical intraocular pressure lowering medications on the ocular surface of glaucoma patients: A review. J CurrOphthalmol. 2019;31(1):8-15.
- 18. Konstas AG, Boboridis KG, Kapis P, Marinopoulos K, Voudouragkaki IC, Panayiotou D, et al. 24-Hour Efficacy and Ocular Surface Health with Preservative-Free Tafluprost Alone and in Conjunction with Preservative-Free Dorzolamide/Timolol Fixed Combination in Open-Angle Glaucoma Patients Insufficiently Controlled with Preserved LatanoprostMonotherapy. AdvTher. 2017;34(1):221-235.

الملخص العربى

تأثير قطرات نظائر البروستاجلاندين الخالية وذات المواد الحافظة على سطح العين بواسطه علم الخلايا الانطباعي في مرضى الجلوكوما شاهنده محمد محمد ¹، أسماء محمد جمال الدين²، أمانى ابراهيم أحمد أبوسيف³، نجلاء على القوصى² أقسم طب وجراحه العيون، كلية طب، جامعه الزقازيق، جمهورية مصر العربية. ²قسم طب وجراحة العيون، كلية طب بنات، القاهرة، جامعة الاز هر، جمهورية مصر العربية. ³قسم الهستولوجي، كلية طب بنات، القاهرة، جامعة الاز هر، جمهورية مصر العربية.

ملخص البحث

الخلفية: تمثل الجلوكوما مشكلة صحية كبيرة وهو من أهم أسباب العمى في جميع أنحاء العالم. يعتبر العلاج الطبي وسيلة فعالة للسيطرة على الجلوكوما في مرحلته الأولية. يستخدم العلاج الطبي الدوائي الموضعي بشكل أساسي كاختيار أول لتجنب ظهور المزيد من التلف الذي لا رجعة فيه في العصب البصري و عيوب المجال البصري.

الهدف: مقارنة تأثير قطرات نظائر البروستاجلاندين الخالية من المواد الحافظة والتي تحتوي على مواد حافظة (بنزلكونيم كلوريد) على سطح العين بواسطه علم الخلايا الانطباعي في مرضى تم تشخصهم حديثا ب جلوكوما الزاوية المفتوحة الأولية.

ا**لطرق:** تمت الدراسة على 60 عين ل 30 مريض تم تشخيصهم حديثا بجلوكوما الزاوية المفتوحة، تم تقسيمهم عشوائيا لمجموعتين، مجموعه أ (30 عين) استخدموا قطرة مشتقات البروستاجلاندين التي لا تحتوى على ماده حافظه و مجموعه ب(30 عين) استخدموا قطرة مشتقات البروستاجلاندين التي تحتوى على ماده حافظه.

النتائج: أظهر التقييم السريري لسطح العين فرقًا كبيرًا بين المجوعتين الدراسيتين بعد 3 أشهر من العلاج. اختبار شيرمر، وقت تكسير الغشاء الدمعى وصبغة الفلوريسين. كان علم الخلايا الانطباعى مختلفًا بشكل كبير بين المجموعتين. أيضً، كانت درجة استبيان مؤشر مرض سطح العين مختلفة بشكل كبير بين المجموعتين.

الاستنتاجات: إن مرضى الجلوكوما الذين عولجوا بنظائر البروستاجلاندين الخالية من المواد الحافظة لديهم آثار جانبية أقل على سطح العين من أولئك الذين عولجوا بنظائر البروستاجلاندين المحتوية على مواد حافظة. قد يزيد هذا من تحمل الأدوية الموضعية مما قد ينعكس على امتثال المريض وفعالية العلاج والسيطرة على الجلوكوما.

الكلمات المفتاحية: جلوكوما الزاوية المفتوحة الأولية، وقت تكسير الغشاء الدمعي، علم الخلايا الانطباعي، نظائر البروستاجلاندين، مضاد الجلوكوما خالي من المواد الحافظة_.

> ا**لباحث الرئيسي:** الأسم: شاهنده محمد محمد، قسم طب وجراحه العيون، كلية طب، جامعه الزقازيق، جمهورية مصر العربية. ا**لهاتف:**01099766426 البريد الالكتروني:d.cheetos2010@gmail.com