مجلة دراسات وبحوث التربية النوعية

Effect of Horsetail (Equisetum arvense) and Hollyhock (Alcea rosea) Leaves in Treatment of Kidney Functions Defects in Gentamicin-Induced Rats

Nehal A. Ghaffar

Lecturer of Nutrition and Food Sciences, Faculty of Specific Education, Zagazig University **Aziza H. Abd El zahir** Nutrition & Food Science Dept., Faculty of Home Economics, Menoufia



المجلة العلمية المحكمة لدراسات وبحوث التربية النوعية المجلد الثامن- العدد الرابع- مسلسل العدد (١٨)- أكتوبر ٢٠٢٢ رقم الإيداع بدار الكتب ٢٤٢٧٤ لسنة ٢٠١٦ ISSN-Print: 2356-8690 ISSN-Online: 2356-8690

موقع المجلة عبر بنك المعرفة المصري https://jsezu.journals.ekb.eg

البريد الإلكتروني للمجلة E-mail البريد الإلكتروني للمجلة JSROSE@foe.zu.edu.eg

المجلد الثامن- العدد الرابع- مسلسل العدد (١٨)- أكتوبر ٢٠٢٢

Effect of Horsetail (Equisetum arvense) and Hollyhock (Alcea rosea) Leaves in Treatment of Kidney Functions Defects in Gentamicin-Induced Rats

Nehal A. Ghaffar Lecturer of Nutrition and Food Sciences, Faculty of Specific Education, Zagazig University Aziza H. Abd El zahir Nutrition & Food Science Dept., Faculty of Home Economics, Menoufia

Abstract

A reduction in renal function has a major effect on metabolism and nutritional status. It has been discovered that several plants have antioxidant effects and can defend against experimental kidney toxicity. This study examined the effects of powdered 5% horsetail, 5% hollyhock and 5% mixtures of it on nephrotoxic rats. In this experiment was used 25 adult male albino rats weighing 150±10g. The rats were divided into 5 groups. Each group contains 5 rats. Gentamicin was administered intravenously to the other groups once daily for \forall days while one was kept as the (-ve) group. The following data were determined glucose level, serum liver enzymes (AST, ALT, and ALP), markers of kidney functions (urea, creatinine, uric acid), lipid profile (triglycerides, total cholesterol, VIDL-c, HDL-c, LDL-c), serum electrolyte (sodium, chloride and calcium) and histopathology of the kidney. Also, it was was determined phenolic compounds of horsetail & hollyhock. The results of HPLC showed that the horsetail contained higher bioactive compounds than hollyhock leaves. According to the results, rats' kidney, liver and lipid profiles were all enhanced by the combination of horsetail and hollyhock leaves powder. The best results were shown with the 5% mixture, which is advised for use as a beverage drink to improve kidney functioning. In conclusion: In the treatment of rats with renal failure, Horsetail and hollyhock leaves can be considered as potential therapeutic feeding programs.

Keywords: Horsetail, Hollyhock, Kidney disorder, Gentamicin.

Introduction:

The kidney is an important organ in the human body due to its great importance in filtration, metabolism and excretion of compounds, The kidneys plays a large role in maintaining normal blood pressure regulation of base - acid balance (Seely *et al.*, 2017). Also, the kidneys

works to get rid of the wastes of metabolism and absorption and have an effective role in excreting urine. Which include urea, phosphorus, ammonia, water, creatinine, potassium and sodium, deficiency of the hormone erythropoietin, which is produced by the kidneys, leads to severe anemia. Metabolism and nutritional status are greatly affected in the case of decreased kidney function (**Eknoyan** *et al.*, **2004**).

The common name for *Equisetum arvense* is horsetail, and it is a plant of the genus, characterized by regular vertical heads and branching stems, and a main stem of the plant is about 10 mm (Costa et al., 2012). Horsetail contains tannin, phytosterols, alkaloids, flavonoids, silicic acid, phenolic, petrosins, saponins, sterols, volatile oils, minerals, ascorbic acid, triterpenoids and phenol. It has a medicinal properties which used it to treat wounds, it has a high content of silica this property, combined with including the Staphylococcus aureus (Radulovic et al., 2006), its antiseptic activity against several bacterial agents, also, horsetail has been used in the past to treat arthritis, bleeding ulcers, and as an anti-cancer, horsetail is used in European pharmacopoeias, along with many other plants (Milovanovic et al., 2007). Equisetum arvense is used as an antihypoglycemic, diuretic, antiseptic, antioxidant, anti-inflammatory, vasorelaxant, hepatoprotective, and anti-nociceptive, further it helps improve bone disorders such as, bone wound healing & osteoporosis (Stajner et al., 2009). The studies have shown that horsetail has a protective effect on kidney disease (Ülle et al., 2018).

Pullaiah, (2006) Alcea rosea belongs to the family Malvaceae, the common name Hollyhock, all parts of this plant contain mucilage and are used in medicine . Alcea rosea has been used for many diseases, such as peptic ulceration, renal calculi, kidney disorders gastrointestinal skin cuts, ulcers, chest complaints, boils, abscesses, disorders. inflammatory conditions, asthma, and bronchitis. The flowers contain mucilage, starch and tannins (Nazeem et al., 2016). The purple portion of the flowers contains cyaniding, glucose and rhamnose, whereas the vellow portion has quercetin, kaempferol, isoquercitrin and kaempferol -3-glucoside, the fruits and leaves contain primary alcohols, cyclohexanol, limonene, phellandrene, and β -sitosterol, besides sucrose, glucose, galactose and mannose, also the leaves also contain p-tolualdehyde and α -terpenyl acetate, in addition to seeds, flowers and leaves of Egyptian plant contain palmitic, myristic, stearic, oleic, linoleic limonene, phellandrene, citral (**Hirofumi** *et al.*, **2012**). Hollyhock flowers have a role in improving glucose and triglyceride levels and kidney function (**Zhang** *et al.*, **2015**), Hollyhock roots significantly reduced the number of kidney calcium oxalate deposits (**Ahmadi** *et al.*, **2012**). The objective of this study was to investigate the effect of Horsetail (*Equisetum arvense*) and Hollyhock (*Alcea rosea*) leaves in the treatment of kidney functions defects in gentamicin- induced rats.

Materials and methods:

Plants:

Horsetail (*Equisetum arvense*) and hollyhock (*Alcea rosea*) were obtained from Agricultural Seed, Spices and Medicinal Plants Co (Harraz), Cairo, Egypt.

Gentamycin:

Gentamycin (amino-glycosides anti-biotics) was purchased from Technogen Chemical Company in Dokki, Giza, Egypt.

Rats:

Twenty-five (25) adult male albino rats of the Sprague Dawley strain, weighing ($150\pm10g$), were obtained from the Medical Insects Research Center in Doki, Cairo. In order to acclimatise, rats were fed a basal diet for one week at the animal research lab of Menoufia University in Egypt's College of Home Economics.

Methods

Plants preparation

Horsetail & hollyhock leaves were dried by air, the leaves were ground and made into a powder by using electric grinder and kept in dark, stoppered glass bottles in a cool, dry location and stored at 4°C until used according to **Russo(2001)**.

Phenolic compound identification:

A PDA model G1315B was used and an Agilent 1200 chromatograph, extracts from HPLC analysis were carried out, an RR Zorbax Eclipse Plus C18 column (1.8 μ m, 150 mm× 4.6 mm), an auto-sampler with model number G1313A, and a Bin pump of the G1312A type. Formic acid at 0.2% in water served as the mobile phase A, and acetonitrile served as the mobile phase B. Elution was performed at 0.95 ml min-1 with the following gradient program of solvent B: 0–20 min, 5-16 %; 20–28 min, 16-40 %; 28–32 min, 40-70 %; 32-36 min, 70-99 %; 36-45 min, 99 % and 45-46, min. 99-95 %.30. The injection had a (10 μ l)

volume. The detection of the compounds was accomplished using calibration curves generated by HPLC of pure standards for the wavelengths of 280 nm (for flavan-3-ols and derivatives of benzoic acid) and 360 nm (for derivatives of cinnamic acid and flavonols). The of HPLC method by **Radovanovic** *et al.*, (2010).

Induction of rats with impaired kidney:

Gentamicin (amino-glycosides anti-biotics) has been used for impairing kidney by 7-days intra-peritoneal injection of about (100 mg/kg body weight), during which nephrotoxicity occurred, according to **Farombi and Ekor (2006)**.

Basal diet:

The basal diet is prepared according to the following formula as mentioned by **AIN (1993)** as follow: Protein (14%), corn oil (4%), vitamins mixture (1%), mineral mixture (3.5%), choline chloride (0.2%), methionine (0.3%), cellulose (5%), and the remained is corn starch (28%). The ingredient of the employed vitamin blend was suggested by **Campbell (1963)** while the combination of salts utilised was created in accordance with **Hegsted** *et al.*, (1941).

Biological experimental design

Experimental Design :

In Shebin El-kom, Menoufia University's Faculty of Home Economics, the experiment was conducted. Rats were kept in sanitary conditions and kept in wire cages at room temperature. Biological experiments for this study were Ethically Approved by the Scientific Research Ethics Committee (Animal Care and Use). Approval#17- SREC-01-2022. After the adaptation period, rats were divided into the following groups:

Main group 1: The first main group (5 rats) Fed on a basal diet, as a negative control group.

The second main group: Gentamicin was injected (100 mg/ kg/ day) intravenously for 20 rats for 7 days. This group was subdivided into four groups (each five rats) to feed on the experimental diets for (4 weeks) according to; the following:

Group (2): Positive control group (untreated group fed on basal diet only).

Group (3): Fed on a diet containing 5% of horsetail.Group (4): Fed on a diet containing 5% hollyhock.

Group (5): Fed on a diet containing 5% of mix of horsetail and hollyhock.

Blood Samples

After 12 hours of fasting, blood samples were taken at the conclusion of the experiment utilising the abdominal aorta in which the rats were slaughtered while being ether anaesthetized. After allowing blood samples to coagulate at room temperature in clean, dry centrifuge tubes, the serum was separated by centrifuging the tubes for 10 minutes at 3000 rpm. For analysis, serum was properly extracted, put into cuvette tubes, and kept frozen at -20°C. The following variables were examined in all serum samples.

Determination of the activity of liver enzymes:

measurement of serum alkaline phosphates (Alp) by **Belfield and Goldberg (1971).** Glutamic pyruvic transaminase (ALT) & Glutamic oxaloacetic transaminases (AST) serums were determined by **Tietz** (1976) and Yound (1975) respectively.

Measurement of serum lipid:

Triglyceride was performed in accordance with **Fossati and Prencipe (1982)**. The measurement of total cholesterol was made by **Allen (1974)**. High-density lipoprotein (HDL-c) was measured by **Lopez** (1977). Low-density lipoprotein-cholesterol (LDL-c) & very low- density lipoprotein-cholesterol (VLDL-c) were measured by **Lee and Nieman (1996)** following is:

VLDL-c (mg/ dl) = Triglycerdes /5

LDL-c (mg/dl) = (TC - HDL-c) - VLDL-c.

Kidney functions parameters:

The enzymatic technique described for determining urea was used by **Patton and Crouch (1977)**. Creatinine was measured using the kinetic technique by **Henry (1974)**, and The method of measuring uric acid was used by **Schultz (1984)**.

Determination of electrolyte:

Serum sodium, chloride and calcium:

Serum sodium, chloride and calcium were measured according to the colorimetric method described by **Henry** (1974).

Histopathological examination

The kidney was separated from each rat and examined histopathologically according to **Bancroft** *et al.*, (2012).

Statistical analysis:

By employing a computerised costat software and a one-way ANOVA, the results were statistically examined. The results are presented as mean \pm SD. Differences between treatments at (P \leq 0.05) were considered significant. Sendcor and Cocharn , (1979).

Results

Identification of phenolics compounds in horsetail and hollyhock by HPLC

Data tabulated in Table (1) shows the identification of phenolic compounds of horsetail and hollyhock by using HPLC technique. It is obvious that the highest phenolic compounds identified in horsetail were recorded for chicoric acid, quercetin and caffeic acid. The values were 400.12, 320.80 and 290.00 mg/g, respectively. On the other hand, the lowest phenolic compounds identified in horsetail were recorded for gallic acid, 4-Hydroxybenzoic acid, and vanillic acid. The values were 0.95, 10.61 and 20.35 mg/g, respectively.

As for the hollyhock, data indicated that the highest phenolic compounds identified in hollyhock recorded for epicatechin, quercetin and gallic acid. The values were 31.16, 30.50 and 30.14 mg/g, respectively. On the other hand, the lowest phenolic compounds identified in hollyhock recorded for vanillin, vanillic acid and chlorogenic acid. The values were 0.56, 1.87 and 2.24 mg/g, respectively. While (kaempferol, vanillin, & chlorogenic acid), (caffeic acid, cinnamic acid, *P*-coumaric, rutin, chicoric acid and salicylic acid) did not detect at these conditions. These results agree with **Pallag** *et al.*, (2016) who reported that phenolics identified in these analyses were epicatechin, quercetin, catechin while the major phenolic acids were vanillic acid, caffeic acid, ferulic acid and p-coumaric acid. The results showed that extracts of *Equisetum arvense*, L. are rich sources of phenolic compounds.

Additionally, **Ammar** *et al.*, (2013) reported that the methanolic extracts of both aerial parts and flowers of *A. rosea*, Cav. are rich in phenolic compounds and have a prominent antioxidant activity. The antioxidant activity of both extracts may be attributed to their phenolic content.

Liver enzymes of rats fed on different experimental diets.

Table (2) indicated to significant increase in AST, ALT & ALP in the (+ve) control group as compared to the (-ve) control group, however,

all treated groups with herbs showed a significant decrease when compared with the (-ve) control group. Group 5 which was treated with 5% a mix of horsetail and hollyhock recorded the best results. These results agree with **Kim** *et al.*, (2004) who reported that hepatoprotective effect of the phenolic petrosins and flavonoids separated from *E. arvense* has been documented who suggested that using *E. arvense* would be useful for enhancing liver function. In addition, **Hussain** *et al.*, (2014) reported that *A. rosea's* traditional medicinal significance in liver damage is confirmed by the extract's potent hepatoprotective properties against acetaminophen-induced hepatotoxicity.

Kidney functions of rats fed on different experimental diets.

Table (3) showed a considerable improvement in kidney function metrics; including (uric acid, urea & creatinine) in the (+ve) control group compared with the (-ve) control group. All treated groups showed a decrease in these parameters. The best improvement was recorded by the group which treated with 5% a mix of horsetail and hollyhock. These results in agreement with These results are in agreement with previous study by **Eman and Zaenah**, (2020) who concluded that there was a significant decrease in the level of serum creatinine, urea and uric acid by using horsetail ethanolic extract, because its contain numerous alkaloids, petrosins flavonoids, phenol, phenolic sterols, triterpenoids, phytosterols, tannin, saponins, volatile oils.

Ghavami *et al.*, (2022) reported that the comparison to the control group, the mean serum concentrations of creatinine, BUN, sodium, potassium, and uric acid all significantly decreased in all experimental groups (P < 0.05).

Ülle et al., (2018) indicated that E. arvense showed a significant decrease in kidney function.

Determination of electrolyte:

Serum sodium, calcium and chloride:

Table (5) showed a significant decrease in serum sodium, calcium and chloride in the (+ve) group compared with the (-ve) control group. The best group was recorded for the treated with 5% a mix of horsetail and hollyhock. These results are in agree with **Mernosh** *et al.*, (2022) who reported that there was a significant increase in sodium and calcium, however, a considerable drop in rats receiving hollyhock therapy due to the plant's antioxidant properties such as, stearic, oleic, linoleic limonene and flavonoid.

Lipid profile of rats fed on different experimental diets.

Table (6) indicated that ; T.C, T.G, VLDL and LDL levels increased in the (+ve) control group compared with the (-ve) control group. Therefore, these levels were restored in the treated group with 5% a mix of horsetail and hollyhock, on the other hand HDL level decreased in the (+ve) control group compared with the (-ve) control group, the best mean value of HDL-c recorded for the group which treated with 5% a mix of horsetail and hollyhock. These results agree with **Myers** *et al.*, (2009) because of polyphenols help metabolize cholesterol and lipoprotein in the liver to reduce dietary cholesterol absorption, thus, the level of cholesterol in the plasma decreases. In addition to the herbs used contain polyphenols that affect apolipoproteins (apo) A and B, which that reduce plasma triglyceride levels (TG), the risk of heart disease, modify very low-density lipoprotein lipase (LPL) activity that causes a reduction in the amount of LDL in the blood.

III B C			
Phenolic	Concentration	Phenolic compounds	Concentration
compounds of	(mg/g)	ofhollyhock	(mg/g)
horsetail			
Gallic acid	0.95	Gallic acid	30.50
Caffeic acid	290.00	Caffeic acid	ND
Cinnamic acid	100.68	Cinnamic acid	ND
Vanillic acid	20.35	Vanillic acid	1.87
P-coumaric	60.31	P-coumaric	ND
Quercetin	320.80	Quercetin	30.14
Chlorogenic acid	ND	Chlorogenic acid	2.24
4-Hydroxybenzoic acid	10.61	4-ydroxybenzoic acid	4.36
Ferulic acid	270.41	Ferulic acid	3.20
Epicatechin	250.02	Epicatechin	31.16
Rutin	60.43	Rutin	ND
Vanillin	ND	Vanillin	0.56
Chicoric acid	400.12	Chicoric acid	ND
Kaempferol	ND	Kaempferol	12.15
Salicylic acid	90.71	Salicylic acid	ND

Cable (1): Identification of phenolics compounds in horsetail and hollyhock by	,
HPLC	

ND= Not detectable

مجلة دراسات وبحوث التربية النوعية

Groups	ALT (U/L)	AST (U/L)	ALP (U/L)	
	Mean ± SD	Mean ± SD	Mean ± SD	
Control -ve (G1)	$44.31^{e} \pm 1.53$	$70.96^{e} \pm 1.44$	105.48 ^e ±1.39	
Control +ve (G2)	$161.03^{\mathbf{a}}\pm0.73$	$252.72^{a} \pm 2.36$	251.55 ^a ± 2.00	
5% of horsetail (G3)	$103.50^{\circ} \pm 1.55$	$147.35^{\circ} \pm 1.50$	168.24° ±2.35	
5% hollyhock (G4)	$120.63^{b} \pm 1.57$	$188.49^{b} \pm 1.73$	$176.70^{b} \pm 2.15$	
Mix of horsetail and hollyhock 5% (G5)	$60.14^{\text{d}} \pm 1.06$	$144.03^{d} \pm 1.42$	$160.65^{d} \pm 1.42$	
LSD (p≤ 0.05)	1.78	2.29	2.62	

Means from separate litters in the same column are substantially different ($p \le 0.05$) Different.

Table (3): Kidney functions of rats fed on different experimental diets.

Groups	Creatinine Urea		Uric acid	
	(mg/dl)	(mg/dl)	(mg/dl)	
	Mean ± SD	Mean ± SD	Mean ± SD	
Control –ve (G1)	$0.48^{\text{e}} \pm 0.02$	$31.33^{e} \pm 1.11$	$3.77^{e} \pm 0.77$	
Control +ve (G2)	$1.42^{\mathbf{a}} \pm 0.01$	$91.38^{\mathbf{a}} \pm 1.07$	۹.• ^{Aa} ± ۱.66	
5%horsetail (G3)	$0.99^{\text{b}} \pm 0.05$	64.91 ^b ±1.40	$7.34^{\textbf{b}} \pm 0.37$	
5%hollyhock (G4)	$0.85^{c}\pm0.0$ Y	58.14 ^c ± 1.64	$6.12^{c} \pm 0.57$	
Mix of horsetail and	$0.\mathbf{7Vd}\pm0.01$	$44.40^{d} \pm 1.68$	$4.78^{\textbf{d}} \pm 0.35$	
hollyhock 5% (G5)				
LSD (p≤ 0.05)	0.04	1.87	1.15	

Means from separate litters in the same column are substantially different ($p \le 0.05$) Different.

 Table (5): Serum sodium, calcium and chloride

Groups	Sodium	calcium	chloride	
	(mg/dl)	(mg/dl)	(mg/dl)	
	Mean ± SD	Mean ± SD	Mean ± SD	
Control -ve (G1)	$145.05^{b} \pm 0.61$	$9.27^{\mathbf{a}} \pm 0.35$	$128.01^{a} \pm 2.48$	
Control +ve (G2)	$128.01^{d} \pm 1.74$	$7.39^{\textbf{b}} \pm 1.01$	$103.66^{\circ} \pm 2.15$	
5%horsetail (G3)	$139.38^{\circ} \pm 1.13$	$9.26^{\mathbf{a}} \pm 0.67$	$110.27^{b} \pm 1.12$	
5%hollyhock (G4)	$147.72^{\mathbf{a}} \pm 1.62$	$9.49^{\mathbf{a}} \pm 0.54$	$105.83^{\circ} \pm 1.21$	
Mix of horsetail and	$149.06^{a} \pm 2.11$	$10.12^{\mathbf{a}} \pm 0.56$	$103.36^{\circ} \pm 1.99$	
hollyhock 5% (G5)				
LSD (p≤ 0.05)	1.80	0.94	2.42	

Means from separate litters in the same column are substantially different ($p \le 0.05$) Different.

مجلة دراسات وبحوث التربية النوعية

Groups	T.C	T.G	HDL-c	LDL-c	VLDL-c
	(mg/dl)	(mg/dl)	(mg/dl)	(mg/dl)	(mg/dl)
	Mean ± SD	Mean ± SD	Mean ± SD	Mean ± SD	Mean ± SD
Control -ve (G1)	$107.06^{d} \pm 1.29$	$85.33^{\textbf{d}} \pm 2.06$	$49.68^{\mathbf{a}} \pm 1.83$	$40.31^{\text{e}} \pm 1.98$	$17.07^{\textbf{d}} \pm 0.42$
Control +ve (G2)	$232.40^{a} \pm 1.56$	$195.16^{a} \pm 1.51$	$45.60^{\mathbf{b}} \pm 1.34$	$147.77^{\mathbf{a}} \pm 1.51$	$39.03^{\mathbf{a}} \pm 0.30$
5%horsetail (G3)	$183.13^{b} \pm 1.68$	$121.40^{\circ} \pm 1.73$	$48.29^{\text{ab}} \pm 1.88$	$109.53^{\circ} \pm 3.01$	$24.28^{\text{c}} \pm 0.34$
5%hollyhock (G4)	$184.52^{b} \pm 0.93$	$138.86^{\mathbf{b}} \pm 1.62$	$46.19^{\textbf{b}}\pm1.97$	$114.31^{\text{b}}\pm1.78$	$27.77^{\textbf{b}} \pm 0.32$
Mix of horsetail	$153.72^{\circ} \pm 1.56$	$120.12^{c} \pm 1.27$	$49.31^{\textbf{a}} \pm 1.98$	$77.66^{\mathbf{d}} \pm 1.90$	$24.02^{\textbf{c}} \pm 0.25$
and hollyhock 5%					
(G5)					
LSD (p≤ 0.05)	1.99	0.84	2.23	2.87	0.37

Table (6): Lipid profile of rats fed on different experimental diets

Means from separate litters in the same column are substantially different ($p \le 0.05$) Different.

Histopathological examination of kidneys:

Examination of kidney sections of the control negative group revealed the normal histological structure of both organs without any histological alterations (Photos1Aand1B). Kidneys of the control positive group rats showed interstitial mononuclear inflammatory cells infiltration, congested interstitial vessels, perivascular edema, perivasculitis and glomerular hypercellularity and cast formation in the Bowman's space (Photo1Cand1D). Kidneys of rats from the group3 showed marked congestion of the inter-tubular vessels multiple foci of inflammatory cells infiltration, and hypercellularity of the glomerular tuft (Photo1Eand1F) these, results were in agreement with (Kour et al., 2017) who showed necrotic changes with few focal areas of interstitial inflammatory cells by using E. arvense. Rats from the group4 indicated mild tubular epithelial cells degenerative and few necrotic changes (Photo1Gand1H) (Niloofar et al., 2022) reported that there was scattered necrosis & mild tubular epithelial cells. While kidneys of rats from the group (5) indicated a mild degenerative and necrosis (Photo1Iand1J) these, results were in agreement with (Marzieh et al., 2012) who reported that mild degenerative and necrosis were nearly normal.

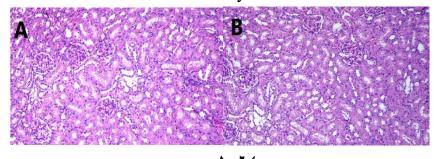

المجلد الثامن- العدد الرابع- مسلسل العدد (١٨)- أكتوبر ٢٠٢٢

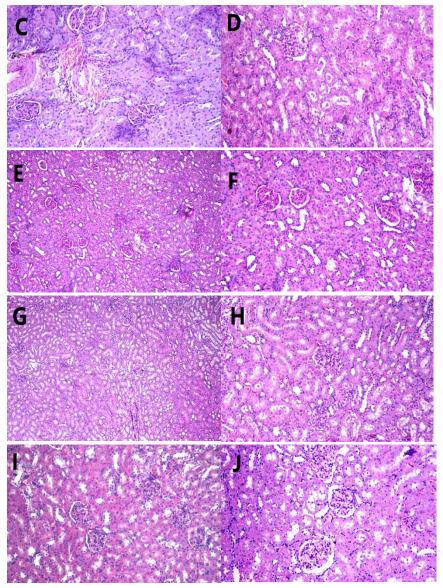

Photo 1: Rats' kidney histopathology was altered as a result of the plants' effects; (a & b) the group (-ve); (c & d) the group (+ve); (e and f) rats fed on diet containing 5% horsetail for (4 weeks); (g & h) rats fed on diet containing 5% hollyhock for 4 weeks; (i & j) rats fed on diet containing mix of horsetail and hollyhock 5% for (4 weeks).

Conclusion

In conclusion, it can be said that horsetail and hollyhock contain many antioxidants and polyphenols, so both of them are considered an alternative treatment for kidney diseases because of their ability to improve kidney function. The results of this study supported that plants to protect the kidney. References

- Ahmadi, M.1., Rad, A.K., Rajaei, Z.A., Hadjzadeh, M.A., Mohammadian, N.E. and Tabasi, N.S., (2012): *Alcea rosea* root extract as a preventive and curative agent in ethylene glycolinduced urolithiasis in rats. Indian J. Pharmacol.; 44(3):304-7.
- AIN (American Institute of Nutrition) (1993): Purified diet forlaboratory rodent, Final report. J. Nutrition, 123:1939-1951.
- Allen, C.C. (1974): "Cholesterol enzymatic colorimetric method". J. of Clin. Chem., (20): 470.
- Ammara, N.M.; El-Kashouryb, E.A.; Abou El-Kassema, L.T. and Abd El-Hakeem, R.E. (2013): Evaluation of the phenolic content and antioxidant potential of *Althaea rosea* cultivated in Egypt. The Arab Society for Medical Research, 48-52.
- Bancroft ,J.D.; Suvarna,K & Layton,C.(2012): Bancroft's theory and practice of histological techniques. 7th ed. E book ISBN. 978-0-7020-5032–5039.
- Belfield, A. and Goldberg, D. M. (1971): "Alkaline phosphatase colorimetric method". J. of Enzyme, (12): 561.
- Campbell, J.A. (1963): "Methodology of Protein Evaluation", RAG Nutr., Document R.10, Led.37.June Meeting, New York.
- Costa, J.R.; Carmo, S.C.; Silva, J.C. and Fernandes, M.H. (2012): Inhibition of humanin vitro osteoclastogenesis by *Equisetum arve*. Cell Prolif. 45, 566–576.
- Eknoyan, G.; Lameire, N. and Barsoum, R. (2004): The burden of kidney disease: Improving global outcomes. Kidney Int66:1310–1314.
- Eman, M.R., and Zaenah, Z.A. (2020):" Efficacy of *Equisetum Arvense* Extract Against Carbon Tetrachloride Induced Liver and Kidney Injury inRats."Inter. J. Pharma. and Phyto pharma..;10:5 43-52.
- Farombi, E.O. and Ekor, M. (2006): Curcumin attenuates gentamicin induced renal oxidative damage in rats. Food and Chemical Toxicology, (44):1443-1448.
- Fossati, P. and Prencipe, L. (1982): "Determination of triglyceride"
- Ghavami, M.; Mehrdad Shariati, M. and Moghadamnia, D. (2022): Protective effects of hydroalcoholic extract of *Alcea rosea* aerial

parts on cadmium chloride-induced renal dysfunction in male rats. J. Birjand Univ. Med. Sci., 29 (1): 42-49.

Hegsted, D.; Mills, R. and Perkin, E. (1941): "Salt mixture". J. Biol. Chem., 18:138-142.

Henry,R.J. (1974): "Clinical Chemistry Principal and Techniques". 2^{and} . Harper and Publisher. New York.

- Hirofumi, H., Takayuki, M. and Tsukasa, I. (2012): "Flavonoid pigments and color expression in the flowers of black Hollyhock (*Alcea rosea* bNigra`)". Bull. Natl. Mus. Nat. Sci., Ser. B.; 38(2): 69–75.
- Hussain, L.; Akash, M.S.; Tahir, M.; Rehman, K. and Ahmed, K.Z. (2014): Hepatoprotective effects of methanolic extract of *Alcea rosea* against acetaminophen-induced hepatotoxicity in mice. Bangladesh J. Pharmacol., 9: 322-327.
- Kim, D.H.; Cho, J.H.; Kim, Y.C.(2004):" Hepatoprotective and free radical scavenging activities of phenolic petrosins and flavonoids isolated from *Equisetum arvense*". J. Ethnopharmacol.; 95:421–4.
- Kour, J., Ali, M.N., Ganaie, H.A. and Tabassum, N. (2017):" Amelioration of the Cyclophosphamide Induced Genotoxic Damage in Mice by the Ethanolic Extract of *Equisetum arvense*". Toxicology Reports.; 4: 226-233.
- Lee, R. and Nieman, D. (1996): "National Assessment". 2^{and}Ed., Mosby, Missouri, USA.
- Lopez, M.F. (1977): "HDL-cholesterol colorimetric method". J. of Clin. Chem., 230:280.
- Marzieh, A.; Abolfazl, K.R.; Ziba, R.; Mousa, A.H.; Nema, M. and Nafiseh, S.T. (2012):" *Alcea rosea* root extract as a preventive and curative agent in ethylene glycol-induced urolithiasis in rats."India Journal of Pharmacology. 44(3): 304-307.
- Mernosh, G.; Mehrdad, S. and Davood, M. (2022):" Protective effects of hydroalcoholic extract of Alcea rosea aerial parts on cadmium chloride-induced renal dysfunction in male rats. J. Birjand university of Medical Sciences. 29(1): 42-44.
- Milovanovic, V.; Radulovic, N.; Todorovic, Z.; Stankovic, M. and Stojanovic, G. (2007): Antioxidant, antimicrobial and genotoxicity screening of hydroalcoholic extracts of five serbian *Equisetum* species. Plant Foods Hum. Nutr. 62, 113–119.

- Myers, G.L.; Christenson, R.H.M.; Cushman, M.; Ballantyne, C.M.; Cooper, G.R.; Pteiffer, C.M.; Grundy, S.M.; Labarthe, D.R and Levy, D. (2009): National Academy of Clinical Biochemistry Laboratory Medicine Practice Guidelines: Emerging biomarkers for primary prevention of cardiovascular disease. Clin. Chem., 55, 378–384.
- Nazeem, F., Mohamed, S. and Mohd, A. (2016): A Comprehensive Review On Althaea Rosea Linn. Journal of Pharmaceutical Research.:6(11), 1-8.
- Niloofar, H.; Ehsan, K. and Ehsan, O.(2022):"Nanoliposomeencapsulated phenolic rich fraction from Alcea roseaas a dietary phytobiotic in mice challenged by Escherichia coli." Annals of Microbiology.; 72(6): 1-11.
- Pallag, A.; <u>Tünde</u>, I. and <u>Pasca</u>, M. (2016): Analysis of phenolic compounds composition by HPLC and assessment of antioxidant capacity in *Equisetum arvense*, L. extracts. <u>Revista de Chimie -</u> <u>Bucharest.</u>, 67 (8):1623-1627.
- Patton, C.J. and Croush, S.R. (1977): "Enzymatic determination of urea". J. Anal. Chem., 49: 464-469.
- **Pullaiah, T. (2006):** Encyclopaedia of world medicinal plants. Vol I. New Delhi: Reagency publication.
- Radovanović, B.C.; Radovanović, A.N. and Souquet, J.M. (2010): Phenolic profile and free radical-scavenging activity of Cabernet Sauvignon wines of different geographical origins from the Balkan region. J. Sci. Food Agric., 90, 2455-2461.
- Radulovic, N.; Stojanovic, G. and Palic, R. (2006): Composition and anti microbial activity of *Equisetum arvense* L. essential oil. Phytother. Res.20,85–88.
- **Russo, E. (2001):** Handbook of Psychotropic Herbs; A scientific Analysis of Herbal Remedies for Psychiatric conditions. The Howrth Herbal Press, Inc.
- Schultz, A. (1984): "Uric". Kaplan A. Clin Chem. Mosby Co. St. Louis Toronto. Princeton, 1261-1266 and 418.
- Sendcor,G and Cocharn ,W.(1979): "Statistical method 6th ed".Iowa State Collage ,Pub , U.S.A:841.
- Seely, J.C.; Brix, A. and Park, N.C. (2017): National Tixcology Program, U.S. Department of Health and Human Services. Page1.

- Stajner, D., Popovic, B., Canadanovic, J. and Anackov, G.(2009): Exploring Equisetum arvense L., Equisetum ramosissimum L. and Equisetum telmateia L. as sources of natural antioxidants. Phytother. Res.23, 546–550.
- **Tietz, N. W. (1976):** "Fundamentals of Clinical Chemistry". Philadelphia. B.W. Standers, P. 243.
- Ülle, P.; Ingrid, K. and Mai, O. (2018): Renoprotective and blood pressure lowering impact of *Equisetum arvense* and Viscumalbum therapy in experimental model of chronic kidney disease. World J. Cardiovascular : Dis. $8:\circ \circ \circ \circ$.
- Yound, D.S. (1975): "Determination of GOT ". Clin. Chem., 22 (5): 21.
 - Zhang, Y., Jin, L., Chen, Q., Wu, Z., Dong, Y., Han, L. (2015): Hypoglycemic activity evaluation and chemical study on hollyhock flowers. Fitoterapia.; 102:7-14.

تأثير أوراق زبل الحصان والخطمية لعلاج الخلل الحادث في وظائف الكلى في الفئران المصابة بالجنتاميسين

الملخص العربى

انخفاض وظائف الكلي له تأثير كبير على التمثيل الغذائي والحالة التغذوبة. تم اكتشاف أن العديد من النباتات لها تأثيرات مضادة للأكسدة وبمكن أن تحمى من التسمم الكلوي .تناولت هذه الدراسة تأثير مسحوق أوراق زيل الحصان بنسبة ٥٪ والخطمية بنسبة ٥٪ ومخلوطهم معا بنسبة ٥٪ على الفئران المصابة بخلل في الكلي. في هذه التجربة تم استخدام٢٥ من ذكور الفئران البيضاء، وزنها ١٠±١٠٠ جرام في هذه الدراسة. تم تقسيم الفئران إلى مجموعات. كل مجموعة تحتوي على ٥ فئران. تم حقن المجموعات الأخرى بالجنتاميسين (١٠ مجم / كجم من وزن الجسم) مرة واحدة يوميًا لمدة ٧ أيام عن طريق الوريد بينما تم الاحتفاظ بإحداهما كمجموعة ضابطة سالبة. تم تقدير التحاليل التالي ظائف الكبد في سيرم الدم (ALP, AST, ALT) ووظائف الكلى (الكرباتينين، واليوربا، وحمض البوليك) وصورة دهون الدم (الكوليسترول الكلي، والدهون الثلاثية ، VIDL-c ، LDL-c ، HDL-c) وتحليل العناصرفي سيرم الدم (الصوديوم, الكلور, الكالسيوم) . وتم التعرف على المركبات الفينولية باستخدام جهاز الكروماتوجرافي الغازي عالى الأداء.كذلك اظهرت نتائج الكروماتوجرافي الغازي عالى الأداء أن أوراق زيل الحصان تحتوي على تركيزات عالية من كل المركبات النشطة الفعالة بالمقارنة بأوراق الخطمية. وفقًا للنتائج، تم تحسين وظائف الكلي والكبد والدهون في الفئران عن طريق مخلوط أوراق زبل الحصان والخطمية. تم الحصول على أفضل النتائج مع المخلوط بتركيز ٥٪، والذي ينصح باستخدامه كمشروب لتحسين وظائف الكلي. في الختام: في علاج الفئران المصابة بالفشل الكلوي، يمكن اعتبار أوراق زيل الحصان والخطمية من برامج التغذية العلاجية الفعالة. الكلمات الكاشفة: ذيل الحصان ،الخطمية ، الفشل الكلوي، الجنتاميسين.