Journal of Current Veterinary Research

ISSN: 2636-4026

Journal homepage: http://www.jcvr.journals.ekb.eg

Physiology



Consequence of Egyption Green Berseem (*Trifolium alexandrinum*) on Gut Morphology, Performance and Feeding Behavior on Growing Rabbits (*Oryctolagus cunicollus*)

Nazema S. Abdel-Megeid^{1*}, Enas K. Aziz², Hanem El-Gendy³, Shimaa R. masoud⁴, Seham S. Hadad⁵

- (1) Department of Cytology and Histology, Faculty of Veterinary Medicine, University of Sadat City, Sadat City 32897, Egypt.
- (2) Department of Husbandry and Animal Wealth Development, Animal Behavior and management, Faculty of Veterinary Medicine, University of Sadat City 32897, Egypt.
- (3) Department of Pharmacology, Faculty of Veterinary Medicine, University of Sadat City 32897, Egypt.
- (4) Department of Physiology, Faculty of Veterinary Medicine, University of Sadat City, 32897, Egypt.
- (5) Department of Anatomy & Embryology, Faculty of Veterinary Medicine, University of Sadat City 32897, Egypt.

*Corresponding author: <u>nazema2009dr@yahoo.com</u> Received: 3/11/2022 Accepted: 3/12/2022

ABSTRACT

Berseem is a conventional and cheapest green forage distributed all over the world. It is a good source of fiber and high nutritive value thus, it used as adlibitum feed for young growing rabbit. Additionally, rabbit is characterized by hind gut fermenter animals through its caecal microbial fermentation as well as rabbit has strong accommodation to high level of fiber diets that increasing the digestive efficiency moreover, it help the rabbits in microbial digestion and production of an energetic substance (volatile fatty acids & high quality proteins). Therefore, this study was applied for examining the outcome of berseem replacement as a cheap green forage by expensive commercial pellets feed in young growing rabbit; by means growth performance, carcass histomorphometric, hematological profiles and behavioural changes. trait. Twenty-four growing male rabbits (white New-Zealand breed) were used and classified into three different groups; two groups of them were supplemented with different two levels of Egyptian green berseem 50% with 50% pellets and berseem 90% with 10% pellets as well as the third group feeds on 100% commercial pellets. The diet was offered to rabbit by rate 4% of their body weight on dry matter basis daily. The study lasted for four weeks. Results showed that, the body weight and weight gain of rabbits were affected by berseem treatments. Moreover, using forage as green Egyptian berseem in rabbit diet with concentrates had a significant effect on feeding and exploration behaviour and a significant increase in total blood protein, globulin, albumin and decrease in A/G ratio. Furthermore, rabbits fed with the mixed diets had lower total cholesterol than those fed with control and they had higher HDL than control group in most blood parameters considered; the values are similar in all groups. Furthermore, there are a significant increase the length of duodenum and ileum but carcass traits were not affected. As well as increase the height of the intestinal villi, depth of crypt and increase thickness of muscular layer of intestine in rabbits fed on berssem groups.

Key words: Antioxidant, Behaviour, Green Egyptian berseem, Growth performance, Immunity and Rabbit.

INTRODUCTION

Berseem (Trifolium alexandrinum L) is described as one of the most important leguminous green forages in Middle East region and it is annual sparsely hairy erect forage (Hannaway et al., 2004 and Hackney et al., 2007). It is valued as winter crop; do not grow well in the summer and in subtropics it grows in a mild winter, besides it recovers shortly after cutting, (Hannaway et al., 2004). Berseem prefers than alfalfa as it grows in wide range of soils as well as it is better in high moisture lands and it tolerant the salinity (Hannaway et al., 2004 and al., 2007). Hackney et Berseem familiarized in Egypt at 6th century (Hannaway et al., 2004); Moreover, it considered as a good source of fiber therefore given to young growing animals few quantities adlibitum with of concentrates (Ghosh et al., 2008); and to lactating does (Hedhly et al., 2011); as well as maintenance for adult rabbit because, it used as sole feed (Deshmukh et al., 1989). Berseem has good nutritive value as alfalfa hay, thus used conventional feeds to rabbit diet usually given at level up to 45-48% dry matter in experimental diets (Asar et al., 2010 and Elamin et al., 2011).

industry The of rabbit plays an important role in overcoming the gap between demand and supply of animal protein. Moreover, the meat of rabbits is more suitable than other for human consumption (Abo Egla et al., 2013). Additionally, use of the locally produced forages can help to overcome the dietary protein gap in rabbit meat production (Lebas, 1983).

Dietery fiber plays a significant role in rabbit feed and it is one of the main components of rabbit diets (Walaasalama et al., 2018); because of its effect on caecal microbial activity (Gidenne et al., 2010). Therefore the rabbit is one of record herbevoiurs animal that ingests large amount of fiber, and reflex it on improvement of performance) their growth (Abou-Ashour et al., 2003; Omara et al., 2005 Egla and Abo et al., 2013). Furthermore, there is strong adaptation of rabbits to high fiber diets due to higher digestible efficiency in volume of intestine especially caecum, colon and small intestine (Gidenne, 2010).

It is necessary to rabbit feeds to contain dietary fiber and roughages to maintain high rate of passage of ingests and avoiding accumulation of it in caecum that reduce feed intake besides, that fiber act as an energetic substrates for energy production by forming volatile fatty acids and high quality microbial proteins (De Balas et al., 1999). Although, Dietary fiber has some adverse effect; as it is a substrate microorganisms, for caecal it's fermentation produce mainly VFA,s which may reduce the incidence of digestive disorders and mortality (Garcia et al., 2000).

Relatively few studies have been made on the comparative study of the nutritional value of forages in rabbits compare to concentrate feeds. Hence, this study was undertaken to evaluate the nutritive values of different percentage of green Egyptian berseem (50% & 90%) with concentrate on growing.

MATERIALS AND METHODS:

All animal handling procedures as well as samples collection and disposal were according to the regulation of institutional Animal Care and Use Committee (IACUC) Faculty of veterinary medicine, University of Sadat city. Twenty-four male New Zealand white rabbits from Badder center farm, approximately 6weeks old with an average weight of 0.85 kg were randomly separated into three groups of eight animals each. The three treatments were consisted of the following:

Group1 (A): Rabbits were fed on pelleted feed(concentrate 100%) (18% protein) as a control group.

Group2 (B): Rabbits were fed on mixture between pellet 50% and green Egyptian berseem 50%.

Group3 (C): Rabbits were fed on pellet 10% and green Egyptian berseem 90%.

Amount of pellet or Egyptian berseem were weighed weekly according to body weight of rabbits. Rabbits were fed on 4% of their body weight according to (Odeyinka et al., 2008). The Egyptian berseem was offered to rabbits on the top of the cage after storing overnight to decrease moisture content and avoid tympani or diarrhea. Rabbit were inspected clinically, weighed at arrival, and housed in galvanized wire cages ($45 \text{cm} \times 50 \text{cm} \times$ 30 cm) two rabbits per cage in a ventilated building. Cages were equipped with automatic drinkers, feeding hopper. Animals were confined and allowed to acclimate for two weeks prior to experiment. The house was provided with automatically controlled side exhaustion fans. Housing was cleaned daily and waste product was removed to achieve good hygienic condition. The experiment lasted four weeks till rabbits reach to marketing size.

Data collection:

Performance Data:

Live body weight of each rabbit was measured at 49, 56, 63, and 70 days of rabbit age. Weight gain of rabbits was assessed as difference between the final and initial body weight. Besides, four rabbits of each group were weighted and slaughtered at the end of the experiment for measuring the carcass traits as the following: carcass, liver, spleen and intestine as a percent from rabbit's body weight before slaughter. Additionally, length of each portion of intestine as duodenum, jejunum, ileum and cecum were calculated.

Behavioural observations:

Infrared cameras (SA- 1501s - Sony -Japan recorded behaviours of rabbits during three weeks of research. Behavioural observations were performed for 15 minute at three period morning (6:00-7:00 am), midmorning (12:00-1:00 pm) and afternoon (6:00- 7:00 pm). The percentage time and frequency of the following behavioural patterns: feeding (Eating pellets and hay and drinking), (resting), maintenance inactive (grooming), investigative (sniffing and rearing) were recorded according to Prebble et al. (2015) as described in Table (1).

 Table (1): Description of rabbit behavior:

Behaviour	Description
	Eating concentrates: Rabbits stood next to the feeder, taking out
	pellets and chewing them.
Feeding	Eating hay: ingestion of hay from the top of cage whilst hindquarters
	were in contact with the floor.
	Drinking: Ingestion of water from the nipple drinker.
	Resting with the belly on the ground, hind limbs tucked under the
Inactive	body and forelimbs either tucked beneath the body or stretched
	forward and the head in an upright position
Maintenance	Grooming as licking the coat with sweeping movements of the head.
	Sniffing: Rabbits sniffed of items in the environment.
Investigative	Rearing: Rabbits sit up on hind limbs with both forepaws off the
C	ground.

3- Blood samples:

Four blood plasma samples were collected from ear vein of rabbits of each group in vial containing EDTA for hematological studies. In addition, four serum samples were collected for measurement of cholesterol, total proteins, albumin, and globulins.

4-The liver tissues:

Were washed with cold water and sited into petri dishes. After that liver samples stored at -70° C until analysis by using commercial kits for measure MDA (malondialdehyde) and GSH (reduced glutathione) (Turguta et al., 2006).

5- Histomorphological examination:

Tissue samples of jejunum as a part of small intestine, (colon) as part of large intestine and cecal appendix are fixed in 10% neutral buffered formalin for 48h then thoroughly pass through traditional histological technique cited by (Bancroft and Gamble, 2002) .The sections stained with hematoxylin and eosin. The stained sections were examined using bilocular light microscope then photomicrographs were captured using leica digital camera (Swift Imaging 3.0) connected with the microscope. The selected histological images uploaded to Image J program to measure different parameters on the image with unit (um). Villus height (measured from above the crypt to the tip of the villus), crypt depth, and muscularis thickness in jejenum. In large intestine, the height of crypt and thickness of muscle were measured. While in appendix the thickness of epithelium covering the cecal

appendix were measured from beginning of the lumen until the apex of lymph nodule while thickness of appendix lymphatic nodules measured from the apex till the base.

6- Statistical analysis:

Values are presented as mean ± standard error. Statistical analysis was carried out using analysis of variance; one-way ANOVA test followed by Duncan multiple comparison tests. All data were statistically analyzed using statistical program SPSS software (Statistical package for Social Sciences) Version 22.

RESULTS

<u>1- Growth performance and carcass</u> traits:

Data summarized in Table (2) indicated that feeding rabbits on mixture between pellet and green Egyptian berseem had a significant effect on rabbit's weight during experimental period. Rabbits that fed on pellet 50% and berseem 50% (B) showed significant (p<0.05) or (p<0.01) higher weight than others fed on pellet only (A) at 49, 56, 63, and 70 day of rabbit age. Moreover, overall weight and weight gain of rabbits of group B was significant (p<0.05) higher than weight and weight gain of rabbits of group A and group C. Beside, Table (3) showed rabbits fed on green berseem not significantly effect on carcass traits as percentage of carcass, heart, liver, stomach and intestine weight. However, groups that fed on berseem either 50% (B) or 90% (C) showed higher length of duodenum and ileum than rabbits fed of pellet only.

Table (2): Weight a	nd weight	gain of rabbits	(kg) fed on experimental of	diets during four
weeks (Means±SE):				

(
Weight (kg)		Р		
	А	В	С	value
At 49 day	1.02±0.11 ^b	1.21±0.02 ^a	1.06 ± 0.05^{b}	*
At 56 day	1.11 ± 0.11^{b}	1.41 ± 0.05^{a}	1.23 ± 0.06^{ab}	*
At 63 day	1.27 ± 0.14^{b}	1.64 ± 0.04^{a}	1.35 ± 0.06^{ab}	*
At 70 day	1.46 ± 0.13^{b}	1.85 ± 0.04^{a}	1.56 ± 0.03^{ab}	**
Overall weight	1.22±0.09 ^b	1.53 ± 0.07^{a}	1.30±0.06 ^b	*
¥				

 $\frac{\text{Weight gain } 0.44\pm0.04^{\text{b}} \quad 0.63\pm0.07^{\text{a}} \quad 0.49\pm0.03^{\text{b}} \quad *}{\text{Mean values within rows with different superscripts letters are significantly different }} * (p<0.05) \text{ or } ** (p<0.01).$

Table (3): Carcass traits (%) and intestine length (cm)fed on experimental diets during four weeks (Means±SE):

Items		Treatments		P value
	Concentrate	Barseem 50%	Barseem 90%	_
Carcass %	47.93±0.57	48.04 ± 0.44	45.52±2.63	NS
Liver%	2.15 ± 0.07	2.22±0.14	2.26±0.26	NS
Spleen %	0.06 ± 0.01	0.06 ± 0.01	0.05 ± 0.01	NS
Intestine %	13.60±0.52	13.74 ± 0.50	14.07 ± 0.83	NS
Duodenum length (cm)	37.00 ± 0.96^{b}	44.66±1.64 ^a	43.00±2.28 ^a	*
Jejunum length (cm)	115.00 ± 8.07	121.33±7.45	132.50±7.61	NS
Ileum length (cm)	28.00 ± 0.73^{b}	31.66±1.11 ^a	30.25 ± 0.16^{a}	**
Cecum length (cm)	43.33±1.52	45.00±1.67	43.75±1.37	NS

^{a, b, c} = Mean values within rows with different superscripts letters are significantly different * (p<0.05) or ** (p<0.01) NS (p>0.05 or p>0.01).

2- Behavioural observation:

Feeding rabbits of diet containing green Egyptian berseem had a significant effect on their behaviour as shown in Table (4). Rabbits of group B and C spent significant (p<0.05) long time for feeding compared to rabbits of group A. Moreover, rabbits fed on berseem 50% (B) spent longer time for grooming as maintenance behaviour and sniffing as exploration than other groups. However, feeding rabbits on 90% berseem (C) increase percentage time for rearing than other experimental diets. Additionally, rabbits of group A spent significant long time for drinking than other rabbits of group C.

Table (4): Percentage time of rabbit behaviours (%) fed on experimental diets during four weeks (Means \pm SE):

Weeks		Treatments		P value
	А	В	С	
		Feeding behavio	our	
1^{st}	43.19±6.04 ^b	45.68 ± 3.72^{b}	62.51 ± 8.33^{a}	*
2^{nd}	41.10±5.54 ^b	51.29 ± 7.54^{a}	52.02 ± 5.48^{a}	**
3 rd	40.66 ± 7.87	45.35±1.56	47.83±2.84	NS
overall	41.66±3.73 ^b	52.82 ± 4.38^{a}	52.64±3.99 ^a	*
]	Drinking behavi	our	
1 st	9.95±2.03 ^a	5.65±0.60 ^b	6.66±1.04 ^b	*
2 nd	11.50 ± 2.25^{a}	7.91 ± 4.61^{b}	5.17 ± 1.44^{b}	*
3 rd	9.38 ± 2.39^{a}	4.52 ± 1.46^{b}	5.03 ± 2.11^{b}	*
Overall	9.96±1.27 ^a	7.78 ± 1.48^{ab}	4.56±1.38 ^b	**
		Resting behavio	our	
1 st	25.33±8.46	24.59±3.43	27.54±4.19	NS
2 nd	25.54±7.34	25.97±8.19	27.14±7.67	NS
3 rd	30.80±7.76	25.13±5.24	28.37±5.19	NS
Overall	30.58±4.36	27.40±5.51	30.96±5.03	NS
	(Grooming behavi	iour	
1 st	10.54±3.58	7.28±1.26	10.31±1.84	NS
2 nd	18.92 ± 3.72^{ab}	24.06 ± 3.67^{a}	9.39 ± 1.46^{b}	*

3 rd	16.14±2.67 ^{ab}	20.67±2.21ª	9.43 ± 1.21^{b}	*			
Overall	15.41 ± 1.95^{a}	17.56 ± 3.66^{a}	7.51 ± 1.05^{b}	**			
		Sniffing behavio	our				
1^{st}	9.98±4.60	7.28 ± 2.97	5.59±1.31	NS			
2^{nd}	8.45 ± 2.44	7.77 ± 1.80	7.31±4.25	NS			
3 rd	8.49 ± 1.61^{b}	13.86 ± 5.07^{a}	7.45 ± 2.01^{b}	*			
Overall	9.43±1.76 ^b	17.31±4.25 ^a	9.35±1.89 ^b	**			
	Rearing behaviour						
1 st	6.36±1.84 ^b	7.91±1.42 ^b	28.24±4.31 ^a	**			
2^{nd}	3.67 ± 0.62^{b}	2.96 ± 0.01^{b}	6.99 ± 0.22^{a}	**			
3 rd	4.470 ± 1.16^{b}	6.07 ± 1.49^{b}	14.44 ± 2.79^{a}	*			
Overall	$6.90{\pm}1.46^{b}$	7.64 ± 1.36^{b}	18.52 ± 2.64^{a}	**			

^{a, b, c} = Mean values within rows with different superscripts letters are significantly different * (p<0.05) or ** (p<0.01) NS (p>0.05 or p>0.01).

Feeding rabbits on different feeding programs containing green Egyptian berseem had a significant effect on their behaviour frequencies as shown in Figure (1). Rabbits fed on concentrate only (A) showed significantly high frequency of drinking (14.33 ± 1.30 %) than other groups (6.66 ± 0.89 %). On the other hand, rabbits of group B showed higher frequency of grooming $(12.67\pm0.87 \%)$ than rabbits of group A $(8.98\pm0.67 \%)$ and group C $(7.87\pm0.71 \%)$. Additionally rabbits of group C showed more rearing $(15.14\pm1.39 \%)$ than others of group A and B $(9.10\pm1.32, 8.74\pm0.85\%)$ respectively).

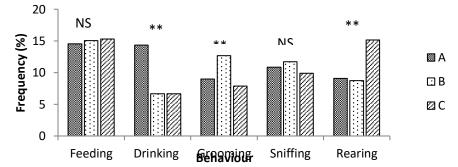

Figure (1): Overall frequency of rabbit behaviours (%) fed on experimental diets during four weeks (Means \pm SE). Or ** (p<0.01) NS (p>0.05 or p>0.01).

<u>3- Hematological and biochemical parameters:</u>

In most of blood parameters (RBCs, Hb, PCv, MCH and MCHC) considered, the values were similar in all groups; the values were illustrated in Table (5). WBCs and Lymphocyte numbers were significantly higher in berseem treated group than control one. WBCs value in control group, group treated with 50% berseem and group treated with 90% berseem were (5.32, 12.5 and 5.56) respectively. Lymphocyte number in control group, group treated with 50%

berseem and group treated with 90% berseem were (1.72, 4.75 and 3.16) respectively.

The results of blood serum constituents as affected by replacement of pellets by green berseem are shown in Table (6). The result in berseem mixture group indicated that there were a significant increase in total proteins, albumin, globulin and HDL. On the other hand, there were a significant decrease in A/G ratio and total cholesterol level. There was a non-significant difference in MDA and GSH than control group.

Parameters	Treatments			
	A	В	С	P value
RBCs $(10^{6}/\mu l)$	5.63±0.02 ^a	4.86 ± 0.10^{ab}	5.09±0.03 ^a	**
Hb(g/dl)	11.00 ± 0.03^{a}	$9.80{\pm}0.18^{ab}$	10.43 ± 0.17^{a}	*
PCV (%)	29.12±0.06 ^{ab}	27.65 ± 0.47^{b}	31.46 ± 0.16^{a}	*
MCV (fl)	51.67 ± 0.10^{b}	53.85 ± 0.24^{b}	60.90 ± 0.06^{a}	*
MCH (pg)	19.70±0.12	20.20 ± 0.03	20.33±0.21	NS
MCHC (%)	38.10 ± 0.19^{a}	35.45 ± 0.09^{ab}	33.66 ± 0.42^{b}	**
WBCs $(10^{3}/\mu l)$	5.32 ± 0.04^{b}	12.50 ± 1.54^{a}	5.56 ± 0.18^{b}	**
Lymphocyte $(10^3/\mu l)$	1.72 ± 0.15^{b}	4.75 ± 0.58^{a}	3.16 ± 0.05^{a}	**
Monocyte $(10^3/\mu l)$	1.32 ± 0.04^{a}	0.75 ± 0.09^{b}	$0.50 \pm 0.03^{\circ}$	*
Granulocyte $(10^3/\mu l)$	2.27 ± 0.08^{b}	7.00 ± 0.86^{a}	$1.60{\pm}0.07^{b}$	**

Table (5): Hematological parameters of rabbits fed on experimental diets during four weeks (Means±SE):

^{a, b, c} = Mean values within rows with different superscripts letters are significantly different * (p<0.05) or ** (p<0.01) NS (p>0.05 or p>0.01).

Table (6): Biochemical parameters of rabbits fed on experimental diets during four weeks (Means±SE):

Parameters	Treatments			
	А	В	С	P value
Total protein (g/dl)	3.92 ± 0.28^{b}	6.10±0.23 ^a	6.03±0.11 ^a	**
Albumin (g/dl)	2.77 ± 0.19^{b}	3.72 ± 0.09^{a}	3.91 ± 0.02^{a}	**
Globulin(g/dl)	1.15 ± 0.10^{b}	2.37 ± 0.16^{a}	2.12 ± 0.08^{a}	**
A/G ratio (%)	2.14	1.57 ± 0.10^{b}	1.84 ± 0.10^{b}	
	$\pm 0.10^{a}$			
MDA (nM/g pt)	113.33±0.55 ^b	117.33±0.63 ^{ab}	117.00±0.96 ^{ab}	*
GSH ($\mu g/mg pt$)	22.00 ± 0.36^{ab}	16.33 ± 1.28^{b}	23.33 ± 3.06^{a}	*
Total cholesterol (mg/dl)	113.25 ± 1.85^{a}	105.00 ± 7.05^{b}	92.66±1.11 ^b	**
HDL (mg/dl)	58.00 ± 1.10^{b}	$62.33 {\pm} 2.76^{ab}$	$71.33{\pm}1.28^{a}$	**

^{a, b, c} = Mean values within rows with different superscripts letters are significantly different * (p<0.05) or ** (p<0.01) NS (p>0.05 or p>0.01).

4- Histomorphological examination:

The histomorphological characteristics of jejunum, large intestine and appendix on the rabbit in this study are shown in Figures (2), (3) and (4) respectively and Table (7).Data summarized in Table (7) indicated that offering green Egyptian rabbits berseem for improved morphometric measurements of jejunum, large intestine and appendix. Crypt depth of jejunum and colon (large intestine), tunica mucosa thickness of large intestine were epithelium of appendix and

significant (p<0.01) increase in rabbits fed on mixture between green berseem (50% and 90%) than rabbits fed on concentrate only. However offering 50% green berseem and 50% concentrate had a significant effect on villi length of jejunum and lymphoid follicles length of appendix than other groups. On the other hand offering 90% berseem with 10% concentrate improved muscle thickness of jejunum and thickness of lamina mucosa of large intestine than other treatments.

Table (7): Morphometric measurements of jejunum, large intestine and appendix of rabbits fed on experimental diets during four weeks (Means±SE):

Items	Treatments			
	Control	Group 2	Group 3	P value

Jejunum					
villi height	416.91±8.17 ^c	993.23±4.47 ^a	893.43±3.30 ^b	**	
crypts depth	85.01 ± 1.20^{b}	239.43±5.09 ^a	216.47±1.59 ^a	**	
Muscle thickness	97.13±3.80 ^c	206.37 ± 2.64^{b}	237.48 ± 8.89^{a}	**	
	(colon)La	rge intestine			
crypts depth	314.37±2.27 ^b	464.87 ± 3.06^{a}	543.21±3.06 ^a	**	
Lamina mucosa	744.47±3.69°	957.74 ± 8.65^{b}	1761.61±6.22 ^a	**	
thickness					
Tunica mucosa	247.22 ± 6.48^{b}	519.78 ± 52.46^{a}	507.45 ± 30.51^{a}	**	
thickness					
Cecal Appendix					
Epithelium	723.43±1.05 ^b	1503.81±1.64 ^a	1327.50±2.01 ^a	**	
Lymphoid follicles	1646.25±3.77°	2923.99 ± 7.95^{a}	2000.92 ± 5.54^{b}	**	
length					

^{a, b, c} = Mean values within rows with different superscripts letters are significantly different ** (p < 0.01)

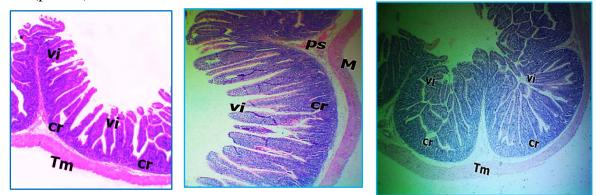

Figure (2): Photomicrograph of Jejunum of male New Zealand white rabbits showing variation in height of villi, crypt and muscle: (a). Rabbits were fed on100% pelleted feed, (b). Rabbits were fed on mixture between pellet 50% and green Egyptian berseem 50%. (C). Rabbits were fed on pellet 10% and green Egyptian berseem 90%. Intestinal villi (Vi) .intestinal crypt (cr). tunica muscularis (Tm). H&E X40.

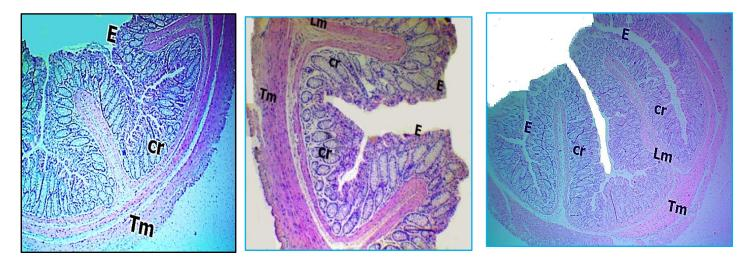

Figure (3): Photomicrograph of large intestine (colon) of male New Zealand white rabbits showing variation in thickness crypt and myscle layer: (a). Rabbits were fed on pelleted feed (as a control group), (b). Rabbits were fed on mixture between pellet 50% and green Egyptian berseem 50%. (C). Rabbits were fed on pellet 10% and green Egyptian berseem 90%. mucosal Epithelium (E). intestinal crypt (cr). tunica muscularis (Tm). H&E X40.

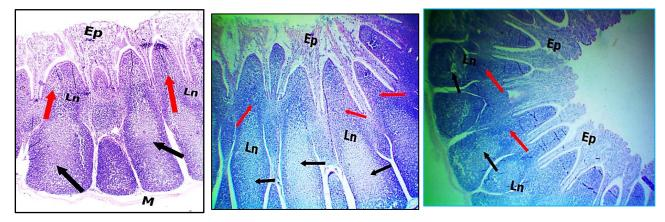

Figure (4): Photomicrograph of cecal appendix of male New Zealand white rabbits showing variation in thickness of epithelium of mucosal appendix and lymph nodules: (a). Rabbits were fed on pelleted feed(as a control group), (b). Rabbits were fed on mixture between pellet 50% and green Egyptian berseem 50%. (C). Rabbits were fed on pellet 10% and green Egyptian berseem90%. Ep, epithelium of appendix. lymph nodules (Ln) with dark diffuse lymphatic tissue (red arrows) and central germinal center (black arrow). H&E X40.

DISCUSSION:

Current evolutions in rabbit research had increased the number of nutritional recommendations, especially in the fibrous components (Fortun-Lamothe and Gidenne 2003). basic More. the reason of some recommendations is highest the performance possible in term of production or feed efficiency.

<u>1- Growth performance and carcass</u> traits:

The results of current study revealed that feeding growing rabbits on mixture between green Egyptian concentrate 50% 50% berseem and improved growth performance of rabbits as body weight and weight gain. This might be due to higher fiber content of the forages diet provide similar nutrients like the concentrate that meets the nutrient requirements of the rabbits and promotes the growth of rabbits (Osakwe and Nwose, 2008). Besides. improvement of histomorphological parameters of intestine under feeding Egyptian berseem that increases absorption of nutrient as shown previously in Table accordance to this study (7).In Iveghe-Erakpotobor and Mohammad (2008) reported usage of forages in the rabbits feed had been recommended as supplement to the basic concentrate diet to meet the fiber and some of the vitamin requirements. Oloruntola et al. (2015) that studied effect of different performance forage on of weaner rabbits reported that total weight gain, weight weekly and daily gain in rabbits improved under feeding were mixture of Tridax and Pueraria (as with forage) 30 concentrate. g Furthermore, al., Ukpe et (2009)recorded higher growth in rabbit fed on forage and recommended the combination of leguminous with nonleguminous forages for better performance in rabbits. Abu Hafsa et al. (2016) reported that final body weight and average daily gain were reduced with using A. saligna and L. leucocephala instead of Egyptian berseem hey in rabbit's diet. Gaafar et al., (2011) increasing percent of berseem silage in rabbit diet had the best results concerning body weight gain.

On the other hand this study reported carcass traits of rabbits as percent of heart, liver, gizzard and carcass, intestine weight not affected by using green Egyptian berseem in rabbit diet. However, increasing length of duodenum and ileum of rabbits that fed on Egyptian berseem than other Oloruntola et (2015)groups. al. observed decreasing of slaughter non-significant weight and (p>0.05)effect in the liver weight and heart weight of rabbits fed on different types of forage. This result is similar to report of Ogunsipe et al. (2014) who observed non-significant effect of internal organ weights in rabbits fed sorghum offal-based diets. However, Gaafar et al., (2011) reported carcass increased (P<0.05) weight with increasing the level of berseem silage. This results might attributed to the Egyptian forages (green berseem) might not have anti-nutritive factors or toxins at the levels that change the physiological and normal anatomical functions of liver or heart in growing rabbits.

2- Behavioural observation:

limited investigates There are on application of berseem on rabbits behaviour. Using forage as green Egyptian berseem in rabbit diet had a significant feeding. effect on maintenance and exploratory behaviour of rabbits. Offering green 90%) Egyptian berseem (50%, with concentrate increase percentage time of feeding, and decrease of drinking percentage time and frequency. This results might attributed to differences of feed intake of rabbits to diet that reflect on body weight and weight

gain as mentioned before in growth performance results of this study.

Egyptian berseem is palatable for rabbits and contain high level of fiber as major fraction of rabbits diets and moisture content that helps to maintain a high passage rate, avoiding the accumulation of digesta in the feeding behaviour caecum SO that increased and regulate the growth performance and the digestive health of rabbits (De Blas et al., 1999 and Gidenne et al., 2010). In accordance to (1981)Dehalle, and Fekete and Bokori. (1985) concluded that feed consumption of rabbits depends basically on nutrient contents and the actual energy need of the animal or protein and fiber level of its ration. Supplying fiber in the feed leads to an energy dilution of the diet so rabbits increased its feed intake to satisfy energetic needs (Gidenne and Lebas, 2002). The opposite effect has been observed by Falcao-e-Cunha et al., (2004)reported the inclusion of and fermentable fiber in the soluble diet increased total retention time and reduced feed intake in accordance to Tschudin et al. (2011) that concluded the majority of water consumed from diet when the the diet has high content (90%)moisture when with hayor concentrate compared drinking behavior diets so that of rabbit decreased with feeding on green Egyption berseem. Besides. explorations as sniffing and rearing behaviour were increased in rabbits fed on green berseem that indicates the rabbits activities increased.

<u>3-Hematological and biochemical parameters:</u>

RBCs, Hb, PCV, MCH and MCHC showed no significant changes in all treatments that agreed with Ahmad and Zeb (2019) who stated that there significant difference was no among the groups, the aqueous extract of Trifolium repens and other treated groups. Hemoglobin, mean hematocrit corpuscular (MCHC), eosinophils, and monocytes showed significant changes no in all treatments and also similar to Ebeid Mahmoud and (2014)who mentioned normal ranges for that observed the blood parameters were with no significant differences as the result of feeding all tested rations from them barseem with ration. WBCs and Lymphocyte numbers were significantly higher in barseem treated group than control one, these may be attributed to leaf protein of green barseem had a good and cheap source of protein with immunomodulating properties and increased number of Tlymphocyte (Dewan and Agarwal, 2020). The ranges of Hb values observed in this experiment being within the normal range for rabbits indicates the normal physiological haemoglobin relationship of with oxygen in the transport of gasses to and from the tissues of the body. The MCHC, MCH and MCV values in this experiment were in near similar with the values reported by Oloruntola et al. (2015). This is a signal that the rabbits on all the treatments were not There were anaemic. а significant increase in total proteins, albumin and globulin in barseem treated groups, this agreed with El-Nahas et al. (2004) who stated that concentrations of TP, globulin significantly albumin and increased with rising the level of barseem silage and decreasing the level of orange waste silage in the rations and a significant decrease in A/G ratio. The values of TP in blood were affected by protein intake in ration. This mean the TP in blood may reflect the status of nutrition of rabbits (Abdel-Khalek et al., 2000). Levels of cholesterol were significantly serum significantly decrease and HDL was Trifolium increase in alexandrium treated groups than control one, that

agreed with Amer et al. (2004) and Khan et al. (2012) who reported that Trifolium alexandrium extract in drinking water had greatly improvement to serum lipid profile. There significant were a non difference in MDA and GSH than control group that agreed with Ahmad and Zeb (2019) who reported that there was no significant difference in the amount of GSH among control $(7.01 \pm 0.1 \ \mu mol/g)$ group mean \pm standard deviation) and of Trifolium treated aqueous extract $(5.9 \pm 0.72 \ \mu mol/g)$. group On the other hand. Amer (2004)et al. mentioned that Т. alexandrinum in drinking water for 4 weeks increase the hepatic GSH content significantly, that difference may due to different animals and different health condition of animals.

4- Histomorphological examination:

are limited researches There on application of berseem on the rabbit diets. The type of diets may affect the gastrointestinal tract size and the morphology of the intestines (Thomas and Ravindran, 2008). Rabbit dietary major fiber plays а role in the maintenance of intestinal mucosa (De Blas et al., 1999). Histomorphological the small intestine examination of (jejenum) ,large intestine (colon) and appendix revealed that there are a significant increase in the height of the intestinal villi, depth of crypt and thickness of muscular laver of intestine, in addition to the epithelium height and aggregated lymphatic increase nodule showed marked in rabbits fed on mixture of pellet 50% and green Egyptian berseem 50% then in group fed on pellet 10% and green Egyptian berseem 90% compared to control group fed on pelleted only. The height of intestinal villi and depth crypt of the absorptive small intestinal epithelium play vital roles in the process of digestion, absorption and

accommodation of nutrients (Wang 2008). crypt depth and Peng, The considered one of the healthiest and functional histomorphometric parameters of the intestinal eminence chicks (Samanya in and Yamauch, 2002; Abou-Elnaga and Selim, 2018) also Crypt depth can be used as a sign of the strength and renewal processes of the intestinal epithelium (Samanya and Yamauch, 2002), in addition (Iji, 1999; Yamauchi, 2002 and Xu et al., 2003) mentioned that larger crypts have rapid tissue turnover and a high for new epithelium. While demand (Yegani and Korver, 2008 and Oliveira et al., 2013) indicated that shorter villi and deeper crypts mav lead to reduced nutrient absorption, increased digestive secretion and diarrhea, which in turn diminished growth performance additionally. the increased thickness of tunica muscularis may enhance the contact the and between mucosa intestinal (De Verdal et al., 2010). content Abdel-khalek (2011) reported et al. that increasing the thickness of lamina epithelialis of the tunica mucosa of intestinal cecum has main role in increasing the absorption of microbial The dietery fibers may be products. stimulate multiplication of the epithelial cell of the mucosa therefore increasing the secretion of the mucosa (Jonhsonetal., 1984). In addition the different sources of fibers and high dietery fibers in fleuence the variation thickness of the mucosa and cause distension of all segments of the intestine (Yu and Chiou, 1997). Zitnan et al. (2008) concluded that the higher the duodenum and proximal jejunum of CH bulls adapt to increase the absorptive surface due to the increase in nutrient demand. In addition Kishawy et al. (2018) study the effect of supplementing growing rabbit diets with whey powder and citric acid and reported that these supplements

increase in the small intestinal villi, intestinal glands, and amount of goblet cells. Abu afsa et al. (2016) mentioned that Replace 50% of berseem hay in diets of NZW rabbits without any adverse effect on their growth performance instead of tree foliage from *M. oleifera* and *L. leucocephala*

It was concluded that rabbits when fed with diet composed of combination of barseem supplemented with concentrates could give a good performance comparable to rabbits fed only on concentrates.

REFERENCES

- Abou-Ashour, A.M.; G.A. Zanaty; A.I. Abd El-Ghani; Salwa B. Abdel-Hady and A.I. Abd El-Latief (2003). Effect of diets containing silage on digestibility, performance, blood parameters and carcass traits. Egyptian J. of Rabbit Sci., 13: 49.
- Abo Egla, EL-Samra H.A; Hayam M.A Abo EL-Maaty; E.M. Qota; Sheren M. EL-Desouky., (2013). Effect of replacing clover hay (Cucumis Sativus L) vines straw without or natuzyme or prebiotic with containing Manan oligosaccharides in NZW Rabbit diets on nutrieny digestibility, caecal. carcass charactesitics and some blood constituants. J. Animal and poultry prod., Mansoura Univ., Vol.4 (2): 79-96.
- Abu Hafsa S.H., Salem A.Z.M., Hassan A.A., Kholif A.E., Elghandour M.M.Y., Barbabosa A., Lopez S.(2016).Digestion, growth performance and caecal fermentation in growing rabbits fed diets containing foliage of browse trees. World Rabbit Sci., 24: 283-293
- Abdel-Khalek, A.E., Abd El-Ghani, A.I., El-Ayouty, S.A. and Shatifa, M.A. (2000): Some blood constituents

and characteristics of gastrointestinal tract in new zealand white rabbits fed diets contrining silage. Egyptian J. Anim. Prod., 37 (2): 107-119.

- Abdel-Khalek, A.E., Kalaba, Z.M. and EL-Gogary, M.R. (2011): Functional, Anatomical and Histological Development of Caecum in Rabbits. Current Research in Poultry Science 1 (2): 54-65.
- Abou-Elnaga, M.K. and Selim, S. (2018): Influence of early feeding with different diet composition on performance and intestinal morphology of layer-type chicks during the brooding period. Journal of Animal and Feed Sciences, 27, 2018, 268–275.
- Ahmad, S. and Zeb, A. (2019): Effects of phenolic compounds from aqueous extract of Trifolium repens against acetaminophen induced hepatotoxicity in mice. J. Food Biochem., 43:1-11.
- Alvarez, J.L.; I Marguenda; P. García-Rebollar; R. Carabaño, C. De Blas;
 A. Corujo and A.I. García-Ruiz (2007). Effects of type and level of fiber on digestive physiology and performance in reproducing and growing rabbits. World Rabbit Sci., 15: 9-17.
- Amer,M.; El-Habibi, E. and El-Gendy, A.
 (2004): Effects of Trifolium alexandrinum extracts on Streptozotocin induced diabetes in male rats. Annals of Nutrition and Metabolism. 48 (5): 343:347.
- Asar, M. A.; Osman, M.; Yakout, H. M; Safoa, A., (2010). Utilization of corn-cob meal and faba bean straw in growing rabbit's diets and their effects on performance, digestibility and economical efficiency. Egypt. Poult. Sci., 30 (2): 415-442
- Asmaa T. Y. Kishawy, Shimaa A. Amer, Ali Osman, Shafika A. M. Elsayed, Mohamed Abd El-Hack, E. Ayman

A. Swelum, Hani Ba-Awadh and Islam M. Saadeldin (2018) :Impacts of supplementing growing rabbit diets with whey powder and citric acid on growth performance, nutrient digestibility, meat and bone analysis, and gut health AMB Expr . 8:86.

- Bancroft, J. D. and Gamble, M. (2002): "Theory and practice of histological techniques". 5th ed. Churchill Livingston, London.
- Chiou, P.W.S., B. Yu and C. Lin, (1994): Effect of different, components of dietary fiber on the intestinal morphology of domestic rabbits. Comp. Biochem. Physiol. Part A: Physiol., 108:629-638.
- De Blas, J.C.; J. Garcia and R. Carabano (1999).Role of fiber in rabbit diets. A review. Ann. Zootech., 48: 3-13.
- De Verdal H., Mignon-Grasteau S., Jeulin C., Le Bihan-Duval E., Leconte M., Mallet S., Martin C., Narcy A., (2010).Digestive tract measurements and histological adaptation in broiler lines divergently selected for digestive efficiency. Poult. Sci. 89, 1955-1961.
- Deshmukh, S. V.; Pathak, N. N., (1989). Voluntary intake and dry matter digestibility of green fodders and tree leaves in New Zealand White rabbits.
- Dehalle, C. (1981).Equilibre entre les apports azotes et energetiques dansl' alimentation du lapin en croissance. Ann. Zootech., 30: 197-208.
- Dewan, P. and Agarwal, K.N. (2020): Barseem (Trifolium alexandrinum) leaves in diet as immunonutrient; cytokine and T-cell subpopulation responses in malnutrition. Annals of pediatric Research. 4(4):1046.
- Cheiron, 18 (6): 223-225.
- Elamin, K. M.; Elkhairey, M. A.; Ahmed, H. B.; Musa, A. M.; Bakhiet, A. O., (2011). Effect of different feeds on

performance and some blood constituents of local rabbits. Res. J. Vet. Sci., 4 (2): 37-42.

- El-Nahas, H.M.; G.H.A. Ghanem; H.M.A. Gaafar and E.E. Ragheb (2004): Effect of feeding barseem and orange waste silage on productive performance of lactating friesian cows. J. Agric. Sci. Mansoura Univ., 29 (11), 6137-6148.
- Ghosh, N.; Mandal, L., (2008). Carcass and meat quality traits of rabbits (Oryctolagus cuniculus) under warm-humid condition of West Bengal, India. Livest. Res. Rural Dev., 20 (9): 146
- Garcia, J.; R. Carabano; I. Perez-Alba and J.C. De Blas (2000).Effect of fiber source on cecal fermentation and nitrogen recycled through cecotrophy in rabbits. J. Anim. Sci., 78: 638-646.
- Gaafar H.M.A., A.I.A. Abd El-Lateif, Salwa B. Abd El-Hady Archiva Zootechnica 14:4, 59-69, (2011). Effect of replacement of berseem (Trifolium alexandrinum L.) hay by berseem silage on performance of growing rabbits.
- Gidenne, T, Lebas, F., (2002). Role of dietary fibre in rabbit nutrition and in digestive troubles prevention. 2d Rabbit Congress of the Americas, Habana City, Cuba, June 19-22, 2002.
- Gidenne, T.; Carabaño, R.; Garcia, J.; de Blas, C., (2010).Fibre digestion. In: Nutrition of the rabbit - 2nd edition. De Blas, C.; Wiseman, J. (Eds). CAB International, UK.66-82.
- Hackney, B.; Dear, B.; Crocker, G., (2007). Berseem clover. New South Wales Department of Primary Industries, Primefacts, N°388.
- Hannaway, D. B.; Larson, C., (2004). Berseem Clover (Trifolium alexandrinum L.). Oregon State

University, Species Selection Information System.

- Falcao-e-Cunha L., Peres E., Freire J., Castro-Solla L. (2004). Effectsof alfalfa, wheat bran or beet pulp, with or without sunfloweroil, on caecal fermentation and on digestibility in the rabbit.*Anim. Feed Sci. Technol. 117, 131-149.*
- Fortun-lamothe, L., Gidenne, T., (2003).Besoins nutritionnels du la pereau et stratégies d'alimentation autour du sevrage. INRA Prod. Anim., 2003, 16:39-47.
- Fekete, S. and J. Bokori (1985). The effect of the fibre and protein level of ration upon the cocotrophy of rabbit. J. Appl. Rabbit Res., 8: 68-71.
- Hedhly, T.; Miladi, D.; Rekik, B.; Bergaoui, R., (2011). Effect of integration of Avena sativa L. and Trifolium alexandrinum L. in the ration on milk production performance of rabbit does. Res. Opinions Anim. & Vet. Sci., 1 (4): 245-249.
- Iji PA. (1999)The impact of cereal nonstarch polysaccharides on intestinal development and function in broiler chickens. World PoultSci J. 55:375–87.
- Johnson, I.T., J.M. Gee and R.R. Mahoney, (1984) : Effect of dietary supplements of guar gum and cellulose on intestinal cell proliferation enzyme levels and sugar transport in the rat. Br.J.Nutr., 52:477-487.
- Khan, A.V.; Ahmed, Q.U.; Shukla , I. and Khan, A.A. (2012): Antibacterial activity of leaves extracts of *Trifolium alexandrinum* Linn. against pathogenic bacteria causing tropical diseases. Asian Pacific journal of Tropical Biomedicine, 2(3): 189-194.
- Iyeghe-Erakpotobor, G.T. and Muhammad, I.R. (2008). Intake of tropical grass, legume and legume-

grass mixtures by rabbits. Trop. Grasslands, 42: 112-119.

- Lebas, F. (1983). Small-scale rabbit production, feeding and management system. World Anim. Rev., 46: 11.
- Mahmoud, A.E.M. and Ebeid, H.M. (2014): Effect of Green Forage Type on Productive Performance and Milk Composition of Lactating Egyptian Buffalo. Asian Journal of Animal and Veterinary Advances, 9: 27-36.
- Ogunsipe M.H.; Agbede, J.O. and Adedeji, O.A. (2014). Performance response, carcass evaluation and economic benefit of rabbits fed sorghum offal-based diets. AJFAND, 14: 8585-8601.
- Oloruntola, O.D; Daramola, O.T. and Omoniyi, S.O. (2015).Effect of forages on performance, carcass cuts and haematological profile of weaner rabbits. Arch. Zootec. 64 (245): 87-92.
- Odeyinka, S.M.; Oyedele, O. J.; Adeleke, T.O. and Odedire, J.A. (2008): Reproductive performance of rabbits fed Moringa oleifera as a replacement for Centro sema pubescens. 9th World Rabbit Congress, Verona, Italy. 411-416.
- Omara, S.M.A.; N.S. Isshak; Y.A. Mady and Neamat A. Badawy (2005). Silage in rabbit feeding II- Live body weight gain, feed and economic efficiencies. Proc. 2nd Conf. Anim. Prod. Res. Inst., Sakha 27-29 Sept., p. 503.
- Osakwe, I.I. and Nwose, R.N. (2008). Feed intake and nutrient digestibility of weaner rabbits fed cassava peel as replacement for maize. Anim Res Int, 5: 770-773.
- Oliveira, M.C.D, Cristina de, M., Silva, D.M.D, Dias, D.M.B. (2013) : Effect of feed restriction on organs and intestinal mucosa of growing rabbits. R. Bras. Zootec., v.42,n.7, p.530-534.

- Prebble, J, Langford, F, Shaw, D & Meredith, A(2015). 'The effect of four different feeding regimes on rabbit behaviour' Applied Animal Behaviour Science, vol 169, pp. 86-92. DOI: 10.1016/j.applanim.05.003.
- Samanya M., Yamauchi K., (2002). Histological alterations of intestinal villi in chickens fed dried Bacillus subtilis var. natto. Comp. Biochem. Physiol. A. Mol. Integr. Physiol. 133, 95–104.
- Thomas DV, Ravindran V. (2008) Effect of cereal type on the performance, gastrointestinal tract development and intestinal morphology of the newly hatched broiler chick. J Poult Sci. 45:46–50.
- Tschudin, A.; Clauss, M.; Codron, D.; Liesegang, A.; Hatt, J. M., (2011): Water intake in domestic rabbits (Oryctolagus cuniculus) from open dishes and nipple drinkers under different water and feeding regimes. Journal of Animal Physiology and Animal Nutrition 95, 499–511.
- Turguta, G.; Enlib, Y.; Kaptanoğlub, B.; Turguta, S. and Gença, O. (2006): Changes in the levels of MDA and GSH in mice serum, liver and spleen after aluminum administration. Eastern Journal of Medicine: 11: 7-12.
- Ukpe, N.E.; Ukpe, I.E. and Ilo, S.U. (2009). Effect of feeding three types of forage on the performance of weaner rabbits. Proceedings of the 14th Annual Conference of Animal Science Association of Nigeria (ASAN). LAUTECH. Ogbomoso. Nigeria pp. 357-358.
- Wang J.X., Peng K.M., (2008). Developmental morphology of the small intestine of African ostrich chicks. Poult. Sci. 87, 2629–2635,
- Walaa A. Salama and Enayat H. Abo El-Azayem, (2018). Partial replacement of clover hay by

discarded palm fronds on performance of growing rabbits Egyptian journal of rabbit science, 28 (1): 173 -193.

- Yang H., Wang Z., Shi S., Lu J., Li W., (2009). Effects of starter feeding time on body growth and viscera development of newly hatched chicks. Ital. J. Anim. Sci. 8, 585– 593,
- Yamauchi K-E (2002). Review on chicken intestinal villus histological

Alterations related with intestinal function. J Poult Sci. 39:229–42.

Zitnan, R.; J. Voigt1, S. Kuhla, J. Wegner, A. Chudy, U. Schoenhusen, M. M. Zupcanova, Brna, H. Hagemeister (2008) :Morphology of small intestinal mucosa and weight change with intestinal metabolic type of cattle .Veterinarni Medicina, 53, (10): 525-532.