Assessment of the Possible Oxidative Hepatotoxicity Induced by Cannabis and Pregabalin in Rats

Sherine Abbas; Shereen M. Mahmoud; Kawther Abd Elwahed Elhady and Rania Helmi Abdou

Department of Forensic Medicine & Toxicology, Faculty of Veterinary Medicine, Suez Canal University, Ismailia, Egypt, 41522.

Abstract:

Recently, great of consideration has been rewarded to Cannabis and Pregabalin because of the important role of their uses, by their presence in food, oil and fiber for humans and animals, and therapeutics also for their addiction effects. The present study pointed to scrutinize oxidative stress and histopathological changes in liver of rats caused by cannabis as well as Pregabalin. In this study, Thirty Wistar male mice were clustered into three group. First group kept as negative control, second group was cannabis group (administered Cannabis by gastric tube at a dose of 3 mg/kg b.wt.) and third group was the pregablin group, (administered pregabalin by gastric tube on a dosage of 30 mg/kg b.wt.) every day for eight weeks. Oxidative stress parameters (MDA and GSH) were done and analyzed in serum. Histopathological examination of the liver sections was done. Results revealed that, cannabis cluster showed significant increase while, pregabalin showed significant decrease in MDA activity compared with control cluster; whereas Cannabis resulted in substantial reduction in the level of GSH while, pregabalin showed substantial increase in GSH level compared with control group. Along with, there were some pathological changes in liver tissue.

Keywords: Cannabis, Pregabalin, oxidative stress, Histopathology, liver.

Introduction

Cannabis is used for recreational purposes in some geographic areas, and at the same time it's distributed as a drug of abuse with strict restrictions in utmost countries.

A dilemma girding cannabis safety and implicit remedial effectiveness arises among researchers because ultimate of the systemic reviews on cannabis use reported that cannabis has dangerous issues and showed the clinical features of acute cannabis ingestion among children and grown-ups that include anxiety, respiratory torture, dropped situations of knowledge, confusion and intoxication, psychiatric symptoms (*Prattetal., 2019 and Champagne et al., 2020*).

Pregabalin, sold under the brand name Lyrica[®] among others, is an

anticonvulsant, analgesic and anxiolytic medicine used to treat epilepsy, neuropathic pain, fibromyalgia, restless leg pattern, opioid retirement and generalized anxiety complaint (GAD). Pregabalin is one of the new medicine for epilepsy drugs, which is a lipophilic analogue of gammaamino butyric acid (GABA) designed to drawn-out through the blood brain barricade. (Evoyetal., 2017).

Meanwhile, the entrance of calcium into the neurons is the core experience that stimulates vesicle conflation with the cell membrane, the effective gradient of Pregabalin at the channel of calcium of the neurons outcomes in reticence of the release of calcium dependently of the excitatory neurotransmitters convoluted in pathways of pain sensation, containing calcitonin gene-related peptides, glutamate and noradrenaline (*Stahl, 2004; Martiinotti et al., 2013; and deGuglielmo et al., 2013).*

Antioxidants hinder the process of the biomolecules oxidation, and help the destruction of cell. Currently, a great interest has been focused on the road to the documentation of the antioxidants with natural origin that could be needed in the utilization for mortal intake. Cannabis recently has attainment significance for its powerful antioxidant exertion. Current studies have exposed that the active matters pulled from cannabis have pharmacological analogous as antioxidant and antimicrobial effects (*Tang. H. et al., 2009*).

The present study pointed to examine oxidative stress and histopathological changes in liver of rats caused by cannabis as well as Pregabalin.

Materials and methods

Experiment were conducted on Wistar rats administered the Pregablin or cannabis by gastric tube for a period of 8 weeks to descry their deposit in serum and hair.

Drugs

Pregablin was used in this study under the trade name Pregavalex[®], each capsule contains 150 mg pregabalin base. It's produced by Eva Pharma Company, Egypt.

Cannabis: was bought from Alibaba online chemical store. (500mg).

Experimental Animals

Thirty Wistar male rats clinically healthy, weighting from 120 to 130 gm. Rats were obtained from the house of the lab animals, Faculty of veterinary Medicine, Suez Canal University, Ismailia. There was an adaptation period for 3 weeks before the experiment start. Animal were kept on

standard ration.

Experimental design

Animals were weighted and aimlessly allocated one of the treatment groups to have nearly the same original body weights. The experimental animals were Commented [m1]: Please mention the concentration of the extract

classified into 3 Groups (n = 10/ group).

Study groups

Cannabis group :10 rats received a daily dose of ½ ml of water containing 3mg extract /kg body weight (by stomach tube) (*NAHAS Gabriel*, 1972)

Pregablin group: 10 rats administered a daily dose of ½ ml of water contains 30mg pregablin/kg by stomach tube

(Sarah Hamed N. et al., 4 2020)

Control group: 10 rats received blank tab water without medications.

Histopathological examination

At the end of the experiment, 5 rats of each group (15 rats) were sacrificed for

histopathological examination, livers were removed and fixed in 10% formalin and embedded in paraffin. Sections of 3µm consistence from each block were succumbed, attached to glass slide, stained by eosin and hematoxylin (H&E). (Bancroft and Gamble, 2008)

Oxidative stress labels tests

Serum of each rat were collected from blood samples kept frozen at

 Table (1): The effect of daily oral administration of cannabis and pregablin for 8 weeks on oxidative biomarkers malondialdehyde (MDA) and glutathione (GSH) in rat's serum.

Biochemical marker	Experimental groups (n=5)			
	Control	Cannabis	Pregabalin	
MDA (nmol/ml)	35.60±2.84b	47.20±3.61ª	26.00±2.12°	
GSH (mg/dL)	1.52±0.18 ^b	0.76±0.08°	3.80±0.37 ^a	

Values are presented as means \pm SEM. In the same row different letters indicate significances at $P \le 0.05$

135

the temperature of -20 for the process of recognition the MDA and GSH, using commercially available diagnostic kits.

Bio Vision's Apo GSH TM Colorimetric Assay Kit, USA)

Statistical analysis

Attained outcomes were statistically signified as mean ± Standard error using statistical software package SPSS for Windows (Version 21.0;SPSS Inc., Chicago, IL, USA) statistics were examined by onewav ANOVA followed by Duncan's post hoc test for comparisons of multiple group.

Results

Serum malondialdehyde (MDA) & glutathione (GSH) activities:

As shown in table 1 & figure 1&2, cannabis group showed significant increase, while pregablin showed significant decrease in MDA activity compared with control group Serum.

Cannabis results showed a significant decrease in GSH level, while pregablin showed a significant increase in GSH level with the comparison of control group.

Table (2): The outcome of daily oral administration of cannabis and pregablin for 8 weeks on histopathological changes in rat's liver.

Groups	Control	Pregabalin	Cannabis
histopathological changes and grading	No pathological changes	Staging=0 Grading= 1 "Lytic necrosis" Mildly dilated sinusoids, some congestion in CV with coagulative necrosis in hepatocytes	Staging=0 Grading= 2 "Lytic necrosis" Significantly dilated sinusoids vacuolated cytoplasm in hepatocytes

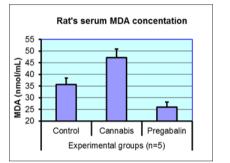

Fig.1: Effects of daily oral administration of cannabis and pregablin for 8 weeks on serum malondialdehyde (MDA) in rats.

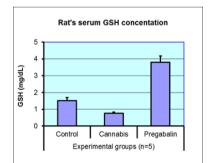

Fig.2: Effect of daily oral administration of cannabis and pregablin for 8 weeks on glutathione (GSH) in rat's serum.

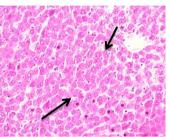

Fig.3: Liver of control group at week 8 shows Higher showing even hepatocytes arranged in plates with patent sinusoids (Black arrows) (H&E, 400x)

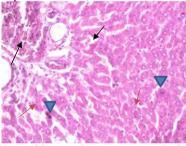

Fig.4: Liver of cannabis-treated group at week 8 of cannabis oral administration shows congested vessels in portal tract (Black arrows). There are dilated sinusoids (Red arrows). There are foci of lytic necrosis (Arrowheads). Hepatocytes show vacuolated cytoplasm (H&E, 400x).

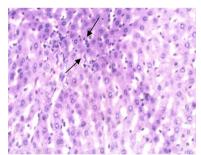

Fig.5: Liver of pregablin-treated group at week 8 of pregablin oral admnistration shows coagulative nercrosis of hepatocytes with mildly dilated sinusoids and a focus of lobular inflammation (Black arrows) (H&E, 400x).

Discussion

Cannabis and pregablin effects on oxidative status and histopathology of rat's liver were evaluated after daily drug administration for 8 weeks in Wistar male rats.

Malondialdehyde (MDA) is one of the end products of peroxidation in the cells. in Α rise free revolutionaries' reasons over manufacture of MDA Malondialdehyde position is generally recognized as a marker of oxidative stress and the antioxidant grade in cancerous cases (Gawell. et al., 2004).

Considering the essential part of glutathione in the cellular defense, our study also measured its situations after cannabis and pregabalin treatment. The attained results showed that cannabis treatment induced a significant drop in GSH levels while pregablin induced a significant increase in GSH level in comparison to the control group. While, cannabistreated group showed significant increase, and pregablin showed significant drop in MDA levels compared with control group.

Those results were matching to Nevenka et al. (2019) who demonstrated that GSH levels in cannabis treated rats slightly lowered compared to controls. Those results also came in accordance with Jaiyeola Abiola. et al. (2022) who stated that the control group had a significantly advanced GSH level in Cannabis treated rats with slight decrease in

SOD activity.

Kubiliene, A. et al. (2021) reported that the GSH level was inferior (p > 0.05) in the serum of the rats that had Cannabis, MDA absorption in was just (p > 0.05) more superior than the control group, also this result came in on agreement with the results in our study that showed an increase in the MDA level of the cannabis treated groups orally while there was decrease in the GSH level also in cannabis treated groups.

The results of *Omar et al. (2018)* came matching to our findings as the reported that MDA levels significantly increased at oral administrated cannabis groups as compared to the saline control group, also they supported our results in GSH levels as they demonstrated that in cannabis treated rats, the levels of GSH decreased compared to control groups.

Patryk et al. (2020) results came in agreement with our results as they mentioned that products of lipid peroxidation increased in the Cannabis orally treated rats as (MDA increased +82%).

The levels of GSH were higher in the Pregabalin treated group versus control group (*Salem et al., 2020*), this support the result of GSH level in our study as GSH level increased compared to control group.

Darwish and Dessouky (2015) study confirmed those findings as oral administration of Pregabalin also elevated GSH level and decreased the level of MDA level compared to control group, based on the present results of this study, Pregabalin treatment for 8 weeks decreased the concentrations of serum malondialdehvde (MDA). Moustafa et al. (2018) showed same results in decreasing MDA level after Pregabalin oral treatment; Malondialdehyde (MDA) is an indicator of lipid peroxidation and is generally used for this purpose.

Heba et al. (2010) showed in their histopathological findings of the liver in the cannabis treated group that there were areas of congestion of blood vessels, Most of the hepatocytes show vacuolated or ratified or hyalinized cytoplasm which came with accordance in our study that showed congested vessels in portal tract and hepatocytes show vacuolated cytoplasm, those results were supported by Omar et al. (2018) who reported that In the circumstance of animals treated with Cannabis ,there were tiny degeneration and karyolysis of vacuoles of hepatocytes plus widened, congestion of the portal vein which agreed with ore histopathological findings in liver. Histopathological findings in our study where liver in Pregablin group showed coagulative nercrosis of hepatocytes at 8th week of pregabalin oral administration, similar results reported by Ghaleb Sherien et al. (2021) who reported that histopathological observations in the liver of pregabalin treated group showed coagulative necrosis of hepatocytes and hemorrhages.

Ismail et al. (2022) mentioned that histopathological there were changes in liver sinusoids separating the hepatocytes also dilated central vein (CV) and it was congested with red blood cells and there was also cellular infiltration. which came in accordance with our histopathological findings in that showed mildly dilated sinusoids, some congestion in CV hepatocytes at 8th week of pregablin oral administration.

Conclusion

1. Cannabis revealed oxidative stress effects as it significantly increased MDA and significantly decreased GSH, while pregabalin showed the inverse results.

2. Both cannabis and pregabalin produced different pathological lesions in liver.

References

Champagne, A.S.; McFaull, S.R.; Thompson, W.; Bang, F. (2020). Surveillance from the high ground: Sentinel surveillance of injuries and poisonings associated with cannabis. *Health Promot. Chronic Dis. Prev. Can. Res. Policy Pract.*, 40, 184– 192.

Darwish, I. E. S., & Dessouky, I. S. (2015). Does Serum Visfatin Represent a Biochemical Marker to an Experimental Peripheral Neuropathic Pain in Mice. Pharmacology, 96(5-6), 248–252. doi:10.1159/000439537

de Guglielmo G, Cippitelli A, Somaini L, Gerra G, Li H, Stopponi S, Ubaldi M, Kallupi M, Ciccocioppo R. (2013) Pregabalin reduces cocaine self-administration and relapse to cocaine seeking in the rat. Addict Biol.

Evoy KE, Morrison MD, Saklad SR. (2017). Abuse and Misuse of Pregabalin and Gabapentin. Drugs. Mar;77(4):403-426. doi: 10.1007/s40265-017-0700-x.

PMID: 28144823.

Gabriel G. NAHAS. (1972). Toxicology and pharmacology of cannabis sativa with special reference to Δ 9-THC.united nation office of drug and crime. 11 to 27.

Gaweł S. Wardas M. Niedworok Wardas Р. E. Dialdehvd (2004).malonowy (MDA) jako wskaźnik procesów peroksydacji lipidów w organizmie [Malondialdehyde (MDA) as a lipid peroxidation marker]. Wiad Lek.;57(9-10):453-5. Polish. PMID: 15765761.

Heba A Yassa, Abd El Wahab A Dawood, Manal M Shehata, Randa H Abdel-Hady and Khaled M Abdel Aal, (2010). Subchronic toxicity of cannabis leaves on male albino rats. Human and Experimental Toxicology.29(1) 37– 47

Ismail Omnia I, Eman S. Shaltout, Nora Z. Abdellah2, Diab F. Hetta3, Wael M. A. Abd El-Ghani4, Lobna A. Abdelzaher5, Ahmed Mohamed Mohamed Mahmoud5, Asmaa M. Hasan6, Noha A. Rashed1 and Noha Esmael Ebrahem (2022). teratogenic effect (The of pregabalin on heart, liver and kidney in rats: a light microscopic, electron microscopic and immunohistochemical study) BMC Pharmacology and Toxicology 23:4 Jaiveola Abiola. Kajero, corresponding .Sorava Seedat,1 Jude Ohaeri,Abidemi Akindele.3 and Oluwagbemiga Aina (2022). Effects of cannabidiol on vacuous chewing movements, plasma glucose and oxidative stress indices in rats administered high dose risperidone Published online.2022 Nov 16 Sci Rep.; 12: 19718.

Kubiliene, A.; Mickute, K.; Baranauskaite, J.; Marksa, M.; Liekis, A.; Sadauskiene, I. (2021). The Effects of Cannabis sativa L. Extract on Oxidative Stress Markers in Vivo. Life 11, 647.

Martinotti G, Lupi M, Sarchione F, Santacroce R, Salone A, De Berardis D, Serroni N, Cavuto M, Signorelli M, Aguglia E, Valchera A, Iasevoli F, Di Giannantonio M. (2013). The potential of pregabalin in neurology, psychiatry and addiction: a qualitative overview. Curr Pharm Des.;19:6367–74.

Moustafa, P.E., Abdelkader, N.F., El Awdan, S.A., El-Shabrawy, O.A. and Zaki, H.F. (2018). Liraglutide ameliorated peripheral neuropathy in diabetic rats: Involvement of oxidative stress, inflammation and extracellular matrix remodeling. J. Neurochem., 146: 173-185.

Nevenka Kopjar, Nino Fuchs,2, Suzana Žunec, Anja Mikolić, Vedran Micek, Goran Kozina, Ana Lucić Vrdoljak,1 and Irena Brčić Karačonji1. (2019). DNA Damaging Effects, Oxidative Stress Responses and Cholinesterase Activity in Blood and Brain of Wistar Rats Exposed to Δ9-Tetrahydrocannabinol Published online 2019 Apr 19. Molecules Apr;24(8): 1560.

Omar M. E. Abdel-Salam, Saffa Metwaly, Amany Ameen Sleem, Fatma Adly Morsy & Hafiza A

Sharaf (2013). Cannabis sativa exacerbates hepatic injury caused by acetaminophen or carbon tetrachloride in rats Comparative Clinical Pathology volume 22, pages209–218

Patryk Remiszewski, Iwona Jarocka-Karpowicz, Michał Biernacki. Anna Jastrzab, Eberhard Schlicker, Marek Toczek, Ewa Harasim-Symbor, Anna Pedzińska-Betiuk and (2020). Barbara Malinowska Cannabidiol Chronic Administration Fails to Diminish Blood Pressure in Rats with Primary and Secondary Hypertension Despite Its Effects on Cardiac and Plasma Endocannabinoid System, Oxidative Stress and Lipid Metabolism. Int. J. Mol. Sci, 21(4), 1295

Pratt, M.; Stevens, A.; Thuku, M.; Butler, C.; Skidmore, B.; Wieland, L.S.; Clemons, M.; Kanji, S.; Hutton, B. (2019) Benefits and harms of medical cannabis: A scoping review of systematic reviews. *Syst. Rev.*, 8, 320.

Sarah Hamed N. Taha1 & Hala Saied Zaghloul1 & Abla Abd El Rahman Ali1 & Iman Fawzy Gaballah1 & Laila Ahmed Rashed2 & Basma Emad Aboulhoda3(2020). The neurotoxic effect of long-term use of high-dose Pregabalin and the role of alpha tocopherol in amelioration: implication of MAPK signaling with oxidative stress and apoptosis Naunyn-Schmiedeberg's Archives of Pharmacology 393:1635-1648.

Salem Hareedy, M, Mohamed Tawfik, K, Badary, DM, Ahmed Mahmoud, W, Mohamed Mohamed, E. (2020). Pregabalin administration and withdrawal affect testicular structure and functions in rats. Andrologia.; 52: e13808.

Sherien S. Ghaleb, Amir Eid, Olivia G. Michel Zakic and Amr R. Zaki d. (2021). Toxicological Effects of Long Term Pregabalin Abuse on Liver of Adult Albino Rats) MJMR, Vol. 32, No. 1, 2021, pages (1-8).

Stahl SM. (2004). Anticonvulsants as anxiolytics, part 2: pregabalin and gabapentin as alpha (2) delta ligands at voltage-gated calcium channels. J Clin Psychiatry.;65:460–1.

Tang, C.-H.; Wang, X.-S.; Yang, X.-Q. (2009), Enzymatic hydrolysis of hemp (Cannabis sativa L.) protein isolate by various proteases resulting hydrolysates. Food Chem. and antioxidant properties of the 114, 1484–1490.

الملخص العربي

التسمم الكبدي التأكسدي الناتج عن القنب و البريجابالين شيرين عباس، شيرين محمد محمود²، كوثر عبدالواحد الهادي³، و رانيا حلمي عبده⁴ قسم الطب الشرعي و السموم، كليه الطب البيطري، جامعه قناه السويس

أجريت الدراسة الحالية على ثلاثين من ذكور الجرذان السليمة ، وزنها حوالي ٢٠١-١٣٠جم. تم الحصول على الفئران من بيت الحيوان بكلية الطب البيطري جامعة قناة السويس بالإسماعيلية. تركت الحيوانات ثلاثة أسابيع للتكيف قبل الدراسة. تم فحص الحيوانات سريريًا على وجه الخصوص من أجل جلدها وشعر ها وكان جميعهم على ما يبدو بصحة جيدة ولديهم بشرة وشعر طبيعي. تم إيواء الحيوانات والمحافظة عليها على عليقة قياسية مكونة من (٧٢٪ ذرة ، ٢٧٪ فول صويا و ١٪ مسحوق سمك) وتم توفير العلف والماء حسب الرغبة.

تم تقسيم الحيوانات إلى ثلاث مجمو عات. كل مجمو عة تحتوي على عشرة فئران ، المجمو عة الاولى هي مجموعة ضابطه ، المجموعة الثانية هي مجموعة القنب والمجموعة الثالثة هي مجموعة البريجابلين.

المجموعة الأولى من الجرذان كمجموعة ضابطه سلبيه تلقت ماء فارغًا بدون أدوية.

المجموعة الثانية من الجرذان تناولت جرعة يومية من خلاصة القنب مقدار ها (٣ ملغ مخففة بـ
 ١٤ DMSO / كغ من وزن الجسم)-عن طريق أنبوب المعدة- لمدة ثمانية أسابيع.

المجموعة الثالثة من الفنران تلقت البريجابلين يوميا عن طريق أنبوب المعدة ، بجرعة ٣٠ مجم / كجم لمدة ثمانية أسابيع.

بعد اسبوعين من بدأية الدراسة ، تم جمع عينات من المصل من خمسة جرذان لفحص الإجهاد التأكسدي على عينات المصل.

بعد ثمانية أسابيع تم أخذ نفس العينات مرة أخرى من الخمسة جرذان المتبقيه من كل مجموعة. تم أخذ عينات من الكبد للفحص النسيجي

مؤشرات الاجهاد التأكسدي:

:(malondialdehyde MDA) ([§]

أظهرت مجموعة القنب زيادة معنوية بينما أظهرت مجموعة البريجابلين انخفاضًا معنويا في نشاط. MDA مقارنة بالمجموعة الضابطه.

ب) الجلوتاثيون (GSH):

نتَج عن القنب انخفاض مُعنوي في مستوى GSH بينما أظهر البريجابالين زيادة معنوية في مستوى. GSH مقارنة بالمجموعة الضابطة.

نتائج الفحص النسيجى:

أ) أنسجة الكبد: بفحص أنسجة الكبد وجد تغير ات سرطانية أو خلل نسيجي.