

Egyptian Journal of Veterinary Sciences https://ejvs.journals.ekb.eg/

Histopathological Alteration and Protein Markers Expression in Vaccinated Broilers Supplemented With *Saccharomyces cerevisiae* and Probiotic

Al-Ali. S.A.H¹ and Hadeel B. Al-Sabaawy^{2*}

¹Nineveh Agriculture Directorate, Mosul, Iraq, sa2387749@gmail.com, 0000-0001-6462-8655 ²Department of Pathology and Poultry Disagrees, Collage of Veteringry Medicine

²Department of Pathology and Poultry Diseases, Collage of Veterinary Medicine, University of Mosul, Iraq, hadeelbasim2006@gmail.com, 0000-0001-8077-0854

SUBSTITUTE Antibiotics as known have strong effects on body tissue, these additive materials enhance host health condition, immunity status and increase body weight. Our study displays the effects of *Saccharomyces cerevisiae* (*s. cerevisiae*) and probiotic- in enhancing immune response of the host. Therefore, to explore the effects of alternative antibiotic on the histology and immunohistochemical expression on the immune organs of broilers immunized with Newcastle vaccines, sixty birds were divided randomly into 4 groups (T1-T4). T1 as a negative control, T2 immunized group with Newcastle disease virus, T3 supplemented with a mixture of *Saccharomyces cerevisiae* (3mg\kg) of body weight and probiotic (200g\100 litre of water) whileT4 supplemented with a mixture of these materials and vaccinated with ND. Histological sections of thymus glands were taken at 7 &35 days of the trail. Microscopic sections showed depletion, infiltration of inflammatory cell, hemorrhage as well as Hassal's corpuscle appeared in different sizes in the cortex and medulla. CD68 proteins expression was severe at 35 days in contrast to 7days that showed weak expression of these proteins' markers in all treated groups. We concluded that administration of (*S. cerevisiae*) and probiotic can ameliorate the immunity.

Keywords: CD68, Immune stimulator, Histopathology.

Introduction

All living beings manage not only to survive but indeed thrive in potentially hostile milieu without seeming effort. The immunity system to disease depends on the existence of a complex of a highly sophisticated and inner immunity system called lymphatic system. Newcastle disease belongs to paramyxoviridae family [1], represented a serious peril on backyard chicken and poultry industry over the world and the spread of this illness may lead to severe trade restrictions on poultry products [2]. Histopathological changes following Newcastle disease virus infection includes infiltration of inflammatory cell, depletion of the lymphoid organs, degeneration and necrosis and the severity of these changes vary according to the strain, health condition of the host, immunity status and dose of the virus. *Saccharomyces cerevisiae* is one of the more probable microorganism by-products that can be utilized in ration of animals as a dietary additive [3]. Additionally, a viable substitute for feeding animals with antibiotic [4]. In chicken diets, oligosaccharides, which is generated from the outer cell wall of Saccharomyces cerevisiae can be used as a growing promoter and as alternative

*Corresponding author: Hadeel B. Al-Sabaawy, E-mail: hadeelbasim2006@gmail.com, Tel. : 07705598182 (Received 30/06/2023, accepted 04/08/2023)

DOI: 10.21608/EJVS.2023.220448.1534

^{©2023} National Information and Documentation Center (NIDOC)

to antibiotic [5]. Bread yeast is known to contain high level of mannose, non-starch polysaccharides and glucans yeast play important role in modifying the body immune function and response through interacting with a variety of immunological cell [6]. Moreover, the cell wall ingredient yeast, particularly beta glucans play a vital role to foster the immunity task through producing naturalistic antibodies in animals [7-8]. Probiotics have been classified by world health organization (WHO) as live microorganisms that, when administered in adequate amounts confer health benefits. Fibers of probiotics are conventionally known to act as substrates for probiotic synergic bacteria, promoting their proliferation and activity, releasing of fatty acid chain and other metabolic processes in the gastrointestinal tract, providing further health benefits effects on body health condition [9]. Also, probiotics neutralize different types of enterotoxins [10], increase the activity of gastrointestinal tract-beneficial microorganism [11] and stimulate the cellular and humoral immunity [12]. Probiotics can act as anti-pathogenic material, with immunostimulant action such as stimulation of cytokines [13], development of antibody [14] and enhance expression of toll-like receptor (T-LR) [15]. The aims of the current work are to evaluate the effects of Saccharomyces cerevisiae and probiotic on Thymus glands in broilers during immunization with Newcastle virus vaccines by using CD68 markers.

Methods

The experiment was performed at the animal house, Faculty of Veterinary Medicine- University of Mosul, after a period of time. The present study was approved by the committee of the ethics for the experimentation of animals at the University. All broilers were handled based on the aforementioned principles stated by EC[16] about safeguarding animals used in this paper and other scientific research purposes.

Experimental Product

The dose of Probiotic (Baymix[®] Grobegg TM) used in the current work was 200g/100 litre of water based on the instruction of the manufacturers. The instant yeast (*S. cerevisiae* 47,1×1010 (CFU)\g) was provided from the commercial market and used with 3mg /kilograms dose according to [17]. T1, T2 and T3 were vaccinated with (1000/10 litres of water) Lasota (Cevac NEWL) at 1,14, and 28 days of age.

Egypt. J. Vet. Sci. Vol. 54, No. 6 (2023)

Trail design

A total of 60 birds aged one day, weighting between 44 ± 0.04 g were utilized for this experimental. Free access to feed and drinking water was given to the broilers. All birds were vaccinated with Newcastle disease virus at (1,14 and 28 days. Animals were divided randomly into 4 groups (T1-T4) with 15 replications for each group. T1 was a negative control, T2 positive control and immunized with ND, T3 supplemented with a mixture of these materials. T4 supplemented with a mixture of *Saccharomyces cerevisiae* and probiotic and vaccinated with ND, thymus glands' samples were taken at 7and35 days of the trail.

Histopathological section:

Formalin in a concentration of 10% was used to prepare and fix tissue samples. Fixed tissues were then routinely embedded in blocks of paraffin wax. A 4-5 μ m section of Thymus glands from all broilers were stained and placed on poly-L-lysine slides for microscopic analysis using H&E stain, then these sections were assessed by Al-Sabaawy *et al.* [18].

Immunohistochemical analysis:

IHC included the following steps dewaxing of the section in xylene, rehydration in a series of ethanol alcohol followed by washing in buffered saline and to suppress the activity of endogenous peroxidase, a solution with (3%) of hydrogen peroxides-methanol was added for 30 minutes, then blocked for 1 hour at 25 Celsius and incubated with primary Ab at 4 Celsius for 24 hours. The primary Ab utilized was CD68 rabbit monoclonal (in a dilution of1:200, kp1, China). After washing for 3 times, the sections were incubated with IgG for one hour at 36-37 Celsius .as well as after washing for 3 times, a complex of an avidin -biotin was used for detection then stained with H stain for 1-hour, washed dehydration and covered by cover-slipped-slides. At last, sections were examined by a microscope and digital camera (19).

Scoring of IHC

Sections were examined under a microscope at higher power (400) μ m to determination the immunoreaction. Positive expressions of CD68 were estimated the positive average and the staining intensity nucleus proteins expression of CD68 were recorded by three scales as a negative, mild, moderate and sever expressions [20].

Results

Histological findings noted in various broilers Thymus glands were subjected to consideration. In T1 (negative control), predominant Thymus glands areas were visual including corte, medulla and lobule (Fig. 1). While the Thymus glands in T2 that immunized with ND showed depletion of the medulla and infiltration of inflammatory cells (Fig. 2). Meanwhile, T3 treated with a mixture of the materials and vaccinated with ND showed Hassall's corpuscle which was more intensive in the week five in contrast to week 1 (Fig. 3). Sever infiltration of inflammatory cells was noted in T4 (Fig. 4).

IHC results

Estimations of CD68 levels in the Thymus glands of different broilers groups. Immunity organ represented by (Thymus glands) were stained with an antiCD68 markers, that appeared as brown dotes color inside the cells. Each cell in the Thymus glands of the 4 birds' groups-T1, T2, T3 andT4 were estimated individually. As shown in T3 (Fig. 7) that showed severe positive reaction of the CD68 when confirmed to (5, 6 and 8) at week one but this marker expression was stronger in the same groups at week five (Fig. 11) when compared with the last groups (Figs. 9, 10 and12).

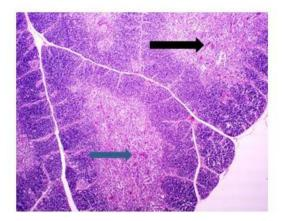

Fig.1. Histopath section, T1 group showed hemorrhage inside medulla (blue arrow) with infiltration of inflammatory cells (black arrow), H&E, 10X.

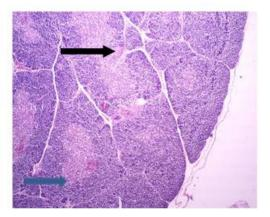

Fig. 2. Histopath section, T2 group showed depletion of medulla (black arrow) and inflammatory cells (blue arrow), H&E, 10X.

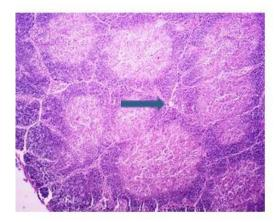

Fig. 3. Histopath section, T3 groups showed Hassal's corpuscle (black arrow), H&E, 10X.

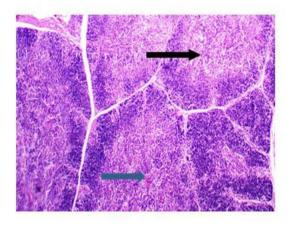

Fig. 4. Histopath section, T4 groups showed infiltration of inflammatory cells (black arrow), H&E,10X.

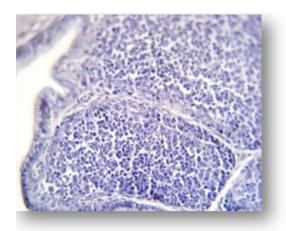

Fig. 5. Histopath section, T1 groups, W1 showed (negative) expression of CD68, 400X.

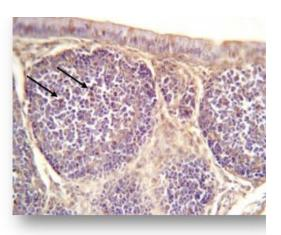

Fig. 6. Histopath section, T2 groups W1, showed (mild) expression of CD68, 400X/

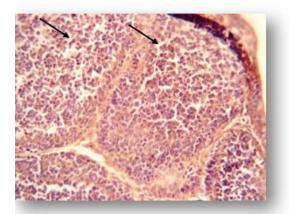

Fig. 7. Histopath. section, T3 groups W1, showed sever expression of CD68, 400X

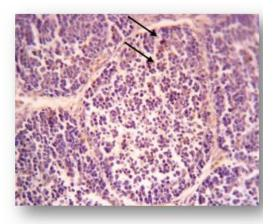

Fig. 8. . Histopath. section, T4 groups W1, showed moderate expression of CD68, 400X

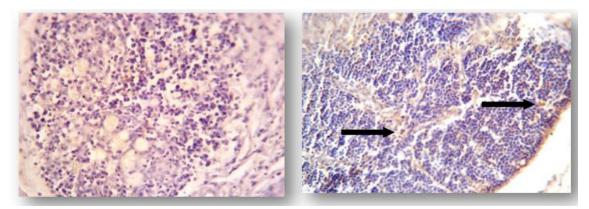

Fig. 9. Histopath section, T1 groups W5, showed negative expression of CD68, 400X.

Fig. 10. Histopath section, T2 groups W5, showed mild expression of CD68, 400X.

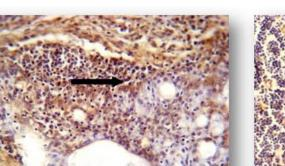

Fig. 11. Histopath. section, T3 groups W5, showed severe expression of CD68, 400X.

Discussion

Immune stimulant like material Saccharomyces cerevisiae and probiotic has different beneficial impacts on human being and animals' health condition; these agents are used as a feed supplement in farms' livestock and broils [21]. Histological results in various broilers' thymus glands were subjected to discernment and these lesions represented by hemorrhage, infiltration of inflammatory cells. In addition, depletion of medulla and cortex and these may be contributed to specific trail statues (length of the experiment, presence or absence of particular difficulties, stressful condition) as well as due to the difference in the components of these materials that are used as substitutes for antibiotics, live yeast containing (B-glucans and MOS) and the activity of these materials differs according to fermentation conditions, methods of cultivation and its substrates (breads, wine and beer) [22-23]. Emmanuel and his colleagues [2007] mentioned

that using a complex of *Saccharomyces cerevisiae* and probiotic in diets of farm animals produced an immediate inflammatory response characterized by alteration in the expression of serum amyloid and lipopolysaccharides binding proteins. Emmanuel et al.[25] postulated this response due to lysis of pathogen by the *Saccharomyces cerevisiaes* supplemented and priming of immunity.

The proportion of CD68, T cell and CD68 could be utilized to evaluate the immunity condition of the body, CD68 is a distinctive member of the class D-related scavenger receptors [26]. It is frequently serves as a macrophage

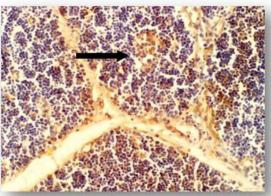

Fig. 12. Histopath. section, T4 groups W5, showed moderate expression of CD68, 400X.

indicator [27], additionally to macrophages, different immune cells can explicit this molecule like dendritic cells, basophils, mast cells and neutrophils [28] and in immunohistochemistry procedures it detected as a coarsely positive granular or a dot-like cytoplasmic staining [29]. CD68 stimulates immunity of the body, enhances B-lymphocytes to produce antibodies, improves the immunity function as well as plays an important role in proliferation and differentiation of T-lymphocytes. Expression of CD68 proteins was more stronger in the five weeks in contrast to the first week and this may be contributed to the type of alternative antibiotic, concentration, time of feeding. These results agreement with some authors[30,31] who mentioned that supplement of broilers with yeast increased the expression of CD4, CD8and CD68 in peripheral blood and in the epithelial lymphocytes, supplement of animals with these materials was useful in modulating the immune system and helped the animals against infection. Uses of Saccharomyces cerevisiae and probiotic enhance immune response particularly by eradicating pathogens via perforins and granenzymes. Additionally, boilers supplemented with these materials showed an increase in the expression of CD68 [32&33].

Conclusion

Over all, we concluded from our results that using of *Saccharomyces cerevisiae* and probiotic has clear effects on the immunity of the animal body and enhances its health. In addition, CD68 proteins expression was more sever in week 5 in contrast to week 1. Acknowledgement Non-applicable

Conflict of interest We declare that no conflict of interest

Funding statement Self funding.

References

- Brown, C., Zhang, J., Pantin-Jackwood, M., Dimitrov, K., Ferreira, H, L. and Suarez, D. In situ cytokine gene expression in early stage of virulent Newcastle disease in chickens. *Veterinary Pathology*, **59**(1),75–81(2021). http://dx.doi. org/10.1177/03009858211045945
- Abdoshah, M.,Hassanzadeh, M., Masoudi, S., Ashtari, A. and Yousefi, A. M. Review for "Thermoresistant Newcastle disease vaccine effectively protects SPF, native, and commercial chickens in challenge with virulent virus *.Veterinary Medicine and Science*, 8(4),1539-1546 (2022) http://dx.doi.org/10.1002/vms3.794.
- Long Liu, Liu. and Mahfuz Piao. Effects of Forsythia Suspense Extract as an Antibiotics Substitute on Growth Performance, Nutrient Digestibility, Serum Antioxidant Capacity, Fecal Escherichia coli Concentration and Intestinal Morphology of Weaned Piglets. *Ani.*, 9(10),729 (2019). http://dx.doi.org/10.3390/ani9100729
- Aalaei, M., Khatibjoo, A., Zaghari, M., Taherpou, K., Akbari-Gharaei, M. and Soltani, M. Effect of single- and multi-strain probiotics on broiler breeder performance, immunity and intestinal toll-like receptors expression. *Journal of Applied Animal Research*, 47(1), 236–242 (2019). http:// dx.doi.org/10.1080/09712119.2019.1618311
- Sousa, R., Dourado, L., Lopes, J., Fernandes, M., Kato, R. and Nascimento, D. Effect of an Enzymatic Blend and Yeast on the Performance, Carcass Yield and Histomorphometry of the Small Intestine in Broilers from 21 to 42 Days of Age. *Brazilian Journal of Poultry Science*, 21(2) eRBCA-2018-0758, pp 1-8 (2019). http://dx.doi. org/10.1590/1806-9061-2018-0758
- Jha, R., Das, R., Oak, S. and Mishra, P. Probiotics (Direct-Fed Microbials) in poultry nutrition and their effects on nutrient utilization, growth and laying performance, and gut Health: A systematic review. *Animals*, **10**(10),1863 (2020). https://doi. org/ 10.3390/ani10101863

- Shurson, G, C. Yeast and yeast derivatives in feed additives and ingredients: Sources, characteristics, animal responses, and quantification methods. *Anim. Feed Sci. Technol.*, 235, 60–76 (2018).
- Song, B., Tang, D., Yan, S., Fan, H., Li, G. and Shahid, M. S. Effects of age on immune function in broiler chickens. *Journal of Animal Science and Biotechnology*, **12**(1), 42 (2021). http://dx.doi. org/10.1186/s40104-021-00559-1
- Wang, W., Ren, W., Li, Z., Yue, Y. and Guo, Y. Effects of live yeast on immune responses and intestinal morphological structure in lipopolysaccharide (LPS)-challenged broilers. *Canadian Journal of Animal Science*, **97**(1), 136-144(2016). http://dx.doi.org/10.1139/cjas-2015-0148
- Ding, B., Zheng, J., Wang, X., Zhang, L., Sun, D. and Xing, Q. Effects of dietary yeast beta-1,3-1,6-glucan on growth performance, intestinal morphology and chosen immunity parameters changes in Haidong chicks. *Asian-Australasian Journal of Animal Sciences*, **32**(10), 1558–1564 (2019). http://dx.doi.org/10.5713/ajas.18.0962
- Davani-Davari, D., Negahdaripour, M., Karimzadeh, I., Seifan, M., Mohkam, M. and Masoumi, S. Prebiotics: Definition, Types, Sources, Mechanisms, and Clinical Applications. *Foods*, 8(3),92 (2019). http://dx.doi.org/10.3390/ foods8030092
- Dankowiakowska, A., Kozłowska, I. and Bednarczyk, M. Probiotics, prebiotics and snybiotics in poultry–mode of action, limitation, and achievements. *Journal of Central European Agriculture*, 14, 467-478 (2013). https://doi. org/10.5513/ jcea01/14.1.1222
- Mohsin, M., Abbas, R, Z., Yin, G., Sindhu, Z, U, D., Abbas, A., Huang, Z., Aleem, M, T., Saeed, Z., Afzal, M, Z. and Ejaz, A. Probiotics as therapeutic, antioxidant and immunomodulatory agents against poultry coccidiosis. *World's Poult. Sci. J.*, 77,1–15 (2021). Doi: 10.1080/00439339.2021.1883412.
- Ritzi, M. M., Abdelrahman, W., Mohnl, M. and Dalloul, R. A. Effects of probiotics and application methods on performance and response of broiler chickens to an Eimeria challenge. *Poult. Sci.*, 93,2772–2778 (2014). Doi: 10.3382/ps.2014-04207.

- Azad, M., Kalam, A., Sarker, M. and Wan, D. Immunomodulatory effects of probiotics on cytokine profiles. *BioMed. Res.*, 8063647 (2018). Doi: 10.1155/2018/8063647.
- EC Council Directive 86/609/EEC. On the approximation of laws, regulations and administrative provisions of the member states regarding the protection of animals used for experimental and other scientific purposes. Directive 86/609/EEC off. J. Eur. Union. 1986:L358/1–28.
- Jakočiūnas, T., Bonde, I., Herrgård, M., Harrison, S. J., Kristensen, M. and Pedersen, L. E. Multiplex metabolic pathway engineering using CRISPR/ Cas9 in Saccharomyces cerevisiae. *Metabolic Engineering*, 28, 213–22 (2015). http://dx.doi. org/10.1016/j.ymben.2015.01.008
- Al-Sabaawy, H. B., Rahawi, A. M. and Al-Mahmood, S. S. Standard techniques for formalinfixed paraffin-embedded tissue: A Pathologist's perspective. *Iraqi Journal of Veterinary Sciences*, 127–35(2021). http://dx.doi.org/10.33899/ ijvs.2021.131918.2023
- Baker, G. M., Bret-Mounet, V. C., Wang, T., Veta, M., Zheng, H. and Collins, L. C. Immunohistochemistry scoring of breast tumor tissue microarrays: A comparison study across three software applications. *Journal of Pathology Informatics*, 13,100118 (2022). http://dx.doi. org/10.1016/j.jpi.2022.100118
- Broadway, P., Carroll, J. and Sanchez, N. Live Yeast and Yeast Cell Wall Supplements Enhance Immune Function and Performance in Food-Producing Livestock: A Review. *Microorganisms*, 3(3),417–27(2015). http://dx.doi.org/10.3390/ microorganisms3030417
- Rizzardi, A. E., Johnson, A.T., Vogel, R.I., Pambuccian, S.E., Henriksen, J. and Skubitz, A.P. Quantitative comparison of immunohistochemical staining measured by digital image analysis versus pathologist visual scoring. *Diagnostic Pathology*, 7(1), 42 (2012). http://dx.doi.org/10.1186/1746-1596-7-42.
- Jeni, R. E., Dittoe, D. K., Olson, E. G., Lourenco, J., Corcionivoschi, N., Ricke, S. C. and Callaway, T. R. Probiotics and potential applications for alternative poultry production systems. *Poultry Science*, **100**(7), 101156(2021). https://doi. org/10.1016/ J.PSJ.2021.101156

- Maldonado Galdeano, M. C., Lemme Dumit, J. M., Thieblemont, N., Carmuega, E., Weill, R. and Perdigon, G. D.V. Stimulation of Innate Immune Cells Induced by Probiotics: Participation of Toll-Like Receptors (2015). https://www.longdom.org/ open-access/stimulation-of-innate-immune-cellsinduced-by-probiotics-participation-of-toll-likereceptors-2155-9899-1000283.pdf
- Abd El-Moneam, M. M., Fathy, N. A., Ali, N. I. and El Naggar, H. M. Improvements to the live-attenuated Newcastle disease virus vaccine using Carbopol[®] 940 as a stabilizer. *Veterinary World*, **13**(8), 1641–1646 (2020). http://dx.doi. org/10.14202/vetworld.2020.1641-1646
- Emmanuel, D., Jafari, A., Beauchemin, K., Leedle, J. and Ametaj, B. Feeding live cultures of enterococcus faecium and *saccharomyces cerevisiae* induces an inflammatory response in feedlot steers. *J. Anim. Sci.*, **85**, 233–239 (2007).
- 26. Milner, E., Stevens, B., An, M., Lam, V., Ainsworth, M., Dihle, P. and Segars, K. Utilizing Probiotics for the Prevention and Treatment of Gastrointestinal Diseases. *Frontiers in Microbiology*, **12**, 689958(2021). doi.org/10.3389/ fmicb.2021.689958
- Hashim, M. M., Arsenault, R. J., Byrd, J. A., Kogut, M. H., Al-Ajeeli, M. and Bailey, C. A. Influence of different yeast cell wall preparations and their components on performance and immune and metabolic pathways in Clostridium perfringens-challenged broiler chicks. *Poult. Sci.*, 97, 203–210 (2018).
- Munyaka, P. M., Echeverry, H., Yitbarek, A., Camelo-Jaimes, G., Sharif, S. and Guenter, W. Local and systemic innate immunity in broiler chickens supplemented with yeast-derived carbohydrates. *Poult Sci.*, **91**, 2164–2172 (2012).
- Naeim, F., Nagesh Rao, P., Song, S. X. and Phan, R. T. Principles of Immunophenotyping. *Atlas of Hematopathology*, 29–56 (2018). http://dx.doi. org/10.1016/b978-0-12-809843-1.00002-4
- Chistiakov, D. A., Killingsworth, M. C., Myasoedova, V. A., Orekhov, A. N. and Bobryshev, Y. V. CD68/macrosialin: not just a histochemical marker. *Laboratory Investigation*, 97(1), 4–13(2017). http://dx.doi.org/10.1038/ labinvest.2016.116

- Yu, X., Guo, C., Fisher, P. B., Subjeck, J. R. and Wang, X. Y. Scavenger Receptors. *Immunotherapy* of *Cancer*, 309–64 (2015). http://dx.doi. org/10.1016/bs.acr.2015.04.004
- 32. Gao, J., Zhang, H. J., Wu, S. G., Yu, S. H., Yoon, I. and Moore, D. Effect of Saccharomyces cerevisiae fermentation product on immune functions of broilers challenged with Eimeria tenella. *Poult. Sci.*, 88, 2141–2151 (2009). Doi: 10.3382/ps.2009-00151
- Thakur, A., Mikkelsen, H. and Jungersen, G. Intracellular Pathogens: Host Immunity and Microbial Persistence Strategies. *Journal of Immunology Research*, 14,1–24 (2019). http:// dx.doi.org/10.1155/2019/1356540

التغيرات النسجية المرضية والتعبير البروتيني للدجاج الملقح والمعزز بالخميرة والبروبايتك

صفاء حسن العلي وهديل باسم السبعاوي مديرية زراعة نينوى - الموصل - العراق. فرع الامراض وامراض الدواجن - كلية الطب البيطري - جامعة الموصل - الموصل -العراق.

ان لاستخدام بدائل المضادات الحياتية التأثير الواضح على انسجة الجسم ، حيث تعمل هذة البدائل على تعزيز الحالة المناعية والصحة للجسم وزيادة الوزن . تهدف در استنا الى معرفة تاثير اضافة ال*Saccharomyces والبروب*ايتك على الاستجابة المناعية للمضيف باستخدام التعبير الكيمائي المناعي , تم استخدام ستون طائرا وبعمر يوم واحد قسمت عشوائيا الى اربع مجاميع ويواقع خمسة عشر طائر مكرر لكل مجموعة اعتبرت المجموعة الأولى المجموعة الضابطة والمجموعة الثانية لقحت بلقاح النيوكاسل والمجموعة الثالثة اعتبرت المجموعة الأولى المجموعة الضابطة والمجموعة الثانية لقحت بلقاح النيوكاسل والمجموعة الثالثة محمد عريج من المعجموعة الضابطة والمجموعة الثانية لقحت بلقاح النيوكاسل والمجموعة الثالثة اعطيت مزيج من المعاد ودود ونت معنوانيا الى الربع مقاميع ويواقع خمسة عشر طائر مكرر لكل مجموعة اعطيت مزيج من المعاد تين بالاضافة الى معموعة الرابعة فقد اعطيت مزيج من المادتين بالاضافة الى مختلفة من الغدة التوثية والتي الحمر المعاء , اما المجموعة الرابعة فقد اعطيت مزيج من المادتين بالاضافة الى مختلفة من الغدة التوثية والتي اظهرت نسيجيا تغيرات تمثلت بالاستنز اف التجربة واخدت مقاطع القشرة واللب بلاضافة الى طلاح والتي الظهرت نسيجيا تغيرات تمثلت بالاستنز اف التعمين من التجربة واخدت مقاطع بال 2014 النو والتي الظهرت نسيجيا تغيرات تمثلت بالاستنز اف التعمين من المادتين المتمثل مختلفة من الغدة التوثية والتي الظهرت نسيجيا تغيرات تمثلت بالاستنز اف التماس من التجربة واخدت مقاطع مختلفة من الغدة التوثية والتي اظهرت نسيجيا تغيرات تمثلت بالاستنز اف التشاد المالية الين المتمثل مختلفة من الغدة التوثية والتي الظهرت نسيجيا تغيرات تمثلت بالاستنز و الخامس من التجربة واخدت مقاطع القشرة واللب بلاضافة الى ظهور Hassal's corpusci و مختلفة، كان التعبيرا ضيني المت للمثل مكافة المجاميع المعاملة . نستنت من منائة الدراسة الحالية ان استخدام اله معليه مالي يعبيرا ضعيفا وفي والبروبابتك يمكن ان تحسن المناعة .

الكلمات المفتاحية : CD68 ، المحفزات المناعية ، الانسجة المرضية .