



Volume 5, Issue 7, July 2023 https://ijma.journals.ekb.eg/

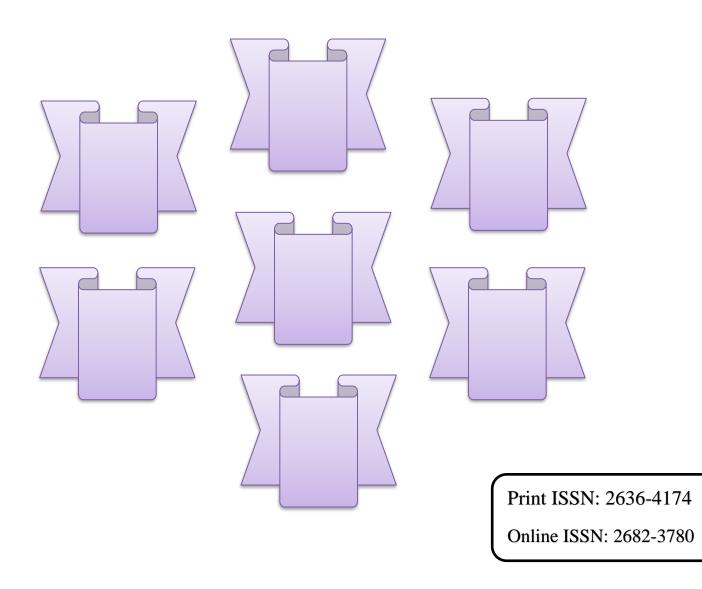



**Original Article** 

Available online at Journal Website https://ijma.journals.ekb.eg/ Main Subject [Dermatology]



# Comparative Study between Topical Metformin 30% Cream and Topical Adapalene 0.1 % Cream in The Treatment of Acanthosis Nigricans [Clinicodermoscopic Study]

Sabrean Badawy Elkhodary \*, Rabie Bedir Atallah, Hany Othman Aboelwafa

Department of Dermatology, Venereology and Andrology, Damietta Faculty of Medicine, Al-Azhar University, Damietta, Egypt

# Article information

**Received:** 15-05-2023

Accepted: 16-06-2023

DOI: 10.21608/IJMA.2023.211331.1685.

\*Corresponding author

Email: sabreana88888@gmail.com

Citation: Elkhodary SB, Atallah RB, Aboelwafa HO. Comparative Study between Topical Metformin 30% Cream and Topical Adapalene 0.1 % Cream in The Treatment of Acanthosis Nigricans [Clinicodermoscopic Study]. IJMA 2023 July; 5 [7]: 3419-3426. doi: 10.21608/IJMA.2023.211331.1685.

# ABSTRACT

**Background:** Acanthosis nigricans [AN] is a common cutaneous disorder with multiple etiologies. For cosmetic purposes, dermatologists usually recommend topical keratolytics, laser treatments, or chemical peels. The treatment of AN with a topical retinoid called adapalene has a high rate of success. Metformin, an insulin sensitizer, was proposed as a therapy option for AN by focusing on the insulin resistance connected to AN.

**Aim of the work:** This study was done to compare the efficacy and safety of topical 30% metformin cream with topical 0.1 adapalene cream.

- **Patients and Methods:** There were 40 instances of AN in the most recent study. Two sets of cases, each with 20 patients, were randomly assigned: Group A [the metformin group] and Group B [the adapalene group]. The patients had a thorough dermatological examination along with a general clinical evaluation. The initial assessment included the calculation of HOMA-IR, assessment of disease severity, digital photographs, and dermoscopic assessment. After completion of treatment, clinical response and the degree of improvement were determined in the cases within the two groups. Follow-up was done for 2 months after treatment.
- **Results:** All clinical and dermoscopic results evaluated following treatment show statistically significant variance across the tested groups in terms of the degree of improvement. In the adapalene group, the extent of improvement was greater. The mean ANASI score for the metformin group decreased from 32.4 to 27.8 pre- and post-operatively, while for the adapalene group, it decreased from 26.8 to 18.4. The Adapalene group had a larger percent change, although there is no statistically significant distinction between them.
- **Conclusion:** Adapalene 0.1% cream was more successful than Metformin 30% cream in treating acanthosis nigricans with minimal and tolerable side effects. There was no difference between the two therapy regimens in terms of the chance of recurrence.

Keywords: Acanthosis Nigricans; Metformin; Adapalene; Dermoscopy.



This is an open-access article registered under the Creative Commons, ShareAlike 4.0 International license [CC BY-SA 4.0] [https://creativecommons.org/licenses/by-sa/4.0/legalcode.

# **INTRODUCTION**

Acanthosis nigricans [AN] is characterized by symmetrical, hyperpigmented, velvety lesions, which can occur especially in the armpits, groin, neck, antecubital, popliteal fossae, and umbilical region. Less often, it affects the eyelids, palms, soles of the feet, nipples, and phalanges <sup>[1]</sup>.

The current high incidence of AN is caused by the growing rates of diabetes and obesity. Depending on factors including age, race, type of obesity, degree of obesity, and concurrent endocrinopathy, the incidence varies from 7 to 74% <sup>[2]</sup>.

Dermatological issues are like the tip of an iceberg, indicating the existence of systemic issues such as metabolic disease [mainly], endocrine syndrome, cancer, pharmaceutical side effects, and hereditary components. This causes doctors to investigate which of these illnesses lurks under the surface <sup>[3]</sup>.

The quality of life is affected by how the cutaneous lesion appears after being treated cosmetically, notwithstanding the therapy's attempts to address the underlying causes <sup>[4]</sup>.

Clinical researchers may use case studies and smaller-powered clinical trials that are accessible in the literature to generate treatment plans for individuals with AN. Treatment methods used for cosmetic reasons constitute a diverse palette of techniques and a range of outcomes <sup>[5]</sup>.

Adapalene, a topical retinoid of the third generation, is often utilized to treat mild to severe acne vulgaris <sup>[6]</sup>. For AN, topical retinoid is considered first-line treatment. It is epidermopoietic and causes a reduction in the stratum corneum replacement time. It corrects hyper-keratosis and causes a near-complete reversion to the normal state <sup>[7]</sup>. Adapalene absorbs relatively little through the skin. The most commonly reported adverse effects include erythema, dryness, peeling, and burning <sup>[8]</sup>.

This required the use of another drug with high efficacy and fewer side effects. Metformin is an insulin-sensitizing agent that lowers blood sugar levels, hyperinsulinemia, body weight, and fat mass<sup>[9]</sup>.

In addition to that, it also has melanopenic action when applied topically by decreasing

cAMP accumulation and cAMP-responsive element-binding protein phosphorrylation. This inhibitory effect is correlated with decreased expression of master genes of melanogenesis, microphthalmia-associated transcription factor, tyrosinase, dopachrome tautomerase, and tyrosinase-related protein-1<sup>[10]</sup>, and show good results in treating melasma<sup>[11]</sup>.

# **PATIENTS AND METHODS**

This is a triple-armed, single-blinded, randomized clinical trial that was conducted at the outpatient clinic of the Andrology Department, Al-Azhar University [Damietta].

The study included 40 patients with AN who were randomly distributed according to the treatment regimen into two groups: Group A [20 cases]: cases received topical metformin 30% cream once daily for 2 months, and Group B [20 cases]: cases received topical adapalene 0.1 cream once daily for 2 months. Both genders with an age above 18 years were included in the study. Exclusion criteria: patients receiving another treatment modality for AN; pregnant and lactating females; patients with malignancyassociated AN; patients with genetic or autoimmune AN; and patients with syndromic AN.

The research was carried out in compliance with the 2013 revision of the Helsinki Standards <sup>[12]</sup>. After receiving clearance from the local ethics committee, the faculty of medicine at Al-Azhar University [Damietta], and receiving written or verbal informed consent from each included patient, the research was carried out.

The following treatments were given to all patients: a thorough review of medical history, general evaluation, dermatological examination, and inspection for skin tags that most often form in the axillae, groin, submammary, back of the neck, palms, antecubital and popliteal fossae, and groin folds <sup>[2]</sup>.

The following formulae were used to calculate insulin resistance: homeostatic model of assessment for insulin resistance [HOMA-IR] = fasting insulin  $[\mu U/ml] \times fasting glucose [mg/dl]/405$ <sup>[13]</sup>.

#### Assessment of disease severity

The area was determined by multiplying the length by the entire area of the side of the neck

[measured from a point at the inter-clavicular space to a position at the intersection of the chin and upper neck when the neck is fully extended] by the width [calculated from a point just below the nape hairline to a point at the intersection of the chin and top neck]. The impacted area was then determined by summing the longest length and the longest breadth. Then a percentage was determined. Depending on the level of devotion, a value was set for the coloration and thickness. The score was then calculated by multiplying the area value by the pigmentation value, thickness value, and their total. The authors developed the Acanthosis Nigricans Area and Severity Index [ANASI] score as a unique scoring method for evaluating AN both before and after treatment. One properly qualified and blinded investigator conducted the evaluation since the scoring method was new.

#### **Digital photographs**

Photography was done at baseline and after treatment using the digital camera [8-megapixel camera, iSight] of the iPhone 6, made in China by Alliance for American Manufacturing. All patients were photographed in similar postures and lighting.

#### **Dermoscopic assessment**

Utilizing a Dermalite 4 dermoscopy [an attachment piece was used to connect the dermoscope to the digital camera].

#### Clinical assessment and follow-up

Follow-up was done for 2 months after treatment. All patients were evaluated clinically and photographically, taking patient satisfaction into consideration. Photographed images were taken of every participant before and after treatment.

As secondary results, the investigator's and parents' global assessment scales were employed to assess the overall success rate. On a scale from 0 to 6, the IGE and PGE scales were examined [0 = clear, 1 indicates almost clear or a >90% improvement, 2 indicates a 75% improvement, 3 indicates a 50% improvement, 4 indicates a 25% improvement, 5 indicates no change, and 6 indicates a worsening].

**Statistical analysis of data:** SPSS version 27 was utilized to code, process, and analyze the obtained data [IBM, SPSS Inc., Chicago, IL,

USA]. The qualitative data was shown as percentages and numbers. The comparison between groups was done using the Chi-Square test. The Kolmogorov-Smirnov test evaluated the normalcy of quantitative data. Independent sample t-tests and Mann-Whitney U tests were utilized to compare two independent groups with parametric quantitative variables, respectively, if the data were non-parametric. A one-way ANOVA test was used to compare three or more independent groups with parametric quantitative variables, and if the data were non-parametric, a Kruskal-Wallis test was used. Two sets of quantitative parametric data were correlated using Pearson's correlation coefficient. P values less than 0.05 are regarded as significant for all tests.

#### RESULTS

In terms of mean age and sex, there was no statistically substantial variation between the groups. Additionally, there was a nonstatistically substantial variation in mean HOMA-IR across the study groups. Regarding body mass index, hypertension, diabetes, or smoking history, there was no statistically substantial variation between the tested groups [table 1].

All dermoscopic results evaluated following treatment show statistically significant variance across the tested groups in terms of the degree of improvement, with better improvement detected for group B than group A [table 2].

There was statistically substantial variation between study groups regarding clinical There was statistically improvement. а significant higher percent of complications in group B than group A [75% versus 20%]. Erythema, dryness, peeling, and burning are the most frequently encountered side effects, but they were tolerable, mild, and didn't require stopping treatment. However, there was no statistically substantial variation between study groups regarding the recurrence rate [table 3].

There was a statistically significant difference between the studied groups as regards the ANASI score post-treatment. The percentage of change was higher among group B than group A [31.3% versus 14.2%] without a statistically significant difference between them [table 4].

In group [A], there was a statistically significant relation between ANASI score

percent of change and skin type with higher mean among skin type II than type III and IV. Higher percent of change in ANASI score is detected among cases with moderate improvement than mild improvement with statistically significant association. Among group [B], a statistically significant relation between ANASI score percent of change and underarm with higher mean of ANASI score percent of change among cases with positive underarm affection [table 5].

Table [1]: Baseline clinical	and demographic detai	ls of the studied individuals

		Group A [n=20]	Group B [n=20]	P value
Age/years	Mean $\pm$ SD	27.70±5.93	27.40±5.37	0.868
Sex, n [%]	Male Female	2 [10%] 18 [90%]	4 [20%] 16 [80%]	0.661
BMI[Kg/m <sup>2</sup> ]	Mean $\pm$ SD	32.22±5.02	29.38±4.77	0.08
Smoking, n [%]	Non- smoker Smoker	18 [90%] 2 [10%]	16 [80%] 4 [20%]	0.661
HOMA-IR	Mean $\pm$ SD	3.25±1.70	4.13±1.27	0.072
Skin type, n [%]	II III IV	4 [20%] 4 [20%] 12 [60%]	2 [10%] 10 [50%] 8 [40%]	0.133
Neck, n [%]		16 [80%]	16 [80%]	1.0
Underarm, n [%]		16 [80%]	12 [60%]	0.168
Family history of AN, n [%]		8 [40%]	8 [40%]	1.0
Family history of diabetes, n [%]		12 [60%]	0 [0%]	<0.001*
Family history of obesity, n [%]		12 [60%]	4 [20%]	0.01*
Family history of hypertension, n [%]		16 [80%]	4 [20%]	<0.001*

Table [2]: Comparison of dermoscopic findings improvement after treatment between studied groups

Dermoscopic sign	Degree of improvement	Group A [n=20]	Group B [n=20]	P value
Crist cuits, n [%]	Mild Moderate Good	12 [60%] 8 [40%] 0 [0%]	0 [0%] 4 [20%] 16 [80%]	<0.001
Sulcus cuits, n [%]	Mild Moderate Good	12 [60%] 8 [40%] 0 [0%]	0 [0%] 4 [20%] 16 [80%]	<0.001
Papillary projection, n [%]	Mild Moderate Good	12 [60%] 8 [40%] 0 [0%]	0 [0%] 4 [20%] 16 [80%]	<0.001
Hyperpigmented dots, n [%]	Mild Moderate Good	12 [60%] 8 [40%] 0 [0%]	0 [0%] 4 [20%] 16 [80%]	<0.001
Crypts, n [%]	Mild Moderate Good	12 [60%] 8 [40%] 0 [0%]	0 [0%] 4 [20%] 16 [80%]	<0.001

Table [3]: Clinical improvement, complications and recurrence of the study groups

Variable	es	Group A [n=20]	Group B [n=20]	P value
Clinical	Mild	12 [60%]	0 [0%]	<0.001
improvement, n [%] Moderate		8 [40%]	4 [20%]	
	Good	0 [0%]	16 [80%]	
Complications, n [%]		4 [20%]	15 [75%]	<0.001
Recurrence, n [%]		12 [60%]	15 [75%]	0.08

## Table [4]: Comparison of ANASI score change between groups

		Group A [n=20]	Group B [n=20]	P value
ANASI score,	Pre	32.40±11.19	26.80±8.17	0.08
mean ± SD	post	27.80±10.43	$18.40 \pm 4.19$	0.001
Percent of change		14.2%	31.3%	0.191

Recurrence

0.575

studied groups					
		Group A [n=20]		Group B [n=20]	
Variables		ANASI score % of change	P value	ANASI score % of change	P value
Smoking	Negative Positive	15.97±5.20 14.58±2.95	0.719	30.83±5.20 25.0±0.0	0.215
Skin type	II III IV	25.0±0.0 12.5±0.0 13.89±2.05	< 0.001	$36.67 \pm 4.71$ 28.67 $\pm 10.68$ 29.17 $\pm 4.45$	0.471
Neck	Negative Positive	16.67±0.0 15.63±5.59	0.719	33.33±0.0 28.75±9.06	0.335
Underarm	Negative Positive	12.5±0.0 16.67±5.27	0.139	25.0±8.91 32.78±6.41	0.035
Clinical improvement	Mild Moderate	13.89±2.0 18.75±6.68	0.028	33.3±0.0 28.75±9.05	0.335

0.374

14.58±2.23

16.67±6.15

 Table [5]: Relation between ANASI score improvement percent and different variables among studied groups

# **DISCUSSION**

Negative

Positive

This is the first study to compare the effectiveness and safety of topical 30% metformin cream versus topical adapalene 0.1 cream in the management of AN. The current study included 40 cases with AN who were randomly distributed according to the treatment regimen into two groups [each of 20 patients]; Group A [cases received topical metformin 30% cream once daily for 2 months] and Group A [cases received topical adapalene 0.1 cream once daily for 2 months].

In addition to making it easier to evaluate the effectiveness of the therapies using numbers, randomization regarding the side was not undertaken since the operations were carried out by more than one investigator.

In the current study, there was no statistically substantial variation between groups regarding their mean age and sex. The mean age of group A was  $27.70\pm5.93$  years versus  $27.4\pm5.37$  years for group B. Among group A, 90% are females, versus 80% of group B [matched groups]. This agreed with **Zaki** *et al.* <sup>[14]</sup>, who conducted comparative split-neck research on 20 patients with acanthosis. The results showed that one male and 19 females represented 95% of the cases. This was also in accordance with **Abu Oun** *et al.* <sup>[15]</sup>, who included twenty Egyptian participants with AN, with an average age of 27.15 ± 8.93 and a range of ages from 18 to 44; 16 of them were female.

The high female prevalence may be explained by the higher prevalence of hyperpigmentory lesions in females, where female hormonal activity is thought to be one of the main contributing factors <sup>[16]</sup>. Another reason might be that women often care more about how they come across and voice their complaints early than men do.

32.22±13.47

29.22±7.55

Skin in body folds and creases is most often impacted by AN<sup>[17]</sup>. In the current study, neck affection was seen in 80% of the cases in both groups as the most common affected site. The next most common affected site was the underarm, which was seen in 80% of groups A and 60% of groups B. According to **Afify** *et al.* <sup>[18]</sup>'s research, the submammary area [4%] was the least common, with the neck [80.0%] and axilla [68.0%] being the most frequent locations of AN.

In a similar vein, **Puri** <sup>[19]</sup> observed a neck affliction in 93.3 percent of the patients covered, followed by the axilla [66.6 percent] and flexural regions [40%]. Additionally, 100% of the subjects in **Kamel** *et al.* <sup>[20]</sup>'s study on the relationship between AN and metabolic syndrome showed neck affection. 76.7% of cases impacted the axilla.

Dermoscopy is a non-invasive, commonly used, simple to use, and helpful method for assessing skin problems, including a change in color and skin structure; it gives a clear view of the morphological traits of the lesions. Dermoscopy may also be used to assess how well AN respond to therapy <sup>[21]</sup>.

Dermoscopy of AN showed linear crista cutis and sulcus cutis with hyperpigmented dots [corresponding to papillomatosis] in the crista cutis <sup>[22]</sup>. Maturational hyperpigmentation syndrome dermoscopy exhibits brown rings and clods with perifollicular accentuation but lacks crista and sulci <sup>[23]</sup>.

This was shown in the current study, where all cases among groups A and B have the following presentations: crist cuits, sulcus cuits, papillary projection, hyperpigmented dots, and crypts.

In the current research, there was a statistically substantial improvement in both groups after treatment as compared to the beforetreatment value. This was reflected by the decrease in the ANASI score in both groups. There is statistically substantial variation between the studied groups as regards the ANASI score post-treatment, with a higher percentage of change in the adapalene group.

The present research's findings about adapalene were in accordance with those of **Treesirichod** *et al.* <sup>[7]</sup>, who carried out a split comparison analysis of the hyperpigmentation on the neck in 16 individuals with childhood AN. For four weeks, patients received treatment with topical 0.1% adapalene gel. The authors demonstrated that at weeks 2 and 4, respectively, the mean skin color ratio of the treated side was considerably lower than the baseline scores [30.1%, 18.3%, and 12.9%, P < 0.001], with noticeable skin improvement at 60.7% ±28.5%. The ratio of the proportion of skin color changes was comparable with assessments of efficacy made using the IGE and PGE scales.

In one randomized controlled experiment, 16 Thai infants with AN were given 0.1% adapalene to the afflicted side of the neck, and the amount of skin darkening was reported to be minimized as a consequence. Skin irritation was minimal to nonexistent, and the therapeutic effect was linked to a shift in epidermal keratinization <sup>[24]</sup>. Adapalene 0.1% and tretinoin 0.025% were shown to have comparable effectiveness in 2019's split-neck comparative randomized controlled study for juvenile AN lesion <sup>[25]</sup>.

A case report of a 14-year-old child with AN and hyperinsulinemia revealed that metformin had no effect on the condition <sup>[26]</sup>. The neck and axilla lesions of 40 individuals with AN and IR who took 500 mg of metformin three times a day for three months significantly improved. Twenty placebo-controlled participants did not have the same improvement <sup>[5]</sup>. After eight years on metformin, a normal-weight teenage male with AN and IR demonstrated full clearance  $^{[27]}$ , while **Hermanns-Lê** *et al.*  $^{[28]}$  found that three obese teenagers receiving metformin showed improvement in IR and AN.

In one Indian clinical study, metformin 500 mg was administered three times per day for three months to 40 patients with AN and insulin resistance [as determined by the Homeostatic Model Assessment for Insulin Resistance]. Patients on metformin showed statistically and clinically substantial improvement in AN of the neck and axilla but not in AN of the knuckles, fingers, or elbows when compared to 20 placebotreated control patients <sup>[29]</sup>.

Another case report details the eradication of widespread AN with persistent IR in a youngster with extensive IR following two years of metformin treatment <sup>[30]</sup>.

In **Lehraiki** *et al.*<sup>[10]</sup>, both in vitro and in vivo studies on metformin's impact on melanogenesis were conducted. For eight weeks, they topically applied metformin 30% to the tails of mice, and they saw that this caused the mice's tails to become less pigmented. Additionally, they verified that metformin had an anti-melanogenic impact on human skin biopsies and reconstituted epidermis. They came to the conclusion that topical metformin had a depigmenting effect and offered a therapeutic plan for utilizing metformin to treat hyperpigmentation conditions topically.

In the current study, there is a statistically significant higher percent of complications among group B than group A [75% versus 20%]. In the study conducted by **Treesirichod** *et al.* <sup>[7]</sup>, at week 2, there were eight patients [50%] who had cutaneous irritation overall. By week 4, there were only four patients [25%] left. Erythema and a burning feeling were both present in one subject.

These findings indicate that topical metformin is both safer and more tolerable than adapalene, but it does not have the same effectiveness as adapalene, and the therapy must be continued for a longer period of time to achieve clinical remission.

In the current research, there was a statistically substantial relationship between ANASI score percent of change and underarm affection, with a higher mean among ANASI score percent of change among cases with positive underarm affection. A lower mean percent of change in ANASI score is detected among positive AN, hypertension, and obesity, with a statistically significant association.

This disagreed with **Treesirichod** *et al.* <sup>[7]</sup>, who showed that the percentage change in the skin color ratio and age, body weight, weight fluctuations during the course of the research, and/or BMI have not shown any statistically substantial link. For people who are obese, therapy and a weight-control strategy may be helpful. However, the underlying problems should be the focus of therapy.

The variation could be explained by the different ages of the included cases in the two study groups.

**Limitations:** The current study had some limitations. The recruitment of the cases from a single center and the short duration of follow up are the two main limitations. The sample size [although it is considerable for this disease], but it could also affect the power of the obtained results.

**Conclusion:** Comparing topical metformin 30% cream to topical adapalene 0.1% cream, the effectiveness of the latter for treatment of acanthosis nigricans was found to be higher, but it was associated with a higher incidence of local complications. Regarding the risk of recurrence, no differences between the two treatment regimens were found.

**Conflict of Interest and Financial Disclosure:** None.

## REFERENCES

- 1. Elsayed GE, Mohammed SE. Fractional carbon dioxide laser versus glycolic acid peel in treatment of pseudo-acanthosis nigricans. Egypt J Hosp Med. 2021 Oct 1;85[2]:4173-8. doi: 10.21608/EJHM.2021.207816.
- 2. Phiske MM. An approach to acanthosis nigricans. Indian Dermatol Online J. 2014 Jul; 5[3]:239-49. doi: 10.4103/2229-5178.137765.
- Popa ML, Popa AC, Tanase C, Gheorghisan-Galateanu AA. Acanthosis nigricans: To be or not to be afraid. Oncol Lett. 2019 May;17[5]: 4133-4138. doi: 10.3892/ol.2018.9736.
- 4. Leerapongnan P, Jurairattanaporn N, Kanokrungsee S, Udompataikul M. Comparison of the effectiveness of fractional

1550-nm erbium fiber laser and 0.05% tretinoin cream in the treatment of acanthosis nigricans: a prospective, randomized, controlled trial. Lasers Med Sci. 2020 Jul; 35[5]:1153-1158. doi: 10.1007/s10103-019-02944-9.

- 5. Patel NU, Roach C, Alinia H, Huang WW, Feldman SR. Current treatment options for acanthosis nigricans. Clin Cosmet Investig Dermatol. 2018 Aug 7;11:407-413. doi: 10.2147/CCID.S137527.
- Irby CE, Yentzer BA, Feldman SR. A review of adapalene in the treatment of acne vulgaris. J Adolesc Health. 2008 Nov;43[5]:421-4. doi: 10.1016/j.jadohealth.2008.06.005.
- 7. Treesirichod A, Chaithirayanon S, Wongjitrat N, Wattanapan P. The efficacy of topical 0.1% adapalene gel for use in the treatment of childhood acanthosis nigricans: a pilot study. Indian J Dermatol. 2015 Jan-Feb;60[1]:103. doi: 10.4103/0019-5154.147838.
- Piskin S, Uzunali E. A review of the use of adapalene for the treatment of acne vulgaris. Ther Clin Risk Manag. 2007 Aug;3[4]:621-4. PMID: 18472984.
- Di Pino A, DeFronzo RA. Insulin Resistance and Atherosclerosis: Implications for Insulin-Sensitizing Agents. Endocr Rev. 2019 Dec 1; 40[6]:1447-1467. doi: 10.1210/er.2018-00141.
- Lehraiki A, Abbe P, Cerezo M, Rouaud F, Regazzetti C, Chignon-Sicard B, *et al.* Inhibition of melanogenesis by the antidiabetic metformin. J Invest Dermatol. 2014;134[10]: 2589.
- 11. Ali Mapar M, Hemmati AA, Namdari G. Comparing the Efficacy of Topical Metformin and Placebo in the Treatment of Melasma: A Randomized, Double-blind, Clinical Trial. J Pharm Res Int. 2019 Oct 22;30[4]:1-8. doi: 10.9734/JPRI/2019/v30i430276.
- 12. World Medical Association. World Medical Association Declaration of Helsinki: ethical principles for medical research involving human subjects. JAMA. 2013 Nov 27;310[20]: 2191-4. doi: 10.1001/jama.2013.281053.
- 13. Emoto M, Nishizawa Y, Maekawa K, Hiura Y, Kanda H, Kawagishi T, *et al.* Homeostasis model assessment as a clinical index of insulin resistance in type 2 diabetic patients treated with sulfonylureas. Diabetes Care. 1999 May;22[5]:818-22. doi: 10.2337/diacare.22.5.818.

- Zaki NS, Hilal RF, Essam RM. Comparative study using fractional carbon dioxide laser versus glycolic acid peel in treatment of pseudo-acanthosis nigricans. Lasers Med Sci. 2018 Sep;33[7]:1485-1491. doi: 10.1007/ s10103-018-2505-x.
- 15. Abu Oun AA, Ahmed NA, Hafiz HSA. Comparative study between fractional carbon dioxide laser versus retinoic acid chemical peel in the treatment of acanthosis nigricans. J Cosmet Dermatol. 2022 Mar;21[3]:1023-1030. doi: 10.1111/jocd.14224.
- Nisa S, Ismail M, Mahmood K. Quality of Life in Patients of Melasma. LGU J Life Sci. 2017;1[1]:15-20. doi: 10.54692/lgujls.2017. 010176.
- 17. Pardeshi SS, Khemani UN, Kamath RR, Kura MM, Jafferany M. Therapeutic implications of dermoscopic findings in acanthosis nigricans: A clinical and histopathological study. Dermatol Ther. 2020 Nov;33[6]:e14521. doi: 10.1111/dth.14521.
- Afify AA, Fathy G, Elzawahry M, Taha SI. Assessment of serum chemerin levels in acanthosis nigricans: A case-control study. J Cosmet Dermatol. 2022 Nov;21[11]:6414-6421. doi: 10.1111/jocd.15311.
- 19. Puri N. A study of pathogenesis of acanthosis nigricans and its clinical implications. Indian J Dermatol. 2011 Nov;56[6]:678-83. doi: 10. 4103/0019-5154.91828.
- 20. Kamel AM, Hassan MA, Ibrahim MY. Relation between the severity of acanthosis nigricans and metabolic syndrome components. J Egypt Women's Dermatol Soc. 2013 May 1;10[2]:75-80. doi: 10.1097/01. EWX.0000423479.65469.67.
- 21. Lallas A, Zalaudek I, Argenziano G, Longo C, Moscarella E, Di Lernia V, Al Jalbout S, Apalla Z. Dermoscopy in general dermatology. Dermatol Clin. 2013 Oct;31[4]:679-94, x. doi: 10.1016/j.det.2013.06.008.
- 22. Chatterjee M, Neema S. Dermoscopy of Pigmentary Disorders in Brown Skin.

Dermatol Clin. 2018 Oct;36[4]:473-485. doi: 10.1016/j.det.2018.05.014.

- 23. Sonthalia S, Sarkar R, Neema S. Maturational hyperpigmentation: Clinico-dermoscopic and histopathological profile of a new cutaneous marker of metabolic syndrome. Pigment International. 2018;5[1]:54. doi: 10.4103/ Pigmentinternational.Pigmentinternational\_32\_17.
- 24. Schwartz RA. Efficacy of topical 0.1% adapalene gel for use in the treatment of childhood acanthosis nigricans: a pilot study. Dermatol Ther. 2015 Jul-Aug;28[4]:266. doi: 10.1111/dth.12224.
- 25. Treesirichod A, Chaithirayanon S, Wongjitrat N. Comparison of the efficacy and safety of 0.1% adapalene gel and 0.025% tretinoin cream in the treatment of childhood acanthosis nigricans. Pediatr Dermatol. 2019 May;36[3]:330-334. doi: 10.1111/pde.13799.
- 26. Lee PJ, Cranston I, Amiel SA, O'Rahilly S, Green AA. Effect of metformin on glucose disposal and hyperinsulinaemia in a 14-yearold boy with acanthosis nigricans. Horm Res. 1997;48[2]:88-92. doi: 10.1159/000185493.
- 27. Wasniewska M, Arrigo T, Crisafulli G, Lombardo F, Messina MF, Salzano G, Valenzise M, De Luca F. Recovery of acanthosis nigricans under prolonged metformin treatment in an adolescent with normal weight. J Endocrinol Invest. 2009 Dec; 32[11]:939-40. doi: 10.1007/BF03345776.
- Hermanns-Lê T, Hermanns JF, Piérard GE. Juvenile acanthosis nigricans and insulin resistance. Pediatr Dermatol. 2002 Jan-Feb; 19[1]:12-4. doi: 10.1046/j.1525-1470.2002. 00013.x.
- 29. Romo A, Benavides S. Treatment options in insulin resistance obesity-related acanthosis nigricans. Ann Pharmacother. 2008 Jul;42[7]: 1090-4. doi: 10.1345/aph.1K446.
- 30. Giri D, Alsaffar H, Ramakrishnan R. Acanthosis Nigricans and Its Response to Metformin. Pediatr Dermatol. 2017 Sep;34[5]: e281-e282. doi: 10.1111/pde.13206.



# International Journal

https://ijma.journals.ekb.eg/ Print ISSN: 2636-4174 Online ISSN: 2682-3780

