ORIGINAL ARTICLES

LAPAROSCOPIC DETECTION AND MANAGEMENT OF SUBTLE FIMBRIAL ABNORMALITIES AMONG INFERTILE WOMEN

Mohamed Nezar MD*, Abeer Mosbah MD** and

Shereif Mosa MD***

Departments of Obstetrics & Gynecology*, Clinical Pathology** and Anaesthesiology&ICU***. Faculty of Medicine, Mansoura University, Egypt.



Objective: To detect subtle fimbrial abnormalities by laparoscopy in infertile women and consequently to manage such cases.

Material and Methods : Two hundred and eighty five patients with infertility underwent laparoscopy as a part of infertility evaluation at Mansoura University Hospital. During laparoscopy, fimbrial grasping by non-traumatic forceps and a probe were undertaken to evaluate the fimbrial end of the tube to detect any abnormalities. Serological testing for Chlamydia trachomatis was done in cases of fimbrial abnormalities and then following up pregnancy rate for at least one year.

Results : Among 285 patients; 41(14.3%) patients had been found to have subtle fimbrial abnormalities in the form of fimbrial phimosis and agglutination. The technique was performed without significant complications. Chlamydia serology was observed in 26.8% of cases with subtle fimbrial abnormalities. The overall pregnancy rate was (36.5%). *Conclusions* : Laparoscopy still has its place for diagnosis and management of tubal factor infertility. Surgical correction of subtle fimbrial lesions may improve the fertility potential and increase pregnancy rate in infertile women. *Key words* : Subtle fimbrial abnormalities, laparoscopy, infertility.

INTRODUCTION

Infertility has always been considered as a disaster. Tubal factor infertility (TFI) is implicated in up to 40% of female infertility.⁽¹⁾ In the presence of tubal pathology, where pregnancy rate is significantly reduced. IVF-ICSI offers the main line of treatment which is expensive.⁽²⁾

Tubal abnormalities, very often secondary to

sexually transmitted diseases, are one of the main causes of tubal factor infertility (TFI). Chlamydia trachomatis is one of the most prevalent causes of sexually transmitted infection globally. It has been shown to cause salpingitis followed by tubal occlusion and was isolated from the women with acute salpingitis. $^{(3, 4)}$

Laparoscopy continues to be the mainstay of therapy for the diagnosis and treatment of tubal factor

Corresponding author : Mohamed Nezar, Assistant Professor of Obstetrics & Gynecology, Faculty of Medicine, Mansoura University, Egypt. e.mail: drmohamednezar@yahoo.com.

infertility. Endoscopic techniques applied to infertility for a decade report encouraging results for the treatment of distal tubal lesions. $^{(1, 2, 5\&6)}$

The purpose of our study was to detect subtle fimbrial abnormalities which are frequently missed during laparoscopy in infertile women, and to trace any relation with the serological testing for Chlamydia trachomatis and consequently offering a causal therapy.

MATERIALS & METHODS

We studied (285) infertile women at the Obstetrics &Gynecology Department, Faculty of Medicine, Mansoura university, during the period of January 2005 to February 2008.

Cases included in this study were infertile women aged between 20-40 years. After complete clinical of examination the couple, the following investigations were requested: semen analysis, hysterosalpingography (HSG) to assess the uterine cavity and tubal permeability, and day 21 serum progesterone. Hormonal assay was only done for disturbed menstrual cycles, signs of hyperandrogenism and galactorrhea. Written informed consent was obtained from each patient.

The laparoscopic procedure was carried out under general anesthesia. The patient was installed with cannulation, the pneumoperitoneum created, the laparoscopic and suprapubic trocars introduced (three-puncture technique), laparoscopic evaluation of the ovaries. appearance of the tubes, fimbrio-ovarian relationship and any pelvic adhesions. Once this assessment was completed, a simple test was applied by fimbrial grasping by non-traumatic forceps and a probe to evaluate the fimbrial end to detect any abnormalities while performing the methylene blue test.

Two types of subtle fimbrial abnormalities were

detected, fimbrial phimosis and agglutination. Laparoscopic correction of subtle fimbrial lesions by dilatation in cases of phimosis and fimbrioplasty in cases of agglutination (uni- or bilateral). At the end of the procedure, tubal permeability was assessed by chromo-tubation test.

Post-operatively we prescribed Doxycycline 200 mg per day for 10 days.

Chlamydia trachomatis (ELISA):

For cases with subtle fimbrial abnormalities (41 cases), 3 ml blood was aspirated into plain tube for quantitative determination of serum Chlamydia trachomatis, the resulting sera were collected into aliquots, stored at -70 °c till time of assay.

Quantitative determination of serum Chlamydia trachomatis_IgG was done by ELISA technique using Chlamydia trachomatis IgG_ELISA_ plus medac Kit. Cat No.: 497. Plus medac, Germany. It is based on synthetic peptide from the immunodominant region of the major outer membrane protein that was used to examine the level of anti- Chlamydia trachomatis IgG antibodies in the patient's serum.

Samples with unit values below 22 AU/ml were considered negative. Samples with unit values range: 22-28 AU/ml were considered borderline (equivocal) and Samples with unit values above 28 AU/ml were considered positive. ⁽⁷⁾

Pregnancy rate:

Post treatment fertility was assessed for 24 months; follow up was carried out for at least one year. Patients lost to follow up were considered as failures.

RESUL

Two hundred and eighty five patients with infertility evaluated by laparoscopy and 41 cases (14.3%) were diagnosed to have subtle fimbrial abnormalities. Serological test for Chlamydia trachomatis was done for such in these cases and follow up for pregnancy rates for at least one year.

Table (I) shows the epidemiology and clinical data of the patients (n=285) who underwent laparoscopy as regards to: age (ranged between 20-40 years with a mean of 31.1 ± 4.3 years, body mass index (B.M.I) ranged from 18-25 kg/m2, the mean length of the cycle was 29±5 days, the duration of infertility was 2-10 years). Primary infertility in the study was present in 105 cases and secondary infertility in 180 cases, and a history of abortion was present in 10.2% of cases.

Table (II) shows subtle fimbrial abnormalities (41 cases) and co-existence of Chlamydia trachomatis, in cases of fimbrial phimosis (5 cases,20.8%) & in cases of fimbrial agglutination (6 cases, 35.2%).

Table (III) shows the overall pregnancy rate in different types of subtle fimbrial abnormalities. The overall pregnancy rate was 36.5%. p value significant for cases with intra-uterine pregnancy, in fimbrial phimosis (10 cases) as compared to fimbrial agglutination(4 cases).

Figure (1) shows cumulative pregnancy rates for different types of subtle fimbrial abnormalities. Pregnancy rate was increased in the first year then became more or less stationary.



Laparoscopy continues to be the mainstay of diagnosis and treatment of tubal factor infertility (TFI) especially distal tubal abnormalities, where pregnancy rate is significantly reduced. $^{(1, 2\&5)}$ To our knowledge, no information has been reported about subtle fimbrial abnormalities.

The quality of the fallopian tube remains a decisive factor for fertility because it is possible that poor tubal quality is the main reason for the obtained

results; also, fimbrio-ovarian relationship could play an important part in the fertility process. ⁽⁸⁾

In this study, among 285 patients who underwent laparoscopy, 41 patients were diagnosed by a simple technique without significant complications. We found two types of fimbrial abnormalities in the form of fimbrial phimosis in 24 cases (58.5%) and fimbrial agglutination in 17 (41.5%) as in table (II). When there are non-obstructive lesions in the infundibulum or intrinsic lesions in the fimbrial end or adhesions we can detect the type of fimbrial abnormalities; moreover, appropriate technique on the tube can be performed to increases the chance of pregnancy.

In the present study, laparoscopic treatment was done in cases with fimbrial abnormalities by dilatation for phimocis and fimbrioplasty for agglutination (uni or bilateral). At the end of the operation, tubal permeability was assessed with methylene blue test. Recent studies suggested that laparoscopy continues to be undertaken in selected patients with mild distal tubal disease with good results. ^(2, 9)

Chlamydia trachomatis was a common pelvic pathogen in our study. Chlamydia serology which was used as an indicator of tubal abnormalities, was observed in 26.8% of our cases. These findings were similar to the results of previous studies. $^{(4, 10)}$ When the tube is damaged by infection, it is also accompanied by adverse effects on the tubal epithelium and physiology.⁽¹¹⁾ Treatment of infection with Chlamydia could have an influence on the prognosis of distal tubal abnormalities and improvement of pregnancy rates.

The overall pregnancy rate obtained (36.5%) is encouraging; it may occur sooner or later according to the type of tubal abnormalities. For fimbrial phimosis, it was about (41.6%) compared to those for fimbrial agglutination (29.4%), because in cases of agglutination, affection of fimbrial function may be the cause of compromization of chances of pregnancy leading to a reduction in pregnancy rates in such cases. These results were more or less similar to those cited in different studies for laparoscopic management of distal tubal abnormalities. (1, 2, 5, 9&12)

In conclusion, laparoscopy still has its place for diagnosis and management of tubal factor infertility. Meticulous laparoscopic evaluation of the fallopian tubes helps in detection of subtle fimbrial abnormalities. The quality of the fallopian tube remains a decisive factor for fertility. Surgical correction of subtle fimbrial lesions may improve the fertility potential and increase pregnancy rates in infertile women.

REFERENCES

- Saleh, WA and Dlugi AM. Pregnancy outcome after laparoscopic fimbrioplasty in non-occlusive distal tubal disease. Fertil Steril 1997; 67(3): 474-80.
- Ahmad G, Watson AJ, and Metwally M. Laparoscopy or laparotomy for distal tubal surgery? A meta-analysis. Hum Fertil, 2007;10(1):43-7.
- World Health Organization. Global prevalence and incidence of selected curable sexually transmitted infection, revised edition. 2001. Available at: http://www.who.int/hiv/pub/sti/who_hiv_aids/2001. 02.pdf.
- Svenstrup H.F, Fedder J, Kristoffersen SE and Trolle B. Mycoplasma genitalium, Chlamydia trachomatis, and tubal factor infertility-a prospective study. Fertil Steril, 2007; 1:1-8.

- Dubuisson JB, de Joliniere JB, Aubriot FX, Dardi E, Foulot H and Mandelbrot L. Terminal tuboplasties by laparoscopy: 65 consecutive cases. Fertil Steril 1990; 54: 401-03.
- Canis M, Mage G, Pouly JL, Manhes H, Wattiez A and Bruhat MA. Laparoscopic distal tuboplasty: report of 87 cases and a 4-year experience. Fertil Steril 1991; 56: 616-621.
- Bax, CJ, Mutsaers JA, Jansen CL, Trimbos JB, Dorr PJ and Oostvogel PM. Comparison of serological assays for detection of Chlamydia trachomatis antibodies in different groups of obstetrical and gynecological patients. Clin Diagn Lab Immunol 2003; 70,174-76.
- Mage G, Pouly JL, de Joliniere JB, Chabrand S, Riouallon A and Bruhat MA. A preoperative classification to predict the intrauterine and ectopic pregnancy rates after distal tubal microsurgery. Fertil Steril 1986; 46: 807-10.
- 9. Gomel V and McComb PF. Microsurgery for tubal infertility. J Reprod Med. 2006; 51(3):177-84.
- Mardh PA. Influence of infection with Chlamydia trachomatis on pregnancy outcome, infant health and life-long sequelae in infected offspring. Best Pract Res Clin Obstet Gynaecol 2002;16:847_64.
- Paavonen J and Kruse WE. Chlamydia trachomatis: impact on human reproduction. Hum Reprod Update 1999;5:433_47.
- Kasia JM, Raiga J, Doh AS, Biouele JM and Edzoa T. Laparoscopic fimbrioplasty and neosalpingostomy. Experience of the Yaounde General Hospital, Cameroon (report of 194 cases). Eur J Obstet Gynecol Reprod Biol. 1997. 73 (1):71-7.

Variable		Mean ± SD_%	
1- Age (years)	20 - 40	31.1±4.3	
2- B.M.I (kg/m2)	18 - 25	21.9 ± 3.1	
3- Cycle length(days)	22 - 34	29 ± 5	
4- Duration of infertility(years)	2 - 10	4.6 ± 3.6	
5- Type of infertility	Iry 105	36.8 %	
	2ry 180	63.2 %	
6- History of abortion	29	10.2 %	

Table I : Epidemiology and clinical data of the patients (285) who underwent laparoscopy.

B.M.I : Body Mass Index.

Table II : Subtle fimbrial abnormalities (41 cases) and co-existence of Chlamydia trachomatis.

Type of abnormality	No of patients	C.T. antibodies	
1- Fimbrial phimosis	24 (58.5 %)	5 (20.8 %)	
2- Fimbrial agglutination	17 (41.5 %)	6 (35.2 %)	

C.T. : Chlamydia Trachomatis

Table III : Overall pregnancy rates in different types of subtle fimbrial abnormalities.

Type of abnormality	No of patients	IUP	EP	P value	
1- Fimbrial phimosis	10/24 (41.6%)	10	0	< 0.05	
2- Fimbrial agglutination	5/17 (29.4 %)	4	1	20.00	

IUP: Intra-uterine pregnancy EP: Ectopic pregnancy

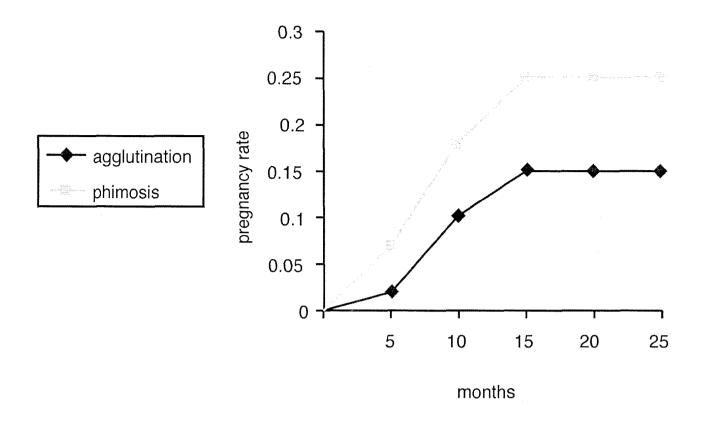

Fig. 1. : Cumulative pregnancy rate for different types of subtle fimbrial abnormalities.