Original Article Protective and Therapeutic Effects of Quercetin on Methotrexate Induced Hepatotoxicity in Adult Albino Rats: Biochemical, Histological and Immunohistochemical Study

Eman El Bana and Kamal M. Kamal

Anatomy and Embryology Department, Faculty of Medicine, Benha University, Egypt

# ABSTRACT

**Background:** Methotrexate(Mtx) is an antineoplastic and immunosuppressive drug. That may cause hepatotoxicity, whereas quarcetin has anti-inflammatory and antiproliferativeproperties.

Aim of the Work: This study aimed to investigate the possible protective and therapeutic effects of quercetin against methotrexate (Mtx)-induced hepatotoxicity with biochemical and histopathological studies in rats.

**Materials and Methods:** Twenty four adult male wister albino rats were equally divided into four experimental groups: control(group I), Mtx group (group II) rats received (single dose of Mtx 20 mg/kg i.p.). QCT protective group (group III) rats pre-treated with QCT (20 mg/kg orally daily for 7 days before Mtx administration. QCT therapeutic group (group IV) rats cotreated with Mtx(20 mg/kg for i.p, single dose)thenQCT were given as before .Following treatment, the animals were sacrificed, and liver tissue samples were histopathologically evaluated using H&E, masson's, PCNA staining, and serum transaminases were measured and statistically compared across all groups.

**Results:** Group II (Mtx group) demonstrated hydrobic degeneration of hepatocytes, congestion of hepatic sinusoids, central veins and portal veins .An apparent increase in collagenous fibers distribution around the central vein and portal tract was detected .In groups III (protected QCT), and group IV (QCT therapeutic groups), showed less histological injury compared to Mtx group as regards liver sections ,but pretreatment with QCT in group III was more effective and liver section appeared highly improved except for mild dilation of central vein and blood sinusoids.

**Conclusion:** Methotrexate has a deleterious effect on the liver. Quaricetin may be a potential adjuvant drug to reduce the hepatic side effects observed during Mtx therapy for various clinical conditions.

Received: 21 June 2019, Accepted: 19 September 2019

Key Words: Drug Effects; liver; methotrexate; quaricetin; rats.

Corresponding Author: Eman El Bana, MD, Anatomy and Embryology Department, Faculty of Medicine, Benha University, Benha, Egypt, Tel.: +20 1028003776, E-mail: emanelbana88@gmail.com ISSN: 1110-0559, Vol. 43, No. 1

#### **INTRODUCTION**

Cancer is characterized by abnormal growth and proliferation of cells. Variable techniques are used for the treatment of cancerincluding chemotherapy, radiation and surgery. Chemotherapy is the most common method of treatment<sup>[1]</sup>.

Chemotherapy is an essential cancer treatment and many anti-cancer agents have been developed. Although, the systemic toxicity and side effects induced by these agents limits their application<sup>[2,3]</sup>.

It is given systemically to patients to control the cancerous cells proliferation. But chemotherapy unfortunately has no selectivity and cannot differentiate between cancer cells and healthy cells<sup>[4]</sup>.

Methotrexate (Mtx), a folic acid analogue, and has been widely applied chemotherapeutic agent for treatment of malignancies, so it is considered an effective cytotoxic agent. It is known that the application of chemotherapeutics causes acute toxic effects in multiorgan systems. Mthotrexate is also an effective immunosuppressive and anti-inflammatory agent and prescribed for treatment of many chronic inflammatory disease including psoriasis, rheumatoid arthritis, Crohn'sdisease<sup>[5,6]</sup>.

Mtx is considered the primary choice as the cost effective and well-experienced treatment option in most cases. However, hepatotoxicity is the most serious side effect of Mtx and high doses may cause steatosis, stellate cell hypertrophy, anisonucleosis, and hepatic fibrosis<sup>[7]</sup>.

Natural antioxidants have been investigated as potential nutraceuticals to increase theeffectivenessof chemotherapeutic agents and restrict theiradverseeffects<sup>[8]</sup>. Quercetin (3,3', 4', 5,7-pentahydroxyflavone; QR) is a large class of polyphenolic compounds present more in plants and food sources. It is primarily present in vegetables, fruits, red wine, tea and other aromatic plants<sup>[9]</sup>. QCT was considered a therapeutic agent to eliminate various toxicities, including nephrotoxicity<sup>[10]</sup> cardiotoxicity<sup>[11]</sup>, neurotoxicity<sup>[12]</sup> and hepatotoxicity<sup>[13]</sup>. In addition, QCT has been proved to have antioxidant<sup>[14]</sup>.

Personal non-commercial use only. EJH copyright © 2020. All rights served

anti-inflammatory<sup>[16]</sup> and anticancer activities<sup>[17]</sup> The antioxidant ability of quercetin may be explained due to its high diffusion into cell membranes permit it to sweepoxyradicals<sup>[18]</sup>.

The present study aimed to investigate the useful effects of QCT on Mtx-induced hepatotoxicity

# MATERIALS AND METHODS

# Animals and experimental protocols

# **Chemicals**

Mtx (25 mg/mL injectable) was purchased from Hospira (UK) and quercetin (3,3',4',5,7-pentahydroxyflavanone, L21600) was from Enzo Life Sciences (Farmingdale, New York, USA).

# Animals

Twenty-four adult male Sprague–Dawley rats weighing 200–250 g aged 8 weeks were used in this experiment. The animals were obtained from Animal House, Faculty of veterinary Medicine, Benha University, Mushtohar, Animal Ethics Committee approved the design of the experiment. Animals were fed ad libitum on a standard diet and water under controlled temperature and light (24°C; 12 h light/12 h dark cycles, respectively). The rats were randomly divided into four experimental groups consisting of six animal each, as follows:

- 1. Control group (I): received distilled water single dose equivalent to of Mtx by intraperotoneal injection.
- 2. Mtx-treated group (II): animals received Mtx (single dose 20 mg/kg i.p.) according to<sup>[19]</sup>.
- QCT protected group (III): animals received quercetin (20 mg/kg) orally daily for 7 days<sup>[20]</sup> before Mtx administration.
- 4. QCT therapeutic group (IV): animals received QCT (20 mg/kg b.w.) daily orally for 7 days after Mtx administration.

At the end of the experiment, the rats were killed under anesthesia (xylazine 10 mg/kg i.p. and Ketalar 50 mg/kg i.p.), blood samples were collected and liver tissues were dissected. The livers of rats were fixed in 10% neutral formalin for histopathological examinations.

#### Histopathological analysis

Fixed materials were dehydrated in ascending grades of ethanol and embedded in paraffin wax and of 5-micrometer thick sections were prepared and subjected to staining with hematoxylin-eosin (Hx&E), and masson'sTrichrome (MT).

#### Immunohistochemical staining of PCNA

Paraffin-embedded rat liver sections were deparaffinized and hydrated. Endogenous peroxidase activity was blocked by incubation with 3% hydrogen peroxide for 5 minutes. Sections were incubated over night with PCNA monoclonal antibody and rinsed with phosphate buffer saline (PBS) for 5 minutes. The monoclonal antibody was then linked with biotinylated goat anti-mouse IgGantibodyfor 30 minutes. After being washed with PBS for 3-5 minutes, the sections were incubated with streptavidin-conjugated peroxidase for 35 minutes. A brown colored reaction was developed by exposing sections to 3, 3-diaminobenzidine tetrahydrochloride solution (DAB) for 5 minutes and washed in distilled water. Sections were countered-stained with hematoxylin<sup>[21]</sup> PCNA positive cells were counted in 10 randomly selected, non overlapping fields and were expressed as the number of PCNA positive cells/mm2.

### **Biochemical analysis**

One ml of blood sample was collected from all the experimental animals in a disodium EDTA tubes through retro-orbital plexus.14 The samples were centrifuged at 3000 rpm for 20 min. The plasma was separated and immediately processed for biochemical estimations. The plasma sample was subjected to analysis of biochemical parameters such as aspartate aminotransferase (AST), alanine aminotransferase (ALT), alkaline phosphatase (ALP) and total bilirubin (TB) estimation using commercial biochemical kits and REFLOTRON 'PLUS machine by Roche, USA.

### Morphometric study

### Masson stain

- a. The mean area percentage of collagen deposition was quantified in five images from five nonoverlapping fields of each rat using Image-Pro Plus program version 6.0 (Media Cybernetics Inc., Bethesda, Maryland, USA).
- b. The mean area percentage of PCNA immunoexpression was quantified in five images from five non-overlapping fields of each rat using Image-Pro Plus program version 6.0 (Media Cybernetics Inc., Bethesda, Maryland, USA).

#### Statistical analysis

All the data collected from the experiment was recorded and analyzed using IBM SPSS Statistics software for Windows, Version 19 (IBM Corp., Armonk, NY, USA). One-way analysis of variance (ANOVA) with Post Hoc LSD test was used to compare differences among the groups. In each test, the data was expressed as the mean (M) value, standard deviation (SD) and differences were considered to be significant at  $P \le 0.05$  and non-significant at P > 0.05.

### RESULTS

# **Biochemical results**

(Table 1,2 and Histogram 1,2) The present data showed that rats exposed to MTX (20 mg/kg body weight) revealed hepatic toxicity such as increased serum activities of

enzymes alanine aminotransferase (ALT), aspartate aminotransferase (AST), alkaline phosphatase (ALP) and The total bilirubin(TB) serum levels. Administration of QRC led to improvement in these markers.

The parameters of liver function in group II (Mxt group) were significantly increased (P<0.05) when compared to group I (control) and to groups III, IV. But no significant change detected in groups III, IV when compared with control.

# Histolopathological changes

### Heamatoxylin and eosin stain

The examination of control liver tissues (group I) showed normal hepatic architecture .Each hepatic lobule consisted of anastomosing radially distributing hepatic cells (hepatocytes). The hepatocytes were polygonal in shape with well-defined boundaries. Their cytoplasm was acidophilic. The majority of cells had a single rounded, vesicular, centrally placed nucleus. The hepatic sinusoids were seen as narrow spaces in between adjacent plates. The hepatic portal tracts were seen at the periphery of the lobule. Portal tracts had branches of the portal vein, hepatic artery and bile duct (Figure 1).

The liver sections of rats exposed to methotrexate (group II) showed that the hepatocytes still retained the lobular pattern of cords radiating from the central vein, but the cell plates were very thin and widely separated because of the dilatation of sinusoids between them. Affected and necrotic hepatic cells with vacuolations in the cytoplasm. The central veins were dilated and congested with cellular infiltration. The inflammatory cells infiltrations were detected around the region of portal triads and around central veins. The portal veins were dilated and congested. In addition to proliferation of the bile ductules were observed (Figure 2).

On examination of liver section of protected quarcien group (group III), there were marked improvement of liver section. The hepatic cords were normally arranged around sinusoids which appeared more or less normal except the persistence of mild dilatation of sinusoids in some areas. portal tracts were nearly normal with some congestion in hepatic artery (Figure 3).

The liver sections of therapeutic QCT (group IV) showed mild dilatation of sinusoids and dispersed inflammatory cells through the parenchyma of the liver.

Dilatation and congestion of portal vein were present (Figure 4).

### Masson's trichrome stain

On examination of control group (I) liver section showed that normal distribution of collagen fibers around central veins. And fine threads of collagen fibers were detected in the portal area around the hepatic portal vein and bile duct (Figure 5). In Group II (Mtx treated) there were marked increase of the collagen fibers deposition around hepatic central vein and portal tracts (Figure 6). In group(III) showed less collagen fibers deposition in portal tract and around central vein (Figure 7).Group (IV) showed moderate deposition of collagen fibers in portal tract vein (Figure 8).

PCNA stain:Control group (group I) showed few number of cells with +vePCNA immunoreactivity (Figure 9) Group II showed massive +ve PCNA reaction (Figure 10) .Liver section of rats which protected QCT (group III) showed few hepatocytes with +ve PCNA reaction (Figure 11) .But in therapeutic QCT (group IV) showed more hepatic cells with +ve PCNA reaction (Figure 12).

### Morphometric results

#### Masson stain

The mean area % of collagen deposition for all groups was represented in (Table 3) and (Histogram 3). There was insignificant increase in collagen deposition mean area% (P>0.05) in groups III and IV as compared with control group. But area % of collagen deposition was highly significantly increased in methotrexate treated group as compared to control, III and IV groups (P<0.01). Also, area % of collagen deposition was insignificantly increased in group III (P>0.05).

#### **PCNA** immunostaining

The mean area % of PCNA immuno-expression for all groups was represented in (Table 4) and (Histogram 4). There was insignificant increase in PCNA immuno-expression (P>0.05) in groups III and IV as compared with control group. But area % of PCNA immuno- reactivity was highly significant increase in methotrexate treated group as compared to control, III and IV groups (P<0.01). Area % of PCNAimmuno- reactivity was insignificantly increased in group IV as compared to group III (P>0.05).

**Table 1:** Showing mean values of AST and  $ALT \pm SD$  in the 4 groups

(IU/L) Mean $\pm$ SD	Group I	Group II	Group III	Group IV	F test	P value
ALT	$17.5 \pm 9.54$	$94 \pm 20.85$	$18.75 \pm 8.22$	$37.5\pm14.9$	25.28	0.000
AST	$17.5 \pm 9.54$	79±17.17	$18.25 \pm 12.34$	$27.25 \pm 9.84$	21.69	0.000
Significance $\leq 0.05$	With groups II	With groups I,III & IV	With group II	With group II		

$Mean \pm SD$	Group I	Group II	Group III	Group IV	F test	P value	
ALP (IU/L)	55.75±16.36	145.75±11.79	62.5±14.57	77±21.43	25.31	0.000	
TB (mg/dl)	0.58±0.4	6± 2.9	0.7±0.39	0.93±0.17	12.35	0.001	
Significance $\leq 0.05$	With groups II	With groups I,III & IV	With group II	With group II			

Table 2: Showing mean values of ALP and TB  $\pm$  SD in the 4 groups

Table 3: Showing the mean area %, SD of collagen fibers deposition in groups I, II, III and IV

Mean% ± SD	Group I	Group II	Group III	Group IV	F test	P value
MA	0.303±0.358	8.88±2.45	1.3±0.41	2.68±1.17	23.266	0.000
Significance $\leq 0.05$	With groups II	With groups I,III & IV	With group II	With group II		

Table 4: Showing mean values of area % PCNA immunoreactivity  $\pm$  SD in the 4 groups

Mean% $\pm$ SD	Group I	Group II	Group III	Group IV	F test	P value
MA	$6.26 \pm 3.58$	39.1±13.63	8.65±3.29	18.32±.56	12.66	0.002
Significance $\leq 0.05$	With groups II	With groups I,III & IV	With group II	With group II		

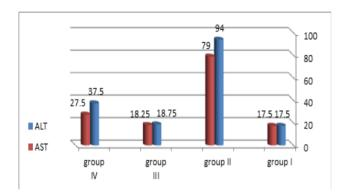

Histogram 1: showing mean values of AST and ALT in the 4 groups

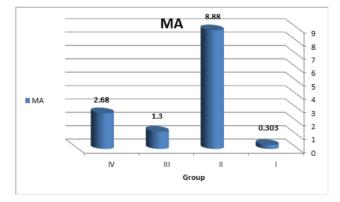

**Histogram 3:** Showing the mean area % of collagen fibers deposition in groups I, II, III and IV.

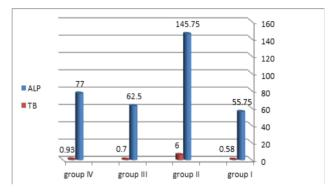

Histogram 2: Showing mean values of ALP and TB in the 4 groups

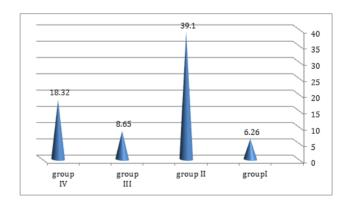

**Histogram 4:** Showing mean values of area percent PCNA immunoreactivity in the 4 groups.

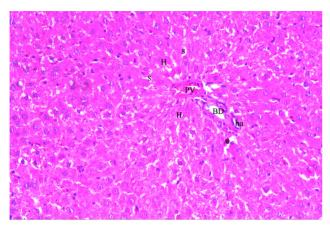

**Fig. 1:** Photomicrograph of a liver section of control rat showing normal hepatic architecture with cords of hepatocytes(H) .separated by normal sinusoids(S),with normal portal tract formed of branches of hepatic artery(ha),portal vein(PV) and bile duct(BD). (HX&E 200)

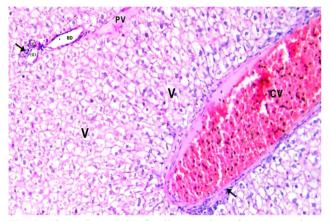

**Fig. 2:** Photomicrograph of a liver section of Mtx treated rat showing loss of hepatic architecture, marked hepatocytes vacuolations(V), dilated and congested central vein(CV) with inflammatory cellular infiltrations (Arrows),The portal tract shows congested portal vein (PV)& proliferated bile ducts(BD). (HX&E 200)

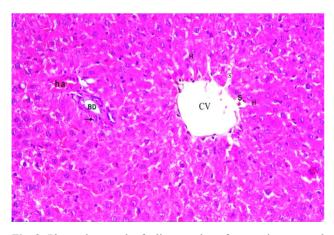

**Fig. 3:** Photomicrograph of a liver section of quercetin protected group (group III) rats showing restoration of normal arrangement of hepatocytes(H), although dilatation in some blood sinusoids(S)& central vein(CV). The portal tract shows mild congestion of hepatic artery(ha)minimal cellular inflammation(Arrow). (HX&E 200)

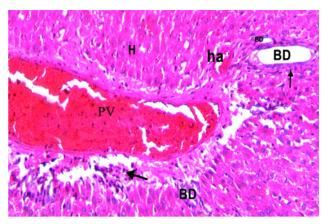

Fig. 4: Photomicrograph of a liver section of QCT therapeutic (group IV) rats showing more or less normal hepatocytes(H). Congested and dilated portal vein(PV) .Proliferation of bile ducts(BD) and inflammatory cellular infiltrations (arrows) in the portal tract. (HX&E 200)

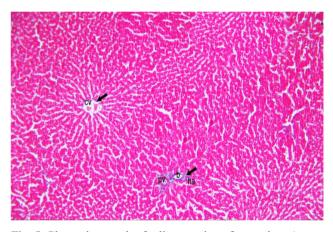

**Fig. 5:** Photomicrograph of a liver section of control rat (group I) showing normal distribution of collagen fibers in portal tract & around central vein. (Masson Trichrome X 100)

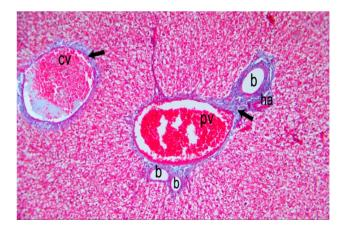

**Fig. 6:** Photomicrograph of a liver section of Mtx treated (group II) rats showing marked increase in deposition of collagen fibers in portal tract & around central vein. (Masson Trichrome X 100)

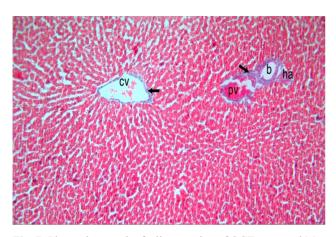

**Fig. 7:** Photomicrograph of a liver section of QCT protected Mtx treated (group III) rats showing less collagen fibers deposition in portal tract & around central vein. (Masson Trichrome X 100)

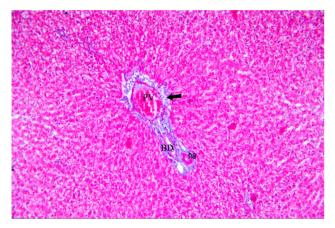

**Fig. 8:** Photomicrograph of a liver section of QCT cotreated with Mtx treated (group IV) rats showing moderate deposition of collagen fibers in portal tract. (Masson Trichrome X 100)

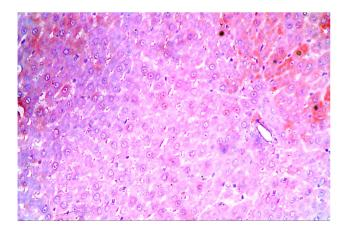

**Fig. 9:** Photomicrograph of a liver section of control rats (group I) showing hepatocytes with few number of PCNA positive nuclei. (PCNA x 200)

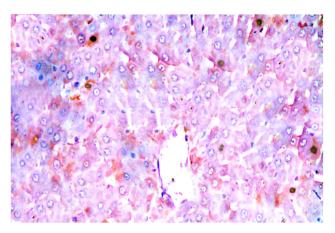

**Fig. 10:** Photomicrograph of a liver section of MTX treated rats (group II) showing abundant hepatocytes with positive PCNA. (PCNA x 200)

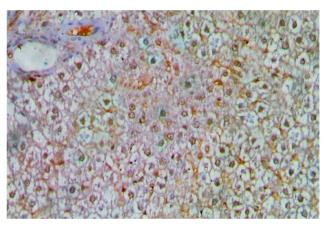

**Fig. 11:** Photomicrograph of a liver section of QCT protected MTX (group III) treated rats showing few hepatocytes with positive PCNA. (PCNA x 200)

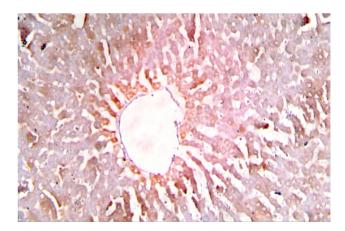

**Fig. 12:** Photomicrograph of a liver section of QCT cotreated with Mtx treated rats (group IV) showing most hepatocytes with positive PCNA. (PCNA x 200)

### DISCUSSION

Hepatotoxicity is one of the major side effects of methotrexate (Mtx), which restricts its clinical use.Mtx increases the production of free radicals that are released by stimulated neutrophils, and thus increasescellular damage that can lead to, inflammation, necrosis .Patients treated with Mtx show nonspecific liver histological changes such as focal hepatic necrosis,fatty change, portal tract inflammation, and fibrosis<sup>[22]</sup>.

Enzyme levels such as ALT, AST, and LDH are often used to assess damage of liver. Liver injury causes damage or necrosisof membrane, which lead to intracellular enzymes to diffuse and be detected in serum .Elevation of the levels of these enzymes in the serum indicate that the hepatic membrane's functional integrity has been lost. Serum, ALP, and total bilirubin levels were also associated with liver cell function. The rise in serum ALP is affected by the increased bile pressure<sup>[23,24]</sup>.

In the present study, results showed that Mtx administration increased the levels of ALT, AST, ALP, and total bilirubin in the serum of rats which wassignificantly increased as compared to the normal control group (all p<0.001) and this data agreed with many studies<sup>[25,26]</sup>.

Quercetin administration significantly restored these parameters. In this study, pre- and cotreatmentadministration of quercetinwith Mtx protected against the increase of plasma levels of ALT, AST, ALP, bilirubin, which is a marker of protection of liver by QCT. The observations of hepatoprotective activity of QCT in this study wereconfirmed in another previous studies<sup>[27,20,28]</sup>.

This reversal in enzyme levels after QCT treatment mightbe due to membrane-stabilizing activities that suppress the leakage of intracellular enzyme. Thiswas compatible with the accepted view that liver cell regeneration, liver parenchyma recovery, and serum aminase levels return to normal<sup>[24,29,30,25]</sup>.

In the current study it was proved that Mxtadministration caused marked deterioration of the histopathological architecture of the liver tissue when compared to normal control group. Such as the hepatocytes appeared large and vacuolated with small dense nuclei. The nuclear changes indicated decrease in cellular activity. This is confirmed by<sup>[31]</sup> who statedthat hepatocyte ballooning and spotty necrosis especially in zone 3 of the acinus, which indicated decrease in cellular activity.

The exact mechanisms of Mtx hepatotoxicity areunknown. Many studies stated that Mtx-induced hepatic injury may be due to oxidative stress<sup>[5]</sup>. Recently, some studies reported that the intestinal flora might play a critical role in liver fibrosis and hepatocellular carcinoma<sup>[32,33,34]</sup>.

In the study, Mtx-treated group demonstrated various liver histological changes such as dilated and congested central veins. periportal inflammation, congested portal veins. These observations in accordance with the study of<sup>[35]</sup>. Dilatation of sinusoids due to the very thin cell plates which are widely separated. The thinning of cell plates is explained by the compression of the hepatocytes in the cords adjacent to the dilated and congested sinusoids where the initial toxic effects probably occurred<sup>[36]</sup>.

Proliferated bile ductules was noticed in liver sections and this in agreement with the study of<sup>[37]</sup> in his study on the effect of Mtx administration on the liver of rats.

Mtxadministration led to increase in collagenous fibers around the central vein, portal tract and between hepatocytes was clearly observed in this group as demonstrated by masson'strichrome stain. This observation confirmed the studies which had been reported concerning the hepatic fibrosisand this data approved in manystudies<sup>[38,39,40]</sup>.

The causes of progressive liver damage may be explained due to cytostatic effects of Mtx on water content and dry weight of nucleus and cytoplasm and this leads to decrease hepatic repair and regeneration<sup>[41]</sup>.

Quercetin, an antioxidant flavonoid present enormously in plants, green leafy vegetables and fruits has been reported ben¬eficial effects in many diseases<sup>[42]</sup>.

In the current study detected that quercetin limit the methotrexate induced hepatotoxicity in rats. The histological and histochemical changes in the liver of QCT protected group were slightly less than therapeutic QCT group and both groups more betterthan group II. This means that using quarecetinas prophylactic agent is more beneficial than as therapeutic one.

The hepatoprotective effect of quercetin against methotrexate-induced hepatotoxicity occurs by induction of phase I enzymes by methotrexate without changing the outcome of methotrexate metabolism<sup>[43]</sup>.

pretreatment with QCT restored the hepatic architecture except for only mild sinusoidal dilatation while in group IV liver tissue sections improved but still congested and dilated central vein and sinusoids were noticed and this in accordance with<sup>[44]</sup> who stated that quercetin has preliminarily protective effect on liver injury in rats in his study on the effect of QCT on ethanol-induced cirrhosis and recovers necrosis and inflammation as the study of<sup>[45]</sup> on his study of QCT on cel-induced cirrhosis.

Quercetin demonstrates antioxidant property by scavenging free radicals and inhibiting the oxidation of various molecules<sup>[46,47]</sup> anti- inflammatory response and induction antifibroticpotential<sup>[48]</sup>.

# CONCLUSION

QCT supplementation may suppress Mtx induced hepatic toxicity during chemotherapy, Pre- and cotreatment with QCT restored the hepatic structure and antioxidant status

### **CONFLITS OF INTEREST**

There are no conflits of interests.

## REFERENCES

- Zhao G and Rodriguez BL. Molecular targeting of liposomal nanoparticlesto tumor microenvironment. Int Jour of Nanomed 2013; 8; 61–71
- Kellokumpu-Lehtinen PL, Hjälm-Eriksson M, Thellenberg-Karlsson C, Aström L, Franzen L, Marttila T, Seke M, Taalikka M, Ginman C, *et al*: SPCG-13: Toxicity in patients receiving adjuvant docetaxel + hormonal treatment after radical radiotherapy for intermediate or high-risk prostate cancer: A preplanned safety report of the SPCG-13 trial. Prostate Cancer Prostatic Dis. 15:303–307. 2012.
- 3. Kim JH, Jeong SJ, Kwon HY, Park SY, Lee HJ, Lee HJ, Lieske JC and Kim SH: Decursin prevents cisplatin-induced apoptosis via the enhancement of antioxidant enzymes in human renal epithelial cells. Biol Pharm Bull. 33:1279–1284. 2010.
- Jabir NR, Tabrez S, Ashraf GM, Shakil S, Damanhouri GA and Kamal MA. Nanotechnology-based approaches in anticancer research. Int Jour of Nanomed 2012;7: 4391–4408.
- Uraz S, Tahan V, Aygun C, Eren F, Unluguzel G, Yuksel M, Senturk O, Avsar E, Haklar G, Celikel C, HulaguSandTozun N. Role of ursodeoxycholic acid in prevention of methotrexate-induced liver toxicity. Dig Dis Sci. 2008;53(4):1071-7.
- Vardi N, Parlakpinar H, Cetin A, Erdogan A and Cetin Ozturk I. Protective effect of beta-carotene on methotrexate-induced oxidative liver damage. ToxicolPathol. 2010;38(4):592-7.
- Genestier, L. , R. Paillot, L. Quemeneur, K. Izeradjene, and J. P. Revillard, "Mechanism of action of methotrexate," Immunopharmacology, vol. 47, no. 2-3, pp. 247–257, 2000.
- Zhang X, Yeung ED, Wang J, Panzhinskiy EE, Tong C, Li W and Li J: Isoliquiritigenin, a natural anti-oxidant, selectively inhibits the proliferation of prostate cancer cells. ClinExpPharmacol Physiol. 2010;37:841–847.
- 9. Pandey KB and Rizvi SI: Plant polyphenols as dietary antioxidants in human health and disease. Oxid Med Cell Longev. 2009 ;2:270–278.
- Ciftci O, Ozdemir I, Vardi N, Beytur A and Oguz F: Ameliorating effects of quercetin and chrysin on 2,3,7,8-tetrachlorodibenzo- p-dioxininduced nephrotoxicity in rats. ToxicolInd Health. 28:947–954. 2012.
- Matouk AI, Taye A, Heeba GH and El-Moselhy MA: Quercetin augments the protective effect of losartan against chronic doxorubicin cardiotoxicity in rats. Environ ToxicolPharmacol. 2013;36:443–450.
- Takahashi O and Oishi S: Testicular toxicity of dietarily or parenterally administered bisphenol A in rats and mice. Food and chemical toxicology 2003; 41(7): 1035-44.

- Sekaran S, Kandaswamy S, Gunasekaran K, Perumal E, Basha FY Afsar, Mohan BJ Madhan and Jagadeesan A: Protective role of quercetin on polychlorinated biphenyls (Aroclor-1254) induced oxidative stress and apoptosis in liver of adult male rats. J BiochemMolToxicol. 2012;26:522–532.
- 14. Di CesareMannelli L, Zanardelli M, Failli P and Ghelardini C: Oxaliplatin-induced neuropathy: Oxidative stress as pathological mechanism. Protective effect of silibinin. J Pain. 2012;13:276–284.
- 15. Kallio J, Jaakkola M, Mäki M, Kilpeläinen P and Virtanen V: Vitamin C inhibits staphylococcus aureus growth and enhances the inhibitory effect of quercetin on growth of Escherichia coli in vitro. Planta Med. 2012; 78:1824–1830.
- Youn H, Jeong JC, Jeong YS, Kim EJ and Um SJ: Quercetin potentiates apoptosis by inhibiting nuclear factor-kappaB signaling in H460 lung cancer cells. Biol Pharm Bull. 2013; 36:944–951.
- Tang Y, Gao C, Xing M, Li Y, Zhu L, Wang D, Yang X, Liu L and Yao P: Quercetin prevents ethanol-induced dyslipidemia and mitochondrial oxidative damage. Food ChemToxicol. 2012;50:1194–1200.
- Moskaug JO, Carlsen H, Myhrstad M, *et al.* Molecular imaging of the biological effects of quercetin and quercetin-rich foods. Mech Ageing Dev 2004; 125(4):315–324.
- Moghadam A R, Tutunchi S, Namvaran-Abbas-Abad A, Yazdi M, Bonyadi F, MohajeriD, MazaniM, Marzban H, ŁosM J, Ghavami S.. Pre-administration of turmeric prevents methotrexate-induced liver toxicity andoxidative stress BMC Complementary and Alternative Medicine. 2015;15:246-258.
- 20. Ebenezer TundeOlayinka ,Ayokanmi Ore, Olaniyi Solomon Ola, and OluwatobiAdewumiAdeyemo, Protective Effect of Quercetin on Melphalan-Induced Oxidative Stress and Impaired Renal and Hepatic Functions in Rat Hindawi Publishing Corporation Chemotherapy Research and Practice Volume 2014;2014: 936526
- Jakubowicz-Gil J, Langner E, Wertel I, Piersiak T and Rzeski W: Temozolomide, quercetin and cell death in the MOGGCCM astrocytoma cell line.ChemBiol Interact.188:190–203. 2010.
- Gressier B, Lebegue S, Brunet C, Luyckx M, Dine T, CazinM,Cazin JC. Pro-oxidant properties of methotrexate: evaluation and prevention by an anti-oxidant drug. Pharmazie. 1994;49(9):679-81.
- Bagban I.M., Roy S.P., Chaudhary A., Bhandari K.K. Hepatoprotective activity of the methanolic extract of FagoniaindicaBurm in carbon tetra chloride induced hepatotoxicity in albino rats .Asian Pac J Trop Biomed, 2 (2012), pp. S1457-S1460.

- 24. Shehab N.G., Abu-Gharbieh E., Bayoumi F.A. Impact of phenolic composition on hepatoprotective and antioxidant effects of four desert medicinal plants. BMC Complement Altern Med, 15 (2015), p. 401.
- 25. Yucel Y, Oguz E, Kocarslan S, Tatli F, Gozeneli O, Seker A, Sezen H, Buyukaslan H, Aktumen A, Ozgonul A, Uzunkoy A and Aksoy N.The effects of lycopene on methotrexate-induced liver injury in rats. BratislLekListy.2017;118(4):212-216.
- 26. Mehrzadi S, Fatemi I, Esmaeilizadeh M, Ghaznavi H, Kalantar H, GoudarziMHepatoprotective effect of berberine against methotrexate induced liver toxicity in rats. Biomed Pharmacother. 2018 Jan;97:233-239.
- 27. Mishra S. K., Singh P. and Rath S. K. Protective effect of quercetin on chloroquine-induced oxidative stress and hepatotoxicity in mice. Malaria Research and Treatment. 2013;2013
- 28. Olayinka E T, Ore A , Ola O S, and Adeyemo OA .Protective Effect of Quercetin on Melphalan-Induced Oxidative Stress and Impaired Renal and Hepatic Functions in Rat Chemother Res Pract. 2014; 2014: 936526
- 29. ZhaoB., HuGallicM. acid reduces cell viability, proliferation, invasion and angiogenesis in human cervical cancer cells OncolLett, 6 2013, pp. 1749-1755.
- SajidM., KhanM.R., ShahN.A., ShahS.A., IsmailH., YounisT., *et al*.Phytochemical, antioxidant and hepatoprotective effects of Alnusnitida bark in carbon tetrachloride challenged Sprague Dawley rats BMC Complement Altern Med, 16 (2016), p. 268.
- Diaz F. J., Davalos M.M., Roman V.R., Bustion S.C. AND Zumaeta V.E. (2004): Hepatotoxicity & pancreatitis associated with gold salts: Case report. Rev. Gastroentrol Peru. Oct-Dec; 24 (4): 353-6.
- 32. Fox J. G., Y. Feng, E. J. Theve *et al.*, "Gut microbes define liver cancer risk in mice exposed to chemical and viral transgenic hepatocarcinogens," Gut, vol. 59, no. 1, pp. 88–97, 2010.
- 33. Rogers A. B., "Distance burning: how gut microbes promote extraintestinal cancers," Gut Microbes, vol. 2, no. 1, 2011; pp. 52–57.
- 34. Roderburg C. and Luedde T., "The role of the microbiome in the development and progression of liver cirrhosis and hepatocellular carcinoma," Gut Microbes, vol. 5, no. 4, pp. 441–445, 2
- 35. Esra Erdogan , Yasin Ilgaz , Pinar Naile Gurgor , Yesim Oztas , Turgut Topal .Rutin ameliorates methotrexate induced hepatic injury in rats Acta Cir. Bras. vol.30 no.11 São Paulo Nov. 2015

- 36. McDonald GB, John T, Slattery JT, Bouvier ME, *et al.* Cyclophosphamide metabolism, liver toxicity, and mortality following hematopoietic stem cell transplantation. Blood. 2003 Mar; 101(5):2043-2048
- 37. Emine Turkmen Samdanci, Mustafa Huz, OnuralOzhan, KevserTanbek, EsraPamukcu, AyseNurAkatli, and HakanParlakpinarDrug Des DevelTher.Cytoprotective effects of molsidomine against methotrexate-induced hepatotoxicity: an experimental rat study 2019; 13: 13–21.
- 38. Kremer J.M., Alorcon G.S. and Robert W. (1994): Methotrexate for Rheumatoid arthritis. Arthritis. And Rheumatism 37, 3: 316-328.
- Bennett P.N. and Brown M. J. (2003) Clinical pharmacology 9th edition chapter 15 P. 291-292 Churchill Livingstone.
- Nigar V, Hakan, Parl A, Aslı C,1 Ali E, Andi. C, Ozturk Protective Effect of-Carotene on Methotrexate– Induced Oxidative Liver (2010). Toxicologic Pathology, 38: 592-597, 2010 Copyright# 2010.
- Peyriere H., CociglioMargueritte G. Vallat C. Blayac J.P., Hillaire- Buys D. (2004): Optimal management of MTX intoxication in a child with osteosarcoma Ann pharmacother. Mar; 38 (3) 422-7. Epub 2004; Jan 23.
- 42. Lakhanpal P, Rai DK. Quercetin: A versatile flavonoid. Int J Med Update.2007;2:22–37.
- 43. Aydin B. Quercetin prevents methotrexate-induced hepatotoxicity without interfering methotrexate metabolizing enzymes in liver of mice. Journal of Applied Biological Sciences. 2011;5(2):75-80
- Xi Chen 2010 Protective effects of quercetin on liver injury induced by ethanolPharmacogn Mag. 2010; Apr; 6(22): 135–141.
- 45. Xi Li, Qianwen Jin, Qunyan Yao, BeiliXu, Lixin Li, Shuncai Zhang, and ChuantaoTu.The Flavonoid Quercetin Ameliorates Liver Inflammation and Fibrosis by Regulating Hepatic Macrophages Activation and Polarization in Mice Front Pharmacol. 2018; 9: 72.
- Williams RJ, Spencer JP, Rice-Evans C. Flavonoids: Antioxidants or signalling molecules? RadicBiol Med. 2004;36:838–49.
- Domitrović R, Jakovac H, VasiljevMarchesi V, Vladimir-Knežević S, Cvijanović O, *et al.* Differential hepatoprotective mechanisms of rutin and quercetin in CCl (4)-intoxicated BALB/cN mice. ActaPharmacol Sin. 2012;33(10):1260-70.
- Aviram M, Fuhrman B. Wine flavonoids protect against LDL oxidation and atherosclerosis. Ann N Y Acad Sci. 2002;957:146–61

# الملخص العربى

التأثير المحتمل للحمايه بالكيرسيتين ضد السمية الكبدية الناجمة عن الميثوتريكسات في الجررذان البيضاءالبالغه: دراسة كميائيه ونسيجية وهستولوجية مناعية

> ايمان علي البنا – كمال مصطفي كمال كليه طب بنها – قسم التشريح والاجنه

**الخلفية:** الميثوتريكسيت هو دواء مضاد للورم ومثبط للمناعة يستخدم في علاج الاورام الخبيثة. قد يتسبب في تسمم الكبد، في حين أن كيرسيتين خصائص مضادة للالتهابات ومضادة للحساسية ومضادة للتكاثر.

**الهدف من العمل:** تهدف هذه الدر اسة إلى استكشاف الآثار الوقائية والعلاجية المحتملة للكير سيتين ضد السمية الكبدية الناجمة عن الميثوتر يكسات مع الدر إسات الكيميائية و النسيجية و الكيميائية الحيوية في الجريذان.

المواد والطرق: تم تقسيم الجرذان البالغه البيضاء الاربع والعشرون إلى أربع مجموعات وهم تجريبية: الضابطه (المجموعة الأولى)، الميثوتريكسات (المجموعة الثانية) تم اعطاء الجرذان جرعة واحدة من الميثوتريكسيت (٢٠ملج / كج) بالحقن في الغشاء البريتوني. المجموعة الثالثه (الكيرسيتين الحمايه) تم اعطائها كيرسيتين ٢٠ ملج / كج عن / كج) بالحقن في الغشاء البريتوني. المجموعة الثالثه (الكيرسيتين الحمايه) تم اعطائها كيرسيتين ٢٠ ملج / كج عن طريق الفم يوميا لمدة ٧ أيام ثم الميثوتريكسيت (٢٠ملج مع واحدة من الميثوتريكسيت (٢٠ملج مع الثالثه (الكيرسيتين الحمايه) تم اعطائها كيرسيتين ٢٠ ملج / كج عن طريق الفم يوميا لمدة ٧ أيام ثم الميثوتريكسات جرعه واحده. المجموعة الرابعه (كيرسيتين العلاجية) تم اعطائها المريق الفم يوميا لمدة ٧ أيام ثم الميثوتريكسات جرعه واحده. المجموعة الرابعه (كيرسيتين العلاجية) تم اعطائها الميثوتريكسات معائلها الميثوتريكسات ومايون يوميا لمده ٧ ايام، في نهايه التجربه تم التضحية بالحيوانات، وتم تقييم الميثوتريكسات الميثوتريكسات معائلها الميثوتريكسات ورعميا لمده ٧ ايام، في نهايه التجربه تم المحموعات الموالي وتم تقييم الميثوتريكسات والموالي ومايون وصبغه الرابعه (كيرسيتين العلاجية) معائلها الميثوتريكسات جرعة واحدة ثم الكيرسيتين يوميا لمده ٧ ايام، في نهايه التجربه تم التضحية بالحيوانات، وتم تقييم عينات أنسجة الكبد. باستخدام صبغات هيماتوكسلين وماسون وصبغه الاميون بيكنا. وتم قياس ترانسامينازات المصل ومقارنتها إحصائياً في جميع المجموعات.

النتائج: أظهرت المجموعة الثانية (مجموعة الميثوتريكسات) أضرارًا لبعض خلايا الكبد، واحتقان الجيوب الكبديه والأوردة المركزية. وزيادة في توزيع الألياف الكولاجينية حول الوريد المركزي والقنوات البوابية. في المجموعتين الثالثة (الكيريسيتين الحماية)، والرابعة (الكيرسيتين العلاجية)، أظهرت إصابة نسيجية بالكبد أقل بالمقارنة بمجموعة الميثوتريكسات، ولكن المجموعه الثالثة (الكيرسيتين الحماية) اظهرت تحسنا أكثر عن المجموعة الرابعة (الكيرسيتين العلاجية) باستثناء تمدد خفيف في الجيوب الكبديه.

الخلاصة: الميثوتريكسات له تأثير ضار على الكبد. قد يكون كيريسيتين دواءًا مساعدًا للحد من الآثار الجانبية الكبدية التي لوحظت خلال علاج الميثوتريكسات لمختلف الحالات السري.