

The ameliorative effect of Vitamin C in experimentally induced colon cancer in rats

Omnia, M. Abdel-Hamid¹, Abeer, A.N.², Emam, M.A.³, Elshimaa, M.A.⁴

¹Department of Biochemistry, Faculty of Veterinary Medicine, Benha University

² Department of Physiology, Faculty of Veterinary Medicine, Benha University

³ Department of Histology, Faculty of Veterinary Medicine, Benha University

⁴Department of Biochemistry, Faculty of Science, Ainshams University

ABSTRACT

The present study was designed to investigate the ameliorative effect of vitamin C administration on serum alanine aminotransferase (ALT), aspartate aminotransferase (AST), Urea, Creatinine, Alphafetoprotein(AFP), Carcinoembryonic antigen (CEA) and carbohydrate antigen 19.9 (CA 19-9), in addition to tumor necrosis factor alpha (TNF-a), Cytochromep4502E1 and Caspase-9 gene expression in colon cancer induced by 1,2-dimethylhydrazine (DMH)in rats. Forty white female albino rats were divided into four equal groups (10 each). Group I(control group): received no drugs. Group II:(DMH group): rats injected subcutaneously with DMH (35 mg/kg body weight), twice a week for 5 consecutive weeks for colon cancer induction. Group III:(protective group): rats administrated vit C(200 mg kg-1 b. wt) orally and for 4 weeks before DMH injection and continued with vit C administration daily till the end of the experiment .Group IV:(treatment group):rats injected subcutaneously with DMH then administrated Vit C for 6 weeks till the end of the experiment. Blood and colon tissue samples were collected from all animal groups at the end of the experiment. The obtained results showed that DMH injection to rats significantly increased serum(ALT, AST, Urea, Creatinine, AFP, CEA, CA 19-9) and colon tissue TNF-a and CYP2E1while colon tissue caspase-9 gene wassignificantly decreased when compared to control.Administration of Vit C significantly decreased serum (ALT, AST, Urea, Creatinine, AFP, CEA, CA 19-9) in addition to TNF- α and CYP2E1in colon tissue. How every, caspase-9 gene expression showed a significant increase. Histopathological examination of colon tissue edesquamation of the colon epithelium with heavy leukocytic infiltrationin DMH group. While administration of vitamin C in colon cancer induced rats showed mild destruction of the lining epithelium with mild leukocytic infiltration in addition to mild malignancy of epithelium when compared to DMH group. These results indicated the protective effect of Vit C against DMH induced colon cancer.

Keywords: vitamin C, DMH, Colon cancer, Caspase-9 gene expression, Cytochrome 2E1, Tumor necrosis factor –alpha.

(http://www.bvmj.bu.edu.eg) (BVMJ-34(1): 329-343, 2018)

1. INTRODUCTION

Cancer is a disease characterized by the unchecked division and survival of abnormal cells. When this occurs in the colon or rectum, it is called colorectal cancer (CRC) (American Cancer Society, 2017).

The risk factors for colon cancer are such as age, gender, physical activity, genetic factors, food habits, inflammatory bowel diseases and pro-carcinogens present in food supply chain and environment (Benson, 2007). But diet has main effect on gut related cancers; therefore those foods which positively affect colonic health by altering gut micro flora are considered useful strategy against colon cancer protection (Davis and Milner, 2009).

DMH is a toxic environmental pollutant, which was reported as a specific colon procarcinogen .The experimental colonic tumors induced by DMH in animals were of epithelial origin with a similar histology, morphology and anatomy to human colonic neoplasms. This pro-carcinogen could provide a sufficient model for studying colorectal cancer (Wang et al., 2004). DMH is considered to form active intermediates including azoxy methane and methyl azoxy methanol in the liver, which are moved subsequently into the colon via bile and blood. Methylazoxymethanol is decomposed to form methyl diazonium ions, which methylate cellular components. DMH also generates free radicals that induce oxidative DNA damage in the liver and colon. Damage to DNA from ROS is a consequence of oxidative stress and several oxidative DNA adducts, including 8-oxodG, have been implicated in the tumorigenic process (Aranganathan and Nalini, 2009). To induce colorectal tumors, the potency of DMH is the inducing DNA reason of methylation (Rowlatt et al., 2016), which was strongly associated with abnormal gene expression and tumorgenesis(Salehi et al., 2015).

Vitamin C is a water soluble ketolactone which can undergo intracellular oxidation to form ascorbate and dehydroascorbic acid (DHA). Humans lack the ability to synthesize vitamin C due to they lack the vital enzyme L-gulonolactone oxidase, which is the final step in the synthesis of vit C (Du et al., 2012). Vitamin C is abundant in fruits and vegetables which main source for dietary vitamin C intake. Vitamin C participate in many physiological processes and has a beneficial or therapeutic role in immune responses, cardiovascular disease and cancer (Deruelle and Baron, 2008).

So, the aim of this study was to evaluate the protective effect of vitamin C administration against colon cancer induced in rats.

2. Materials and methods

2.1. Experimental animals

Forty white female albino rats of 6-8 weeks old and weighing 180-220g were used in this study. The rats were obtained from the laboratory animals research center, Faculty of Veterinary Medicine, Moshtohor, Benha University. The animals were housed in separated metal cages and kept at constant environmental and nutritional conditions throughout the period of the experiment. Rats were fed on constant ration and fresh, clean drinking water was supplied ad-libitum. The were left animals for 14days for acclimatization prior to the beginning of the experiment.

2.2 Drugs and Chemicals:

1) Dimethyl hydrazine wasobtained from Sigma Aldrich Chemical Company.Which freshly dissolved in 1Mm EDTA/0.9% NaCl solution to ensure the stability of the chemical justprior to use.Colon cancer was induced by subcutaneous injection of DMH at a dose of 35 mg/kg b.wt for 5 weeks (twice / week) (Moharib , 2016 and Hussein et al., 2013).

2) Vitamin C was obtained from El-Gomhouria Company, Cairo, Egypt. Vitamin C was administrated daily and orally to rats at dose of 200 mg/kg b.wt (Aly et al., 2010). 2.3. Experimental Design:

Rats were randomly divided into four main equal groups (10 rats each), placed in individual cages and classified as follow: Group I: Control normal group: rats received no drugs. Group II: DMH group: rats injected with DMH at dose of 35 mg/kg b. wt, s.c twice a week for 5 consecutive weeks. Group III: (Protective group): rats were received vitamin Cat dose of200 mg/kg b.wt /daily, orally for 4 weeks before DMH injection and continued with vitamin C administration daily till the end of the experiment. Group IV : (Treatment group):rats injected subcutaneously with DMH after 4 weeks of the experiment then administrated vitamin C the for till 6 weeks end of the experiment(15th week).

2.4 Sampling:

Blood and colon tissue samples were collected from all animal groups (control and experimental groups) at the end of experiment (15th week).

2.4.1. Serum samples:

Blood samples for serum separation were collected by ocular vein puncture in dry, clean and screw-copped tubes after overnight separated fasting. Serum was by centrifugation at 3000 r.p.m. for 15 minutes. The clean, clear serum was taken by automatic micropipettes and received in dry sterile eppendorf's tubes and kept in a deep freeze at -20°C until used for subsequent biochemical analysis. All sera were analyzed for (ALT, AST, Urea, Creatinine, AFP, CEA and CA 19-9).

2.4.2. Colon samples:

Rats were sacrificed bycervical decapitation. The abdomen was opened and

the colon specimen was quickly removed and opened gently using a scrapper, cleaned by rinsing with ice-cold isotonic saline to remove any blood cells and clots then tissue samples were put in 2 ml Eppendorf tube and were immediately kept in liquid nitrogen and stored at -80°C till RNA extraction.All colon tissue samples were analyzed for determination of: TNF- α , Caspase- 9 gene and CYP450 2E1. 2.4.3For Histopathological Examination:

Colon of rats was carefully examined by naked eyes for detection of any abnormalities. Small colon samples were taken from different parts. The specimens were preserved in 10% neutral buffered formalin solution and subjected for histopathological staining and examination according to the technique described by Bancroft and Stevens (1996).

2.5 Biochemical analysis:

Serum was used for determination of ALT and AST (IFCC,1986),Urea (Fawcet and Scott,1960), Creatinine (Muarry et al.,1984),AFP(Sell, 1990), CEA (Begent and Rustin, 1989), CA19.9 (Minamide et al., 2000), colon tissue used for determination of TNF-α, Caspase- 9 gene and CYP4502E1 (Livak and Schmittgen, 2001).

2.6. Statistical analysis:

The obtained data were statistically analysed by one-way analysis of variance (ANOVA) followed by the Duncan's multiple test. All analyses were performed using the statistical package for social science (SPSS, 18.0 software, 2011). Values at 0.05 was considered to be significant.

3. RESULTS

The obtained results demonstrated in (Table 1) revealed that, administration of DMH induced colon cancer in rats exhibited a significant increase in serum AFP, CEA and CA 19.9 concentrations when compared with normal control group. Treatment with vitamin Cto DMH induced colon cancer in rats significantly reduced elevated serum AFP, CEA and CA 19.9 concentrations when compared with non-treated colon cancer group. Aadministration of vitamin C (before, during and after) injection DMH resulted in significant decrease in serum AFP, CEA and CA 19.9 concentrations when compared with vitamin C treated group.

The obtained data presented in Table 2 revealed that, administration of DMH induced colon cancer in rats caused significant increase in serum ALT, AST, Urea, Creatinine and TNF- α and CYP2E1 in colon tissues. HoweverCaspase-9 gene expression in colon tissues were ssignificantly decreased when compared with normal control group.Vitamin C treatment to colon cancer rats' ssignificantly decreased ALT and AST activities and decreased serum levels of Urea and Creatinine. Also decreased TNF- α and CYP2E1 in colon tissues when compared with DMH induced colon cancer non-treated group. On the other hand, vitamin c treatment increased Caspase-9 gene expression in colon tissues when compared with DMH induced colon cancer non-treated group. Aadministration of vitamin C (before ,during and after) injection DMH resulted in significant decrease in serum ALT, AST, Urea, Creatinine and TNF- α and CYP2E1 in colon tissues and significant increase Caspase-9 gene expression in colon tissues when compared with vitamin C treated group.

Histopathological Results:

The colon of control normal group showed normal histological structure (Fig.1). Colon tissue of DMH group showed Severe destruction and desquamation of the colon epithelium with heavy leukocytic infiltration were seen (Fig.2). Colon tissue of Vitamin C protected group showed mild destruction of the lining epithelium in comparison to DMH group (Fig.3) with mild mucosal leukocytic infiltration in addition to mild malignancy of epithelium (Fig.4). Colon tissue of from this group Vitamin C treated group showed destruction of the lining epithelium in comparison to DMH group (Fig. 5). Also, it showed leukocytic infiltration (Fig.6).

| parameters | Animals groups | | | | | | |
|--------------|------------------------|-------------------------|-------------------------|-------------------------|--|--|--|
| | Group1 | Group2 | Group3 | Group4 | | | |
| AFP(ng/ml) | 3.75±0.18 ^d | 50.88±0.27 ^a | 31.22±0.54 ^c | 42.54±0.55 ^b | | | |
| CEA(ng/ml) | 12.28 ± 0.33^{d} | 64.74±0.74 ^a | 47.93±0.93° | 59.46±0.53 ^b | | | |
| CA19.9(U/ml) | 1.68 ± 0.08^{d} | $7.84{\pm}0.26^{a}$ | 4.16±0.29° | 6.78 ± 0.28^{b} | | | |

Table (1): Effect of vitamin C administration on serum AFP, CEA and CA 19.9 concentrations in 1,2dimethylhydrazine-induced colon cancer in rats.

Data are presented as (Mean \pm S.E). S.E = Standard error. Mean values with different superscript letters in the same column are significantly different at (P \leq 0.05).Group 1: Control group, Group 2: colon cancer, Group3: Vit C protected group and Group 4: Vit C treated group.

Table (2): Effect of vitamin C administration on serum (ALT, AST, Urea, Creatinine) and TNF- α , Caspase-9 gene expression, CYP2E1in colon tissue of1,2dimethylhydrazine-induced colon cancer in rats.

| | animals groups | | | | | |
|-------------------|-------------------------|-------------------------|--------------------------|--------------------------|--|--|
| parameters | Group1 | Group2 | Group3 | Group4 | | |
| | | | | | | |
| ALT(U/L) | 71.07 ± 0.43^{d} | $185.88{\pm}1.74^{a}$ | 137.10±2.99° | 164.50±2.47 ^b | | |
| AST(U/L) | 120.35 ± 2.08^{d} | 215.57±2.91ª | 170.74±1.74 ^c | 193.94±2.41 ^b | | |
| Urea(mg/dl) | 24.94±0.37 ^d | 79.58 ± 0.84^{a} | 40.22±0.89 ^c | 57.87±0.74 ^b | | |
| Creatinine(mg/dl) | 0.85 ± 0.05^{d} | 3.58±0.2 ^a | 1.69±0.06 ^c | 2.46±0.08 ^b | | |
| TNF-α | 1±0.06 ^d | 13.27±0.42 ^a | 6.73±0.26 ^c | 10.34±0.28 ^b | | |
| Caspase-9 gene | 1±0.06 ^a | $0.07{\pm}0.001^{d}$ | 0.51 ± 0.02^{b} | 0.19±0.01° | | |
| CYP2E1 | 1±0.06 ^d | 11.88±0.35 ^a | 5.43±0.22 ^c | 9.45±0.29 ^b | | |

Data are presented as (Mean \pm S.E). S.E = Standard error. Mean values with different superscript letters in the same column are significantly different at (P \leq 0.05). Group 1: Control group, Group 2: Colon cancer, Group3: Vit C protected group, and Group 4: Vit C treated group.

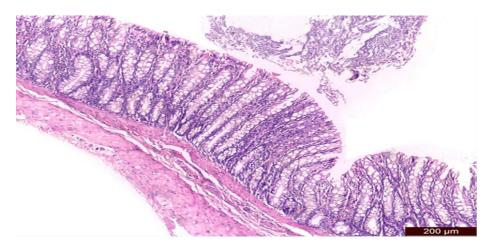

Fig. 1 Photomicrograph of colon from normal control group showing normal histological feature. (H&E, scale bar =200 μ m).

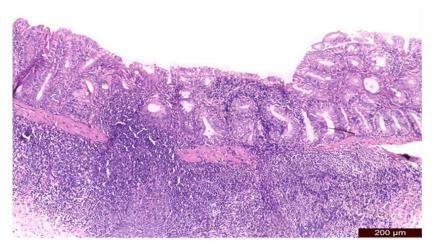

Fig. 2 Photomicrograph of colon from DMH group showing destruction and desquamation of the colon epithelium with heavy leukocytic infiltration. (H&E, scale bar = $200 \ \mu$ m).

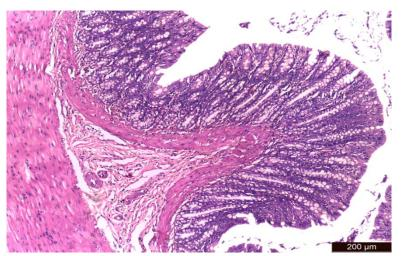

Fig. 3 Photomicrograph of colon from vitamin C protected group showing mild destruction of the lining epithelium in comparison to positive control group. (H&E, scale bar = $200 \,\mu$ m).

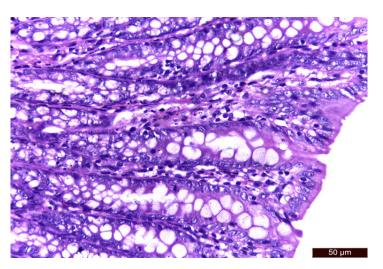

Fig. 4 High magnification of Fig.3 showing mild leukocytic infiltration in the mucosa in addition to mild feature of malignancy in the lining epithelium of the colon in comparison to control positive group. (H&E, scale bar = $50 \,\mu$ m).

The ameliorative effect of Vitamin C in experimentally induced colon cancer in rats.

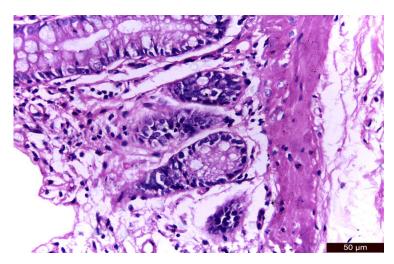

Fig. 5 Photomicrograph of colon from vitamin C treated group showing destruction of the lining epithelium in comparison to DMH group. (H&E, scale bar = $50 \mu m$).

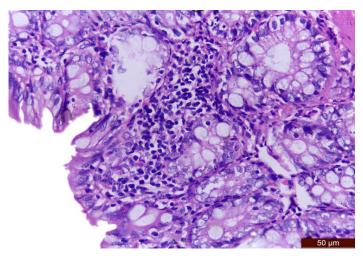

Fig. 6 Photomicrograph of colon from vitamin C treated group showing leukocytic infiltration in comparison to DMH group. (H&E, scale bar = $50 \ \mu m$).

4. DISCUSSION

A significant increase in serum AFP, CEA and CA19.9 levels were observed in DMH group when compared to normal control. The results are in agreement with Umesalma and Sudhandiran, (2010) who reported that, elevation in serum CEA concentration was observed in DMH-induced colon cancer in rats, 1, 2- dimethylhydrazine, a potent carcinogen administered, induced reactive oxygen species (ROS) damage to colon that causes instability of colon cell metabolism, which leads to different changes in tumor markers (CEA and AFP) are representatives of colon function. In addition to, serum CEA was elevated in 20% of patients at primary diagnosis of colon cancer and in 46.6% of patients at reappearance (Chang et al., 2012). Both elevated serum CEA and CA 19-9 levels were associated with the presence CRC. Elevated serum CEA and CA 19-9 levels were significantly correlated with larger lesion size and multiplicity of adenomas (Kim et al., 2017).

Treatment of vitamin C to DMHinduced colon cancer in rats significantly reduced elevated serum AFP &CEA and CA 19-9 levels when compared with DMH nontreated group. Serum levels of CEA decreased in colon cancer patients after the post treatments of high dose intravenous ascorbic acid (Mikirova etal.,2012).Furthermore, the level of AFP was significantly decreased when pretreated and post-treatment by vitamin C in albino rats(Ahmed et al.,2008).

Potential mechanisms of action of vitamin C on cancer cells remains still uncertain, but recent experimental data suggest some possible mechanisms. First, vitamin Chas a pro-oxidant effect at higher concentrations. Which high-dose of vitamin C generated hydrogen peroxide (H₂o₂) in the extracellular fluid, which then entered into cells(Chen et al., 2007).H₂O₂ is able to accelerate the production of additional reactive oxygen species (ROS) such as aldehydes. These ROS are capable of several effects, including DNA damage, cell membrane dysfunction, and cellular adenosine triphosphate depletion in cancer cells due to reduced levels of antioxidant such enzymes as catalase. superoxide dismutase and glutathione peroxidase. These processes are not found in normal cells and death of mav lead to cancer cells(González,1992 and Sun et al.,1993).Second, vitamin C may modulate inflammation resulting in increase of host resistance to cancer. Which highly concentration of vitamin C decreased the production of interleukin-18, which is related to tumor cell growth, proliferation, and migration (Cho et al., 2003).

The presented result in Table (2) revealed that, administration of DMH induced colon cancer in rats exhibited significant increase in ALT and AST activities when compared with normal control group. Severe increase in serum ALT, AST and ALP activities were observed in DMH-untreated rats when compared with control rats might be due to the loss of cellular functional integrity of hepatocytes membrane resulted from highly reactive electrophiles i.e., carbonium ions and alkyl free radicals which severely damage the liver causing necrosis and fatty infiltration methylate nucleobases and upset the polysomal assembly and enzymes are located in liver cells leak out and make their way into the general circulation (Abdelmoneim et al.,2013).

Vitamin C (Protection and Treated) groups revealed that, a significant decrease in serum AST and ALT activities when compared with DMH non-treated group. Pretreatment with vitamin С showed significant decreasing in liver marker enzymes ALT and AST. Vitamin C was able to weaken hepatic damage induced by some chemical agents, especially in animals. Vitamin C normalized levels of alanine aminotransferase, aspartate aminotransferase and alkaline phosphatase. These may be ascribe mainly to the ameliorative effect of vitamin C against the oxidative stress induced by malathion as vitamin C has antioxidant activity (Abu-El-Zahab et al., 2016). The mechanism by which vitamin C decrease the hepatotoxicity is by decreasing lipid peroxidation and altering antioxidant defense system or by denoting electrons to free radicals and overcome their reactivity (El-Gendy et al., 2010; Ahmad and Al-Jawary, 2012).

DMH exhibited significant increase in serum urea and creatinine in DMH nontreated group(Table 2). The urea cycle was at higher levels after hydrazine treatment when compared with control group including citrulline and ornithine in urine or plasma at 24 h post-dosing. Accordingly, the levels of associate metabolites, namely fumarate and urea, also increased. Biosynthesis of amino acids was up-regulated by hydrazine treatment, glutathione metabolism, and lysine metabolism, so the urea cycle might be expected to be up-regulated in order to ammonia remove excess derived from

elevated amino acids. In addition, the amino groups of amino acids that have been used as metabolic fuel are converted into urea through the urea cycle (Bando et al., 2011). Maleichydrazide caused significant increase in urea and creatinine levels in blood samples which had toxic effects and act as an inhibitor of the synthesis of nucleic acids and proteins and had carcinogenic effects in mice and rats (Yazar and Baydan, 2008). Raised creatinine concentration is an index of kidney dysfunction (Garba et al., 2007).

But administration of vitamin C in (Protection and Treated) groups revealed that, a significant decrease in serum Urea and Creatinine levels when compared with DMH group. These results non-treated are agreement with those reported by Waheed et al.,(2011)who demonstrated that the levels of urea and creatinine in serum of rats treated by Vit C were lower than that of positive control group. The improvement marked in the level of serum urea and creatinine in group treated by vit C due to soluble water antioxidant Vit C- The protective effect of vitamin C because reverse action on free radicals by its antioxidant nature. Vitamin C may be recommended as a supplementary therapy with certain anticancer. Vitamin C has Protective effect against chemically-induced damage in various rodent organs (Zaidi and Banu,2004 and Ajith et al.,2007).Vitamin C was found to be effectively protecting chemically-induced oxidative renal damage in animals . The protective effects may be partially mediated by preventing the renal antioxidant status (Naziroglu et al., 2004 and Abraham, 2005).

Administration of DMH induced colon cancer in rats exhibited significant increase in TNF-alpha colon tissues (Table2). The relative expression of TNF- α mRNA in colorectal cancer was significantly higher than that present in adjacent normal colorectal tissue (Al Obeed et al., 2014).Due to metabolism of DMH, the production of excess ROS ends in the activation of TNF- α by p65-NF-κB pathway. Enhanced level of TNF- α could damage function and transcription of the affected proteins and progression of epithelial cell transformation to invasive cancer in colonic mucosa through initiating the inflammation and progression of cancer (Anna et al., 2015 and Garza-Trevino et al., 2015). On the other hand administration of vitamin C(Protection and Treated) groups revealed that, a significant decrease in the levels of TNF- α when compared with DMH untreated group .The results are in agreement with (Mikirova etal., 2013) who reported that, TNF-alpha decreased significantly in the presence of Ascorbic acid (vitamin C, ascorbate) due to dehydroascorbic acid (DHA) inhibited cellular NF-kB production. Moreover, administration of vitamin C led to reduction of TNF-alpha induced endothelial cell apoptosis due to this effect was mediated by suppression of the mitochondria initiated apoptotic pathway (Toth et al., 2002).

Administration of DMH induced colon cancer in rats exhibited significant decrease inCaspase-9 gene expression in colon tissues (Table 2). These results are nearly similar to those reported by(Hussein et al., 2013) which revealed a significant decrease in the colon tissue caspase-9 gene activity and DNA fragmentation percent in DMH-induced colon cancer group. DMH is an alkylating agent which damages cellular DNA by forming adduct. Apoptosis is a tightly regulated state of programmed cell death (Goncuand Parlak, 2008) and caspases play a key role for initiation and execution of cell death (Ghavami et al., 2009). Due to DMH-induced colorectal rodent tumors exhibit k-ras mutations following essential activation of PI3K/Akt pathway (Camacho et al., 2010). PI3K activates the downstream target Akt to intermediate several biological effects (Vivanco and Sawyers, 2002) .After activation Akt inactivates several downstream targets including B cell lymphoma-2 (Bcl-2) family members, caspase-9 by blocking apoptosis (Bandres et al., 2004).

Administration of vitamin C to DMH in (Protection and Treated) groups showed significant increase in Caspase-9 gene expression in colon tissues. The results are in agreement with (Shinozaki et al., 2011) who recorded a significant increase in caspase-9 activity in human leukemia HL60 cells which treatment by ascorbic acid. Ascorbic acid caused induction of apoptosis activates caspase-3, caspase-8, and caspase-9.

Vitamin С protects DNA and mitochondrial proteins of the normal cell from the damage caused by ROS. This role of vitamin C in the prevention of cell damage by the scavenging of ROS reflected the first line of defense against cancer (Li et al., 2001). Vitamin C treatment at a concentration of 2 mM resulted in the induction of apoptosis by influx increasing calcium into the endoplasmic reticulum, and upregulation of the expression of the pro-apoptotic factor Bax after12 hours of the treatment (Kim et al., 2012). Similarly, when treated with vitamin C made inflection of p53, p21, Bcl-2 and Bax in adult T-cell leukemia cell lines resulted in the induction of cancer cell death by apoptosis in a dose dependent manner (Harakeh et al., 2007).

Administration of DMH induced colon cancer in rats exhibited significant increase in cytochrome P4502E1 colon tissues when compared normal control to (Table2).Similarly Gunasekaran et al.,(2014)observed that. DMH-induced activation of P450 enzymes in the rat colonic mucosa. DMH is a potent inducer of CYP 2E1 in rat liver tissue (Arikawa and Gallaher.

2008).Furthermore, CYP2E1 is one of the enzymes catalyzing the conversion of metabolites of DMH are, azoxymethane and methylazoxymethanol, which to DNA alkylating species capable of causing initiation of colon cancer (Sohn et al., 2001). DMH produced free radicals might be due to P- 450-dependent enzymes which increase oxidative stress by the formation of H₂O₂ and o_2^* (Farber and Gerson, 1984).On the other side, administration of vitamin C to DMH in (Protection and Treated) groups C caused significant decrease in cytochrome P4502E1 in colon tissues when compared with DMH un treated group. Due to vitamin C playsan important role in collecting reactive oxygen species, acting as an antioxidant for maintaining the intracellular redox balance and minimizing the oxidative damage caused by these free radicals so vitamin C can neutralize reactive oxygen species, derived from the imbalance between antioxidant defenses and oxidative stress caused by diseases such as cancer or its treatment (Rahal et al., 2014). Control negative group showed normal histological feature of colon like finding of Venkatachalam et al., (2012). In positive control group, administration of DMH causes coloncancer with rapid cellular proliferation (Habib et al., 2016).Colon of this group showed elongated to oval hyperchromatic nuclei of the epithelium and with destruction of basement glands membrane that was similar toOjep and Seng (2010)and Venkatachalam et al.. (2012).Destruction of the lining epithelium with leukocytic infilteration were similar to finding of Hussein et al. (2013).

5. CONCLUSION

The findings of the present study showed that administration vitamin C provided an effective protection against colon cancer induced by DMH in rats, since vitamin C were able to ameliorate serum biochemical

parameters. Also, vitamin C treated increase apoptotic marker caspase-9-gene the expression .The obtained results suggest the potential effective of vitamin C as an addition chemopreventive agent in treatment of colon cancer. So. we recommended that. supplementation of diet rich in the natural ascorbic acid is very important for protection of different body organs from cancer. In addition, we strongly support the use of ascorbic acid as pure active ingredients in pharmacological industry for production of new drugs used as therapeutics for cancer treatment especially colon cancer.

6. REFERENCES

- Abd el-Monem, M.; Baker, A.A.;Awad, I.M.;
 Mohamed, E.M. and Moharib, S.A. 2013. Anticarcinogenic effect of Raphanus sativus on 1, 2 Dimethyl hydrazine (DMH) induced colon cancer in rats. The Egyptian J. of Hospital Medicine; 51:473–486.
- Abraham, P. 2005.Vitamin C may be beneficial in the prevention of paracetamol-induced renal damage. Clinical and Experimental Nephrology; 9: 24-30.
- Abu-El-Zahab, H.S.H.; Hamza, R.Z. and Al-Ahmed, J.A. 2016. Ameliorative effect of vitamin C and curcumin on malathion induced hepatorenal toxicity in male mice. J. Chem. Pharm. Res; 8(3):990-999.
- Ahmad, M.A. and Al-Jawary, A.H. 2012.Effect of Vitamin C on the Hepatotoxicity induced by Displatin in Rats.Raf. J. Sci; 23(2):23-33
- Ahmed, M. B. ; Hasona, N. A. and Selemain, H. A. 2008. Protective Effects of Extract from Dates (Phoenix Dactylifera L.) and Ascorbic Acid on Thioacetamide-Induced

Hepatotoxicity in Rats. Iranian Journal of Pharmaceutical Research; 7 (3): 193-201.

- Ajith, T.A.; Usha, S. and Nivitha, V. 2007. Ascorbic acid and α-Tocopherol protect renal damage. Clinical and Experimental Nephrology; 9: 24-30.
- Al Obeed, O.A. ; Alkhayal, K.A.; Al Sheikh, A.;Zubaidi, A.M.; Mohammed, M.A.V.; Boushey, R.; Mckerrow, J.H. and Abdulla, M.H. 2014. Increased Expression of Tumor Necrosis Factor- α Is Associated With Advanced Colorectal Cancer Stages. World J Gastroenterol; 20(48): 18390-18396.
- Aly, N.; El-Gendy, K.; Mahmoud, F. and El-Sebae, A.K. 2010. Protective effect of vitamin C against chlorpyrifos oxidative stress in male mice. Pesticide Biochem. Physiol.; 97: 7-12.
- American Cancer Society, 2017.Colorectal Cancer Facts & Figure 2017-2019.Atlanta.
- Anna, S.;Valeria, D.P.; Giuliana, C.; Pasquale, C.; Rossella, D.M.; Luigi, A. and Luigi, M.P. 2015. HGF/c-MET axis in tumor microenvironment and metastasis formation. Biomed; 3(1): 71–88.
- Aranganathan, S. and Nalini, N. (2009): Efficacy of the potential chemopreventive agent, hesperetin (citrus flavanone), on-1,2dimethylhydrazine induced colon carcinogenesis. Food ChemToxicol; 47(10): 2594-2600.
- Arikawa, A.Y. and Gallaher, D.D. 2008. Cruciferous Vegetables Reduce Morphological Markers of Colon Cancer Risk in Dimethylhydrazine-

Treated Rats. J. Nutr; 138(3): 526–532.

- Bancroft, J.D. and Stevens, A. 1996. Theory and Practice of histological techniques, 4th Edn. Churchill Livingstone, London.
- Bandres, E.; Catalan, V.; Sola, I.; Honorato,
 B.; Cubedo, E.; Cordeu, L.; Andion,
 E.; Escalada, A.; Zarate, R.; Salgado,
 E.; Zabalegui, N.; García, F. and
 Garcia-Foncillas, J. 2004.
 Dysregulation of apoptosis is a major
 mechanism in the lymph node
 involvementin colorectal carcinoma.
 Oncol. Rep; 12(2): 287–292.
- Bando,K.; Kunimatsu, T.; Sakai, J.; Kimura, J.; Funabashi, H. ; Seki, T.; Bambaa, T. and Fukusak, E. 2011. GC-MSbased metabolomics revealsmechanism of action for hydrazine inducedhepatotoxicity in rats.J ApplToxicol; 31(6) 524–535.
- Begent, R. and Rustin, G.J.S. 1989. Tumor markers :fromcarcinoembryonic antigen to products of hybridoma technology ,Cancer Surv; 8(1):107-121.
- Benson, A.B. 2007. 3rd. Epidemiology, disease progression, and economic burden of colorectal cancer. J. Manag Care Pharm;13(6 Suppl C): S5–18.
- Camacho, R.R.; Gonzalez-Jasso, E.; Ferriz-Martinez, R.; Villalon- Corona, B.; Loarca-Pina, G.F.; Salgado, L.M. and Ramos- Gomez, M., 2010. Dietary supplementation of lutein reduces colon carcinogenesis in DMH-treated rats by modulating Kras, PKB, and β- catenin Proteins. Nutr. Cancer; 63(1): 39–45.

- Chang, A.C.; Leigh, R.; Warrena, S.;Barretoa,
 G. and Williams, R. 2012. Differing
 Serum CEA in Primary and
 Recurrent Rectal Cancer A
 Reflection of Histology. World J
 Oncol; 3(2):59-63.
- Chen, Q.;Espey, M.G.;Sun, A.Y.; Lee, J.H.; Krishna ,M.C.; Shacter, E.;Choyke ,P.L.; Pooput, C.; Kirk, K.L.; Buettner, G.R. and Levine, M. 2007. Ascorbate in pharmacologic concentrations selectively generates ascorbate radical and hydrogen peroxide in extracellular fluid In vivo. ProcNatlAcadSciUSA ;104(21):8749-8754.
- Cho, D.; Hahm, E.; Kang, J.S.;Kim, Y.I.; Yang, Y.; Park, J.H.; Kim, D.; Kim, S.;Kim, Y.S.;Hur, D.; Park, H. and Pang, S. 2003. Vitamin C downregulates interleukin-18 production by increasing reactive oxygen intermediate and mitogenactivated protein kinase signalling in B16F10 murine melanoma cells. Melanoma Res;13(6): 549-54.
- Davis, C.D.and Milner, J.A. 2009.Gastrointestinal microflora, food components and colon cancer prevention. J. Nutr. Biochem; 20(10):743–752.
- Deruelle, F. and Baron, B. 2008.Vitamin C: is supplementation necessary for optimal health? J. Alternative Compl. Med;14(10):1291-1298.
- Du, J.; Cullen, J.J. and Buettner, G.R. 2012. Ascorbic acid: chemistry, biology and the treatment of cancer. BiochimBiophysActa ;1826(2): 443-457.

- El-Gendy, K.S.; Aly, N.M.; Mahmoud, F.H.; Kenawy, A. and El- Sebae, A.K. 2010. The role of vitamin C as antioxidant in protection of oxidative stress induced by imidacloprid Food. Chem. Toxic. 48(1): 215-221.
- Farber, J.L.and Gerson, R.T. 1984. Mechanism of cell injury of Hepatotoxic chemicals. Pharmacol Rev; 36(2):71–5.
- Fawcet, J.K. and Scott, J.E. 1960. Determination of serum UREA.Clin.path.13(156).
- Garba, S.H.; Adelaiye, A.B. andMshellia, L.Y.2007. Histopathological and biochemical changes in the rat's kidney following exposure to a pyrethroid based mosquito coil. J ApplSci Res; 34 (12):1788-93.
- Garza-Trevino, E.N.; Said-Fernandez, S.L. and Martinez- Rodriguez, H.G. 2015.Understanding the colon cancer stem cells and perspectives on treatment. Cancer Cell Inter; 15(2): 1–9.
- Ghavami, S.; Hashemi, M. and Ande, S.R. 2009. Apoptosis and cancer: mutations within caspase genes. J. Med. Genet; 46(8): 497–510.
- Goncu, E.and Parlak, O. 2008. Some auophagic and apoptotic features of programmed cell death in the anterior silk glands of the silkworm, Bombyxmori. Autophagy; 4(8): 1069–1072.
- Gonzalez, M.J. 1992. Lipid peroxidation and tumor growth: an inverse relationship. Med Hypotheses; 38:106-10.

- Gunasekaran, S.; Venkatachalam , K.; Jeyavel, K. and Namasivayam, N. 2014. Protective effect of pmethoxycinnamic acid, an active phenolic acid against 1.2dimethylhydrazine-induced colon carcinogenesis: modulating biotransforming bacterial enzymes xenobiotic metabolizing and Mol Cell Biochem ; enzymes. 394:187-198.
- Habib, T.N.; Altonsy, M.O.; Abd El-Raheem,
 S.A. and Bakeer, Y.R.2016. Diallyl disulfide protects against rectal cancer in vivomodel of male rabbits:
 II-Analysis of histological and cytogenetic variations. J. Cancer Res.
 Exp. Oncol. 8(1): 1-14.
- Harakeh, S.; Diab-Assaf,M.;Khalife, J.C.; Abu-el-Ardat, K.A.;Baydoun, E.;Niedzwiecki, A.; El-Sabban, M.E. and Rath, M. 2007.Ascorbic acid induces apoptosis in adult T-cell leukemia.Anticancer Res.;27(1A):289-298.
- Hussein, S.A.; Abdel-Aal, S.A. ; and Mady, H.A. 2013.Chemopreventive Effect of Curcumin on Oxidative Stress, Antioxidant Status, DNA Fragmentation and Caspase-9 Gene Expression in 1,2 dimethylhydrzineinduced colon cancer in Rats . BVMJ ; 25(2):125 - 138.
- IFCC, 1986.Approved Recommendation (1985) on IFCC Methods for the Measurement of Catalytic Concentration of Enzymes.
 IFCC1986/1: Enzymes, III. IFCC Method for alanine aminotransferase.
 J. Clin. Chem. Clin. Biochem; 24:481-495.

- Kim, H. N. ; Lee, M. Y. ; Park, J. H. ; Park, D. I. ; Sohn, C. I. ; Choi, K.and Jung, Y.S. 2017. Serum CEA and CA 19-9 Levels are Associated with the Presence and Severity of Colorectal Neoplasia. Yonsei Med J; 58(5):918-924.
- Kim, J.E.; Kang, J.S. and Lee, W.J. (2012):
 Vitamin C Induces Apoptosis in Human Colon Cancer Cell Line, HCT-8 Via the Modulation of Calcium Influx in Endoplasmic Reticulum and the Dissociation of Bad from 14-3-3β. Immune Netw; 12(5):189-195.
- Livak, K.J. and Schmittgen, T.D. 2001.Analysis of Relative Gene Expression Data Using Real Time Quantitative PCR and the 22DDCT Method. Methods; 25(4):402–408.
- Li, X.; Cobb, C.E.; Hill, K.E.; Burk, R.F. and May, J.M. 2001.Mitochondrial uptake and recycling of ascorbic acid. Arch BiochemBiophys; 387(1): 143-153.
- Mikirova, N.; Casciari, J.; Riordan, N.and Hunninghake, R. 2013. Clinical experience with intravenous administration of ascorbic acid: achievable levels in blood for different states of inflammation and disease in cancer patients. J Transl Me; 11(1):191.
- Mikirova, N.; Casciari, J.; Rogers, A. and Taylor, P. 2012.Effect of high-dose intravenous vitamin C on inflammation in cancer patients.J. Transl. Med; 189:1-10.
- Minamide, M.; Hosoi, I. and Yanagi, S. 2000.CA19.9-producing testicular

tumor: a case report, Hinyokika Kiyo, 46(1):45-47.

- Moharib, S. A. 2016.Anticancer and antioxidant effects of fructooligosaccharide (FOS) on chemically induced colon cancer in rats. Ejpau; 19(1):10.
- Murray ,R. L. Creatinine. KaplanAetal .Clinchem. 1984. The C.V. Mosby Co. StLouis .Toronto.Princeton.;1261-1266 and 418.
- Naziroglu, M.;Kuraoglu, A. and Aksoy,A. 2004. Selenium and high dose vitamin E administration protects cisplatin-induced oxidative damage to renal and lens tissue in rat. Toxicology; 195(2-3): 221-230.
- Ojep, D.N.A. andSeng, P.K. 2010. Histomorphology of aberrant crypt foci in colorectal carcinoma.Malaysian J Pathol; 32(2) : 111 – 116.
- Rahal, A.; Kumar, A.; Singh, V.; Yadav, B.; Tiwari, R.; Chakraborty, S. and Dhama, K. 2014.Oxidative stress, prooxidants, and antioxidants: the interplay. Biomed Res Int.; 1-19.
- Rowlatt. A.; Hernandez-Sanchez, G.: Sanabria, M.C.; Serrano-Lopez, M.; Rawlik, K.; Hernandez-Illan, E.; Alenda, C.; Castillejo, A.; Soto, J.L.; Haley, C.S. and Tenesa, A. 2016. The heritability and patterns of DNA methylation in normal human colorectum. Mol. Hum. Genet;25(12):2600-2611.
- Salehi, R.; Atapour, N.;Vatandoust, N.;Farahani, N.; Ahangari, F. and Salehi, A.R. 2015.Methylation pattern of ALX4 gene promoter as a

potential biomarker for blood-based early detection of colorectal cancer. Adv. Biomed. Res; 4:252.

- Sell, S. 1990.Cancer markers of the 1990s.Comparison of the new generation of markers defined by monoclonal antibodies and oncogene probes to prototypic markers .Clin Lab Med;10(1):1-37.
- Shinozakii, K.; Hosokawa, Y.; Hazawa, M.; Kashiwakura, I.; Okumura, K.: Kaku, T. and Nakayama, E. 2011.Ascorbic Acid Enhances Radiation-induced Apoptosis in anHL60 Human Leukemia Cell Line. J. Radiat. Res; 52: 229-237.
- Sohn, O.S.; Fiala, E.S.; Requeijo, S.P.;Weisburger, J.H. and Gonzalez, F.J. 2001. Differential effects of CYP2E1 status on the metabolic activation of the colon carcinogens azoxymethane and methylazoxymethanol. Cancer Res; 61(23): 8435-8440.
- Sun, Y.; Oberley, L.W.; Oberley, T.D.; Elwell, J.H. and Sierra-Rivera, E.1993.Lowered antioxidant enzymes in spontaneously transformed embryonic mouse liver cells in culture. Carcinogenesis; 14:1457-63.
- Toth, M.; Kukor, Z. and Valent, S. 2002. Chemical stabilization of tetrahydrobiopterin by L-ascorbic acid: contribution to placental endothelial nitric oxide synthase activity. MolHum Reprod ; 8:271-280.
- Umesalma, S. and Sudhandiran, G. 2010. Differential inhibitory effects of the

polyphenol ellagic acid on inflammatory mediators NF- κ B, iNOS, COX-2, TNF- α , and IL-6 in 1,2 dimethyl hydrazineinduced rat colon carcinogenesis. Basic ClinPharmacol Toxicol; 107(2):650-5.

- Venkatachalam, K.; Gunasekaran, S.; Jesudoss, V.A.S.; Namasivayam N. 2012. The effect of rosmarinic acid on 1,2-dimethylhydrazine induced colon carcinogenesis. ExpToxicolPathol;65(4):409-418.
- Vivanco, I. and Sawyers, C.L. 2002.The phosphatidylinositol 3-kinaseAKT pathway in human cancer. NatRevCancer; 2(7): 489–501.
- Waheed , R. M. ;Bakery, H.H.; El-Shawarby, R.M. and Abou Salem, M.E. 2011. Toxicity of LambadaCyhalothrine on ErythrogramLiver and Kidney with Molorated by Vitamine C. BVMJ; 22(2): 238-248.
- Wang, J.G.; Wang, D.F.; Lv, B.J. and Si, J.M. 2004. A novel mouse model for colitis-associated colon carcinogenesis induced by1,2dimethylhydrazine and dextran sulfate sodium. WJG; 10(20): 2958-2962.
- Yazar, S.andBaydan, E. 2008. The subchronic toxic effects of plant growth promoters in mice. Ankara Üniv Vet FakDerg; 55:17-21.
- Zaidi, S.M. and Banu, N. 2004. Antioxidant potential vitamin A, E and C in modulating oxidative stress in rat brain.ClinChimActa; 340(1-2):229-33.