

EFFECT OF KHAT ON INTRAUTERINE FETAL GROWTH AND ON THE DEVELOPMENT OF THE FETAL SKELETON IN ALBINO RATS

Naglaa Aly Ibrahim

Department of Anatomy, Faculty of Medicine, Cairo University

INTRODUCTION

Khat (*Catha Edulis*) is a plant that grows primarily in Ethiopia, Kenya and Yemen (Zein, 1983). The alkaloid cathinone, a phenylalkylamine namely (-)-alpha-aminopropiophenone, is regarded as the main active component of khat (Szendrei, 1980; Kalix, 1991). This substance is metabolized in the body to nor-ephedrine and nor-pseudo-ephedrine which are readily excreted in urine (Wilder et al., 1994). Moreover, nor-pseudo-ephedrine was detected in mother's milk and in the urine of suckling infants of Khat-chewing lactating women (Kristianson et al., 1987).

Cathinone produces amphetamine-like stimulation of the central nervous system in man, thus it induces a state of euphoria, increased intellectual efficiency, alertness and subjective well being (Kalix, 1988; Nencini and Ahmed, 1989; Brenneisen et al., 1990; Kalix, 1990 & 1992; Wilder et al., 1994). A large number of people in East Africa and Southern Arabia are used to chew the khat leaves because of its pleasurable and stimulating effects. Due to its habit-forming property, khat has been classified as a "Substance of Abuse" by the World Health Organization (Al-Meshal et al., 1991). Moreover, Kalix (1991) added that a derivative of cathinone (d-nor-pseudo-ephedrine) was commonly used in clinical practice as anti-depressant and as an appetite suppressant - as it has the same well known anorexi-genic effect of amphetamine.

Cathinone was found to have the same mechanism of action of amphetamine (Schechter, 1990). It is thought to be a dopaminergic drug either through the release of physiological catecholamine from presynaptic storage sites (Brenneisen et al.,

1990; Kalix, 1991) or through the inhibition of mono-amine oxidase (Calcagnetti and Schechter, 1992).

A large number of medical problems have been reported in Khat chewers (Mekasha, 1983; Soufi et al., 1991; Kassie et al., 2001). The toxicological potential of Khat on various organs was further confirmed by many studies on experimental animals treated with Khat extract (Saleh et al., 1988; Islam et al., 1990; Hanaa et al., 1994; Zaghoul and Nada, 1994). Only few reports dealt with its effect on the growth of the offspring of Khat chewing mothers (Abdul Ghani et al., 1987; Jansson et al., 1988; Eriksson et al., 1991; Gamal, 1996). Its possible teratogenic effect, especially on the skeletal system, attracted little attention in the previous studies (Islam et al., 1994).

The present study was undertaken to investigate the effect of khat administration to pregnant rats on the viability and growth of the fetuses with a special focus on its possible teratogenic effect on the fetal skeleton.

MATERIALS AND METHODS

The Khat extract was obtained by treatment of the chewable khat leaves with sodium carbonate then extracted by ethanol according to the method of Klein (1979). The solvent was completely evaporated at low pressure and an aqueous suspension of the dried extract was used in this study. The extract of 100 gm of chewable material was prepared in 100 ml of aqueous suspension (each ml of the suspension contained the extract of 1 gm of Khat leaves). The procedure of extraction was performed in the Pest Control Research Institute, Ministry of Agriculture.

Twenty-four adult virgin female albino rats weighing 200 - 300 gm were housed in wire cages under controlled environmental conditions. One adult male rat was introduced into a cage with two females and remained there overnight. Vaginal smears were taken in the next morning. Pregnancy was determined by the presence of sperms in the smear, this day was considered to be the first day of gestation. The pregnant rats were divided into four groups (one control and three experimental), each of six rats. Each rat of the control group was injected intraperitoneally with saline daily. Each rat of the three experimental groups was injected intraperitoneally with daily doses of the Khat extract starting from the first day of pregnancy with one day rest every five days till the 19th day of pregnancy. Each dose consisted of 0.2 ml for the rats of the first group, 0.4 ml for the rats of the second group and 0.8 ml for the rats of the third group containing the extract of 0.2, 0.4 and 0.8 gm of Khat

leaves respectively. According to **Paget and Barnes (1964)** interspecies conversion scheme, these doses correspond to the chewing of 12, 24 and 50 gm of Khat leaves by an adult 70 kg man. This dose is within the range of the dose usually consumed by chronic Khat chewers mentioned by **Kassie et al. (2001)**. On the 20th day of gestation, all the pregnant rats were killed by an overdose of ether to prevent the mothers from devouring any malformed offspring.

The abdominal wall of each mother was opened and the full extent of both uterine horns was exposed. The fetal positions within the uterine horns as well as the number of the live and dead fetuses, detected by movements of the living fetuses following a gentle pressure, were recorded. A careful count was made for the metrial glands, which are yellowish nodules found along the mesometrial margin of the uterine horns, as they mark the implantation sites. Thus, the metrial glands unoccupied by living or recently dead fetuses represented the number of prior resorptions (**Wilson, 1965**). The total embryoletality (including the number of embryonic resorptions and the number of fetal deaths) as well as the proportion (percentage) of embryoletality to total number of implantations were calculated for each group as follows :

Total embryoletality = Number of embryonic resorptions + Number of fetal deaths

Total embryoletality % = (Total embryoletality / total number of implantations) X 100

The litter size-defined as the mean number of living fetuses per dam- was also calculated for each group as follows :

Litter size = Total number of living fetuses in each group / number of pregnant rats in the same group.

These parameters were used to estimate the viability of the embryos of rats treated with Khat extract.

Then, the uterine horns were excised along the antimesometrial border to reveal the fetuses which were gently removed from the uterus. Fetal weight and crown-rump length were measured in all living fetuses and the mean values and standard deviations in each group were calculated. About 1/3 of the fetuses were fixed in Bouin's solution. These fetuses will be used in a parallel study. About 2/3 of the fetuses were fixed in 95% ethyl alcohol, then cleared in a solution of 1% KOH till the bones became clearly visible through the surrounding tissues. Then, they were transferred to a fresh solution of 1% KOH to which alizarin red stain was added (**Dawson, 1926**) then they were successively transferred to 30%, 50% and 70%

glycerin solutions and stored in pure glycerin. Thorough examination of the skeletal system was done under a dissecting microscope to evaluate the pattern of ossification of the different bones and to detect any anatomical abnormalities.

Examination included the bones of the axial skeleton (the sternum, ribs, centra of cervical, thoracic, lumbar, sacral and caudal vertebrae and the skull bones) as well as the bones of the appendicular skeleton (the clavicle, scapula, humerus, radius, ulna and metacarpals in the forelimb and the coxal bone, femur, tibia, fibula and metatarsals in the hind limb). Ossification was scored as being either complete, incomplete or absent. Incomplete ossification could be identified when the center was either small or faintly stained (Kimmel et al., 1982).

For statistical analysis, the centers of ossification (either complete or incomplete) of the sternum, the vertebral centra, the carpus and the tarsus of all fetuses of each group were counted. Also, the total number of only complete ossific centers in each group was recorded and expressed as percentage from the total number of centers. Mean and standard deviation values for the number of complete ossific centers - being an index for proper ossification - were calculated.

$$\text{Number of complete ossific centers \%} = \left(\frac{\text{Total number of complete ossific centers}}{\text{total number of ossific centers}} \right) \times 100$$

$$\text{Mean complete ossific centers} = \frac{\text{total number of complete ossific centers in each group}}{\text{Number of fetuses in each group}}$$

Data concerning embryonic viability (embryo lethality and litter size), fetal growth (fetal weight and crown-rump length) and ossification of each of the sternum, vertebral centra, carpus and metacarpus were tabulated and subjected to one way analysis of variance (ANOVA) test. When the ANOVA test was significant, Duncan's multiple range test was performed to show the statistical significance among different groups (F-ratio). Chi square test was used to compare the observed proportions. The Statistical Package for the Social Sciences (SPSS) version 7.5 was used in data analysis.

RESULTS

Embryonic viability :

The rates of both embryonic resorption and fetal mortality were increased parallel with the increase in the dose of the injected khat extract (Table 1). The total embryo lethality in the control group was four embryos (6.06%), while in

the experimental groups, it was six embryos (9.68%) in the second group, 13 embryos (20%) in the third group and 21 embryos (33.87%) in the fourth group. As a result, the litter size - defined as the average number of live fetuses per dam - was statistically significantly decreased in the third group and very highly significantly decreased in the fourth group as compared to the control group.

Fetal growth :

Fetal growth was evaluated in the present study by measuring the fetal weight and crown-rump length. The data are shown in table (2). It was observed that these parameters were steadily reduced in all treated groups in a dose-dependent manner. The reduction in the mean fetal weight was statistically very highly significant in both the third and fourth groups while the decrease in the mean crown-rump length was significant in the second group, highly significant in the third group and very highly significant in the fourth group. Figure (1) shows the relative decrease in fetal size in different experimental groups.

Evaluation of the skeleton :

1. Sternum :

The total number of sternal ossific centers (either complete or incomplete) that were detected in the 20 - day rat fetuses in each of the different groups is shown in (Table 3). (Fig. 2) shows patterns of ossification of the sternum in fetuses of different groups. (Table 3) also shows the total number of complete ossific centers in each group. Sternal ossific centers were reported as incomplete when they were faintly stained, small or bipartite (Fig. 2 - b). There was a statistically highly significant reduction in the total number of complete ossific centers of the sterna of the fetuses of the second group, while this reduction was very highly significant in the third and fourth groups as compared to the control group. On the other hand, the number of fetuses in each group having no or one sternal ossific center - as shown in table (3) - was recorded (Figs. 2 - d, 2 - e, 2 - f). This type of abnormality was observed in 19.45% of the fetuses of the third group and its incidence was very high in the fetuses of the fourth group (100%).

2. Ribs :

Thirteen pairs of ribs were completely ossified in all fetuses of the control and second groups (Fig. 3 - a). Missed ribs were noticed in three (8.33%) of the fetuses of the third group and in five (17.86%) of the fetuses of the fourth group (Fig. 3 - b).

Ribs arranged into groups separated from each other (Fig. 3 - c) was observed in one fetus (3.57%) of the fourth group while in another fetus (3.57%) of this group all ribs were short (incompletely ossified) (Fig. 3 - d).

3. Vertebral column :

The total number of ossific centers and the number of complete ossific centers of the centra of the vertebrae in the different regions of the vertebral column are summarized in (Table 4). In the cervical region, ossification of the vertebral centra was not developed in any of the fetuses examined (not included in table 4). Incomplete ossification was reported when the center was small, faintly stained or bipartite. Ossification of the vertebral arches was not included in this study.

Statistical analysis of the data in table (4) revealed that Khat administration to pregnant dams resulted in significant retardation in the development of ossific centers in all regions of the vertebral column as manifested by the reduction of the total number of complete ossific centers. With the highest dose (group four) retardation was statistically very highly significant in all regions. The caudal, sacral and upper thoracic regions were most sensitive to the effect of Khat as retardation of ossification in these regions was statistically significant even in the first group (receiving the lowest dose of Khat). (Fig. 3 - d) shows absent ossification of the centra of upper thoracic and bipartite centra of lower thoracic vertebrae in a fetus of the third group. (Figs. 4 - a, 4 - b) show the pattern of ossification in the lumbar, sacral and caudal vertebrae in control fetuses. (Figs. 4 - c, 4 - e) show absent caudal and sacral centra together with incomplete lumbar centra in two fetuses of the third and fourth groups respectively. Also, severe deformity of the vertebral column was observed in three fetuses (10.7%) of the fourth group (Figs. 3 - c, 3 - f).

4. Skull bones :

Nine bones of the skull were examined in each fetus (2 frontal, 2 parietal, 1 interparietal, 1 supraoccipital, 2 exoccipital, 1 mandible). The other skull bones were not included in this study. Complete ossification of all skull bones was observed in all groups except for the supraoccipital and the interparietal bones. The supraoccipital bone was the most sensitive bone to maternal Khat administration. Complete ossification of the supraoccipital bone was observed in all the fetuses of the control and the second groups and in 32 (88.88%) and 13 (46.42%) fetuses of the third and fourth groups respectively. The patterns of ossification of the supraoccipital bone (complete, delayed or absent) in different groups are shown in (Fig. 5). The

interparietal bone was less frequently affected as it showed delayed or absent ossification in only three fetuses (10.7%) of the fourth group (Figs. 5 - e, 5 - f).

5. Bones of the fore - and hind limbs :

The long bones of the fore and hind limbs (humerus, radius, ulna, femur, tibia and fibula) as well as the scapula and clavicle were completely ossified in all fetuses examined.

Centers of ossification of the coxal bone (iliac and ischial) were not affected in any of the fetuses of the control and second groups. The pubic center was not included in this study. The center of ossification of the ilium was incomplete (Fig. 4 - d) or absent (Figs. 4 - e, 4 - f) in two fetuses (5.55%) of the third group and in five fetuses (17.85%) of the fourth group. The center of ossification of the ischium was absent (Figs. 4 - c, 4 - d, 4 - e, 4 - f) in four fetuses (11.11%) of the third group and in eight fetuses (28.57%) of the fourth group.

As regards bones of the paws and feet, ossification centers at that stage of development were detected only in the middle three metacarpals of most of the fetuses of the control group (Figs. 6 - a, 6 - d). The total numbers of ossific centers as well as the percentage and mean of complete ossific centers of metacarpal and metatarsal bones in different groups are shown in (Tables 5 and 6) respectively. Highly significant decrease in these percentages was observed in groups receiving high doses of Khat extract as compared to the control group. Moreover, a consistent increase in the number of fetuses having no or one ossific centers in metacarpus and metatarsus - as shown in (Tables 5 and 6) - was observed in parallel with the increase in the dose of Khat administration. (Figs. 6 - b, 6 - c) show incomplete ossification of the metacarpal centers in a fetus of the fourth group and absence of these centers in another fetus of this group. (Figs. 6 - e, 6 - f) show absent metatarsal centers in two fetuses of the fourth group.

Table 1 : Effect of maternal Khat administration on embryonic viability.

Group	Number of pregnant rats	Total implantations	Embryonic resorptions	Fetal deaths	Embryolethality † Total	%	Living fetuses	Litter size †† (M ± SD)
I (control)	6	66	3	1	4	6.06	62	10.3 ± 1.67
II (0.2 gm)	6	62	4	2	6	9.68	56	9.3 ± 1.21
III (0.4 gm)	6	65	8	5	13	20	52	8.6 ± 1.34 *
IV (0.8 gm)	6	62	13	8	21	33.87	41	6.8 ± 1.08 ***
					++ Chi ² = 16.2 P < 0.001			+ F = 7.15 P < 0.01

- † Embryolethality = embryonic resorptions + fetal deaths
- †† Litter size = number of living fetuses / number of pregnant rats
- M = mean SD = standard deviation
- ANOVA test :
 - The asterisks indicate statistically significant different means (with respect to the control).
 - * : significant at $p < 0.05$ ** : highly significant at $p < 0.01$
 - *** : very highly significant at $p < 0.001$
- + : Duncan's multiple range test ; F - ratio indicates the overall significance among the means of different experimental groups.
- ++ : Chi square test indicates the overall significance among the proportions of different experimental groups.

Table 2 : Effect of maternal Khat administration on fetal growth.

Group	Fetal weight (gm) (M ± SD)	Crown-rump length (cm) (M ± SD)
I (control)	2.8 ± 0.21	3.1 ± 0.15
II (0.2 gm)	2.4 ± 0.13	2.9 ± 0.1 *
III (0.4 gm)	1.7 ± 0.46 ***	2.6 ± 0.16 **
IV (0.8 gm)	1.3 ± 0.57 ***	2.4 ± 0.2 ***
	+ F = 19.98 P < 0.001	+ F = 16.11 P < 0.001

- M = mean SD = standard deviation
- ANOVA test :
 - The asterisks indicate statistically significant different means (with respect to the control).
 - * : significant at $p < 0.05$ ** : highly significant at $p < 0.01$
 - *** : very highly significant at $p < 0.001$
- + : Duncan's multiple range test : F - ratio indicates the overall significance among the means of different experimental groups.

Table 3 : Effect of maternal Khat administration on sternal ossification of 20-day fetuses.

Group	No. of fetuses	Total no. of centers	No. of complete centers			No. of fetuses having 0-1 centers	
			Total	%	M ± SD	Total	%
I (control)	44	214	192	89.72	4.36 ± 1.38	0	0
II (0.2 gm)	38	140	101	72.14	2.65 ± 1.27 **	0	0
III (0.4 gm)	36	80	38	47.5	1.05 ± 0.11 ***	7	19.45
IV (0.8 gm)	28	5	0	0	0.0 ± 0.0 ***	28	100
					+ F = 124.9 P < 0.001		++ Chi ² = 60.2 P < 0.001

- M = mean SD = standard deviation
- ANOVA test :
 - The asterisks indicate statistically significant different means (with respect to the control).
 - * : significant at $p < 0.05$ ** : highly significant at $p < 0.01$
 - *** : very highly significant at $p < 0.001$
- + : Duncan's multiple range test ; F - ratio indicates the overall significance among the means of different experimental groups.
- ++ : Chi square test indicates the overall significance among the proportions of different experimental groups.

Table 4 : Effect of maternal Khat administration on ossification of vertebral centra of 20-day fetuses.

Group	No. of fetuses	Thoracic vertebrae (T ₁ - T ₁₃)			Lumbar vertebrae (L ₁ - L ₆)		
		Total no. of centers	No. of complete centers Total %	M ± SD	Total no. of centers	No. of complete centers Total %	M ± SD
I (control)	44	572	554 96.8	12.6 ± 1.4	264	252 95.5	5.7 ± 1.2
II (0.2 gm)	38	494	428 86.6	11.3 ± 1.1 *	228	190 83.3	5.0 ± 0.7
III (0.4 gm)	36	468	272 58.12	7.6 ± 1.1 ***	216	142 65.7	3.9 ± 0.6 **
IV (0.8 gm)	28	364	122 33.52	4.4 ± 0.82 ***	168	81 48.2	2.9 ± 0.5 ***
				+ F = 138.5 P < 0.001			+ F = 117.6 P < 0.001
Group	No. of fetuses	Sacral vertebrae (S ₁ - S ₄)			Caudal vertebrae (Ca ₁ - Ca ₃)		
		Total no. of centers	No. of complete centers Total %	M ± SD	Total no. of centers	No. of complete centers Total %	M ± SD
I (control)	44	176	166 94.3	3.8 ± 0.9	132	121 91.7	2.8 ± 0.7
II (0.2 gm)	38	152	108 71.1	2.8 ± 0.5 *	114	71 62.2	1.9 ± 0.6 **
III (0.4 gm)	36	144	63 43.6	1.7 ± 0.4 ***	108	23 21.3	0.6 ± 0.09 ***
IV (0.8 gm)	28	112	23 20.5	0.8 ± 0.1 ***	84	2 2.3	0.07 ± 0.01 ***
				+ F = 154.2 P < 0.001			+ F = 164.3 P < 0.001

- M = mean SD = standard deviation
- ANOVA test :
 - The asterisks indicate statistically significant different means (with respect to the control).
 - * : significant at p < 0.05 ** : highly significant at p < 0.01
 - *** : very highly significant at p < 0.001
- + : Duncan's multiple range test : F - ratio indicates the overall significance among the means of different experimental groups.

Table 5 : Effect of maternal Khat administration on ossification of metacarpal bones of 20-day fetuses.

Group	No. of fetuses	Total no. of centers	No. of complete centers			No. of fetuses having 0-1 centers	
			Total	%	M ± SD	Total	%
I (control)	44	124	93	75	2.11 ± 0.44	0	0
II (0.2 gm)	38	91	47	51.6	1.23 ± 0.32 *	3	7.89
III (0.4 gm)	36	55	33	60	0.91 ± 0.24 ***	19	52.77
IV (0.8 gm)	28	30	14	46.6	0.5 ± 0.03 ***	20	71.43
					+ F = 114.7 P < 0.001		++ Chi ² = 31.33 P < 0.001

- M = mean SD = standard deviation
- ANOVA test :
 - The asterisks indicate statistically significant different means (with respect to the control).
 - * : significant at $p < 0.05$ ** : highly significant at $p < 0.01$
 - *** : very highly significant at $p < 0.001$
- + : Duncan's multiple range test : F - ratio indicates the overall significance among the means of different experimental groups.
- ++ : Chi square test indicates the overall significance among the proportions of different experimental groups.
- N.B. : The results represent one side only as both sides were identical.

Table 6 : Effect of maternal Khat administration on ossification of metatarsal bones of 20-day fetuses.

Group	No. of fetuses	Total no. of centers	No. of complete centers			No. of fetuses having 0-1 centers	
			Total	%	M ± SD	Total	%
I (control)	44	127	100	78.7	2.3 ± 0.7	0	0
II (0.2 gm)	38	96	59	61.41	1.55 ± 0.45 *	1	2.63
III (0.4 gm)	36	63	37	58.37	1.02 ± 0.14 **	13	36.11
IV (0.8 gm)	28	40	22	55	0.78 ± 0.09 ***	12	78.57
					+ F = 154.2 P < 0.001	++ Chi ² = 22.31 P < 0.001	

- M = mean SD = standard deviation
- ANOVA test :
 - The asterisks indicate statistically significant different means (with respect to the control).
 - * : significant at $p < 0.05$ ** : highly significant at $p < 0.01$
 - *** : very highly significant at $p < 0.001$
- + : Duncan's multiple range test : F - ratio indicates the overall significance among the means of different experimental groups.
- ++ : Chi square test indicates the overall significance among the proportions of different experimental groups.
- N.B. : The results represent one side only as both sides were identical.

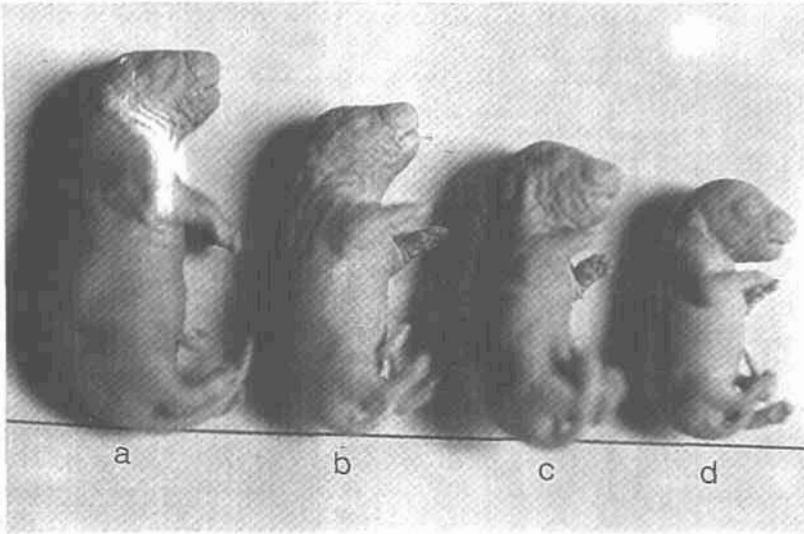

Fig. (1) : Lateral view of four fetuses (fixed in Bouin's solution) showing the difference in size between fetuses of the control (a), second (b), third (c) and fourth (d) groups.

(x.1.75)

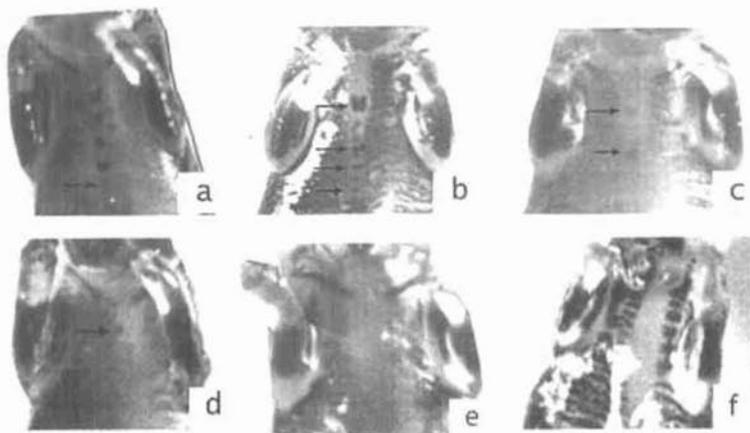

Fig. (2) : Ventral views of the thoracic regions of fetuses of different groups showing sternal ossification (Alizarin red) :

(a) Fetus of the control group with four complete centers and one incomplete center (arrow).

(b) Fetus of the 2nd group (receiving the extract of 0.2 gm of Khat leaves) with 4 bipartite ossific centers (arrows).

(c) Fetus of the 3rd group (receiving the extract of 0.4 gm of Khat leaves) with 2 incomplete centers (arrows).

(d) Fetus of the 4th group (receiving the extract of 0.8 gm of Khat leaves) with one incomplete center (arrow).

(e, f) Fetus of the 4th group (receiving the extract of 0.8 gm of Khat leaves) with absence of all sternal ossific centers.

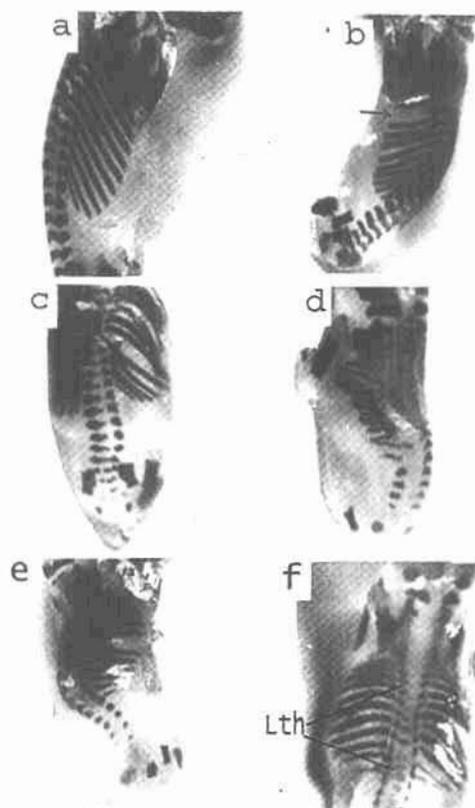

Fig. (3) : Lateral and dorsal views of the middle regions of fetuses of different groups showing ossification of the ribs and thoracic vertebrae (Alizarin red) :

- (a) Fetus of the control group showing ribs of the right side.
- (b) Fetus of the 3rd group (receiving the extract of 0.4 gm of Khat leaves) with missing left 4th rib (arrow).
- (c) Fetus of the 4th group (receiving the extract of 0.8 gm of Khat leaves) with ribs arranged into groups separated from each other.
- (d) Fetus of the 4th group (receiving the extract of 0.8 gm of Khat leaves) with incomplete ossification of all ribs and severe deformity of the vertebral column. Note the absence of ossification of the centra of all vertebrae.
- (e) Fetus of the 4th group (receiving the extract of 0.8 gm of Khat leaves) with severe deformity of the vertebral column. Note the absence of caudal, sacral and lumbar centra.
- (f) Fetus of the 3rd group (receiving the extract of 0.4 gm of Khat leaves) with absent upper thoracic and bipartite lower thoracic centra (Lth).

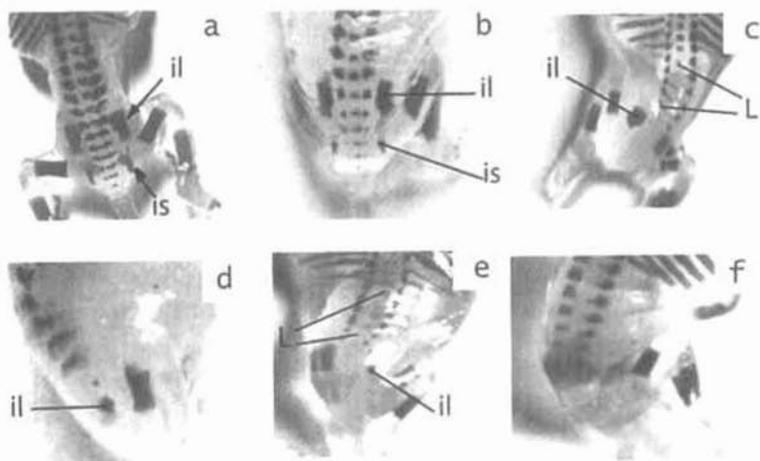

Fig. (4) : Dorsal and lateral views of the caudal regions of fetuses of different groups showing the ossification of the centra of the lower vertebrae and coxal bone (Alizarin red) :

(a, b) Fetuses of the control group. Centers of the ilium (il) and ischium (is) are observed. Note the centers of the centra of the lumbar, sacral and caudal vertebrae.

(c) Fetus of the 3rd group (receiving the extract of 0.4 gm of Khat leaves) with absent caudal and sacral centra and incomplete lumbar centra (L). The iliac center (il) is complete while the ischial center is absent.

(d) Fetus of the 3rd group (receiving the extract of 0.4 gm of Khat leaves) with incomplete iliac center (il) and absent ischial center.

(e) Fetus of the 4th group (receiving the extract of 0.8 gm of Khat leaves) with incomplete iliac center (il) and absent ischial center. Absence of caudal and sacral centra together with incomplete ossification of the lumbar centra (L) is also observed.

(f) Fetus of the 4th group (receiving the extract of 0.8 gm of Khat leaves) with absence of both iliac and ischial centers.

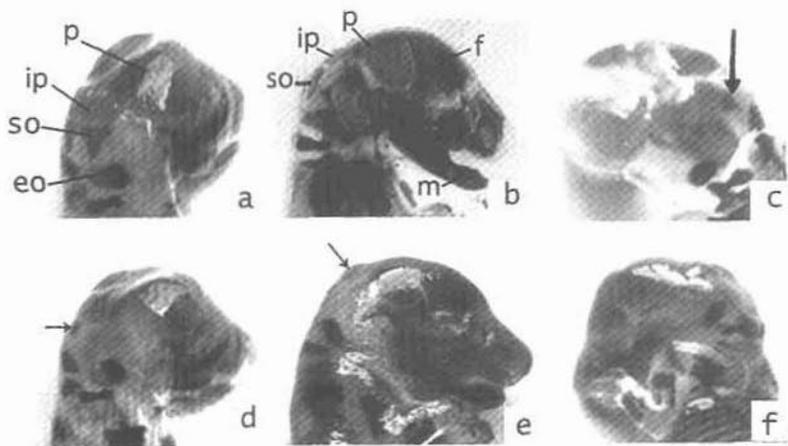

Fig. (5) : Dorsal and lateral views of the cephalic regions of fetuses of different groups showing ossification of some skull bones (Alizarin red) :

(a) Fetus of the control group showing ossification of parietal (p), interparietal (ip), supraoccipital (so) and exoccipital (eo) bones.

(b) Fetus of the control group showing ossification of mandible (m), frontal (f), parietal (p), interparietal (ip), supraoccipital (so) bones.

(c, d) Fetuses of the 3rd and 4th groups (receiving the extract of 0.4 and 0.8gm of Khat leaves respectively) with incomplete ossification of the supraoccipital bone (arrow).

(e) Fetus of the 4th group (receiving the extract of 0.8 gm of Khat leaves) with absent ossification of the supraoccipital bone and incomplete ossification of the interparietal bone (arrow).

(f) Fetus of the 4th group (receiving the extract of 0.8 gm of Khat leaves) with absent ossification of both the supraoccipital and interparietal bones.

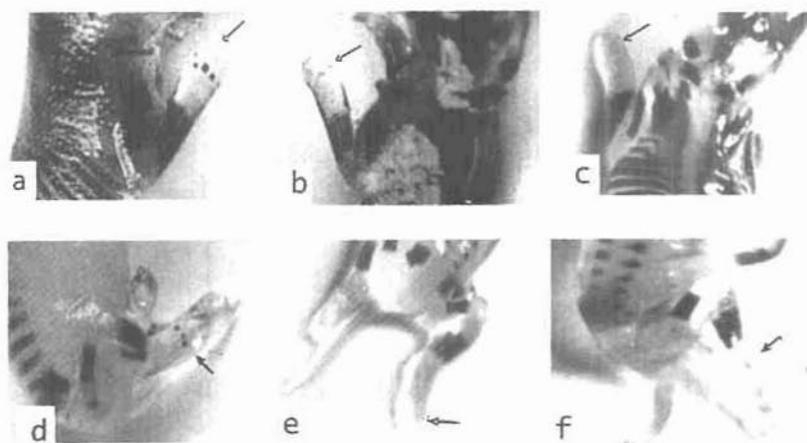

Fig. (6) : Different views of the fore - (a, b and c) and hind - (d, e and f) limbs of fetuses of different groups showing ossific centers in metacarpus and metatarsus (Alizarin red) :

(a) Fetus of the control group showing 3 ossific centers in the metacarpus (arrow).

(b) Fetus of the 3rd groups (receiving the extract of 0.4 gm of Khat leaves) with incomplete ossification of 2 metacarpal bones (arrow).

(c) Fetus of the 4th group (receiving the extract of 0.8 gm of Khat leaves) with absent ossification of all metacarpals (arrow).

(d) Fetus of the control group showing 3 ossific centers in the metatarsus (arrow).

(e, f) Fetuses of the 4th group (receiving the extract of 0.8 gm of Khat leaves) with absent ossification of all metatarsals (arrows).

DISCUSSION

The toxic effect of khat on various organs have been described in many reports either in clinical practice (Mekasha, 1983; Soufi et al., 1991; Kassie et al., 2001) or in experimental studies (Al-Ahdal et al., 1988; Islam et al., 1990; Al-Meshal et al., 1991; Hanaa et al., 1994; Zaghoul and Nada, 1994). Yet only few reports dealt with its possible effects on the offspring of Khat chewer mothers. Abdul Ghani et al. (1987) and Eriksson et al. (1991) observed significant increase in the incidence of low birth weight babies delivered to mothers who were regular Khat chewers. In the present study, marked dose-dependent growth retardation, detected by measuring the fetal weight and crown-rump length, was observed in the offspring delivered to pregnant rats injected intraperitoneally with khat extract. The present results are in agreement with many previous reports which showed that treatment with khat caused fetal growth retardation in experimental animals (Jansson et al., 1988; Islam et al., 1994; Gamal, 1996).

Eriksson (1991) observed no increase in rates of stillbirth among Khat users. However, the present study showed that injection of Khat extract to pregnant rats resulted in a dose-dependent increase in the embryoletality (deaths and resorptions) as well as significant reduction of litter size. Abdul Ghani et al. (1987) mentioned that since low birth weight was a well-established risk factor for both perinatal and young infant death, Khat chewing during pregnancy might be one of the factors contributing to infant mortality in communities where Khat was commonly chewed.

Aliverti et al. (1979) and Ariyuki et al. (1982) established a relationship between low body weight and retarded ossification induced by teratogenic agents. They found that the stage of skeletal ossification in rat fetuses provided a reliable quantitative index for evaluating retarded fetal development in addition to conventional somatometric measurements such as body weight and crown-rump length.

A marked teratogenic effect of khat on the development of the skeletal system in rats was observed in this study. This effect was manifested either by delayed (incomplete or absent) ossification of some bones or by appearance of skeletal deformities. Reduction of the total number of complete ossific centers after Khat administration to pregnant dams was observed in the sternum, the centra of thoracic, lumbar, sacral and caudal vertebrae, the metacarpal and metatarsal bones. Statistical analysis revealed that this reduction was dose-dependent. Delayed ossification was also observed in the centers of the ilium and ischium. In the skull, the supraoccipital bone was the only bone significantly affected. A consistent tendency of

these abnormalities was observed in the higher dose group. The delayed ossification was most severe in the sternum and caudal vertebrae as the total number of complete ossific centers was highly significantly reduced in all the treated groups as compared to the control group. Moreover, very severe retardation of ossification of the sternbrae was observed with high doses of Khat as all the fetuses of the fourth group showed either no or one ossific center which - when present - were all incomplete. These findings might be explained by the confirmation of **Ariyuki et al. (1982)** that the ossification of the supraoccipital bone of the skull, the sternbrae, the metacarpus and the metatarsus were most sensitive to fetal growth retardation. Similar observations were reported by **Islam et al. (1994)** on rat fetuses of Khat treated dams.

Studies reporting malformations which might be caused by Khat administration to pregnant rats are few in literature. **Thordstein et al. (1991)** concluded that Khat exposure during fetal life had an impact on the cerebral function during the neonatal period. The visceral examination of rat fetuses of Khat treated dams performed by **Islam et al. (1994)** revealed many malformations including cleft lip, cleft palate, club foot, microcephaly and hydrocephaly while the skeletal examination revealed malformed premaxilla, maxilla and clavicle, unilateral fused and missing ribs. The skeletal deformities observed in the present study were manifested by missing ribs, ribs arranged into groups separated from each other and severe deformity of the vertebral column. These malformations were specially recorded in groups receiving high doses of Khat extract.

Many previous works dealt with the possible mechanism of the teratogenic action of Khat. **Al-Meshal (1987)** and **Tarik et al. (1990)** reported that Khat extract had a dominant lethal mutagenic effect. Furthermore, a genotoxic effect of Khat was described by **Qureshi et al. (1988)** as a teratogenic underlying factor of Khat abuse. They reported that Khat administration to mice induced significant chromosomal aberrations viz. Aneuploids, autosomal univalents, univalence of the sex chromosomes with an increase in the frequency of abnormal sperms. This genotoxic effect was confirmed by **Kassie et al. (2001)** who studied the buccal and bladder mucosa of Khat consumers.

Some authors attribute fetal growth retardation after Khat administration to impaired nutrition of the fetus in utero either due to reduction of placental blood flow (**Jansson et al., 1988**) or to severe debilitation of the mother as a result of decreased food consumption in response to the anorexigenic effect of Khat (**Nencini and Ahmed, 1989**). **De Hondt et al. (1984)** showed that the Khat had a profound inhibitory effect on the cell proliferation and on the DNA, RNA and the total protein

synthesis. **Islam et al. (1990)** showed that the symptoms observed in Khat chewers including hyperthermia, anorexia and metabolic changes might, to some extent, be attributed to the thyroid stimulating effect of khatamines, and that this effect might be an additional mechanism of khat teratogenicity. **House et al. (1994)** claimed that khat disturbed the cellular immune mechanism of cultured cells, and that this disturbance might be an underlying factor for the toxic and teratogenic potentials of khat. Recently **Al-Qirim et al. (2002)** suggested that Khat administration enhanced free radical concentration through a decrease in the levels of free radical metabolizing enzymes.

In conclusion, the present study demonstrated obviously that besides its high embryoletality and its effect on the fetal growth, khat had a teratogenic effect on the development of the skeletal system in rats. However, this toxic effect was related to the amount of Khat intake. This finding necessitates more detailed chemical and ultrastructural experiments in order to evaluate the dynamic events occurring in response to the khat administration. Moreover, postnatal study is needed to determine whether the missing centers will appear in later stages of development.

SUMMARY

Khat (*Catha Edulis*) is a plant that grows in East Africa and Southern Arabia and has a central stimulant effect in man similar to amphetamine. A large number of people in such areas are used to chew Khat leaves because of its pleasurable and stimulating effects. Many studies revealed that Khat had a toxic effect on various organs as well as a teratogenic effect. The present work focused on the effect of khat administration during pregnancy on the embryonic viability, fetal growth and the development of the skeletal system in the albino rat.

Twenty-four adult virgin female albino rats weighing 200 - 300 gm were used in this study. The pregnant rats were divided into four groups (one control and three experimental). Each rat of the experimental groups was injected intraperitoneally with 15 daily doses of aqueous suspension of Khat extract starting from the first day of pregnancy with one day rest every five days. Each dose consisted of the extract 0.2 gm, 0.4 gm and 0.8 gm of Khat extract for the first, second and third experimental groups respectively. Fetuses were collected by caesarian section at the 20th day of gestation. Bones were stained by alizarin red.

An evident dose-dependent embryoletality and fetal growth retardation were observed in the experimental rats. The present work revealed that there was a

marked teratogenic effect of khat on the development of the skeleton. This effect was manifested either by incomplete or absent ossification of some bones or by the occurrence of skeletal deformities. Statistical analysis showed that the most sensitive ossific centers were those of the sternum, the centra of the upper thoracic and caudal vertebrae. Other bones affected included the lower thoracic, lumbar and sacral centra, the ribs, the ilium the ischium, the metacarpals, the metatarsals and the supraoccipital bone of the skull. These effects were marked by the increase in the dose of the injected khat extract.

Many explanations for the possible teratogenic mechanism of khat have been reviewed.

According to the present results as well as to the other teratogenic effects of khat described in previous works, it is advisable, in spite of the species differences, to avoid khat chewing by the pregnant women.

REFERENCES

1. Abdul-Ghani, N.; Eriksson, M.; Kristiansson, B. and Qirbi, A. (1987) : The influence of Khat chewing on birth weight in full term infants. *Sco. Sci. Med.*, **24** (7) : 625 - 627.
2. Al-Ahdal, M.N.; McGarry, T.J. and Hännan, M.A. (1988) : Cytotoxicity of khat extract on cultured mammalian cells : Effects on macromolecule biosynthesis. *Mutat. Res.*, **204** (2) : 317 - 322.
3. Aliverti, V.; Bonanomi, L.; Giavini, E., Leone, V.G. and Mariani, L. (1979) : The extent of fetal ossification as an index of delayed development in teratogenic studies on the rat. *Teratology*, **20** (2) : 273 - 342.
4. Al-Meshal, I.A. (1987) : Mitodepressive effect of (-) - cathinone, from *Catha Edulis* (Khat), on the merismatic region of *Allium Cepa* root tips. *Toxicol.*, **25** (4) : 451 - 454.
5. Al-Meshal, I.A.; Qureshi, S.; Ageel, A.M. and Tarik, M. (1991) : The toxicity of *Catha Edulis* (Khat) in mice. *J. Subst. Abuse*, **3** (1) : 107 - 115.
6. Al-Qirim, T.M.; Shahwan, M.; Zaidi, K.R.; Uddin, Q. and Banu, N. (2002) : Effect of khat, its constituents and restraint stress on free radical metabolism of rats. *J. Ethnopharmacol.*, **83** (3) : 245 - 250.
7. Ariyuki, F.; Ishihara, H.; Higaki, K. and Yasuda, M. (1982) : A study of fetal growth retardation in teratological tests : relationship between body weight and ossification of the skeleton in rat fetuses. *Teratology*, **26** (3) : 263 - 267.

8. Brenneisen, R.; Fisch, H.U.; Koelbing, U.; Geisshusler, S. and Kalix, P. (1990) : Amphetamine-like effects in humans of the khat alkaloid cathinone. *Br. J. Clin. Pharmacol.*, **30** (6) : 825 - 828.
9. Calcagnetti, D.J. and Schechter, M.D. (1992) : The increase in locomotor activity after intracerebral administration of cathinone. *Brain Research Bull.*, **29** (6) : 843 - 848.
10. Dawson, A.B. (1926) : A note on the staining of the skeleton of cleared specimens with alizarin red stain. *Stain Tech.*, **1** : 123 - 127.
11. De Hondt, H.A.; Fahmy, A.M. and Abd El-Basset, S.A. (1984) : Chromosomal and biochemical studies on the effect of khat extract on laboratory rats. *Environ. Mutagen.*, **6** (6) : 851 - 860.
12. Eriksson, M.; Ghani, N.A. and Kristiansson, B. (1991) : Khat chewing during pregnancy - effect upon the off - spring and some characteristics of the chewers. *East Afr. Med. J.*, **68** (2) : 106 - 111.
13. Gamal, S.A. (1996) : Effect of khat extract (*Catha Edulis* Forsk) administration on the intrauterine fetal growth in the rat. *Egypt. J. Anat.*, **19** (1) : 251 - 277.
14. Hanaa, A.K.; Somaya, Z.; Sahar, A.A.; Sobhi, A.I. and Ali, D. (1994) : A histological study on the effect of khat on the pituitary, ovary and suprarenal of albino rat. *Egypt. J. Anat.*, **71** (4) : 255 - 284.
15. House, R.V.; Thomas, P.T. and Bhargava, H.N. (1994) : Comparison of immune functional parameters following in vitro exposure to natural and synthetic amphetamines. *Immunopharmacol. Immunotoxicol.*, **16** (1) : 1 - 21.
16. Islam, N.W.; Al-Shabanah, O.A.; Al-Harbi, M.M. and Al-Gharably, N.M. (1994) : Evaluation of teratogenic potential of khat in rats. *Drug Chem. Toxicol.*, **17** (1) : 51 - 68.
17. Islam, N.W.; Tarik, M.; El Feraly, F.S. and Al-Meshal, I.A. (1990) : Effect of khatamines and their enantiomers on plasma triiodothyronine and thyroxine levels in normal Wister rats. *Am. J. Clin. Med.*, **18** (1 - 2) : 71 - 76.
18. Jansson, T.; Kristiansson, B. and Qirbi, A. (1988) : Effect of khat on maternal food intake, maternal weight gain and fetal growth in late-pregnant guinea pig. *J. Ethnopharmacol.*, **23** (1) : 11 - 17.
19. Kalix, P. (1988) : Khat : A plant with amphetamine effects. *J. Subst. Abuse Treat.*, **5** (3) : 136 - 139.
20. Kalix, P. (1990) : Pharmacological properties of the stimulant Khat. *Pharmacol. Ther.*, **48** (3) : 397 - 416.

21. Kalix, P. (1991) : The pharmacology of psycho-active alkaloids from ephedra and catha. *J. Ethnopharmacol.*, **32** (1 - 3) : 201 - 208.
22. Kalix, P. (1992) : Cathinone, a natural amphetamine. *Pharmacol. Toxicol.*, **70** (2) : 77 - 86.
23. Kassie, F.; Darroundi, F.; Kundi, M.; Schulte-Hermann, R. and Knasmuller, S. (2001) : Khat (*Catha Edulis*) causes genotoxic effects in humans. *Int. J. Cancer*, **92** (3) : 329 - 332.
24. Kimmel, C.A.; Laborde, J.B. and Trammel, C.T. (1982) : Evaluation of cartilage and bone formation in fetal skeletons following prenatal insult reveals abnormalities not apparent in alizarin-stained specimens. *Teratology*, **25** : 54A.
25. Klein, M. (1979) : Analysis of khat constituents by UN lab. Geneva, Switzerland. *Toxicol.*, **40** (1) : 186 - 192.
26. Kristianson, B.; Abdul-Ghani, N.; Eriksson, M.; Carle, M. and Qirbi, A. (1987) : Use of Khat in lactating women : A pilot study on breast-milk secretion. *J. Ethnopharmacol.*, **21** : 85 - 89.
27. Mekasha, A. (1983) : Clinical and pharmacological aspects of khat : The clinical effect of khat (*Catha Edulis* Forsk). *International Symposium of Khat*, 77 - 82.
28. Nencini, P. and Ahmed, A.M. (1989) : Khat consumption : a pharmacological review. *Drug Alcohol Depend*, **23** (1) : 19 - 29.
29. Paget, G.E. and Barnes, J.M. (1964) : Toxicity tests In *Evaluation of Drug Activities : Pharmacometrics*, Vol I. Ed. by Laurence, R.E. and Bocharch, A.L., Academic press'. London, New York, P.P. 135 - 155.
30. Qureshi, S.; Tarik, M.; Parmar, N.S. and Al-Meshal, I.A. (1988) : Cytological effects of khat in somatic and male germ cells of mice. *Drug Chem. Toxicol.*, **11** (2) : 151 - 165.
31. Saleh, M.; Mekkawy, H. and El-Komy, F. (1988) : Acute effects of Khat extract on the rat encephalogram. *J. Ethnopharmacol.*, **23** (2 - 3) : 291 - 298.
32. Schechter, M.D. (1990) : Dopaminergic nature of acute cathine tolerance. *Pharmacol. Biochem. Behav.*, **36** (4) : 817 - 820.
33. Soufi, H.E.; Kameswaran, M. and Malatani, T. (1991) : Khat and oral cancer. *J. Laryngol. Otol.*, **105** (8) : 643 - 645.
34. Szendrei, K. (1980) : The chemistry of Khat. *Bull. Narc.*, **32** (3) : 5 - 35.
35. Tarik, M.; Qureshi, S.; Ageel, A.M. and Al-Meshal, I.A. (1990) : The induction of dominant lethal mutations upon chronic administration of khat in albino mice. *Toxicol. Lett.*, **50** (2 - 3) : 349 - 353.

36. Thordstein, M.; Jansson, T. and Kristiansson, B. (1991) : Cerebral function of the guinea pig neonate after chronic intrauterine exposure to Khat (*Catha Edulis* Forsk). *Biol. Neonate*, **59** (3) : 161 - 170.
37. Wilder, P.; Mathys, K.; Brenneisen, R.; Kalix, P. and Fisch, M.U. (1994) : Pharmacodynamics and Pharmacokinetics of khat : a controlled study. *Clin. Pharmacol. Ther.* **55** (5) : 556 - 562.
38. Wilson, J.G. (1965) : *Teratology : Principles and Techniques*. University of Chicago press, Chicago and London, Chapter 10.
39. Zaghoul, S.S. and Nada, S.A. (1994) : Histological and histochemical studies on the effects of Khat on the thyroid gland of albino rat. *Egypt. J. Anat.*, **17** (3) : 41 - 61.
40. Zein, A.Z. (1983) : Chemical and pharmacological aspects of Khat : Polydrug abuse among Ethiopian university students with particular reference to khat (*Catha Edulis*). *International Symposium of Khat*, 83 - 89.

تأثير القات على نمو الأجنة وتكوين الهيكل العظمى
عند الفئران البيضاء

نجلاء على إبراهيم

قسم التشريح - كلية الطب - جامعة القاهرة

ينمو نبات القات فى شرق أفريقيا وجنوب الجزيرة العربية ، ولهذا النبات تأثير منبه مركزى مماثل لتأثير الأمفيتامين ولهذا يتعاطاه كثير من سكان هذه المناطق بمضغ أوراقه وقد أظهرت كثير من الدراسات على حيوانات التجارب التأثير الضار لتعاطى هذا النبات على عديد من أعضاء الجسم والأجنة ، وقد تركز هذا البحث على دراسة تأثير حقن مستخلص هذا النبات أثناء الحمل على حيوية الأجنة والنمو الجنينى وتكوين الهيكل العظمى حيث لم يسبق دراسة تأثير النبات على هذا الجهاز بالذات .

وقد استخدم لهذا الغرض ٢٤ فأرة ، وقسمت الفئران الحوامل إلى أربعة مجموعات (مجموعة ضابطة وثلاث مجموعات تجريبية) . تم حقن فئران المجموعات التجريبية فى التجويف البريتونى بجرعات تحتوى على معلق مائى لمستخلص ٢٠ ، ٤٠ ، ٨٠ جم من أوراق القات على التوالي وكان عدد الجرعات ١٥ جرعة تبدأ من اليوم الأول للحمل مع يوم واحد راحة كل خامس يوم .

أثبتت النتائج زيادة فى نسبة موت الأجنة وكذلك فى تخلف النمو الجنينى تحت تأثير حقن مستخلص القات ، وقد لوحظ زيادة هذه النسبة كلما زادت الجرعة المحقونة فى الفئران الحوامل . أما بالنسبة للهيكل العظمى ، فقد لوحظ غياب أو تأخر التعظم فى بعض العظام ، كما لوحضت تشوهات خلقية فى الهيكل العظمى لبعض الأجنة وقد أظهرت الدراسات الاحصائية أن عظم القص والفقرات الذيلية والصدريه العليا هى أكثر العظام تأثرا وقد تأثرت أيضا كل من عظام العمود الفقرى والحوض وأمشاط الأطراف الأماميه والخلفية والعظم بالجمجمة ، وقد زادت هذه التأثيرات بزيادة الجرعة المعطاة .

وقد تم استعراض الآراء المختلفة لكيفية تأثير القات على إحداث التشوهات الجنينية .

وبناء على نتائج هذا البحث واستنادا إلى التشوهات الخلقية الأخرى التي يسببها القات والموصوفة في دراسات سابقة فإنه يوصى بحظر تعاطى الحوامل للقات .

مجلة التشريح المصرية، ٢٦ (١)، يناير ٢٠٠٢