Prevalence of Some Enteric Parasitic Infections in Migratory Quails (*Coturnix coturnix*)

Noha M. E. ElShabrawy^{1*}, Abu-ElNaga T. R.¹, Azza S.A. Gouda¹ and Abdel Aal A. A. 2

Department of Animal and Poultry Health, Desert Research Center¹, Department of Parasitology, Faculty of Veterinary Medicine, Suez Canal University², Egypt.

Corresponding author: *Noha Mohamed Elshafey Elshabrawy.* **Adress:** *Dept. of Animal and Poultry Health, Desert Research Center, Cairo, Egypt.*

Abstract:

Enteric parasites of migratory quails (*Coturnix coturnix*) were investigated in Matrouh governorate, Egypt. One hundred and ninety birds were trapped and submitted for examination. The overall prevalence of the enteric parasites in the migratory quails was (75.26%). Eight parasites (two protozoans, two nematodes and four cestodes) were recovered. The recovered protozoan parasites were *Eimeria* spp. (42.1%), *Cryptosporidium* spp. (10.52%). The detected nematodes were *Subulura brumpti* (1.05%) and *Dispharynx nasauta* (1.57%). While, the detected cestodes were *Choanotaenia infundibulum* (10.52%), *Raillietina tetragona* (3.68%), *Raillietina echinobothrida* (0.5%) and *Triaenorhina rectangula* (5.26%). The detected *Eimeria* species were identified as *Eimeria bateri* and *Eimeria uzura*.

Introduction:

Wild European or common quails (Coturnix coturnix) are important game birds, belonging to Family Phasianidae, Order Galliformes, which breed in Europe and western Asia (from May to August), while migrate (in autumn season) southwards the across Mediterranean into northern Africa and Nile river valley from Egypt to Kenya and Angola (Shanaway, 1994). Quails are important birds, and they consider as a good dietary source of protein with high quality because of its palatable meat, which

are high in protein and water contents and its egg of low cholesterol content (Padgett and Ivey. *1959*), for this reason: Egyptians used to trap these migratory quails for consumption. Migratory quails are exposed to a more diverse environment than resident birds, and so can harbor much more parasites which may disseminate to the farmed birds, animals and man (Adams et al., 1986 and Otify, 1988). The enteric parasites of quails were studied in many parts of the world by *Roa and* Sharma (1992); Kumar et al.(

2001); Teixeira et al.(2004) and Bahar et al. (2014).

In Egypt, literatures of parasites of quails were limited (*Otify*, 1988; Ayoub et al., 2002 and Abdel-Aal and El-Sayed, 2003).

The aim of the present study was to investigate the enteric parasites of the migratory quails passing through Matrouh governorate, Egypt; dealing with prevalence of infection.

Materials and Methods:

One hundred and ninety migratory quails (Coturnix coturnix) were trapped from Marsa-Matrouh shores during the period of autumn migration (from September to 2013-2015. November) and submitted for examination. All birds were apparently healthy.

The birds were sacrificed. Intestinal contents and mucosal scrapping from small and large intestines were examined for enteric protozoa coccidia according to specially Levine (1985). The detected coccidian oocysts were allowed to separately sporulate in 2.5% aqueous potassium dichromate solution. Also, scrapping and were smears from intestines examined for detection of Cryptosporidium spp. oocysts using Ziehl-Neelsen modified staining technique (Dubey et al., 1990).

Mucosal scraping and intestinal contents were examined carefully for helminth parasites using dissecting microscope. The nematode parasites were fixed in alcohol glycerol (5%) glycerol-70%). alcohol cleared in lactophenol and permanently mounted in glycerol-gelly according to Pence and Dowler (1979). The collected tapeworms were processed and mounted permanently according to Williams (1965).

Results and Discussion:

I- Prevalence of the detected parasites:-

The overall prevalence of enteric parasites in the examined migratory quails was (75.26%) (Table, 1). The low overall prevalence was recorded by Acuna (1997) who reported that (21.1%) of California quails were infected with endoparasites and by Abdel-Aal and El-Sayed (2003) who reported the overall prevalence was 42% among migrant quails.

Regarding to the protozoan parasites the current study revealed that, the overall prevalence of protozoan parasites in migratory quails was 52.63% (Table, 1). A lower overall prevalence of protozoan parasites (29.66%) was recorded by *Mirzaei and Doosti* (2012).

Concerning helminth parasites in this study the overall prevalence of helminth parasites was 22.63% (Table, 1). A high overall prevalence of helminth parasites (51.6%) was recorded by *Rinesh et al.* (2003). In our opinion, these variations may be due to the difference of locality of investigation.

Concerning coccidian parasites Eimeria bateri and E. uzura were described from the quails (Coturnix coturnix) (Tsutsumi, 1972; and Svanbaev and Utebaeva, 1973). In the present study E. bateri and E. uzura (Fig. 1&2) were detected from migratory quails (C. coturnix) with prevalence (42.1%) (Table, 2). These finding was nearly similar to that obtained by **Badawy** et al., (1998) who found that the incidence of natural coccidian infection among Japanese quails (Coturnix coturnix Japonica) was 33.6%. While, the lowest one (16.1%) was recorded by Roa and Sharma (1992) and Abdel-Aal and El-Sayed (2003) (20%). This result was lower than that recorded by Otify (1988) (90%) and Ayoub et al. (2002)(100%).The variation among infection rate of Eimeria species in quails may be due to the age of examined birds, which were collected randomly.

Cryptosporidium spp. was described from quails (Coturnix coturnix) (Bomfim et al., 2013). In the present study Cryptosporidium spp. (Fig. 3) was detected from migratory quails (C. coturnix) with 10.52% prevalence (Table, 2). Nearly similar finding (13.1%) was recorded by Wang et al. (2012). A lower finding was recorded by Mirzaei and Doosti (2012) (2%). This result was lower than that recorded by Bomfim et al. (2013)

who found the prevalence of *Cryptosporidium* spp. was (55%) and *Bahar et al.* (2014) who found the prevalence of *Cryptosporidium* spp. was (20%).

Cryptosporidium is a zoonotic coccidian protozoon parasite that has gained significant attention in the last 25 years as a clinically important human and animal pathogen (*Sevá et al., 2011*).

The present study revealed two nematode parasites from migratory quails namely *Subulura brumpti* (1.05%) and *Dispharynx nasuta* (1.57%).

The prevalence of *Subulura brumpti* (Fig. 4); in this study was 1.05% (Table, 2). The same result (1%) was recorded by *Abdel-Aal and El-Sayed (2003)*. A high percentage (27%) was recorded by *Kocan et al.* (1979).

In our opinion this variation may be due to the abundance of intermediate hosts of *Subulura brumpti;* which are various beetles and cockroaches (*Nagarajan et al.*, 2012).

Concerning the prevalence of *Dispharynx nasuta* (Fig. 5), during current study it was (1.57%) (Table, 2). This result was fluctuated between *Forrester et al. (1984)* (6.6%) and *Acuna (1997)* (4.4%). A higher result (11%) was recorded by *Kumar et al. (2001)*.

The intermediate host of *Dispharynix nasuta* are wood lice or sowbugs (*Armadillidum vulgare*) and (*Porcellio scaber*) (*Schmidt*, 1986), so in our opinion the

area or habitat the birds pass on. The detected cestodes were *Choanotaenia infundibulum* (10.52%), *Raillietina tetragona* (3.68%), *Raillietina echinobothrida* (0.5%) and *Triaenorhina rectangula* (5.26%).

Dealing with Choanotaenia infundibulum (Fig. 6). the prevalence was (10.52%) in the examined migratory quails (Table, 2), the lower percentage; (2.6%) and 2.0%) were recorded by *Otify* (1989) and Abdel-Aal and El-Sayed (2003) respectively. A higher percentage (71.9%) was recorded by Uchida et al., (1984) and Permin et al., (1997).

Raillietina tetragona was recovered from (3.68%) of examined migratory quails (Table, 2). This result was fluctuating between that of Koroglu and Tasan (1996) (2%) and Kumar et al. (2001) (5%). Meanwhile Raillietina *echinobothrida* was recovered from (0.52%) of examined migratory quails (Table, 2). Nearly similar result (1%) was recorded by *Koroglu and Tasan (1996)*. A higher result was recorded by *Bahar et al. (2014)* (2.5%).

In this study the prevalence of *Triaenorhina rectangula* (Fig. 7-9) in the examined migratory quails was (5.26%) (Table, 2). According to the available literature the present study considers the first one that recorded this tapeworm from migratory quails in this locality.

In our opinion, prevalence of tapeworm is associated with insects (as intermediate host) availability, so it should be expected to vary by season and kind of habitat the birds pass on. This opinion is in agreement with *Peterson (2004)*.

As other migratory birds, migratory quails may act as possible vectors playing a role in the transmission of some parasites and zoonotic pathogens such as *Cryptosporidium* spp. threatening human health and domestic animals.

Table (1): Overall prevalence of the detected enteric parasites in migratory quails:

Enteric parasites	No. of infected / No. of examined migratory quails	Overall prevalence %
Protozoan parasites	100/190	52.63
Helminth parasites	43/190	22.63
Total	143/190	75.26%

Parasites	No. of infected / No. of examined migratory quails	Prevalence %
Eimeria spp.	80/190	42.1
Cryptosporidium spp.	20/190	10.52
Subulura brumpti	2/190	1.05
Dispharynx nasuta	3/190	1.57
Choanotaenia infundibulum	20/190	10.52
Raillietina tetragona	7/190	3.68
Raillietina echinobothrida	1/190	0.52
Triaenorhina rectangula	10/190	5.26

Table (2): Prevalence of different enteric parasites in migratory quails:

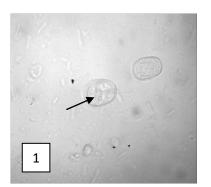

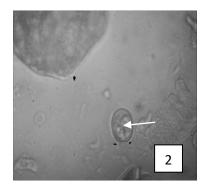

Fig.(1) *Eimeria bateri*, sporulated oocyst (black arrow) and unsporulated oocyst (white arrow) x1000.

Fig.(2) *Eimeria uzura*, sporulated oocyst x1000.

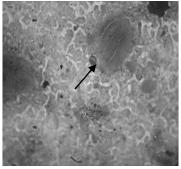

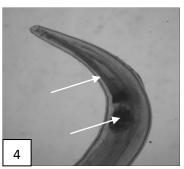

Fig.(3) *Cryptosporidium* spp. oocyst (arrow), Modified Ziel-Neelsen staining x1000.

Fig.(4) *Subulura brumpti*, Anterior region, esophagus (white arrow) with a posterior bulb (black arrow) separated from the rest of the esphagus by a well marked constriction x10.

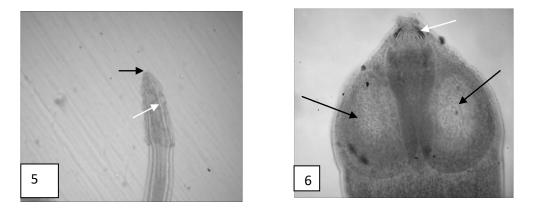

Fig.(5) *Dispharynx nasuta*, Anterior end showing buccal capsule (black arrow) and cephalic cordons (white arrow) x10.

Fig.(6) *Choanotaenia infundibulum*, Scolex showing suckers (black arrow) and rostellar hooks (white arrow) x40.

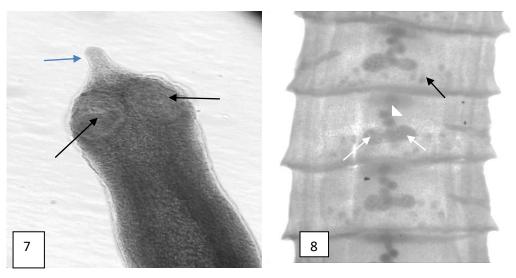

Fig.(7) *Triaenorhina rectangula*, Scolex showing suckers (black arrow) and rostellum (blue arrow) x40.

Fig.(8) *Triaenorhina rectangula*, Mature proglottid showing bilobed ovary (white arrow), uterus (white arrow head), testes (black arrow) and common genital pore (blue arrow), x10.



Fig.(9) *Triaenorhina rectangula*, Gravid proglottid showing egg capsule (arrow), x10.

References:

Abdel Aal, A. and El- Sayed, N. (2003): Internal parasites of some migrant and farmed quails in Egypt. Egypt. Vet. Med. Soc. Parasitol. J., (EVMSP J). 1(1): 29-44.

Acuna, D.A. (1997): Examination of the parasites fauna of the three most important hunted wild bird species in Nuble (Chile), PhD Thesis, Tierarztliche Hochschule Hannover, Hannover.

Adams, K.O.; Jungkind, D.L.; Bergequist, E.J. and Wirst, C.W. (1986): Intestinal fluke infection as a result of eating Sushi. Am. J. Clini. Pathol., 3(86): 688-689.

Ayoub, M.; Badrawy, N. and El-Genaidy, H. (2002): Clinicodiagnostic studies on some enteric and nervous manifestations in quails (Parasitic, Biochemical and pathological Investigations). Suez Canal Vet. Med. J., 12(1): 137-158. Badawy, B.A.; Hegazi, H.S.; Tanios, N.I. and El-Sawy, M.A. (1998): Comparative efficacy of some anticoccidial drugs in Japanese quail. Experimentally infected with coccidiosis. Suez Canal Vet. J., 1(2): 275-293.

Bahar, Sh.; Shahrokh, R.B. and Mohsen, M. (2014): Study on parasitic infections of quails in Garmsar, Iran. J. Adv. Biol. Biomed. Res., 2(2): 262-266.

Bomfin, T.C.B.; Gomes, R.S.; Huber, F. and Couto, M.C.M. (2013): The importance of poultry in environmental dissemination of *Cryptosporidium* spp. The Open Vet. Sci. J., 7: 12-17.

Dubey, J.; Speer, C. and Fayer, R. (1990): Cryptosporidiosis of Man and Animals. CRC Press, Inc., 2000. Corporate Blvd., NW, Boca Raton, Florida, USA.

Forrester, D.J.; Conti, J.A.; Bush, A.O.; Campbell, L.D. and Frohlich, R.K. (1984):

Ecology of Helminth Parasitism of

Bobwhites in Florida. Proc. Helminthol. Soc. Wash., 51(2): 255-260.

Kocan, A.A.; Hannon, L. and Eve, H.J. (1979): Some parasitic and infectious diseases of bobwhite quail from Oklahoma. Proc. Okla. Acad. Sci. 59(1): 20-22.

Koroglu, E. and Tasan, E. (1996): Distribution of helminthes in quails (*Coturnix coturnix*) and Partridges (*Alectoris graece*) in the vicinities of Elazig and Tunceli. Turk. J. Vet. Anim. Sci., 20(3): 241-249.

Kumar, R.; Sinha, S.R. and Sahay, M.N. (2001): Prevalence of helminthic infection in Japanese quail (*Coturnix coturnix Japonica*) in and around Patan, J. Vet. Parasitol., 15(2): 161-167.

Levine, N. (1985): Veterinary Protozoology. 1st Ed. Ames. Iowa State University Press, Ames. Iowa, USA, Pp. 414.

Mirzaei, M. and Doosti, A. (2012): Prevalence of gastrointestinal protozoans in Japanese quails which were bred in Shahid Bahonar University of Kerman. Iran.

J. Vet. Clini. Sci., 6(1): 29-34.

Nagarajan, K.; Thyagarajan, D. and Raman, M. (2012): Subulura brumpti infection-An outbreak in Japanese quails

(Coturnix coturnix japonica).

Vet. Res. Forum, 3(1): 67-69.

Otify, Y.Z. (1988): Prevalence and differential morphological status of *Eimeria* sp. infecting quail (*Coturnix c. coturnix*) in Egypt. J.

Egypt. Vet. Med. Assoc., 48(3): 265-269.

Otify, Y. Z. (1989): Tape worms of quails (*Coturnix coturnix*) in Egypt. J. Egypt. Soc. Parasitol., 19(1): 81-84.

Padgett, C. and Ivey, W. (1959): *Coturnix* quail as a laboratory research animal. Science, 129: 267-268.

Pence, D.B. and Dowler R.C.(1979): Helminth parasitism in thebadger, Taxideataxus

(Schreber, 1778), from the western Great Plains. Proc. Helminthol. Soc. Wash., 46(2): 245-253.

Permin. A.; Magwisha, H.: Kassuku, Nasen, **P.:** A.A.; Bisgaard, M.; Frandsen, F. and Gibbons. L. (1997): Acrosssectional study of helminth in rural scavenging poultry in Tanzania in relation to season and climate. J. Helminthol., 71(3): 233-240.

Peterson, M.J. (2004): Parasites and infectious diseases of prairie grouse. Wildl. Soci. Bull., 32(1): 35-55.

Rinesh, K.; Vivek, K.; Aman, S.; Modi, G.S.; Kumar, R.; Kunj, V. and Srivastav, A. (2003): Parasitic disease of quails. J. Vet. Parasitol., 18(6):7.

Roa, J.R. and Sharma, N.N. (1992): Coccidiosis in Japanese quail in India. Indian J. Anim. Sci., 62: 51-52.

Schmidt, G. D. (1986): Handbook of Tapeworm Identification. CRC Press Inc. Boca Raton Florida, USA.

A.P.: Funada. **M.R.:** Sevá. Richtzenhain, Guimaraes, L.; M.B.; Souza, S.D.O.; Allegretti, L.: Sinhorini, J.A.: Duarte, V.V. R.M. and Soares, (2011): Genotyping of Cryptosporidium spp. Vet. Parasitol., 175(1-2): 27-32. Shanaway, M.M. (1994): Quail Production Systems: A Review. Chapter 2. Food and Agriculture Organization of the United Nations. Rome. Pp. 5-9.

Svanbaev, S.K. and Utebaeva, M.K. (1973): Coccidial infections of *Phasianus colchicus*

mongolicus and *Coturnix coturnix* in Kazakhstan (in Russian). Akad. Nauk. Kazakhsk. SSR (Biol.), 1: 62-68.

Teixeira, M.; Teixeira, F.W.L. and Lopes, C.W.G. (2004): Coccidiosis in Japanese Quails (*Coturnix japonica*): Characterization of a naturally occurring infection in a commercial rearing farm. Braz. J. Poult. Sci., 6(2): 129-134. **Tsutsumi, Y. (1972):** *Eimeria tsunodai* sp. nov. (Protozoa: Eimeriidae) a cecal coccidium of Japanese quails (*Coturnix coturnix japonica*). Jap. J. Vet. Sci., 34(3): 1-9.

Uchida, A.; Uchida, K. and Sagawa, T. (1984): The first record of cestode, *Choanotaenia infundibulum* (Dilepididae) in Japanese quails from Japan. Bulletin of Azabu. Univ.,5(1): 29-32.

Wang, R.; Wang, F.; Zhao, T.; Qi, M.; Ning, C.; Zhang, L. and Xiao, L. (2012): *Cryptosporidium* spp. in quails (*Coturnix coturnix japonica*) in Henan, China: Molecular characterization and public health significance. Vet. Parasitol., 187(3-4): 534-537.

Williams, I.C. (1965): The infection of the gulls *Larus argentatus* Pont. *L. fuscus L.* and *L. marinus* L. with cestoda on the coast of Wales. Parasitology, 55(2): 237-256.

معدل انتشار بعض حالات العدوى الطفيلية المعوية في السمان المهاجر

نهى محد الشافعى الشبراوى ¹, طارق رمضان ابو النجا¹, عزة سعيد جودة¹, أحمد انور عبد العال² ¹ تسم صحة الحيوان والدواجن, مركز بحوث الصحراء ² تسم الطفيليات , كلية الطب البيطري, جامعة قناة السويس

فى هذه الدراسة تم بحث العدوى الطفيلية المعوية فى السمان المهاجر فى محافظة مطروح، مصر. لقد تم فحص مائة وتسعون من طيور السمان المهاجر والتى تم الحصول عليها من الصيادين فى محافظة مرسى مطروح وكان المعدل العام للإصابة(75.26%). وقد تم الحصول على ثمانية من الطفيليات المعوية إثنان من الأوليات، إثنان من الديدان الأسطوانية وأربعة من الديدان الشريطية وكانت الطفيليات الأولية هى أنواع من أيميريا (2.24%) وكريبتوسبوريديم (2.50%)، وكانت الديدان الأسطوانية هى صبيوليورا برومبتى (10.5%) و ديسفارنكس ناسوتا (6.1%)، اما الديدان الشريطية هى كوانوتينيا انفنديبيولم (20.5%)، راليتينا تيتراجونا (7.5%)، راليتينا ايكينوبوثريدا رومردي وتريدا الشريطية من وأيميريا باتيرى وأيميريا الينيا يتراجونا (7.5%)، ما الديدان الشريطية هى كوانوتينيا انفنديبيولم (2.5%)، راليتينا تيتراجونا (7.5%)، راليتينا يكينوبوثريدا رومردي