# **Oxidative Stress in Amiodarone-Induced Pulmonary Toxicity in Rats and the Protective Effect of L-carnitine and Vitamin C**

Dalia Alsaied Moustafa<sup>1\*</sup>; Mona Younis Youssef<sup>2</sup>; Nermin Mahmoud Emam<sup>1</sup>

### ABSTRACT

**KEYWORDS** Oxidative stress, Amiodarone toxicity, L-Carnitine, Vitamin C.

This study aims to investigate the oxidative stress role in the pathogenesis of amiodarone-induced pulmonary toxicity and to show whether antioxidants' coadministration with amiodarone could exert any protective effect. The study was carried out on 36 Sprague-Dawley males, rats were divided into the following six equal groups, drugs were given by gastric tube every day for 7 days as follow; control group: received distilled water, amiodarone (AM) treated group: received amiodarone (100 mg / kg body weight), L-carnitine (LC) treated group: received L-carnitine (100 mg/kg body weight), vitamin C treated group: received vitamin C (1 mg/100 g body weight), amiodarone and L-carnitine treated group: received amiodarone along with LC and amiodarone and vitamin C treated group: Received amiodarone together with vitamin C. The histopathological findings showed that amiodarone disrupted lung architecture and caused inflammatory cells infiltration in addition to extensive fibrosis. Increased level of Malondialdehyde (MDA) and decreased level of catalase (CAT) in lung tissue homogenates were observed in the AM-treated group. Administration of L-carnitine and vitamin C improved the biochemical and histopathological alterations in the lungs induced by amiodarone. Vitamin C was more protective than LC as regard the histopathological changes. Antioxidants administration induced a significant decrease in MDA and an increase in CAT in lung tissue as compared with AM treated group. The oral administration of LC and vitamin C reversed the biochemical and histopathological alterations induced by AM. They may have a protective role in the AM-induced lung toxicity.

### Introduction <sup>.</sup>

Amiodarone (AM) is one of the best effective antiarrhythmics that is valuable in the treatment of supraventricular and ventricular arrhythmias (Zaidel, 2019). However, it is of restricted use because of its serious side effects especially lung toxicity (Gawad et al., 2018). Pulmonary and extrapulmonary toxic effects were related to a high cumulative dose of

<sup>.(1)</sup>Forensic Medicine and Clinical Toxicology Department, Faculty of Medicine, Mansoura University, Egypt.

<sup>(2)</sup>Pathology Department, Faculty of Medicine, Mansoura University, Egypt.

\*Corresponding author: E-mail address:

daliaahmed167@gmail.com Tel: 01003189649

amiodarone. It has a half-life about 30-60-days and high lipid solubility (Galaly et al., 2018).

Pulmonary toxicity develops in about 15% of patients utilizing amiodarone. 10-20% of those may be manifested by respiratory failure and adult respiratory distress syndrome (ARDS) with a high rate of mortality (Schwaiblmair et al., 2010), and can lead to extreme pulmonary fibrosis (Nacca et al., 2012).

Chronic use of amiodarone is usually associated with lung toxicity which is manifested by dyspnea, cough and chest pain in the presence of radiographic interstitial infiltrates (Kaya et al., 2017). Old age is more at risk for the development of lung complications (Papiris et al., 2010).

Diffuse alveolar damage is a typical histopathological finding of amiodaroneinduced lung injury. It is partitioned into an acute exudative phase and a late reparative phase. The exudative phase appears in the 1st week after lung injury, is characterized by alveolar and interstitial oedema and hyaline membranes. The reparative phase occurs 1-2 exudative weeks after the phase. is characterized by the proliferation of type II pneumocytes and interstitial fibrosis (Samiei et al., 2016).

Oxidative stress plays a significant role in the pathogenesis of amiodarone –induced lung toxicity (Gawad et al., 2018). Administration of antioxidants with amiodarone may have a protective effect on amiodarone toxicity. Furthermore, antioxidants may improve the antiarrhythmic action of amiodarone. Thus, coadministration of antioxidant agents with amiodarone may lead to the more broad application of amiodarone (Vereckei, 2015).

of One the final products of polyunsaturated fatty acids peroxidation in the different cells is Malondialdehyde (MDA). Its level is a well-known marker for oxidative stress. An increase in free radicals causes overproduction of MDA. Membrane lipid peroxidation can damage pulmonary endothelium (Kinnula et al., 2005).

The first line of defense against oxidative stress is the antioxidant enzymes. Catalase (CAT) and superoxide dismutase (SOD) are important antioxidant enzymes that protect the lungs against oxidative stress (Zickri et al., 2014).

L-carnitine has an important antioxidant property counteracting age-associated mitochondrial dysfunction in rats. It transports long chain fatty acids into the mitochondria for  $\beta$ -oxidation (Terruzzi et al., 2019). Vitamin C has been described as the most important antioxidant because of its powerful antioxidant activity. It showed organ protective effects in the nervous, cardiovascular, respiratory, gastrointestinal, coagulation and immune systems in preclinical and in clinical studies (Hill et al., 2018).

This work aims to study the pulmonary toxicity of amiodarone, to study the possible mechanism associated with amiodaroneinduced pulmonary toxicity in rats and the role of LC and vitamin C in ameliorating amiodarone-induced lung toxicity in Sprague-Dawley adult male albino rats.

### Material and Methods:

This study was approved by Institutional Review Board (IRB), Faculty of Medicine, Mansoura University (code no: R/19.07.555).

### Drugs:

- Amiodarone (amiodarone hydrochloride) 200 mg, in the form of tablets, was purchased from the company of Global Napi for pharmaceuticals products, Egypt (under license of Sanofi Aventis, France). Amiodarone solution was freshly prepared by dissolving the tablet in distilled water.
- L-carnitine (LC) 500 mg (3-hyrdoxy, 4trimethylamino butyric acid) was obtained from Global Napi, Egypt in the form of tablets. Each tablet was dissolved in 10 ml distilled water.
- Vitamin C 100 mg/ml: was purchased from Unipharma, Egypt in the form of drops.

### **Experimental animals:**

Healthy thirty six Sprague-Dawley male rats (weight, 180-220 g) received amiodarone

(100 mg/kg/d) for 7 days by gastric intubation (Samiei et al., 2016). They were obtained from the Medical Experimental Research Center (MERC), Faculty of Medicine, Mansoura University, Egypt. The animals housed in separate cages at room temperature ( $22 \pm 4 \circ$ C) after clinical examination, with free access to water and feed.

The experimental study was performed according to the Ethics Committee of the National Research Center and in accordance with the ethical guidelines for the care and use of animals provided by the Institutional Animal Care and Use Committee of Mansoura University.

### **Experimental design:**

Drugs were given daily for seven days by gastric intubation to the rats. The rats were randomly divided to six groups, each group containing 6 rats: (i) Control group: rats were given distilled water through orogastric tube; (ii) AM treated group: the rats received AM (100 mg/ kg/ body weight) (Sancar Baş et al., 2016); (iii) LC group: the rats received LC (100 mg/kg body weight) (El-Nahrawy et al., 2017). (iv)Vitamin C group: the rats received vitamin C (1 mg/100 g body weight) (Shalan et al., 2005). (v) AM+LC group: the rats received amiodarone along with LC (100 mg/kg body weight) (El-Nahrawy et al., 2017). (vi) AM+ Vitamin C: the rats received vitamin C (1 mg/100 g body weight) together with AM for (Shalan et al., 2005). The doses used in this study calculated were based on the recommended human maintenance doses.

At the end of the 8<sup>th</sup> day, the rats were sacrificed with deep anesthesia (Ketamine). The lungs were freshly taken, washed and prepared for the histopathological study and determination of malondialdehyde and catalase levels in the Lungs of experimental rats.

### Histological preparations:

Following euthanasia, each rat lung was cut into small pieces, fixed for 24 h in 10% formalin saline. The specimens were then washed and dehydrated in ascending grades of ethanol (70%, 90% and 100%). They were cleared for 2 hours in xylene. Impregnation was done in soft paraffin wax at 45-50°C for 3 h and in hard paraffin at 60°C for one hour. Paraffin blocks were prepared and sections of 5  $\mu$ m were then stained with Hematoxylin and Eosin for routine pathology evaluation and Masson's trichrome to evaluate fibrosis. The specimens were examined in the Department of Pathology, Faculty of Medicine, Mansoura University.

Hematoxylin and Eosin and Masson's trichrome stained slides were scored for pigmented macrophages and degree of inflammation. 5-point scale for lung inflammation and fibrosis was used as follows: none (0+), minimal (1+), mild (2+), moderate (3+), marked (4+), using both degree and extent.

Fibrosis was evaluated using the same grading scale, but it is applied for Masson's trichrome stained sections. Fibroblastic proliferation or collagen deposition in the interstitium of the lung is considered as fibrosis. It is dependent on the degree of proliferation or deposition. Minimal was characterized by minimal deposition, mild showed increased interstitial thickness, moderate showed definite remodeling and severe involved considerable thickening and a honeycomb appearance (Snyder-Talkington et al., 2016).

### Estimation of oxidative stress markers:

## a) Determination of malondialdehyde content in lung homogenates:

It was measured as thiobarbituric acidreactive substances by spectrophotometer at an absorbance of 532 nm, by the method of Ohkawa et al. (1979) and the concentrations were expressed as nmol / 0.6 g tissue.

### b) Determination of antioxidant enzyme catalase in lung homogenates:

It was measured by spectrophotometer according to the method of Higgins et al. (1978), via the assay of hydrogen peroxide (H<sub>2</sub>O<sub>2</sub>). Catalase activity is expressed as nmol /0.6 g tissue using a molar absorbance of 43.6 for H<sub>2</sub>O<sub>2</sub>.

### Statistical analysis:

Data were analyzed using the Statistical Package of Social Science (SPSS) program for Windows (Standard version 21). Shapiro test was used to test the normality of data. Continuous variables were presented as mean  $\pm$ SD (standard deviation). ANOVA test was used to compare more than 2 means.

The results were considered nonsignificant when the probability of error is more than 5% (p > 0.05) and significant when the probability of error is less than 5% (p  $\leq$ 0.05).

### **Results:**

Microscopic examination of H&E stained lung sections of the control group showed the histological features of the normal lung in the form of patent alveoli, alveolar sacs and thin interalveolar septa. Alveoli were lined mainly type I pneumocytes, bv few type Π pneumocytes and some macrophages. Bronchioles with patent lumen surrounded by regular smooth muscle layer and lined by ciliated simple columnar epithelial cells (Figure 1a). On the other hand, lungs of AM-treated group showed extensive pulmonary inflammation bronchiolar destroying the structure (with smooth muscle wall) and lymphoid follicles formation (Figure 1b-c).

L carnitine and vitamin C groups revealed mild inflammatory cellular infiltrate mainly lymphocytes (Figure 1d-e). Treatment of AM rats with L carnitine showed moderate inflammatory cellular infiltrate mainly lymphocytes with a lymphoid follicle (Figure 1f). Amiodarone rats treated with vitamin C showed mild pulmonary interstitial inflammation (Figure 1g).

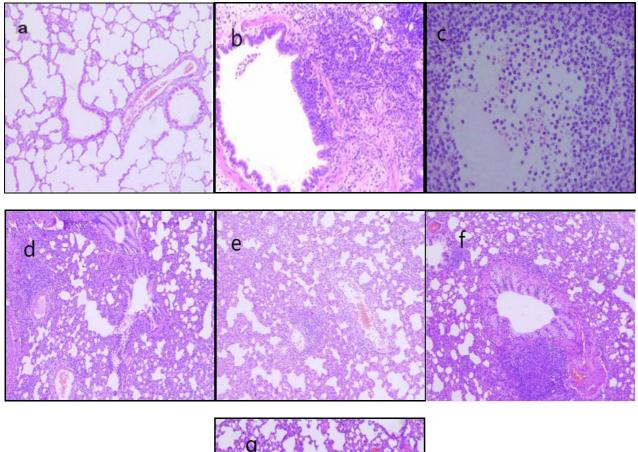

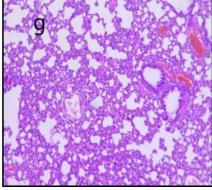

**Fig. (1):** Hematoxylin and Eosin staining Lung sections; a): control group: no pathological abnormalities x100 magnification. b): amiodarone group: revealed extensive pulmonary inflammation even lymphoid follicles formation (x200). c): amiodarone group: revealed extensive pulmonary inflammation with most of the bronchiolar lumen and the wall is infiltrated by neutrophils and pus cells (x400). d): L- carnitine group: revealed mild inflammatory cellular infiltrate mainly lymphocytes x100 magnification. e) Vitamin C group: revealed mild inflammatory cellular infiltrate mainly lymphocytes f): amiodarone + L-carnitine group: revealed moderate inflammatory cellular infiltrate mainly lymphocytes with lymphoid follicle formation (x100). g): amiodarone + vitamin C group: revealed mild pulmonary interstitial inflammation (x100).

Microscopic examination of Masson's trichrome stained lung sections of the control group revealed no to minimal fibrosis stained blue (Figure 2a). On the other hand, lungs of AM-treated group showed extensive pulmonary interstitial fibrosis with focal atrophy of the bronchiolar epithelium and congested blood vessels (Figure 2b).

The lungs of rats received L-carnitine revealed minimal interstitial pulmonary fibrosis (stained blue) (Figure 2c). The lungs of rats received vitamin C revealed mild pulmonary interstitial fibrosis (stained blue) and congested blood vessels (Figure 2d).

The lungs of AM rats treated with Lcarnitine showed mild interstitial pulmonary fibrosis (Figure 2e.) The lungs of AM rats treated with vitamin C revealed minimal pulmonary interstitial fibrosis (stained blue) together with markedly congested blood vessels (Figure 2f). Treatment with L-carnitine and vitamin C in Groups V and VI showed marked improvement of the pulmonary architecture.

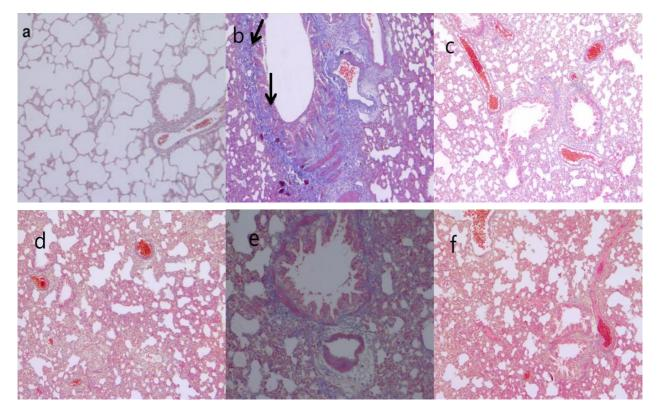

**Fig. (2):** Masson's trichrome stained lung sections for evaluating fibrosis (a): control group section revealed no to minimal fibrosis stained blue (x100). (b): amiodarone group revealed extensive pulmonary interstitial fibrosis (stained blue) with focal atrophy of the bronchiolar epithelium (tip of black arrows) (x200). (c): L-carnitine group revealed minimal interstitial pulmonary fibrosis (stained blue) (x100). (d): vitamin C group revealed mild pulmonary interstitial fibrosis (stained blue) and congested blood vessels(x100). Figure (e): amiodarone + L-carnitine group revealed mild interstitial pulmonary fibrosis (stained blue) (x400). Figure (f): amiodarone + vitamin C group revealed minimal pulmonary interstitial fibrosis (stained blue) (x400). Figure (f): amiodarone + vitamin C group revealed minimal pulmonary interstitial fibrosis (stained blue) together with markedly congested blood vessels (x100).

The data illustrated in table (1) demonstrates that daily oral administration of AM (100 mg/ kg body weight) for 7 days in rats caused oxidative stress determined by a significant increase in MDA and a significant decrease in CAT in the lung homogenates as

compared to the control group (p<0.001). Lcarnitine and vitamin C administration significantly decreased MDA and increased CAT when compared to the AM-treated rats (Table1).

Table (1): MDA (nmol /0.6 g tissue) & CAT (nmol /0.6 g tissue) in the lung tissues among the studied groups

Groups	MDA (nmol /0.6 g. tissue)	CAT (nmol /0.6 g. tissue)
Control	158.60±5.26	17.17±0.28
AM	295.68±5.37* <sup>a</sup>	13.29±2.13* <sup>a</sup>
L-Carn	249.31±58.93 * <sup>a,b</sup>	16.31±0.35 <sup>*b</sup>
Vit C	212.50±54.32* <sup>a</sup>	15.31±0.79 <sup>*a</sup>
AM + L-Carn	215.75±13.25 <sup>*a,b</sup>	$15.94{\pm}0.43^{*a,b}$
AM +Vit C	218.86±17.41 <sup>*a,b</sup>	$15.48 \pm 0.57^{*a,b}$
ANOVA test	10.63	10.41
p-value	<0.001*	<0.001*

Data are expressed as means  $\pm$  SE (n=6) MDA: Malondialdehyde, CAT: catalase, AM: amiodarone, L-Carn: L-carnitine,Vit C: vitamin C. \*p value is significant if  $\leq 0.05$  a: means significant difference vs. control; b: significant difference vs. AM treated group.

### **Discussion:**

This study aims to investigate the pulmonary toxicity induced by amiodarone, the role of oxidative stress and the possible protective effects of L-carnitine and vitamin C as antioxidants in ameliorating amiodaroneinduced lung toxicity in adult male albino rats.

In the current study, the histopathological examination of AM-treated rats' revealed extensive pulmonary inflammation destroying the bronchiolar structure with most of the bronchiolar lumen and wall is infiltrated by neutrophils and pus cells with lymphoid follicles formation. In addition, AM-treated rats' lung sections stained with Masson's trichrome revealed extensive pulmonary interstitial fibrosis with focal atrophy of the bronchiolar epithelium and congested blood vessels.

Administration of LC and vitamin C ameliorated the histopathological changes in the lung tissues induced by amiodarone. Vitamin C was more protective than LC as regards the histopathological changes.

Al-Shammari et al. (2016) reported that AM- treated rats showed histopathological changes in the lungs in the form of interstitial capillary dilation. granulomatous inflammation, interstitial pneumonitis and thickened alveolar walls. Moreover. amiodarone induced mononuclear cells infiltration, severe pneumocytes degeneration, areas of consolidation with alveolar collapse, emphysematous air spaces and increased

collagen fibers deposition in rats' lungs (Gawad et al., 2018).

Hasan et al. (2016) suggested that oxidative stress plays a critical role in the pathogenesis of AM- induced lung toxicity. Increase in the production of ROS results in the oxidative damage to membrane lipids. Lipid peroxidation due to free radicals production damage results in to the pulmonary endothelium and can be measured by MDA. Catalase is one of the enzymatic antioxidant defense systems that are responsible for eliminating free radicals (Cherian et al., 2019).

In the current study, rats received amiodarone orally exhibited a marked increase in MDA and a significant decrease in CAT in the lung tissue homogenates as compared to those in the control group. These alterations in MDA and catalase levels could be attributed to oxidative stress.

These results are in agreement with Gado and Aldahmash (2013) who reported that catalase levels decreased significantly in AMtreated rats, suggesting oxidative stress mechanism in AM-induced lung toxicity.

The present experimental results revealed that rats receiving the antioxidants LC and vitamin C showed significant changes in the oxidative indices (MDA and CAT) in the lung homogenates in comparison to those obtained from the control group. Additionally, the histopathological examination of lung tissue revealed improvement in lung architecture that means antioxidants co-administered with amiodarone exert partial protective effect on amiodarone toxicity.

The results of the current study are in agreement with those obtained by El-Nahrawy et al. (2017) who reported that LC significantly increased the levels of antioxidant enzymes. Durukan et al. (2012) reported that vitamin C is effective in decreasing cellular cytotoxicity of amiodarone. Vitamin C is an enzyme cofactor and antioxidant that could inhibit oxidative stress (Viswanatha-Swamy et al., 2011).

In conclusion, amiodarone-induced pulmonary toxicity in rats following daily oral administration may be due to oxidative stress ending in severe lung toxicity as evidenced by an inflammatory reaction and severe fibrosis in lung tissues. Antioxidants LC and vitamin C could partially protect the lung against such toxic effects. Thus, co-administration of antioxidants with amiodarone may lead to the more widespread application of amiodarone.

### **References:**

- Al-Shammari, B., Khalifa, M. Bakheet, S. A. et al. (2016):"A mechanistic study on the amiodarone-induced pulmonary toxicity". Oxid. Med. Cell. Longev., Article ID 6265853, 10 pages http://dx.doi.org/10.1155/2016/6265853.
- Cherian, D.A., Peter, T., Narayanan, A., et al. (2019):" Malondialdehyde as a marker of oxidative stress in periodontitis patients". J. Pharm. Bioallied Sci., 11(Suppl 2):S297–S300.
- Durukan, A.B., Erdem, B., Durukan, E. et al. (2012):"May toxicity of amiodarone be prevented by antioxidants? A cell-culture study". J. Cardiothorac. Surg., 7:61 doi:10.1186/1749-8090.
- El-Nahrawy, W., Zaher, A. and Ali, S. (2017): "Therapeutic effects of Laser and L-carnitine against amiodarone-induced pulmonary toxicity in adult male rats". Trop. J. Pharm. Res., 16 (7): 1565-1571.
- Gado, A.M. and Aldahmash, B.A. (2013):"Protective effect of L-carnitine against amiodarone-induced lung toxicity in rats". Internet Toxicol., 10 : 1.
- Galaly, S., Abdul-Hamid, M., Mahmoud, H., et al. (2018): "Ameliorative effect of

grape seed and ginkgo biloba against pulmonary damage induced by amiodarone in male albino rats". J. Adv. Pharm. Edu. Res., 8(2):33-42.

- Gawad, F., Rizk, A., Jouakim, M., et al. (2018): "Amiodarone - induced lung toxicity and the protective role of vitamin E in adult male albino rat". Eur. J. Anat., 22 (4): 323-333.
- Hasan, H. F., Thabet, N. M. and Abdel-Rafei, M. K. (2016):" Methanolic extract of moringa oleifera leaf and low doses of gamma radiation alleviated amiodaroneinduced lung toxicity in albino rats". Arch. Biol. Sci., 68(1): 31-39.
- Higgins, C.P., Baehner, R.L., McCallister, J. et al. (1978): "Polymorphonuclear leukocyte species differences in the disposal of hydrogen peroxide (H2O2)". E.B.M., (158)3:478–481.
- Hill, A., Wendt, S., Benstoem, C. et al. (2018): "Vitamin C to improve organ dysfunction in cardiac surgery patientsreview and pragmatic approach". Nutrients, 10:974.
- Kaya, S.B., Deger, S., Hacievliyagil, S.S. et al. (2017): "Acute amiodarone toxicity causing respiratory failure". Rev. Assoc. Med. Bras., 63(3):210-212.
- Kinnula, V.L., Fattman, C.L., Tan, R.J. et al. (2005): "Oxidative stress in pulmonary fibrosis: a possible role for redox modulatory therapy". Am. J. Respir. Crit. Care Med., 172:417-422.
- Nacca, N., Bhamidipati, C.M., Yuhico, L.S., et al. (2012): "Severe amiodarone induced pulmonary toxicity". J. Thorac. Dis., 4(6):667–670.
- Ohkawa, H., Ohishi, N. and Yagi, K. (1979): "Assay for lipid peroxides in animal tissues by thiobarbituric acid reaction". Analytical Biochemistry, 95(2):351–358.

- Papiris, S.A., Triantafillidou, C., Kolilekas, L. et al. (2010): "Amiodarone: review of pulmonary effects and toxicity". Drug Saf. J., 33: 539-558.
- Samiei, F., Jamshidzadehb, A., Noorafshanc, A. et al. (2016): "Human placental extract ameliorates structural lung changes induced by amiodarone in rats". I.J.P.R., 15 (Special issue): 75-82.
- Sancar Baş, S., Türkyılmaz, I. B., Bolkent, S. et al. (2016): "The influence of vitamin U supplementation on liver injury of amiodarone-administered rats". IUFS. J. of Biol., 75(1): 1-10.
- Schwaiblmair, M., Berghaus, T., Haeckel, T., et al. (2010): "Amiodarone-induced pulmonary toxicity: an under-recognized and severe adverse effect?" Clin. Res.Cardiol., 99(11): 693–670.
- Shalan, M.G., Mostafa, M.S., Hassouna, M.M., et al. (2005):" Amelioration of lead toxicity on rat liver with vitamin C and silymarin supplements". Toxicology, 206 (1):1-15.
- Snyder-Talkington, B.N., Dong, C., Porter, D.W. et al. (2016): "Multi-walled carbon nanotube - induced pulmonary inflammatory and fibrotic responses and genomic changes following aspiration exposure in mice: a 1 year post-exposure study". J. Toxicol. Environ. Health, 79(8):352–366.
- Terruzzi, I., Montesano, A., Senesi, P. et al. (2019):" L-Carnitine reduces oxidative stress and promotes cells differentiation and bone matrix proteins expression in human osteoblast-like cells". BioMed. Research International, 2019(3):1-13.
- Vereckei, A. (2015): "The role of oxidative stress in amiodarone toxicity, in left ventricular dysfunction of hypertensive patients and heart failure with preserved

ejection fraction". Orv. Hetil., 156(47): 1921–1925.

- Viswanatha-Swamy, A.H., Wangikar, U., Koti, B.C. et al. (2011): "Cardioprotective effect of ascorbic acid on doxorubicininduced myocardial toxicity in rats". Indian J. Pharmacol., 43(5):507–511.
- Zaidel, E.J. (2019):"Amiodarone: Updated Review of its Current Usefulness". Arc. Clin. Exp. Cardiol., 1(1):102.
- Zickri, M.B., Aboul-Fadl, S.G. and Metwally, H.G. (2014): "Comparative study between intravenous and intraperitoneal stem cell therapy in amiodarone induced lung injury in rat". Int. J. Stem Cells, 7 (1): 103-114.

### دور الإجهاد المؤكسد في التسمم الرئوي الناجم عن الأميودارون في الفئران والتأثير الوقائي ل الـ كارنيتين وفيتامين ج

داليا السعيد مصطفى' ، منى يونس يوسف و نيرمين محمود إمام' ' قسم الطب الشرعي والسموم الإكلينيكية ، كلية الطب، جامعة المنصورة ' قسم الباثولوجي ، كلية الطب، جامعة المنصورة

هـذه الدراسة تهدف الى التحقق من دور الإجهاد المؤكسد في الآثار السمية على الرئتين الناتجة عن استخدام عقار أميودارون، وما إذا كان استخدام مضادات الأكسدة يمكن أن يقلل من هذه الآثار السمية. تم إجراء الدراسة على ٣٦ جرذ ذكر من سبراج داولي مقسمة إلى ست مجموعات متساوية، وتم إعطاء جرعات الأدوية لها بواسطة أنبوب معدي كل يوم لمدة ٧ أيام كما يلي؛ المجموعة الأولى: التي كانت تعتبر مجموعة ضابطة غير معالجة تحت نفس ظروف المختبر، تم إعطاؤها ماء مقطر، المجموعة الثانية: المجموعة المعالجة بالأميودارون التي تم إعطاؤها مادة أميودارون، (المجموعة الثالثة): أعطيت ال كانيتين، المجموعة الرابعة): فيتامين ج، (المجموعة الخامسة): أميارون ما المحتار، (المجموعة الثالثة): أعطيت ال

كشفت النتائج المرضية الحالية أن الأميودارون تسبب في تغيرات ملحوظة في الرئة تضمن ذلك حدوث التهاب في أنسجة الرئة تضمن ذلك حدوث التهاب في أنسجة الرئة بالإضافة إلى التليف الواسع. لوحظت زيادة في مستويات دلالات الاكسدة Malondialdehyde وخفض مستوى الكاتالاز (Catalase) المضاد للاكسدة في أنسجة الرئة في المجموعة التي أعطيت أميودارون.

استخدام ال-كارنيتين وفيتامين ج مع أميودارون يقلل من مدى تلف الرئة الناجم عن الأميودارون ويحسن من مستويات دلالات الاكسدة في الرئة. لذلك قد يكون لاستخدام هذه الأدوية دور في الوقاية من سمية الرئة الناجمة عن استخدام أميودارون.