

Investigation of Acanthocephalan parasites in some marine fishes as a bio-indicator for heavy metals pollution Heba I. Abdel-Mawla¹ and Maather M. El-lamie ²

- 1- Dept. of Fish Diseases and Management Animal Health Res. Institute (Ismailia Branch).
- 2- Fac. of Vet. Med., Suez Canal University Received: March 10, 2018; Accepted: March 29, 2018 Vol.8 (1):13-30

ABSTRACT

A total of 120 marine fish as (60 Siganus revulatus and 60 Mulloides flavolineatus) were collected from Suez Canal area at Suez Governorate to investigate the presence of acanthocephalan parasites and its relation with some heavy metals. Residues of lead (Pb), zinc (Zn), copper (Cu), cadmium, (Cd) and iron (Fe) were detected in water, acanthocephalan parasites and in the organs of infested and non-infested fishes (livers, gills, and musculature) of examined fishes using atomic the absorption The clinical picture of naturally spectrophotometer. infested fishes showed no pathognomonic signs except abdominal distension or emaciation in some fishes. Postmortem lesions were in pale liver and internal organs with presence of acanthocephalan in the opened viscera or perforated intestine. Some cases showed congestion in the liver with petechial hemorrhage. The total prevalence of infested fishes with acanthocephalans was 30%. The Acanthocephala were identified isolated as Neohydinorhynchus macrospinosus from S. revulatus 36.66 % and Echinorhynchus sp., Serrasentis sagittifer from M. flavolineatus 23.33%. The morphological descriptions of each isolated parasites were described.

The present study indicated that the average of heavy metal residues in organs of the infested fishes were lower than its residues in organs of the non-infested fishes. Also, the acanthocephalan parasites are able to accumulate heavy metals in their tissues higher than fish tissues and could be considered as a bio-indicator for heavy metals pollution besides being a competitor to fish organs for heavy metals accumulation.

The obtained results of heavy metals in the edible parts of the fish demonstrated at the safe levels for human consumption and its concentrations in the musculature are generally accepted by the worldwide enactment limits.

Key words: Marine fish - *Siganus revulatus – Mulloides flavolineatus* - acanthocephalan - bio-indicator - heavy metals - lead – cadmium- iron- pollution

Introduction

Acanthocephalans are a group of endoparasitic helminths found commonly in both marine and freshwater fishes. They are characterized by complex life cycle including arthropods as intermediate hosts and vertebrates as definitive or paratenic hosts. They cause pathological conditions in many fishes (**Nickol, 2006**). Attachment by the armed proboscis may cause mechanical damage which affects the architecture of the intestinal tissues and the digestive and absorptive efficiency of the fish. Heavy infections may cause obstruction of the gut and invasion or migration of the parasites to uncommon locations (**Sanil** *et al.*, **2010 and Sakthivel** *et al.*, **2014**).

Adult acanthocephalan infects fish (definitive hosts) belongs to four classes which are Palaeacanthocephala, Archiacanthocephala, Polyacanthocephala and Eoacanthocephala (Weber *et al.*, 2013). Heavy metals bioaccumulation in fish and subsequent distribution in organs is inter-specific. Moreover, many factors can affect metal uptake like age, sex, reproductive cycle, size, feeding behavior, swimming patterns and living environment (Zhao *et al.*, 2012).

Aquatic pollution is considered a big problem in many freshwater and marine environments as it negatively affects the health of the respective organisms. (Mouillot *et al.*, 2005 and Farombi *et al.*, 2007; Kaoud and El-Dahshan, 2010 and Noor El Deen *et al.*, 2011). The relationship between parasitism and pollution is not simple. It involves a double edged phenomenon in which infection by parasites may increase host susceptibility to pollutants or pollutants may result in an increase or decrease in parasite prevalence in fish, by impairing the immune response of the host. Heavy metals such as copper, lead, cadmium and more specifically mercury are harmful to most organisms even in very low concentrations. Pollutants may affect the intermediate or alternate hosts in the parasite life cycle and on free-living life cycle stages of parasite invasion.

Accumulation of heavy metals in fish by direct absorption from water through their gills and skin or by consumption of contaminated food then enter the fish's blood stream and then accumulated into their tissues, mainly liver and kidney where they are excreted and biotransformed or taken up by the food chain to consumers (Ju et al., 2012; Obaidat et al., 2015 and Mziray and Kimirei, 2016). So, fish consumption can be a major route for human exposure to heavy metals (Chen et al., 2010). Cadmium low levels may cause kidney severe exposure damage: while. causes carcinogenicity. nephrotoxicity, coronary atherosclerosis, reproductive disorder, and neurological disorders (Nawrot et al., 2010).

Therefore, the aim of the current investigation is to determine the role of the isolated acanthocephalans as bioindicator of heavy metals pollution.

Material and Methods

Fish: A total number of 120 a live marine fishes [60 *Siganus revulatus* (segana) and 60_*Mulloides flavolineatus* (barbony)] were collected randomly from different places in Suez Canal area at Suez Governorate. They were transferred to the laboratory of Fish Diseases and Management Department, Faculty of Vet. Medicine, Suez Canal Univ. in plastic bags partially filled with their natural water in a short period of time according to **Langdon and Jones (2002).**

Clinical picture: Clinical and Post-mortem examinations of fishes were carried out to detect any abnormalities by naked eyes. Internal organs were thoroughly examined with the help of a stereoscopic dissecting microscope according to **Noga (2010)**.

Parasitological examination: The freshly recovered acanthocephalan parasites were refrigerated overnight to extend the proboscis. Then they were fixed in alcohol-formalin-acetic acid (AFA). The specimens stained with Semichon's aceto-carmine, dehydrated through an ethanol series, cleared in clove oil, then got rid of oil by xylene and mounted in Canada balsam (**Pritchard and Kruse, 1982**). Identification of the isolated acanthocephalan was performed according to **Youssef and**

Derwa (2005), El-Lamie (2007), Bayoumy *et al.* (2008), Abdel-Mawla & Abo-Esa (2011), Al-Zubaidy and Mhaisen (2012), Abdel-Ghaffar *et al.* (2014) and Sakthivel *et al.* (2014).

Water samples preparation for heavy metals measurements: Four water samples were collected from the same locality of fish capture, kept refrigerated and transferred cold to the laboratory for analysis. 5 ml of concentrated Nitric acid was added to 250 ml of water sample at the time of analysis and evaporated to 25 ml. The concentrate was transferred to a 50 ml flask and diluted to the mark with distilled deionized water (**Parker, 1972**).

Fish samples preparation for heavy metals measurements: Fishes were dissected to get gills, liver and muscle, kept frozen until heavy metals analysis. To the dried sample, add 2 ml. HNO3 and swirl. Evaporate carefully just to dryness on hot plate, transfer to cooled furnace, slowly raise temp. to 450°C-500°C and hold at this temp. for 1 hour. Add 10 ml of 1N HCl and dissolve ash by heating cautiously on a hot plate. Transfer to 25 ml volumetric flask and add HCl as necessary. Cool and dilute with deionized water to volume then stored at 4°C until analysis (Official Methods of Analysis, 1980).

Parasites preparation for heavy metals determination: Samples were weighted (around 100–150 mg wet weight) and digested in Teflon vessels with 2 ml HNO3 and 1 ml H2O2 at 90 °C in an oven and left overnight, according to the method mentioned by **Brázová et al. (2012).** After the complete digestion, samples were diluted with 30 m of Milli-Q water and then analyzed for trace elements by the mentioned instrument.

Different investigated heavy metals in acanthocephala parasite and in the different fish organs were measured with Atomic Absorption Spectrophotometer (Model Thermo Electron Corporation, S. Series AA Spectrometer, UK,) at central lab of Faculty of Agriculture, Suez Canal University

Results and Discussion

<u>Clinical and Postmortem findings</u>: The naturally infested fishes were apparently healthy and no pathognomonic signs except abdominal distension or emaciation in some fishes (**Plate 1: A&B**). The postmortem findings showed paleness in liver and the internal organs with presence of acanthocephalan in the opened viscera or perforated intestine. Some cases showed congestion in the liver with petechial hemorrhage (Plate 1: C&D). These postmortem findings are similar to that recorded by El-Lamie (2007), Abdel-Mawla and Abo-Esa (2011) and Salah Eldeen *et al.* (2014).

Parasitological finding:

Phylum: Acanthocephala Family: Neohydinorhynchidae Genus: Neohydinorhynchus

Species: *Neohydinorhynchus macrospinosus* Amin and Nahhas (1994)

It isolated from the intestine of infested *Siganus revulatus* revealed cylindrical body with widest part near the middle and gradually tapering anteriorly and posteriorly. Proboscis is barrel shaped with 9-11 rows of 5 hooks on each row. 4 cement glands arranged in pairs one after the other. Proboscis receptacle was double walled while Leminisci were enclosed in membranous sac. Male reproductive system occupied up to two-thirds of trunk. Testes were spherical to ovoid in shape and tandem in position. Gravid uterus was filled with eggs (Plate 2: A, B, C, D &E). This description was coincided with that recorded by Youssef and Derwa (2005), El-Lamie (2007) and Abdel-Mawla & Abo-Esa (2011).

Family: Echinorhynchidae

Genus: Echinorhynchus

Species: Echinorhynchus sp.

It isolated from the intestine of infested *Mulloides flavolineatus*. All worms had a milk-white color, the sex of adult Echinorhynchus sp. clearly distinguishable. The trunk elongate, Proboscis cylindrical, stout, claviform, densely armed with numerous rows of strongly recurved hooks, which vary in size according to their position. Worms' possess 18-19 longitudinal rows, with 4 hooks per row in male, two elliptical testes. Female usually larger, possess 14- 18 longitudinal rows, with 6-10 hooks per row. The body cavity of the female filled with fusiform shape eggs, (Plate 2: F, G, H, I and J). This description agrees with that described by Bayoumy *et al.* (2008), Sakthivel *et al.* (2014).

Family: Rhadinorhynchidae

Subfamily: Serrasentinae Species: Serrasentis sagittifer

It isolated from the intestine of infested *Mulloides flavolineatus*. Body was cylindrical, elongated and creamy white in color, proboscis club-shaped, broad at its anterior part, narrowed towards its posterior, and covered with numerous uniform spines arranged longitudinally. Spines were triangular, arrow shaped, the proboscis is followed by a short spineless neck region followed by the body proper (trunk) which is supported by multiple combs of spines (16–24 incomplete rows) on its ventral surface. The proboscis of the male was long and at the widest point. Trunk was spinose at its anterior part. Testes were ovoid, tandem in position, Body of the female worm was larger than that of the male. Vagina was surrounded by two pairs of vaginal muscles with the uterus having a conical shape (**Plate 2: K & L**). This description agrees with that described by **Al-Zubaidy and Mhaisen (2012) and Abdel-Ghaffar et al. (2014).**

Prevalence of the isolated parasites:

The total prevalence of acanthocephala in the examined marine fishes was 30%. This result was higher than that reported by **Al-Zubaidy and Mhaisen (2012)** who recorded that the total prevalence was 13.1% in some marine fishes.

Table (1) showing that the prevalence of *Neohydinorhynchus* macrospinosus isolated from Siganus revulatus was 36.66%. This was nearly similar to the results obtained by Abdou and Mahfouz (2006) which was 33% Sclerocollum rubrimaris acanthocephala from Siganus luridus and Salah Eldeen et al. (2014) 38% Sclerocollum sp. from Siganus revulatus. It was higher than that obtained by Youssef and Derwa (2005), El-Lamie (2007), Abdel-Mawla and Abo-Esa (2011) who recorded the prevalence in siganid fish was 5.6%, 15% and 12.6% respectively. Meanwhile, it was less than that obtained by Abdou and Mahfouz (2006) who recorded the same prevalence of Sclerocollum sp infested Siganus rivulatus and *Centropristis filamentosus* from the Red Sea was 59 %.

The prevalence of Acanthocephala (Echinorhynchus sp and *Serrasentis sagttifer*) from *Mulloides flavolineatus* was 23.3% which nearly the same results recorded by **El-Ashram and Shager (2008)** 25% *Serrasentis sagttifer* from *Scombermorus maculates* and **Al**-

Zubaidy and Mhaisen (2012) 24% from *Pomadasys argenteus* fish. Meanwhile, higher than that obtained by **Bayoumy et al. (2008)** 16.2% *Echinorhynchus gadi from Mullus surmuletus*, **Abdel-Mawla and El-Ekiaby (2012)** 7% from Seabass fish and **Debenedetti et al.** (2013) 3% *Echynorhynchus gadi* from *Mullus barbatus*, **Öztürk and Yeşil (2017)** 1.21% *Acanthocephaloides irregularis* from Red Mullet and lower than that obtained by **Abo-Esa (2007)** 35% *Serrasentis sagttifer* from *Mullus barbatus* and **Abdel-Ghaffar et al (2014)** 57.14 % *Serrasentis sagttifer* from gilthead Sea bream. This variation in prevalence may be attributed to the unequal samples, difference of fish species, species of parasites and different sites from which samples collected as well.

Table (2) showing heavy metals concentration (mg/l) in water. Cadmium concentration was 0.0002 and 0.0003 mg/l in two samples and not detected in the others. Lead concentration in one sample was 0.0049 and not detected in the rest. The average of Pb, Zn, Cu, Cd and Fe concentrations were 0.0012, 0.0148, 0.0049, 0.0001and 0.0227 mg/l, respectively. All investigated metals were lower than the permissible limits mentioned by **WHO (2011).**

Table (3) showing that there were no Pb residues detected in all investigated organs except in infected gills of *Siganus revulatus*. The absence of lead from different investigated fish organs may be due to the much decreased pb concentrations in water. Similar result obtained by **Victor** *et al.* (2012) who reported that pb concentrations in muscles, gills and livers increased as its concentration in the surrounding medium increase. EOS (1993) recommended 2 mg/Kg in fish muscle and WHO (2011) recommended 25 μ g/kg body weight/day for an adult daily intake; consequently, there were no health risk on the consumption of the edible muscles of *S. revulatus* and *M. flavolineatu* but there main risk in bioaccumulation of heavy metals in edible muscles.

Zn concentrations in livers, gills and musculature of the infested fishes were lower than its concentrations in the non-infested organs. Zn residues in different investigated organs in both infested and non-infested organs had the order: livers > muscles > gills (El-Moselhy *et al.*, 2014). The obtained results showed that Zinc values in examined fishes were lower than the acceptable concentration (50 mg/kg) as mentioned by FAO (1983), (40 mg/kg) EOS (1993) and according to

WHO (2011) which recommended that daily intake for an adult is 1 mg Zn/kg of body weight/day, so a normal consumption of these fish species considered quite safe for human.

Copper concentrations in the infested fish among different organs were lower than its concentrations in the non-infested ones. Among different organs, Cu in both infested and non-infested organs followed the order: liver > gills > muscles. Similar results were observed by El-Moselhy *et al.* (2014), Omayma *et al.* (2015). All Copper concentrations that detected in the edible muscles during the present work was below the permissible concentration (20 mg/kg) mentioned by FAO (1983), and (20 mg/kg) EOS (1993) so they quite safe for human consumption.

There was no detected cadmium in infested fish. On the other hand, liver and musculature of non-infested fishes had some cadmium residues (**Table, 3**). There were no health risk on the consumption of the edible muscles of the fish, where the permissible cadmium concentration mentioned by **FAO** (**1983**) and **EOS** (**1993**) are 0.5 mg/kg.

Concerning Fe values in the non-infested organs were higher than its values in the infested one. Average iron in both infested and noninfested organs followed the order: liver > gills > muscles. The concentration were below the permissible limits (30 mg/kg) mentioned by **EOS** (1993) and WHO (2011) who reported that the recommended daily intake for an adult is: up to 50 mg Fe/day. So, a normal daily diet including this fish species poses no health risk to consumer.

The obtained results noticed that the bioaccumulation of different metals in different organs was higher in non-infested fishes in comparison to infested fish with acanthocephalan. Similar results were obtained by Shahat *et al.* (2011) with acanthocephalan and nematodes, Baruš *et al.* (2012) with cestodes and Hassan *et al.* (2017) who reported that the heavy metals exhibit a significant decrease in fish tissues infested with helminthes. The liver was the target organ for Cu, Zn and Fe accumulation (Zhao *et al.*, 2012 and El-Moselhy *et al.*, 2014). The lowest residues of all investigated metals were in musculature of fish may be attributed to muscle is generally not an active tissue and considered to have a weak accumulating potential (Saeed and Mohammed, 2012; Baruš *et al.*,

2012; El-Moselhy et al., 2014; Abdel-Mawla and Shalaby, 2014 and Omayma et al., 2015).

Heavy metal residues were higher in the isolated acanthocephalan than organs of the same infested fishes. Similar results detected by **Tekin-Özan and Kir (2007), Baruš** *et al.* (2012) and **Hassan** *et al.* (2017) who revealed that parasite could be used as an indicator of the metal pollution and at the same time could also minimize the bioaccumulation of heavy metals in fish tissues. Even the parasites minimize the bioaccumulation of heavy metals in fish tissues but presence of the parasites itself are repulsive to the consumers.



Plate (1): A: Macroscopic appearance of *Siganus revulatus* showing abdominal distention, B: slight abdominal distention in *M. flavolineatus*. C: congested liver with petechial hemorrhage and pale viscera of *S. revulatus*. D: paleness in liver and intestine with presence of acanthocephalan in the opened viscera of *S. revulatus*.

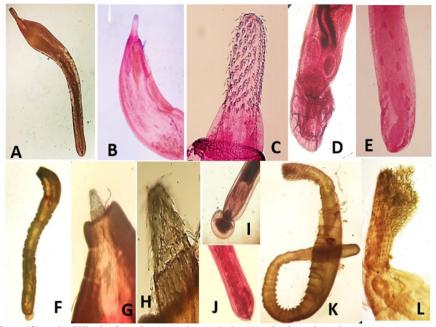

Plate (2): A: Whole female Acanthocephala (*Neohydinorhynchus macrospinosus*) by Dissecting microscope **B**: anterior part showed the two Leminisci. X100 **C**: high magnification of thorny proboscis with hooks rows. X400 **D**: male posterior end. X400 **E**: female posterior end. X400 **F**: whole male Acanthocephala Echinorhynchus sp. by Dissecting microscope **G**: anterior portion showed the two Leminisci. X100 **H**: high magnification of thorny proboscis with hooks. X400 **I**: male posterior end. X400 **J**: female posterior end. X400 **K**: whole male *Serrasentis sagittifer* by Dissecting microscope **L**: anterior portion showed thorny proboscis with hooks. X100.

Fish species	Total No of Exam	Total No of infest.	% of infest.	Acanthocephala species	Intensity of acan. /fish
Siganus revulatus (Segana)	60	22	36.66	- Neohydinorhynchus macrospinosus	2-8
<i>Mulloides flavolineatus</i> (barbony)	60	14	23.33	- Echinorhynchus sp -Serrasentis sagittifer	1-3
Total	120	36	30	0.7	

 Table (1): The prevalence of the isolated acanthocephala from

 different marine fishes

Reading	Pb	Zn	Cu	Cd	Fe
1	ND	0.024	0.0026	0.0002	0.0126
2	0.0049	0.0116	0.0063	ND	0.0234
3	ND	0.0123	0.0067	ND	0.0301
4	ND	0.0115	0.0041	0.0003	0.0246
average	0.0012	0.0148	0.0049	0.0001	0.0227
PL	0.01	No health- based guidline value has been recorded	2	0.003	No health- based guidline value has been recorded

Table (2):Heavy metal concentrations (mg/l) in the collected water samples from Red Sea

PL: permissible limits (mg/l) according to WHO (2011)

ND: Not Detected.

Table (3): Residues of some heavy metals (ppm) in different investigated organs and musculatures of
Siganus revulatus, Mulloides flavolineatus and Acanthocephalan parasite.

Fish sp.	Organs	Fish	Pb (mg/kg)	Zn (mg/kg)	Cu (mg/kg)	Cd (mg/kg)	Fe (mg/kg)
Siganus revulatus	Livers	Infested	0	0.6892	0.4287	0	16.9505
		Not infested	0	4.4110	4.7371	0.0075	26.5018
	Gills	Infested	0.0052	0.1179	0.0371	0	1.9247
		Not infested	0	0.2289	0.2459	0	4.0294
	Muscles	Infested	0	0.2855	0.0585	0	0.3819
		Not infested	0	0.3885	0.1115	0.0012	2.7347
Neohydinorhynchus macrospinosus		Average	0.006	5.0328	5.6314	0.0085	27.345
	Livers	Infested	0	0.3034	0.3245	0	15.7435
		Not infested	0	3.487	2.9108	0.005	24.2833
Mulloides sp.	Gills	Infested	0	0.0902	0.0371	0	1.9247
munotaes sp.		Not infested	0	0.1528	0.2647	0	3.7534
	Muscles	Infested	0	0.1357	0.0085	0	0.3819
		Not infested	0	0.3885	0.2151	0.0007	2.3107
Echinorhynchus sp		Average	0	4.0215	3.0135	0.007	25.0215
Maximum acceptable* concentrations			0.025	1	0.025	0.5	50

Maximum acceptable* concentrations: mg/kg for Cd (FAO, 1983), EOS (1993) and as recommended daily intake (mg/kg of body weight) as WHO (2011) for the other elements.

References

- Abdel-Ghaffar, F.; Morsy, K.; Abdel-Gaber, R.; Mehlhorn, H.; Al Quraishy, S. and S. Mohammed (2014): Prevalence, morphology, and molecular analysis of *Serrasentis sagittifer* (Acanthocephala: Palaeacanthocephala: Rhadinorhynchidae), a parasite of the gilthead Sea bream *Sparus aurata* (Sparidae). Parasitol. Res., 113:2445–2454.
- Abdel-Mawla, I. Heba and Abo-Esa, F. Jihan (2011): The most common parasitic diseases in *Siganus revulatus* in Suez Canal area. The Egyption Vet. Med. Assoc., 71(1): 257-270.
- Abdel-Mawla, I. Heba and El-Ekiaby, T. Walaa (2012): Some studies on parasitic infection among *Morone labrax* (Seabass fish) as bio-indicator of environmental conditions. Egyptian Journal for Aquaculture, 2 (3):1-15.
- Abdel-Mawla, I. Heba & Shalaby, I. Naglaa (2014): Some studies on monogeniasis and its relation to some heavy metals levels in *Scoberomorus commerson* from Red sea. Abbassa Int. J. Aqua., 7 (1): 225 - 248
- Abdou, N.E. and Mahfouz, M.E. (2006): Ultrastructural and genetic diversity studies of two Sclerocollum (Acanthocephala) sp. Infecting siganid and lutianid fishes from Red Sea, Egypt. J.Egypt. Soc. Parasitol. Dec; 36 (3), 1035-56.
- Abo-Esa, F. K. Jihan (2007): Helminth parasites in Barbony *Mullus barbatus* fish with reference to public health hazards. Egypt. J. Aquat. Biol. & Fish., 11(3): 127-137.
- Al-Zubaidy, A.B. and Mhaisen, F.T. (2012): A record of two species of Acanthocephala (Echinorhynchida: Rhadinorhynchidae) from Red Sea fishes, Yemeni coastal waters. Mesopot. J. Mar. Sci., 27 (1): 15 – 28
- Amin, O.M. and Nahhas, F.M. (1994): Acanthocephala of marine fishes of Fiji Islands, with descriptions of *Filisoma longcementglandatus* n. sp., *Neorhadinorhynchus macrospinosus* n. sp.(Cavisomidae), and gravid females of *Rhadinorhynchus johnstoni*; and keys to species of genera Filisoma and Neorhadinorhynchus. J. Parasitol., 80(5):768-76.
- Baruš, V.; Šimková, A.; Prokeš, M.; Peňáz, M. and Vetešník, L. (2012): Heavy metals in two host-parasite systems: tapeworm vs. fish. Acta Vet. Brno., 81: 313–317

- Bayoumy, M. E.; Abd El-Monem, S. and Ammar, A. K. (2008): Ultrastructural study of some helminth parasites infecting the Goatfish, *Mullus surmuletus* (Osteichthyes: Mulldae) from Syrt coast, Libya. Nature and Science, 6(2): 51-63.
- Brázová, T.; Torres, J.; Eira, C.; Hanzelová, V.; Miklisová D.and Šalamún, P. (2012): Perch and its parasites as heavy metal biomonitors in a freshwater environment: the case study of the Ružín water reservoir, Slovakia. Open access Journal on the science and technology of sensors and biosensors (12):3068-3081, ISSN 1424-8220.
- Chen, C.; Chou, W. C.; Chen, W. Y. and Liao, C. M. (2010): Assessing the cancer risk associated with arsenic contaminated seafood. Journal of Hazardous Material, 181(1–3): 161–169.
- **Debenedetti, A.L.; Madrid, E. and Fuentes, M.V. (2013):** Study of helminth parasites in the red mullet, *Mullus barbatus*, from the Mediterranean Sea and acquired in greater València, Spain. Rev. Ibero-Latinoam. Parasitol; 72 (2): 118-123.
- **EOS (Egyptian Organization for Standardization) (1993):** Egyptian standard , maximum levels for heavy metal concentrations in food. ES 2360-1993,UDC: 546.19:815.
- El-Ashram, A. M. M. and Shager, G. E. (2008): Studies on enteric parasitic diseases caused by prevailing helminthes among some marine fishes from the Red Sea. Abbassa Int. J. Aqua; 16: 415 444.
- **El-Lamie M. Maather (2007):** Studies on the parasitic diseases in some marine fish. Ph. D. Thesis, Fac. of Vet. Med., Dept. of Fish Diseases and Management, Suez Canal University.
- El-Moselhy, Kh. M.; Othman, A.I.; Abd El-Azem, H. and El-Metwally, M.E.A. (2014): Bioaccumulation of heavy metals in some tissues of fish in the Red Sea, Egypt. Egyptian journal of basic and applied sciences 1: 97 -105.
- **FAO** (1983): Compilation of legal limits for hazardous substances in fish and fishery products. FAO Fishery Circular. 464: 5-100.
- Farombi, E.O.; Adelowo O.A. and Ajimoko Y.R. (2007): Biomarkers of oxidative stress and heavy metal levels as indicator of environmental pollution in African catfish (*Clarias gariepinus*) from Nigeria, Ogun River. International Journal of Environmental Research and Public Health 4: 158-165.
- Ju, Y. R.; Chen, W. Y. and Liao, C. M. (2012): Assessing human

exposure risk to cadmium through inhalation and seafood consumption. Journal of Hazardous Material, 227–228 and 353–361.

- Hassan, A.; Moharram, S. and El- Helaly H. (2017): Role of parasitic helminths in bioremediating some heavy metal accumulation in the tissues of *lethrinus mahsena*, Turkish Journal of Fisheries and Aquatic Sciences 18: 435-443
- Kaoud, H.A. and El-Dahshan A.R. (2010): Bioaccumulation and histopathological alterations of the heavy metals in *Oreochromis niloticus* fish. Nature and Science.8 (4): 1 47-156.
- Langdon, J. and Jones, B. (2002): Design and implementation of health testing protocols for fish with special reference to sample size, test sensitivity and specificity, predictive value and risk. Australian Standard diagnostic techniques for fish diseases.
- Mouillot, D.; George-Nascimento, M. and Poulin, R. (2005): Richness, structure and functioning in metazoan parasitic communities. OIOS, 109: 447 – 460.
- Mziray, P.K.; and Kimirei, I.A. (2016): Bioaccumulation of heavy metals in marine fishes (*Siganus sutor*, *Lethrinus harak*, and Rastrelliger kanagurta) from Dar es Salaam Tanzania. Regional Studies in Marine Science, (7), 72-80.
- Nawrot, T. S.; Staessen, J. A.; Roels, H. A.; Munters, E.; Cuypers, A.; Richart, T.; Ruttens, A.; Smeets, K.; Clijsters, H. and Vangronsveld, J. (2010): Cadmium exposure in the population, from health risks to strategies of prevention. Biometals, 23(5), 769– 782.
- Noor El Deen, A. I. E; Shalaby S. I. A. and Zaki M. S. (2011): Field study on Cadmium pollution in water and Crustacean gill parasites in freshwater cultured *Tilapia zilli* fish. Life Science Journal, 8(2):599 -605.
- Nickol, B.B. (2006). Phylum Acanthocephala, In: Woo, P.T.K. (Ed.), Fish Diseases and Disorders, Second Edition. : Protozoan and Metazoan Infections, I (444–465). CAB International, Wallingford, UK.
- **Noga, E.J. (2010):** Fish disease Diagnosis and Treatment. Mosbyyearbook, Inc. Watsworth Publishing Co., USA. 2nd edition.
- Obaidat, M.M.; Massadeh, A. M.; Al-Athamneh, A.M. and Jaradat, Q.M. (2015): Heavy metals in fish from the Red Sea, Arabian Sea, and Indian Ocean: effect of origin, fish species and

size and correlation among the metals. Environ Monit Assess 187: 218.

- Official Methods of Analysis of the Association of Official Analytical Chemists (1980): Atomic absorption method for fish. 13th ed., p. 399.
- **Omayma E. A., Sawsan A. M. and Nazik A. F. (2015):** Evaluation of heavy metals Accumulated in some aquatic species collected along the Suez Refineries to El-Sokhna Area. Int. J. Pharm. Sci. Rev. Res., 34(2): 143-156
- Öztürk T. and Yeşil A. (2017): Metazoan parasite fauna of the Red Mullet, *Mullus barbatus* ponticus Essipov, 1927 in the Sinop Coasts of the Black Sea. Turkish Journal of Fisheries and Aquatic Sciences 18: 153-160
- **Parker, R.C. (1972):** Water analysis by atomic absorption spectroscopy. Varian techtron, Switzerland. In : E.I. Adeyeye (Editor), determination of trace heavy metals in Illisha African fish and in associated water and sediment from some fish ponds. Int. J. Environ. Stud. 45: 231-238.
- Pritchard, M. H., and Kruse, G. O. (1982): The collection and preservation of animal parasites. Tech. Bull. No.1, Harold W. Manter Laboratory. Univ. Nebraska Press, Lincoln, 141.
- Saeed, S. M. and Mohammed, M. A. (2012): Influence of physicochemical characteristics of water on metals accumulation in water and *Tilapia zillii* in habiting different habitats in Egypt. J. of the Arab. Aquacul. Soc. 7(1):29-50.
- Shahat, M.A.1; Amer, O.S.O.; AbdAllah, A.T., Abdelsater, N. and Moustafa, M.A. (2011): The distribution of certain heavy metals between intestinal parasites and their fish hosts in the River Nile at Assuit Province, Egypt. The Egyptian J. of Hospital Med. 43: 241 – 257
- Sakthivel, A.; Selvakumar, P. and Gopalakrishnan A. (2014): Acanthocephalan (Echinorhynchus sp.) infection of yellowfin tuna (*Thunnus albacares*) from Nagapattinam, south east coast of India. Journal of Coastal Life Medicine; 2(8): 596-600.
- Sanil, N.K.; Asokan, P.K.; Lijo John and Vijayan, K.K. (2010): Pathological manifestations of the acanthocephalan parasite, Tenuiproboscis sp. in the mangrove red snapper (*Lutjanus argentimaculatus*) (Forsskål, 1775), a candidate species for

aquaculture from Southern India. Aquaculture, 310:(259-266), Issues 3-4.

- Salah Eldeen, Y.M.H; Idris, O. F.; Sabahelkhier, M.K. and Abdelhaleem, M. I. (2014): Histopathological alterations in small intestine of rabbit fish (*Siganus rivulatus*) infected by helminth parasite (Sclerocollum sp.), red sea coast, sudan. International Journal of Environment, 3:(216-228), Issue 2:
- Tekin-Özan, S. and Kır, İ. (2007): Accumulation of Some Heavy Metals in Raphidascaris acus (Bloch, 1779) and Its Host (Esox luciusL., 1758). Türkiye Parazitoloji Dergisi, 31 (4): 327-329.
- Victor, K.; Patience, A. and Oluwatoyin, A. J. (2012): accumulation of lead in the tissues of freshwater catfish *Clarias gariepinus* exposed to static nominal concentrations of lead nitrate. Agric Biol. J. N. Am., 3(12):510-515.
- Weber M., Wey-Fabrizius Alexandra R., Podsiadlowski L., Witek A., Schill Ralph O., Sugár L., Herlyn H. and Hankeln T. (2013): Phylogenetic analyses of endoparasitic Acanthocephala based on mitochondrial genomes suggest secondary loss of sensory organs. Molecular Phylogenetics and Evolution 66:182-189.
- WHO (World Health Organization) (2011): Guidelines for drinking-water quality 4th ed. WHO Library Cataloguing-in-Publication Data.
- Youssef, M. Eman and Derwa, H.I. (2005): Round and spiny headed worms infection among some marine fishes in Ismailia Province. Egypt Vet. Med. Soc. Paras.J., 11 (2):438-444
- Zhao, S.; Feng, C.; Quan, W.; Chen, X.; Niu, J. and Shen, Z. (2012): Role of living environments in the accumulation characteristics of heavy metals in fishes and crabs in the Yangtze River Estuary, China. Mar. Pollut. Bull., 64:1163-71.

استبيان الاصابة بديدان الاكانتوسيفيلا في بعض الأسماك البحرية كمؤشر حيوي للتلوث بالمعادن الثقيلة * د. هبه إبراهيم عبد المولى –** د. مآثر محمد منير اللمعي قسم امراض الأسماك معهد بحوث صحه الحيوان – فرع الاسماعيلية ** قسم امراض الأسماك كليه الطب البيطري – جامعه قناة السويس الملخص العربي

أجريت هذه الدراسة على ١٢٠ سمكه بواقع ٦٠ سمكة من أسماك السيجان و٢٠ سمكة من أسراك السيجان و٢٠ سمكة من البربوني) , و التى تم تجميعها عشوائياً من منطقه قناه السويس فى محافظة السويس لإستبيان وجود الديدان الرأس شوكية وعلاقتها ببعض المعادن الثقيلة. كما تم قياس تركيزات كلا من الرصاص(Pb) والزنك (Cn) والنحاس(Cd) والكادميوم (Cd) والحديد (Fe) في عينات المياه وطفيليات الأكانثوسيفيلا و أعضاء الأسماك المصابة والغير مصابة (الكبر والكبر والكبر والعضات الأكانثوسيفيلا و أعضاء الأسماك المعادن الثويل و المحابة والغير

أسفر الفحص الاكلينكي للأسماك المصابة انها سليمة ظاهريا وعدم وجود علامات مرضيه مميزة بإستثناء انتفاخ طفيف فى البطن أو هزال فى بعض الأسماك. الصفة التشريحية للأسماك كانت عباره عن شحوب فى الكبد والأعضاء الداخلية مع وجود الديدان الرأس شوكية في الأحشاء أو الأمعاء. بعض الأسماك يظهر عليها احتقان فى الكبد ونقط نزفية.

كان معدل الإصابة الكلية بالديدان الرأس شوكية ٣٠٪. وكانت الأكانثوسيفيلا المعزولة هى نيور هايدينورينكس ماكروسبينوسس من أسماك السيجان بنسبه إصابه ٣٦,٦٦% و إكينورينكس سبيسز و سير اسينتس ساجيتيفير من أسماك البربوني بنسبه ٣٣,٣٣%. كما نوقشت الصفات المور فولوجية لكل الطفيليات المعزولة.

أشارت الدراسة الحالية إلى أن متوسط متبقيات المعادن الثقيلة في أعضاء الأسماك المصابة كان أقل من بقاياها في أعضاء الأسماك غير مصابة . طفيليات الأكانثوسيفالا قادرة على ان تراكم المعادن الثقيلة في أنسجتها بنسبه أعلى من أنسجة الأسماك و يمكن اعتبار هذا مؤشرا بيولوجيا لتلوث المعادن الثقيلة إلى جانب كونه منافسا لأعضاء الأسماك لتراكم المعادن الثقيلة .

أشارت النتائج التي تم الحصول عليها من المعادن الثقيلة في الأجزاء الصالحة للأكل من الأسماك إلى مستويات آمنة للاستهلاك الادمى وتركيز اتها في العضلات عامه مقبولة من قبل حدود التشريعات الدولية مع الاهتمام بحاله الاصابه بالطفيليات فى الاسماك من عدمه طبقا لبروتوكول صحه وسلامه الغذاء المصري التى لاتسمح بتداول او عرض او استهلاك أسماك مصابة بالطفيليات بلحومها.