Hepatoprotective Impact of *Chlorella vulgaris* Powder on Deltamethrin Intoxicated Rats

Sawsan M.A. Elsheikh, Azza A.A. Galal and Rehab M.A. Fadil^{*} Pharmacology Department, Faculty of Veterinary Medicine, Zagazig University, 44511, Egypt

Article History: Received: 5/1/2018 Received in revised form: 20/1/2018 Accepted: 30/1/2018

Abstract

This study was conducted to evaluate the possible protective impact of *Chlorella vulgaris* (*C. vulgaris*) on liver tissues of adult male albino rats intoxicated with deltamethrin (DLM). Thirtytwo adult rats were divided into four equal groups. The control group was orally administered 0.5 mL normal saline once daily for eight weeks. The second (*Chlorella* group (CV)) and third (Deltamethrin group (DLM)) groups, were orally received 50 mg *C. vulgaris* powder/kg BW and deltamethrin 3 mg/kg BW once daily for eight weeks respectively, while the fourth group was orally received CV and DLM together, with the same previous mentioned doses and duration. DLM treated group induced a significant elevation of serum alanine aminotransferase (ALT) and alkaline phosphatase (ALP) activities. Liver oxidant/antioxidant status was altered due to DLM intoxication. Meanwhile, *C. vulgaris* powder normalized the changes of ALT and ALP activities. Moreover, it improved oxidant/antioxidant status of the liver related to DLM intoxication. *C. vulgaris* supplementation could overcome the DLM-induced hepatotoxicity through eliminating the oxidative tissue injuries.

Keywords: Chlorella vulgaris, Deltamethrin, Liver, Rat.

Introduction

Deltamethrin (DIM) is a type II synthetic pyrethroid, that inhibits humoral and cellular immune responses [1], causes thymic atrophy in mice [2], hepatotoxicity [3], hypertrophy of liver cells, significant increase in koopfer cells, blood circulation disorder and focal necrosis [4,5]. It generates the free radical that may induce oxidative stress [6]. The importance of dietary antioxidants and their benefits in the health and disease have been attracted great interest [7]. Using synthetic antioxidants they decreased because promote the carcinogenesis and consumer rejection of the synthetic food additives [8]. So, there is a current interest to find out new and safe antioxidants from natural sources such as plant material to decrease the damage of the living cells [9].

Chlorella vulgar (C. vulgaris) is considered as a potential source for healthy food that containing" proteins, essential amino acids, carbohydrates, dietary fibers, fatty acids, nucleic acids, vitamins, growth factors, minerals and chlorophyll" [10]. Algae of *Chlorella is* considered one of the oldest organisms on earth due to its sphere form and very stable cell wall. The nutritional value of CV was determined in 1950's - 1960's [11] and its proteins include all essential amino acids required for human growth and health [12]. Moreover, it is considered a functional whole food with lower cholesterol due to it provides large amounts of minerals, vitamins, and dietary fibers [13]. Chlorella vulgaris protects specifically against the immunosuppressive effect of stress and gastric ulcer formation [14]. Furthermore, it showed an anti-inflammatory, immune-modulatory, hepatoprotective, antidiabetic, antihypertensive and anticancer activities [15-17]. The increasing use of deltamethrin encouraged the researchers to reduce its deleterious effect in the environment. Therefore, the present work was conducted to evaluate the potential protective effect of Chlorella vulgaris powder on deltamethrin-induced hepatotoxicity in albino male rats.

Materials and methods

Experimental animals and study protocol

The study was approved by the Committee of Animal Welfare and Research Ethics, Faculty of Veterinary Medicine, Zagazig University, Egypt. The present work was conducted on 32 adult male albino rats weighing 140-180 g, collected from the Experimental Research Animal Unit, Faculty of Veterinary Medicine, Zagazig University, Egypt. They were kept in metal cages and fed on standard pelleted diet. Water was supplied ad-libitum allover the study and the rats were left two weeks for adaptation. Rats were randomly divided into four groups. Group I (Control group), was orally administrated 0.5mL normal saline once daily for 8 weeks. Group II (CV), was orally received 50 mg C. vulgaris powder/kg BW per day for 8 weeks (dried green powder (C. vulgaris) collected from Feed Crop Department, Crop Research Institute. Agricultural Research Center, Giza, Egypt) [18,19]. Group III (Deltamethrin) was orally received 3 mg DLM/kg BW once daily for 8 weeks (Deltamethrin (Butox); a product of company, DLM available Bayer by concentration of 50 gm/liter) [20]. Group IV (CV-DLM), was received C. vulgaris powder concurrently with deltamethrin at the previous mentioned doses and duration.

Blood and tissue samples collections

At the end of the study (8 weeks), animals were sacrificed and only five blood samples (in anticipation for death and given 5 samples to be suitable for statistical analysis) were collected from each group in test tubes without EDTA then left for 20 min in room temperature and centrifuged at 3000 rpm for 20 min to get serum that preserved at -20°C until the analysis. The liver was taken from animal after removing the surrounding tissue and then washed by normal saline. It was blotted over a piece of filter paper. Half gram of the liver was homogenized in 5mL cold buffer solution and centrifuged at 3000 rpm for 20 min. The supernatant layer was transferred to Eppendorf tubes and kept at -80°C until the biochemical analysis. Other parts of the examined liver were preserved at 10% neutral buffered formalin solution for histopathological investigations.

Evaluation of hepatic injury biomarkers

The preserved sera were used for evaluating Alanine Aminotransferase (ALT) and Alkaline phosphatase (ALP) calorimetrically according to Reitman and Frankel [21] and Tietz *et al.* [22], respectively.

Assessment of oxidant/antioxidant status of liver tissues

The homogenous liver tissue was used for assessing the catalase (CAT), superoxide dismutase (SOD) and malondialdehyde (MDA) levels calorimetrically using the method of Aebi [23], Nishikimi *et al.* [24] and Ohkawa *et al.* [25], respectively.

Histopathological preparations

Liver specimens that preserved in 10% neutral buffered formalin solution were dehydrated in ethanol (70-100%) then washed in xylene and putted in paraffin. Prepared sections (5µm thickness), were stained with Hematoxylin and Eosin and then examined microscopically for pathological findings [26].

Statistical analysis

The variation between the animal groups were statistically analyzed using one-way (ANOVA) then Duncan's multiple ranges post hoc test for comparisons among means. Data were considered significant at p < 0.05 [27].

Results

Hepatic injury biomarkers and oxidant/antioxidant status

There were significantly (p<0.05) increased of ALT and ALP in the DLM group when compared with the control group. Meanwhile, administration of C. vulgaris concurrent with DLM induced significantly (p<0.05) reduction in both of ALT and ALP level when compared with DLM treated group only (Table 1). The oral daily administration of 50 mg C. vulgaris powder/kg BW to adult rats for eight weeks significantly (p<0.05) elevated the CAT and SOD levels when compared with the control rat group (Table 2). The oral intoxication in rats with DLM significantly (p<0.05) reduced the SOD and CAT meanwhile, significantly (p<0.05) elevated the MDA concentration. On the other hand, administration of C. vulgaris powder with DLM significantly (p<0.05) increased the CAT and SOD with significant reduction in the concentration of MDA than that of DLM intoxicated group.

Table 1: Effects of C. vulgaris and	d deltamethrin on serum ALT	f and ALP levels of male	albino rats, (Mean
±SE, n=5)			

T	Parameters		
Treatments*	ALT(U/I) ¹	$ALP (U/I)^2$	
Control group ³	38.51±1.43 ^c	$162.68 \pm 4.7^{\circ}$	
Second group (CV) ⁴	37.62±2.78 ^c	162.27±5.3 ^c	
Third group (DLM) ⁵	66.59±2.58 ^a	223.43±5.7 ^a	
Fourth group (CV-DLM) ⁶	51.77±2.59 ^b	193.12±3.4 ^b	

1 ALT: Alanine Aminotransferase; ²ALP: Alkaline phosphatase.³Control rats orally received 0.5mL normal saline once daily for 8 weeks. ⁴CV group: rats received *C. vulgaris* (50 mg/ kg BW) orally once daily for 8 weeks. ⁵DLM group: rats administered deltamethrin (3 mg/ kg BW) orally once daily for 8 weeks.⁶CV-DLM group: rats received *C. vulgaris* concurrently with DLM with the previous mentioned doses and duration.

Means within the same column carrying different superscripts were significant at (p <0.05).

Histopathological findings of hepatic tissue

Liver tissue sections of the control and *Chlorella* treated groups showed normal morpho- histological structures (Figures 1A and B). But, the DLM intoxicated group showed mild portal and interstitial infiltration of round cells. Moreover, degenerative changes (cloudy swelling and hydropic degeneration) and fatty changes were detected in some hepatocytes (Figures 1C, D, E). The

rats treated with both of *Chlorella* and deltamethrin revealed mild congestion of hepatic blood vessels with apparently normal hepatic parenchyma in most of the examined sections and mild degenerative changes in a few number of hepatocytes. Additionally, mild portal, interstitial and sinusoidal infiltration of round cells and mast cells were detected in most of the examined sections (Figure 1F).

Table 2: Effect of *C. vulgaris* and deltamethrin on the hepatic levels of CAT, SOD and MDA in male albino rats (Mean ±SE, n=5)

Treatments*	Parameters			
	CAT (U/mg tissue) ¹	SOD $(U/mg tissue)^2$	MDA $(nmoL/mg tissue)^3$	
Control group ⁴	0.31 ± 0.004^{b}	0.26 ± 0.016^{b}	$0.14 \pm 0.002^{\circ}$	
Second group (CV) ⁵	0.36 ± 0.010^{a}	0.33±0.006 ^a	0.13 ± 0.006^{d}	
Third group (DLM) ⁶	0.11 ± 0.006^{d}	0.11 ± 0.003^{d}	0.31 ± 0.006^{a}	
Fourth group(CV-DLM) ⁷	0.15±0.006 ^c	0.17 ± 0.004^{c}	0.21 ± 0.003^{b}	

¹CAT: Catalase; ²SOD: Superoxide dismutase; ³MDA: Malondialdehyde; ⁴Control rats orally received 0.5mL normal saline once daily for 8 weeks. ⁵CV group: rats received *C. vulgaris* (50 mg/ kg BW) orally once daily for 8 weeks. ⁶DLM group: rats administered deltamethrin (3 mg/ kg BW) orally once daily for 8 weeks. ⁷CV-DLM group: rats received *C. vulgaris* concurrently with DLM with the previous mentioned doses and duration. Means within the same column carrying different superscripts were significant at (p <0.05).

Discussion

Deltamethrin is type II pyrethroid insecticide used in variable house, agricultural and landscaping settings; however, it has higher levels of toxicity against insects. At the same time, pyrethroids can affect mammals and ecosystem as a whole, because they remain for a long time in the air, soil, and water. Moreover, it may be used as a vector control for insects [28]. The liver is the vital part in metabolism and detoxification, therefore deltamethrin changes the liver enzymes and function in rats (as a model of mammals). Oxidative stress is an imbalance occurs between free radicals and the body ability to detoxify the harmful effects throughout neutralization by body antioxidants. Also, it is a status which causes cell death, by oxidation of cellular lipids, proteins and DNA [29]. Antioxidant enzymes (SOD and CAT) are the first line of defense against free radical induced oxidative stress. Superoxide dismutase is used for catalytic dismutation of superoxide radicals to hydrogen peroxide, while catalase is responsible for the catalytic decomposition of hydrogen peroxide to oxygen and H_2O [30]. Our results regarding the oxidative hepatic tissue damage in DLMinduced toxicity which manifested by a significant elevation in the liver tissue MDA concentration with reduction of tissue CAT and SOD when compared to the control group. These alterations may be due to exhaustion of CAT and SOD that caused by an excessive reactive oxygen species production as deltamethrin attacks cellular component inducing lipid peroxidation leading to tissue damage. Similar results were obtained by Manna *et al.* [6], who detected a significant decrease in SOD and CAT in rat liver after deltamethrin administration.

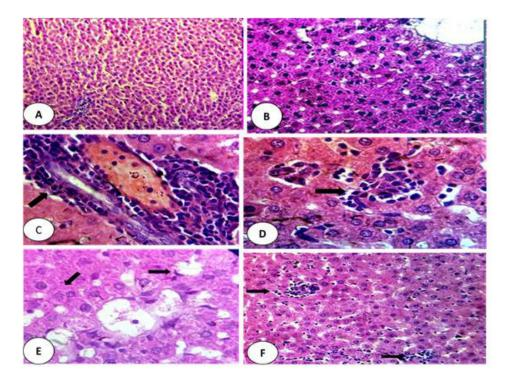

Figure 1: A: liver tissue section of control group, showed the normal morpho-histological structures (H&Ex400). B: liver tissue section of rats treated with *Chlorella*, showed normal hepatic morpho-histological structures (H&Ex1000). C: liver tissue section of rats treated with deltamethrin, showed portal round cells infiltration (arrow) (H&Ex1000). D: liver tissue section of rats treated with deltamethrin showed interstitial round cells infiltration (arrow) (H&Ex1000). E: liver tissue section of rats treated with deltamethrin, showed cloudy swelling and fatty changes (arrows) (H&Ex1000). F: liver tissue section of rats concurrently treated with *Chlorella* and deltamethrin showed interstitial and sinusoidal infiltration of round cells and apparently normal hepatocytes (arrows) (H&Ex400).

Hepatocytes, complex metabolic liver cells, contain a large amount of enzymes such as ALT which permeate into plasma as a result of liver damage. It is evaluated as a marker of liver damage [31]. This enzyme is sensitive to liver toxicity and its histopathological changes compared with other enzymes as ALP and AST that can be evaluated in a shorter period of time [32]. Another enzyme which is assessed to diagnose liver damage is ALP which exists in most tissues and its level is altered due to liver diseases [33]. ALT and ALP levels were increased significantly (p<0.05) in the current study after deltamethrin intoxication when compared with the control group. The leakage of these enzymes from liver cytosol into the blood indicates destruction of hepatic cells [34]. Our findings were supported by Evans and Halliwell [5] and Ghassemi *et al.* [35], who found that deltamethrin intoxication, induced a significant increase ALT and ALP levels in female rats.

Chlorella vulgaris is unicellular green algae, broadly used as a food supplement and it has high antioxidant and therapeutic uses such as lutein, α , β -carotene, ascorbic acid and α -tocopherol, which are active against free radicals and may be responsible for Chlorella functional activities [36,37]. Furthermore, α and β -carotene in C. vulgaris not only react with various ROS but also interfere with the processes of oxidation in the lipid and cellular compartment [38]. Chlorella vulgar has many health-promoting benefits as antioxidant and lipid reduction in animals and humans [39] with free radical scavenging action [40,41]. These facts about C. vulgaris could explain its antioxidant property present here which manifested by a significant elevation of SOD and CAT levels with significant reduction of MDA concentration in liver tissue of C. vulgaris treated groups when compared with the control group. Our results supported by Queiroz et al. [19]. C. vulgaris treatment before lead, heavy metals, mercury and cadmium, reduces its toxicities and mediate the antioxidant activities so used as a protective effect in rats [19]. Therefore, our results revealed that C. vulgaris plays an important role to prevent hepatic toxicity, especially resulted in oxidative stress which manifested by amelioration of oxidant/antioxidant hepatic status at DLM intoxicated animals. The current results may explained by antioxidant defense be mechanisms resulted from Chlorella intake against lipid peroxidation of liver tissues of deltamethrin intoxicated rats.

The current results were supported by Aizzat et al. [42], who studied the antioxidant effect of C. vulgaris in STZ-induced diabetic rats and reported that C. vulgaris significantly reduced the blood MDA level in STZ-induced diabetic rats when compared with the control group. Our findings were supported by Vijayavel et al. [43], who demonstrated that treatment with C. vulgaris significantly lipid peroxidation decreased the with significantly increased the enzymic and nonenzymic antioxidants activation in naphthalene intoxicated rats. Similarly, El Makawy et al. [44] reported that C. vulgaris aqueous extract has hepatoprotective property against MSG and enhanced the activities of liver function that evidenced by the improvement of MDA, antioxidant activities, histological and histochemical changes.

Conclusion

This study demonstrated that deltamethrin intoxication resulted in biochemical changes in the serum parameters and elevated lipid peroxidation with a reduction of the antioxidant enzymes activities. *C. vulgaris* powder could be considered a promising ameliorative agent against DLM-induced hepatotoxicity in rats.

Conflict of interest

The authors have no conflict of interest to declare.

Acknowledgment

Grateful thanks to Prof. Dr. Sayed El-Attar Professor of Pathology, Faculty of Veterinary Medicine, Zagazig University, for his valuable help in the histopathological investigation.

References

- [1] Lukowicz-Ratajczak, J and Krechniak, J (1992): Effects of deltamethrin on the immune system in mice. Environ Res, 59(2): 467–475.
- [2] Enan, E.; Pinkerton, K.E.; Peake, J. and Matsumura, F. (1996): Deltamethrininduced thymus atrophy in male Balb/c mice. Biochem Pharmacol, 51(4):447–454.
- [3] Abdel-Daim, M.; El-Bialy, B.E.; Rahman, H.G.; Radi, A.M.; Hefny, H.A. and Hassan, A.M. (2016): Antagonistic effects of Spirulina platensis against sub-acute deltamethrin toxicity in mice: Biochemical and histopathological studies. Biomed Pharmacother, 77:79-85.
- [4] Dehghani, R.A. (2010): Environmental Toxicology. Tehran Tree Publishing. Kashan University of Medical Sciences, pp.93-109.
- [5] Evans, P. and Halliwell, B. (2001): Micronutrient: oxidants/antioxidant status. Br J Nutr, 85: S67-S74.
- [6] Manna, S.; Bhattacharyya, D.; Mandal, T.K. and Das, S. (2005): Repeated dose toxicity of deltamethrin in rats. Ind J Pharmacol, 37(3): 160-164.

- [7] Kehler, J.P. and Smith, C.V. (1994): Free radical in biology: Sources, reactivities and roles in the etiology of human disease. Natural Antioxidants in Human Health and Disease; Academie Press: San Diego, CA, USA, pp.25-62.
- [8] Namiki, M. (1990): Antioxidants/antimutagenics in food. Crit Rev Food Sci Nutr, 29(4): 273-300.
- [9] Pratt, D.E. (1992): Phenolic compounds in food and their effect on health. In Antioxidants and cancer prevention, ACS Symposium Series, Vol. 507, pp. 54-71.
- [10] Panahi, Y.; Tavana, S.; Sahebkar, A.; Masoudi, H.; Madanchi, N. (2012): Impact of adjunctive therapy with *Chlorella vulgaris* extract on antioxidant status, pulmonary function, and clinical symptoms of patients with obstructive pulmonary diseases. Sci Pharm, 80(3): 719–730.
- [11] Morita, K.; Matsueda, T.; Iida, T. and Hasegawa, T. (1999): *Chlorella* accelerates dioxin excretion in rats. J Nutr, 129(9): 1731-1736.
- [12] Baianova, I. and Trubachev, I.N. (1981): Comparative evaluation of the vitamin composition of unicellular algae and higher plants grown under artificial conditions. Prikl Biokhim Mikrobiol, 17(3):400-407.
- [13] Fujiwara, Y. (1990): Effect of longterm administration of Chlorella tablets on hyperlipemia. Nippon Eiyo Shokuryo Gakkaishi (J Jpn Soc Nutr Food Sci), 43:167-173.
- [14] Hasegawa, T; Noda, K; Kumamoto, S; Ando, Y; Yamada, A. and Yoshikai Y. (2000): *Chlorella vulgaris* culture supernatant (CVS) reduces psychological stressinduced apoptosis in thymocytes of mice. Int J Immunopharmacol, 22 (11):877–885.
- [15] Reddy, C.M.; Bhat,V.B.; Kiranmai, G.; Reddy, M.N.; Reddanna, P. and Madyastha, K.M. (2000): Selective inhibition of cyclooxygenase-2 by Cphycocyanin, a biliprotein from *Spirulina*

platensis. Biochem Biophys Res Commun, 277(3):599–603.

- [16] Khan, Z.; Bhadouria, P. and Bisen, P.S. (2005): Nutritional and therapeutic potential of *spirulina*. Curr Pharm Biotechnol, 6(5):373-379.
- [17] Basha, O.M.; Hafez, R.A.; El-Ayouty, Y.M.; Mahrous, K.F.; Bareedy, M.H. and Salama, A.M. (2008): C-Phycocyanin inhibits cell proliferation and may induce apoptosis in human HepG2 cells. Egypt J Immunol, 15(2):161–167.
- [18] Dantas, D.C.M. and Queiroz, M.L.S. (1999): Effects of *Chlorella vulgaris* on bone marrowprogenitor cells of mice infected with Listeria monocytogenes. Int J Immunopharmacol, 21(8):499–508.
- [19] Queiroz, M.L.; Rodrigues, A.P.; Bincoletto, C.; Figueirêdo, C.A.V. and Malacrida, S. (2003): Protective effects of *Chlorella vulgaris* in lead-exposed mice infected with Listeria monocytogenes. Int Immunopharmacol, 3(6): 889–900.
- [20] Aydin, B. (2011): Effects of thiacloprid, deltamethrin and their combination on oxidative stress in lymphoid organs, polymorphonuclear leukocytes and plasma of rats. Pest Biochem Physiol 100(2): 165–171.
- [21] Reitman, S. and Frankel, S. (1957): A colorimetric method for the determination of serum glutamic oxalacetic and glutamic pyruvic transaminases. Am J Clin Pathol, 28(1):56-63.
- [22] Tietz, N.W.; Burtis, C.A.; Duncan, P.; Ervin, K.; Petitclerc, C.J.; Rinker, A.D.; Shuey, D. and Zygowicz, E.R. (1983): A referance method for measurement of alkaline phosphatase activity in human serum. Clin Chem, 29(5):751-761.
- [23] Aebi, H. (1984): Catalase in vitro. Meth Enzymol, 105:121–126.
- [24] Nishikimi, M., Rao, N.A., and Yagi, K. (1972): The occurrence of superoxide anion in the reaction of reduced phenazinemethosulphate and molecular

oxygen. Biochem Biophys Res Commun, 46:849-854

- [25] Ohkawa, H.; Ohishi, N. and Yagi, K. (1979): Assay for lipid peroxidation in animal tissues by thiobarbituric acid reaction. Ann Biochem, 95(2):351–358.
- [26] Suvarna, K. S.; Layton, C. and Bancroft, J.D. (2013): Bancroft's Theory and Practice of Histological Techniques. 7th Ed., Churchill Livingstone. Elsevier, England
- [27] Tamhane, A.C And Dunlop, D.D (2000) Statistics and data analysis from elementary to intermediate. Upper Saddle River, USA.
- [28] Inchem, (1990): International Programme on Chemical Safety. Deltamethrin. http://www.inchem.org/documents/ehc/e hc/ehc97.htm.
- [29] Deavall, D.G.; Martin, E.A.; Horner, J.M. and Roberts, R. (2012): Drug-Induced Oxidative Stress and Toxicity. J Toxicol. doi:10.1155/645460.
- [30] Sakr, S.A. and Al-Amoudi, W.M. (2012): Effect of leave extract of *Ocimum basilicum* on deltamethrin induced nephrotoxicity and oxidative stress in albino rats. J Appl Pharm Sci, 2 (5): 22-27.
- [31] Bradberry, S. M.; Cage, S. A.; Proudfoot, A. T. and Vale, J. A. (2005): Poisoning due to Pyrethroids. Toxicol Rev, 24 (2):93-106.
- [32] Rehman, H.; Ali, M.; Atif, F.; Kaur, M.; Bhatia, K. and Raisuddin, S. (2006): The modulatory effect of deltamethrin on antioxidants in mice. Clinica Chimica Acta, 369(1):61-65.
- [33] Akturk, O.; Demirin, H.; Sutcu, R.; Yilmaz, N.; Koylu, H. and Altuntas, I. (2006): The effects of diazinon on lipid peroxidation and antioxidant heart and ameliorating role of vitamin E and vitamin C. Cell Biol Toxicol, 22(6):455-61.
- [34] Mongi, S.; Mahfoud, M.; Amel, B. and Kamel, J. (2011): Protective effects of vitamin C against haematological and

biochemical toxicity induced by deltamethrin in male Wistar rats. Ecotoxicol Environ Saf,74(6):1765-1769.

- [35] Ghassemi, F.; karim Nael, M. and Danshvar, M. (2015): The effects of Deltamethrin on liver function in female rats. WALIA journal 31(S1): 54-58.
- [36] Zhao, L. and Sweet, B.V. (2008): Lutein and zeaxanthin for macular degeneration. Am J Health Syst Pharm; 65(13):1232-1238.
- [37] Plaza, M.; Herrero, M.; Cifuentes, A. and Ibáñez, E. (2009): Innovative natural functional ingredients from microalgae. J Agric Food Chem,57(16):7159-7170.
- [38] Shibata, S.; Natori,Y.; Nishihara, T.; Tomisaka, K.; Matsumoto, K.; Sansawa, H. and Nguyen, V.C. (2003): Antioxidant and anti-cataract effects of *Chlorella* on rats with streptozocininduced diabetes. J Nutri SciVitaminol, 49(5):334–339.
- [39] Miyazawa, T.; Nakagawa, K.; Kimura, F.; Nakashima, Y.; Maruyama, I.; Higuchi, O. and Miyazawa, T. (2013): *Chlorella* is an effective dietary source of lutein for human erythrocytes. J Oleo Sci, 62(10): 773–779.
- [40] Miranda, M.S.; Sato, S. and Mancini-Filho, J. (2001): Antioxidant activityof the microalga *Chlorella vulgaris* cultured on special conditions. Boll Chim Farm, 140(3):165–168.
- [41] Wu, L.C.; Ho, J.A.A.; Shieh, M.C. and Lu, I.W. (2005): Antioxidant and antiproliferative activities of Spirulina and Chlorella water extracts. J Agric Food Chem, 53(10):4207–4212
- [42] Aizzat, O.; Yap, S.W.; Sopiah, H.; Madiha, M.M.; Hazreen, M.; Shailah, A.; Junizam, W.W.; Syaidah, A.N.; Srijit, D.; Musalmah, M. and Anum, M.Y. (2010): Modulation of oxidative stress by *Chlorella vulgaris* in streptozotocin (STZ) induced diabetic Sprague-Dawley rats. Adv Med Sci, 55(2):281-8.

- [43] Vijayavel, K.; Anbuselvam, C. and Balasubramanian, M.P. (2007): Antioxidant effect of the marine algae *Chlorella vulgaris* against naphthalene-induced oxidative stress in the albino rats. Mol Cell Biochem, 303(1-2):39-44.
- [44] El makawy, A. I.; Abdel-Aziem, S.H.; Ibrahim, F.M.; Sharaf, H.A.; Abd-

Elmoneim, O.M. and Darwish, A.M. (2016): Potential modulator role of Chlorella vulgaris and *Spirulina* monosodium glutamate *platensis* on genotoxicity, oxidative stress, apoptoticgene expression and histopathological alterations. Int J Pharm Tech Res, 9(11):161-177.

الملخص العربى

التأثير الوقائي لمسحوق الكلوريلا فولغاريس على كبد الجرذان المسممة بالدلتامثرين

سوسن محمد على الشيخ، عزة احمد عبدالغفار جلال ورحاب محمد احمد فاضل* قسم الفار ماكولوجيا – كلية الطب البيطري-جامعة الزقاز يق-الزقازيق ٤٤٥١ مصر

أجريت هذه الدراسة لتقييم التاثير الوقائى المحتمل للكلوريلا فولغاريس على أنسجة الكبد في ذكور الجرذان البيضاء البالغة عند معاملتها بمادة الدلتامثرين. تم توزيع عدد إثنين وثلاثون من ذكور الجرذان البيضاء البالغة عشوائيا على أربع مجموعات متساوية كل مجموعة ٨ جرذان : المجموعة الأولى (المجموعة الضابطة)، تلقت ٥. • مل من محلول ملى عن طريق الفم مرة واحدة يوميا لمدة ٨ أسابيع. المجموعة الثانية (مجموعة الكلوريلا) وقد تلقت مسحوق (٥٠ ملجم/كجم من وزن الجسم) عن طريق الفم مرة واحدة يوميا لمدة ٨ أسابيع. المجموعة الثالثة (مجموعة التانية (مجموعة الثالثة (مجموعة الدلتامثرين) وتم إعطاء الجرذان بجرعة (٣ ملريق الفم مرة واحدة يوميا لمدة ٨ أسابيع. المجموعة الثالثة (مجموعة الدلتامثرين) وتم إعطاء الجرذان بجرعة (٣ ماريق الفم مرة واحدة يوميا لمدة ٨ أسابيع. المجموعة الثالثة (مجموعة الدلتامثرين) وتم إعطاء الجرذان بجرعة (٣ مامريق الفم مرة واحدة يوميا عن طريق الفم لمدة ٨ أسابيع. المجموعة الدابعة (الكلوريلا مع الدلتامثرين) تم إعطاء الجرذان الكلوريلا قبل الدلتامثرين بساعة بنفس الجرعات والمدة سابقة الذكر. وكشفت النتائج أن المجموعات المسمة مادة الدلتامثرين أسفرت عن زيادة ملحوظة فى مستوى الألنين امينو ترانز فيراز (ALT) والكالين فوسفاتيز (ALP) وزيادة ملحوظة فى الإجهاد التأكسدى لخلايا الكبد. وفى الوقت نفسه فإن مسحوق الكلوريلا ساعد فى الحد من هذا الإجهاد التأكسدى وأثبتت فاعليتها فى تحسين التأثيرات السمية الذا المغرمة النتائج النهائية لهذا البحث عن أهمية محموعات الكسدى وأثبتت فاعليتها فى تحسين التأثيرات السمية الذا المغرمة النتائج النهائية لهذا البحث عن أهمية محموات الأكسدى وأثبتت فاعليتها فى تحسين التأثيرات السمية الخا المغارية النفري النتائج النهائية لهذا البحث عن أهمية محموات الأكسدى