### Effect of Copper and Lead as Water Pollutants on Ectoparasitic Infested Oreochromis niloticus

Zeinab M. El-Bouhy, Rasha M. Reda\* and Asmaa E. El-Azony

Fish Diseases and Management Department, Faculty of Veterinary Medicine, Zagazig University, 44511, Egypt

Article History: Received: 11/5/2016 Received in revised form: 20/9/2016 Accepted: 27/9/2016

## Abstract

In this study, the effects of 1/10 and 1/20 96 h LC<sub>50</sub> of copper and lead on ectoparasitic infested Oreochromis niloticus (O. niloticus) were evaluated by measuring its impact on the intensity and vitality of Cichlidogyrus and Trichodina species. In addition, copper and lead effects on hematological, biochemical parameters and histopathological findings of infested O. niloticus gills were evaluated. Three hundred naturally infested O. niloticus with Cichlidogyrus and Trichodina species were divided into five equal groups, each with three replicates (20 fish/ replicate). The infested fish of the first group were kept as control. While, infested fish of the second and third groups were exposed to 1/10 (0.43 mg/L) and 1/20 (0.21 mg/L) of 96 h LC<sub>50</sub> of copper sulphate, respectively. Fish of fourth and fifth group were exposed to 1/10 (20.2 mg/L) and 1/20 (10.1 mg/L) of 96 h LC<sub>50</sub> of lead acetate, respectively. The results revealed an inverse relationship between the different concentrations of copper and lead (1/10 and 1/20 96 h LC<sub>50</sub>) and the intensity of external parasites in the gills of fish where the increase of copper and lead concentrations resulted in decrease in the intensity and vitality of ectoparasites during the experimental period (30 days). Red blood cell count, platelets, mean corpuscular volume, mean corpuscular hemoglobin, lymphocyte, neutrophil, esinophil, Aspertate Transminase; Alanine Transferase, urea and creatinine showed the lowest significant value in groups 2 and 4 in comparison to group 1, besides, histopathological alterations, such as; congestion of blood vessels and fusion of secondary lamellae and complete absence of secondary lamellae in gills of the experimental groups. It could be concluded that, fish ectoparasites (Cichlidogyrus and Trichodina species) are considered as a biomarker for environmental pollution (copper and lead pollution).

Keywords: Lead, Copper, Ectoparasites Intensity, Mortality, Oreochromis niloticus.

# Introduction

The increasing pollution in the aquatic environment is related to the increase in human activity especially the industrial and agricultural wastes, which had negative impact on ecosystems, fish and organisms [1]. Pollution with heavy metals especially copper and lead has adverse effect on the Egyptian water bodies and their aquatic organisms. Copper is used as catalytic in several industries and is used as antifouling agent for painting floating cages and boat hull [2]. Lead pollution sources are sewage discharge, waste discharge of some industries as pipeline, cables, pesticides and paints [3].

Parasites are considered one of the biological indicators of pollutant effects on

aquatic organisms. Any minor environmental change will affect on the short-lived free-living parasitic stages, in terms of, effect on their life cycle or effect on their intermediate host or effect on ectoparasites on the host [4]. The effect of environmental changes on parasites differs from one to another, where some parasites are very sensitive to environmental changes, while others are more resistant than their host and their prevalence and intensity could be increased in pollution [4, 5].

Therefore, the aim of the present study was to investigate the effect of 1/10 and 1/20 96 h LC<sub>50</sub> of copper and lead on ectoparasitic infested *Oreochromis niloticus*. The pollutant

effects included evaluation of the ectoparasite intensity and vitality, hematological and biochemical parameters and gill histopathological changes.

### Material and methods

## Fish and experimental design

Three hundred naturally infested O. niloticus (with average body weight  $30\pm5$  g) by Cichlidogyrus and Trichodina species were collected from EL-Abassa fish hatchery, Sharkia Governorate. The fish were kept in fifteen glass aquaria (80 x40 x30 cm) filled with 50 L of dechlorinated tap water. Fish were kept for two weeks for acclimation. The random samples were parasitological examined before the beginning of the experiment for ectoparasites (Cichlidogyrus and Trichodina sp.) as described below to determine the average of the parasite intensity (Cichlidogyrus = 4-8 parasites/field and *Trichodina* = 6-9parasites/field). Fish were divided into five groups, each with three replicates (20 fish/ replicate). The infested fish of first group were kept as control. Fish of second and third groups were exposed to 1/10 (0.43 mg/L) and 1/20 (0.21 mg/L) of 96 h LC<sub>50</sub> of copper sulphate, respectively [6]. Fish of the fourth and fifth groups (G4 and G5) were exposed to 1/10 (20.2 mg/L) and 1/20 (10.1 mg/L) of 96 h LC<sub>50</sub> of lead acetate, respectively [7]. Water parameters were adjusted during the experimental period (30 days) according to American Public Health Association (APHA) [8], where, pH was adjusted to 7 to 8, dissolved oxygen 5 - 7 mg/L and temperature  $24 \pm 2^{\circ}$ C. The experimental fish were fed on a basal diet contained 39.9% crude protein twice daily at a rate of 3% of their body weight. The aquaria were left without water change for the first week then were changed every three days till the end of the experiment with keeping the heavy metals concentrations in water. The clinical signs, postmortem findings and mortality rate were recorded [9-11].

### Parasitological examination

Three fish/replicate (9 fish/group) were parasitologically examined once on the middle of the first week of the experiment and then

were examined daily at other three weeks of experiment. Scraping of the slime and outer layer of the skin and fins with cover slide was carried out. The scraping material was spread with a drop of normal saline on the slide, covered with clean cover slide and then examined at lower power magnification (4x). In addition, part of the gill arch was mounted between two slides with a drop of normal saline and then examined at lower power magnification (4x) for detecting microscopic ectoparasites [10].

of intensity The ectoparasites was determined according to Bush et al. [12]. The vitality of the parasite was based on a score system where score 1: parasite was inactivated and dead, Score 2: parasite was sluggish in movement and score 3: parasite was moderate in their vitality and movement. Finally, score 4: the parasite was with high vitality, where, Cichlidogyrus sp. appeared bobbing or stretching and compressing their body fast, while, Trichodina sp. appeared hyperactive, rotating and scooting movement [11, 13].

### Hematological and biochemical examination

Blood samples were collected at the end of the experimental period from the caudal vein of nine fish from each treated group (three from each replicate) using sterile syringes with EDTA. The blood samples were used for determining red blood cell count (RBCs;  $10^{6}/\text{uL}$ ), hematocrit (HCT; %), hemoglobin concentration (Hb; g/dl), white blood cell count (WBCs;  $10^{3}/\text{uL}$ ), platelet count ( $10^{3}/\text{uL}$ ), mean (MCV, corpuscular volume fl), mean corpuscular hemoglobin (MCH; pg) and mean corpuscular hemoglobin concentration (MCHC, g/dl) [14, 15]. In addition, differential leukocyte (namely, lymphocytes, neutrophils, count monocytes and eosinophils) were performed in Giemsa stained blood smear [14]. Another blood samples were withdrawn into Eppendorf tubes and centrifuged at 3000 rpm for 15 min for serum separation. The serum samples were used for the estimation of Aspertate Transminase (AST, IU/L); Alanine Transferase (ALT, IU/L); serum urea (mg/L) and creatinine levels (mg/L) [16-18].

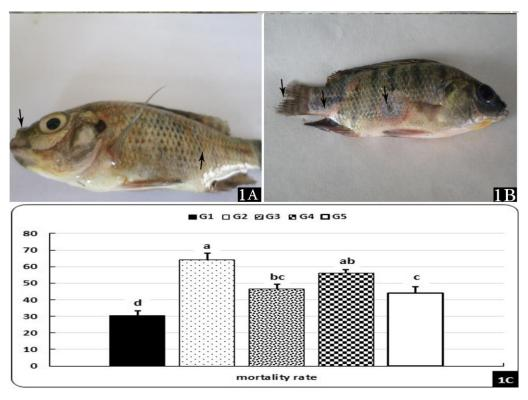

Figure (1): Effect of 1/10 and 1/20 96 h LC<sub>50</sub> of copper sulphate and lead acetate on fish mortality during the experimental period (30 days). (1A) *Oreochromis niloticus* exposed to 1/10 and 96 h LC50 of copper sulphate showing open mouth, erected fin and slimy body. (1B) *Oreochromis niloticus* exposed to 1/10 and 96 h LC<sub>50</sub> of lead acetate showing fin rot, loss of body scale, loss of skin shinny appearance and dark body color (1C) showing the mortality rate at the end of experimental period (30 days). Bars with different superscripts (a, b and c) are significantly different (P < 0.05, using a one-way ANOVA).

#### Histopathological examination

Gill samples from three fish in each replicate were taken from different experimental fish groups and preserved in 10% neutral buffered formalin. The gill specimens were dehydrated in ascending grades of ethyl alcohol, then clarified in xylol, embedded in paraffin wax and cut into thin sections at 3-5 um thickness. Finally, the sections were stained with Hematoxylin and Eosin stain (H & E) [19].

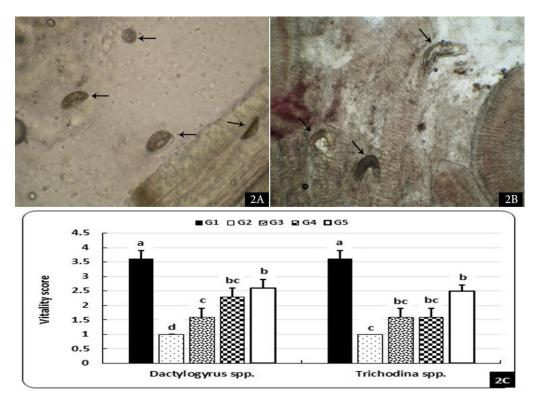

Figure (2): Effect of 1/10 and 1/20 96 h LC<sub>50</sub> of copper sulphate and lead acetate on *Cichlidogyrus* and *Trichodina* species vitality during the experimental period (30 days). (2A) Showing *Trichodina* species (X500), in (G1) which appear dorsal ventrally flattened oval ciliated protozoan parasites (2B) Showing *Cichlidogyrus* species (X500), in (G1) which characterized by the presence of two pairs of anchors. (2C) Showing vitality scores at the end of experimental period (30 days). Bars with different superscripts (a, b and c) are significantly different (P < 0.05, using a one-way ANOVA).

#### Statistical analysis

Data were analyzed using one-way analysis of variance (ANOVA) (SPSS for Windows 21.0, Inc., Chicago, IL, USA). Results were presented as mean  $\pm$  standard errors (SE). The P value (< 0.05) was used to indicate statistical significance.

#### **Results and Discussion**

#### Clinical signs and post mortem findings

Infested fish with ectoparasites (Cichlidogyrus and Trichodina species) and kept at 1/10 and 1/20 96 h LC<sub>50</sub> of copper sulphate showed hyperactivity with unbalanced movement. fast difficult respiration, gasping with increase ventilation rate and speed operculum movement and swim near to the surface with loss of scale. Fish died with erected fins, open mouth and their body were covered with mucous (Figure 1A) and gills color were pale. While, those infested

with ectoparasites (Cichlidogyrus and Trichodina species) and kept at 1/10 and 1/20 96 h LC<sub>50</sub> lead acetate were dark in color with large amount of mucous all over the body surface, loss of skin shinny appearance, loss of scales, fin rot and black caudal peduncles (Figure 1B) with slow movement and loss of escape reflex. Gills were congested with congested liver, kidney and gall bladder. These results agreed with Mahmoud et al. [20] who reported asphyxia, other pathological changes, tissue damages and even mortality that occurred in O. niloticus as a result of synergism of parasitism and water pollution.

The significant high mortality rate at the end of the experiment was noticed in group 2 where infested fish were exposed to 1/10~96 h LC<sub>50</sub> of copper sulphate followed by groups 3 and 4. The significant low mortality rate was recorded in G1 (Figure 1C). This could be attributed to the multi directional toxic effect of heavy metals on fish from where

physiological and chemical process of body systems were altered [21]. In addition, ion regulatory disruption effect of heavy metals toxicity [22]. These results are comparable to those of Taweel *et al.* [23] who recorded that fish mortality increased with increasing concentration and/or exposure time of *O*. *niloticus* to heavy metal. They also recorded that *O*. *niloticus* was more sensitive to copper than lead and copper is more toxic to fish.

 Table (1): Effect of 1/10 and 1/20 96 h LC<sub>50</sub> of copper sulphate and lead acetate on Cichlidogyrus and Trichodina species intensity during the experimental period (30 days

Groups	Treatment	Cichlidogyrus species intensity during the					Trichodina species intensity during the				
-		experimental period					experimental period				
No = 60*		3 days	7 days	14 days	21 days	30 days	3 days	7 days	14 days	21 days	30 days
1	Control not	7.3	6.6	6	5.3	4.6	7.3	6.6	6.6	6.3	5.6
	exposed to 1/10	±	±	±	±	$\pm$	±	±	±	±	±
	or 1/20 96 h LC	0.3 <sup>a</sup>	0.3 <sup>a</sup>	0.5 <sup>a</sup>	0.3 <sup>a</sup>	0.3 <sup>a</sup>	0.6 <sup>a</sup>	0.3 <sup>a</sup>	0.3 <sup>a</sup>	0.3 <sup>a</sup>	0.3 <sup>a</sup>
	50 lead or copper										
2	exposed to 1/10	5.3	4.6	3.6	1.6	0.6	4.3	3.6	2	1.3	0.3
	96 h LC <sub>50</sub> of	±	±	±	±	$\pm$	±	±	±	±	±
	copper sulphate	0.3 °	0.3 °	0.3 °	0.3 °	0.3 °	0.3 °	0.3 °	0.5 °	0.3 °	0.3 °
3	exposed to 1/20	7	6.3	5	3.3	1.6	5.6	4.6	3.6	3	1.3
	96 h LC <sub>50</sub> of	± _	± .	$0.5^{\pm}$ bc	±.	±.	±	±.	± _	± _	$0.3^{\pm}$ bc
	copper sulphate	0.5 <sup>ab</sup>	$0.3^{\pm}$ ab	0.5 <sup>bc</sup>	$\stackrel{\pm}{0.6}{}^{\mathbf{b}}$	$0.3^{\pm}$ bc	$0.3^{\pm}$ bc	$0.3^{\pm}$ bc	0.3 <sup>b</sup>	0.5 <sup>b</sup>	0.3 <sup>bc</sup>
4	exposed to 1/10	5.6	4.6	4.6	2.6	1.3	4.6	4.3	3.3	2.3	0.6
	96 h LC <sub>50</sub> of lead	±.	±	±,	±.	±.	±	±,	±.	±,	±.
	acetate	0.3 <sup>bc</sup>	0.3 °	0.3 <sup>bc</sup>	0.3 <sup>bc</sup>	0.3 <sup>bc</sup>	0.3 °	0.3 <sup>bc</sup>	0.3 <sup>b</sup>	0.3 <sup>bc</sup>	0.3 <sup>bc</sup>
5	exposed to 1/20	7.3	5.3	5.3	3.6	2.3	6.3	5	4.3	3.3	1.6
	96 h LC $_{50}$ of lead		±	±	±	±0.3 <sup>b</sup>	±	±	±	±	±
	acetate	0.6 <sup>a</sup>	0.3 <sup>bc</sup>	0.3 <sup>b</sup>	0.5 <sup>b</sup>		0.3 <sup>ab</sup>	0.5 <sup>bc</sup>	0.3 <sup>b</sup>	0.5 <sup>b</sup>	0.3 <sup>b</sup>

Data represents (mean  $\pm$  SE) from three replicate per group (n = 9). Values with different superscripts (a, b and c) within the same column are significantly different (P<0.05, using a one-way ANOVA). \* Naturally infested *O. niloticus* with *Cichlidogyrus* and *Trichodina* species.

There is an inverse relationship between the different concentrations of copper and lead  $(1/10 \text{ and } 1/20 96 \text{ h LC}_{50})$ , and the intensity of external parasites (Cichlidogyrus and Trichodina species) in the gills and skin of fish. The significant increase in the *Cichlidogyrus* and Trichodina sp. intensity mean was recorded in control group followed by group 5 then groups 3 and 4. While, the significant decrease in the *Cichlidogyrus* and *Trichodina* sp. intensity mean was reported in group 2 (Table 1). In similar manner, the significant high Cichlidogyrus and Trichodina sp. vitality score was noticed in group 1 where Trichodina species appeared rotating, scooting, erratic, whirling, and hyperactive (Figure 2A), while, Cichlidogyrus species appeared bobbing or stretching and compressing its body fast (Figure 2B) followed by G5. The Cichlidogyrus and

Trichodina species vitality score was significantly low in group 2 in which the parasites were inactivated and died. No significant difference between groups 3 and 4 in Trichodina species vitality score was observed, while, G4 showed highly significant increase than G3 in Cichlidogyrus species vitality score (Figure 2C). These results agreed with El-Seify et al. [24] who found a negative relationship between heavy metal pollution and prevalence of monogenetic infection. This may be due to the toxic effect of the heavy metal on the parasite itself [25]. The parasite response score different according to was the contamination type and the parasite taxon, where, the digeneans and protozoans taxa were mostly respondent to contamination [5, 26].

The results of hematology, which was represented by different leukocyte counts and biochemical parameters are present in Table 2. After 30 days, RBCs, platelets, MCV, MCH, lymphocyte, neutrophil, esinophil, ALT, AST, urea and creatinine showed the lowest significant values in the second and fourth groups in comparison with the control group. The monocyte counts and MCHC showed significant decrease in all experimental groups in comparison to the control group but no significant difference was observed among experimental groups. The stressors, water quality, sources of fish samples, feeding of fish and parasitism may affect hematological and biochemical parameters of fish [27]. It was reported that anemia may be found in some species of Cu-exposed fish but not in others [28]. Also, Dawson [29] observed direct erythrocyte injury which was considered the first and most important sign in lead poisoning of catfish. Dawson [29] recorded a decrease in RBCs, Hb % and PCV% in Channa punctatus upon treatment with heavy metals. In contrast to our results, both Singh [30] and Mazon *et al.* [31] had record a significant increase in WBCs count in fish exposed to copper toxicity.

Table (2): Effect of 1/10 and 1/20 96 h  $LC_{50}$  of copper sulphate and lead acetate on hematological and biochemical parameters of infested *Oreochromis niloticus* at the end of experiment (30 days).

Parameters	Group 1	Group 2	Group 3	Group 4	Group 5
	(naturally infested with <i>Cichlidogyrus</i>	(naturally infested and exposed to 1/10 96 h	(naturally infested and exposed to 1/20 96 h	(naturally infested and exposed to 1/10	naturally infested and exposed to 1/20 96 h
	and Trichodina	LC <sub>50</sub> of copper sulphate)		96 h LC <sub>50</sub> of lead	LC <sub>50</sub> of lead acetate
	species)	EC50 of copper surplate)		acetate)	- 50
RBCs (10 <sup>6</sup> /uL)	$2.5{\pm}0.2^{a}$	0.81±0.1c	$1.18 \pm 0.08^{bc}$	$0.8{\pm}0.07^{\circ}$	$1.34{\pm}0.17^{b}$
HCT %	$19{\pm}0.28^{a}$	$13.8 \pm 1.09^{cd}$	15.6±0.18 <sup>c</sup>	$12.06 \pm 1.03^{d}$	$16.16 \pm 0.92^{b}$
Hg (g/dl)	$6.08{\pm}0.2^{a}$	3.9±0.3°	$4.9{\pm}0.08^{b}$	$4.4 \pm 0.17^{bc}$	$4.3 \pm 0.16^{bc}$
WBCs( $10^3/uL$ )	$18.3 \pm 1.7^{a}$	$11.2 \pm 0.92^{bc}$	$13.83 \pm 0.92^{b}$	$9.5 \pm 0.7^{\circ}$	$14.5 \pm 0.7^{b}$
Platelets (10 <sup>3</sup> /uL)	163±13.5 <sup>a</sup>	$130 \pm 2.6^{b}$	$145.3 \pm 6.8^{ab}$	129.3±5.4 <sup>b</sup>	$146.3 \pm 4.3^{ab}$
MCV(fl)	$158.6 \pm 7.4^{a}$	$95.6 \pm 2.3^{\circ}$	$124 \pm 2.6^{b}$	$94{\pm}0.5^{c}$	$112.3 \pm 8.08^{b}$
MCH(pg)	$55.36{\pm}2.6^{a}$	$32.68 \pm 1.32^{\circ}$	$47.8 \pm 3.8^{ab}$	$30.3 \pm 0.58^{\circ}$	$42.23 \pm 3.8^{b}$
MCHC(g/dl)	$36.53 \pm 2.31^{a}$	$26.13 \pm 2.08^{b}$	$31 \pm 0.62^{b}$	$28.6 \pm 1.1^{b}$	$30 \pm 0.62^{b}$
Lymphcytes %	$57.16 \pm 1.01^{a}$	$39.3 \pm 1.2^{\circ}$	$42.3 \pm 1.45^{bc}$	$40\pm0.57^{c}$	$44.3 \pm 1.45^{b}$
Neutrophiles %	$50.3 \pm 3.7^{a}$	$40.6 \pm 1.2^{\circ}$	$45{\pm}1.7^{ab}$	$40.16 \pm 1.1^{\circ}$	47±3.7 <sup>ab</sup>
Monocytes %	3.6±0.3 <sup>a</sup>	1.3±0.3 <sup>b</sup>	$2\pm0.5^{b}$	1.3±0.3 <sup>b</sup>	$1.6 \pm 0.3^{b}$
Eosinophiles %	2.6±0.3 <sup>a</sup>	$1.3 \pm 0.3^{b}$	$2.3 \pm 0.3^{ab}$	$1.3 \pm 0.3^{b}$	$2.3 \pm 0.3^{ab}$
AST (IU/L)	$68.6\pm0.8^{\mathrm{a}}$	$43.6 \pm 10.91^{b}$	$53.6 \pm 4.6^{ab}$	$48.6 \pm 5.2^{b}$	$52.3{\pm}1.4^{ab}$
ALT (IU/L)	$62.6 \pm 0.8^{a}$	$39.6 \pm 9.9^{b}$	$48.6 \pm 4.05^{ab}$	$44.3 \pm 4.9^{b}$	$47.3 \pm 1.4^{ab}$
Urea (mg/L)	$31.3 \pm 0.4^{a}$	$19.8 \pm 4.9^{b}$	$24.3 \pm 2.02^{ab}$	$22.1 \pm 2.4^{b}$	$23.6 \pm 0.7^{ab}$
Creatinine (mg/L)	$0.26{\pm}0.01^{a}$	$0.11{\pm}0.008^d$	$0.18 \pm 0.01^{\circ}$	$0.11 {\pm} 0.0008^d$	$0.22 \pm 0.005^{b}$

Data represents (mean  $\pm$  SE) from three replicate per group (n = 9). Values with different superscripts (a, b and c) within the same column are significantly different (P<0.05, using a one-way ANOVA).

The percentage of neutrophils, lymphocytes, monocytes and eosinophils generally decrease during acute exposure to copper [32]. Long-term exposure of catfish to 49 and 104  $\mu$ g/L for 30 days lead to ALT and AST reduction [33]. Folmar [34] stated that the reduction in ALT and AST activities in fish exposed to metals could be attributed to the high accumulation of metals in fish tissues. Marie [35] noted that values of ALT and AST may increase or decrease which indicate damage in liver, kidney, muscle and gills. The transamination and oxidative deamination lead to lower values of ALT and AST enzymes due to exposure to pollution [36]. Nevertheless, these results are in disagreement with El-Seify *et al.* [24] who found ALT and AST as well as urea and creatinine values increased with exposure to both heavy metals and infestation with external parasites.

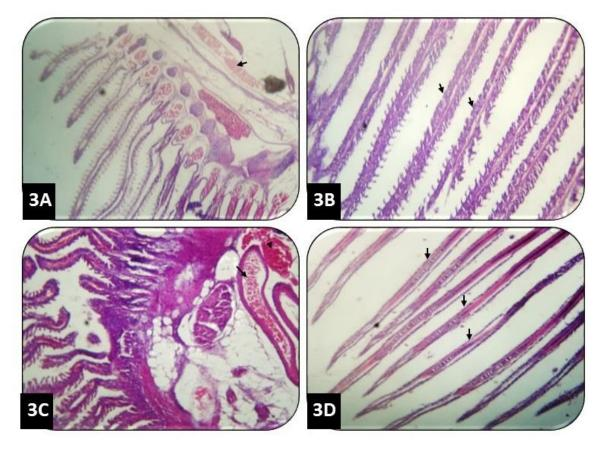

Figure (3): Histopathological changes in gills exposed to 1/10 and 1/20 96 h LC<sub>50</sub> copper sulphate and lead acetate at the end of the experiment (30 days). (3A) Gills of control group, showing two *Trichodinia* spp. parasities embedded in the gills tissues (Arrowheads) with swollen and fusion of secondary gill lamellae tips (Arrows). H&E X100. (3B) Gills of control group, high power of the previous figure showing *Trichodinia* spp. parasite embedded in the gills tissues (Arrowheads). H&E X400. (3C) gills of *Oreochromis niloticus* exposed to 1/10 96-h LC<sub>50</sub> of copper sulphate showing congestion of blood vessels (H & E x400). (3D) gills of *Oreochromis niloticus* exposed to 1/20 96 h LC<sub>50</sub> of copper sulphate showing fusion of secondary lamellae (H & E x400). (3E) gills of *Oreochromis niloticus* exposed to 1/10 96 h LC<sub>50</sub> of lead acetate showing congestion of blood vessels (arrow) and focal hemorrhage (head of arrow) (H & E x400). (3F) gills of *Oreochromis niloticus* exposed to 1/20 96 h LC<sub>50</sub> of lead acetate showing complete absence of secondary lamellae (H & E x 1000).

The histopathological findings of the O. niloticus gills exposed to 1/10 96 h LC<sub>50</sub> of copper sulphate (Figure 3A), showed congestion of blood vessels, while, gills of fish exposed to 1/20 96 h LC<sub>50</sub> of copper sulphate (Figure 3D), showed fusion of secondary lamellae. These results agreed with Begum [37] who found that gills of O. niloticus exposed to 2 mg/L of copper sulphate for 5 and 10 days showed telangiectasis and focal hyperplasia in the secondary gill lamellae. This also agreed with Nouh and Selim [38] who found proliferative changes in gills of O. niloticus fish exposed to 600 µL of copper sulphate 3 times daily. Gills of fish exposed to 1/10 96 h LC<sub>50</sub> of lead acetate (Figure 3C), showed congestion of blood vessels and focal hemorrhage, gills of fish exposed to 1/20 96 h LC<sub>50</sub> of lead acetate, complete absence of secondary showed lamellae (Figure 3D). These results agreed with Chen et al. [39] who found gills of lead exposed Cirrhinus mrigala fish showed dilation and congestion in blood vessels of primary gill filament and hyperplasia of epithelial cells between secondary lamellae. These histological changes could be due to the direct effect of contaminants on gills since their direct and continuous contact with the external medium, which in turn, lead to disturbance in their functions such as respiratory gas exchange, osmoregulation, excretion of nitrogenous waste and acid-base regulation [40]. In addition to, the epithelial cells are mechanically injured by the

marginal hooklets of monogenia and cilia of *Trichodina* sp.

## Conclusion

It could be concluded that, fish ectoparasites (*Cichlidogyrus* and *Trichodina* sp.) were sensitive to heavy metal pollution that consequently are consider as a biomarker for environmental pollution. There is an inverse relationship between the different concentrations of copper and lead on the intensity and vitality of *Cichlidogyrus* and *Trichodina* species in the gills of fish.

## Acknowledgement

The authors thank Dr. Rehab El Sayed Mowafy, senior researcher of Pathology, Animal Health Research Institute, Dokki, Giza, Egypt, for her support in reading the histopathological slides.

## **Conflict of interest**

The authors declare no conflict of interest.

## **References:**

- Islam, M. S. and Tanaka, M. (2004): Impacts of pollution on coastal and marine ecosystems including coastal and marine fisheries and approach of management: A review and synthesis. Marine Poll Bull, 48(7):624-649.
- [2]Helland, A. and Bakke, T. (2002): Transport and sedimentation of Cu in a microtidal estuary, SE Norway. Marine Poll Bull, 44(2):149-155.
- [3]Frontalini, F.; Curzi, D.; Giordano, F.M.; Bernhard, J.M.; Falcieri, E. and Coccioni, R. (2015): Effect of lead pollution on ammonia parkinsoniana (Foraminifera): ultra structural and micro analytical approaches. Eur J Histochem, 59(1):2460.
- [4]Mackenzie, K. (1999): Parasites as pollution indicators in marine ecosystems: a proposed early warning system. Marine Poll Bull, 38(11): 955-959.
- [5]Lafferty, K. D. (1997): Environmental parasitology: what can parasites tell us

about human impacts on the environment? Parasitol Today, 13(7): 251-256.

- [6]Van Aardt, W. and Hough, M.(2006): Acute effects of Cu on oxygen consumption and 96 hr-LC<sub>50</sub> values in the freshwater fish *Tilpia sparrmani* (Teleostei:Cichlidae) in mooi River hard water, south Africa. Afr J Aquat Sci, 31(2):305-311.
- [7]EL-sharkawy, N.I. and EL-Nobi G.A.(2001): The effect of raw garlic (*Allium sativa*) on Cadmium "Cd", Lead "Pb" and Chromium "Cr" toxicities in Nile tilapia "*Oreochromis niloticus*". Zag Vet J, 29(1):163-173.
- [8]APHA (American Public Health Association) (1998): Standard methods for the examination of water and waste-APHA, WEF and AWWA, 20<sup>th</sup> ed., washington Dc, USA, 11:1193.
- [9]Amlacher, E. (1992): Pocketbook of fish diseases. Principles of the pathology of fishes (No. Ed. 6). Gustav Fischer Verlag.
- [10]Lucky, Z. (1977): Methods for the diagnosis of fish diseases. Amerind publishing Co. PV T. Ltd., New Delhi, Bombay, India.
- [11]Noga, E. J. (1996): Fish disease, diagnosis and treatment by Mosby-year Book,Inc. St. Louis, Missouri Henry, R.J.(1964):Clinical chemistry, Harper of Row Publishers, New York P.181.
- [12]Bush, A.O.; Lafferty, K. D.; Lotz, J.M. and Shostak, A.W. (1997): Parasitology meets ecology on its own terms: Margolis et al revisited. J parasitol, 83(4):575-583.
- [13]Roberts, H.E.; Palmeriro, B. and Weber, E.S. (2009): Bacterial and parasitic diseases of pet fish. Vet Clin North Am Exot Anim Pract, 12(3):609-638.
- [14]Blaxhall, P. C. and Daisley, K. W. (1973): Routine hematological methods for use with fish blood. J Fish Biol, 5(6):771-781.
- [15]Johnson, L.W.; Timmsons, D.L. and Hall, P.E. (2003): Essential laboratory mathematics: concepts and applications for the chemicals and clinical laboratory

technician. Florence, USA: Delmar Cengage learning: P. 258.

- [16]Reitman, S. and Frankel, S. (1957): A colorimetric method for the determination of serum glutamic oxalacetic and glutamic pyruvic transaminases. Amer J Clin Pathol, 28(1):56-63.
- [17]Henry, R. J.; Cannon, D.C. and Winkelman, J.W. (1974): Clinical Chemistry, principles and Techniques, 2<sup>nd</sup> edition, Harper and Row, PP: 525.
- [18]Patton, C. J. and Crouch, S. R. (1977): Spectrophotometric and kinetics investigation of the Berthelot reaction for determination of ammonia. Anal Chem, 49(3):464-469.
- [19]Stevens, A. and Wilson, I. (1996): The hematoxylin and eosin. In: Bancroft, J.P., Stevens, A. and Turner, D.R., editors. Theory and practice, of histological techniques: Churchill Livingstone New York. The text: P. 766.
- [20]Mahmoud, N. E.; Fahmy, M.M. and Badawy, M.F.M. (2014): Investigations on Mass Mortalities among *Oreochromis Niloticus* at Mariotteya Stream, Egypt: Parasitic Infestation and Environmental Pollution Impacts. Journal of Aquaculture Research & Development, 5:2
- [21]Dimitrova, M.S.; Tishinova, T. and Velcheva, V. (1994): Combined effect of zinc and lead on the hepatic super oxide dismutase-catalase system in carp (*Cyprinus carpio*). Comparative Biochemistry and Physiology Part C: Pharmacology, Toxicology and Endocrinology.108(1): 43-46.
- [22]Mayer, F.L.; Versteeg, D.J.; Mckee, M.J.; Fdmar, L.C.; Graney, R.L.; Mccume, D.C. and Rattner, B.A. (1992): Physiological and non-specific biomarkers. In: R.J. Huggett, R.A. Kimerle, P.M. Mehrle-Jr and H.L. Bergman (eds.), Biomarkers: biochemicals, physiological and histological markers of anthropogenic stress. Lewis publishers, Boca Raton, FI.

- [23]Taweel, A.; Shuhaimi-Othman, M. and Ahmad A. K. (2013): In vivo Acute Toxicity Tests of Some Heavy Metals to Tilapia Fish (*Oreochromis niloticus*). J Biol Sci, 13(5):365.
- [24]El-Seify, M. A.; Zaki, M. S.; Desouky, A. Y.; Abbash, H.; Abdel Hady, O. K. and Abou Zaida, A. A. (2011): Study on clinopathological and biochemical changes in some freshwater fishes infected with external parasites and subjected to heavy metals pollution in Egypt. Life Science Journal,8 (3):401-405.
- [25]Gheorghiu, C.; Cable, J.; Marcogliese, D.J. and Scott, M.E. (2006): Effects of waterborne zinc on reproduction, survival and morphometrics of *Gyrodactylus turnbulli* (Monogenea) on guppies (*Poecilia reticulate*). Int J Parasitol, 37(3):375-381.
- [26]Blanar, C.A.; Munkittrick, K. R.; Houlahan, J.; Maclatchy, D.L. and Marcogliese, D.J. (2009): Pollution and parasitism in aquatic animals: A metaanalysis of effect size. Aquat Toxicol, 93(1):18-28.
- [27]Ghiraldelli, L.; Martins, M. L.; Yamashita, M.M. and Jeronimo, G.T. (2006): Ectoparasites influence on the haematological parameters of Nile Tilapia and Carp cultured in the State of Santa Catarina, South Brazil. J Fish Aquat Sci, 1(3): 270-276.
- [28]O'Neill, J.G. (1981): The humeral immune response of *Salmo trutta L*. and *Cyprinus Carpio L*. exposed to heavy metals. J Fish Biol, 19(3):297-306.
- [29]Dawson, A. B. (1935): The hemopoietic response in the catfish, Ameiurus nebulosus, to chronic lead poisoning. The Biological Bulletin, 68(3): 335-346
- [30]Singh, M. (1995): Hematological responses in a fresh water teleost, *Channa punctatus* to experimental copper and chromium poisoning. J Environ Biol, 16(4): 339-341.
- [31]Mazon, A.F.; Monteiro, E.A.S.; Pinheiro, G.H.D., and Fernandes, M.N. (2002):

Hematological and physiological changes induced by short-term exposure to copper in the freshwater fish, *Prochilodus scrofa*. Braz J Biol, 62(4A):621-631.

- [32]Mishra, S. and Srivstava, A.K. (1980): The acute toxic effects of copper on the blood of a teleost. Ecotoxicol Environ Safety, 4(2): 191-194.
- [33]Nussey, G.; Van Vuren, J.H.J. and Du Preez, H.H. (1995): Effect of copper on the different white blood cell counts of the Mozambique tilapia (*Oreochromis mossambicus*). Comparative Biochemistry and Physiology Part C: Pharmacology, Toxicology and Endocrinology, 111(3):381-388.
- [34]Folmar, L.C. (1993): Effects of chemical contaminants on blood chemistry of teleost fish: a bibliography and synopsis of selected effects. Environ Toxicol Chem, 12(2): 337-375.
- [35]Marie, M. A. (1994): Toxic effects of aluminum on blood parameters and liver function of Nile cat fish *Clarias lazera*. Journal of Egyptian German Society of Zoology, 13:279-294.
- [36]Oluah, N.S. (1999): Plasma aspartate amino transferase activity in the catfish *Clarias*

*albopunctatus* exposure to sublethal zinc and mercury. Bull Environ Contam Toxicol, 63(3):343-349.

- [37]Begum, G. (2004): Carbofuran insecticide induced biochemical alterations in liver and muscle tissues of fish *Clarias batrachus* (Linn) and recovery response. Aquat Toxicol 66(1):83-92
- [38]Nouh, W. and Selim, A. (2013): Toxopathological studies on the effect of formalin and copper sulphate in tilapia as a commonly used disinfectant in aquaculture. J Appl Environ Biol Sci, 3:7-20.
- [39]Chen, C.Y.; Wooster, G.A. and Bowser, P.R. (2004): Comparative blood chemistry and histopathology of tilapia infected with *vibrio vulnificus or streptococcus iniae* or exposed to carbon tetrachloride, gentamicin or copper sulphate. Aquaculture, 239(1): 421-443.
- [40]Chavan, V.R. and Muley, D.V. (2014): Effect of heavy metal on liver and gill of fish *cirrhinus mrigala*. Int J Curr Microbiol Appl Sci, 3 (5): 277-288.

#### الملخص العربى

#### تأثير النحاس والرصاص كملوثات للمياه على اسماك البلطى النيلى المصابة بالطفيليات الخارجية

زينب مصطفي البوهي، رشا محد رضا\*، أسماء السيد العزوني قسم امراض ور عاية الاسماك، كلية الطب البيطري، جامعة الزقازيق.

في هذه الدراسة تم تقييم تأثير تركيز ١٠/١ و ٢/١ لمدة ٩٦ساعة من الجرعة نصف المميتة لكل من النحاس والرصاص على اسماك البلطي النيلي المصابة بالطفيليات الخارجية عن طريق قياس تأثيرها على كثافة وحيوية طفيل الداكتيلوجيرس والتريكودينا إلى جانب تأثيرهم على قياسات الدم والقياسات البيو كيميائية والنتائج المرضية في خياشيم النيلي البلطي تم تجميع ثلاثمائة من اسماك البلطي النيلي والمصابة طبيعيا بكل من الداكتيلوجيرس والتريكودينا وتم تقسيم الأسماك الى مجموعات متساوية، ولكل منها ثلاث تكرارت (٢٠ سمكة لكل تكرار). المجموعة الاولى تمثل المجموعة الضابطه. في حين تعرضت اسماك المجموعة الثانية والثالثة لتركيز ١٠/١ (٢٠ محم/لتر) و ٢/٢٠ (٢٠ محم/لتر) مع الجرعة تعرضت اسماك المجموعة الثانية والثالثة لتركيز ١٠/١٠ (٢٠ محم/لتر) و ٢/٢٠ (٢٠ محم/لتر) من ٩٦ ساعة من الجرعة النصف مميته من كبريتات النحاس، على التوالي. كما تعرضت اسماك المجموعة الرابعة والخامسة لتركيز وقد كشفت الدراسة التجريبية وجود علاقة عكسية بين الجرعات المحاف مي الدرعة من الرحاص، على التوالى. وقد كشفت الدراسة التجريبية وجود علاقة عكسية بين الجرعات المختلفة من النحاس والرصاص على كانوالى. الخارجية الداكتيلوجيرس والتريكودينا في خياشيم الأسماك. حيث أدت الزيادة في جرعات النحاس والرصاص الي انخفاض وقد كشفت الدراسة التجريبية وجود علاقة عكسية بين الجرعات المختلفة من النحاس والرصاص على كثافة وحيوية الطفيليات وقد كشفت الدراسة التجريبية وجود علاقة عكسية بين الجرعات المختلفة من النحاس والرصاص على كثافة وحيوية الطفيليات والخارجية الداكتيلوجيرس والتريكودينا في خياشيم الأسماك. حيث أدت الزيادة في جرعات النحاس والرصاص الي انخفاض والكالي بالمجموعات الثانية والرابعة بالمقارنة مع المحموعة الأولي. بجانب بعض التنيرات الهستوبا ولوجية في أسما الك والكالي بالمجموعات الثانية والرابعة بالمقارنة مع المحموعة الأولي بالنيكودينا و الميالي والزيمات الكبر والكالي بالمجموعات الثانية والرابعة بالمقارنة مع المحموعة الأولي. بجانب بعض التنيرات الهستوبا ولوجية في أسمر الكبر العلامات البيولوجية للتلوث البيئي (التلوث بالنحاس والرصاص) الم الم المقار الم المعموعة والم ولي المعموي في معظم عناصر الم والزيمات الكبر