Comparative Study between Anterior Chamber Iris Claw Phakic Iol and Posterior Chamber Phakic Iol (Icl) for Correction of Myopia

Ahmed S. Abdel Rehim¹, Nour Eldin A. Abdel Halim², Fathy M. Elsalhy³

^{12,3} Department of ophthalmology, Faculty of Medicine, Al-Azhar University, Cairo, Egypt Corresponding author: Fathy M. Elsalhy; Mobile: 01008825143; Email: <u>fathyelsalhy2010@gmail.com</u>

ABSTRACT

Background: Compared to other refractive surgeries, implantation of phakic intraocular lenses (pIOLs) have more desirable results and are potentially reversible procedures due to the possibility of explanting these lenses. These methods usually do not require expensive or special surgical equipment and most ophthalmologists are able to perform these procedures; however disabilities resulting from pIOLs are more severe compared to corneal refractive surgery. Due to the potential risk of damage to anterior segment structures, especially corneal endothelial cell loss.

Aim of the Work: to compare between anterior chamber (AC) pIOL and posterior chamber (PC) pIOL in patients with myopia as regard:

- 1- Uncorrected and best corrected visual acuity (UCVA & BCVA).
- 2- IOP(Intra ocular pressure).
- 3- Endothelial cell count (ECC).
- 4- Postoperative inflammation and complications.

Patients and Methods: This prospective comparative study included 30 eyes of patients suffering from high myopia at Al-Hussein University Hospital from 2017 to 2018. The patients were divided into two groups:

Group (A): included (15) eyes where Polymethyl methacrylate (PMMA) iris-fixated AC pIOL were implanted (Artisan). Group (B): included (15) eyes where the PC pIOL were implanted (Implantable CollamerLens (ICL V4).

In this study we did pre and postoperative specular microscopy, pentacam and IOP measurement by applanation tonometer to evaluate endothelial cell count and IOP changes over 6 months. The main outcome measures were central corneal ECC, the percentage of corneal endothelial cell loss and IOP changes. Secondary outcome measures were UCVA, BCVA, manifest refraction, and complications.

Results: The mean pre-operative ECC in Group A was 3365 ± 403 cell/mm² ranged from 2830 to 3846 cell/mm². In Group B, it was 3329 ± 356 cell/mm² ranged from 2901 to 3989. Post operative mean ECC in group A was 3183 ± 344 cell/mm² ranged from 2609 to 3686. In Group B, it was 3251 ± 361 cell/mm² ranged from 2432 to 3621 at 6 month after surgery. The mean percentage endothelial cell loss in group A was 5.4% While in group B, it was 2.3% at the end of the follow up period (6 months). The mean pre-operative IOP in group A was 15.63 ± 1.74 mmHg ranged from 12 to 18.2 mmHg, while in Group B, it was 15.53 ± 1.98 mmHg ranged from 13 to 20 mmHg. Post operative mean IOP in group A was 14.95 ± 1.01 mmHg ranged from 12.5 to 16.2 mmHg, while in Group B, it was 14.69 ± 1.20 mmHg ranged from 12.6 to 16.7 mmHg at 6 month after surgery. The mean pre-operative UCVA in Group A was 0.03 ± 0.011 ranged from 0.01 to 0.04, while in Group B, it was 0.06 ± 0.023 ranged from 0.01 to 0.083. And by the end of the 6th month after surgery, the mean UCVA was 0.39 ± 0.10 in Group A, while it was 0.5 ± 0.27 in Group B. The mean pre-operative BCVA in Group A was 0.3 ± 0.12 ranged from 0.16 to 0.7, while in Group B, it was $-13.72\pm3.97D$ ranged from -7D to -20.25D. by the end of the 6th month after surgery, the mean oper A was -15.3 ± 2.68 D ranged from -11D to -20D, while in Group B, it was $-13.72\pm3.97D$ ranged from -7D to -20.25D. by the end of the 6th month after surgery, the mean post operative SE was- 1.02 ± 0.53 in Group A, while it was -1.18 ± 0.67 in Group B.

Conclusion: Our study revealed that pIOLs implantation (AC IOLs or PC IOLs) in high myopes had excellent results including; stability of refraction for high myopes, reversibility, high optical quality, potential gain in visual acuity, preservation of corneal architecture, asphericity and accommodation the comparison between the two types of pIOLs proved that the ICL was superior over the Artisan as regards the effect on corneal endothelium and postoperative AC inflammation, and they were equal as regards predictability, efficacy and the effect on IOP.

3508

Keywords: Phakic intraocular lenses, endothelial cell count, high myopia.

INTRODUCTION

High myopia represents a multiple management challenge. Surgical options such as refractive lens exchange are less desirable in younger patients as they result in the total loss of accommodation and a higher risk of retinal detachment. Another option is excimer laser treatment (effective in the correction of low-to-moderate myopia). However, high refractive errors are beyond the boundaries of safety and effectiveness of corneal surgery. Even with wavefrontoptimized and wavefront-guided treatment, common concerns include lower predictability of the refractive outcome, postoperative refractive instability, and the risk of postoperative ectasia ⁽¹⁾. Thus, in the absence of contraindications, the safest and most effective procedure for treating young patients with moderate-to-high refractive errors and/or decreased corneal thickness is phakic intraocular lenses (pIOLs) implantation. This is a preferred technique, since it preserves accommodation and corneal architecture, is potentially reversible, and has outcomes that are more predictable, with faster recovery than excimer surgery ⁽¹⁾.

Refractive surgery is classified into two categories: corneal based refractive surgery and lens based refractive surgery ⁽²⁾. In corneal based refractive surgery, corneal reshaping using excimer laser has proven to be very useful in the correction of a wide spectrum of visual defects. However, common options like Laser assisted in situ keratomileusis (LASIK), Photorefractive keratectomy (PRK), Laser assisted

Received:20 / 3 /2018 Accepted:30 /3 /2018 subepithelial keratectomy (LASEK) and Epi-LASIK have shown their limitations for correction of higher myopia ⁽³⁾.

In lens based refractive surgery, refractive surgery is done either by altering the natural crystalline lens i.e clear lens extraction (CLE)⁽²⁾, or by placing an intraocular lens inside the eye in front of patient's natural lens i.e phakic IOLs (pIOLs) . pIOLs can be classified into the following three categories based on their position in the eye or their mechanism of fixation: Anterior chamber (AC) angle supported, AC irisfixated, and posterior chamber PC⁽⁴⁾. The iris-claw or lobster-claw lens was first designed by Worst in 1977 for aphakic eyes. Later, in1986, Worst and Fechner modified this IOL to a biconcave anterior chamber lens for the correction of myopia. To increase the safety of this IOL and minimize the possibility of IOL-cornea contact, in 1991 the biconcave design was changed to a convex- concave model with a lower shoulder, a thinner periphery, and a larger optic diameter (5.0mm) to reduce photopic phenomena. This lens, called the Worst myopia claw lens, has been implanted successfully since then. In 1998, the name of the lens was changed to the Artisan-Worst lens, without a change in lens design. In 2002, AMO(Abbott Medical Optics, Inc.)acquired the global distribution rights of the Artisan, now known as the Verisyse lens⁽⁵⁾.

Previously, it has been shown that these pIOLs display stable and predictable visual results. the effects of iris fixated pIOLs on endothelial cell loss have remained a matter of controversial debate ⁽⁶⁾. However, the risk for cataractogenesis, pigment dispersion, and glaucoma seem to be the principal issue with PC pIOLs ⁽⁷⁾.

AIM OF THE WORK

The aim of the work was to compare between AC pIOL and PC pIOL in patients with myopia as regard:

1- Uncorrected and best corrected visual acuity (UCVA & BCVA).

- 2- IOP (Intra ocular pressure).
- 3- Endothelial cell count (ECC).

4-Postoperative inflammation & complications.

PATIENTS AND METHODS

This prospective comparative study included 30 eyes of patients suffering from high myopia at Al-Hussein University Hospital from 2017 to 2018. The study was approved by the ethical board of Al-Azhar University and an informed written constent was taken from each participant in the study. The patients were divided into two groups:

• **Group** (A): included (15) eyes where polymethyl methacrylate(PMMA) iris-fixated AC pIOL were implanted (Artisan).

• **Group (B):** included (15) eyes where the PC pIOL were implanted (Implantable CollamerLens (ICL V4).

In this study we did pre and postoperative specular microscopy, pentacam and IOP measurement by applanation tonometer to evaluate ECC and IOP changes over 6 months.

Patient's selection

- Inclusion criteria:
 - Age between 20 40 years old of either gender.
 - Not suitable for LASIK/LASEK due to high degrees of myopia or thin corneas.

- Preoperative refractive error > -6 diopter (D) of spherical equivalent.
- Stable refraction for at least one year (< 0.5D change for >1year).
- AC depth (ACD) is more than 2.8 mm measured from corneal endothelium to the anterior lens capsule via Pentacam.
- ECC of 2800 cells/mm² or more.
- Horizontal whit to white (WTW) distance is more than 11mm in cases of ICL implantation.
- No other ocular pathology.

B) Exclusion criteria:

- Myopia other than axial myopia.
- Abnormal cornea such as keratoconus, opaque cornea or endothelial dystrophy.
- ECC less than 2800 cells/mm²
- Anterior segment pathology such as any form of cataract, pseudoexfoliation, pigment dispersion and severe iris atrophy.
- Abnormal pupil
- History and/or clinical signs of iritis or uveitis.
- Presence of anterior or posterior synechiae.
- Glaucoma or IOP greater than 21 mm.Hg.
- ACD less than 2.8 mm
- WTW distance less than 11 mm in cases of ICL.
- Posterior segment pathology such as retinal detachment, diabetic retinopathy, pre -existing macular degeneration or macular pathology.
- Diabetes mellitus.
- Previous ocular surgery.

Preoperative evaluation:

A complete history taking & ocular examination included: visual acuity, refraction, slit-lamp examination, indirect Ophthalmoscopy and specular microscopy.

-Visual Acuity:

UCVA & BCVA.

-Refraction:

Manifest and cycloplegic refraction were done, cycloplegic refraction is done one hour after instillation of 1% cyclopentolate eye drops.

-Slit Lamp Examination:

Anterior segment examination using the slit lamp was performed.

-Indirect ophthalmoscopy:

Fundus examination was done to assess the periphery as well as the central part of the retina.

- Applanation tonometry.

-Investigations:

(1) ACD (endothelium to anterior surface of crystalline lens) measurement, keratometry readings, Pachymetry, WTW distance, and Mesopic pupillary diameter using the Sirius Scheimpflug Analyzer (CSO, Costruzione Strumenti Oftalmici, Florence, Italy).

(2) Corneal ECC (central area):

Central area of the corneal endothelium was evaluated using specular microscopy. A non-contact specular microscopy was performed by Topcon SP- 1P(Topcon Medical Inc., Japan).

-Lens Power Calculation:

The manufacturers calculated the IOL power required to achieve emmetropia after they were provided with the patient's information. The patient information consisted of the preoperative spherical equivalent (SE) refraction, keratometry readings, and ACD (anatomic ACD), Pachymetry and WTW.

The procedure:

For the pIOL implantation procedure, peribulbar anesthesia or general anesthesia was used.

Povidone iodine (Betadine) 5% was used to sterilize the eye, and povidone iodine 10% to sterilize the eyelids and surrounding skin.

A plastic sterile drape (Opsite) was applied to draw away the lashes, followed by the application of a wire speculum to separate the eyelids.

For Group A

- a 2-plane, 5.2 mm or 6.2 mm posterior corneal incision is centered at 12 o'clock and 2 vertical paracenteses directed toward the enclavation area are performed at 2 o'clock and 10 o'clock.
- The pupil should be constricted to protect the crystalline lens from contact with the pIOL or the instruments during surgery. This is achieved by injecting acetylcholine (Myochol) in the AC at the beginning of the procedure.
- After the AC is filled with a cohesive Ophthalmic Viscoelastic Device (OVD), the IOL is introduced and rotated 90 degrees into a horizontal position. The pIOL is fixated with an enclavation needle that has a bent shaft and a bent tip that pushes the iris into both claws.
- The needle is introduced through one paracentesis and holds the fold of iris while the pIOL is slightly depressed with the implantation forceps so the claws will automatically grasp the iris. Hands are then switched, and the same maneuver is performed through the other paracentesis.
- If the pIOL is not well centered, enclavation can be released by pushing in the central portion of the claw with the enclavation needle. A peripheral iridectomy(PI) is performed at 12 o'clock to prevent pupillary block. The viscoelastic is removed.
- The corneal wound is then sutured with interrupted 10-0 nylon Sutures or figure of eight suture.
- Subconjunctivally, Gentamycin 20 000u and Dexmathasone 2.5mg were injected.

For Group B

- The pupil should be dilated to implant the ICL in the ciliary sulcus
- Correct loading of the ICL in the cartridge and the injector is essential for correct and easy implantation
- Two paracenteses made by MVR 20G were performed at 12 o'clock and 6 o'clock.
- The AC is filled with a dispersive (Hydroxypropyl methyl cellulose 1.4%) or a cohesive low-viscous OVD injected through the side port to partially inflate the AC to protect the corneal endothelium and crystalline lens from surgical trauma.
- A clear corneal tunnel incision was done by an angled keratome 3.2 mm centerd temporal
- The cartridge is inserted bevel down, and the ICL is carefully injected slowly using the MicroSTAAR injector (STAAR Surgical)

- OVD was injected on top of the ICL
- Once the lens unfolds, the marks on the footplates are checked for proper orientation
- The haptics are gently pushed under the iris with a blunt spatula.
- Methacholine is injected into the AC to induce pupil constriction after removal of the OVD
- A peripheral iridectomy should be performed with scissors
- Finally, the wounds are hydrated. **Post-operative medication:**
- Topical Prednisolone acetate 1% eye drops every two hours (while the patient is awake only) for one week then tapered gradually over six weeks.
- Topical Gatifloxacin 0.3% eye drops every two awaken hours for one week then four times per day for two weeks.
- Combined Tobramycin 3% with Dexamethasone phosphate 0.1% eye ointment once before sleep for one week.
- Actezolamide 500 mg tablet every 12 hours for 5 days. **Postoperative follow-up:**

Initial postoperative examination was done on the first day postoperative followed by periodic follow-ups on the first week then after one month, three months and six months.

In each visit the following was done:

- 1- UCVA.
- 2- BCVA and residual refractive error.
- 3- Postoperative astigmatism.
- 4- Checking IOP using applanation Tonometer.
- 5- ECC will be done using the non contact specular microscope at the sixth month after implantation and compared with the preoperative data.
- 6- Slit lamp examination for assessment of: Corneal status, Inflammation: iritis detection, IOL position and enclavation, pupil shape, vault evaluation and lenticular changes.

7- Retinal evaluation.

Statistical analysis

Recorded data were analyzed using the statistical package for social sciences, version 20.0 (SPSS Inc., Chicago, Illinois, USA). Quantitative data were expressed as mean \pm standard deviation (SD). Qualitative data were expressed as frequency and percentage.

The following tests were done:

- Independent-samples t-test of significance was used when comparing between two means.
- Paired sample t-test of significance was used when comparing between related sample.
- A one-way analysis of variance (ANOVA) when comparing between more than two means.
- Chi-square (X2) test of significance was used in order to compare proportions between two qualitative parameters.
- The confidence interval was set to 95% and the margin of error accepted was set to 5%. So, the p-value was considered significant as the following:
- Probability (P-value)
 - P-value <0.05 was considered significant.
 - P-value < 0.001 was considered as highly significant.
 - P-value >0.05 was considered insignificant.

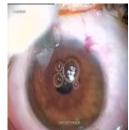

. (A): The corneal incision

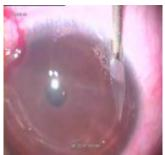

(B): vertical paracenteses directed toward the enclavation area are performed at 2 o'clock.

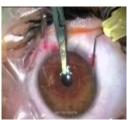

(C): The pIOL is fixated with an enclavation needle

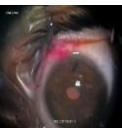

(D) peripheral iridectomy is performed at 12 o'clock

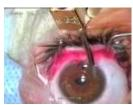

(E) The viscoelastic is removed. Fig. 1: Implantation of Artisan implants.

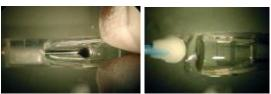

(A) loading of ICL

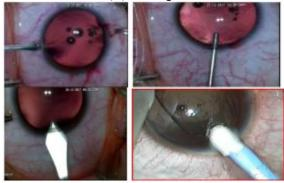

- (B) Paracentesis
- (C) Injection of OVD
- (D) Corneal incision
- (E) Injection of the ICL

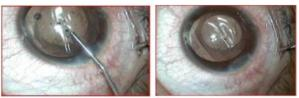

(F) Injection of OVD on top of the ICL (G) Unfolding of the ICL

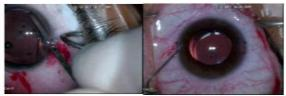

(H) Implantation of the ICL in the ciliary sulcus & Injection of methacholine

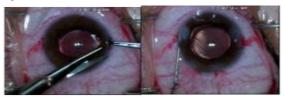

(I) PI & Stromal hydration **Fig. 2:** Implantation of ICL

RESULTS

This study was conducted on 30 eyes of 18 patients divided into two groups, each included 15 eyes:

Group (A): In which the PMMA iris-fixated AC pIOL (ARTISAN) was implanted.

Group (B): In which the PC pIOL (ICL V4) was implanted. Group A included male (10%) and 9 females (90%), the mean age of which was 23.50 years \pm 3.41 ranged from 20 to 28 years.

Group B included 4 males (50%) and 4 females (50%), the mean age of which was 25.00 years ± 4.81 ranged from 21 to 35 years.

Postoperative :

The mean UCVA was $0.39 (6/18) \pm 0.10$ in Group A, while it was $0.5 (6/12) \pm 0.27$ in Group B.

The mean BCVA was $0.49(6/12) \pm 0.12$ in Group A, while it was $0.62(6/9) \pm 0.23$ in Group B.

The mean SE was -1.02 \pm 0.53 in Group A, while it was - 1.18 \pm 0.67 in Group B.

The mean cylindrical error in Group A was -1.10 ± 0.70 ranged from -0.25D to -3D, while in Group B, it was $-1.07\pm0.56D$ ranged from -0.55D to -2 D.

The mean IOP in group A was 14.95 ± 1.01 mmHg. ranged from 12.5 to 16.2 mmHg, while in Group B, it was 14.69 ± 1.20 mmHg ranged from 12.6 to 16.7 mmHg at 6 month after surgery.

The mean ECC in group A was 3183 ± 344 cell/mm² ranged from 2609 to 3686. In Group B, it was 3251 ± 361 cell/mm² ranged from 2432 to 3621 at 6 month after surgery.

The mean ACD in group A was 3.17 ± 0.22 mm ranged from 2.88 to 3.52 mm, while in Group B, it was 3.25 ± 0.27 mm ranged from 2.92 to 3.8 mm.

The mean corneal thickness in group A was 523.27 ± 30.28 µm ranged from 469 to 577 µm while in Group B, it was 516.00 ± 21.66 µm ranged from 477 to 549 µm.

D		Group A		roup B		
Parameter	Mean ± SD	Range	Mean ± SD	Range		
SE (D)	-15.35 ± 2.86	-20.00 11.00	-13.72 ± 3.97	-720.25		
ACD (mm)	3.17 ± 0.22	2.88-3.52	3.25±0.27	2.92 - 3.8		
CCT (µm)	523.27 ± 30.28	469 - 577	516.00±21.66	477 – 549		
ECC (cell/mm ²)	3365 ± 403	2830 - 3846	3329±356	2901 - 3989		
Cylinder (D)	-1.17 ± 0.70	-2.500.25	-1.54±0.59	-2.50.75		
ACD: anterior chamber depth; CCT: central corneal thickness;						
ECC: endothelial	cell count ; SE: spherical ec	quivalent				

 Table (1): Preoperative patient characteristics.

Four eyes were operated under local anesthesia (40%) while 6 eyes under general anesthesia (60%)in group A. while 3 eyes were operated under local anesthesia (37.5%) and 5 eyes under general anesthesia (62.5%)in group B.

Postoperative results:

In Group A, the mean pre-operative UCVA was $0.03 (1/60) \pm 0.011$ ranged from 0.01 (CF at 50cm) to 0.04 (2/60), while in Group B, it was $0.06 (4/60) \pm 0.023$ ranged from 0.01 (CF at 50cm) to 0.083 (5/60). The difference between the two groups was statistically significant (P<0.001).

Postoperative UCVA had statistically significant difference between both groups in all follow up periods (P = 0.045). By the end of the 6th month after surgery, the mean UCVA was 0.39 (6/18) \pm 0.10 in Group A, while it was 0.5 (6/12) \pm 0.27 in Group B.

Table (2): Changes in the mean postoperative UCVA from the preoperative value

UCVA	Group A (N=15)	Group B (N=15)	t-test	p-value
Pre-operative				
Mean±SD	0.031 ± 0.011	0.066±0.023	5.317	< 0.001
Range	0.010-0.040	0.010-0.085	3.317	<0.001
Post-operative				
Mean±SD	0.397±0.106	0.530±0.272	2.014	0.045
Range	0.160-0.600	0.250-1.000	2.014	0.043
Mean diff.	0.356	0.464		
Paired sample t-test	13.301	6.252		
p-value	<0.001	< 0.001		

In Group A, the mean pre-operative BCVA was 0.3 (6\18) \pm 0.12 ranged from 0.16 (6\36) to 0.7 (6\9), while inGroup B, it was0.4 (6\18) \pm 0.22 ranged from 0.25 (6\24) to 1.00 (6\6). The difference between the two groups was statistically significant (P=0.007).

Post-operatively, the BCVA had improved from its pre-operative value in both groups starting from the 1st week after surgery. Postoperative BCVA had statistically insignificant difference between both groups in all follow up periods (P = 0.069).

By the end of the 6th month after surgery, the mean BCVA was $0.49(6/12) \pm 0.12$ in Group A, while it was $0.62(6/9) \pm 0.23$ in Group B.

Comparative Study...

BCVA	Group A (N=15)	Group B (N=15)	t-test	p-value
Pre-operative				
Mean±SD	0.301±0.126	0.497±0.226	2.934	0.007
Range	0.160-0.700	0.250-1.000	2.934	0.007
Post-operative				
Mean±SD	0.498 ± 0.128	0.627±0.231	1.892	0.069
Range	0.300-0.800	0.300-1.000	1.892	0.069
Mean diff.	0.197	0.130		
Paired sample t-test	4.248	2.554		
p-value	0.002	0.035		

Emmetropia was aimed in all eyes.(Table 4) shows that : In Group A, the mean pre-operative spherical error was -15.3 ± 2.68 D ranged from -11D to -20D, while in Group B, it was -13.72 ± 3.97 D ranged from -7D to -20.25D. The difference between the two groups was statistically insignificant (P= 0.196).

And by the end of the 6th month after surgery, the mean post operative SE was- 1.02 ± 0.53 in Group A, while it was -1.18 ± 0.67 in Group B.

postoperative spherical error had no statistically significant difference between both groups in all visits through out the follow up period (P=0.457).

Table (4): Changes in the mean postoperative spherical error from the preoperative value			1 • 1 • 6 • 41	4. 1
	Table (4): Changes in the mean	postoperative sp	onerical error from the	preoperative value

SE	Group A (N=15)	Group B (N=15)	t-test	p-value
Pre-operative				
Mean±SD	-15.35±2.68	-13.72±3.97	1.751	0.196
Range	-2011	-20.257	1.751	0.170
Post-operative				
Mean±SD	-1.02±0.53	-1.18±0.67	0.57	0.457
Range	-2.50.5	-30.5		
Mean diff. (%)	14.33	12.54		
Paired sample t-test	-19.697	-13.155		
p-value	< 0.001	< 0.001		

In Group A, the mean pre-operative cylindrical error was $-1.17 \pm 0.70D$ ranged from -0.25D to -2.5D, while in Group B, it was $-1.54 \pm 0.59D$ ranged from -0.75D to -2.5D. The difference between the two groups was statistically insignificant (P= 0.147).

The corneal wound was oriented superiorly in Group A and temporally in Group B irrespective to the axis of astigmatism present.

Postoperative cylindrical error had no statistically significant difference between both groups in all visits through out the follow up period (P=0.854).

Table (5): Change	es in the mean	postoperative	cylindrical error	r from the pre	operative value.
		r			r

Cylinder	Group A (N=15)	Group B (N=15)	t-test	p-value
Pre-operative				
Mean±SD	-1.17±0.70	-1.54±0.59	2.237	0.147
Range	-2.50.25	-2.50.75	2.237	0.147
Post-operative				
Mean±SD	-1.10±0.70	-1.07±0.56	0.094	0.854
Range	-30.25	-20.55		
Mean diff.	0.07	0.47		
Paired sample t-test	-0.405	-1.184		
p-value	0.691	0.063		

In Group A, the mean pre-operative IOP was 15.63 ± 1.74 mmHg ranged from 12 to 18.2 mmHg, while in Group B, it was 15.53 ± 1.98 mmHg ranged from 13 to 20 mmHg. The difference between the two groups was statistically insignificant (P= 0.884).

Postoperative IOP had statistically insignificant difference between both groups (P>0.05).

Ahmed Abdel Rehim et al.

Table (6): Changes in the mean postoperative IOP from	<u> </u>		44.4	1
ЮР	Group A (N=15)	Group B (N=15)	t-test	p-value
Pre-operative				
Mean±SD	15.63±1.74	15.53±1.98	0.147	0.884
Range	12-18.2	13-20	0.147	0.004
After 1 day				
Mean±SD	17.42±1.35	16.63±1.74	1.372	0.181
Range	13.4-17.12	12-18.2		
After 1 weeks				
Mean±SD	16.65±0.90	17.61±2.10	1.627	0.115
Range	13.8-17.2	10.4-18		
After 1 months				
Mean±SD	15.45±1.01	16.05±1.24	1.453	0.157
Range	12.6-16.2	12.6-16.9		
After 3 months				
Mean±SD	14.43 ± 1.14	14.78±1.15	0.837	0.409
Range	12.3-16.5	12.9-16.6		
After 6 months				
Mean±SD	14.95±1.01	14.69±1.20	0.642	0.526
Range	12.5-16.2	12.6-16.7		
Mean diff. between pre-operative and after 6 months	0.260	0.840		
Paired sample t-test	0.642	1.405		
<i>p-value</i>	0.526	0.171		

Table (6): Changes in the mean postoperative IOP from the preoperative value.

The mean pre-operative ECC in Group A was 3365 ± 403 cell/mm² ranged from 2830 to 3846 cell/mm². In Group B, it was 3329 ± 356 cell/mm² ranged from 2901 to 3989 cell/mm². The difference between the two groups was statistically insignificant (P = 0.798). Postoperative ECC had no statistically significant difference between both groups through out the follow up period (P= 0.602). The mean percentage endothelial cell loss in group A was 5.4% at the end of the follow up period (6 months). It seems that surgical trauma together with close proximity of the pIOL (Artisan) to the endothelium are the main causes of the reduction of ECC.

While in group B, it was 2.3% at the end of the follow up period (6 months). Here, it seems that only surgical trauma is the main cause of the decrease in ECC. There was statistically high significant difference between the two groups in percentage endothelial cell loss (P < 0.001), with more loss in group A.

ECC	Group A (N=15)	Group B (N=15)	t-test	p-value
Pre-operative				
Mean±SD	3365±403	3329±356	0.067	0.708
Range	2830-3846	2901-3989	0.007	0.798
Post-operative				
Mean±SD	3183±344	3251±361	0.528	0.602
Range	2609-3686	2432-3621		
Mean diff. (%)	182 (5.4%)	78 (2.3%)	14.419	<0.001 (HS)
Paired sample t-test	1.330	0.596		
p-value	0.194	0.556		

Table (7): Changes in the mean postoperative ECC from the preoperative value.

Patient compliance and satisfaction:

Group A: Patient satisfaction was encountered in 14 eyes (93%) with only one eye (7%) where the patient was not satisfied with the quality of vision. Although this patient achieved UCVA of 0.25 (6\24) and BCVA of 0.67 (6\9), he had residual cylindrical error of -2.5D and spherical error of -1.5D that might be the cause of the complaint, so cycloplegic refraction is mandatory in all cases of pIOLs. Night glare was complained of in three eyes (20%) after 1month of the surgery that was minimized to only 1 eye (6%) after 3months. This was related to pupil dilatation size in darkness rather than pupil ovalization.

Group B: Patient satisfaction was encountered in all eyes (100%) Night glare was complained of in two eyes (13%) till one month after surgery that was minimized to only one eye (6%) after two months. This was related to slightly central PI.

Complications:

Anterior uveitis occurred in 3 eyes (20%) of group A after surgery all responded well to topical and oral steroids, Slight pupil ovalization was reported in 1 eye (6%) in group A which were visually insignificant and not accompanied by any other problem, Iris-tissue depigmentation and atrophy at the enclavation site occurred in (13%) 2 eyes at the last follow-up. Crystalline lens opacities, retinal detachment, and pupillary block were not observed in both groups.

DISCUSSION

The results we got in our study concerning effectiveness, predictability, stability and improvement in visual acuity were similar to many previous studies of pIOLs.

After 6 months follow up, all eyes (100%) had UCVA of 0.25 (6\24) or better six months after surgery, the recorded levels of UCVA and BCVA in patients with high myopia due to myopic chorioretinal degeneration must be considered.

Regarding final refraction; 90 % of eyes were within \pm 1.50 D of emmetropia, only one eye in group A (3%) had residual cylindrical error of -2.5 D and spherical error of -1.5D that might be due to improper preoperative cycloplegia, so cycloplegic refraction is mandatory in all cases of pIOLs. The refractive results were stable and the BCVA improved one to two lines from the preoperative values.

Regarding glare and halos; night glare was complained in group A (Artisan) in three eyes (20%) after 1 month of the surgery that was minimized to only 1 eye (6%) after 3 months. This might be attributed to pupil dilatation in darkness rather than pupil ovalization.

In group B (ICL), it was complained in two eyes (13%) till one month after surgery that was minimized to only one eye (6%) after two months.

By the end of the follow up period; glare and halos were not complained by any patient in both groups This was the same explanation as **Maroccos** *et al.* ⁽⁸⁾ who reported significantly less glare and halos with the Artisan pIOL than with other pIOLs, especially the 6.0 mm optic. This was attributed to the larger optic (6.0 mm versus 5.0 mm) and the fixation of the IOL to the iris, which causes less pupil dilation. Therefore, the 6.0 mm optic iris-fixated pIOL seems to be preferable to the 5.0 mm optic.

In the ICL FDA study, a larger incidence of glare and halos, approximately 8.5%, was reported. The authors concluded that the incidence of glare and halos decreased or remained unchanged from before the operation after ICL surgery ⁽⁹⁾.

Regarding the cylindrical error; our results reported no significant increase in postoperative cylindrical error with both Artisan and ICL. For ICL We attributed this to the small incision of 3.2 mm required for ICL implantation.

For Artisan: The corneal wound was oriented superiorly (at 90°) irrespective to the axis of astigmatism present

Because the PMMA iris claw IOL (Artisan/ Verisyse) is not foldable, it requires an incision that approximately equals the optic diameter (5.0 or 6.0 mm), which may induce surgically induced astigmatism (SIA).

According to **Kohnen** *et al.* ⁽¹⁰⁾, SIA after the 5.0 to 6.0 mm incisions is less than one might expect. **Menezo** *et al.* ⁽¹¹⁾ reported no significant increase in postoperative astigmatism. Similar results were reported by **Menezo** *et al.* ⁽¹¹⁾, after AC pIOL. Moreover, a decrease in the preoperative cylindrical error in 8 eyes (53%) in group A (Artisan) and in 10 eyes (66%) in group B (ICL) in our study occurred when the incision was coinciding with the axis of the steepest meridian. On the other hand, the SIA after ICL implantation was 0.45D

The major statistically significant finding in our study was the decrease in the endothelial cell count (ECC) in both groups. The total endothelial cell loss was 5.4 % in group A (Artisan) and 2.3% in group B (ICL) at 6 months postoperative. There was statistically highly significant difference between the two groups in percentage endothelial cell loss (P < 0.001), with more loss in group A This might be attributed to the damage of the corneal endothelium by direct close contact between the Artisan and the inner surface of the cornea either during implantation or from postoperative changes in Artisan position with leaning forward or eye rubbing. Moreover, chronic postoperative subclinical inflammation, which was more with the Artisan, might cause direct toxicity to the endothelium and led to further damage. However the less decrease in the ECC in the ICL group was only attributed to direct trauma to the endothelium during surgery.

Coullet *et al.* ⁽¹³⁾ reported a decrease of 9.4% and 9% in endothelial cell counts following Artisan and Artiflex implantation after 1 year, respectively. **Doors** *et al.* ⁽¹⁴⁾ described a decrease of 3.3% 12

Doors *et al.* ⁽¹⁴⁾ described a decrease of 3.3% 12 months after after Artisan/Artiflex implantation. **Karimian** *et al.* ⁽¹⁵⁾ reported a decrease of 10.1 %

Karimian *et al.* ⁽¹⁵⁾ reported a decrease of 10.1 % corneal endothelial cells after three years following implantation of Artisan /Artiflex pIOL.

Bouheraoua *et al.* ⁽⁶⁾ found that the endothelial cell loss was 6.27% at 1 year after Artisan pIOLs implantation.

In a recent study done on **Guerra** *et al.* ⁽¹⁾, the mean endothelial cell loss was 2.68 % at 12 months after implantation of Verisyse pIOL.

As for ICL; a more endothelial cell loss of 5.2% - 5.5% was documented after 12 months by **Jiménez-Alfaro** *et al.* ⁽⁷⁾. Moreover; *ICL in Treatment of Myopia (ITM) Study Group* ⁽¹⁶⁾ reported an endothelial cell loss of 8.4-9.7%, three years postoperative. Researchers therefore considered surgery to be the cause of the early corneal endothelial cell loss for both types of pIOL.

Factors leading to corneal endothelial cell loss after pIOL implantation, were studied by many authors who reported a yearly corneal endothelial cell loss of 1.0% for a mean minimum distance of 1.43mm between the edge of the pIOL and the corneal endothelium; the loss was 1.7% for a mean minimum distance of 1.20mm and 0.2% for a mean minimum distance of 1.66mm. They also expected that a critical corneal endothelial cell level of 1500 cells/mm2 would be reached 18 years after Artisan/Artiflex implantation ⁽¹⁴⁾.

Regarding Pigment Dispersion/Lens Deposits: two cases of inflammatory cell deposits on the IOL surface had been reported in the present study of group A. This might be due to the fact that the optic of the Artisan has an anterior vault to prevent iris chaffing Pigment cells are occasionally visible on the pIOL optic in the early postoperative period from surgical trauma. Iris pigment defects at the site of enclavation as a possible source of pigment dispersion ⁽¹⁰⁾.

Similar results were described by **Stulting** *et al.* ⁽¹⁷⁾ reported a long-term incidence of 6.6 - 6.9% pigment dispersion after Artisan implantation

No cases of neither pigment dispersion nor lens deposits in Group B had been reported in our study. This might be due to the Collamer of the ICL inhibits protein adhesion and deposition. However, if the distance between the crystalline lens and PC pIOL is increased, the PC pIOL is closer to the iris with the consequent risk for pigment dispersion ⁽¹⁰⁾.

Regarding chronic postoperative subclinical AC *inflammation in our study* has been a major concern in 30% of eyes in group A (Artisan). This was because this pIOL is fixated directly to the iris tissue and causes pressure or shear forces when the eye is moving or patients rub their eyes. This may lead to injury or increased permeability of the iris vessels with breakdown of the blood–aqueous barrier and chronic release of inflammatory mediators, on the other hand; no cases of chronic intraocular inflammation have been reported in group B (ICL).

Similarly; **Moshirfar** *et al.* ⁽¹⁸⁾ reported elevated flare levels after Artisan.

On the other hand; **Groß** *et al.* ⁽¹⁹⁾ reported no elevated flare levels after Artisan.

Regarding pupil ovalization one case (6%) of slight occurred after Artisan implantation in group A which might be due to slight unequal enclavation, while,No any case of pupil ovalization was reported with ICL group B.

Stulting *et al.* ⁽¹⁷⁾ report an incidence of 13.0% of asymptomatic oval pupil one day postoperative, after iris fixated pIOL

Regarding postoperative decentration of pIOL had not occurred in any case of both groups. Postoperative decentration is possible in AC pIOLs if the enclavation is not sufficient. This can lead to difficulties if the pupil itself is decentered and the optical axis is not in the middle of the pupil.

Regarding pIOL rotation or dislocation; no cases of Artisan IOL rotation or dislocation had occurred .

As for ICL; no cases of dislocation nor rotation had occurred in our study due to accurate WTW measurement which was done using the Scheimpflug photography.

Regarding IOP elevation after Artisan were reported in our study, this might be due to the anterior chamber angle which is not generally thought to be affected by the haptics of the iris-claw AC pIOL.

On the contrary; **Yamaguchi** *et al.* ⁽²⁰⁾ reported that after implantation of an Artisan/Verisyse pIOL, partial narrowing of the AC angle of more than 5° occurred in the area where the pIOL haptics pinched the iris. This did not affect IOP.

Due to the position of the PC pIOL, the iris may be pushed forward and cause acute pupillary block glaucoma. The diameter of PC pIOLs is involved in this pathophysiological process ⁽⁷⁾. Many authors stated that, a peripheral iridectomy or iridotomy was necessary to prevent acute pupillary block glaucoma ⁽²¹⁾.

On the other hand, **Kamiya** *et al.* ⁽¹²⁾; did not report a statistically significant IOP increase after ICL implantation.

Regarding cataract formation although; one of the most common expected complications after pIOLs is cataract formation, yet; we did not report any case of cataract formation after Artisan or ICL over the follow up period. For Artisan it attributed to its insertion in the AC over a miotic pupil and its far location from the crystalline lens which was also explained by **Kohnen et al.** ⁽¹⁰⁾.

On the Contrary; **Chen** *et al.* ⁽²²⁾ reported that the incidence of cataract was 8.5% for the ICL pIOL and 1.1%

for the myopic Artisan/Verisyse pIOL while no cataracts with the Artiflex pIOL. Also, **Stulting** *et al.* ⁽¹⁷⁾ reported a nuclear cataract rate of 3% after implantation of an iris-fixated pIOL. **Sanders** *et al.* ⁽⁹⁾, stated that 0.6% developed significant lens opacity in the ICL's FDA trial.

While **Azar and Ghanem** ⁽²³⁾ stated that metabolic disturbances induced by the implant might also be partially responsible for cataract formation. However, a longer follow up is needed as it may detect more cases of cataract.

No cases of RD occurred in our study, with both types. Mostly this was due to thorough preoperative and postoperative fundoscopic investigation.

postoperative fundoscopic investigation. On the contrary; **Stulting** *et al.* ⁽¹⁷⁾ reported a RD rate of 0.3% per year after Artisan/Verisyse implantation. However; this was similar to RD rates that had been reported in the highly myopic population that did not have refractive surgery ⁽²⁴⁾. While *ITM study group*, ⁽¹⁶⁾ found only three eyes of RD.

The present study revealed the ICL vault (distance from the anterior lens surface and the center of ICL optic from the posterior surface) was within the ideal range [from $\frac{1}{2}$ CCT to 1 $\frac{1}{2}$ CCT (250 µm to 750µm)] in 15 cases (100%)

Other complications of iris-fixated pIOL implantation are ischemic blown pupil (Urrets-Zavalia syndrome), early postoperative hyphema, and ischemic optic neuropathy ⁽²⁵⁾. Another rare complication is implantation of a pIOL with incorrect power. Due to the aim of the surgery is to correct ametropia as precisely as possible, this complication should not occur with current formulas.

CONCLUSION

Our study revealed that pIOLs implantation (AC IOLs or PC IOLs) in high myopes had excellent results including; stability of refraction for high myopes, reversibility, high optical quality, potential gain in visual acuity, preservation of corneal architecture, asphericity and accommodation. Moreover, correction is not limited by corneal thickness or topography. However, selection between these two types of pIOLs depends on some criteria including; ACD and pupil size.

ACD less than 2.8mm measured from the endothelium is considered a limitation for both Artisan and ICL. So we recommend ICL implantation in eyes with ACD 2.8 mm or more.

Pupil size; which acts as an important factor in preventing postoperative glare and halos, Artisan having a larger optic (6.0mm), is recommended in eyes with larger mesopic pupil diameter. However, a preoperative mesopic pupil larger than 5.0mm should be considered a limitation to both Artisan and ICL pIOLs.

Some precautions that should be made to avoid unnecessary complications of pIOLs. Among these precautions is; Preoperative Endothelial Cell Count (ECC) measurement, using specular microscopy, is obligatory. Patients with endothelial damage or ECC below 2000 cell/mm2 should not receive a pIOL especially the Artisan IOL accurate preoperative white to white measurement using the Scheimpflug photography or a caliber is mandatory to avoid implantation of undersized or oversized ICL and to prevent postoperative rotation or decentration of the pIOL, fundoscopic examination is required to rule out retinal changes or vitreoretinal pathologies and to perform prophylactic laser photocoagulation if required. Last but not least; a peripheral iridectomy is mandatory to prevent pupillary block glaucoma. Performing an "intraoperative" peripheral iridectomy for both types of pIOL is better than a preoperative Nd:YAG which might be small and insufficient.

The present work studied the effects of both PMMA iris-fixated AC pIOL (Artisan) and PC pIOL (ICL) and compared them together. In both types; the surgery was safe, effective, predictable and had a low complication rate. It also provided rapid visual rehabilitation and long term stability.

Hence, the comparison between the two types of pIOLs proved that the ICL was superior over the Artisan as regards the effect on corneal endothelium and postoperative AC inflammation, and they were equal as regards predictability, efficacy and the effect on IOP.

REFERENCES

- 1) Guerra MG, Silva AMM, Marques SHM *et al.* (2017): Phakic Intraocular Lens Implantation: Refractive Outcome and Safety in Patients with AnteriorChamber Depth between 2.8 and 3.0 versus ≥3.0 mm. Ophthalmic Res., 57(4):239-246.
- 2) Ferroni C (2008): Refractive surgery in the third millennium. Highlights of Ophthalmology, 36 (5): 11-13.
- Galvis V, Tello A and Carreño N (2008): Phakic IOLs, Types and preferred technique. Highlights of Ophthalmolgy, 36, No. 5: 2-5.
- 4) Sanz Díez p, Estrada AV, Buenaga RF and Alio' JL (2017): Iris-Supported Phakic IOLs Implantation in Patients with Keratoconus.in Keratoconus, Part of the series Essentials in Ophthalmology: Springer International Publishing Switzerland.
- 5) Alio' JL and Perez-Santonja JJ (2012): Phakic intraocular lenses and their role in modern refractive surgery.Refractive Surgery With Phakic IOLS Fundamentals and Clinical Practice. 2nd ed New Delhi: Jaypee Brothers. pp. 5–11.
- 6) Bouheraoua N, Bonnet C, Labbé A, Sandali O, Lecuen N and Ameline B (2015): Irisfixated phakic intraocular lens implantation to correct myopia and a predictive model of endothelial cell loss. J Cataract Refract Surg., 41(11):2450-2457.
- 7) Jiménez-Alfaro I, Benítez del Castillo JM, García-Feijoó J, Gil de Bernabé JG and Serrano de la Iglesia JM (2001): Safety of posterior chamber phakic intraocular lenses for the correction of high myopia; anterior segment changes after posterior chamber phakic intraocular lens implantation. Ophthalmology, 108:90–99.
- 8) Maroccos R, Vaz F, Marinho A, Guell J and Lohmann CP (2001): Blendemp-findlichkeit und Halos nach "phakic IOL"-Operation zur Behandlung einer hohen Myopie. [Glare and halos after "phakic IOL" surgery for the correction of high myopia] Ophthalmologe, 98:1055–1059.
- 9) Sanders DR, Vukich JA, Doney K and Gaston M (2003): Implantable Contact Lens in Treatment of Myopia Study Group. US Food and Drug Administration clinical trial of the implantable contact lens for moderate to high myopia. Ophthalmology, 110(2):255-266.
- 10) Kohnen T, Kook D, Morral M and Güell JL (2010): Phakic Intraocular Lenses Part 2: Results and complications. J Cataract Refract Surg., 36:2168-2194.

- 11) Menezo JL, Aviño JA, Cisneros A, Rodriguez-Salvador V and Martinez-Costa R (1997): Iris claw phakic intraocular lens for high myopia. J Refract Surg., 13:545–555.
- 12) Kamiya K, Shimizu K, Aizawa D, Igarashi A and Komatsu M (2009): Surgically induced astigmatism after posterior chamber phakic intraocular lens implantation. Br J Ophthalmol., 93:1648–1651.
- 13) Coullet J, Guëll J-L, Fournié P, Grandjean H, Gaytan J

and Arné J-L (2006): Iris-supported phakic lenses (rigid vs foldable version) for treating moderately high myopia: randomized paired eye comparison. Am J Ophthalmol., 142:909–916.

- 14) Doors M, Berendschot TTJM, Webers CAB and Nuijts RMMA (2010): Model to predict endothelial cell loss after irisfixated phakic intraocular lens implantation. Invest Ophthalmol Vis Sci., 51:811–815.
- 15) Karimian F, Baradaran-Rafii A, Hashemian SJ, Hashemloo A, Jafari ME, Yaseri M, Ghahari E and Akbarian S (2014): Comparison of three phakic intraocular lenses for correction of myopia. J Ophthalmic Vis Res., 9:427–433.
- **16) ICL in Treatment of Myopia (ITM) Study Group (2004):** United States Food and Drug Administration clinical trial of the Implantable Collamer Lens (ICL) for moderate to high myopia; three-year follow-up. Ophthalmology, 111:1683– 1692.
- 17) Stulting RD, John ME, Maloney RK, Assil KK, Arrowsmith PN and Thompson VM (2008): Three-year results of Artisan/Verisyse phakic intraocular lens implantation; results of the United States Food and Drug Administration Clinical Trial; the U.S. Verisyse Study Group. Ophthalmology, 115:464–472.
- **18)** Moshirfar M, Holz HA and Davis DK (2007): Two-year follow-up of the Artisan/ Verisyse iris-supported phakic intraocular lens for the correction of high myopia. J Cataract Refract Surg., 33:1392–1397.
- 19) Groß S, Knorz MC, Liermann A, Troost R, Weigold S, Jendritza B and Liesenhoff H (2001): Ergebnisse nach Implantation einer Worst Iris Claw Lens zur Korrektur der hohen Myopie. [Results of implantation of a Worst Iris Claw lens for correction of high myopia] Ophthalmologe, 98:635–638.
- 20) Yamaguchi T, Negishi K, Yuki K, Saiki M, Nishimura R, Kawaguchi N and Tsubota K (2008): Alterations in the anterior chamber angle after implantation of iris-fixated phakic intraocular lenses. J Cataract Refract Surg., 34:1300– 1305.
- 21) Rosen E and Gore C (1998): Staar Collamer posterior chamber phakic intraocular lens to correct myopia and hyperopia. J Cataract Refract Surg., 24:596–606.
- 22) Chen L-J, Chang Y-J, Kuo JC, Rajagopal R and Azar DT (2008): Metaanalysis of cataract development after phakic intraocular lens surgery. J Cataract Refract Surg., 34:1181– 1200.
- 23) Azar D T and Ghanem RC (2008): Phakic Intraocular Lenses in Ophthalmology, Yanoff & Duker, 3rd ed.
- 24) Güell JL, Morral M, Gris O, Gaytan J, Sisquella M and Manero F (2008): Five-year follow-up of 399 phakic Artisan-Verisyse implantation for myopia, hyperopia, and/or astigmatism. Ophthalmology, 115: 1002-1012.
- 25) Park SH, Kim SY, Kim HI and Yang SW (2008): Urrets-Zavalia syndrome following iris-claw phakic intraocular lens implantation. J Refract Surg., 24:959–961.