Image Case: Gastric Corpus Angiodysplasias in 61 years old Egyptian Man Presented by Dysphagia

Mohamad Refaey, Tarik Zaher

Department of Tropical Medicine, Faculty of Medicine, Zagazig University, Egypt

Corresponding Author Tarik Zaher Upper gastrointestinal endoscopy of 61 years old Egyptian man presented by dysphagia revealed : normal esophageal mucosa without

Mobile: +0201001855393

E mail: tareqzaher@gmail.com

Key words: Gastric;Angiodysplasi as

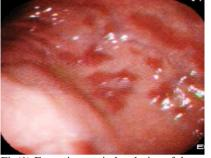

Fig(1):Extensive angiodysplasias of the corpus of the stomach.

masses, ulcers nor stricture; just sliding hiatus hernia. On examination of the stomach there were extensive angiodysplasias of the corpus of the stomach as shown in figures (1) and (2).

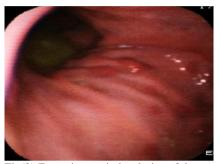

Fig(2):Extensive angiodysplasias of the corpus of the stomach.